



Quiz 5

Patiente de 80 ans

Maladie de Vaquez sous Hydréa depuis juillet 2018

ATCD: -Néo sein G, chirurgie et RxTT en 2001

-Tabagisme sevré, 20 PA

Pas de SF respiratoire consulte pour apnée du sommeil

RT: condensations multiples



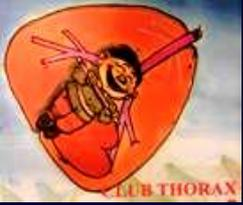

- **LBA:**

140 000 cellules/ml

Lymphocytes: 45%

Macrophages: 53%

- **Biopsies bronchiques:**

Pas de cellule maligne

Chorion inflammatoire







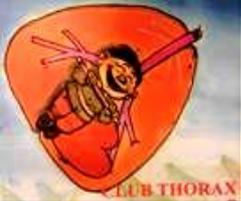

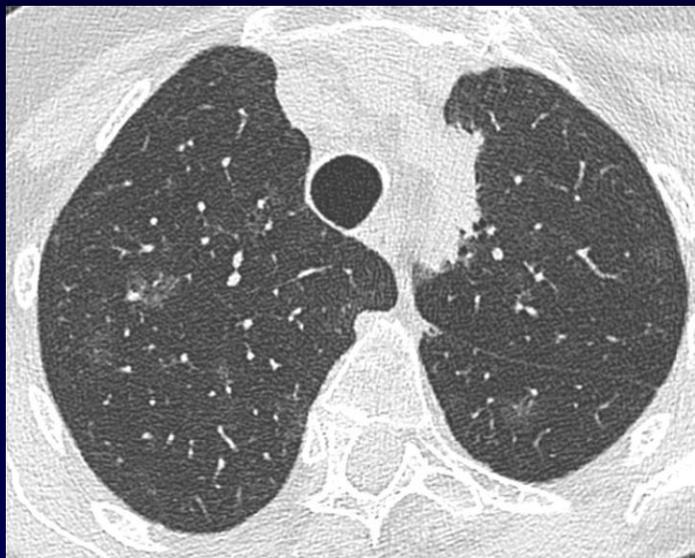

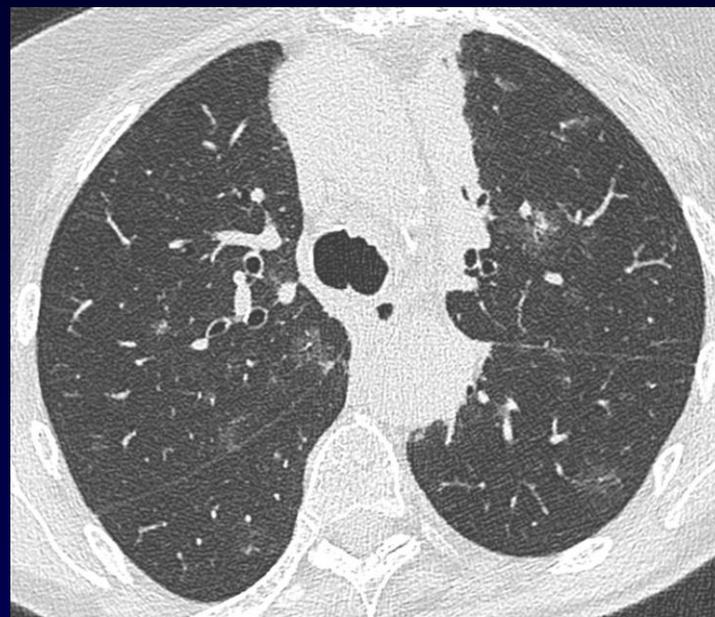

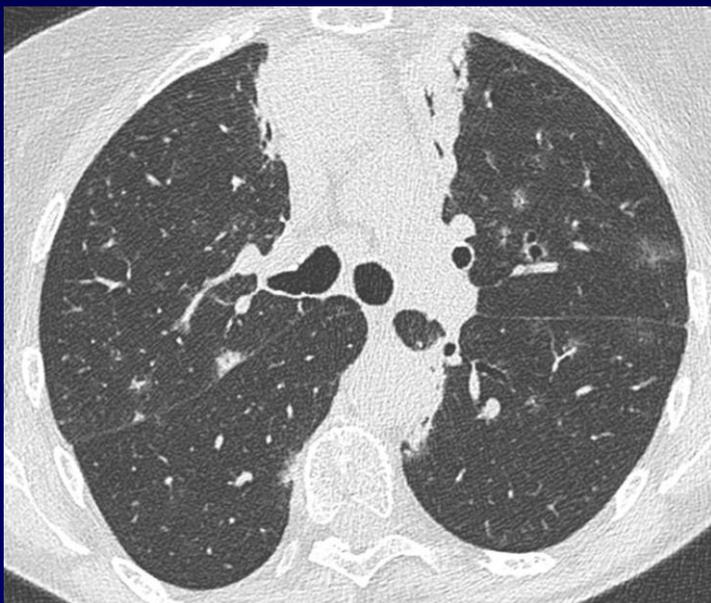

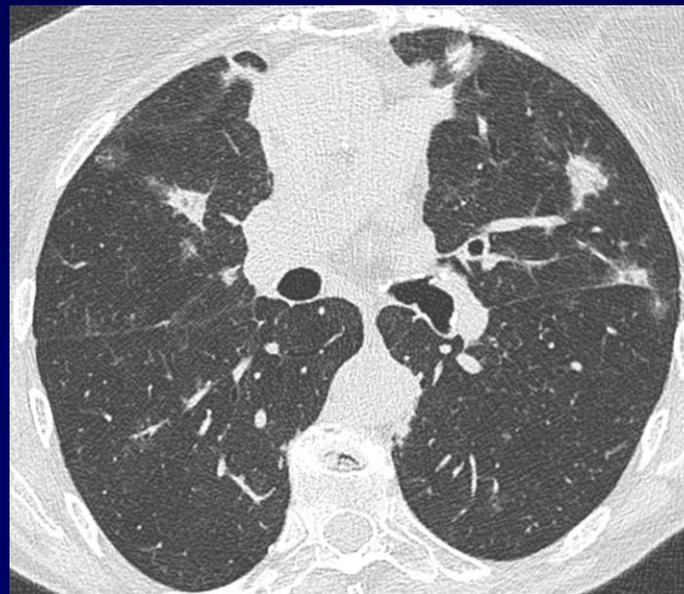

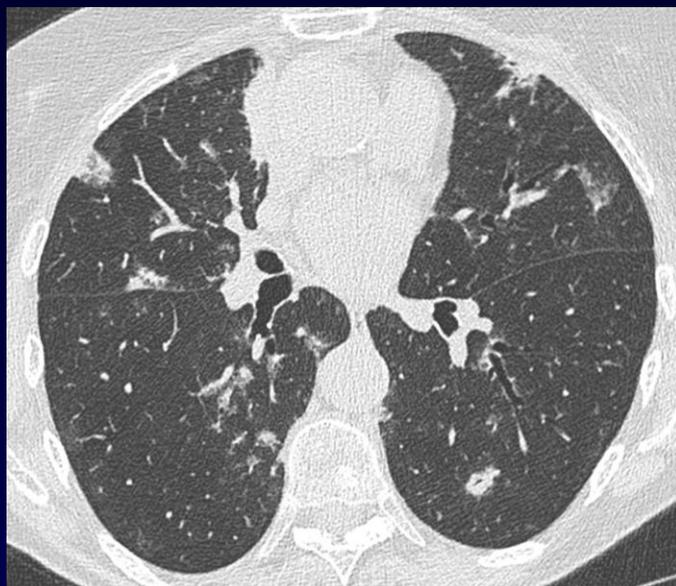

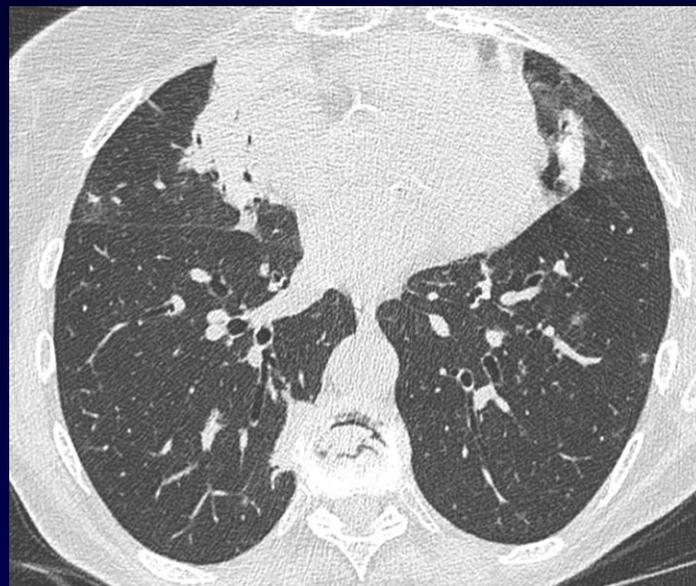

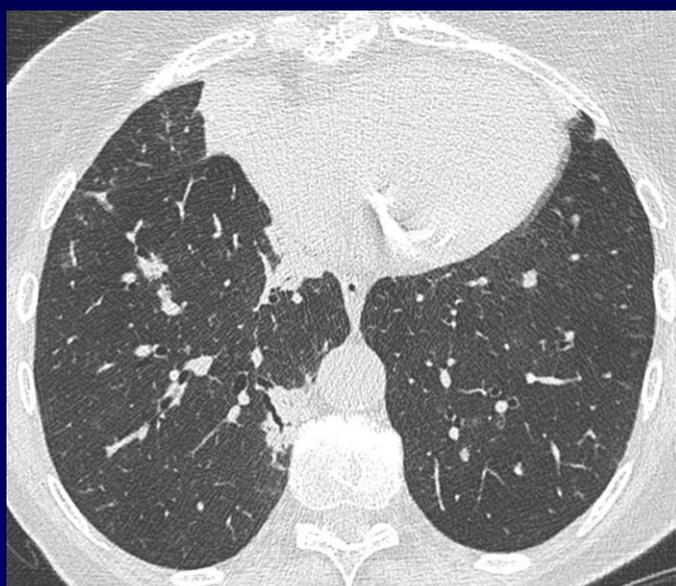

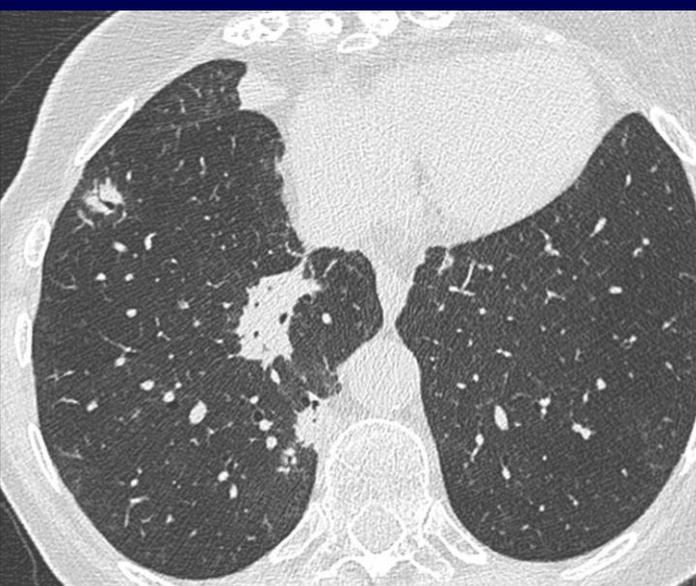

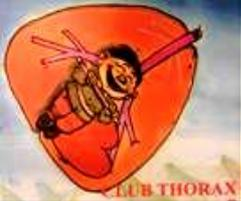

Diagnostic ?

