



**Femme de 57 ans**

**Tabagisme sevré**

**Antécédent IDM inféro-septal,**

**suivi d'AVC ischémique fronto-temporal  
gauche**

**Echocardiographie : dyskinésie apicale sans  
thrombus**





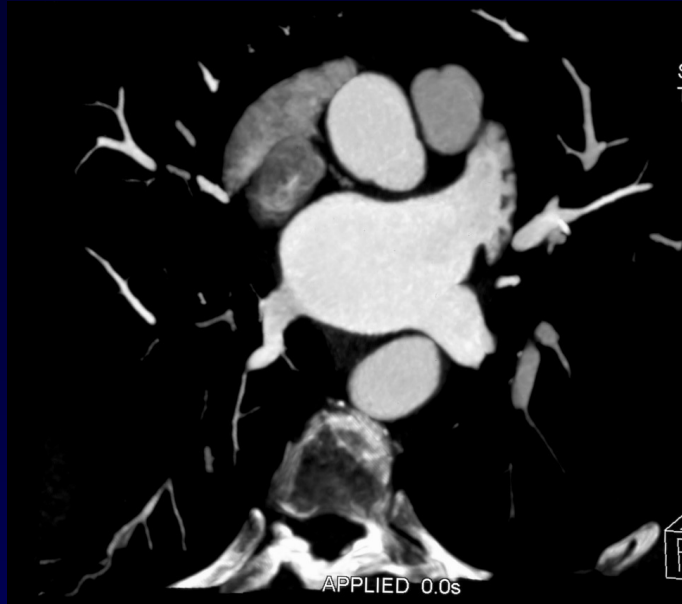

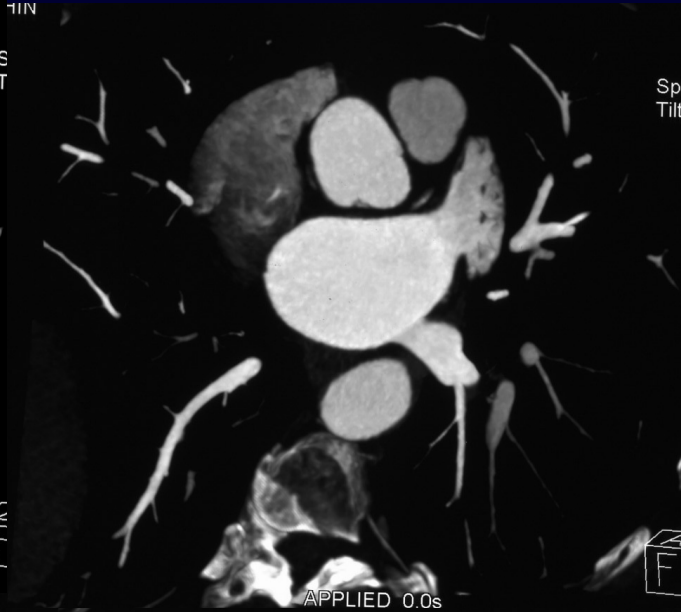

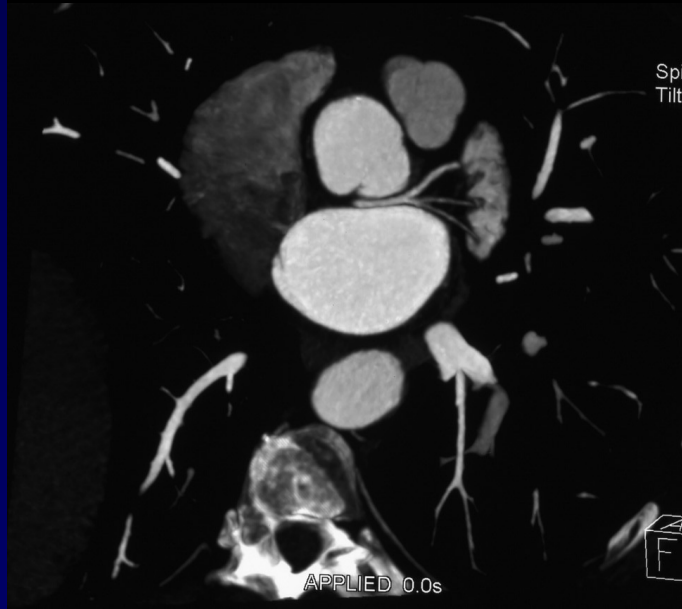

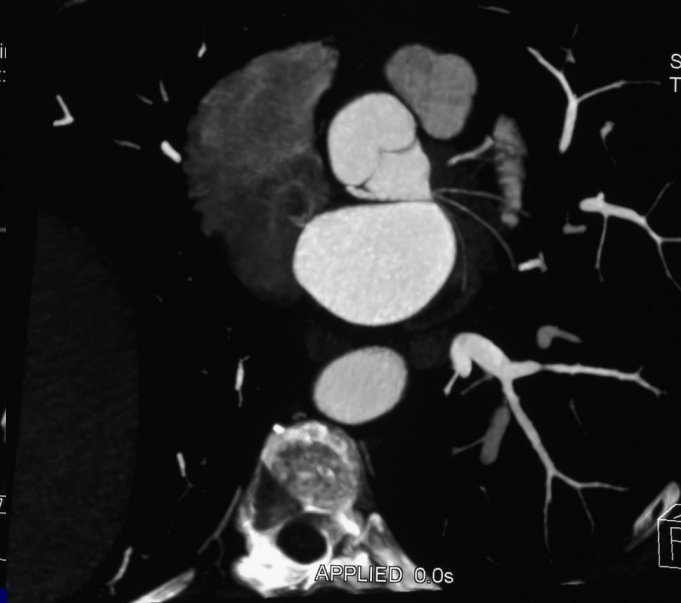

8370





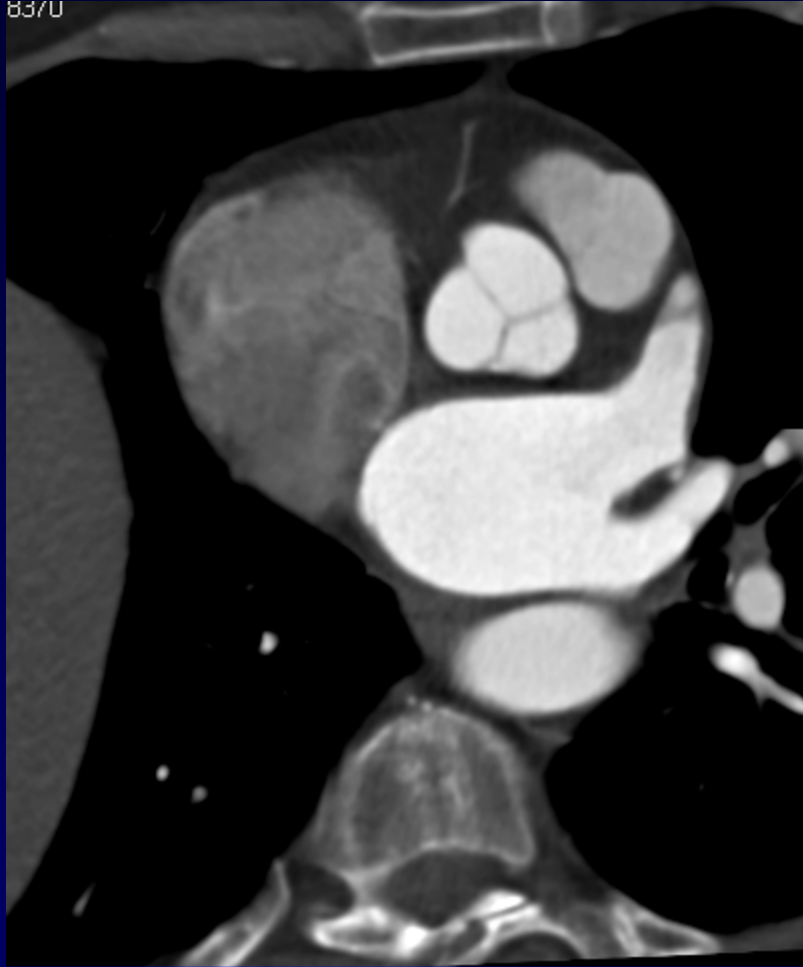

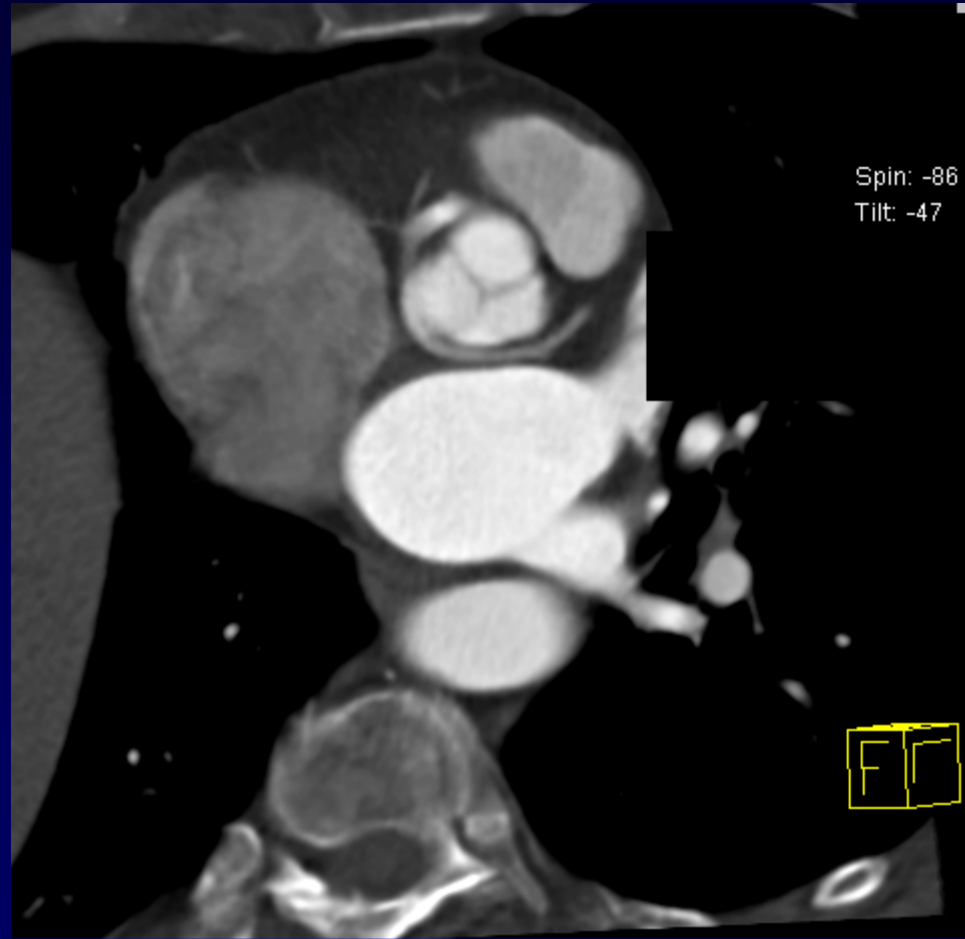

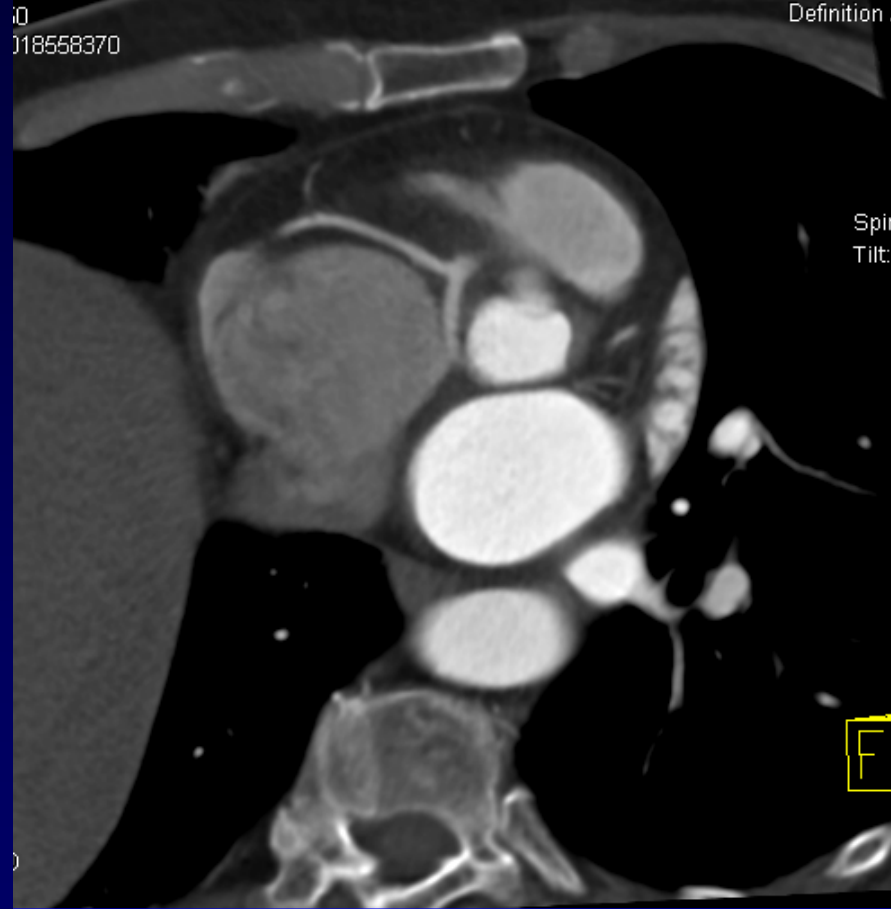

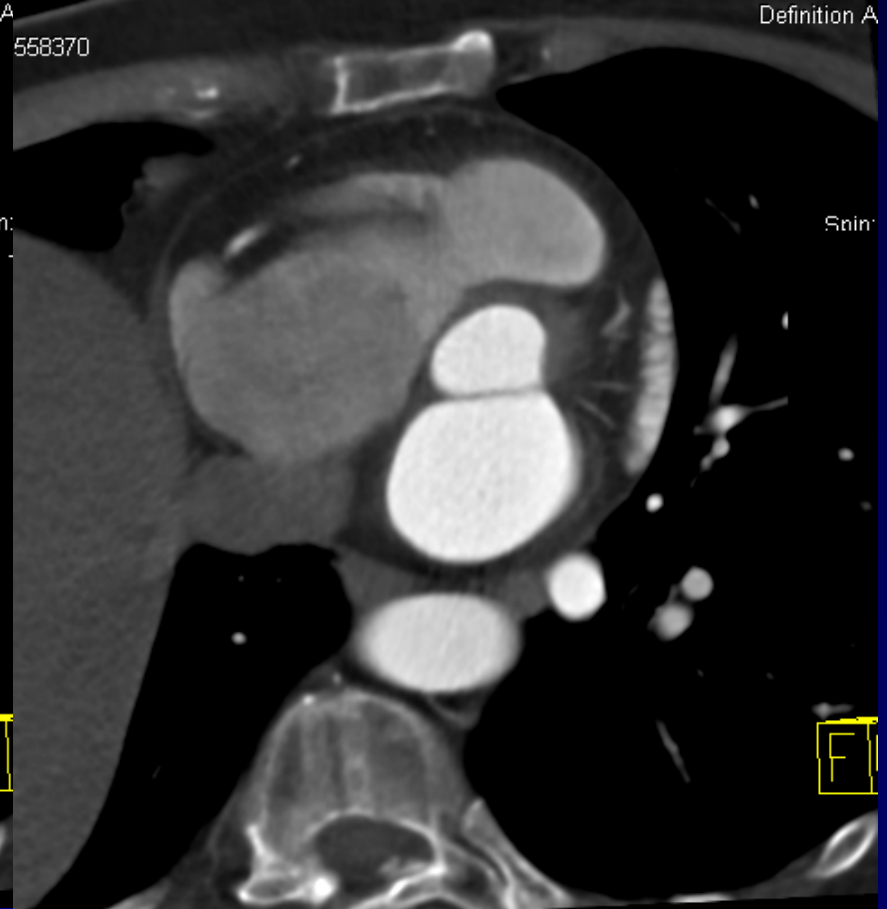

158370



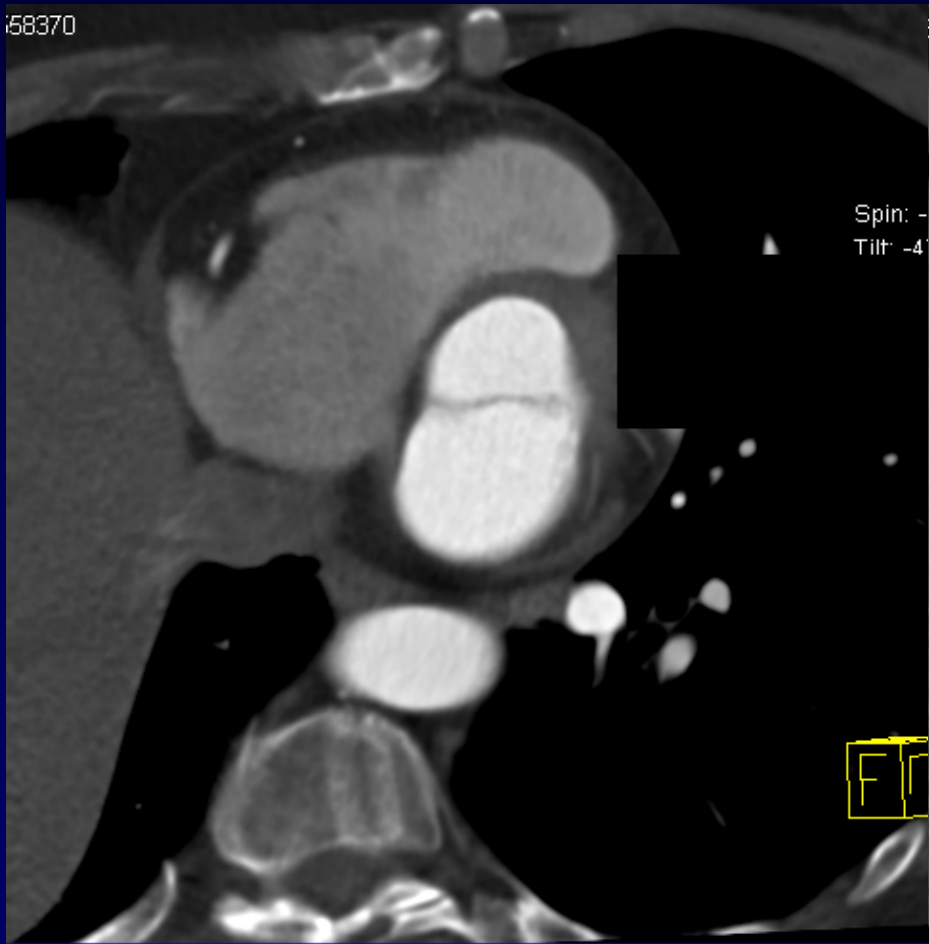

18370



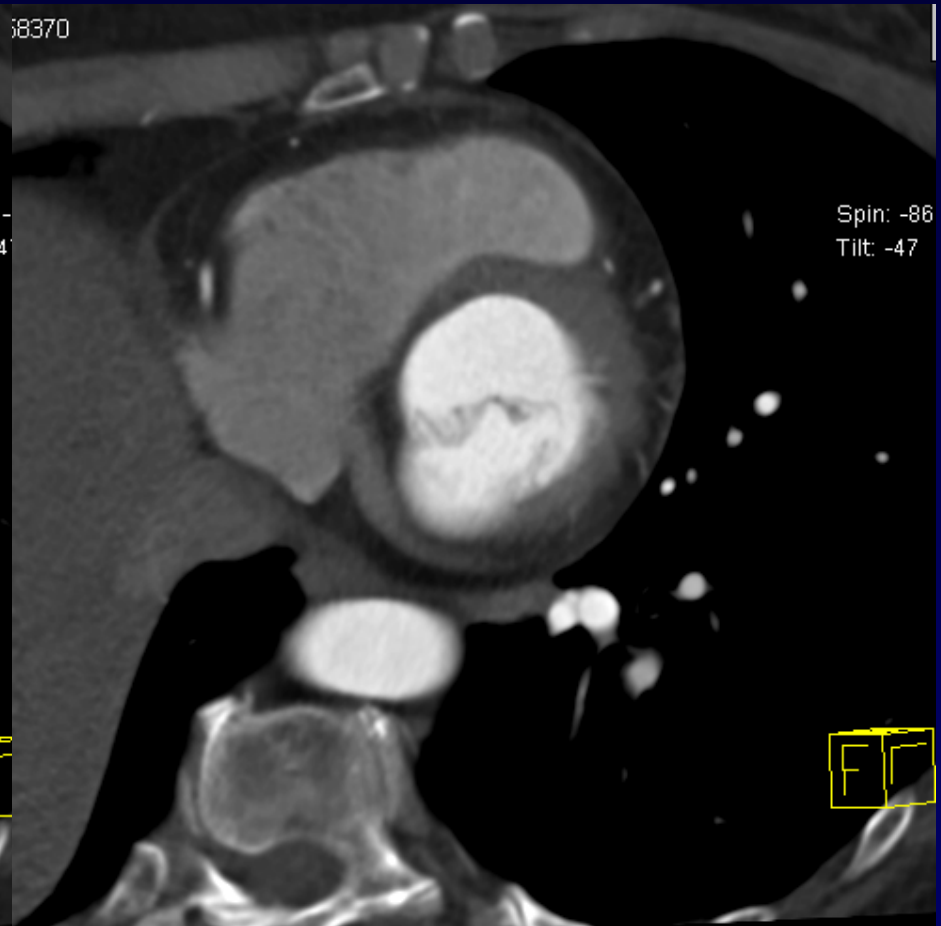

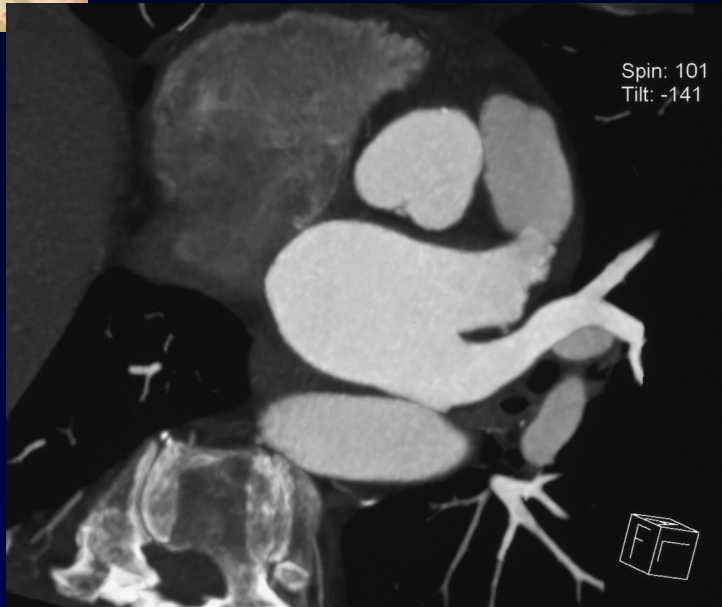

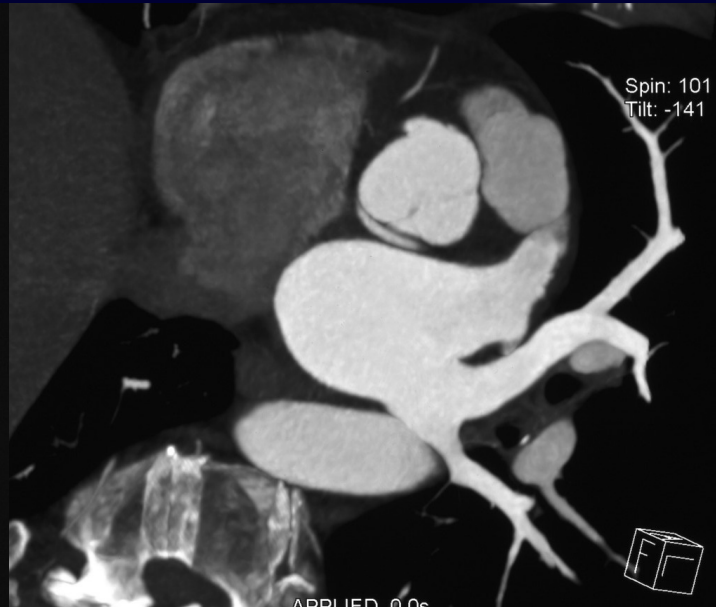

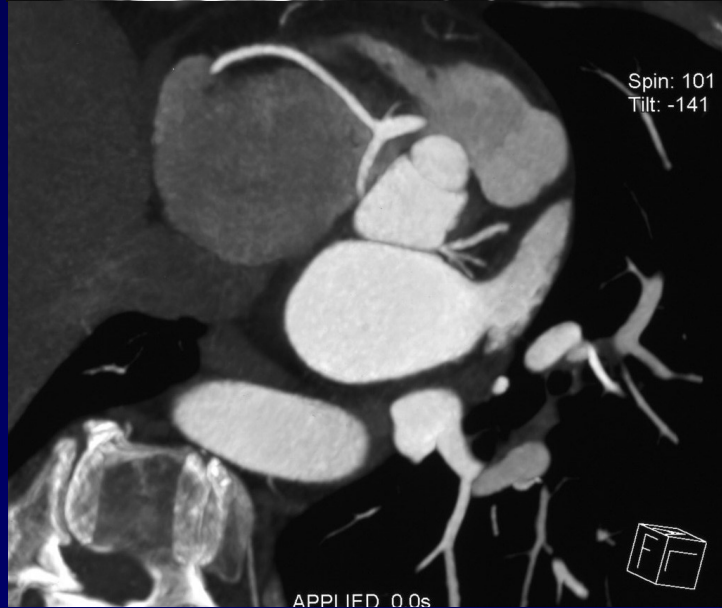

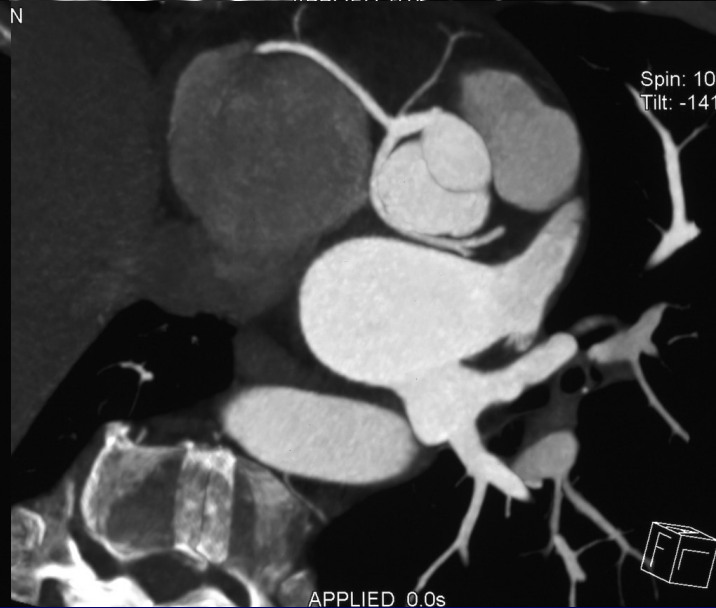

**Diagnostic ?**











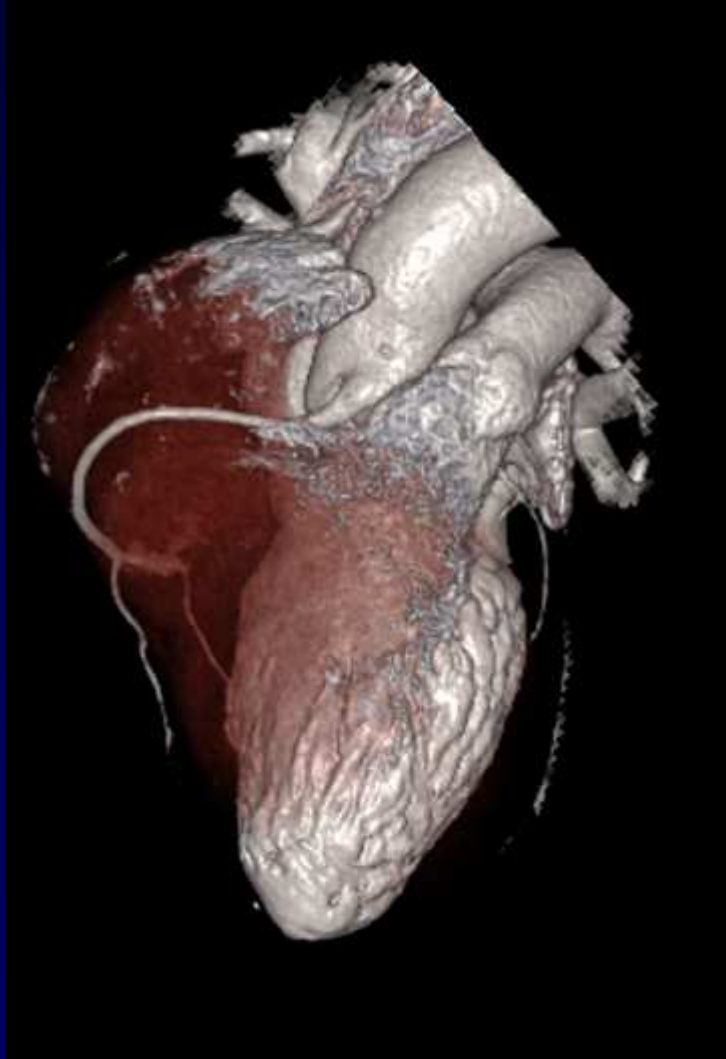

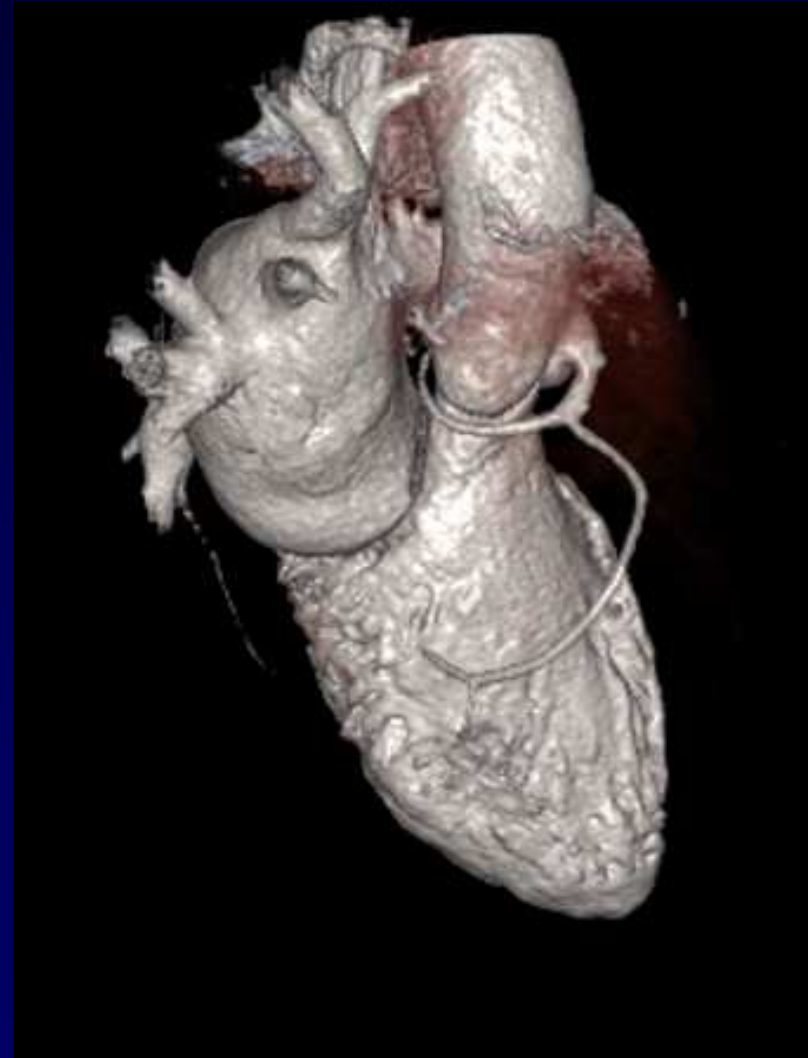

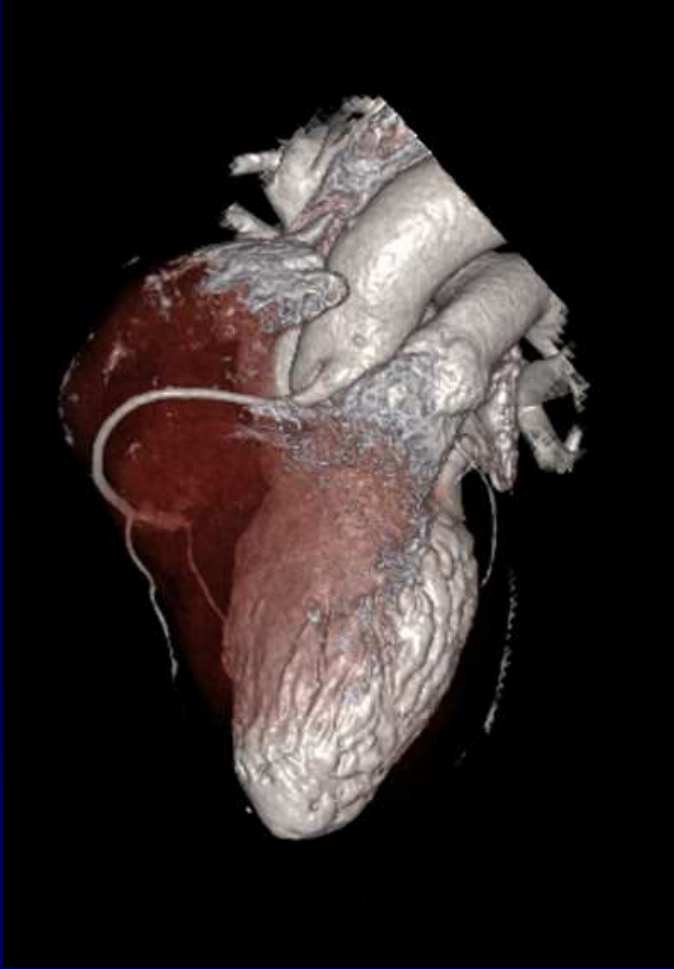

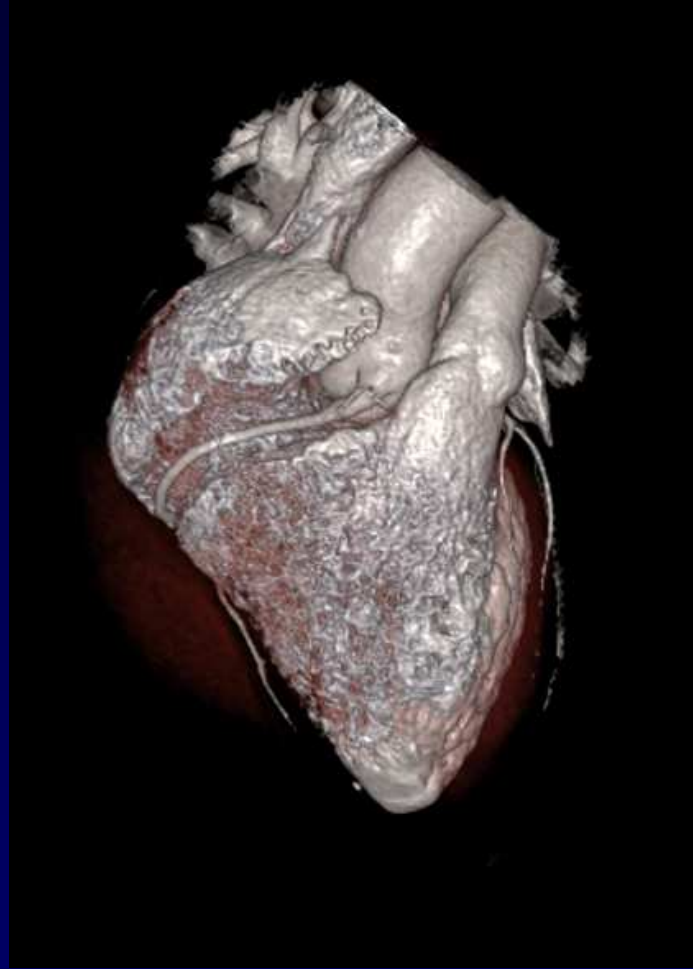

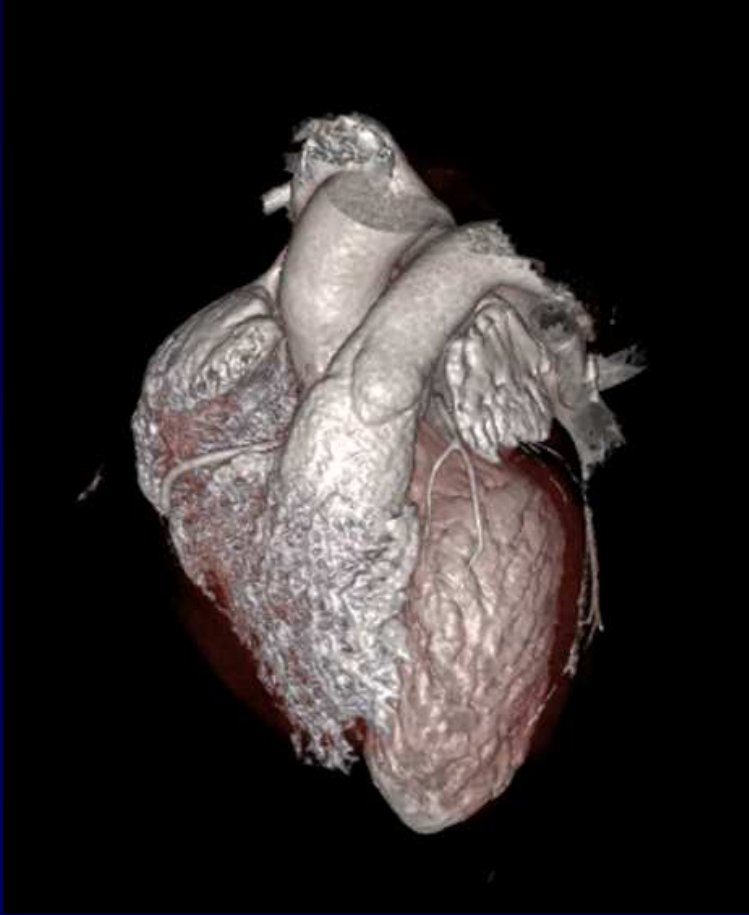

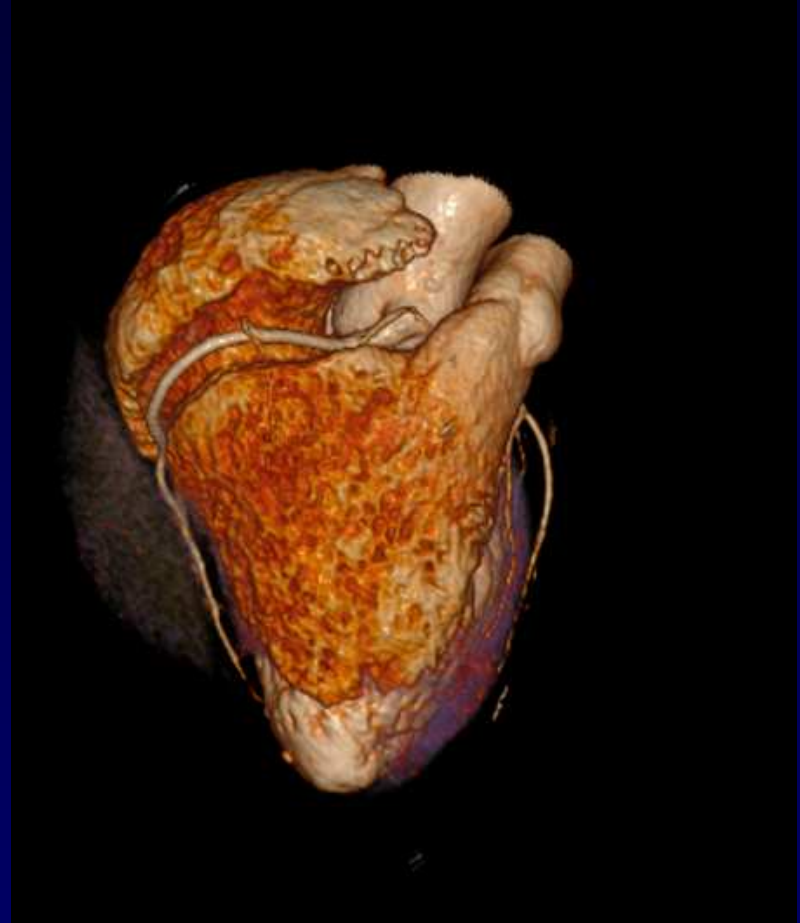

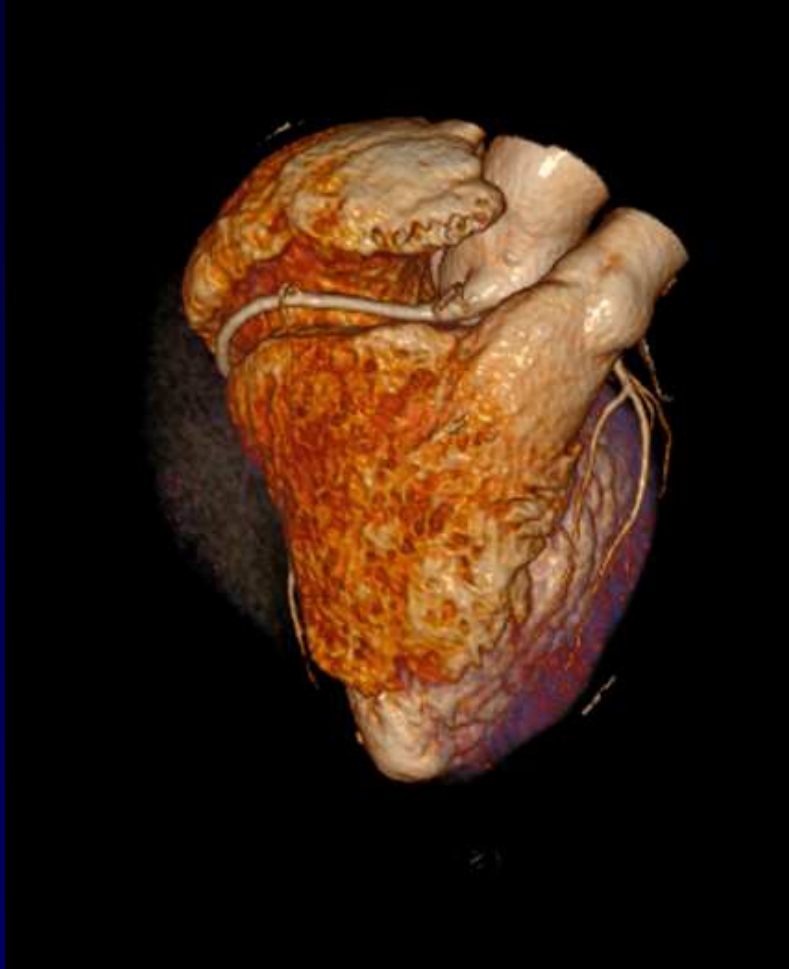

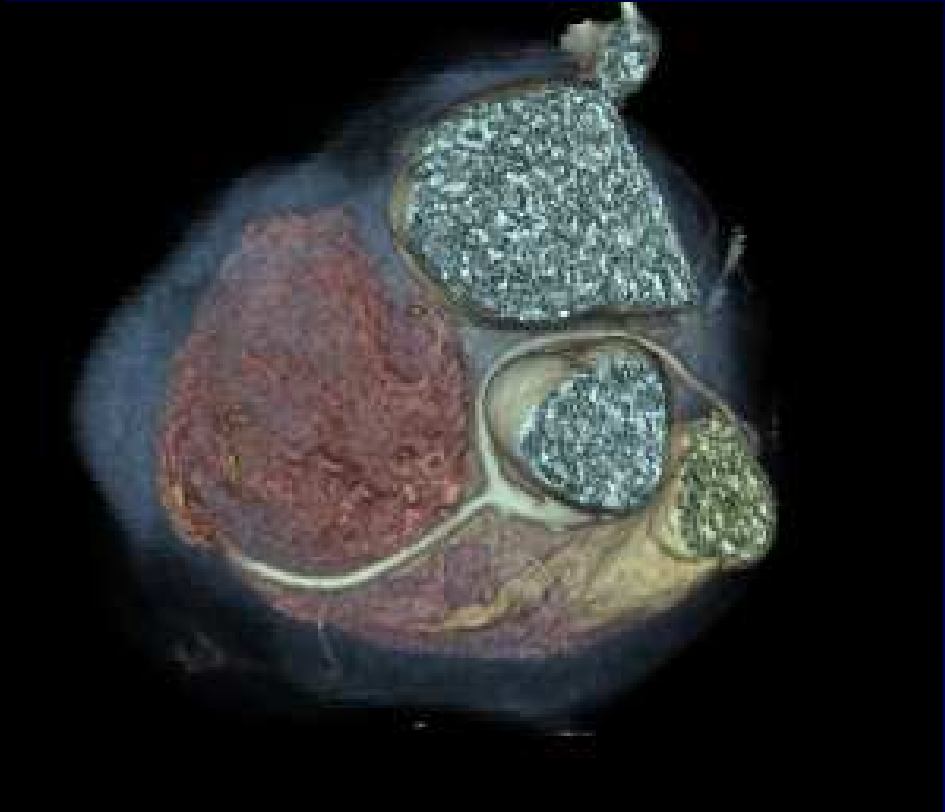

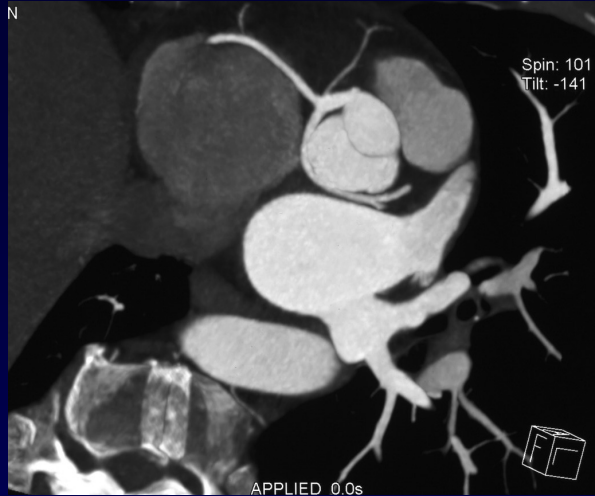

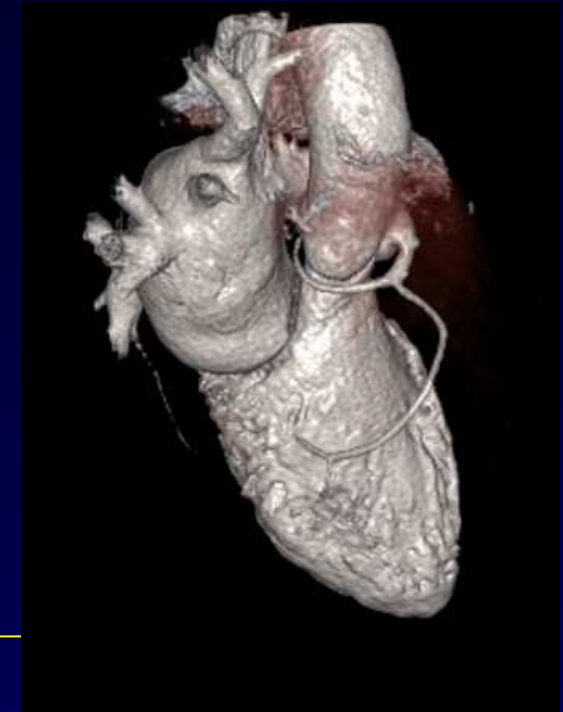

## Diagnostic

Tronc coronaire unique

Issu du sinus droit

Trajet rétro-aortique



# Discussion

**Malformation rare**

**Trajet rétro-aortique asymptomatique**

**Cette malformation est différente du trajet  
coronarien inter-aorto-pulmonaire qui peut être  
la cause d'une mort subite**



## Référence

**Anomalies d'implantation et de trajet des artères coronaires : apport du scanner multicoupe. F.Clarençon; O.Vignaux. O.Varenne; S.Silvera;E.Bruguière; S.Weber; P.Legmann; J.Radiol. 2007;98:39-46**