J . GIRON – P . FAJADET

Femme de 50 ans

Bilan de Pneumopathie lingulaire





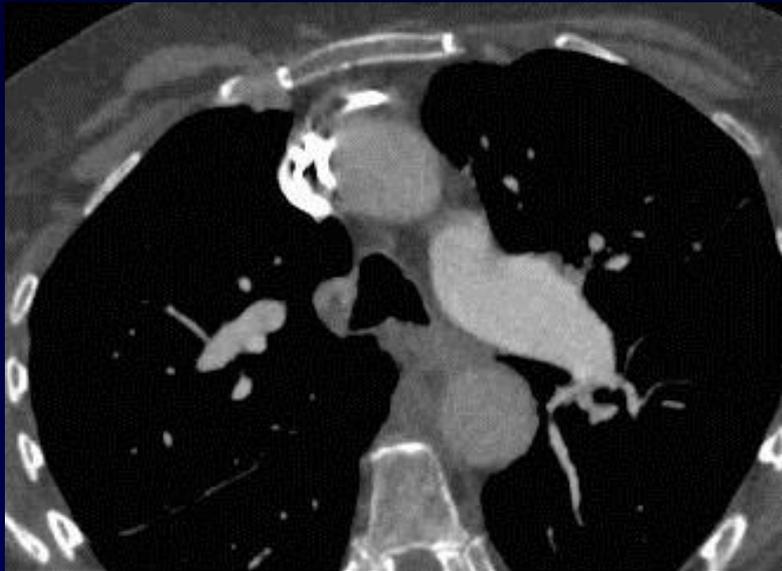

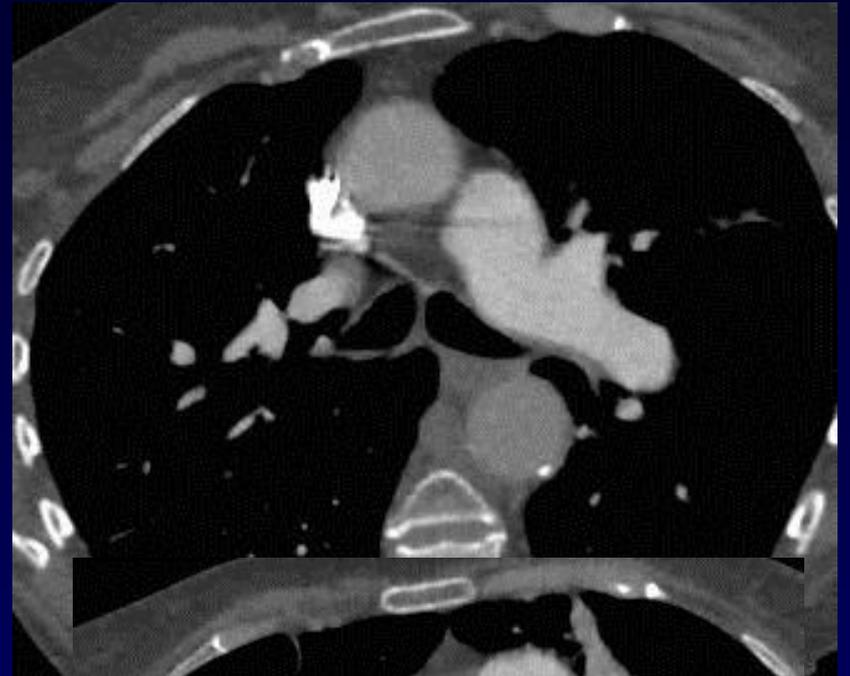

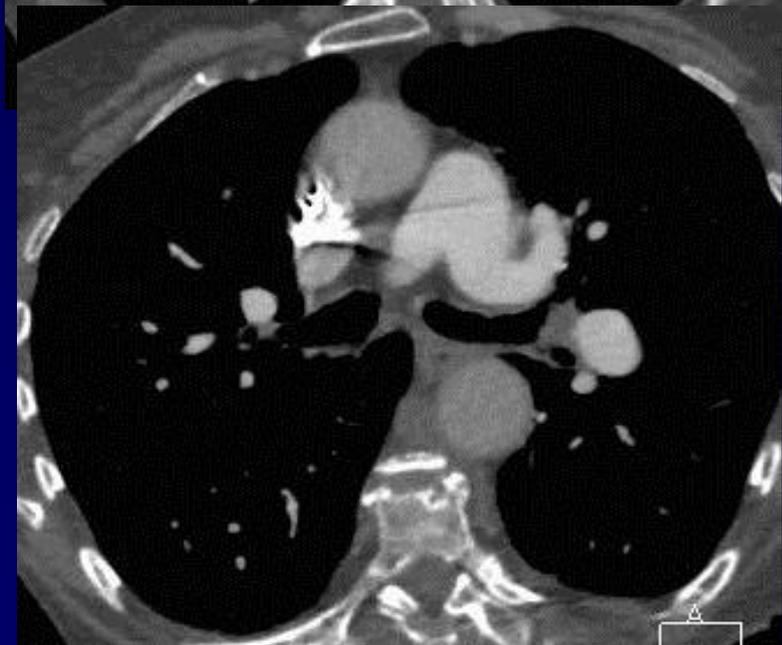

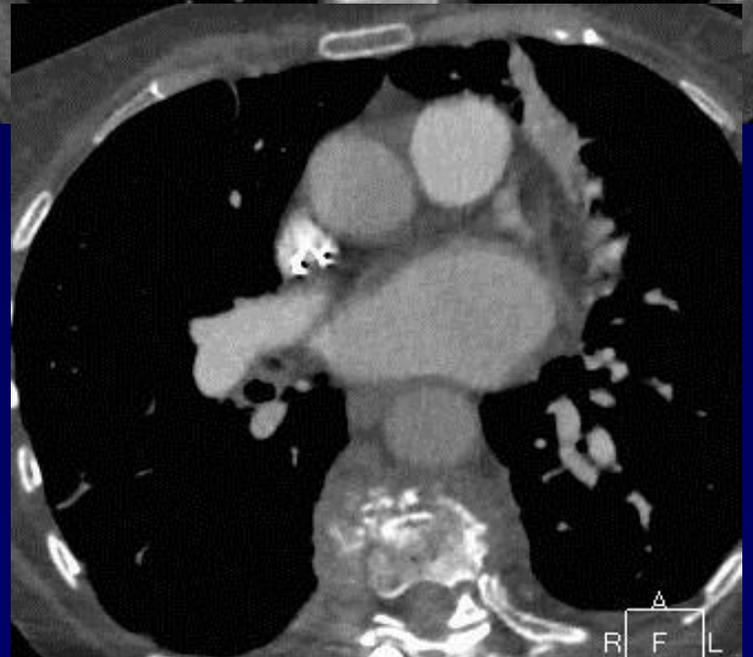

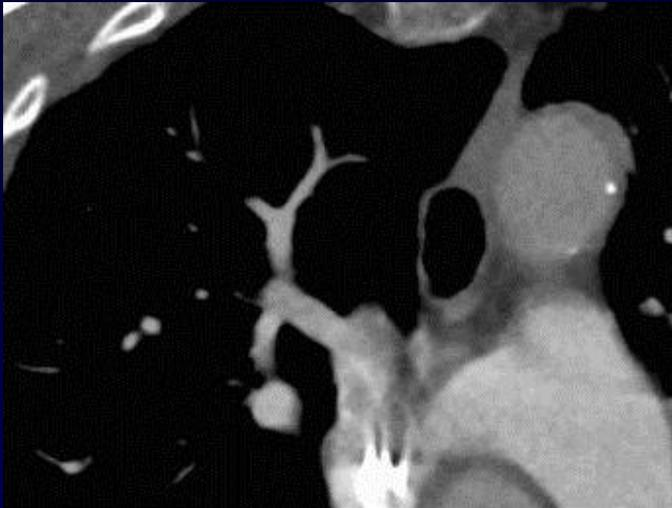

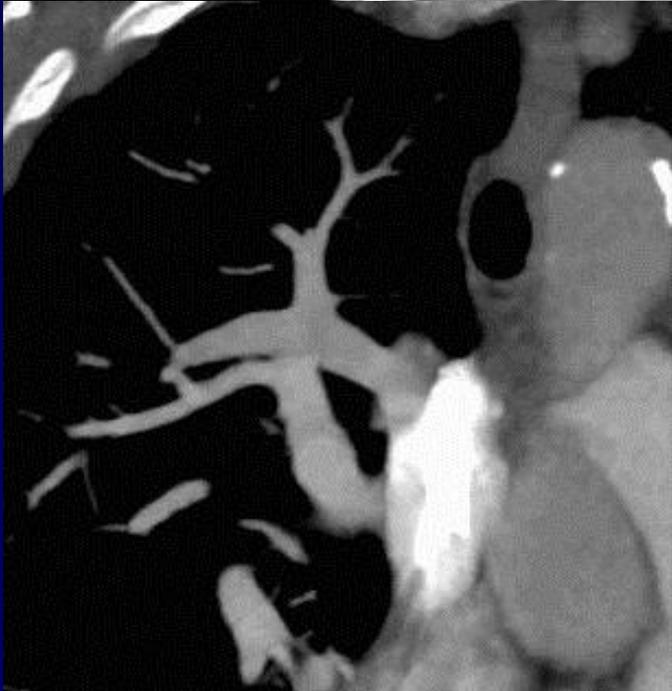

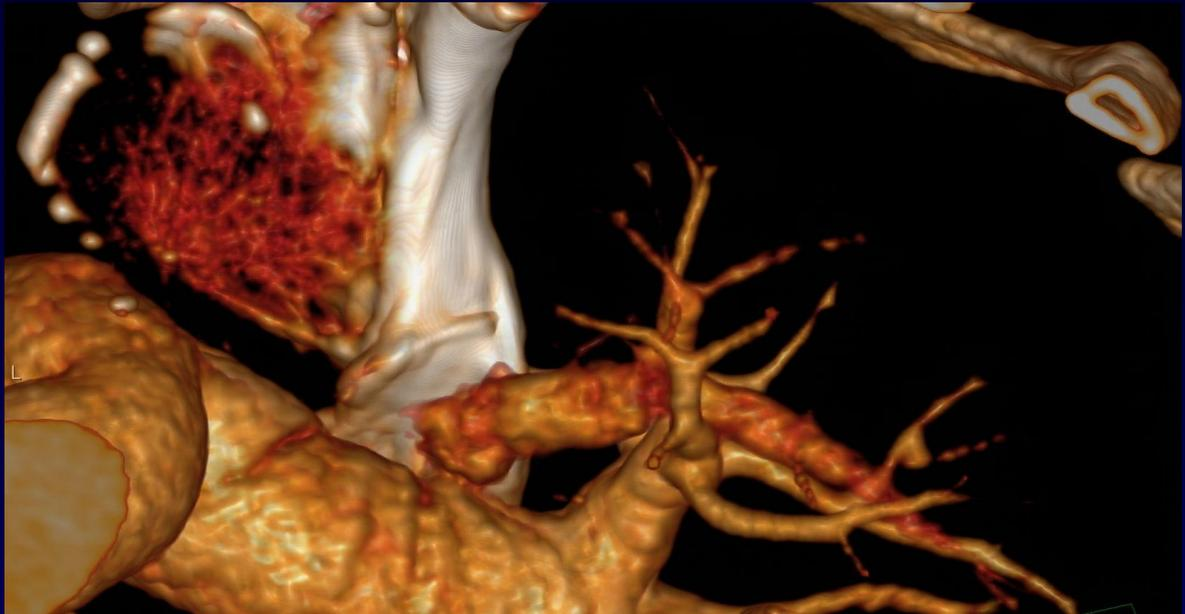

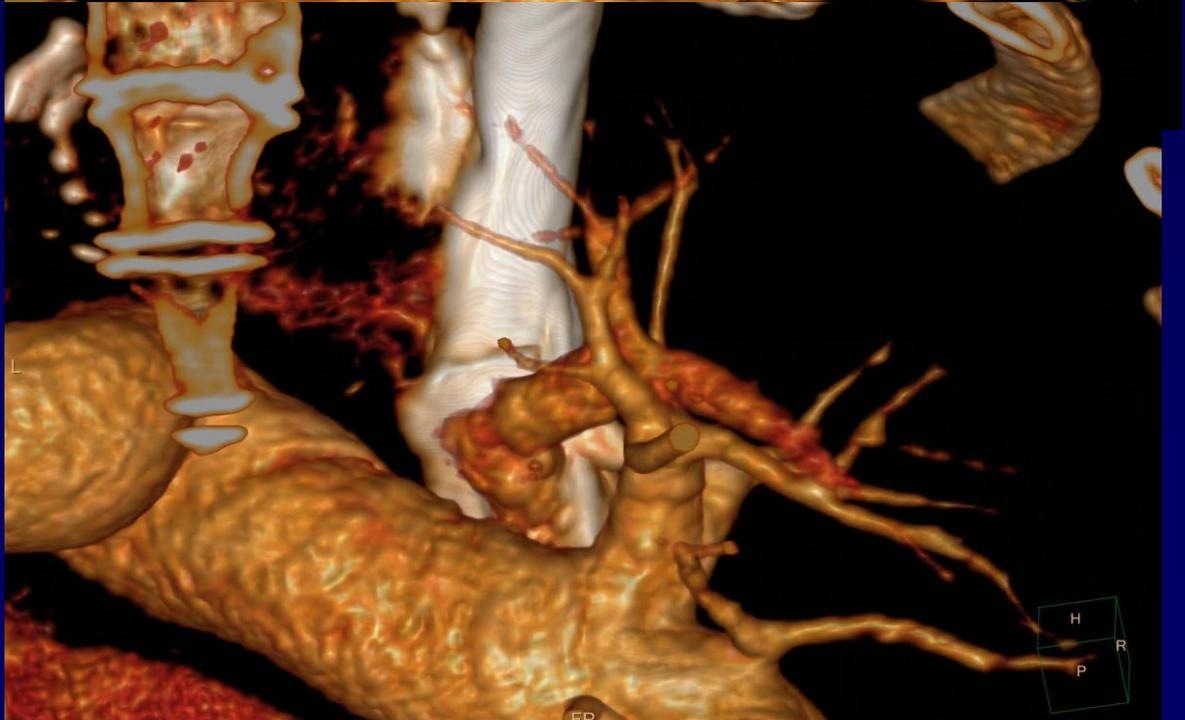

**Diagnostic ?**



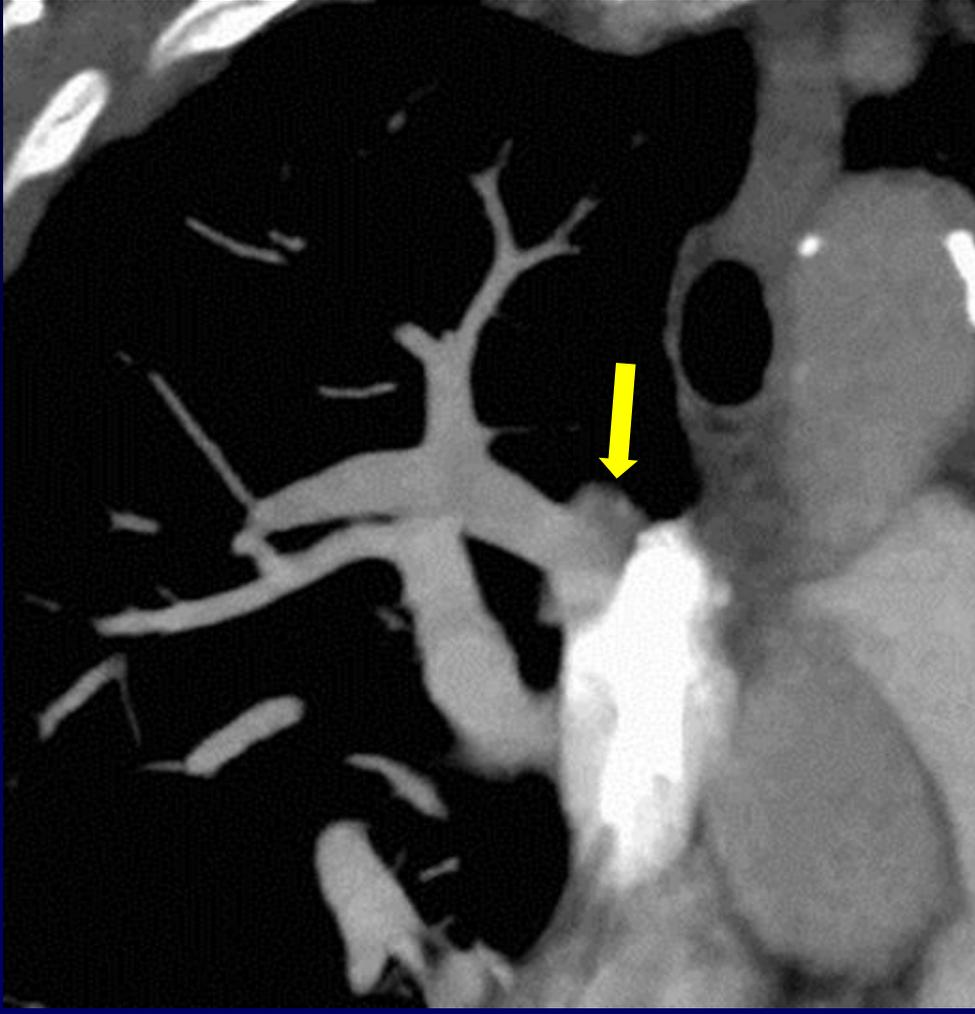

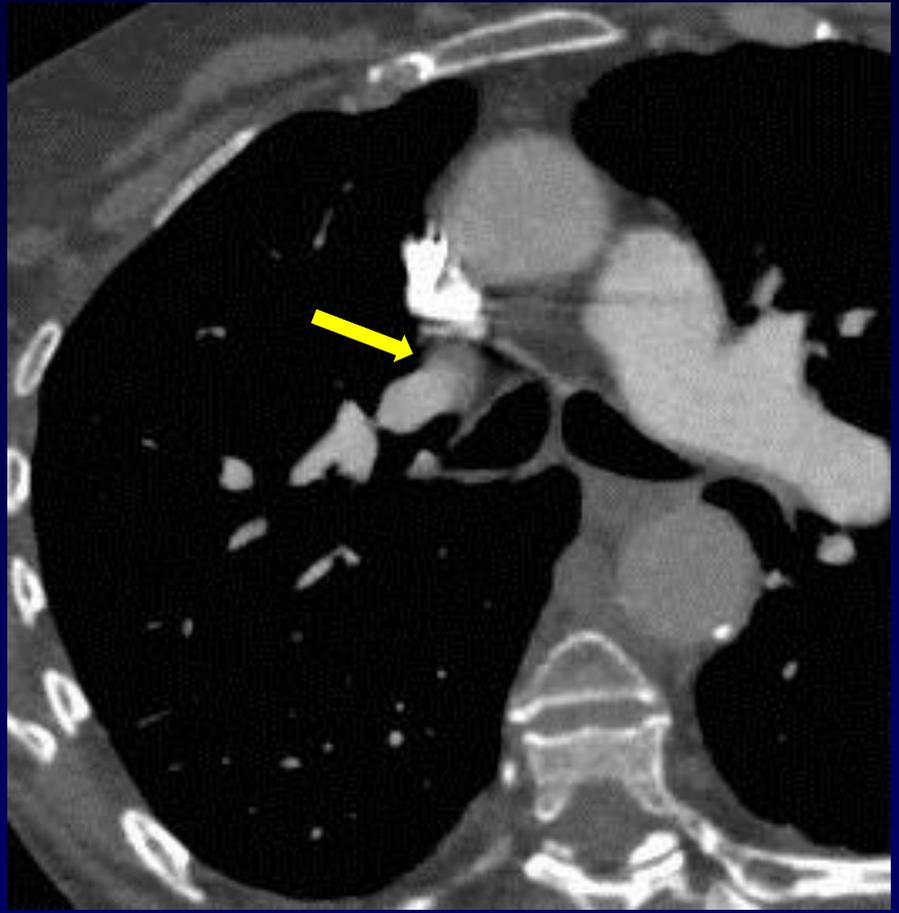

# Diagnostic

**Retour veineux pulmonaire  
anormal de la veine pulmonaire  
supérieure droite dans la crosse de  
l'azygos**