



J-GIRON – P-FAJADET

F, 55 ans

Maladie connue et suivie ...

Laquelle ?

RT : réputée normale



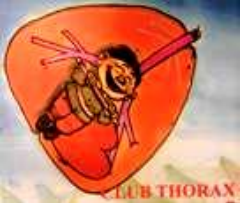

DES SEPTAS ...

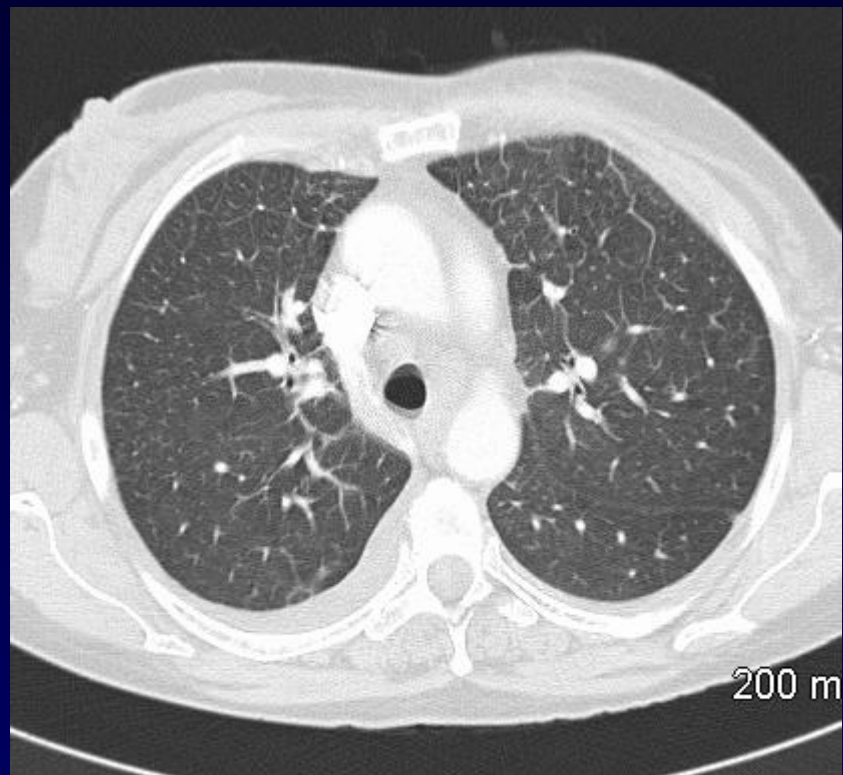

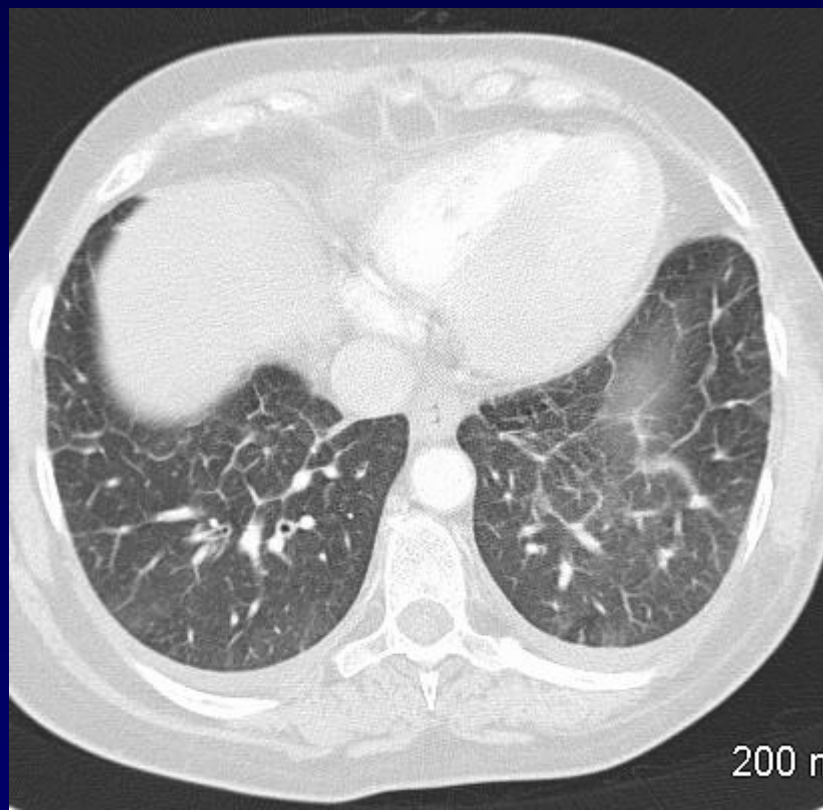

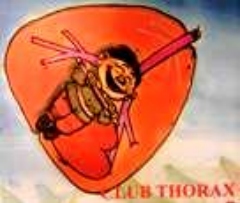

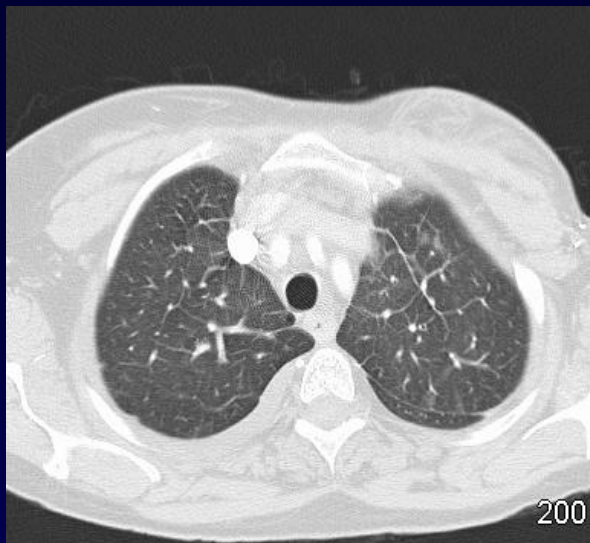

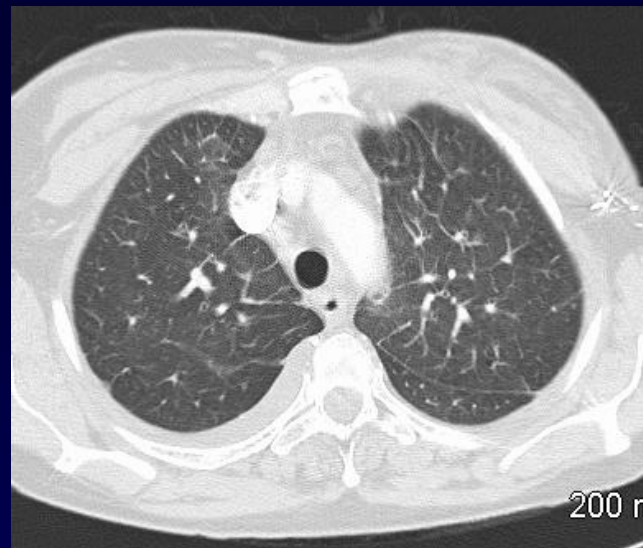

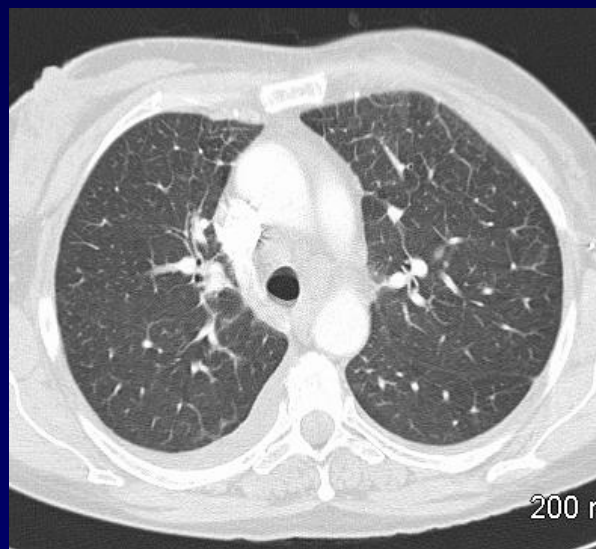

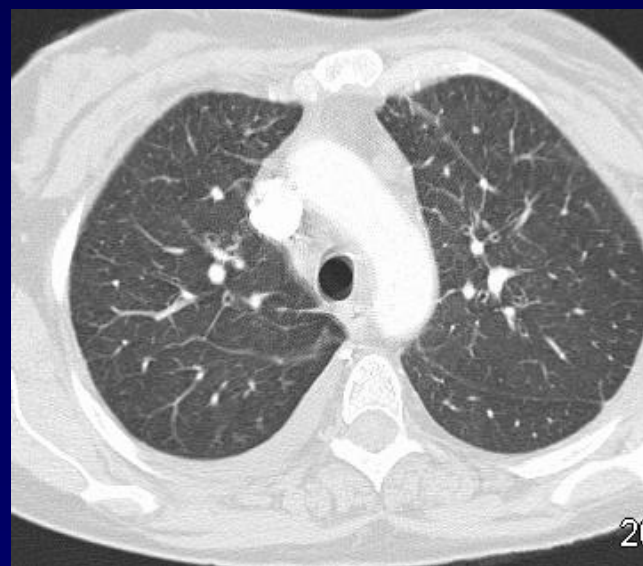

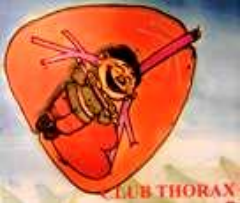

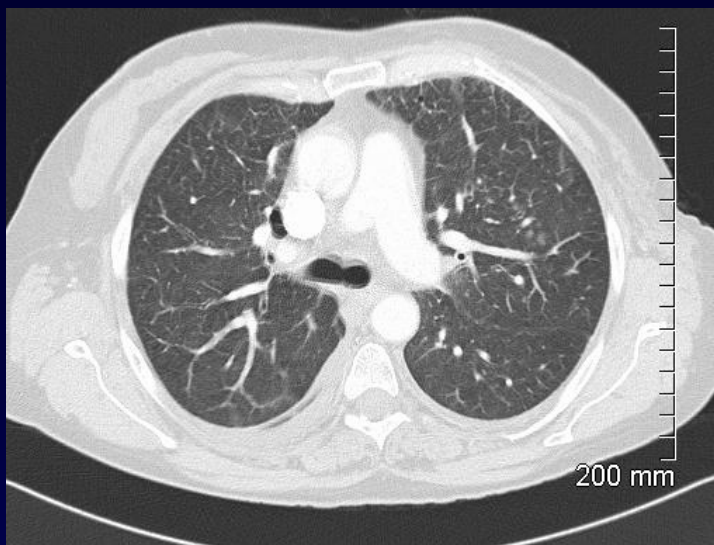

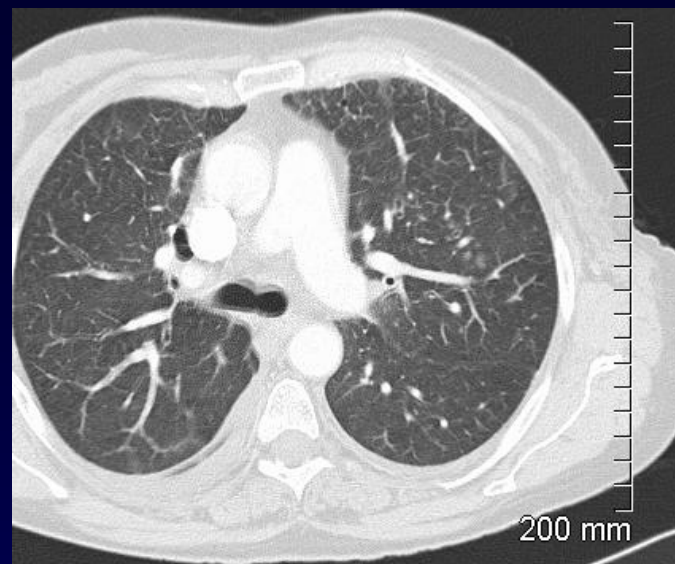

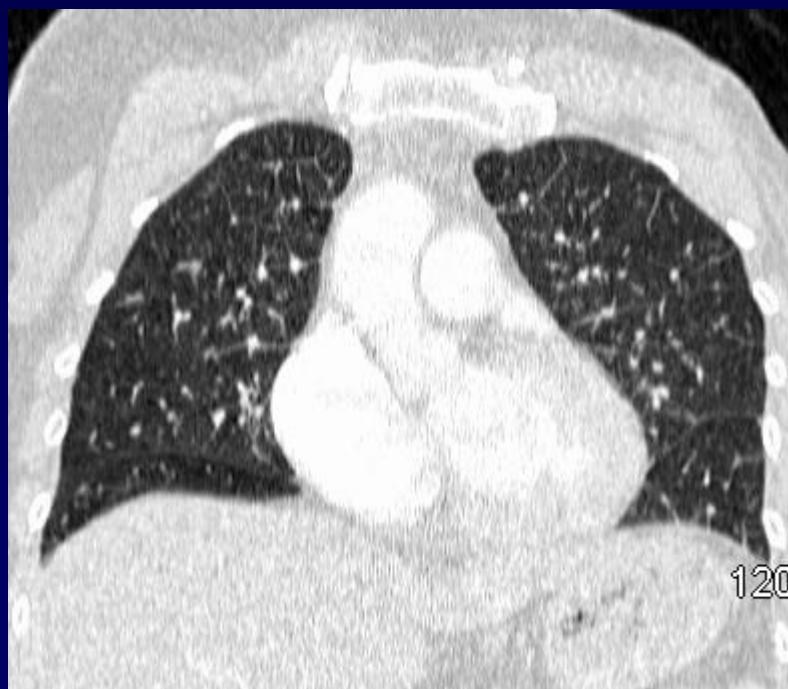

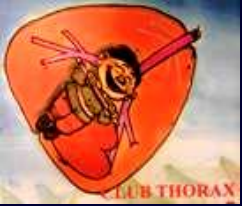

Quelques ADP Médiastinales





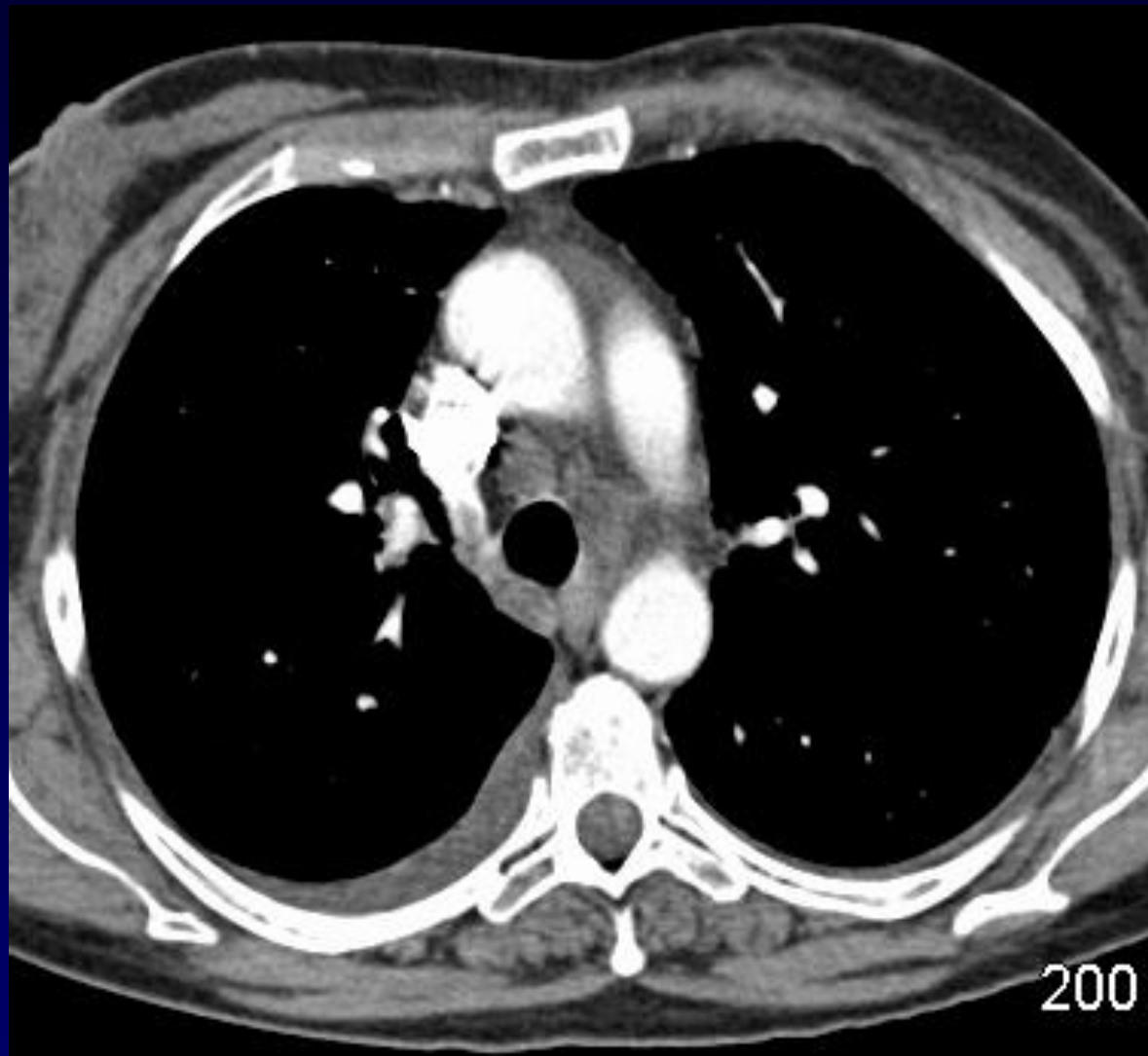

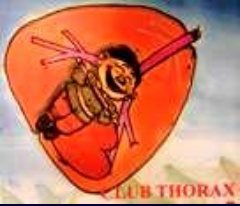

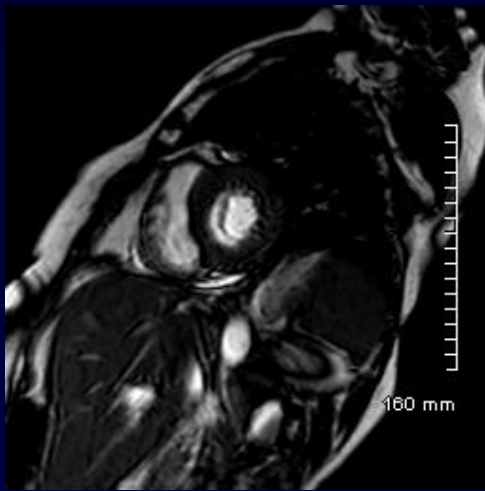

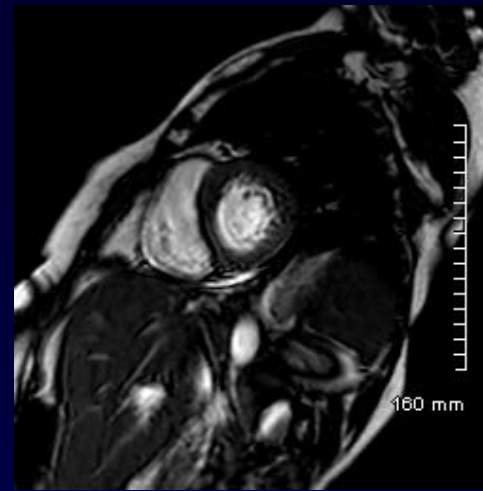

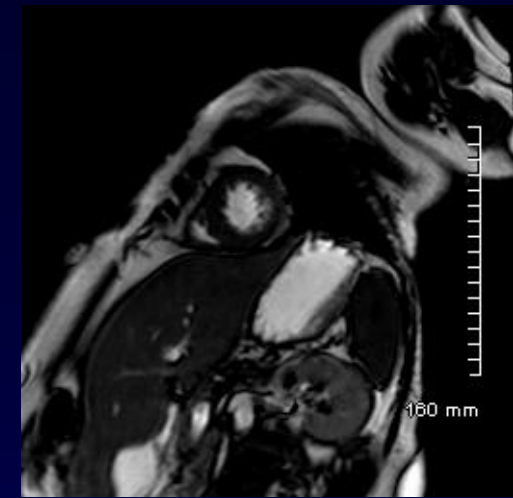

Le Myocarde ... est atteint ...





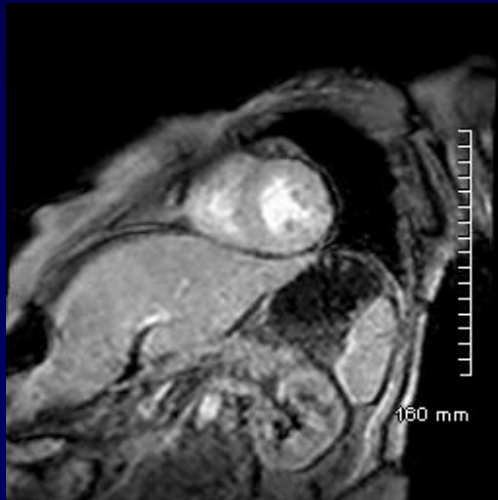

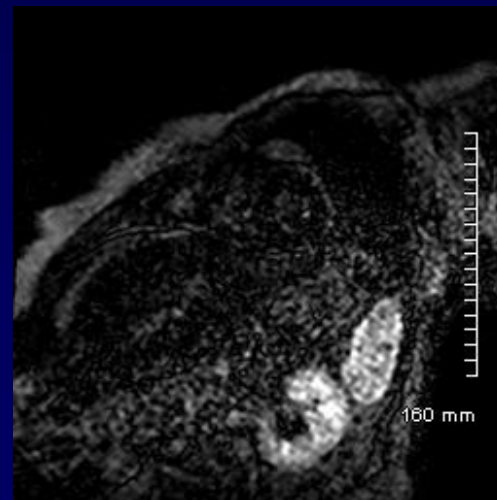

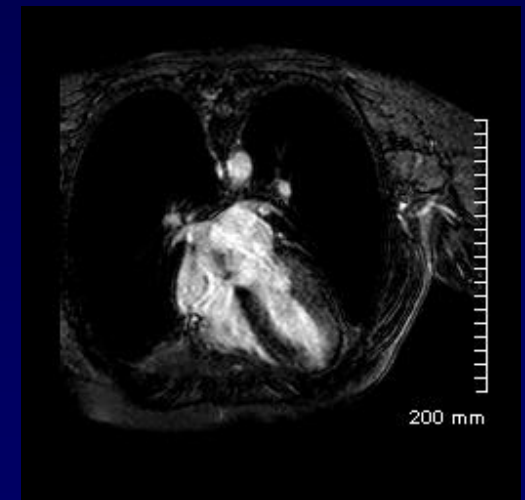

DIAGNOSTIC :

**AMYLOSE PULMONAIRE
et MYOCARDIQUE**