



Pierre FAJADET

H, 80 ans

Cl: Ancien tabagique

Toux , Expectations non purulentes
abondantes Ttt / Clamoxyl – Pyostacine

Pas d'amélioration

Bio: NFS VS = NI







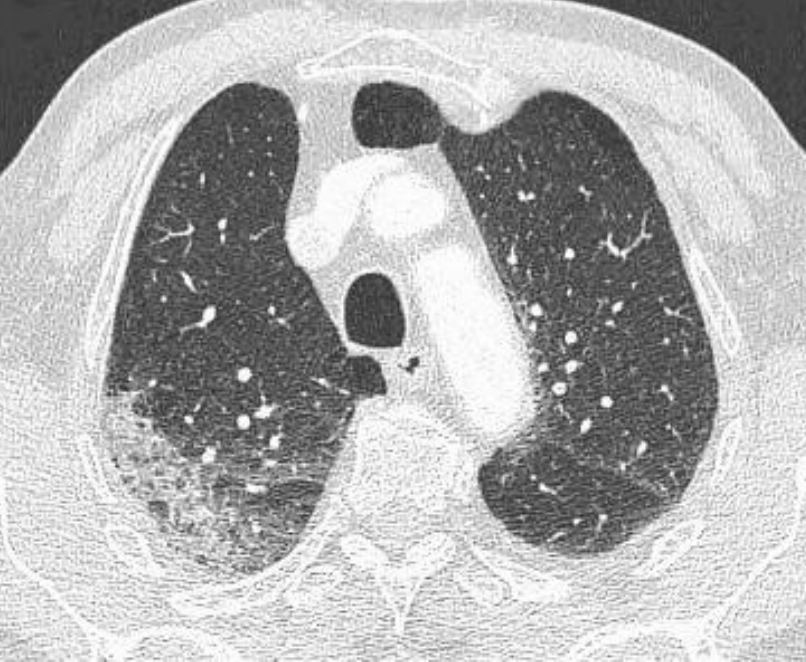

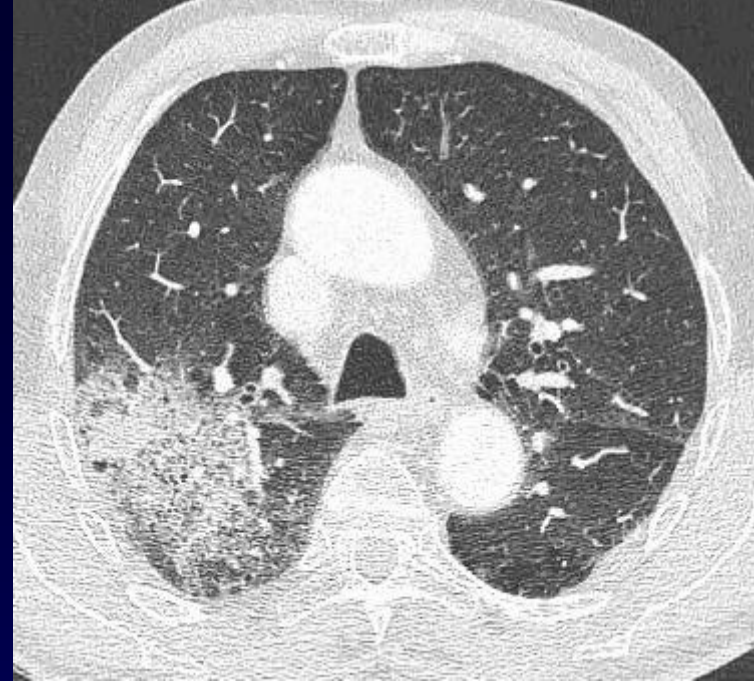

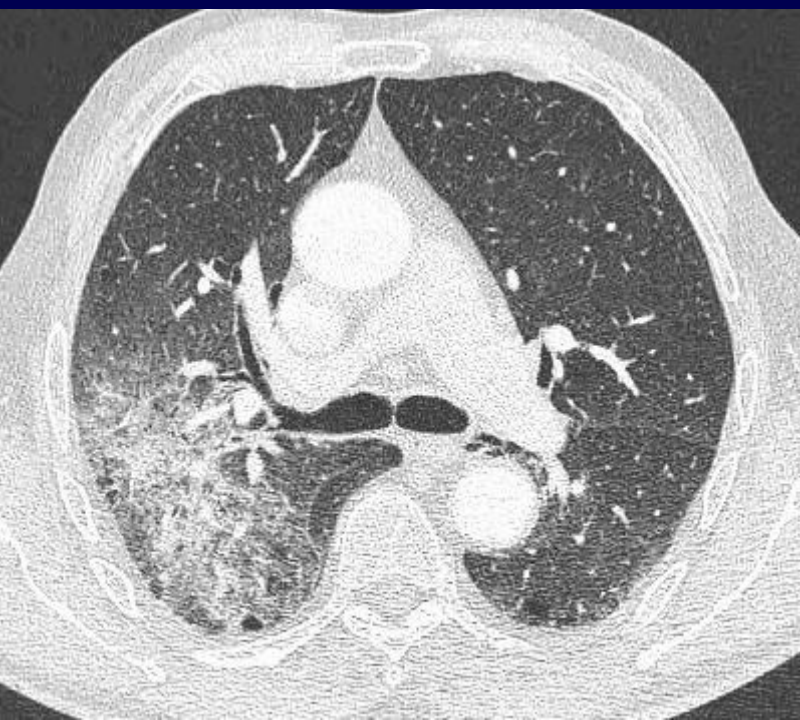

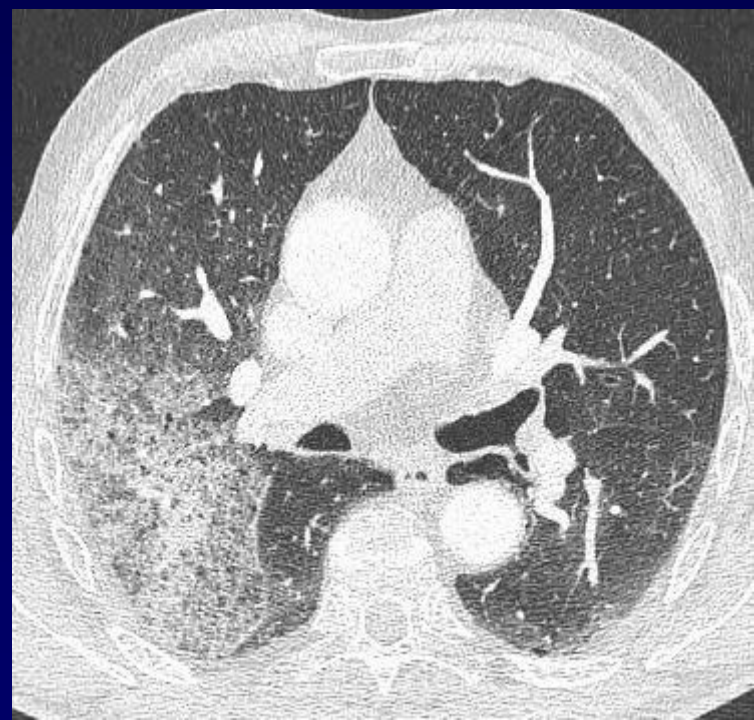

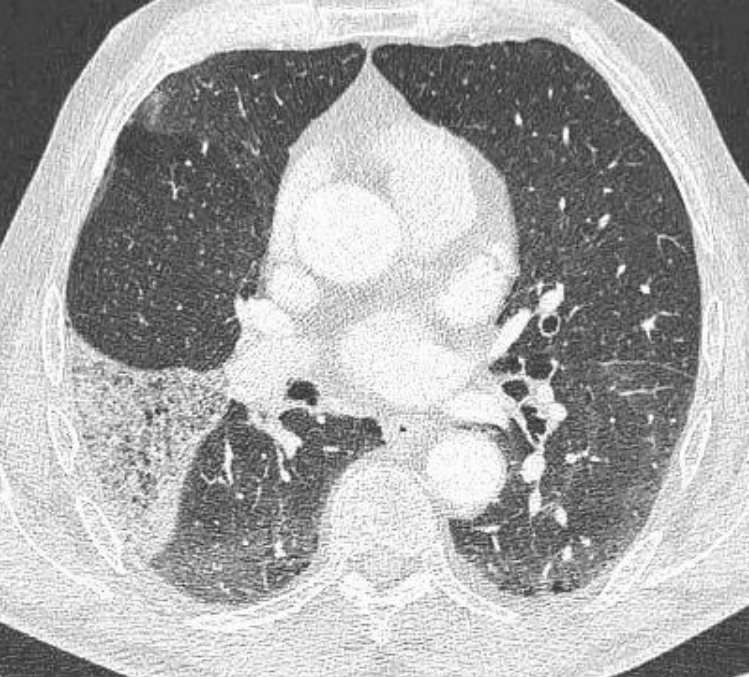

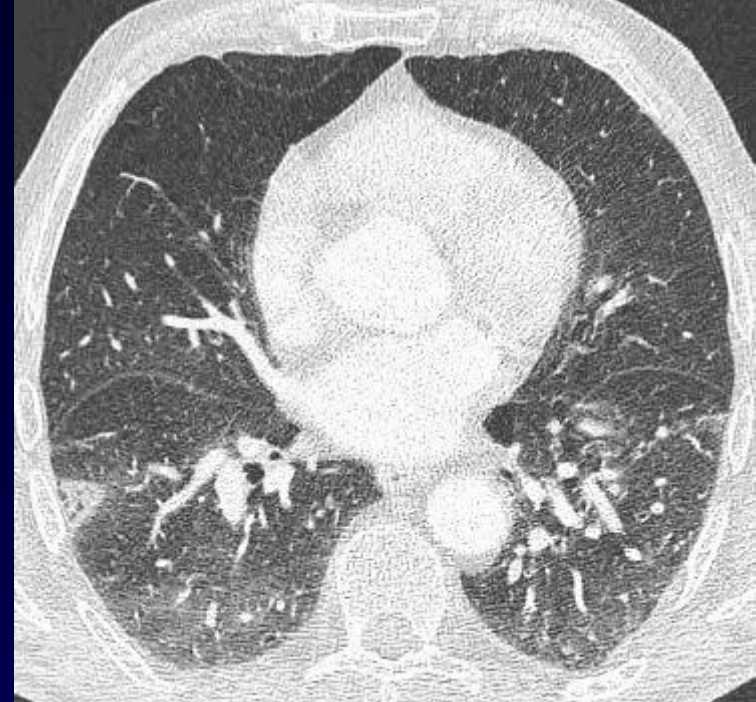

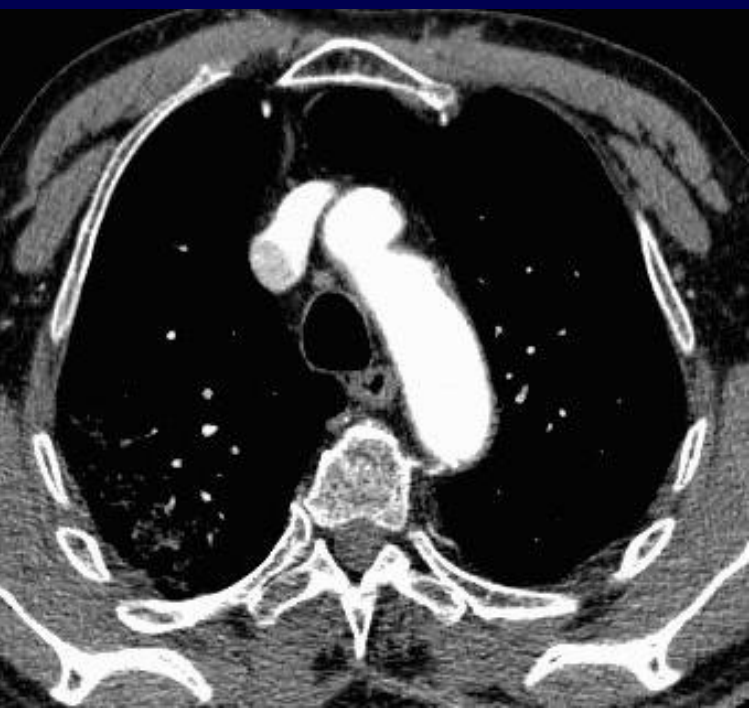

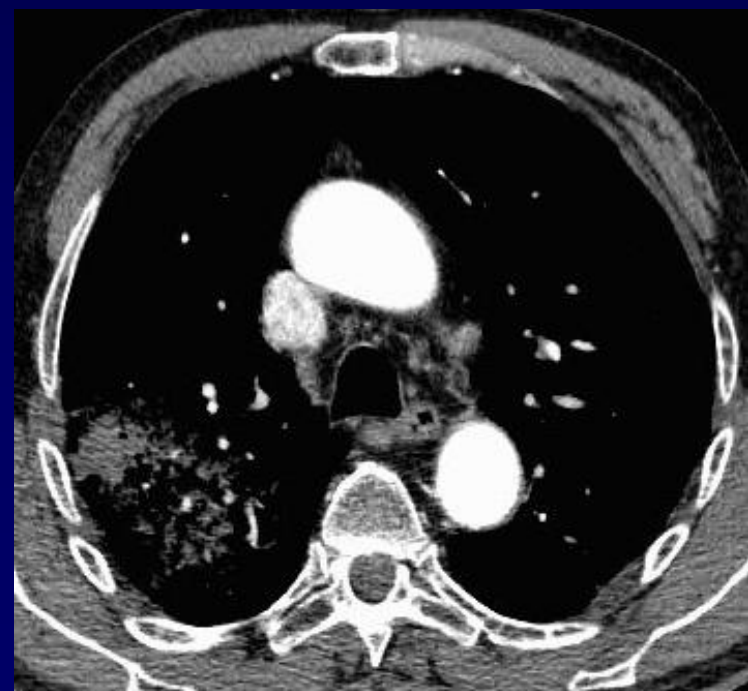

Diagnostic ?



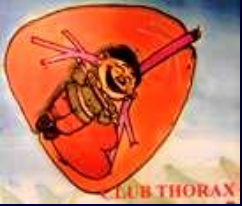

Endoscopie avec LBA et Biopsies bronchiques

- LBA: Amas carcinomateux
- Biopsies: prolifération adénocarcinomateuse faite de bordures épithéliales qui colonisent les parois alvéolaires.
- Immunohistochimie: TTF1 ++++



ADK à composante bronchiolo- alvéolaire