

A Khalil – MF Carette

H, 24 ans

Douleurs de la marge anale

Dyspnée



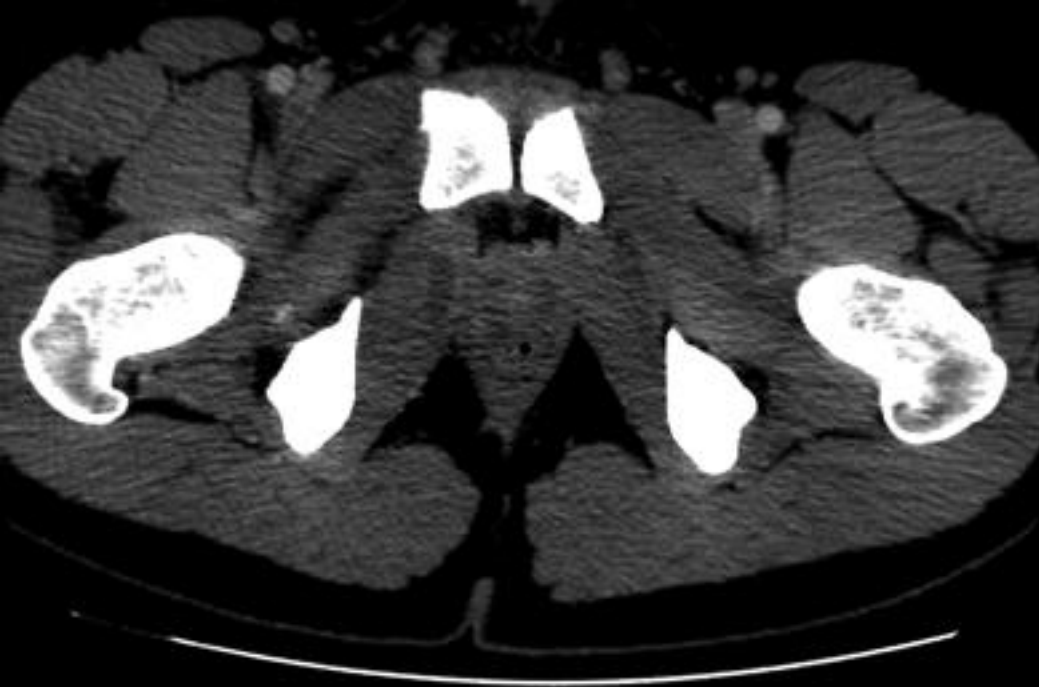

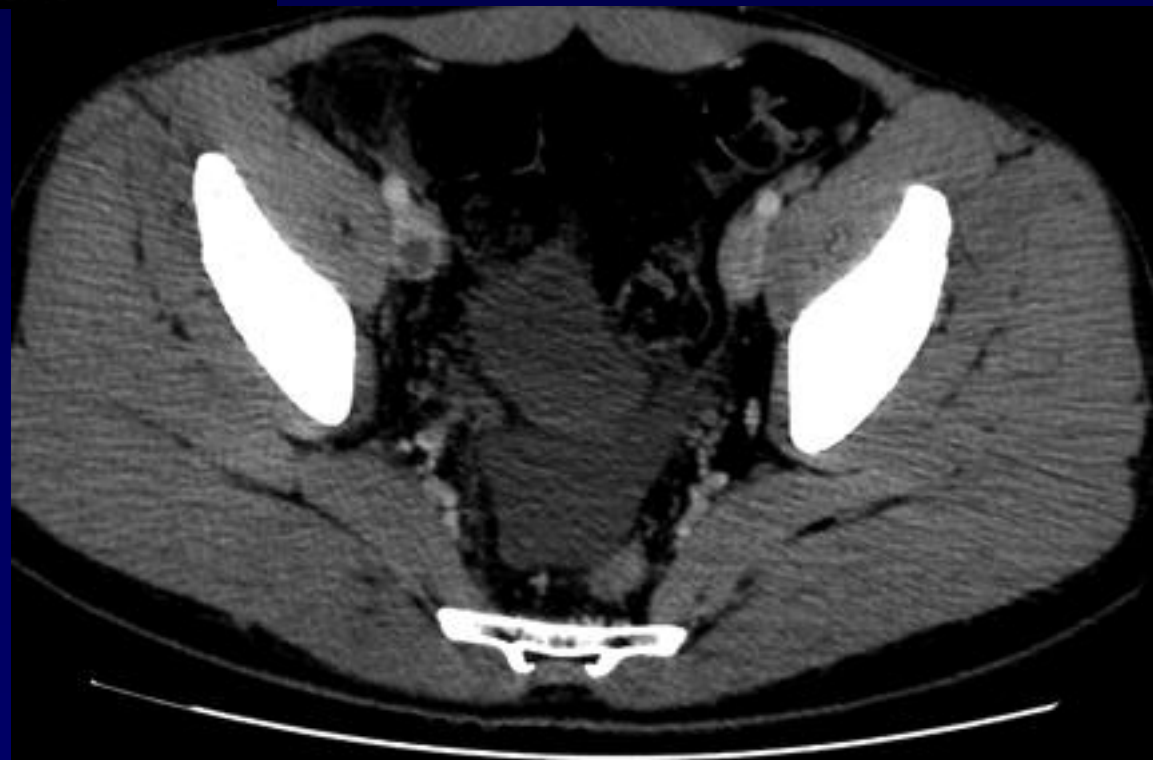

D ASSIS LIT



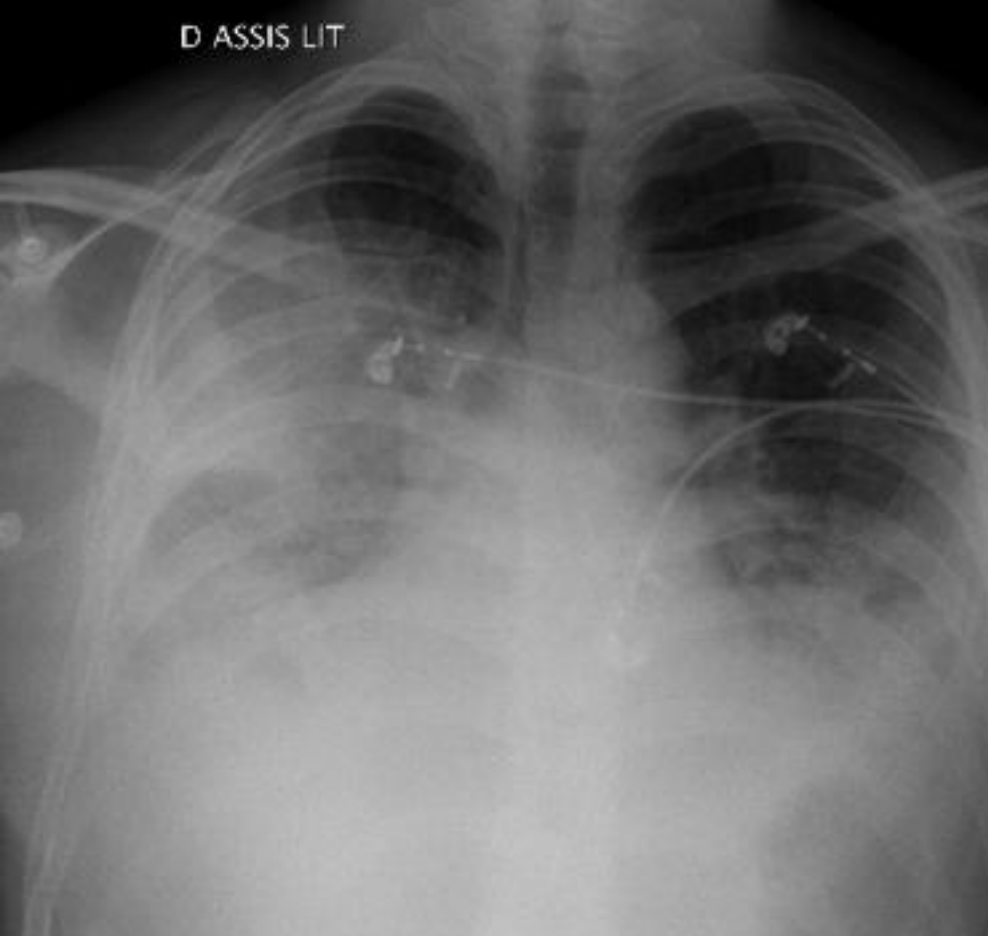

1^{er} Novembre 2011



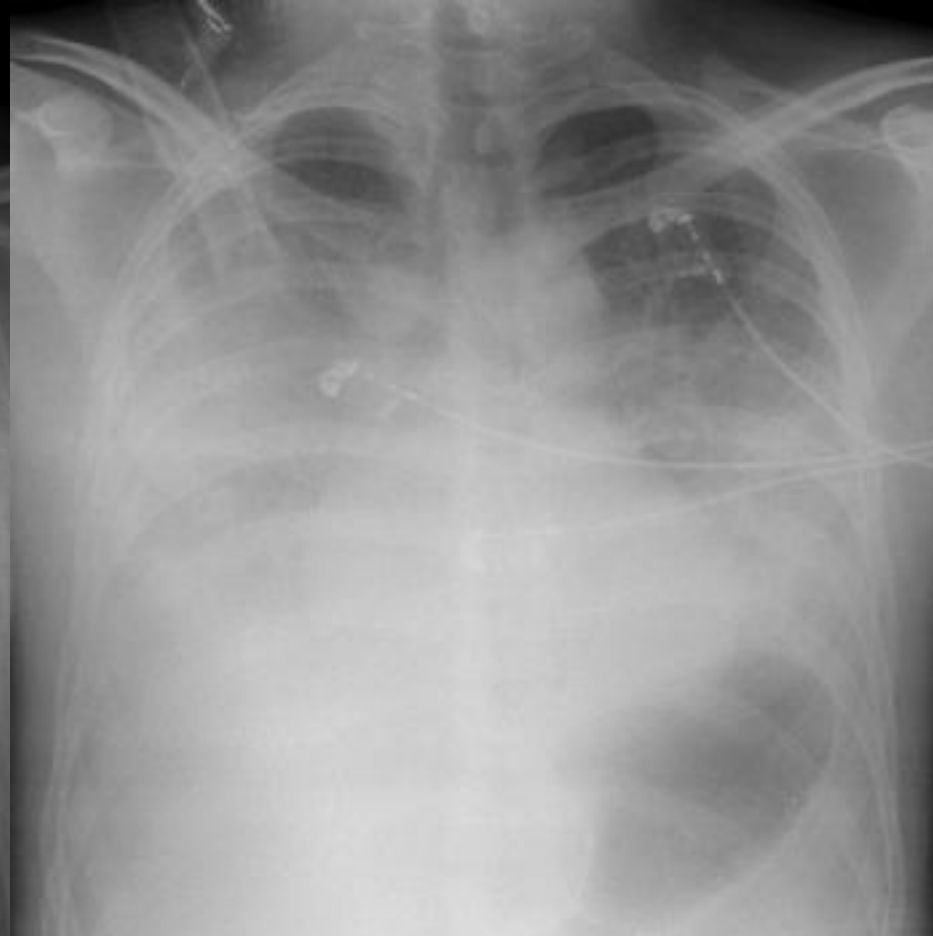

2^{ème} Novembre 2011



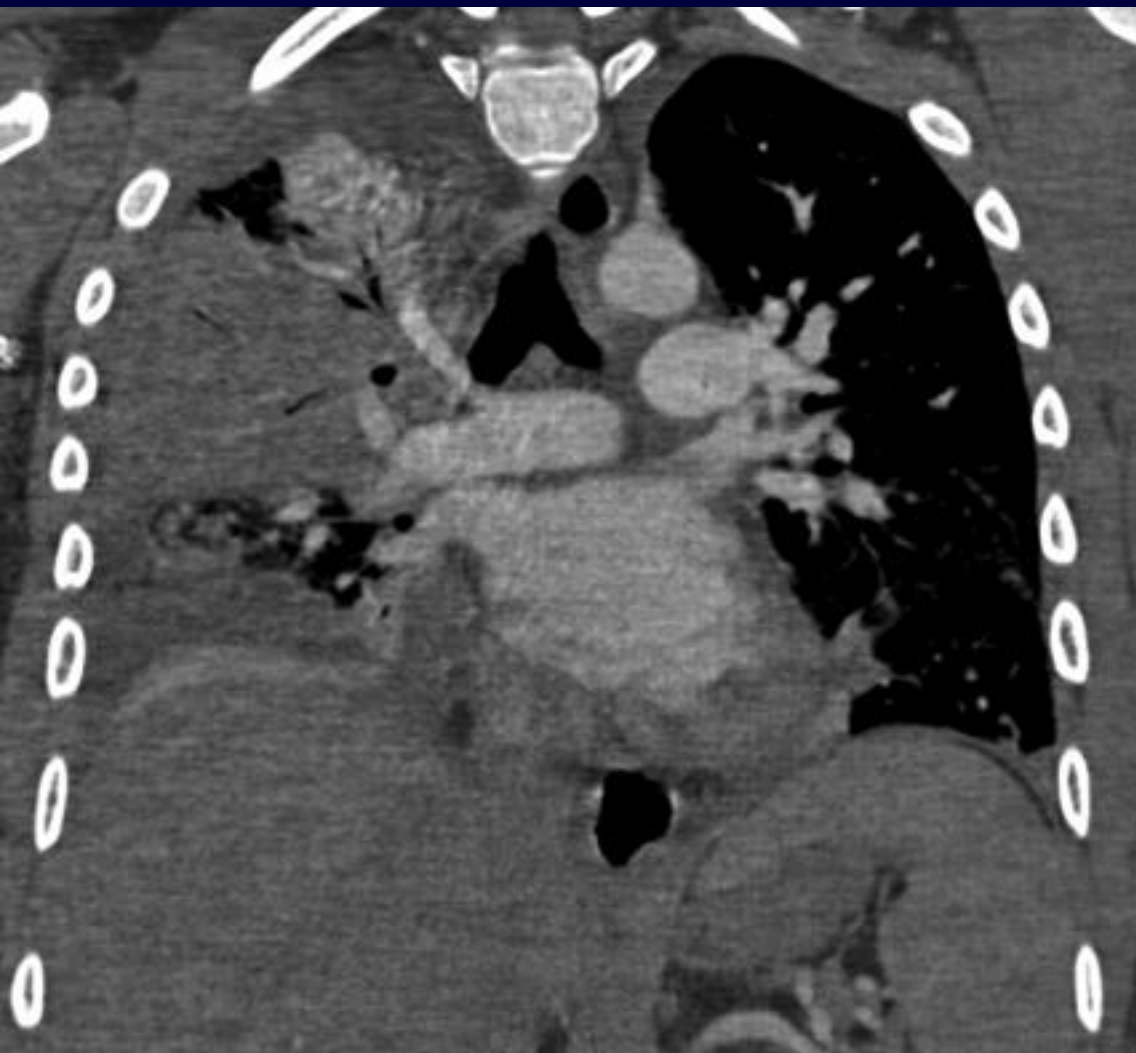

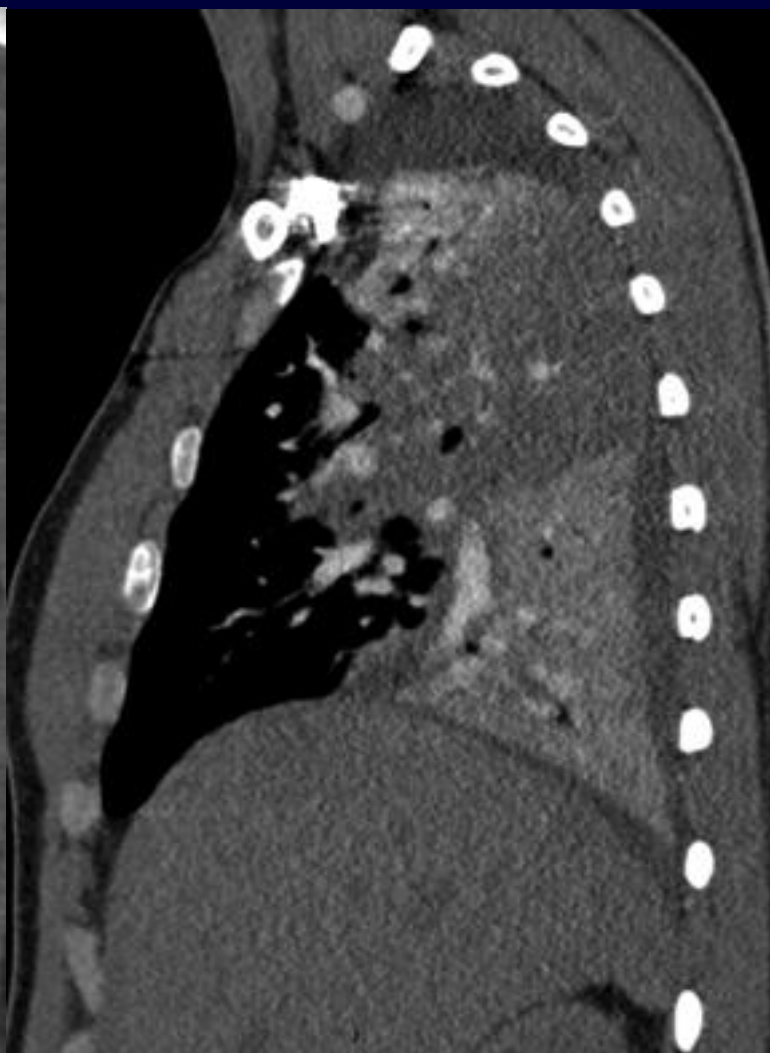

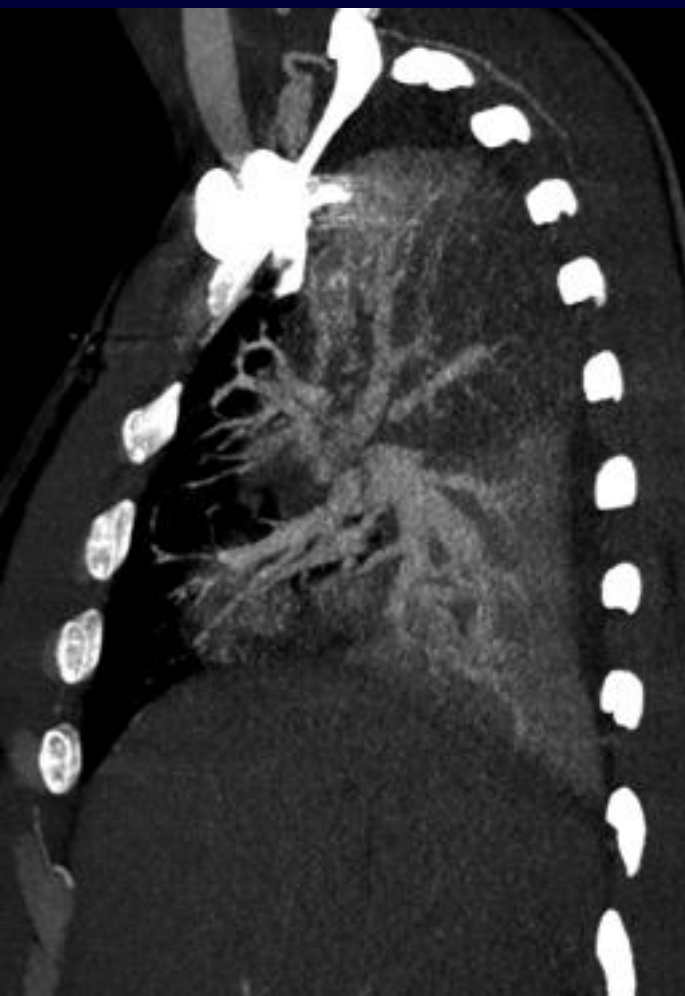

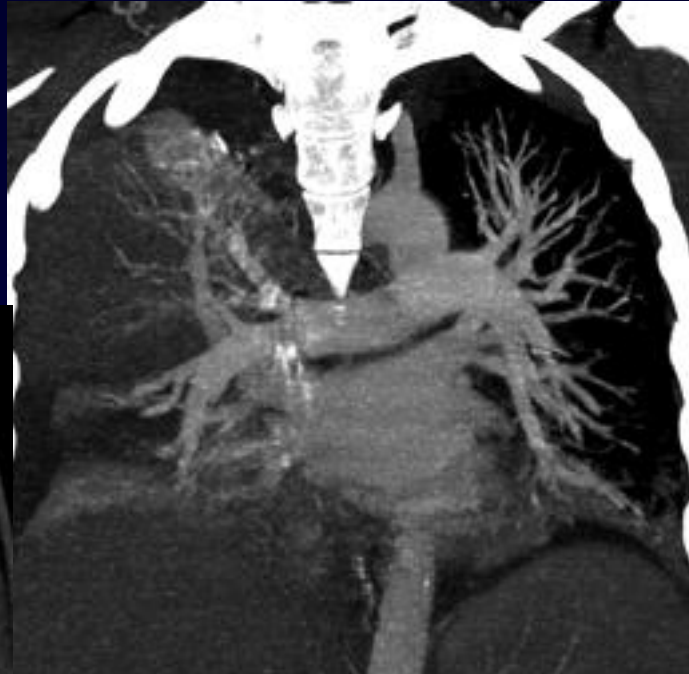

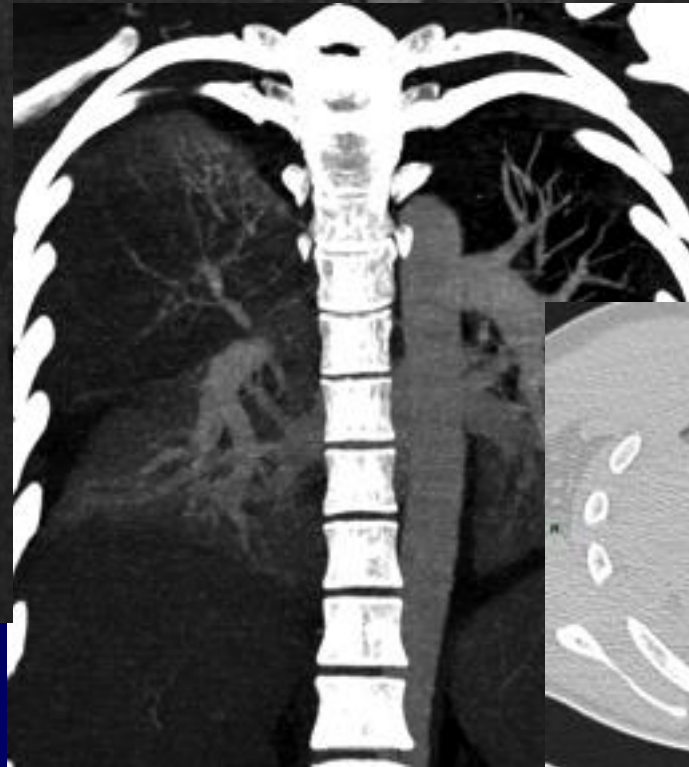

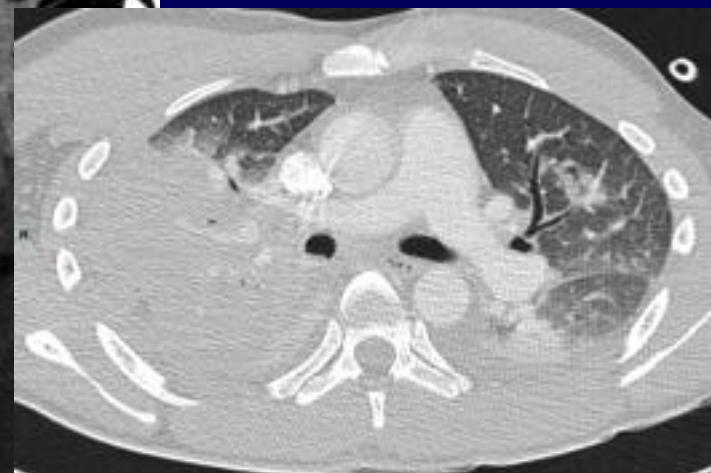

Diagnostic ?



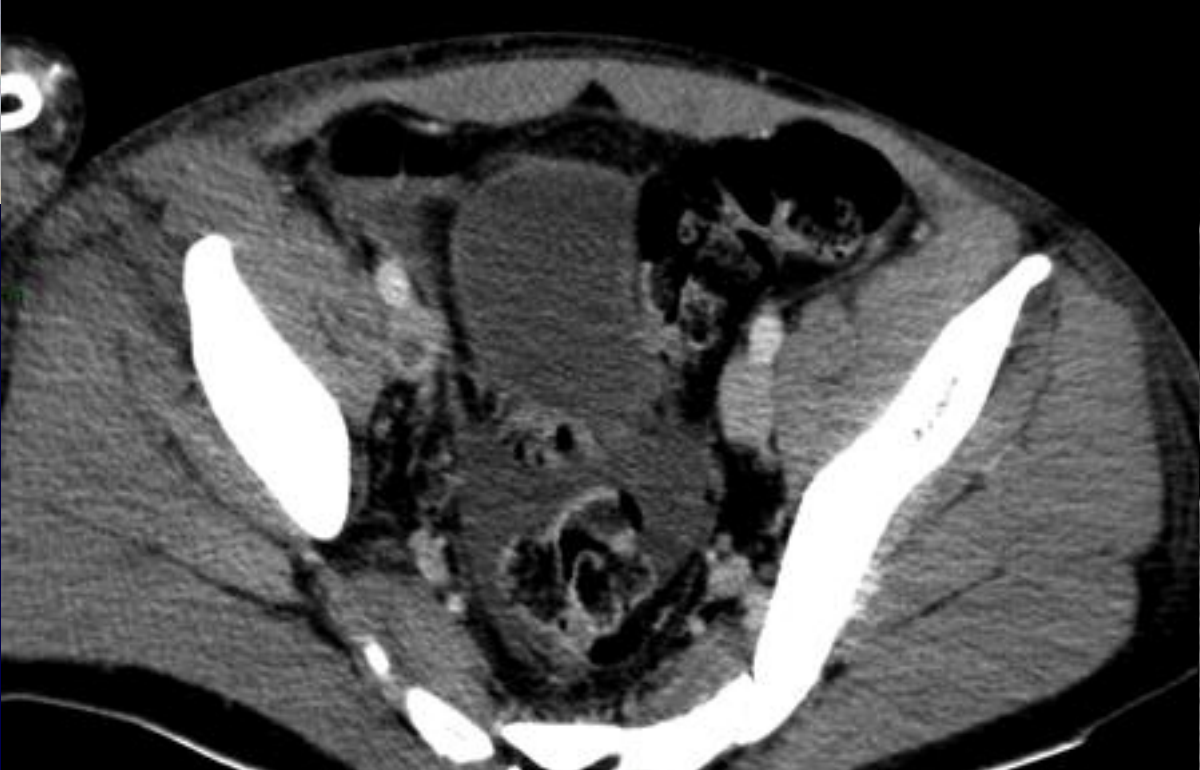

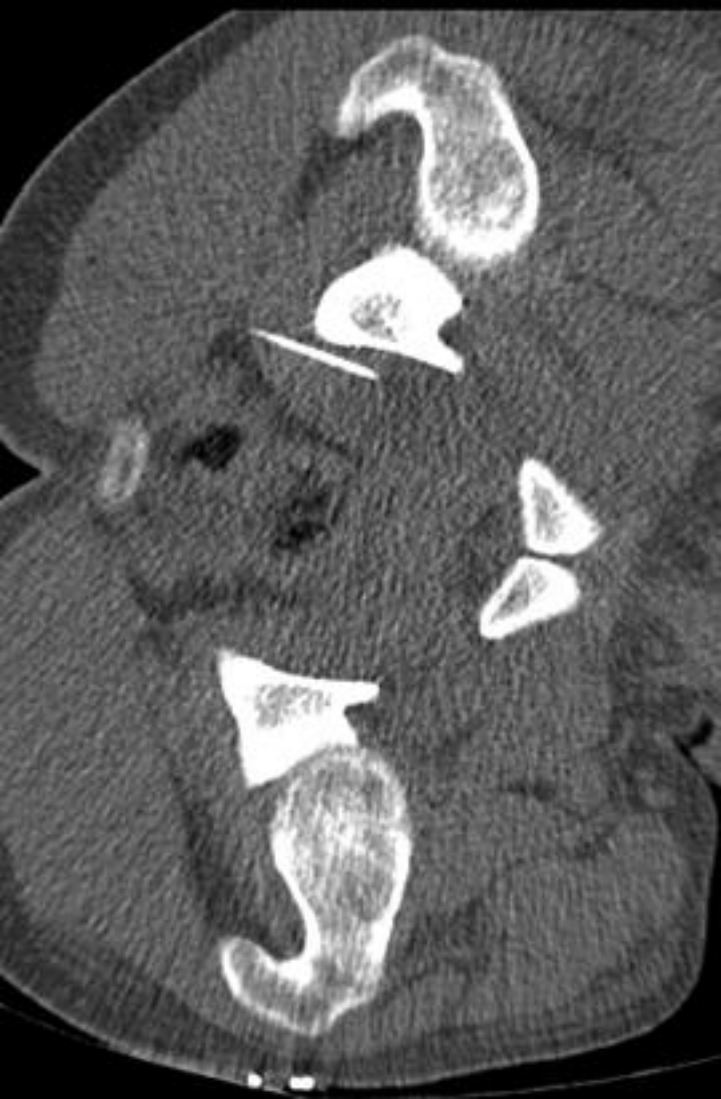

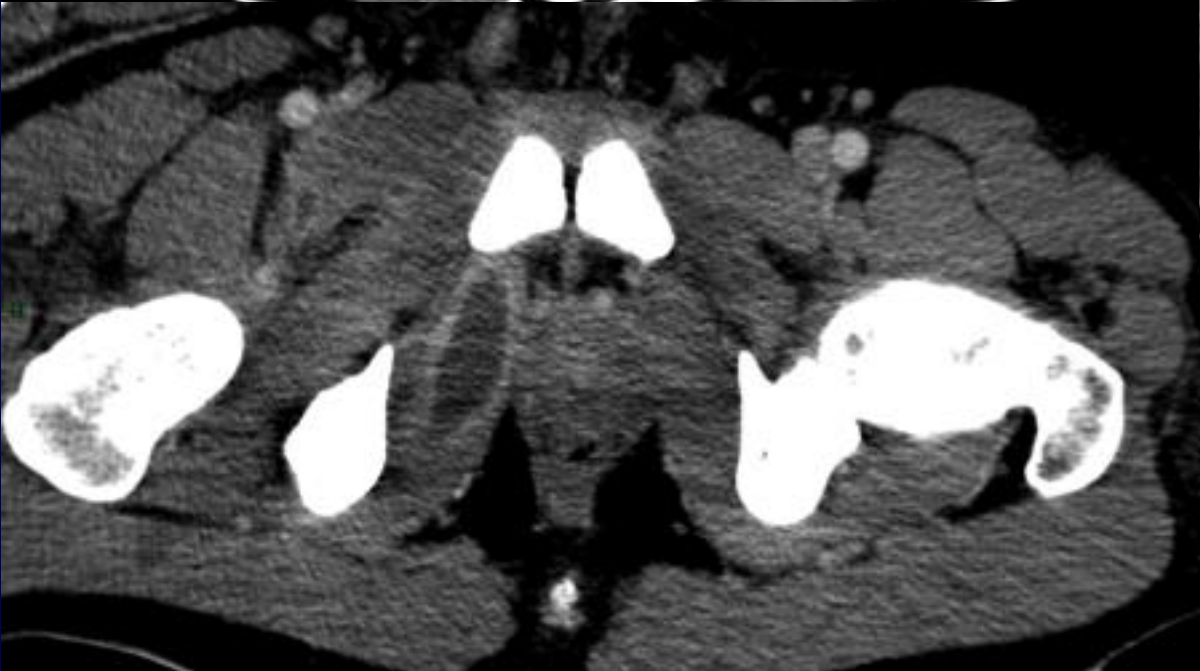

Liquide purulent avec du
staphylocoque doré



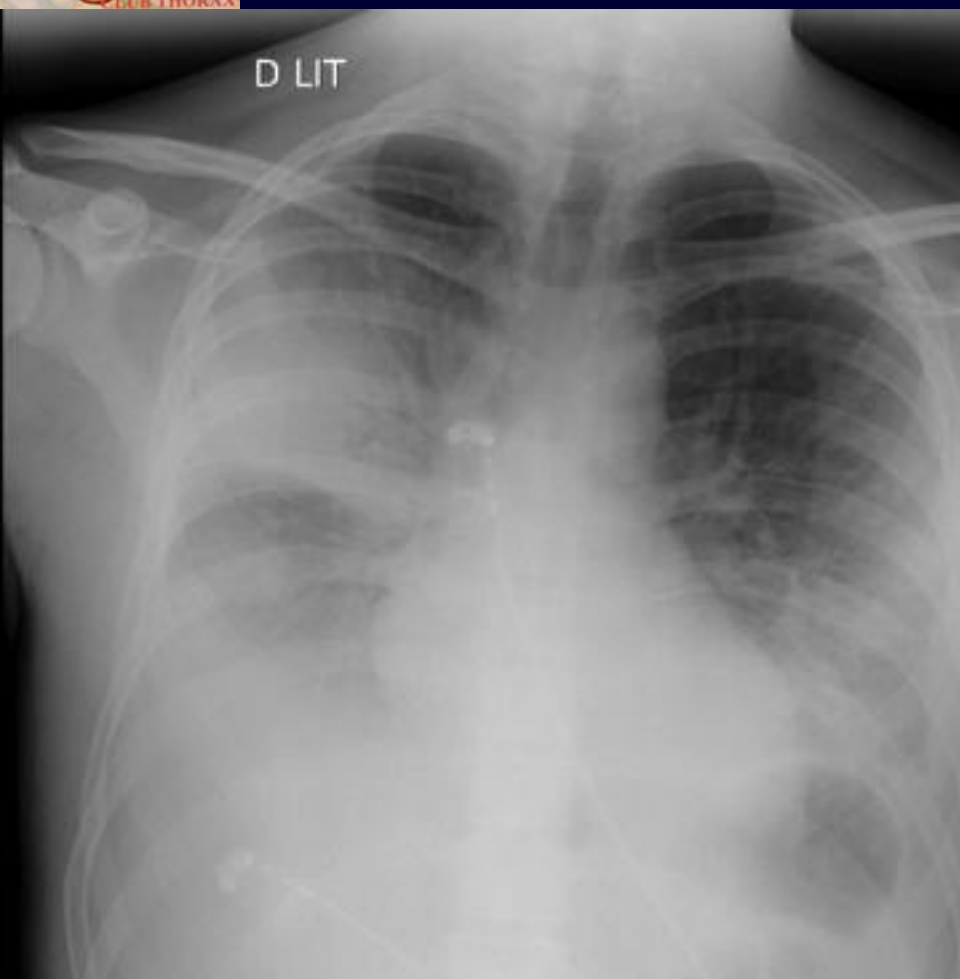

3 Novembre 2011



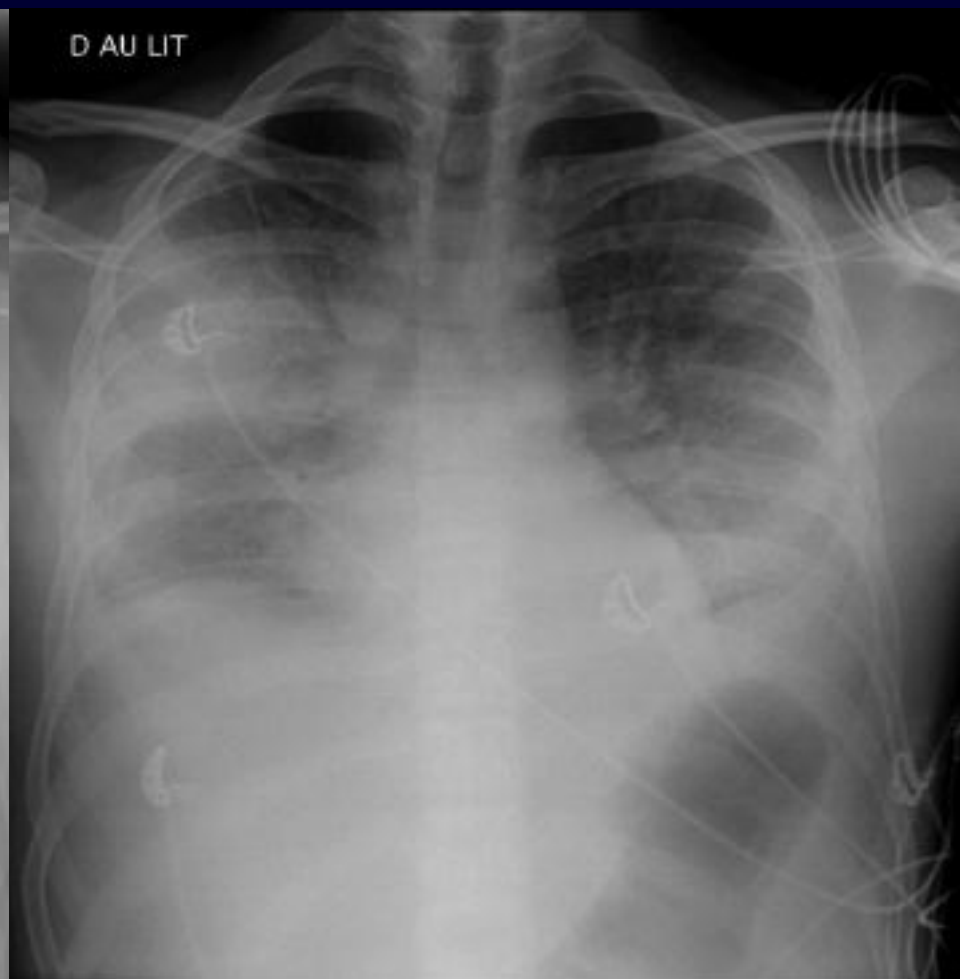

5 Novembre 2011



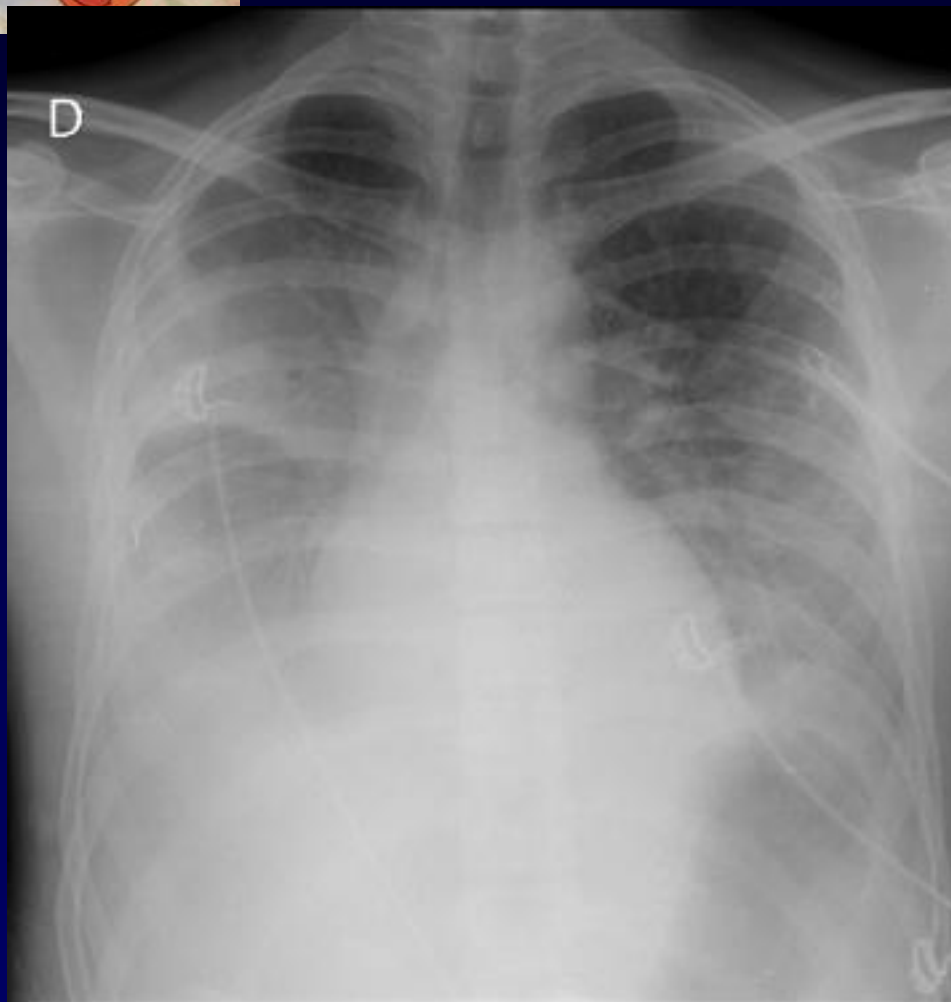

7 Novembre 2011

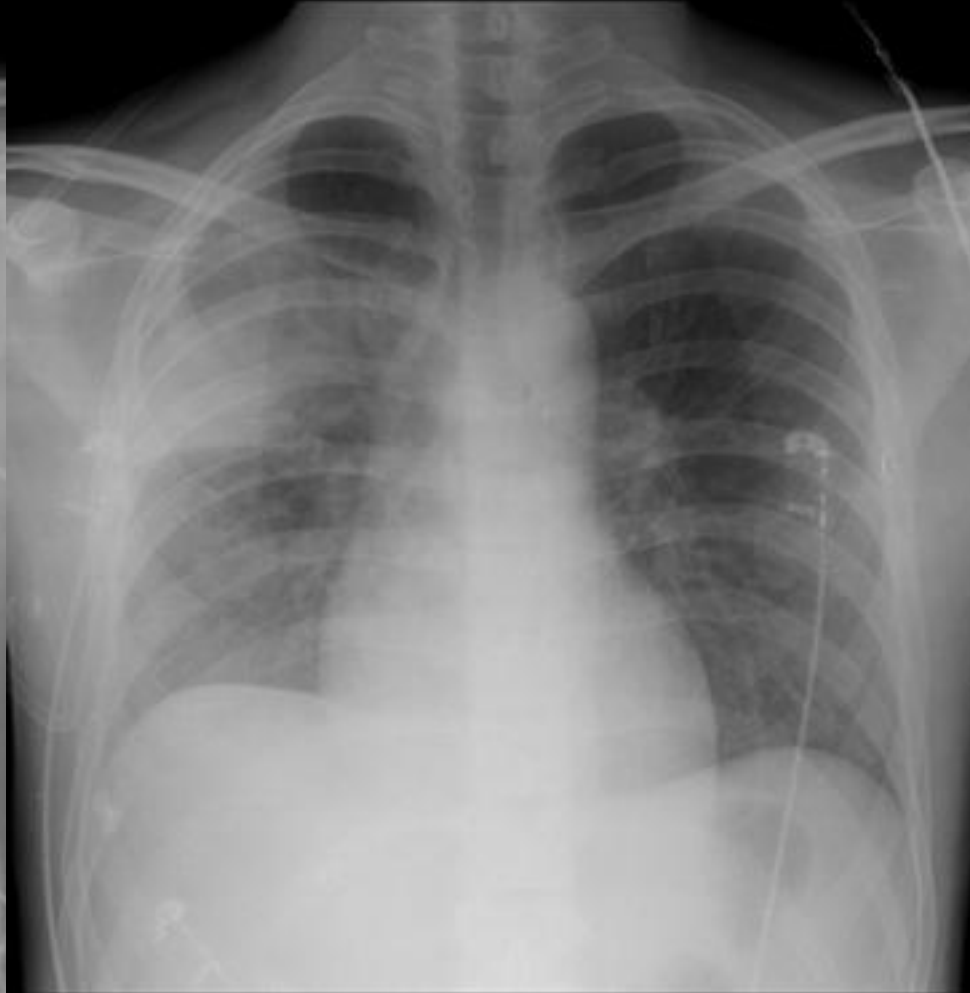

9 Novembre 2011

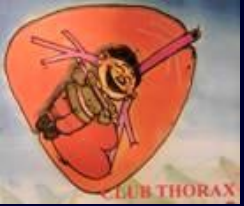

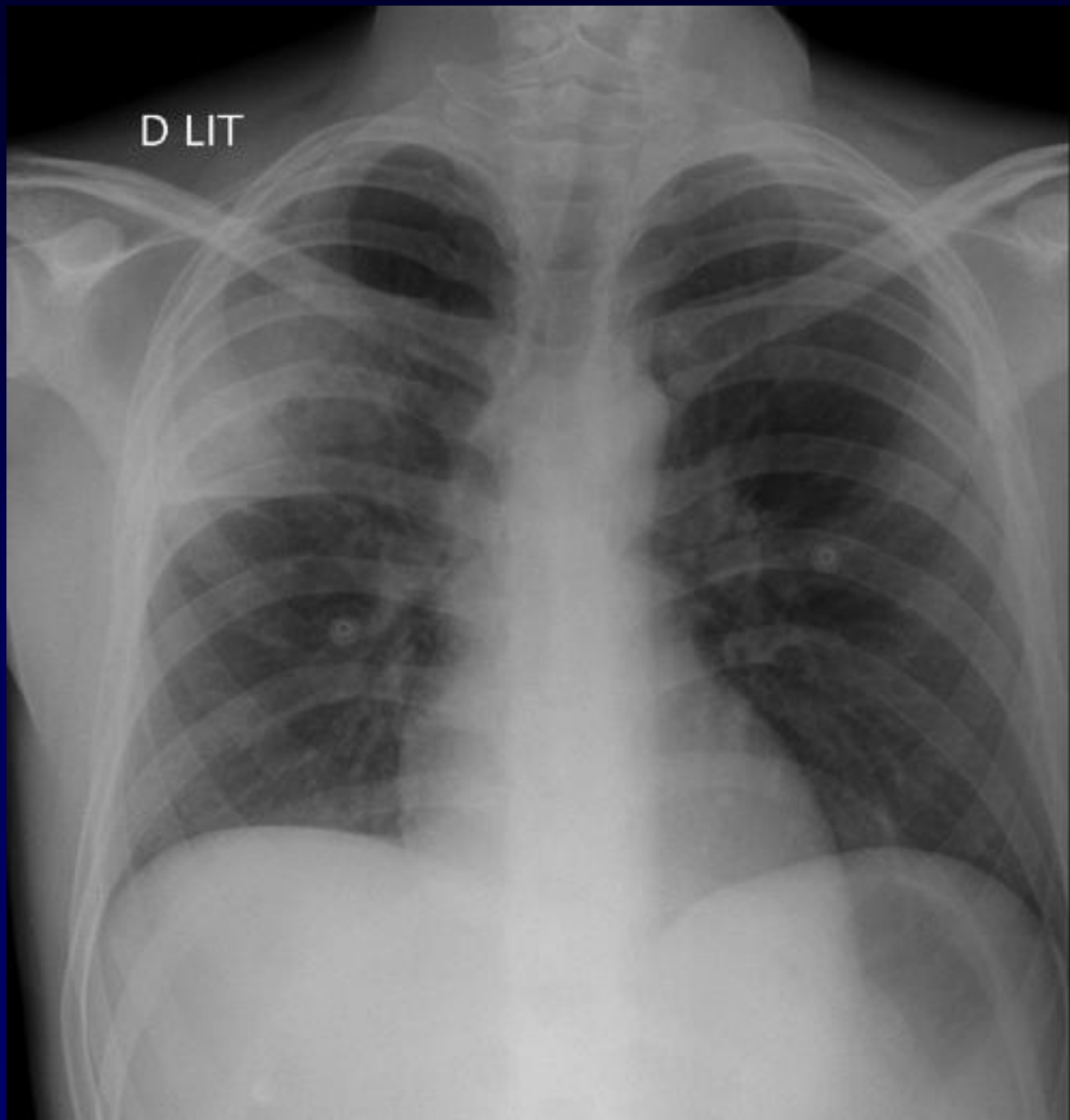

11 Novembre 2011

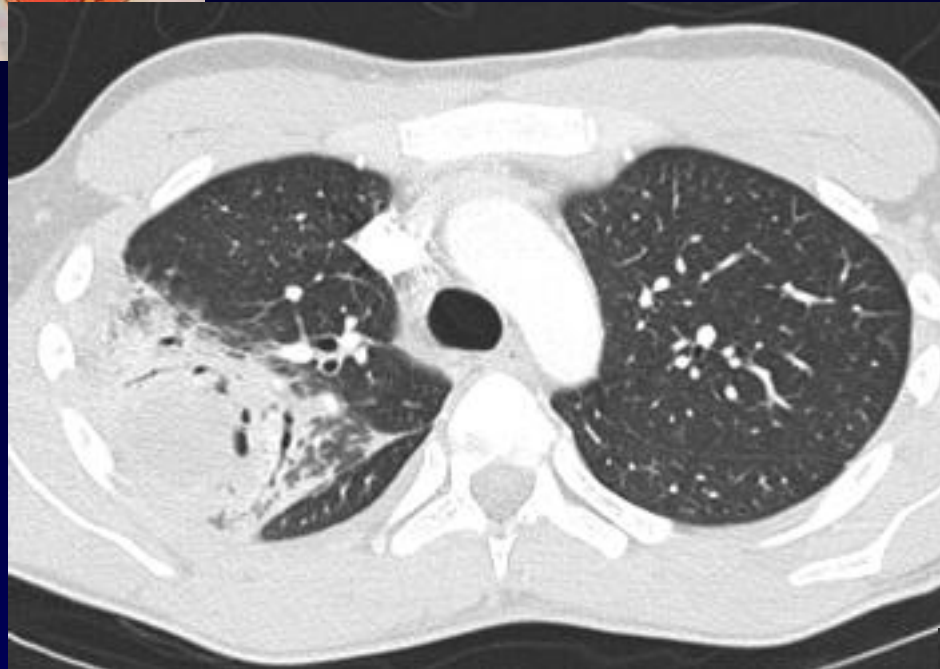

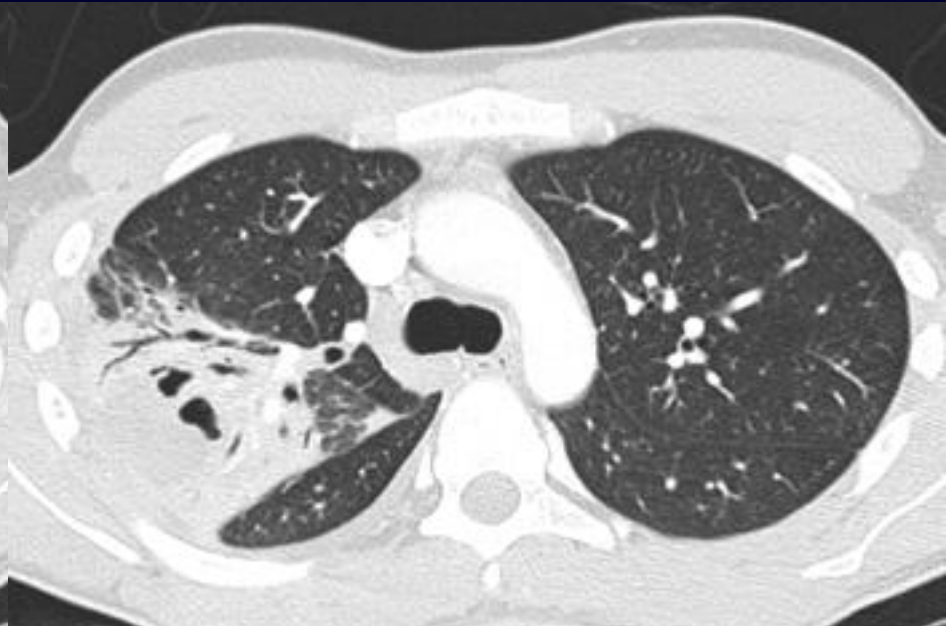

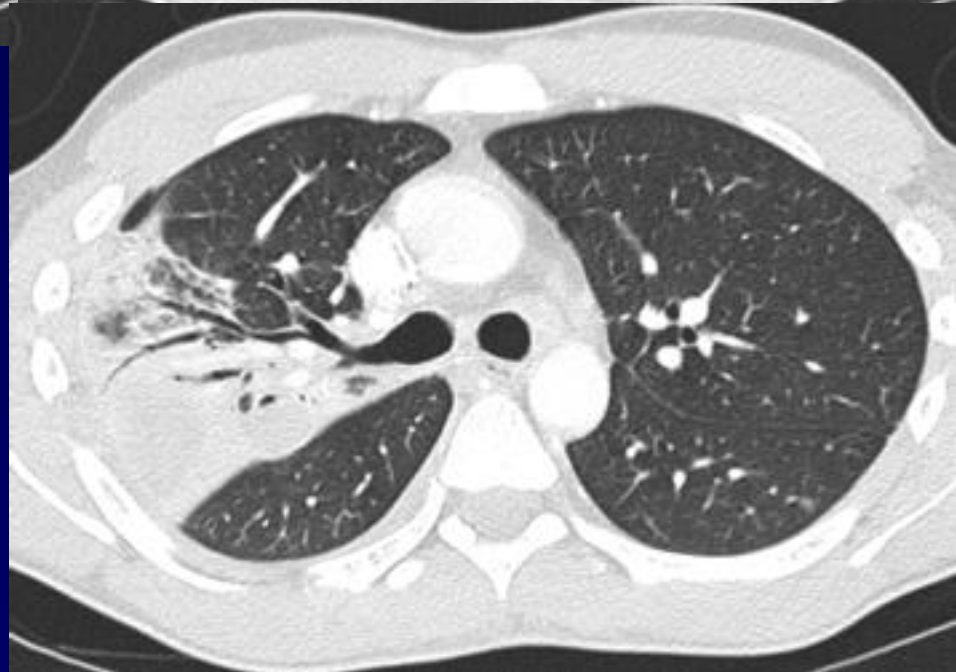

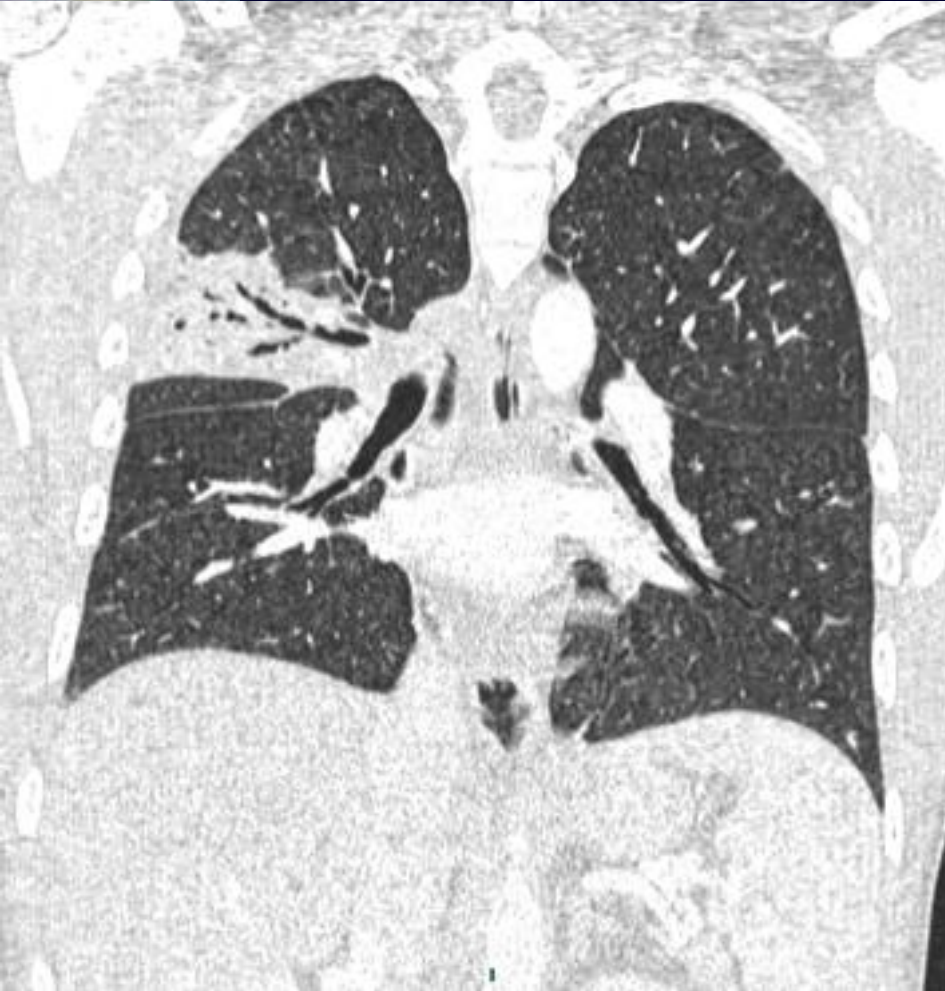

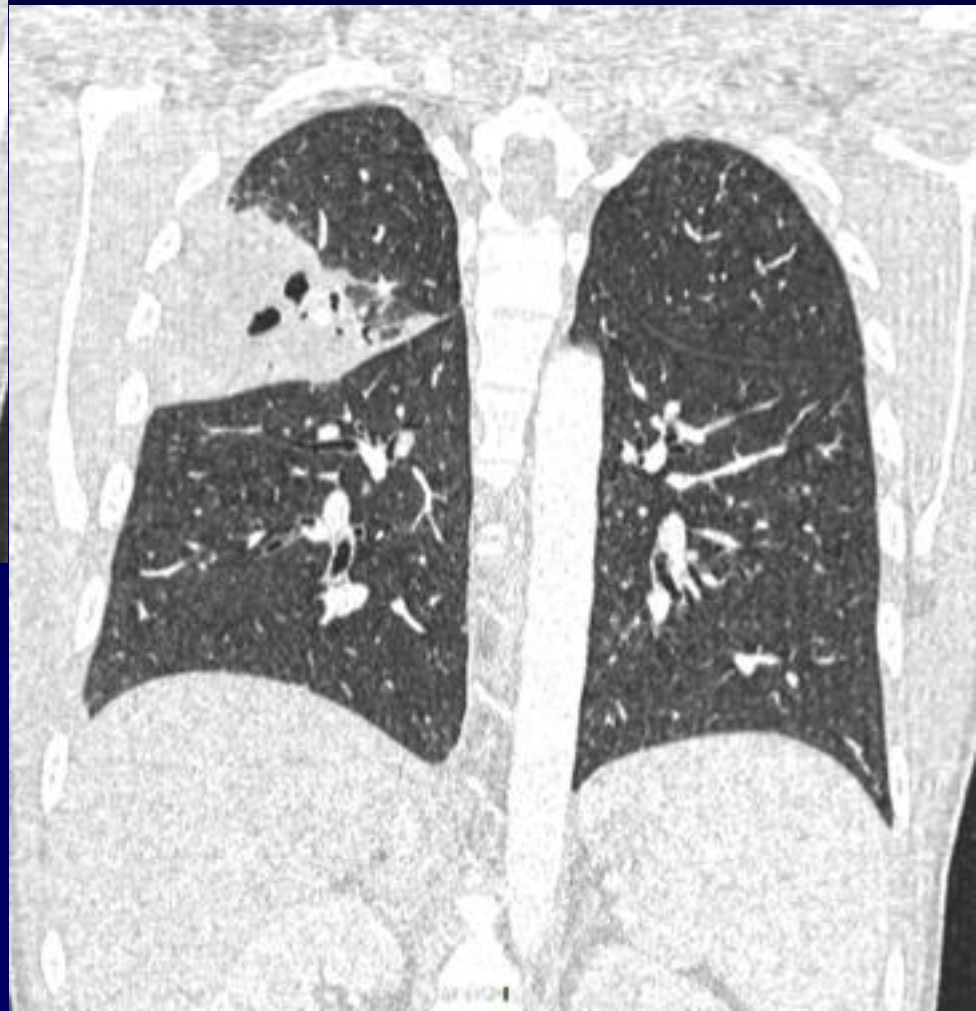

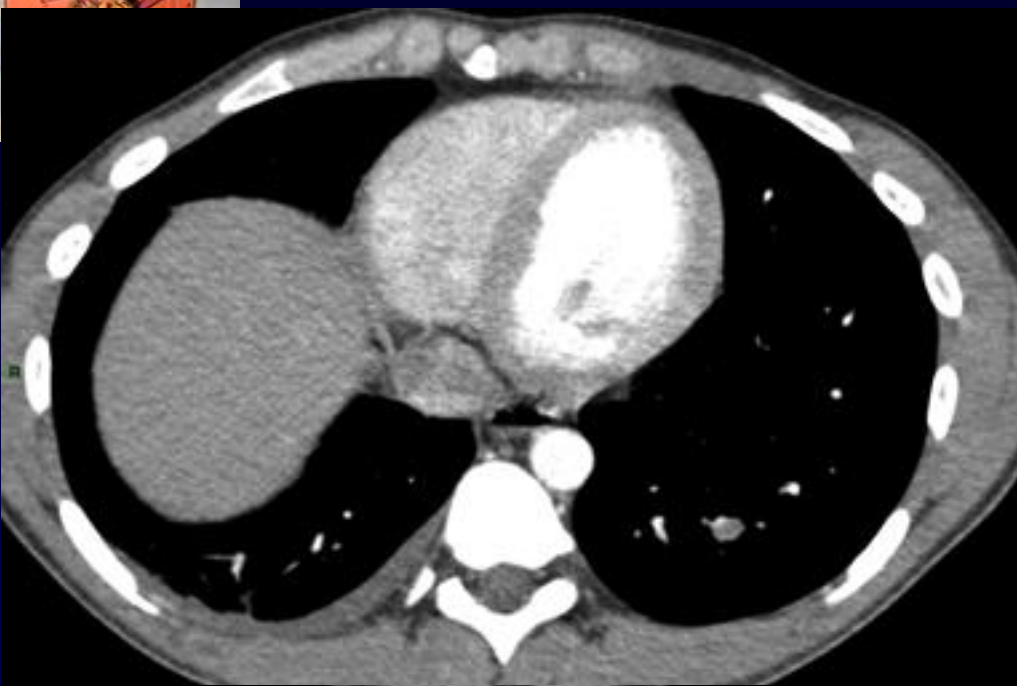

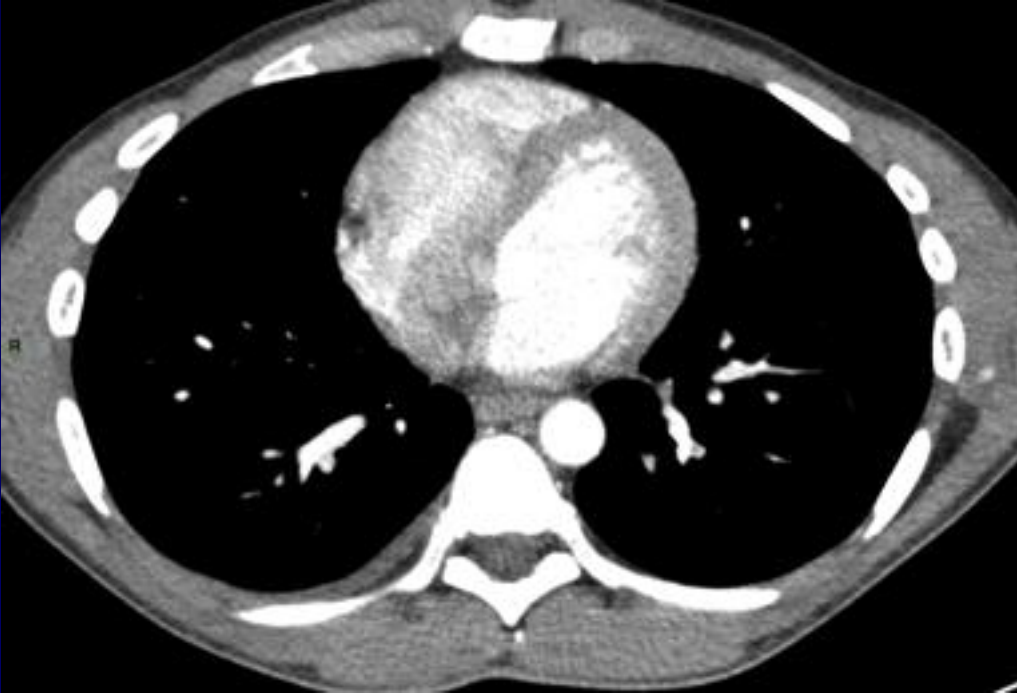

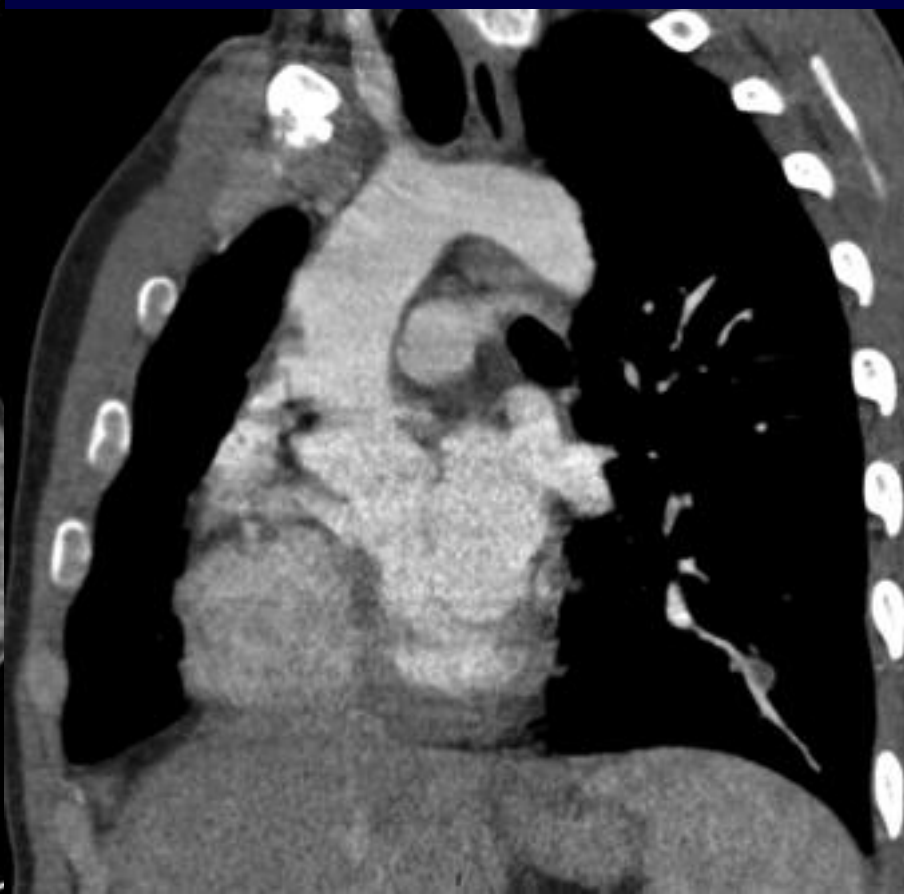

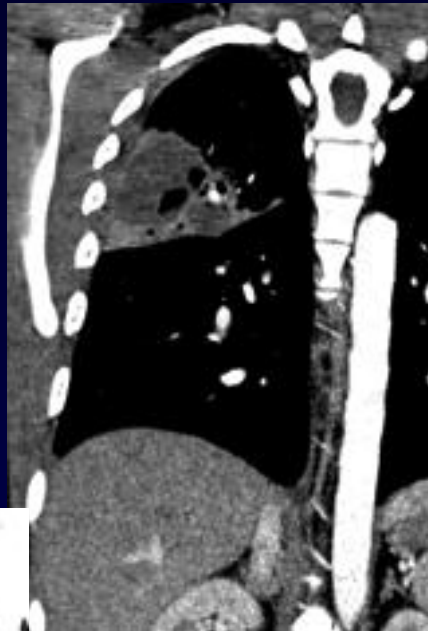

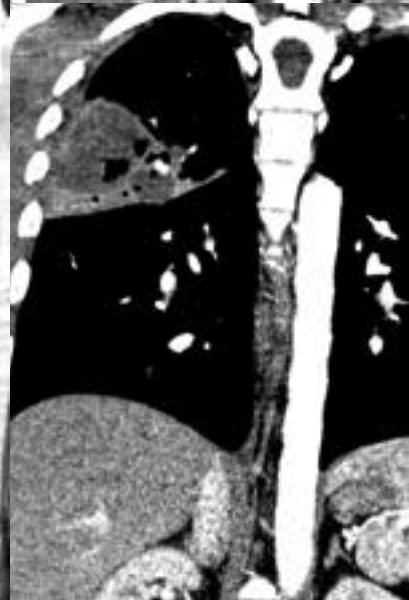

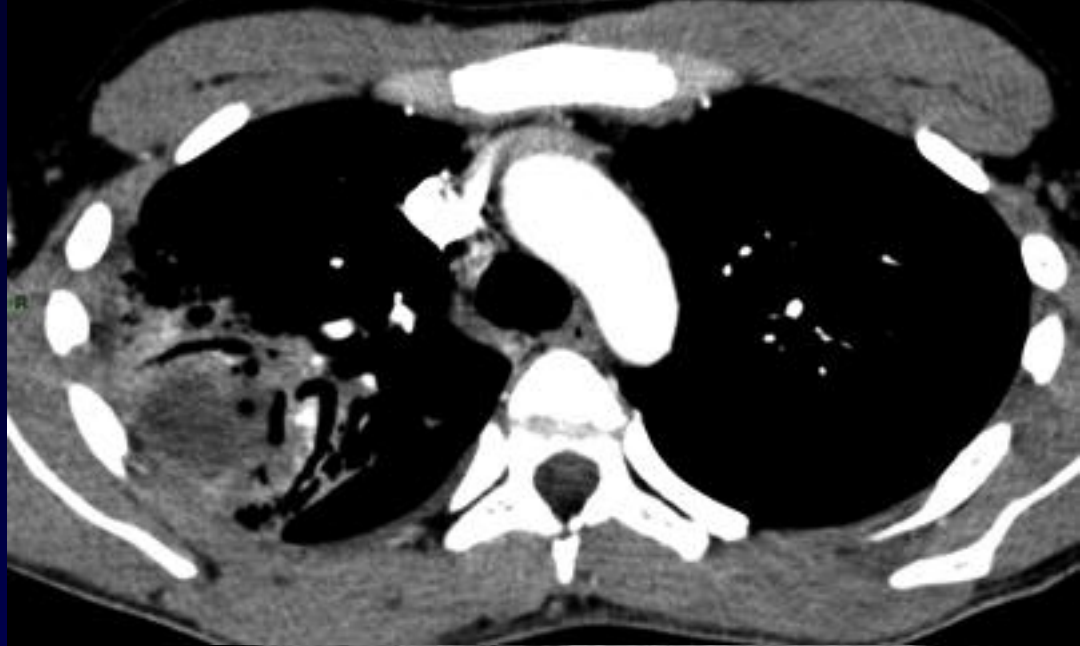

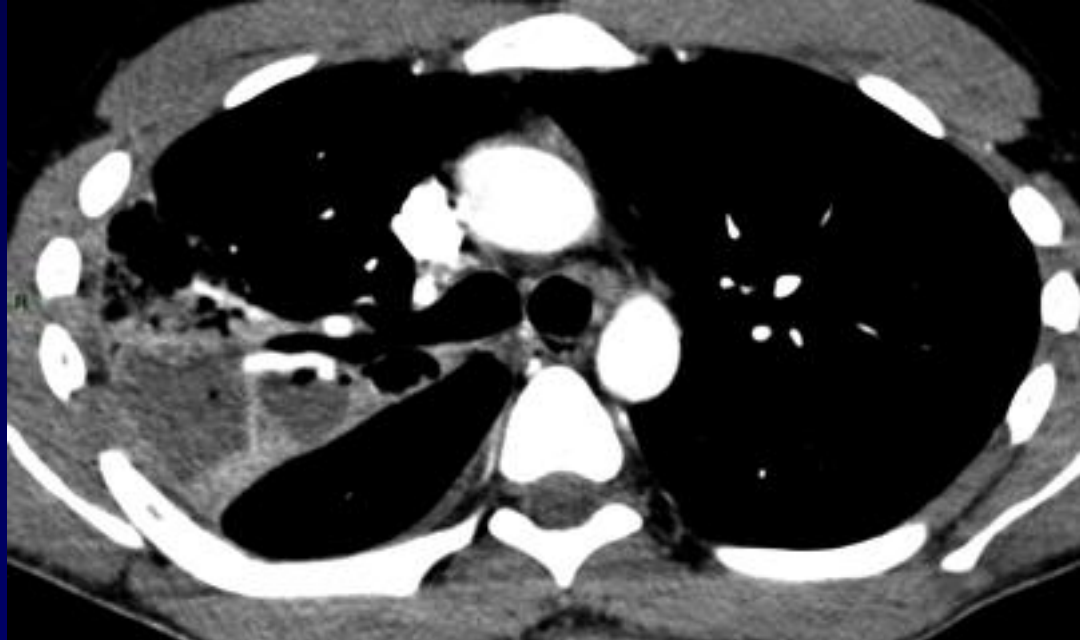

11 Novembre 2011



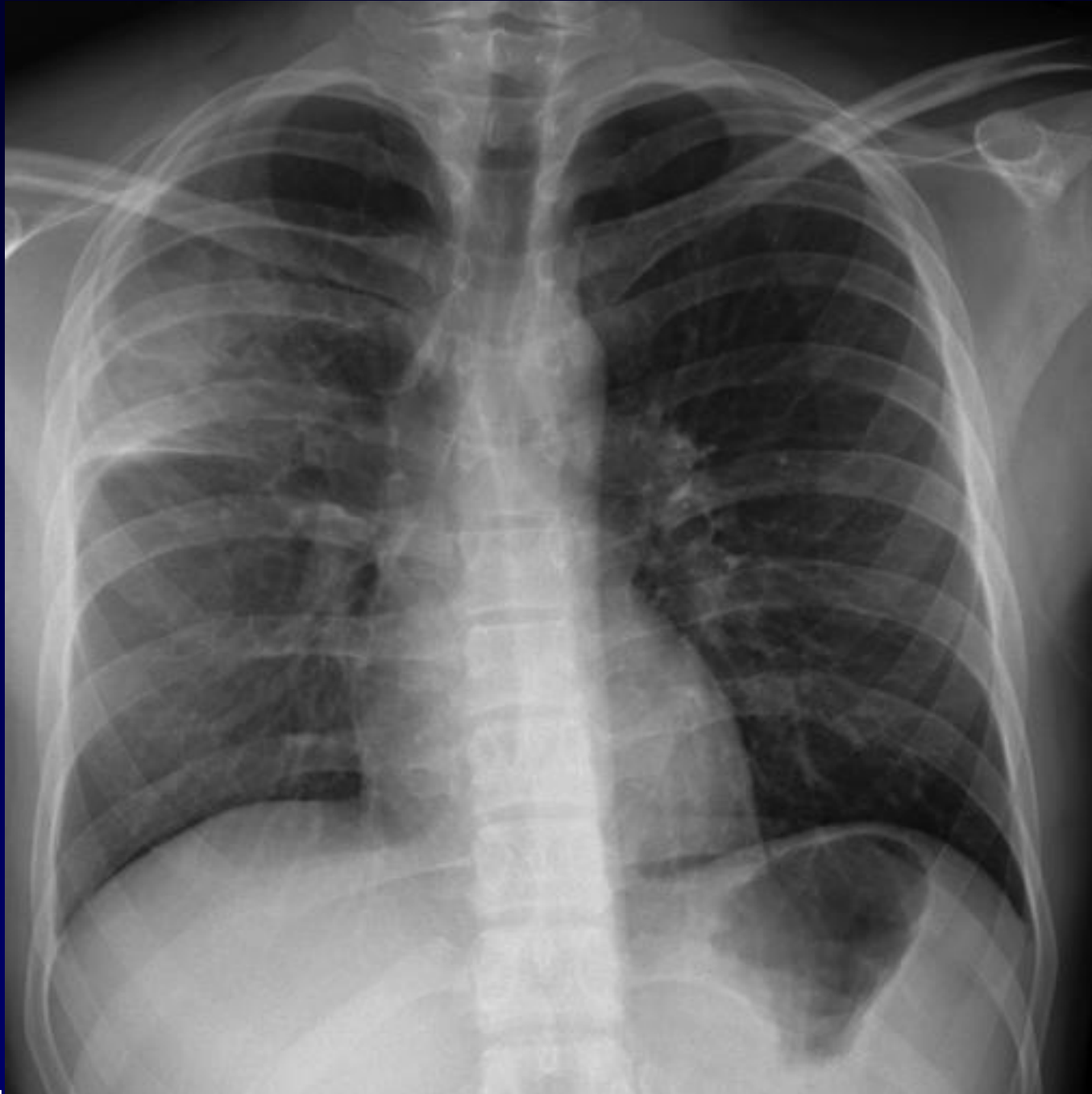

14 Novembre 2011



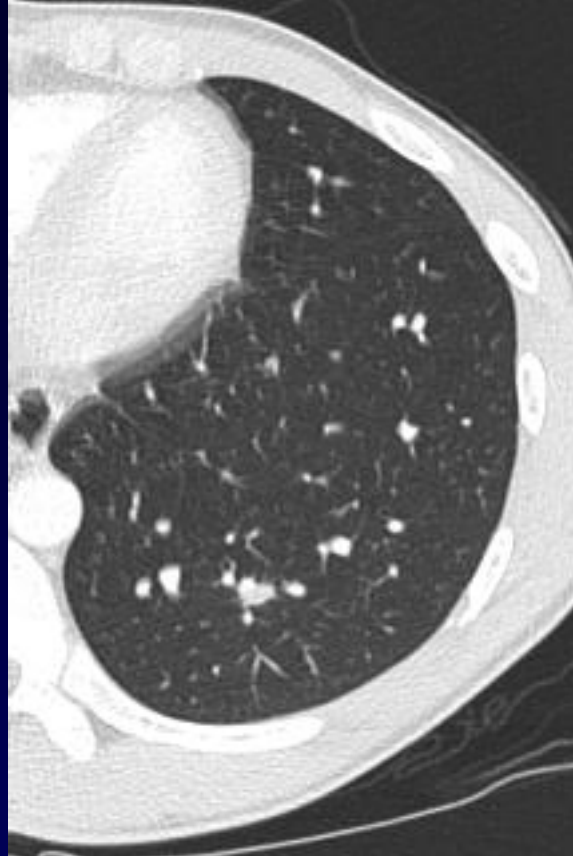

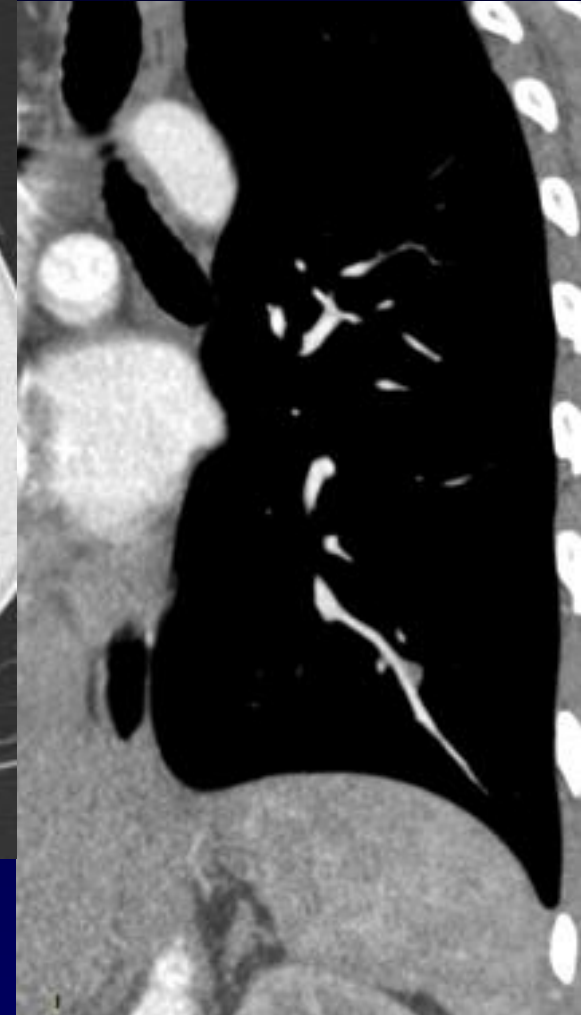

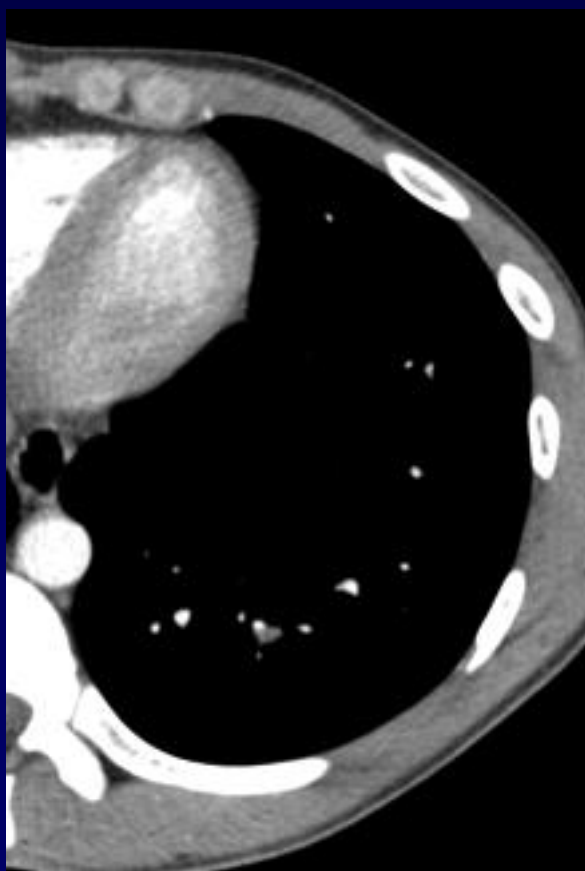

17 Novembre 2011



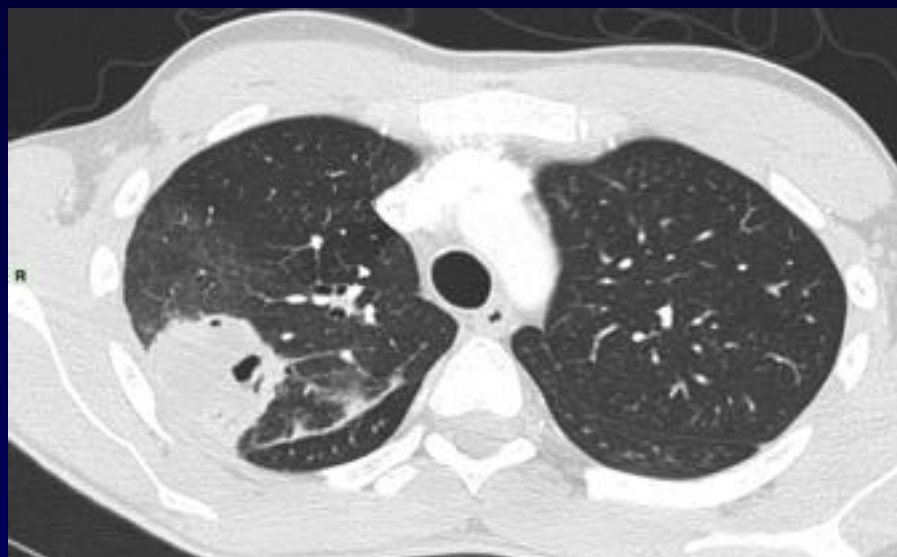

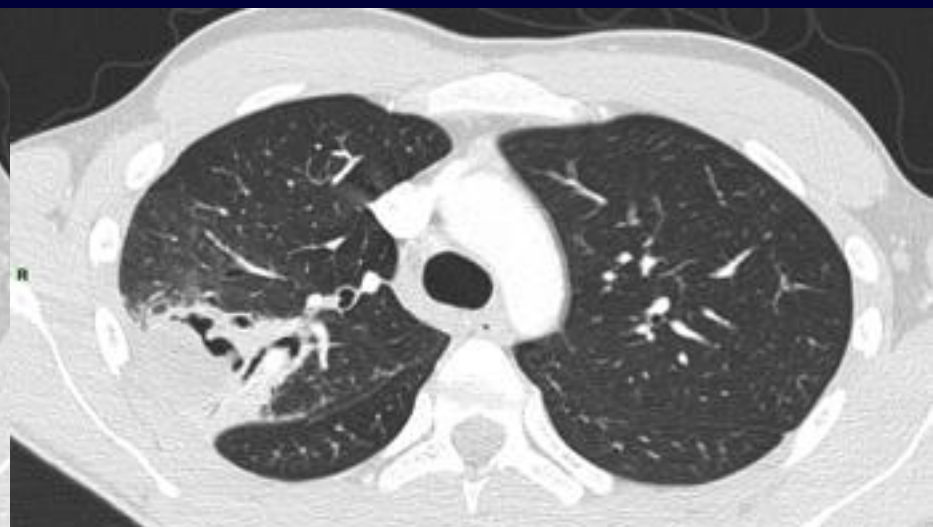

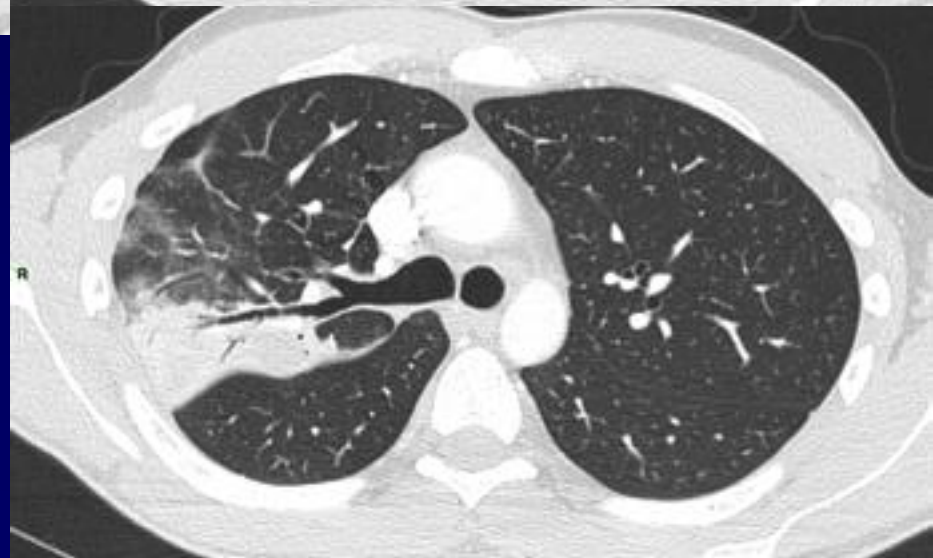

17 Novembre 2011



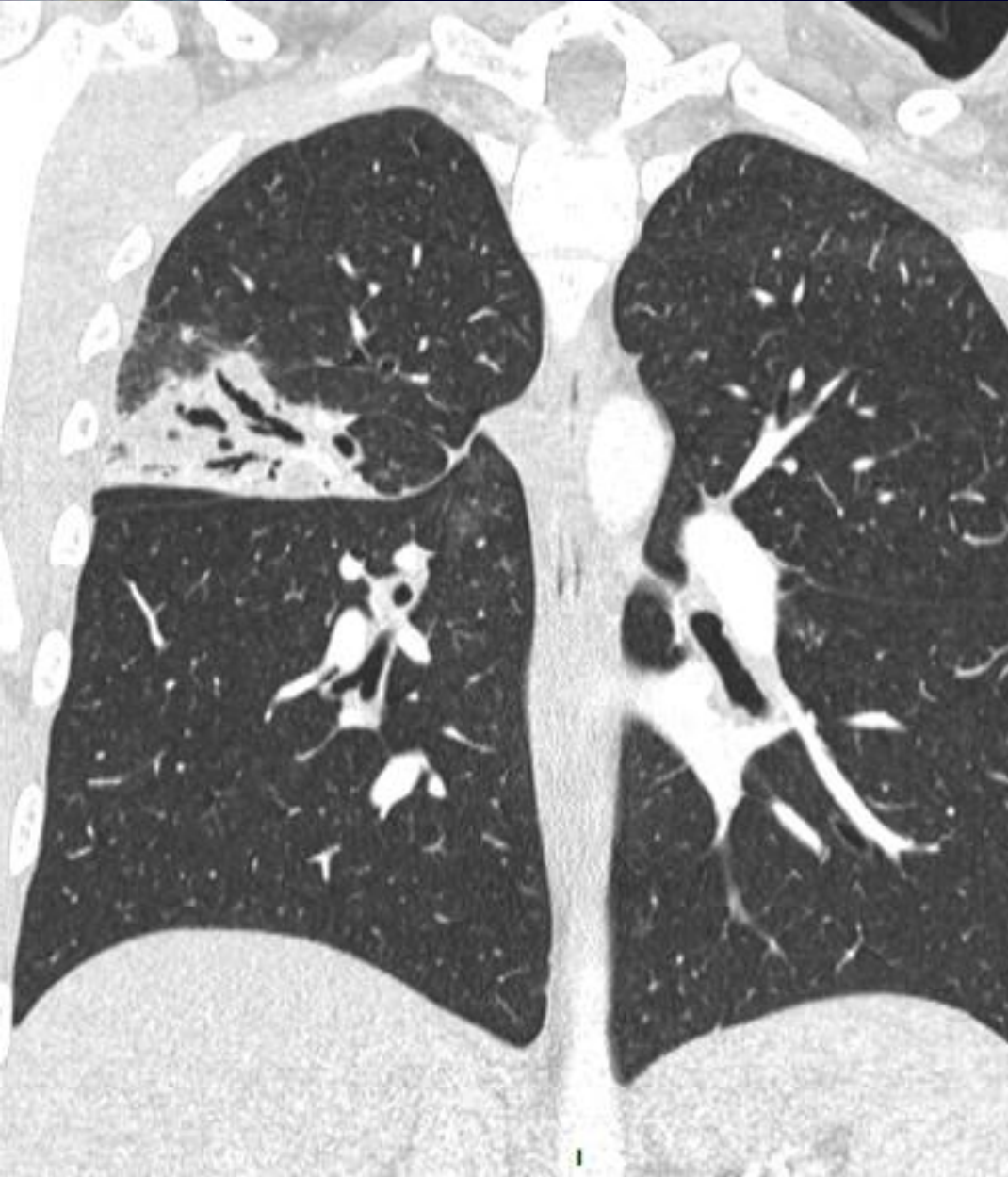

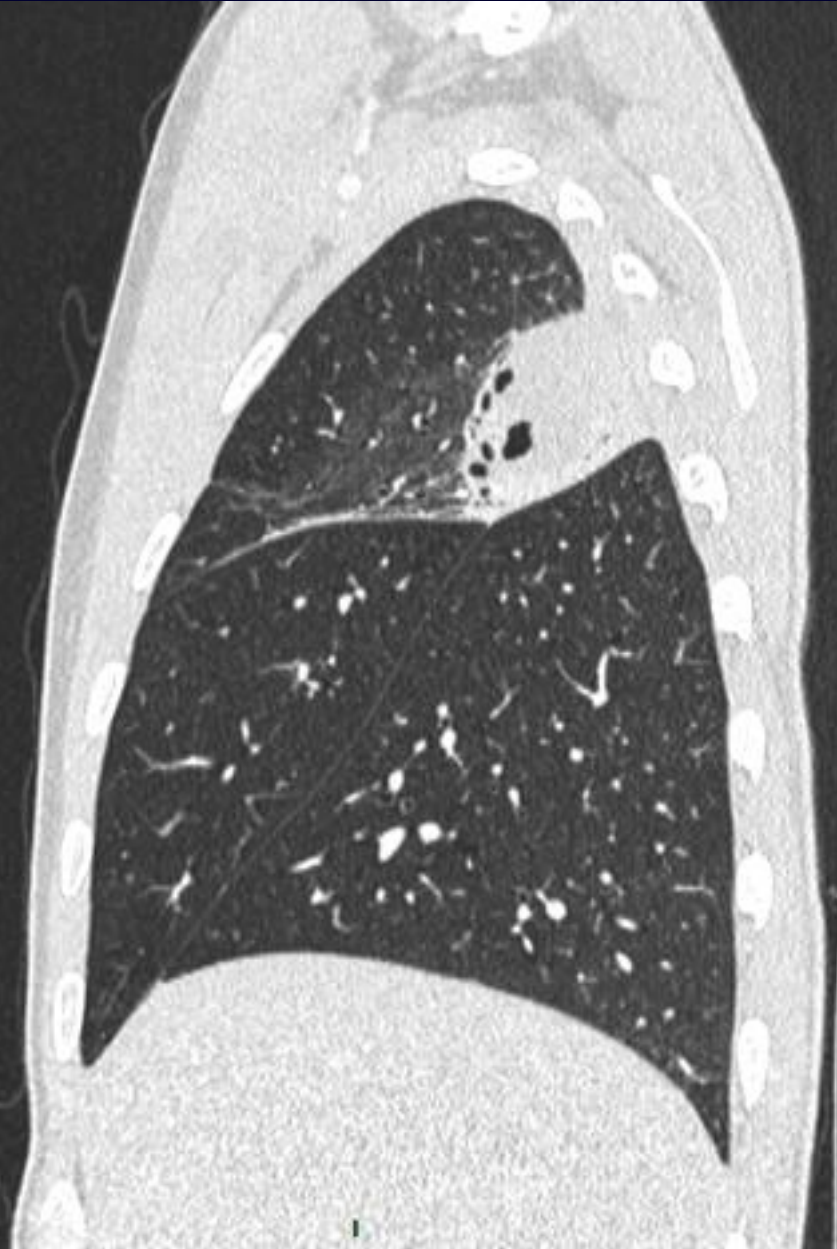

17 Novembre 2011



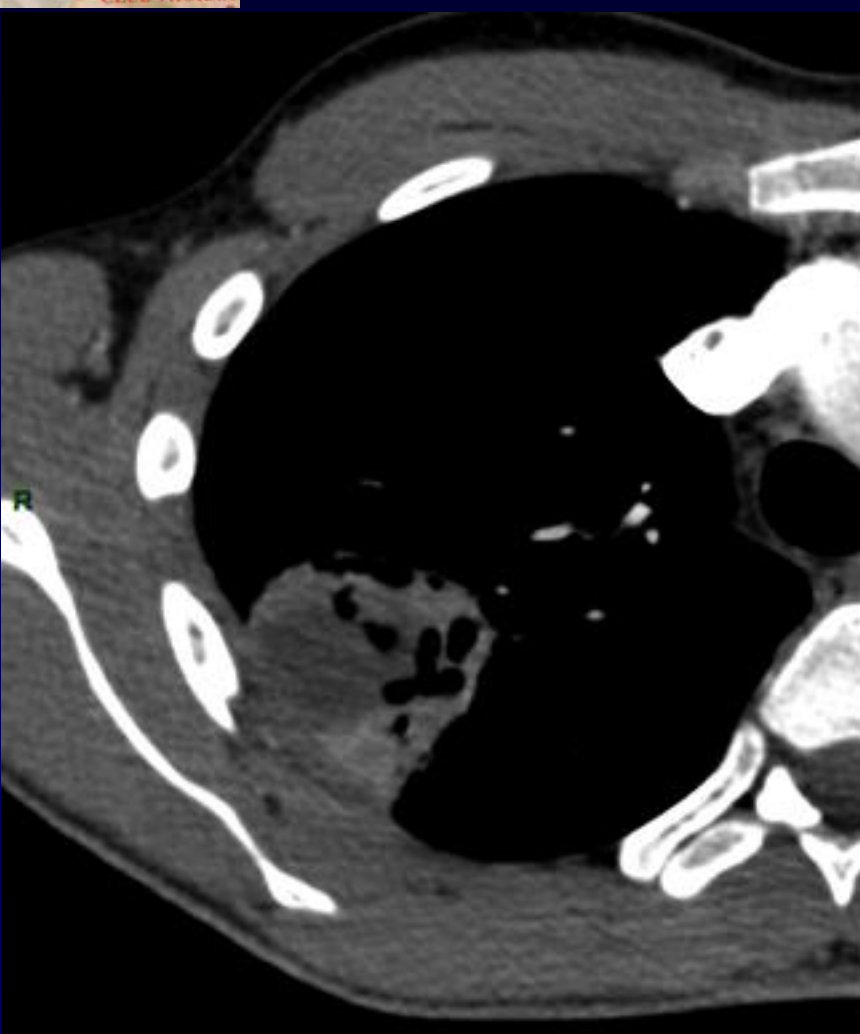

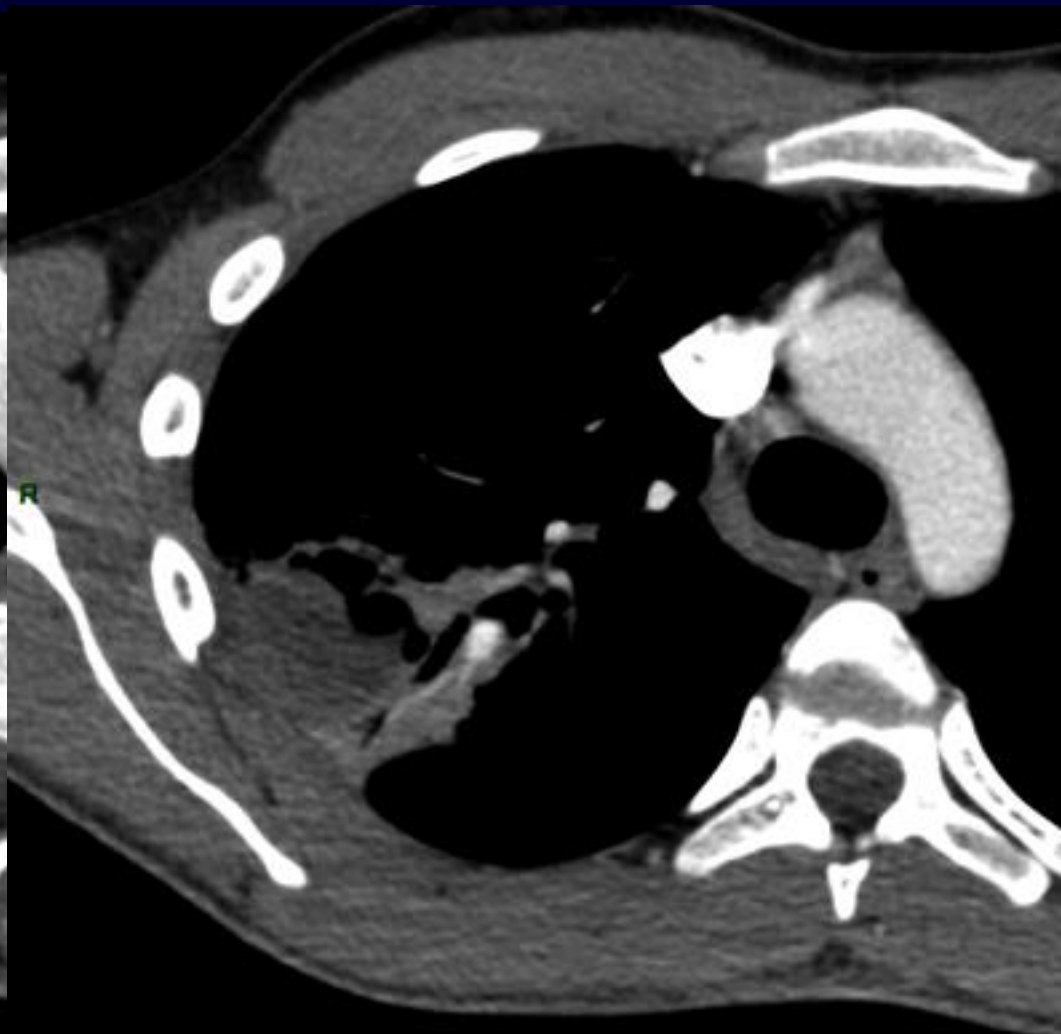

17 Novembre 2011





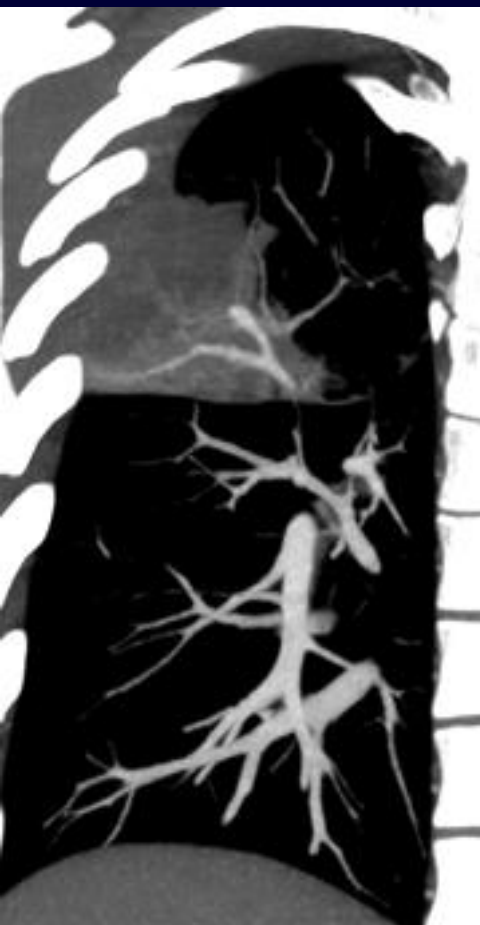

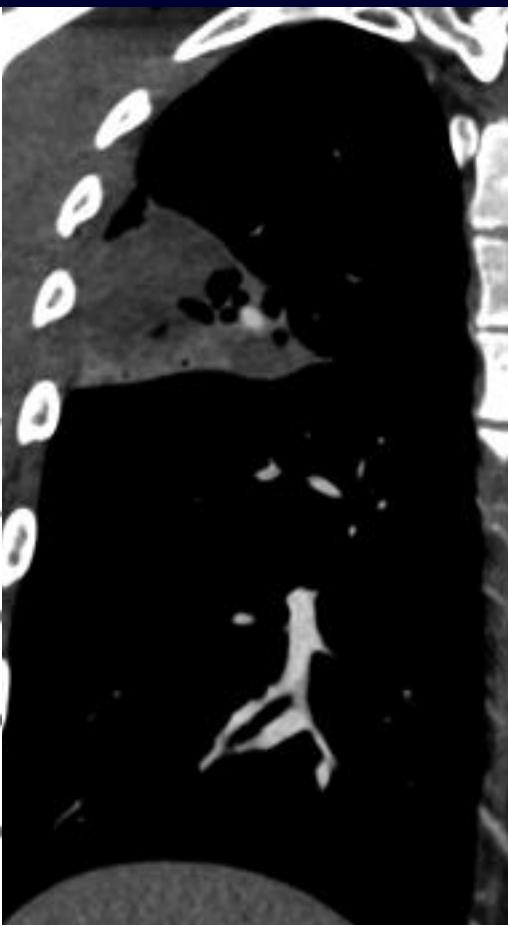

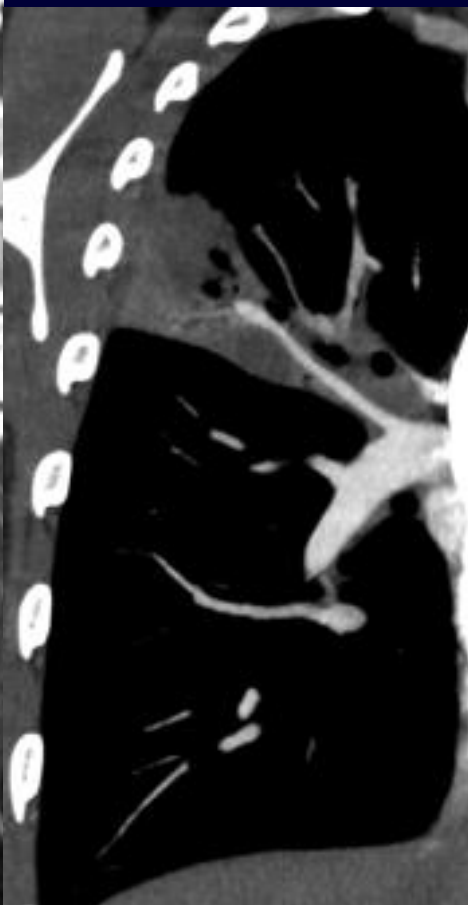

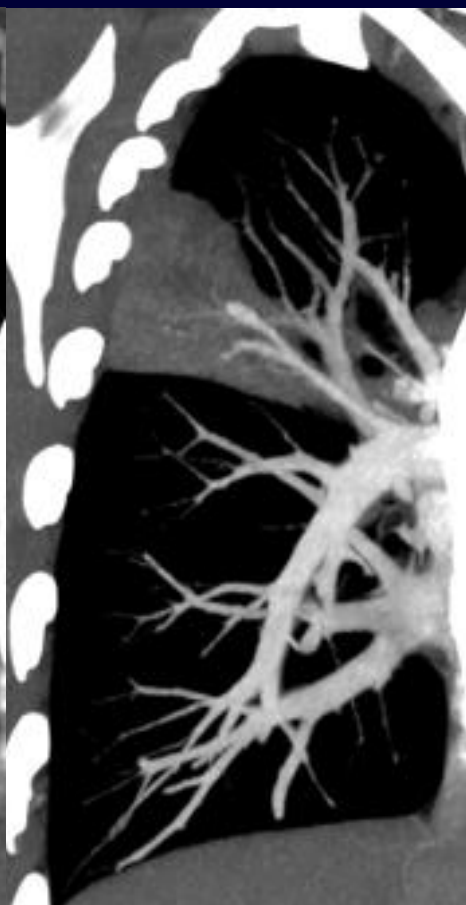

Embolie pulmonaire septique à staphylocoque à partir d'une thrombophlébite pelvienne secondaire à un abcès anal.

Pneumopathie nécrotique du LSD (histoire naturelle avec l'hypoperfusion sur le premier examen, puis la nécrose de la zone hypoperfusée).

Faux anévrysme artériel pulmonaire

Echographie cardiaque: Endocardite droite