



**Femme de 51 ans**

**Toux, dyspnée NYHA 2, oppression thoracique**

**Biologie normale (CRP 0,3 mg/L)**

**Pas de tabagisme**

**ATCD: hystérectomie et cholécystectomie**

**Bilan gastroentérologique négatif**







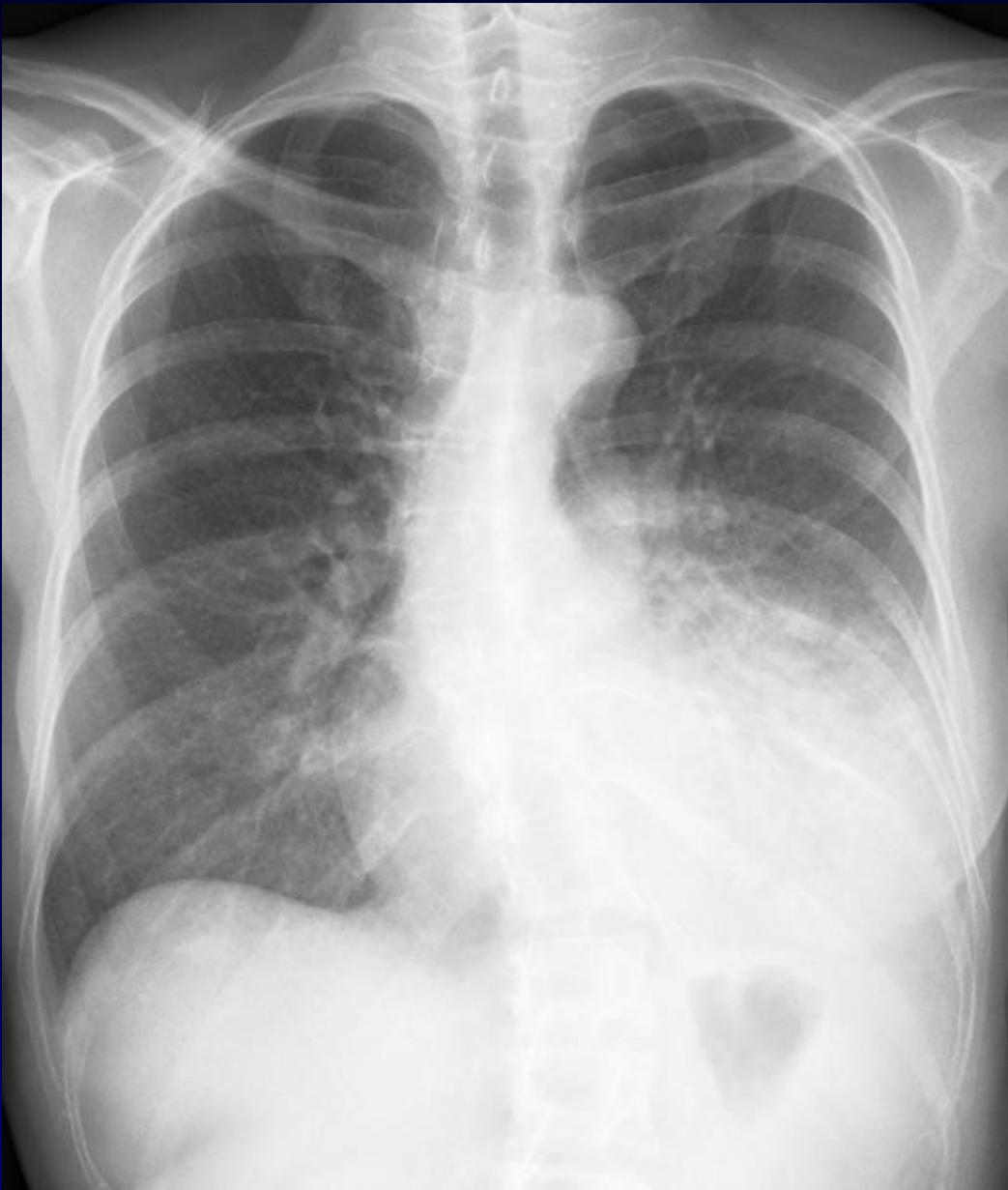

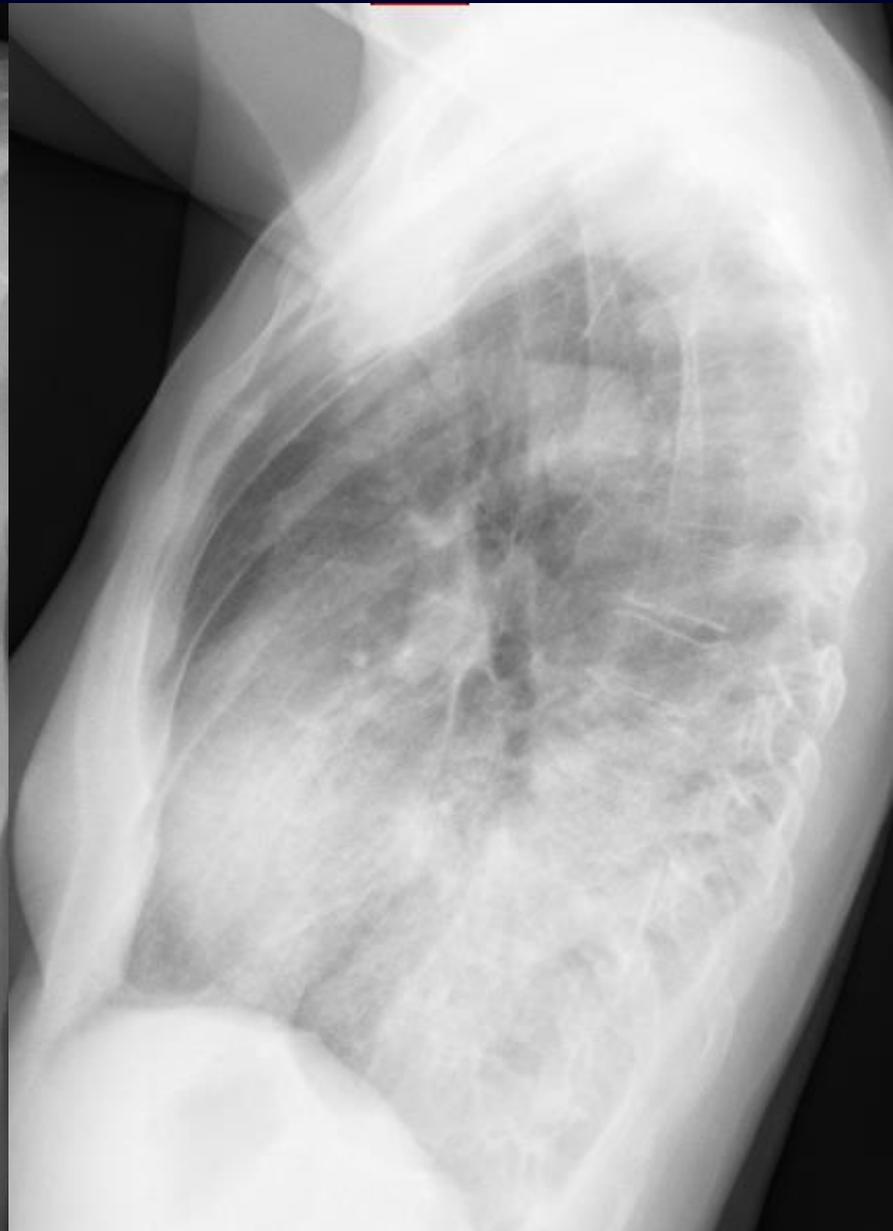

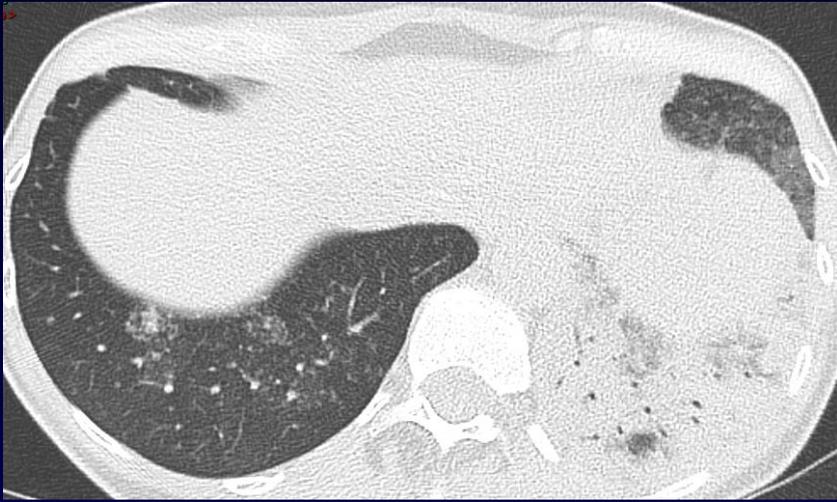

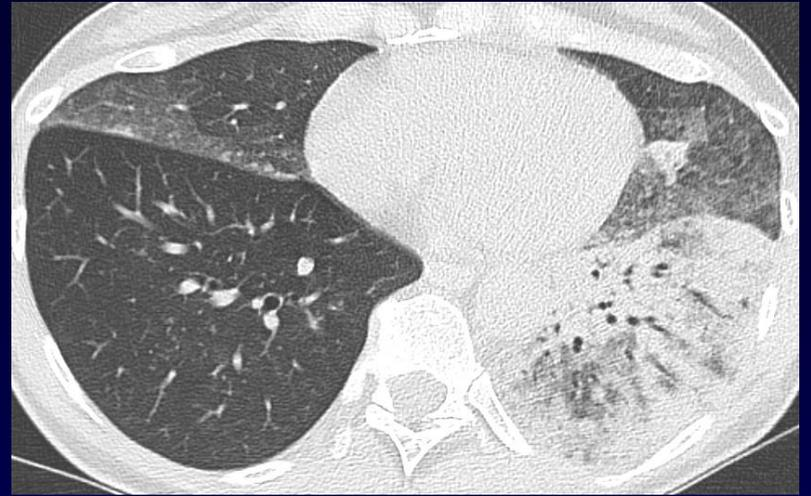

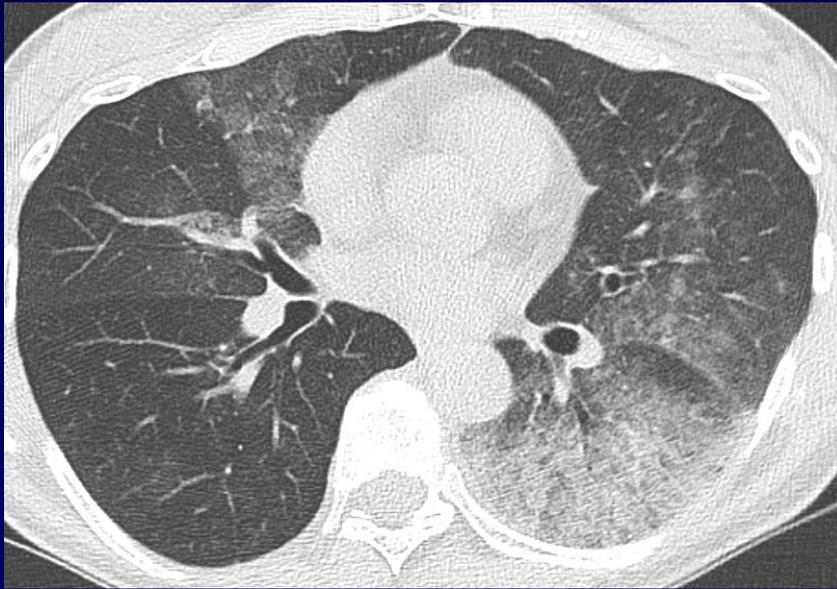

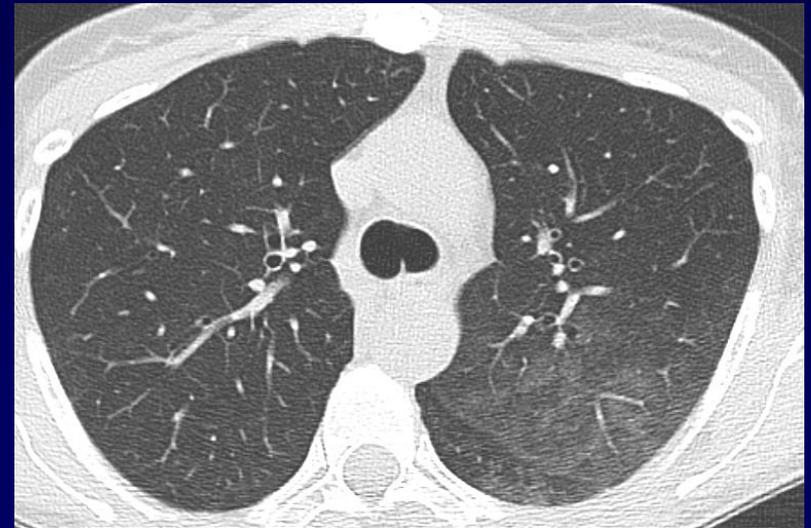

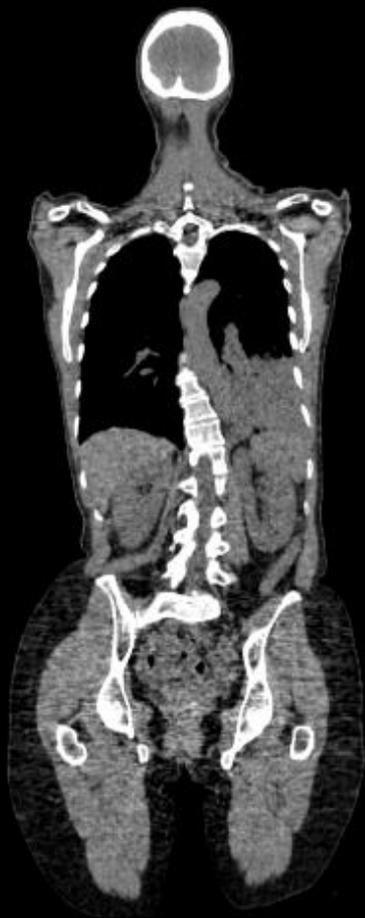

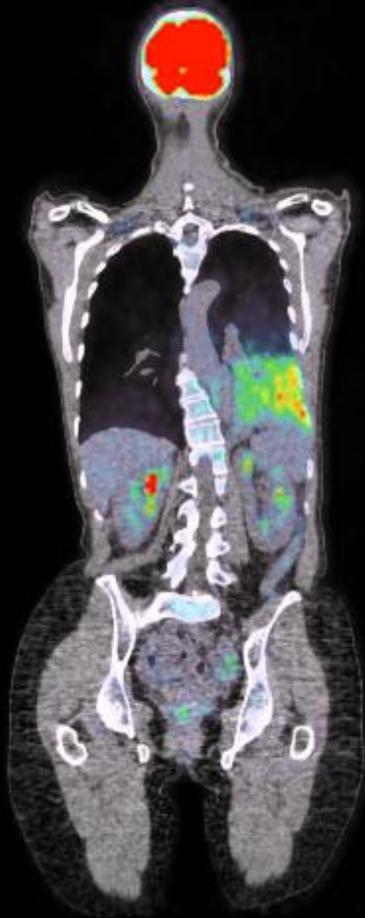

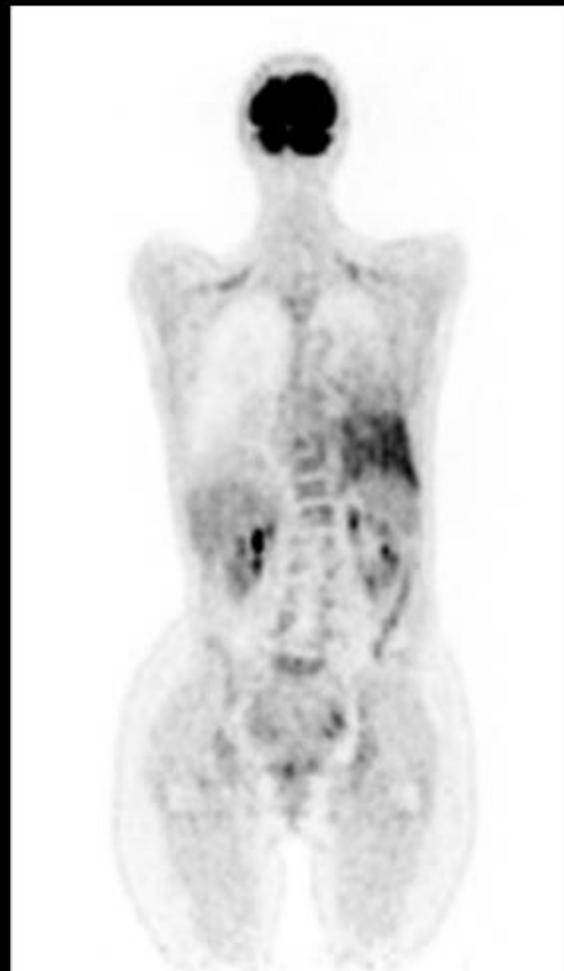

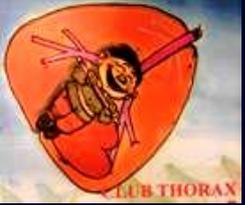

**Diagnostic ?**



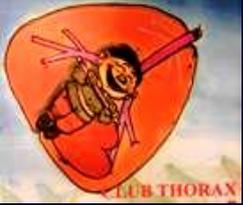

# Diagnostic

- LBA: **Adénocarcinome bronchique**  
n'exprimant pas de mutation activatrice du récepteur EGF ni de translocation ALK
- Forme « pneumonique »
- Traitement par Cisplatine - Pemetrexed



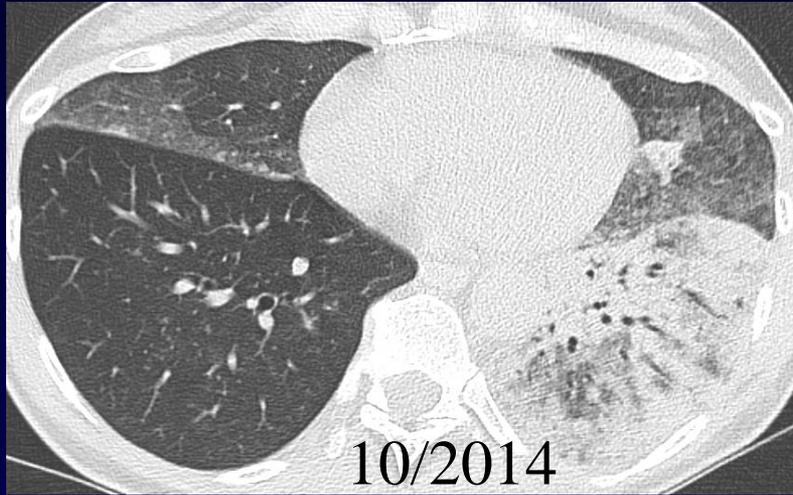

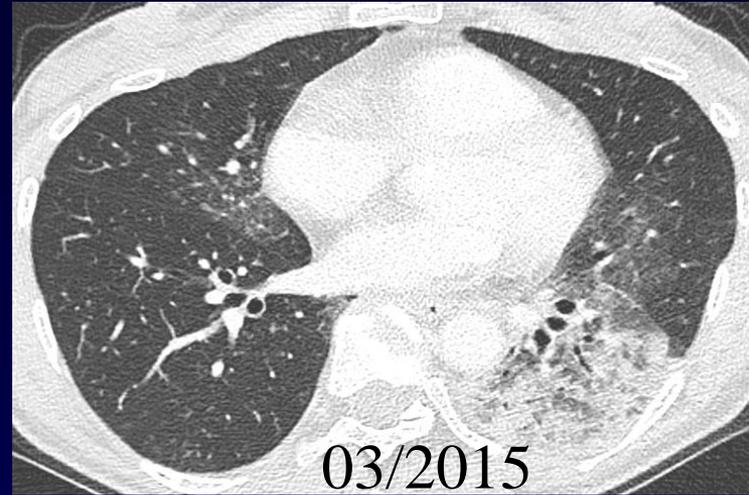

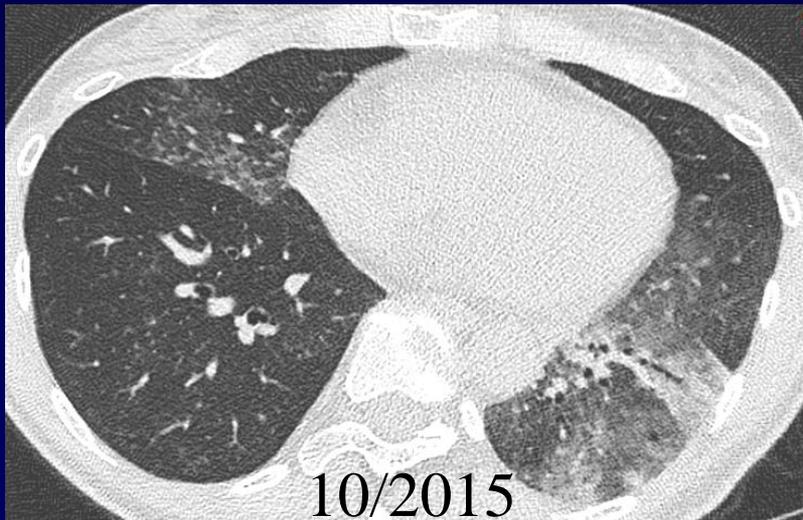

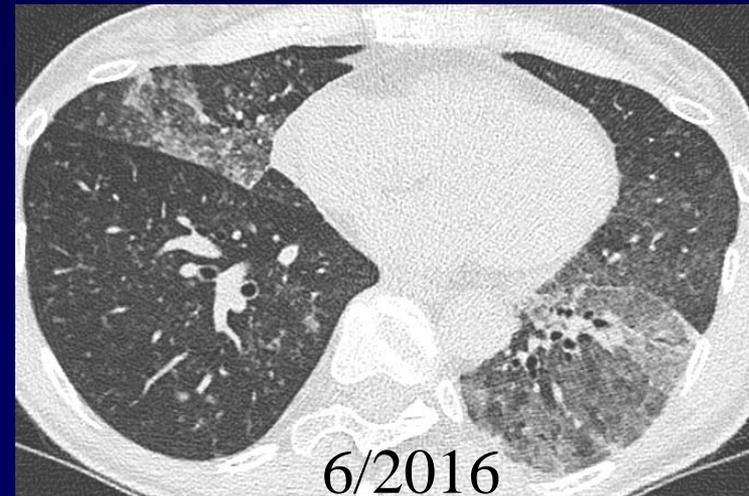

Récidive après réponse initiale

# Progression sous Nivolumab

