

J.GIRON . P.FAJADET

F, 25ans

Masse médiastinale connue... depuis 5 ans

Avec gêne inspiratoire qui se majore ...











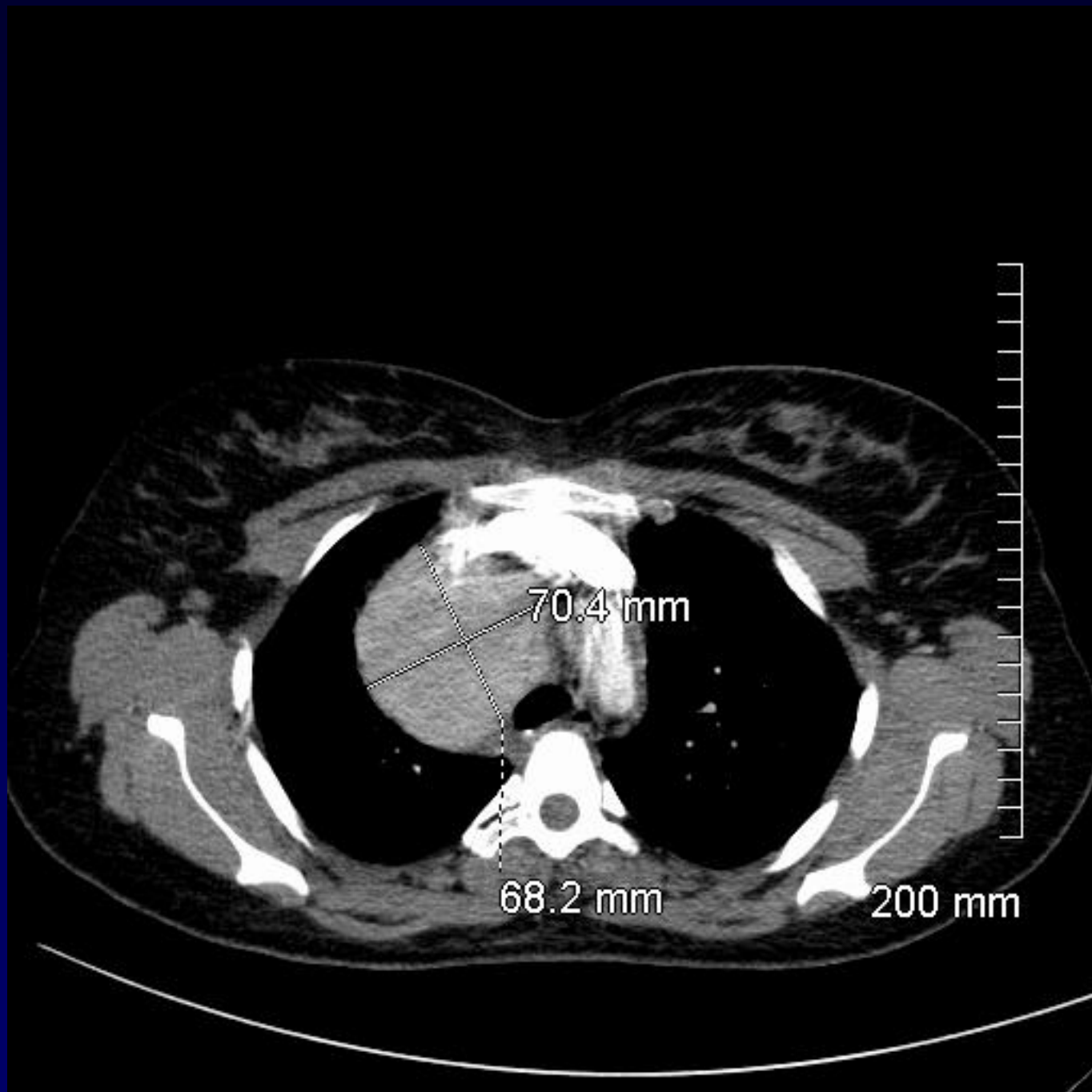

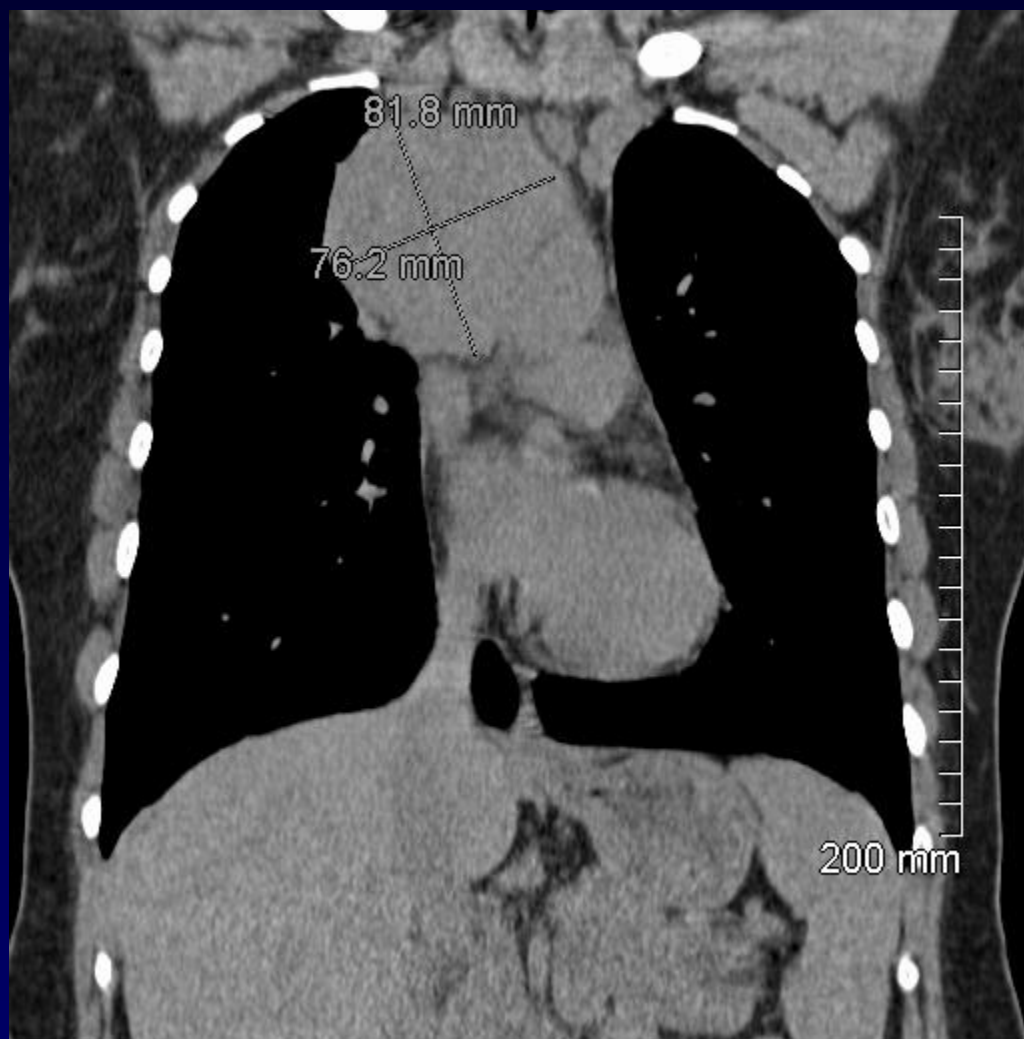

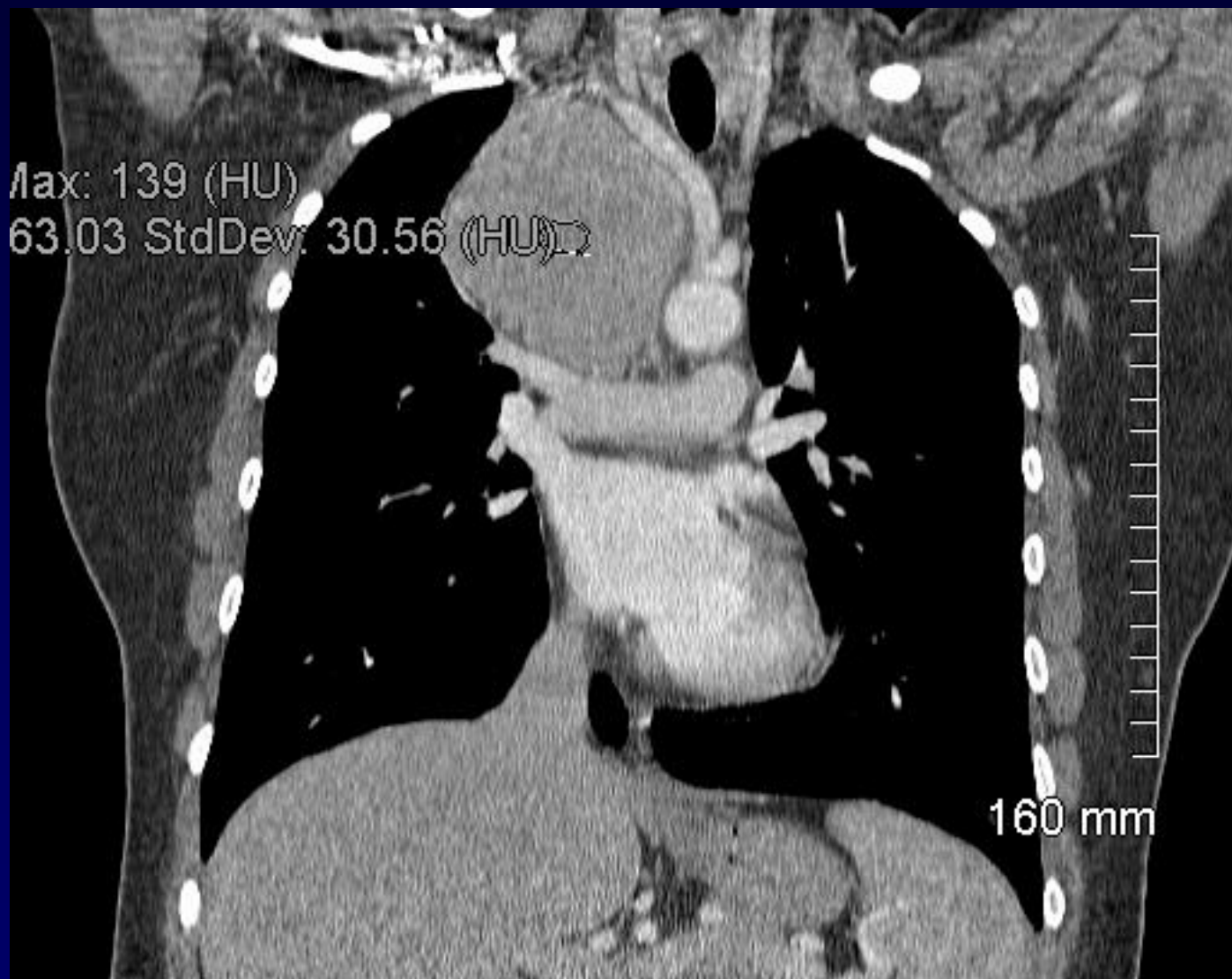

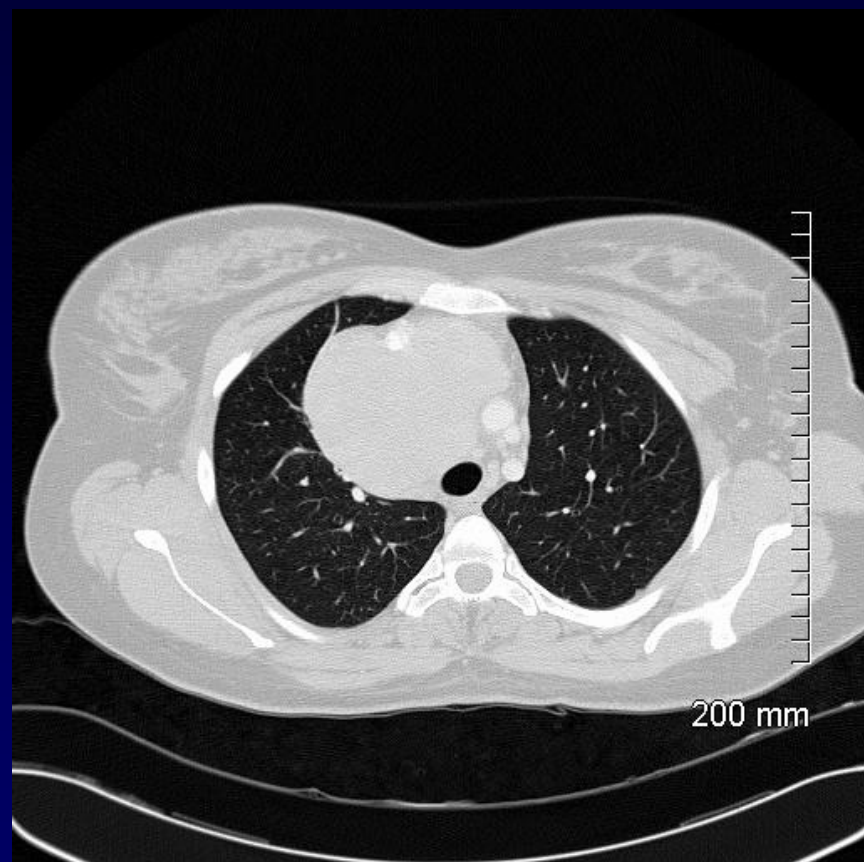

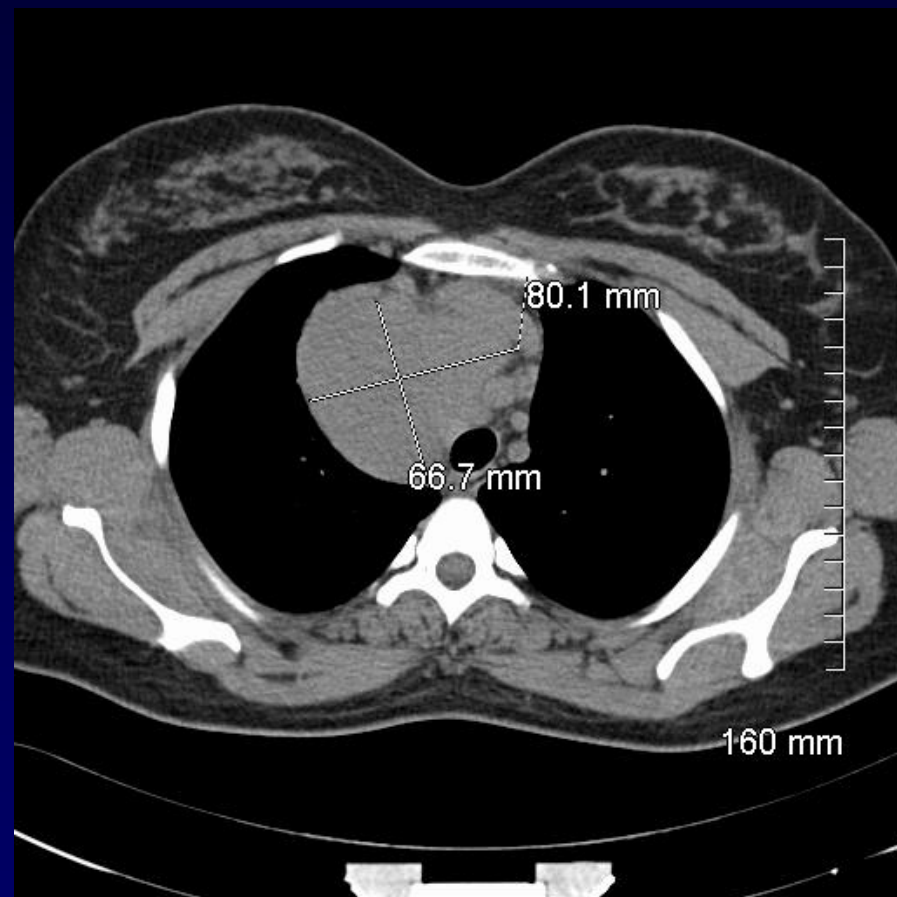

Diagnostic ?



Diagnostic

**CASTELMAN connu depuis 5 ans (Ponction)
laissé en place ...**

**devenant trop compressif
d'où décision de chirurgie**