

J.GIRON . P.FAJADET

H, 55ans

Fumeur

NPS sur RT systématique











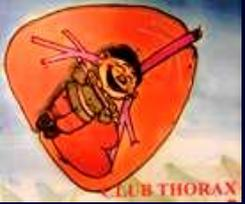

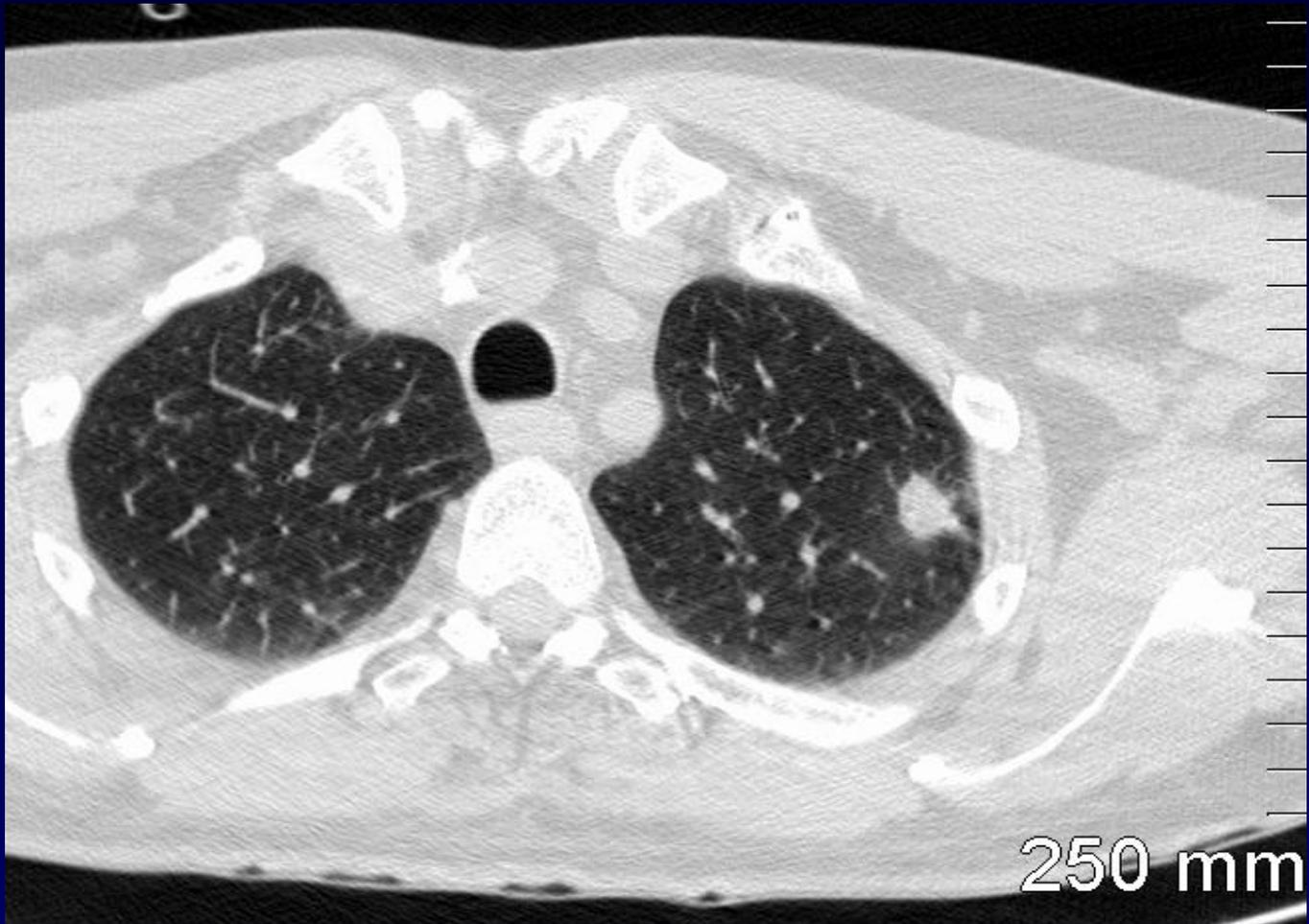

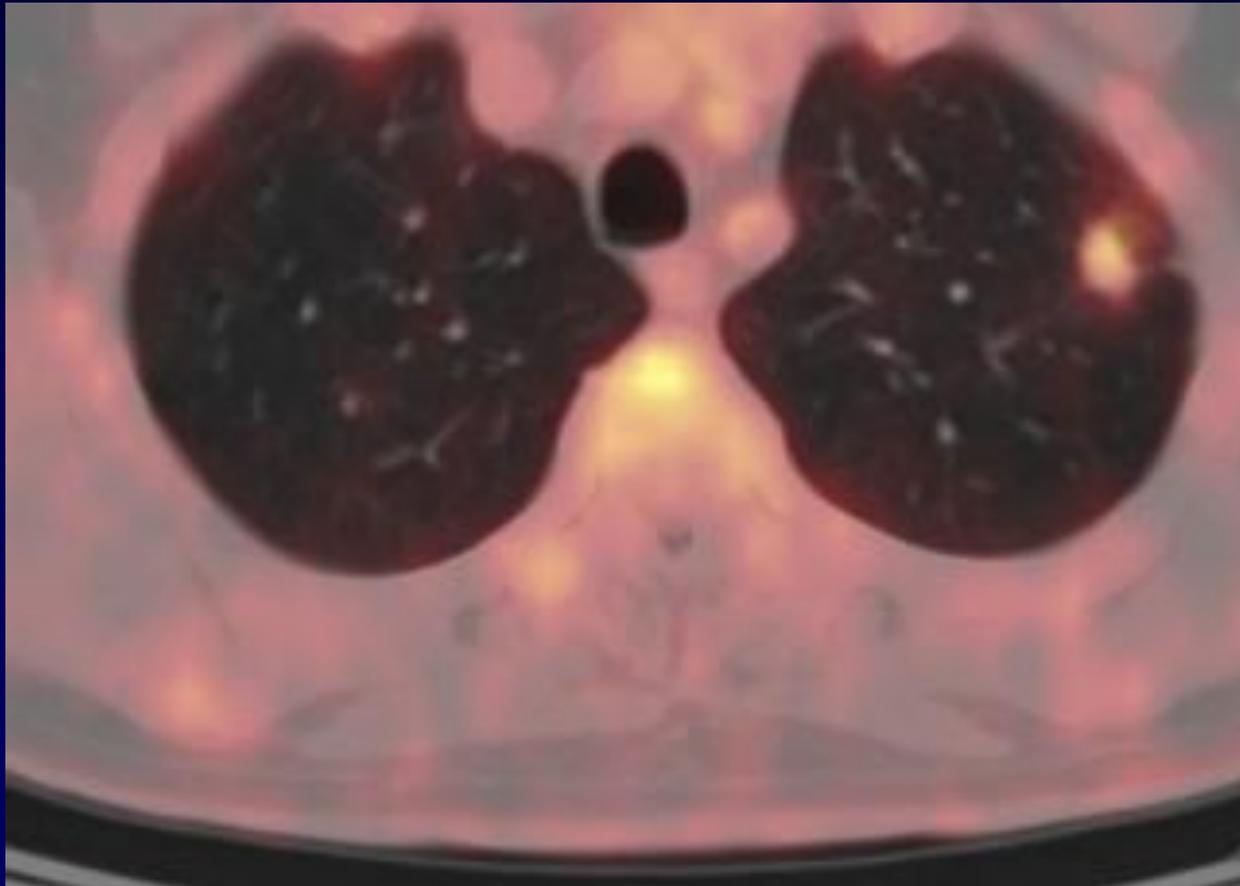

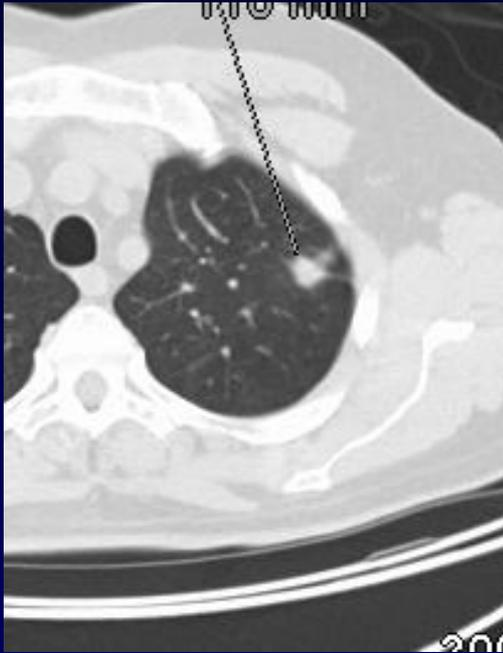

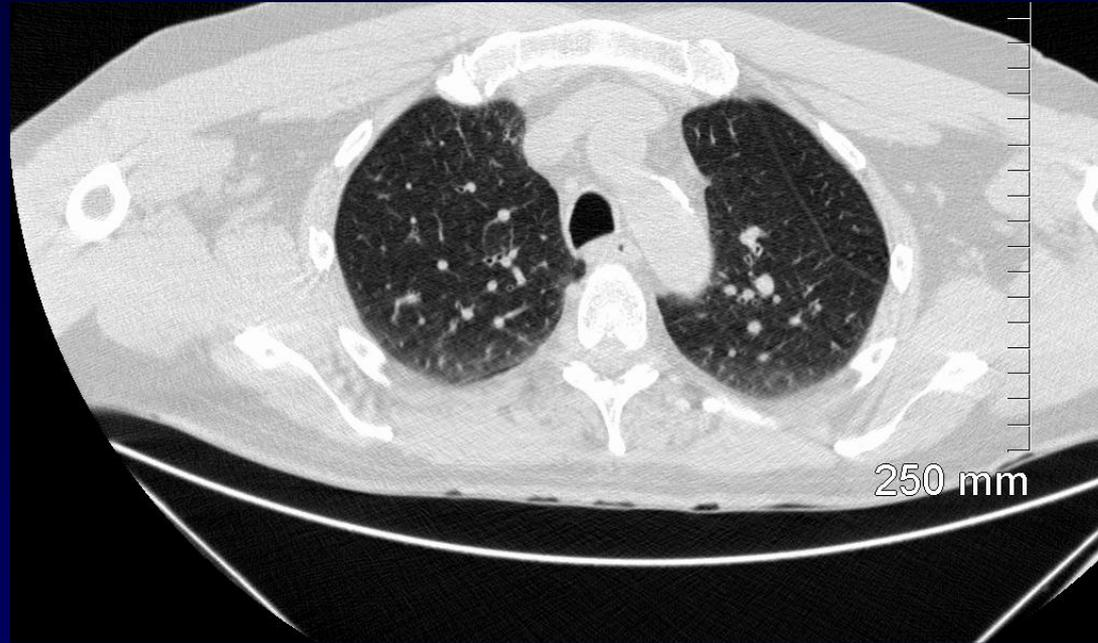

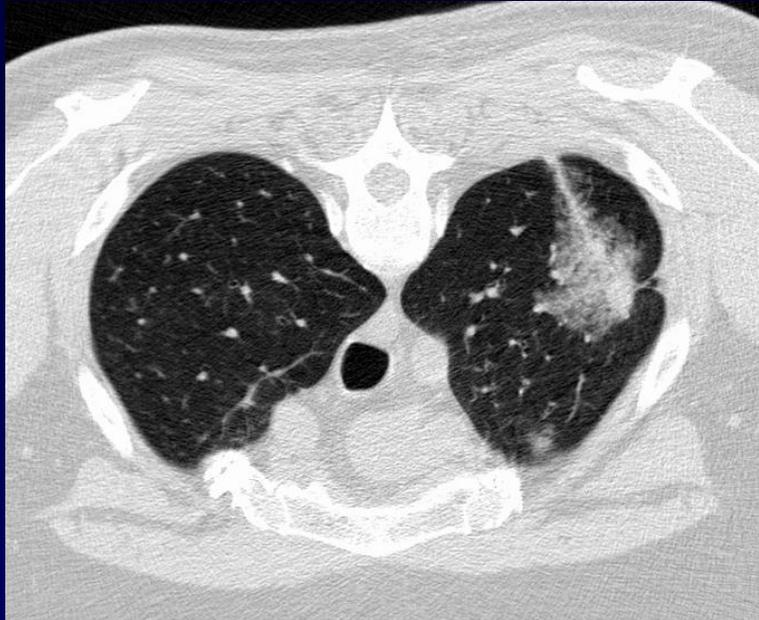

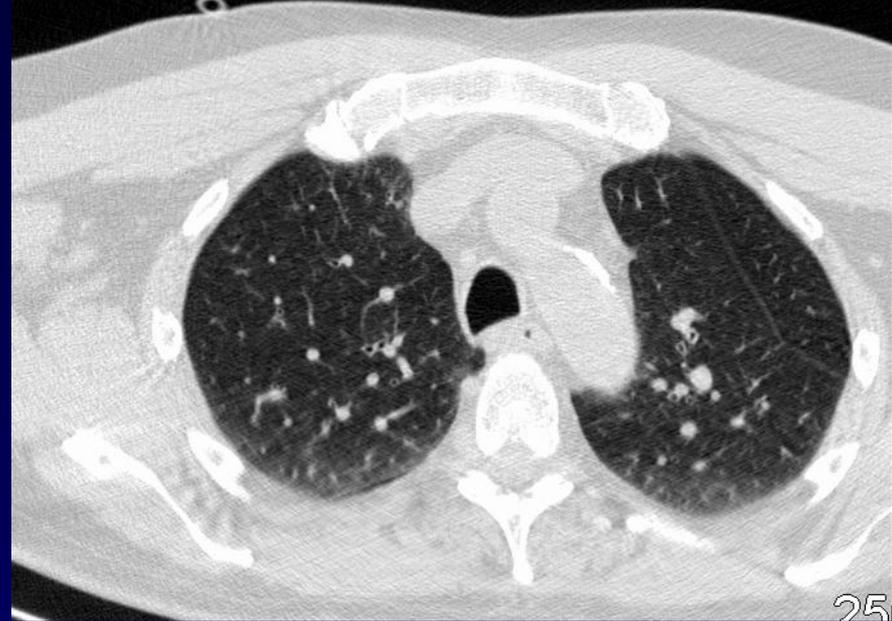

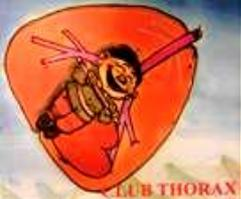

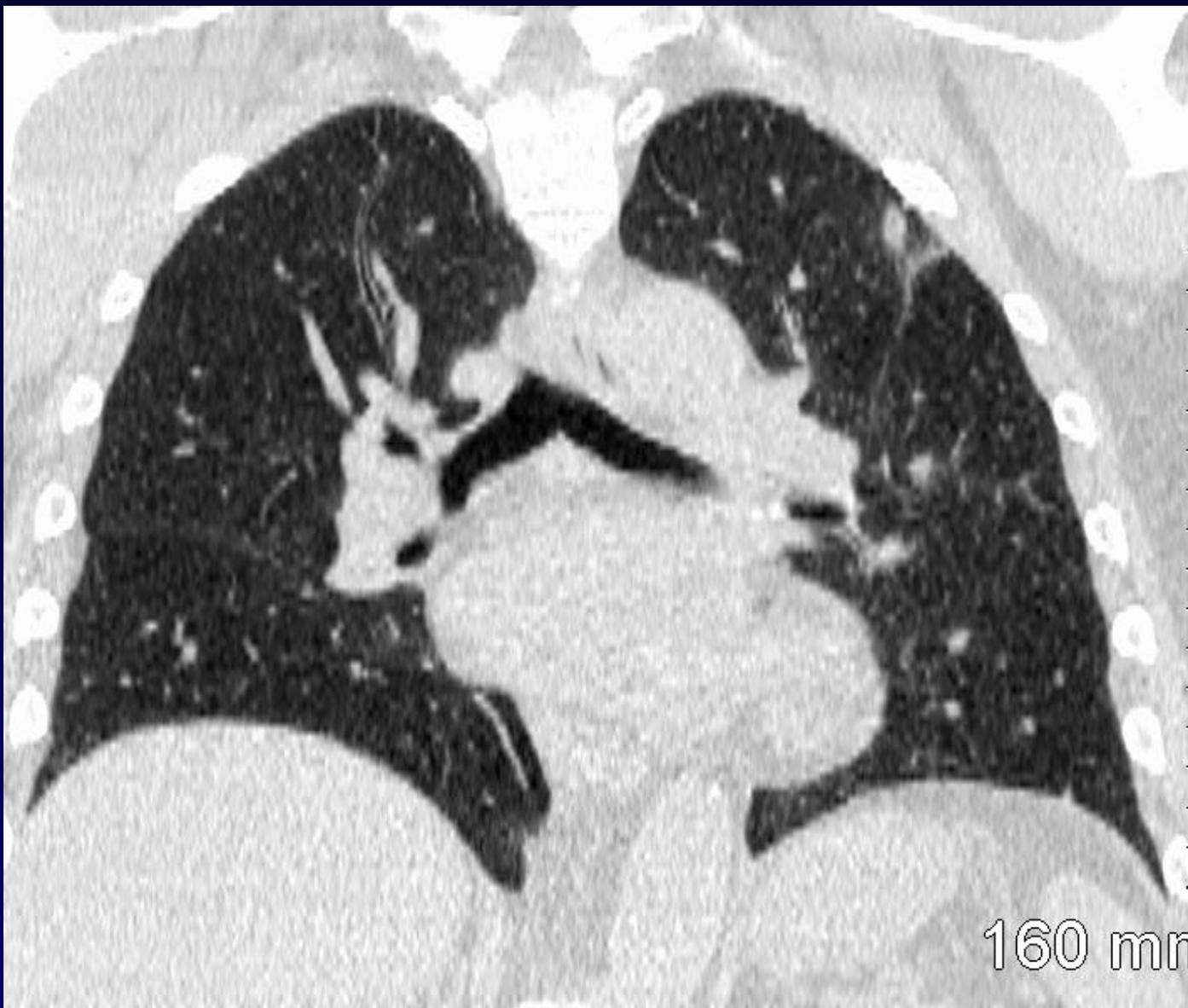

160 mm



Diagnostic ?



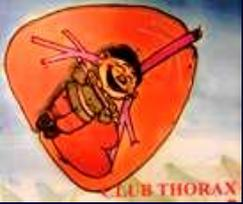

Diagnostic

**NPS dans Culmen séparé par scissure
...segmentectomie (1,2 ,3)possible
prévenir ? ! chirurgien**