



J-GIRON – P -FAJADET

H, 36 ans

Dyspnée progressive devenue importante

Fumeur « lourd »

RT :

Considérée comme normale (!)













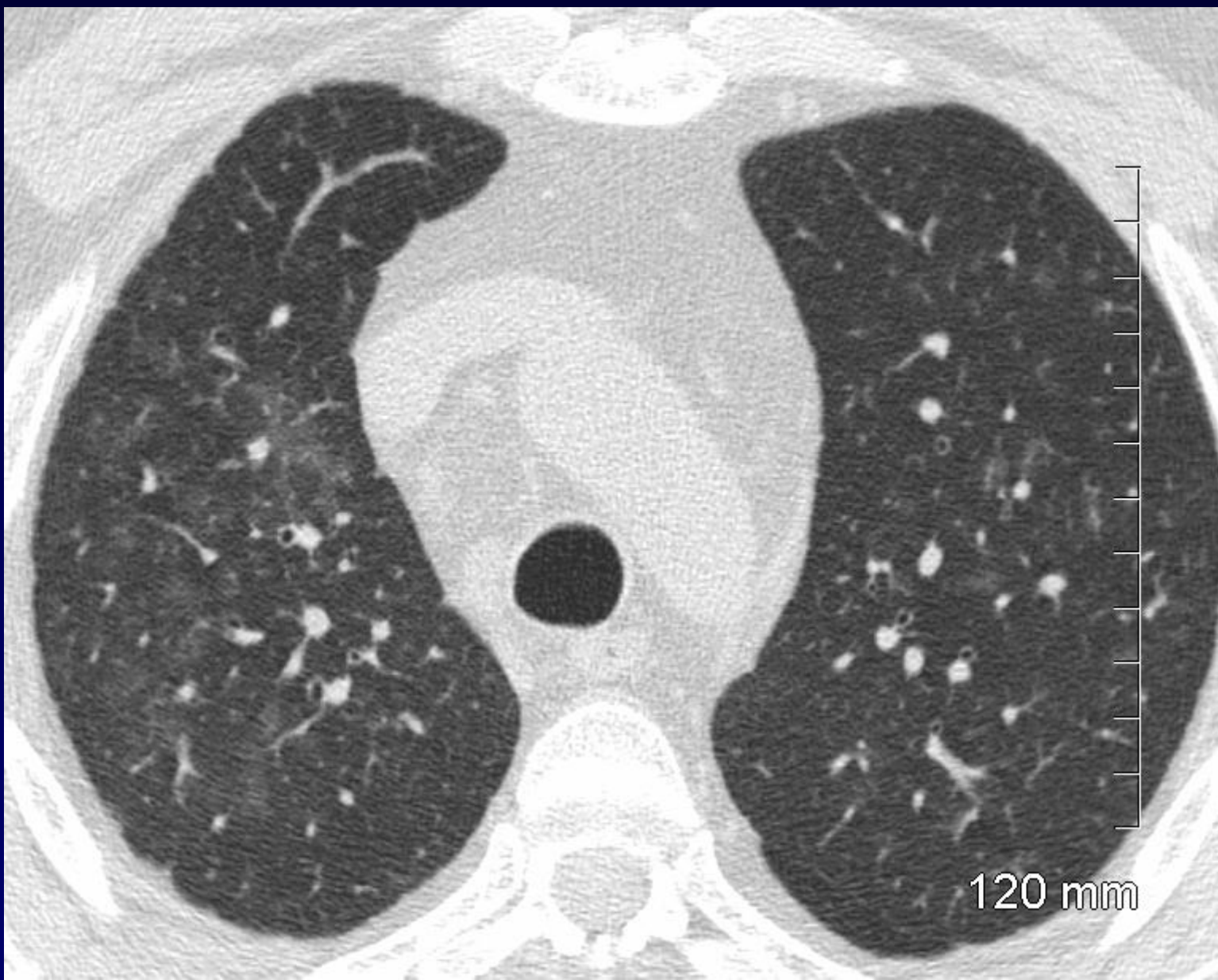

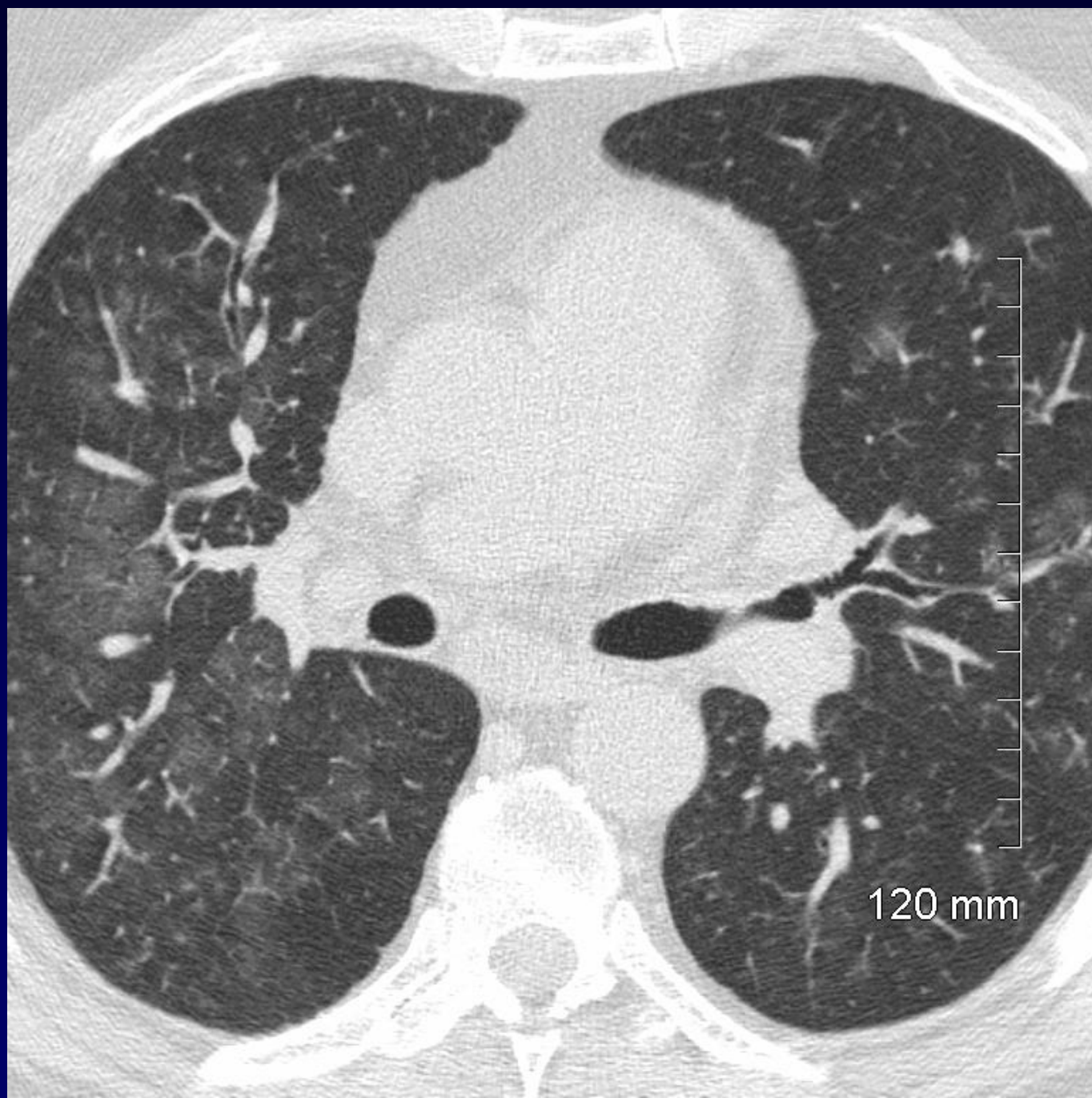

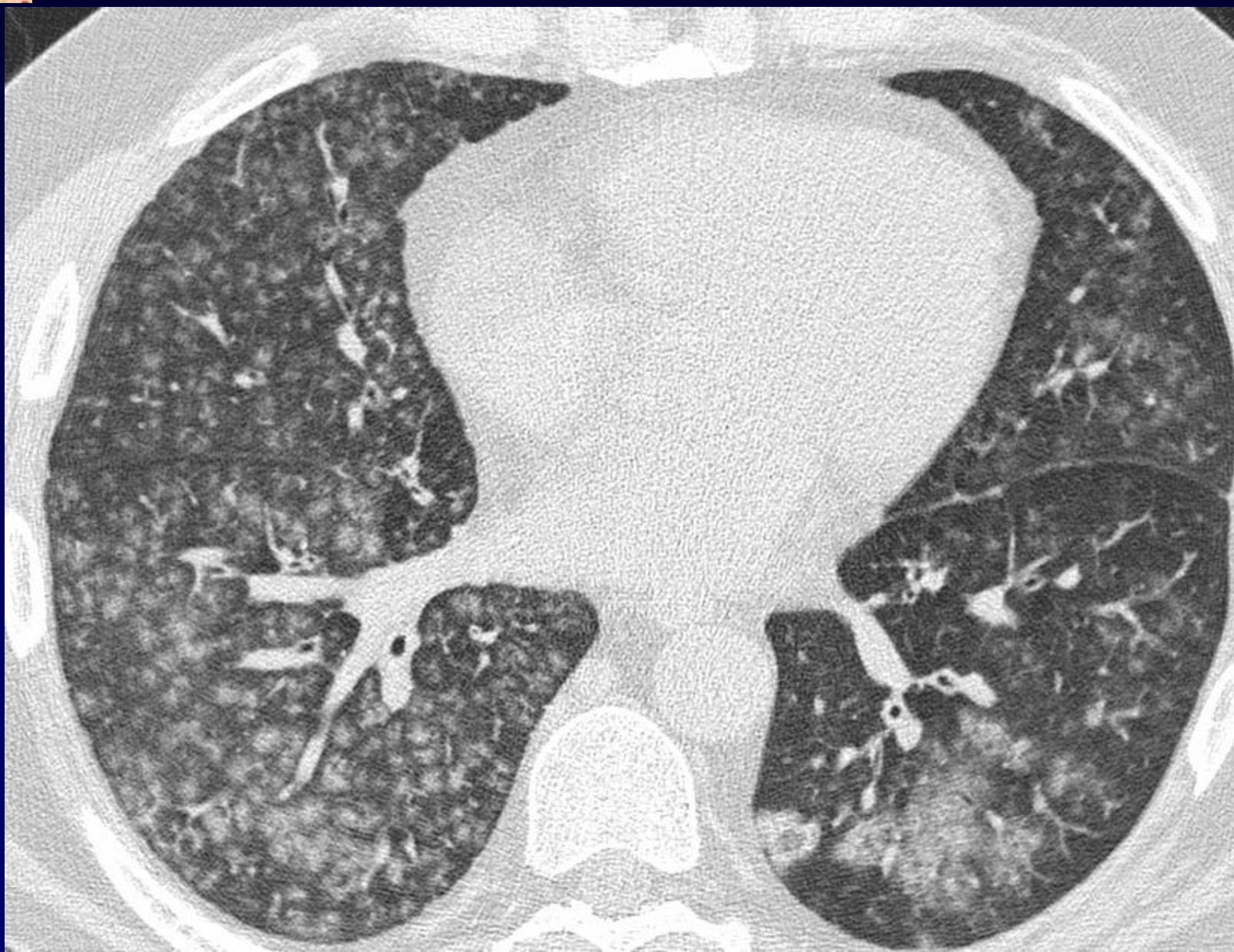

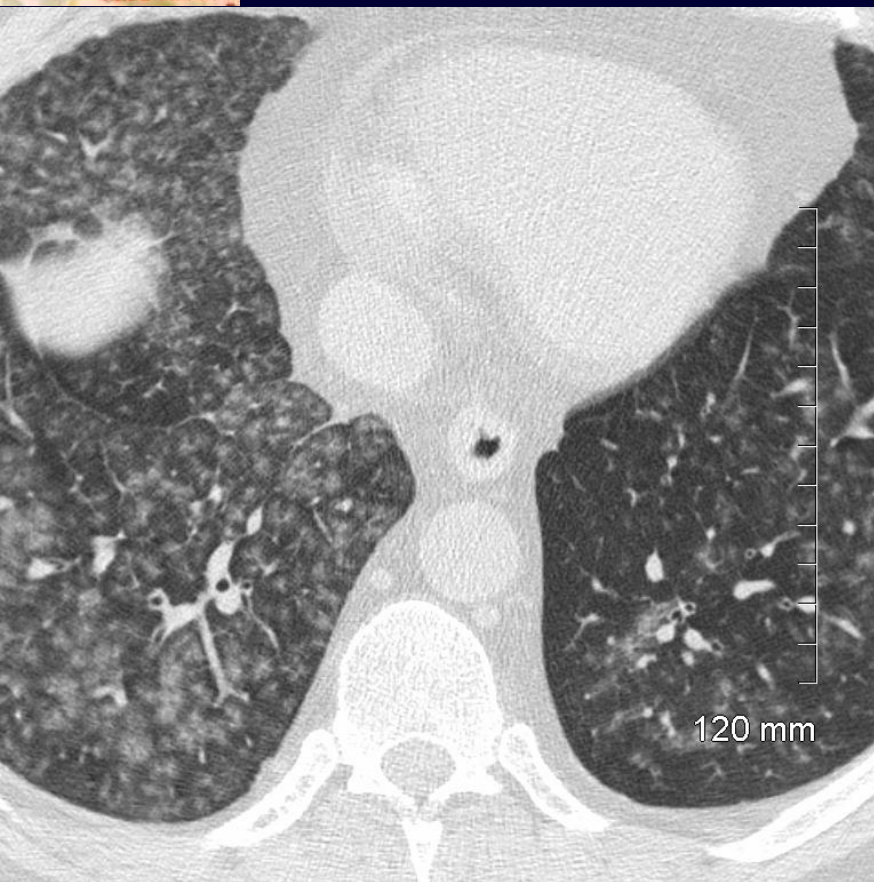

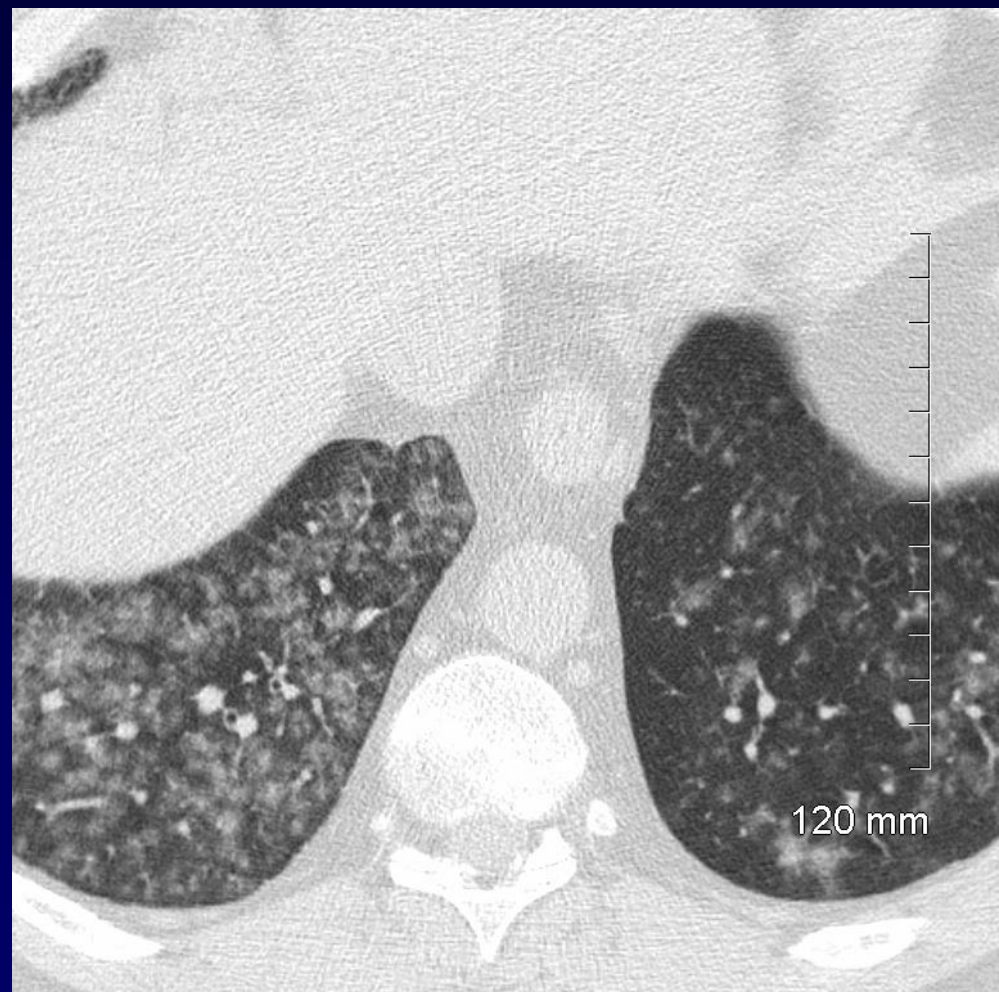

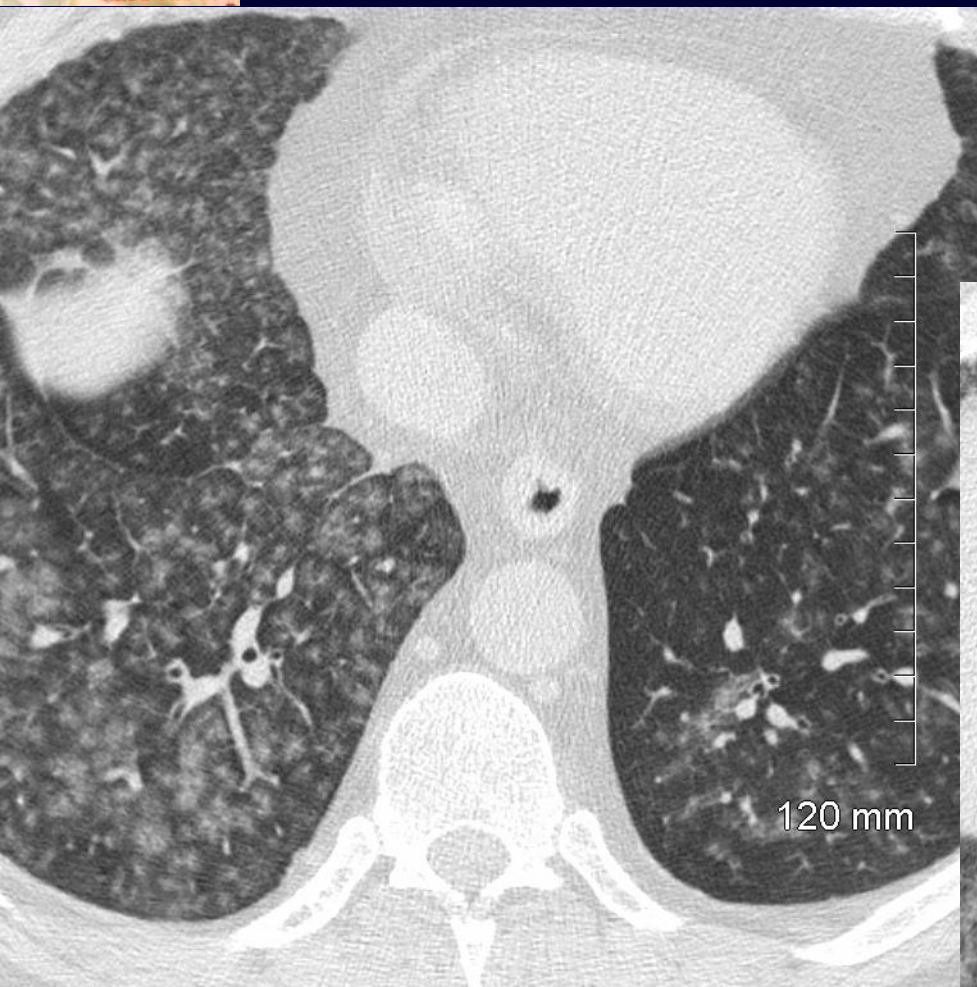

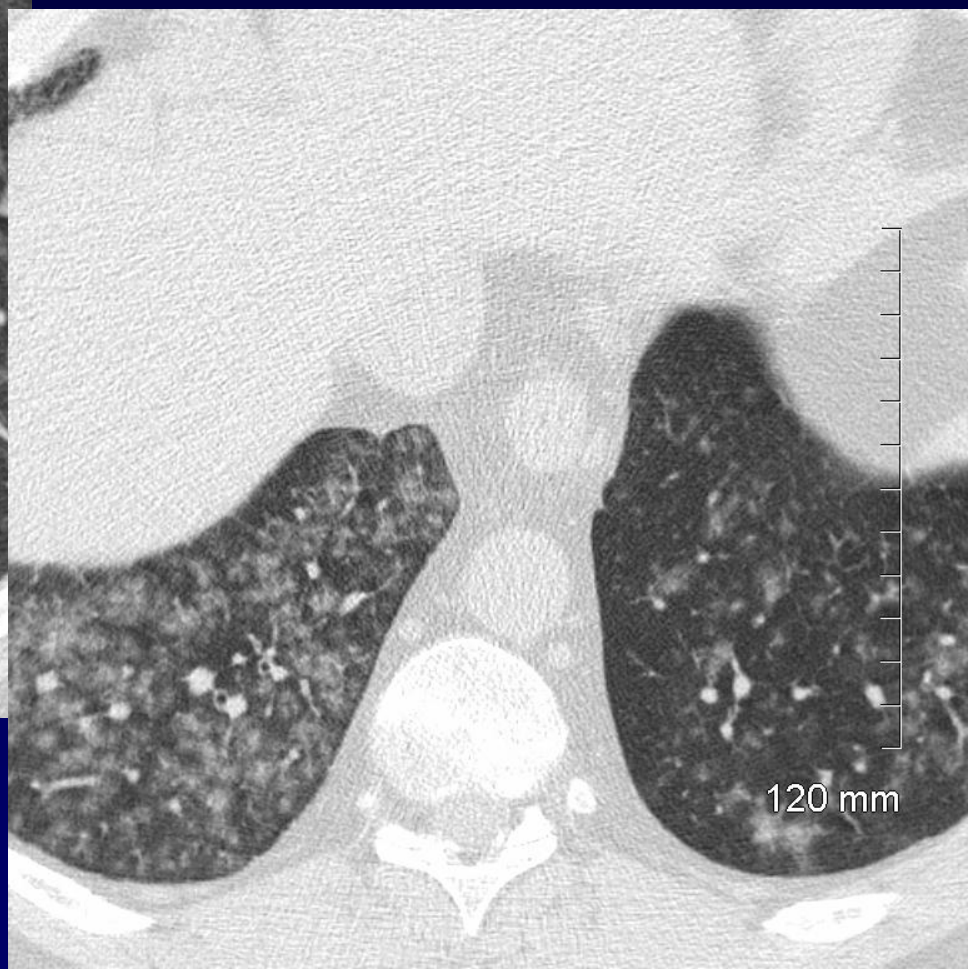

Diagnostic:

Verre dépoli

Remplissage acinaire diffus basal



DIAGNOSTIC :

Desquamative interstitial Pneumonia

DIP



DIAGNOSTIC:

ELIMINER :

Protéïnose (Ac AntiGMCSF)

Mutation du Surfactan