

J. GIRON – P. FAJADET

- F, 37 ans
- Toux ... « de longue haleine »
- « agaçante »
- Sans expectoration ...

RT successives normales











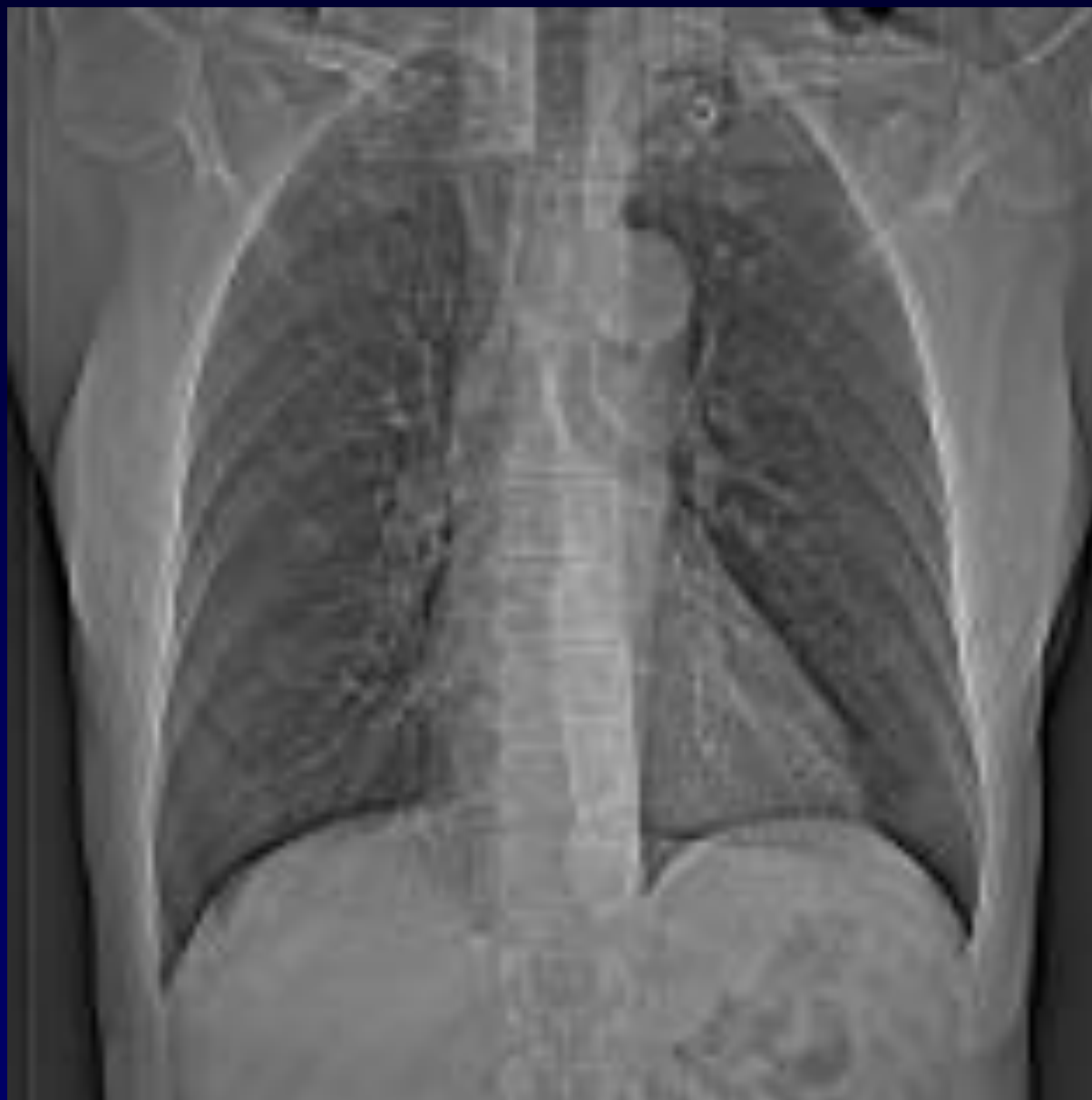

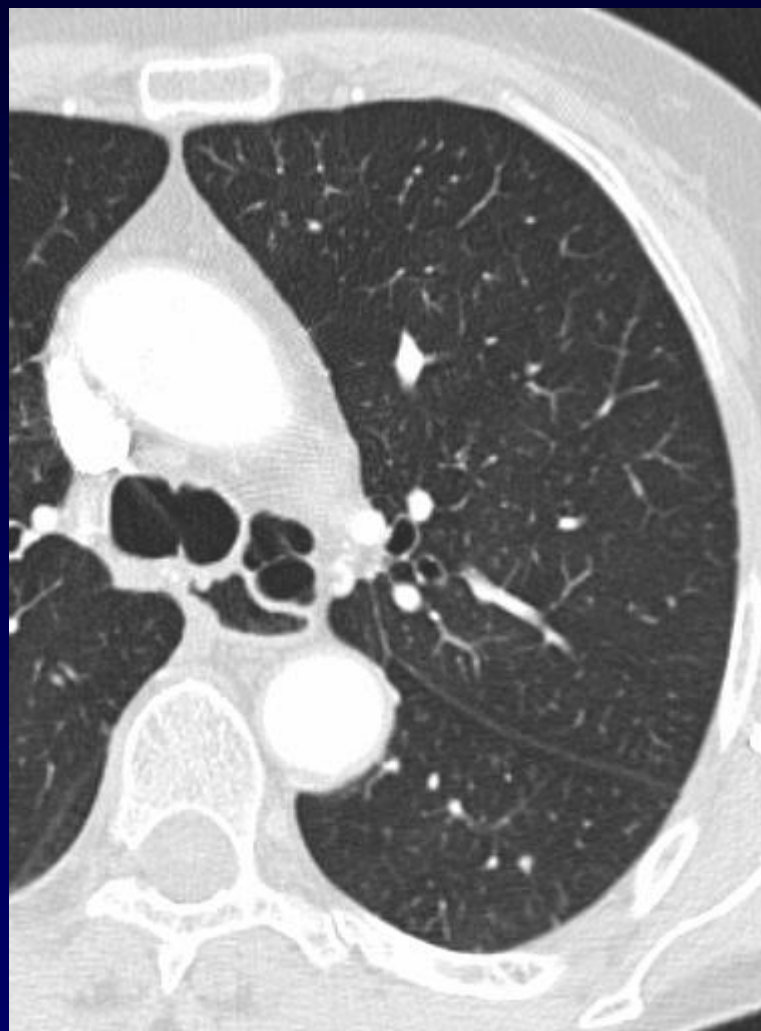

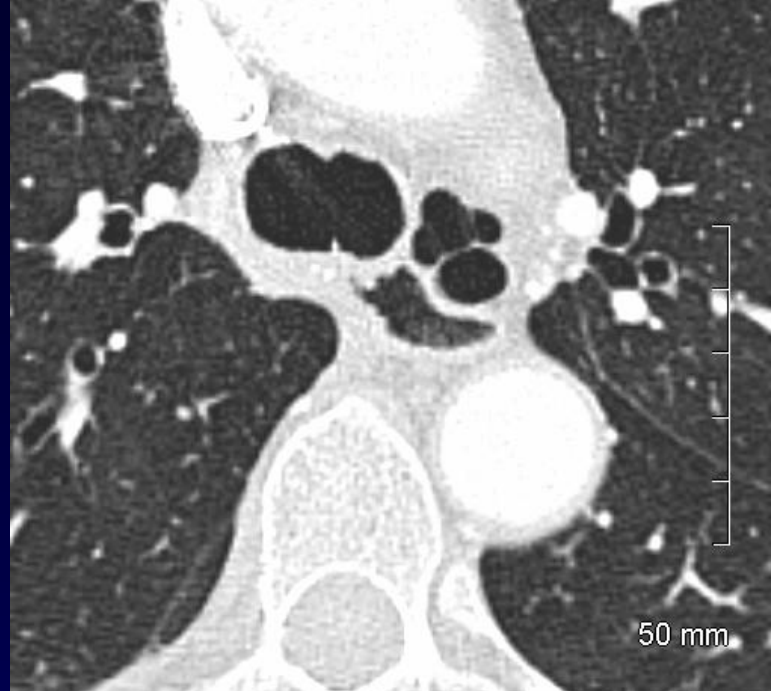

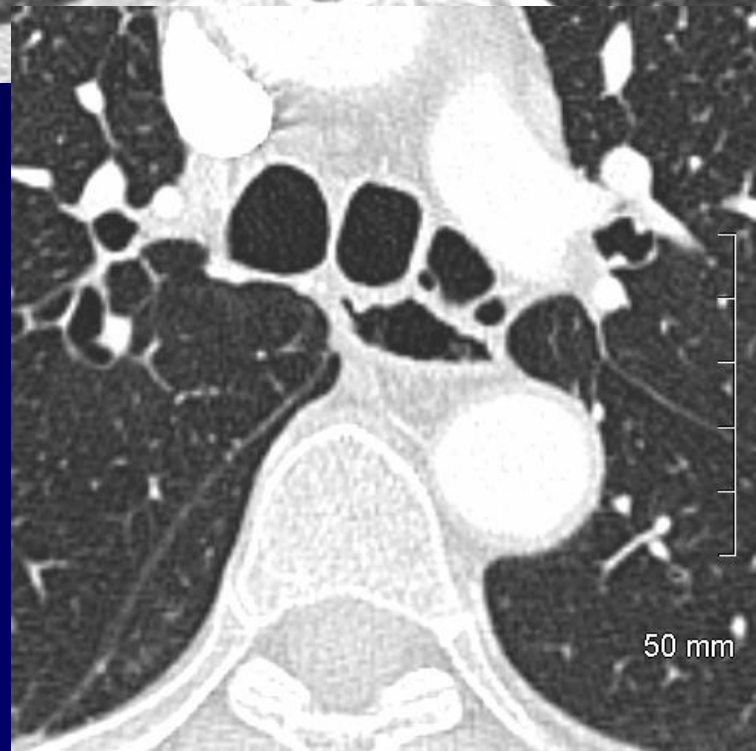

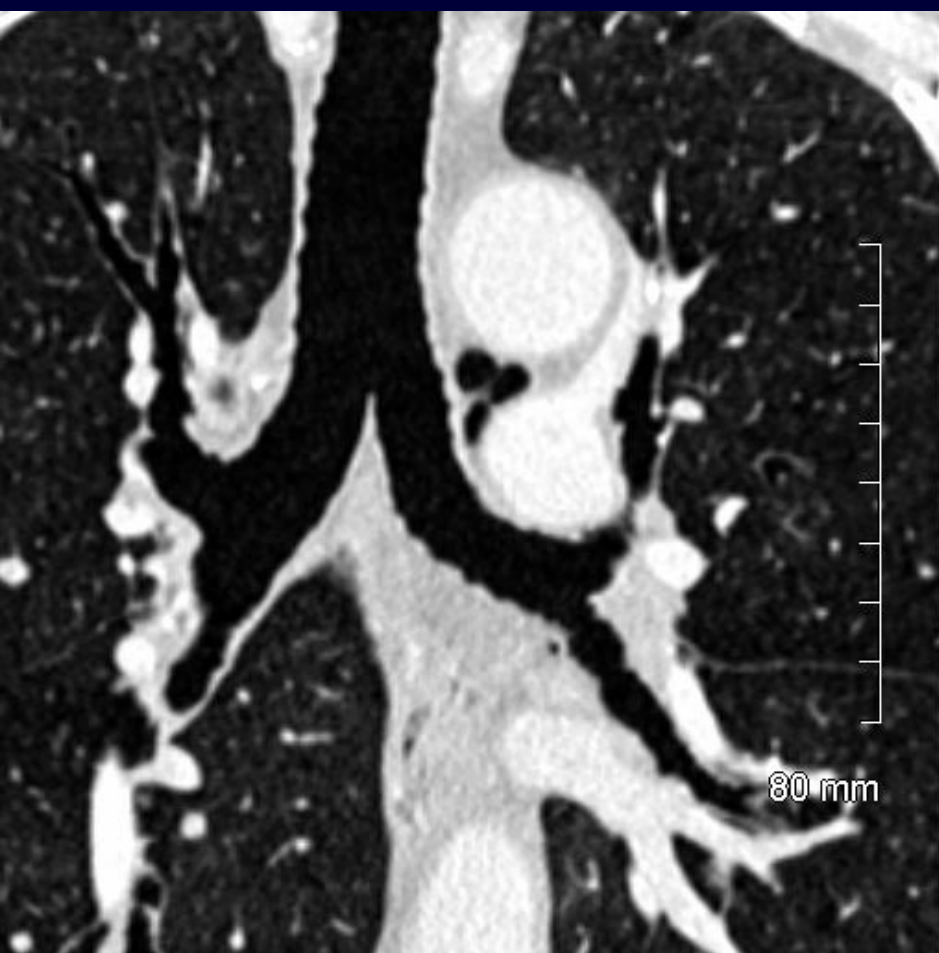

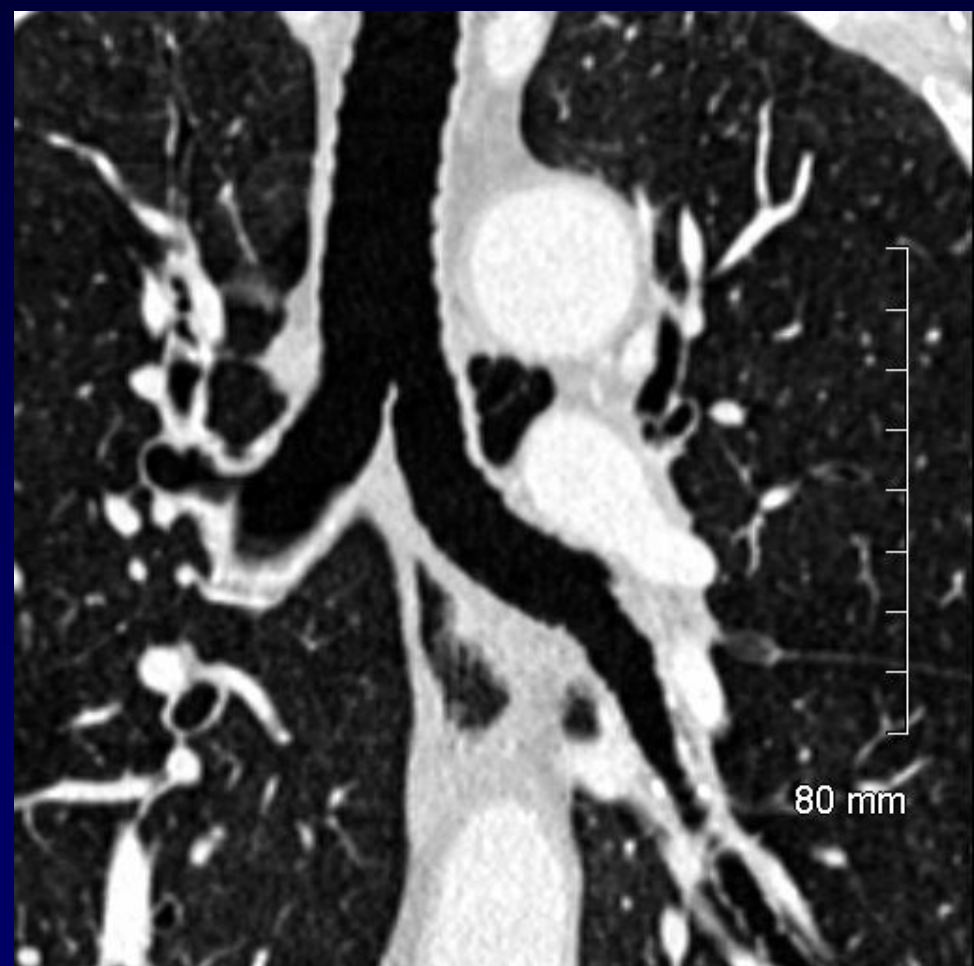

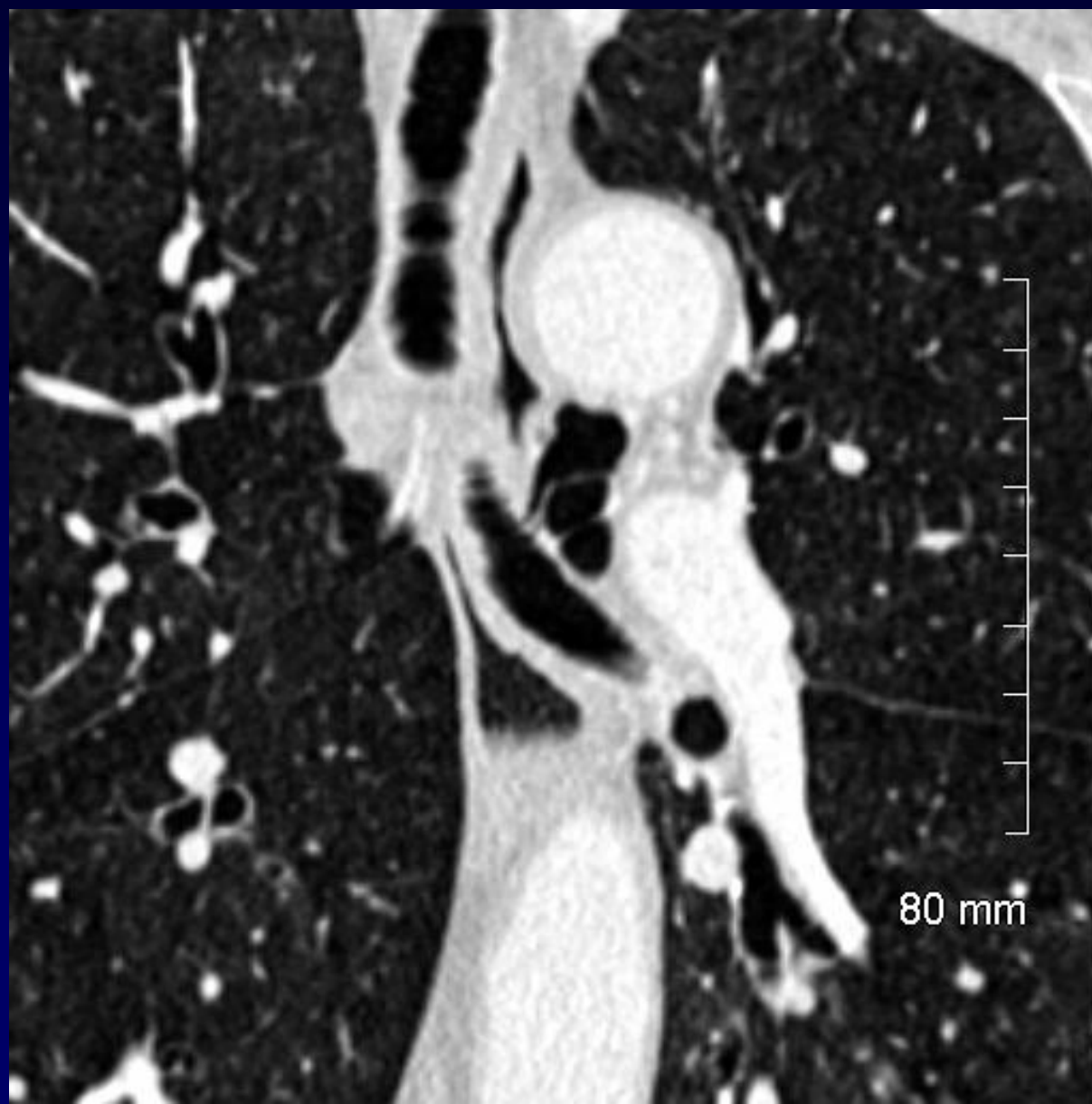

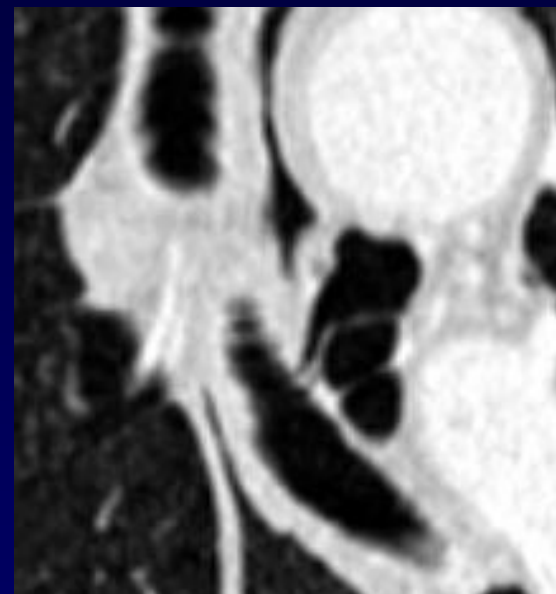

Diagnostic ?



Diagnostic

- **Diverticules bronchiques**

(Adénolectasies?)

TRAITEMENT : ??