M EL HAJJAM
S DREMATCHEFF
P LACOMBE

- **Patiente de 79 ans**
- **Dyspnée**



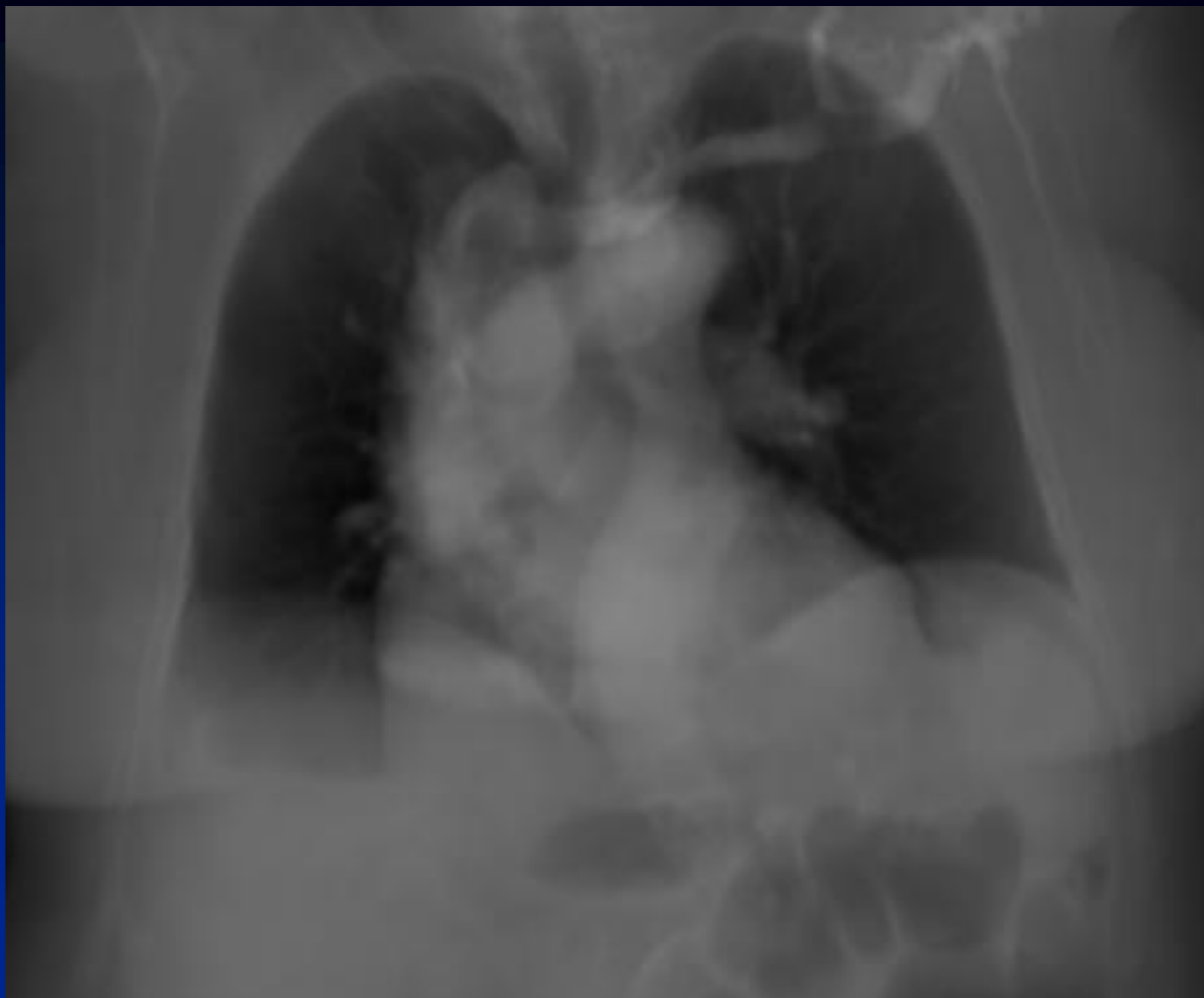

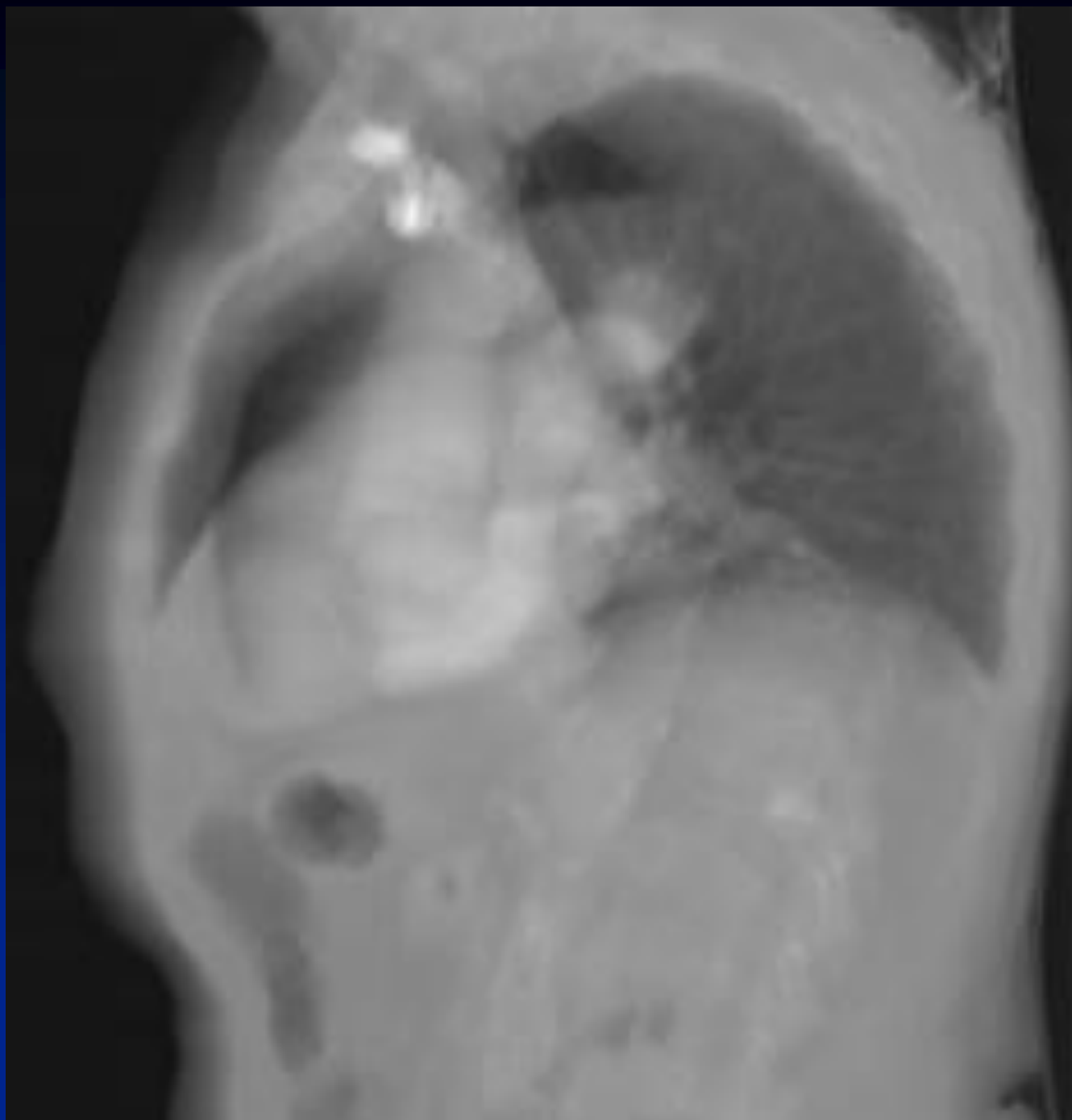

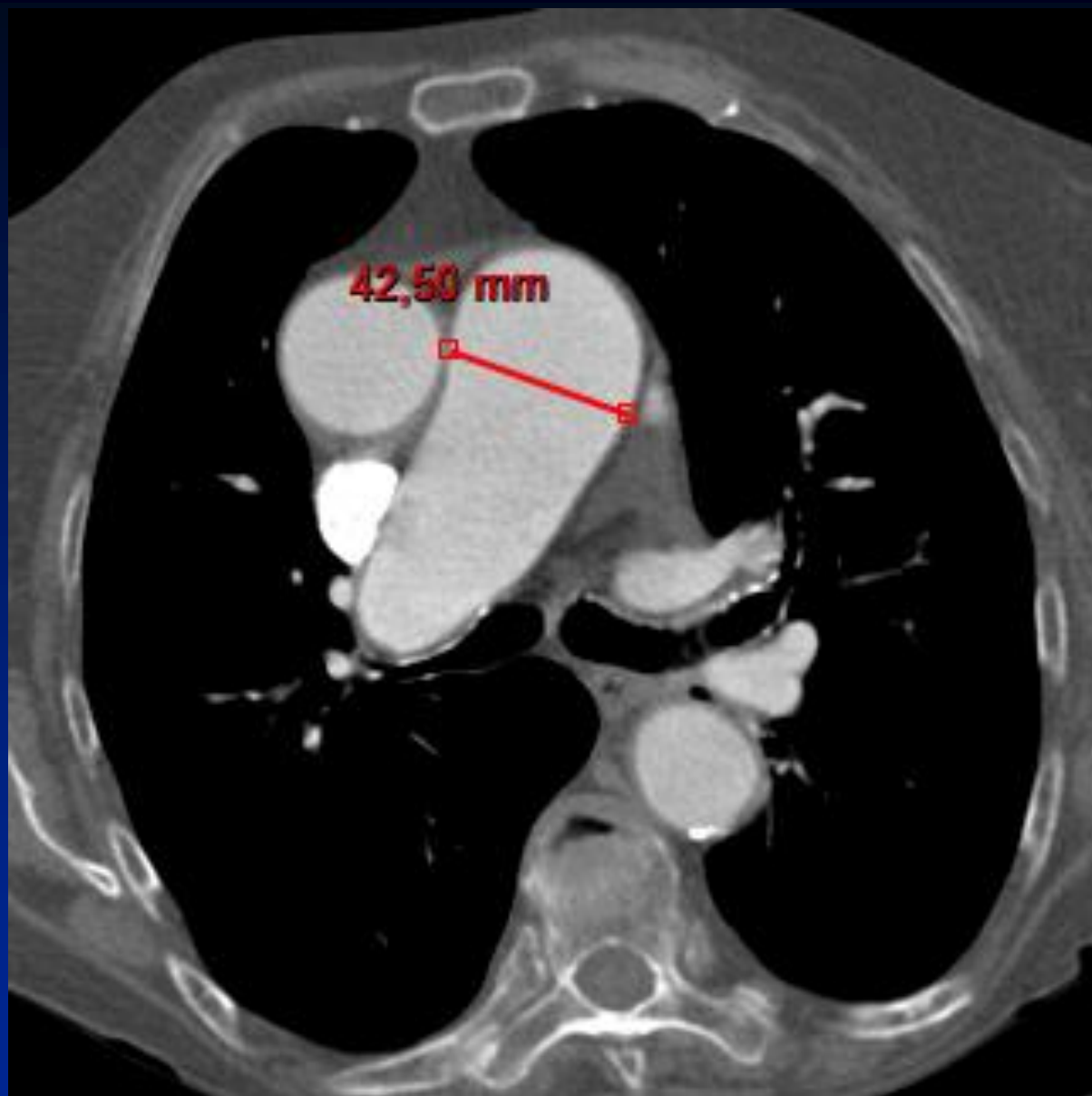

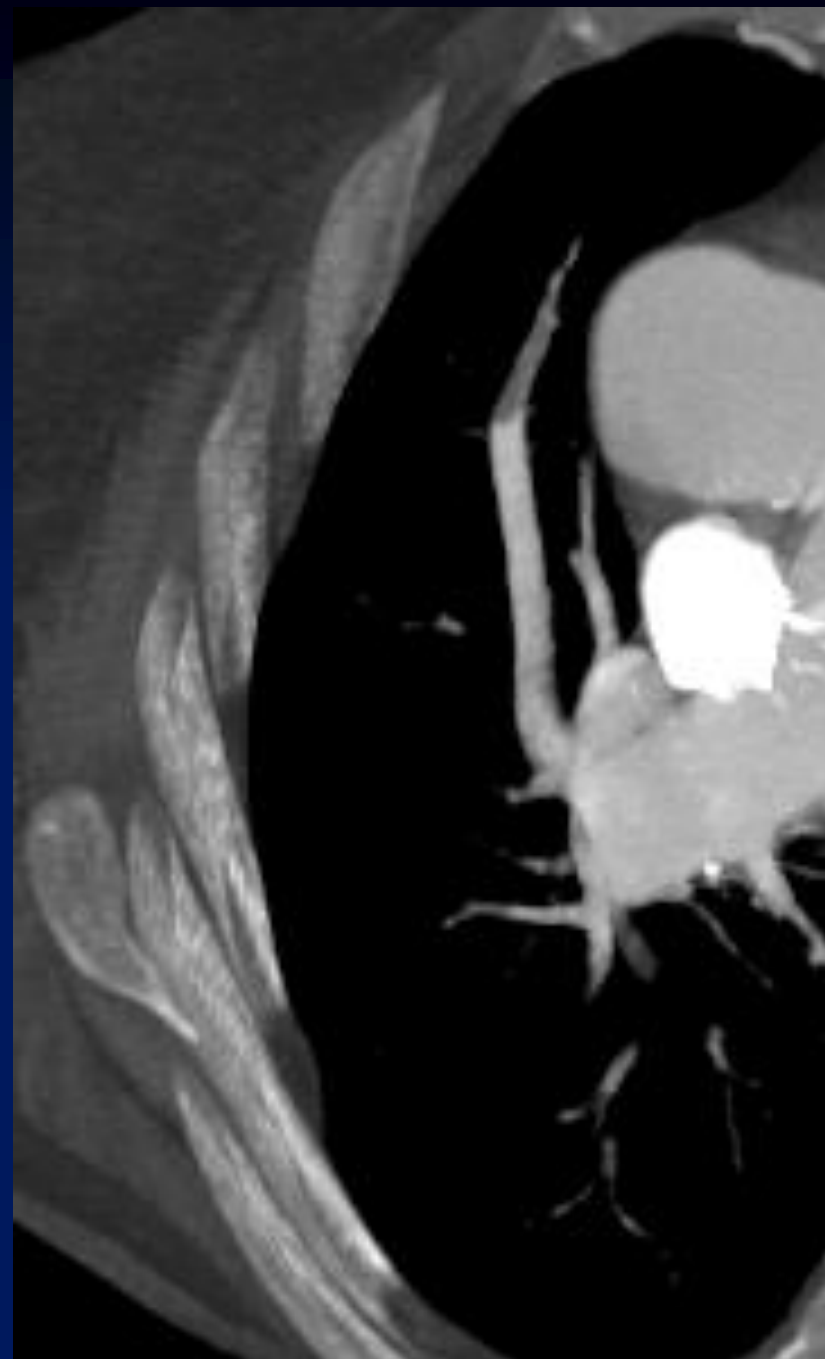

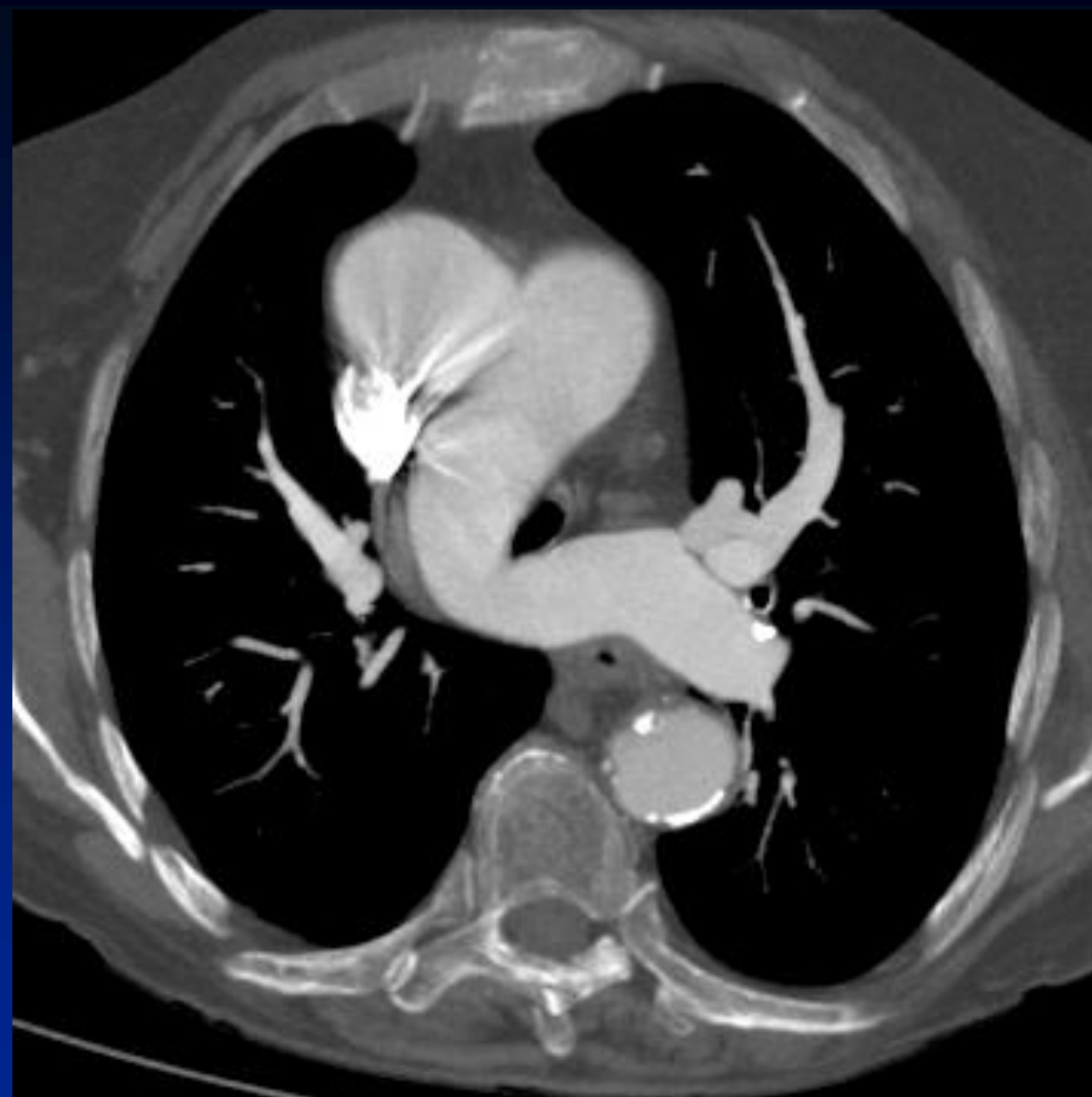

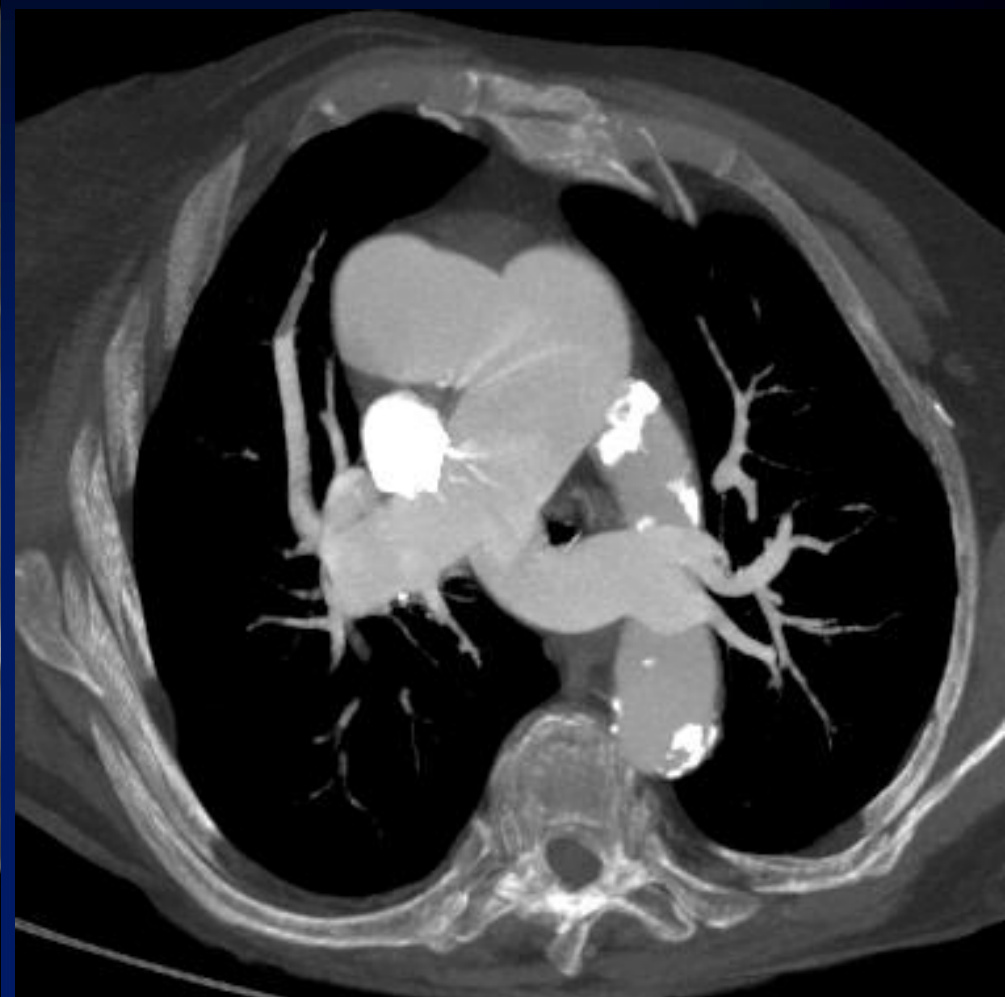

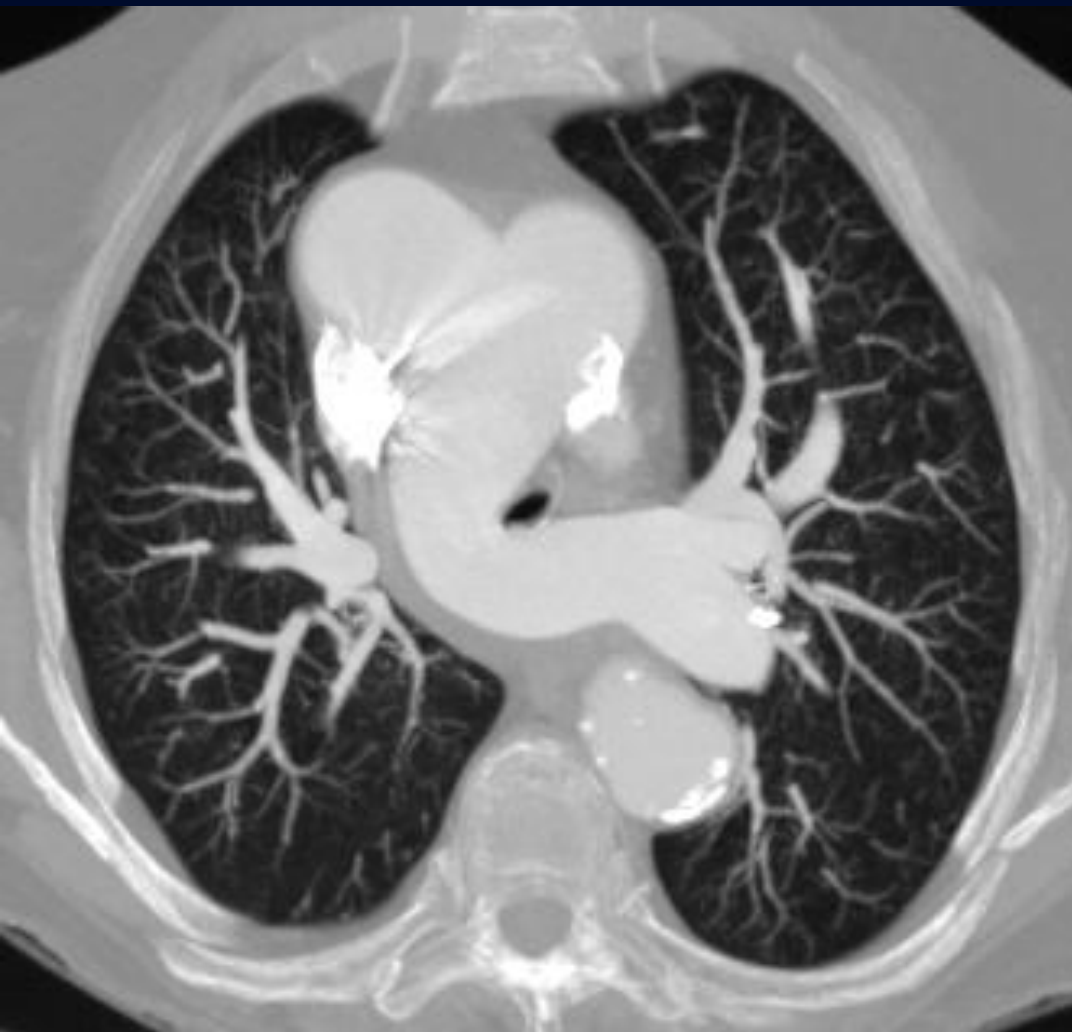

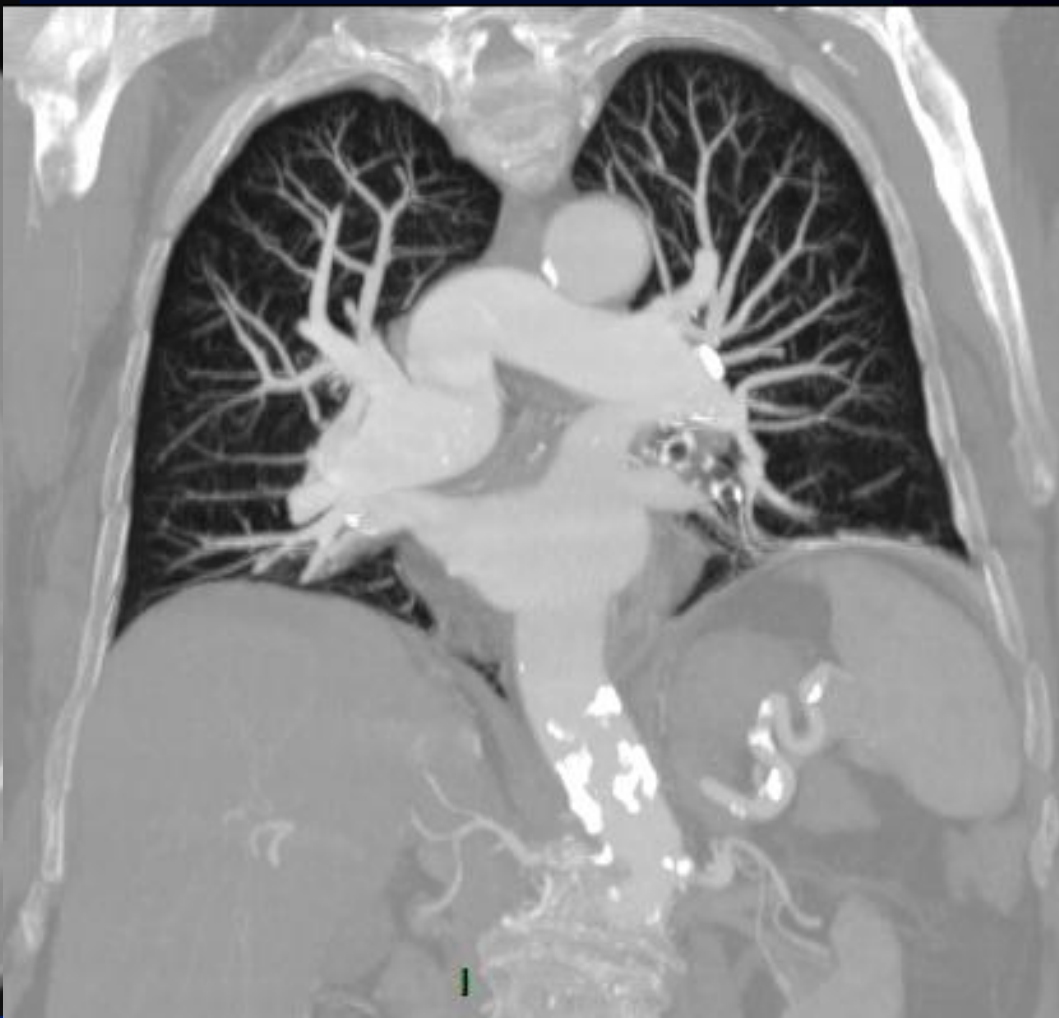

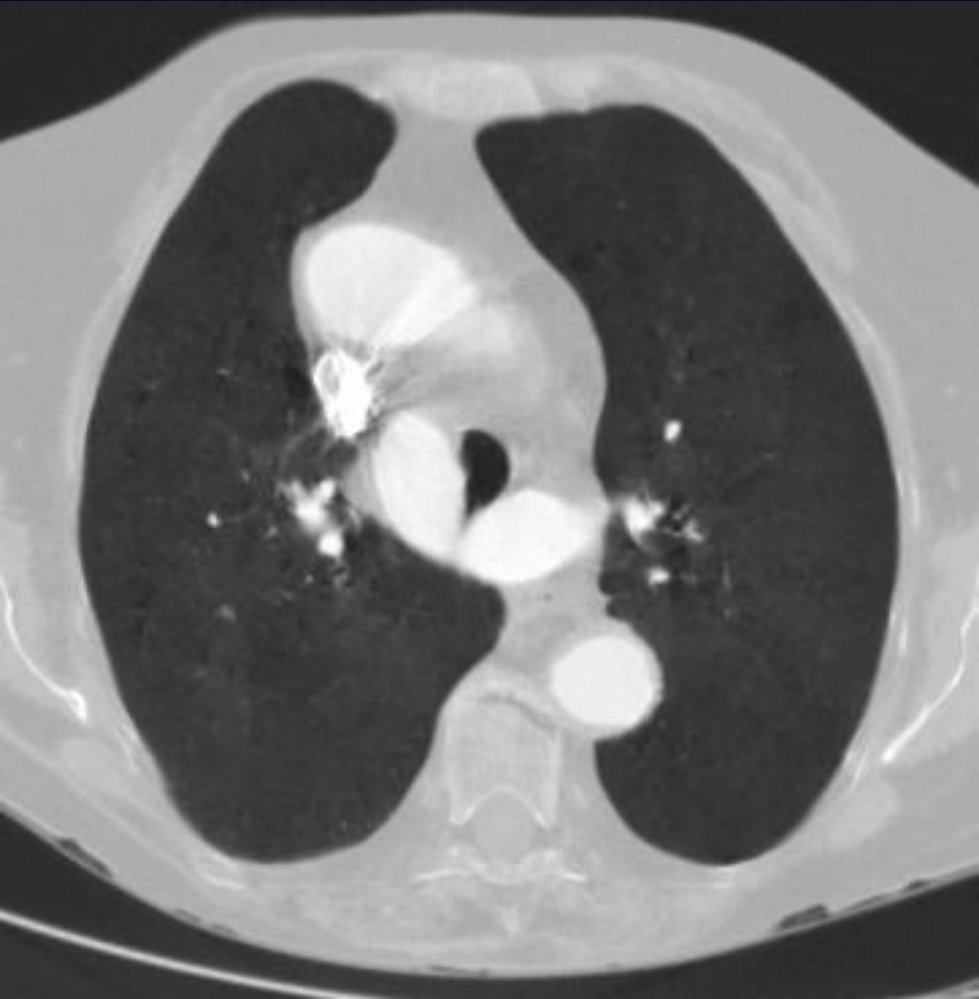

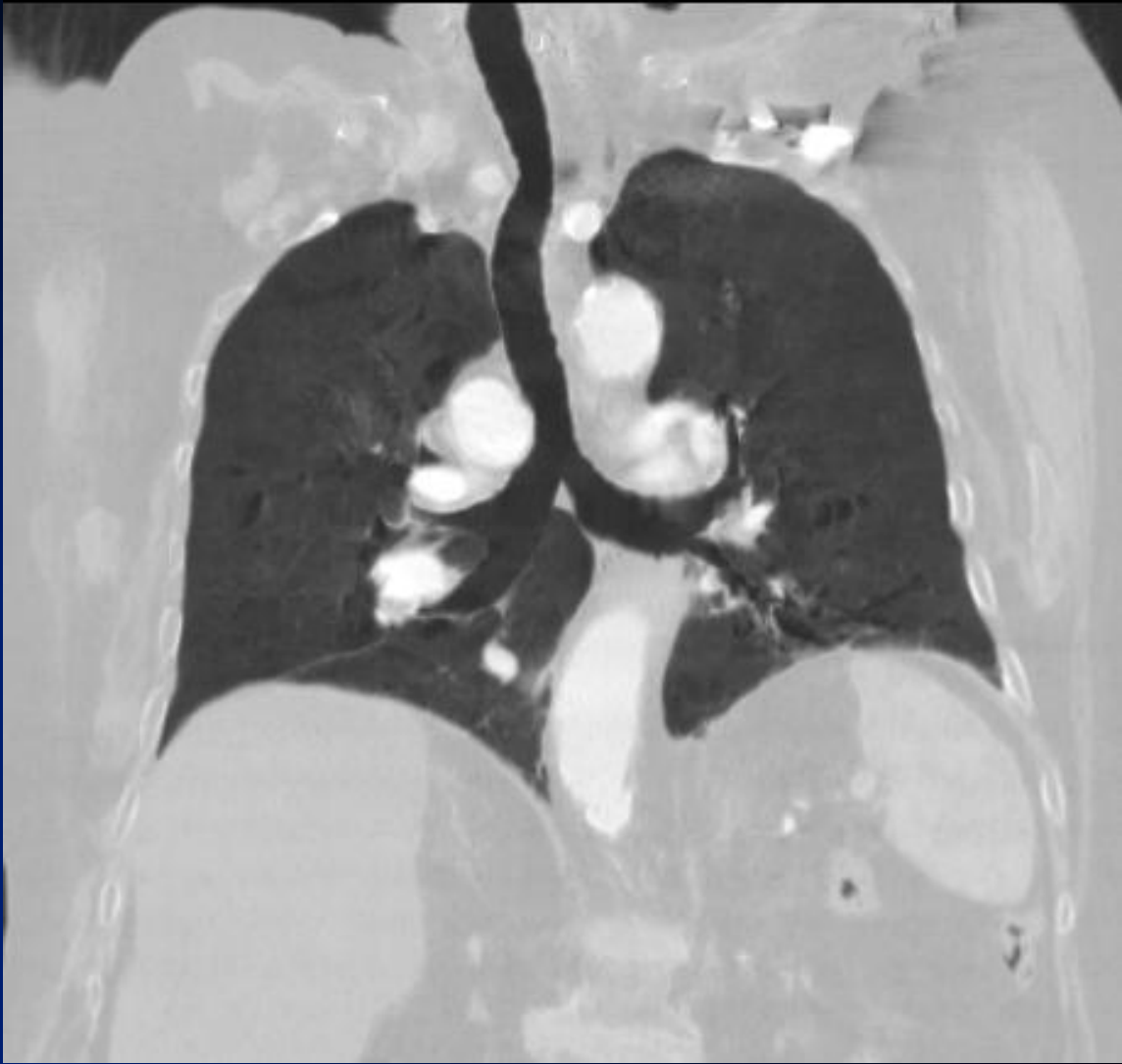

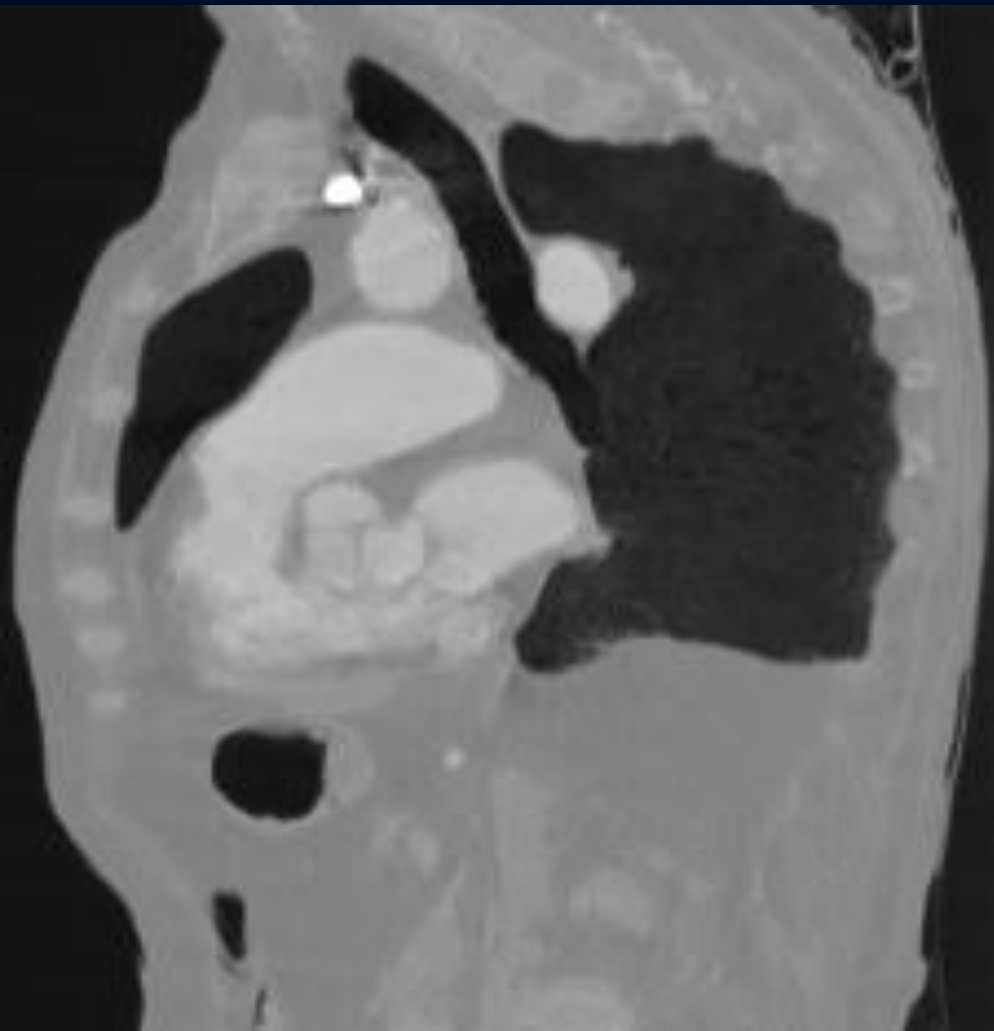

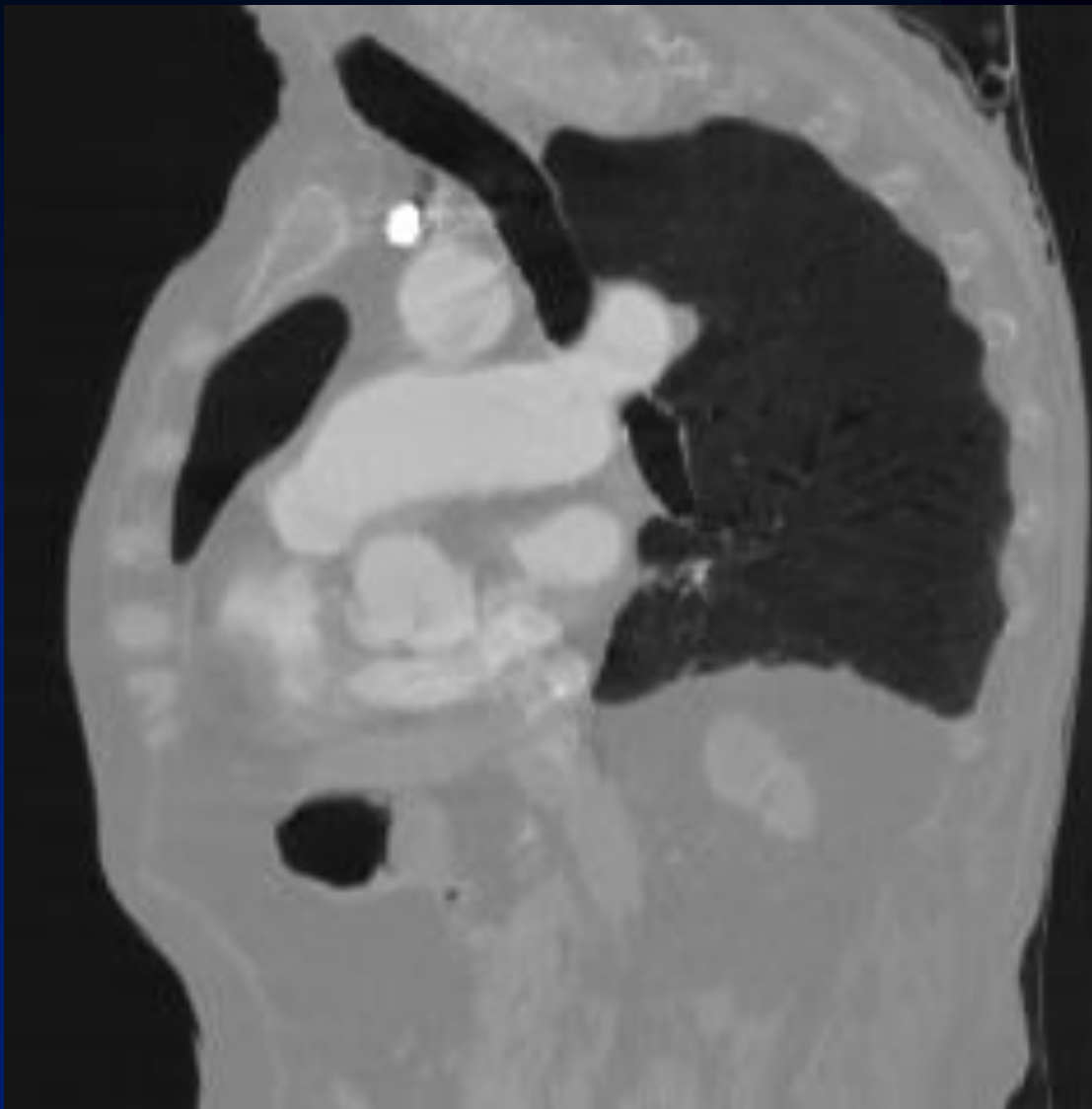

Diagnostic ?

Diagnostic

Embolie pulmonaire

HTAP

Sling de l'artère pulmonaire