M EL HAJJAM
P LACOMBE

- ☐ Patient de 70 ans
- ☐ HTA
- ☐ Surveillance d'une maladie









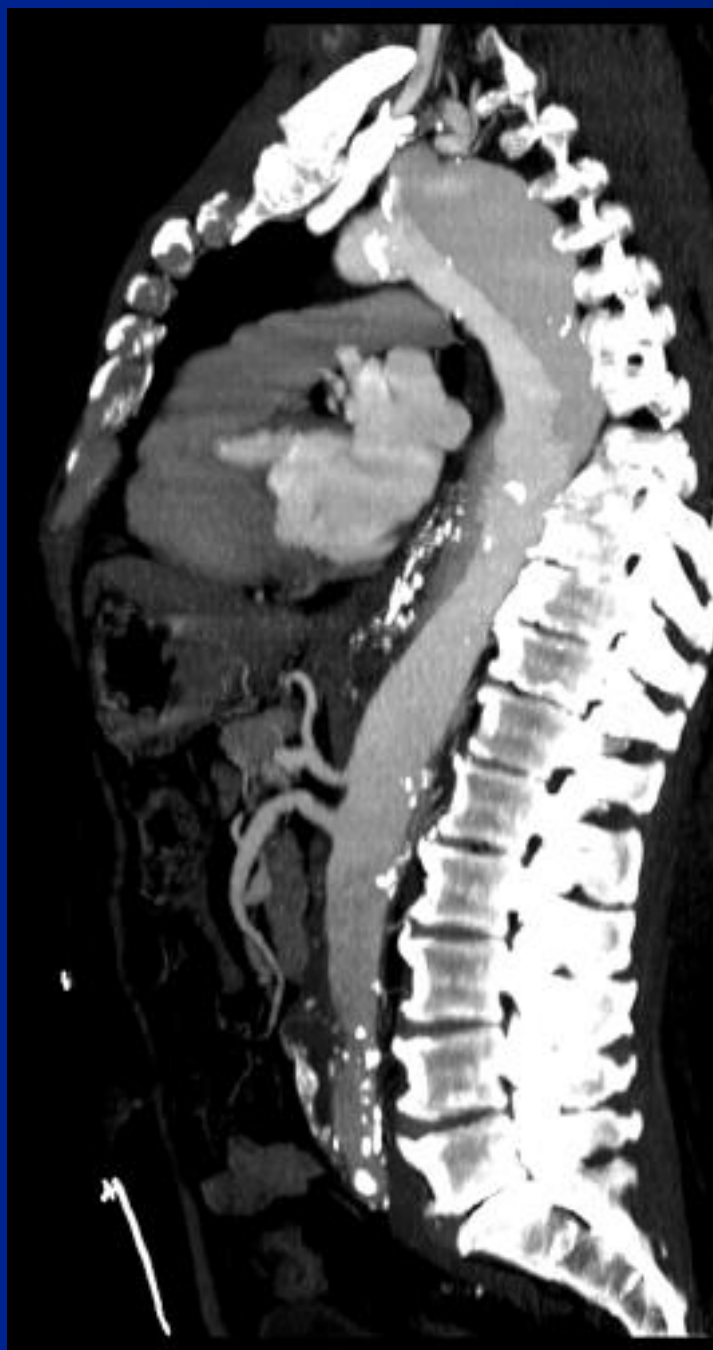

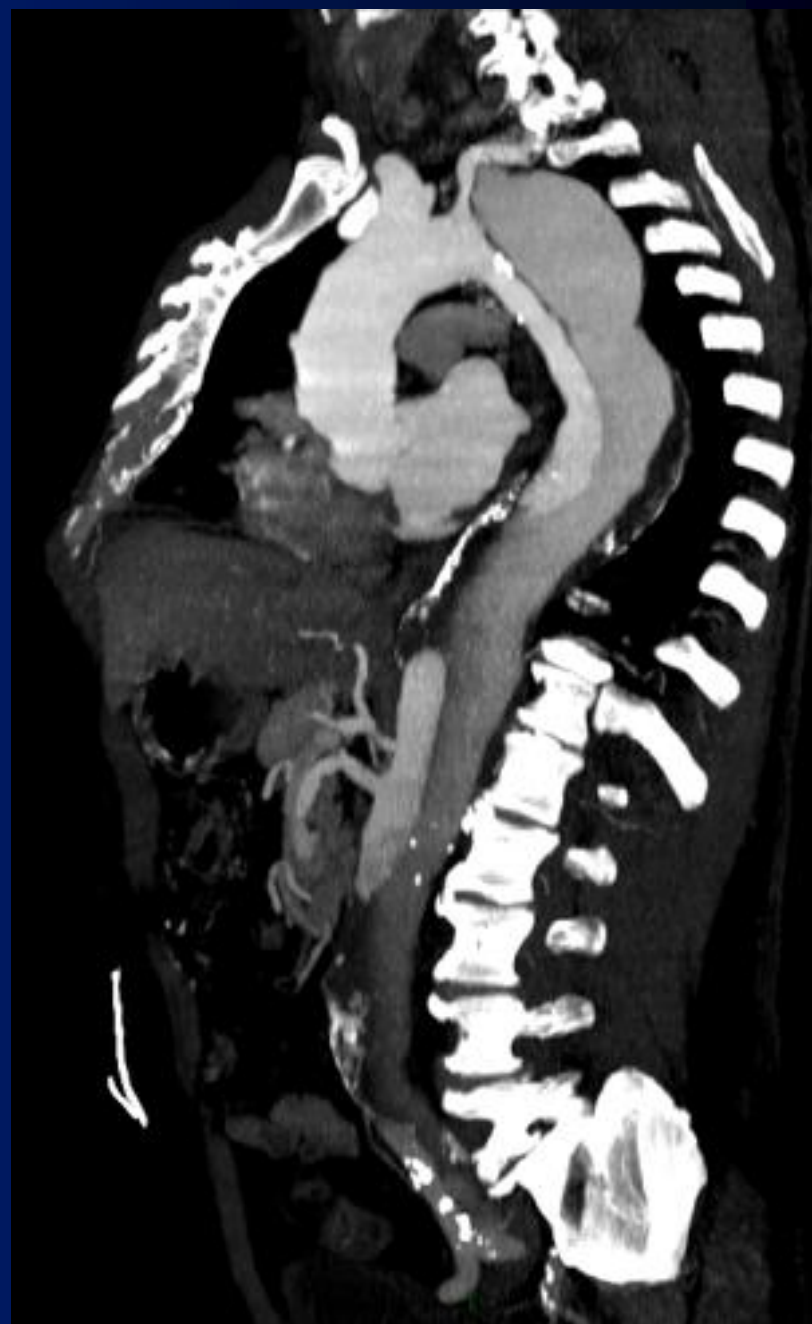

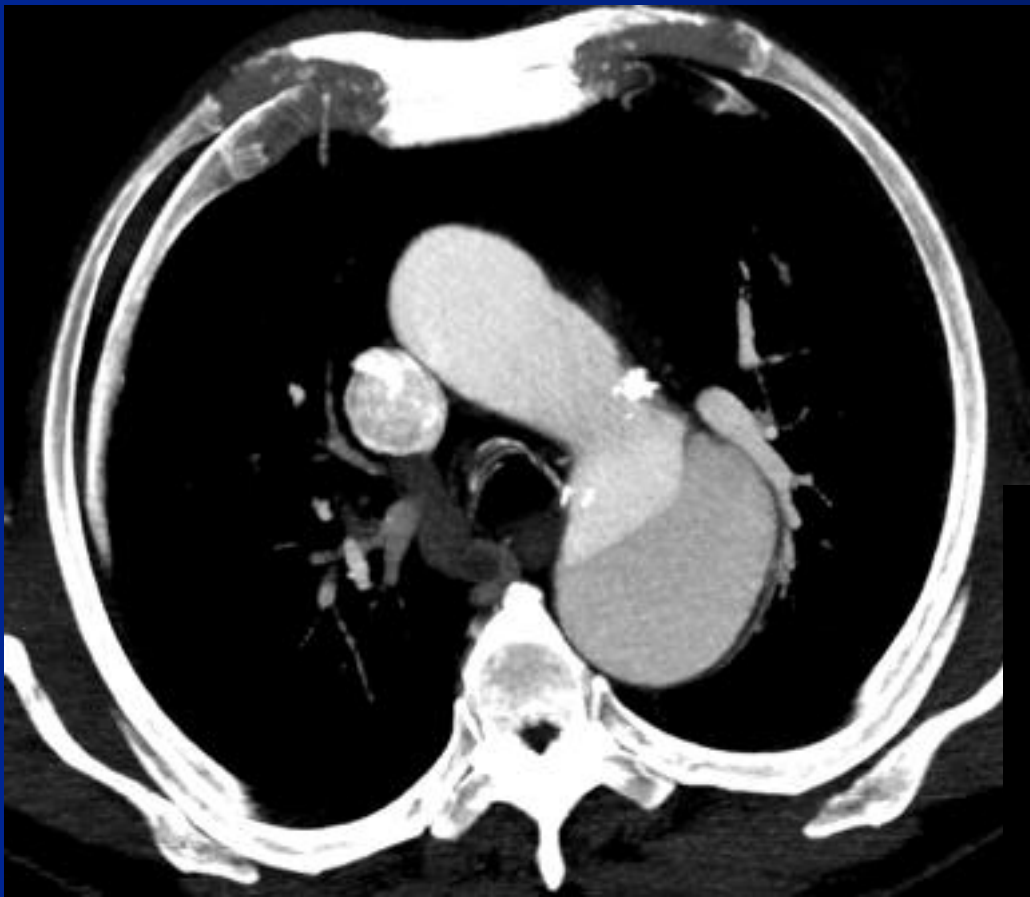

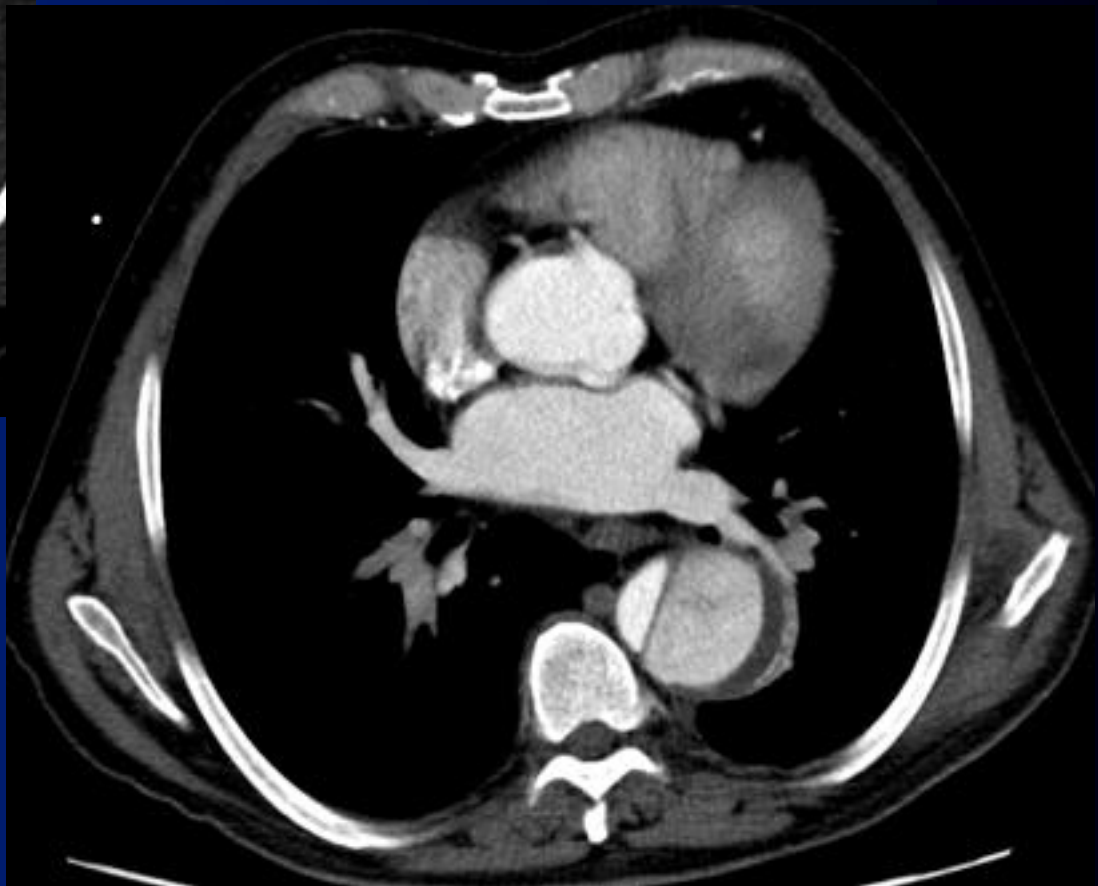

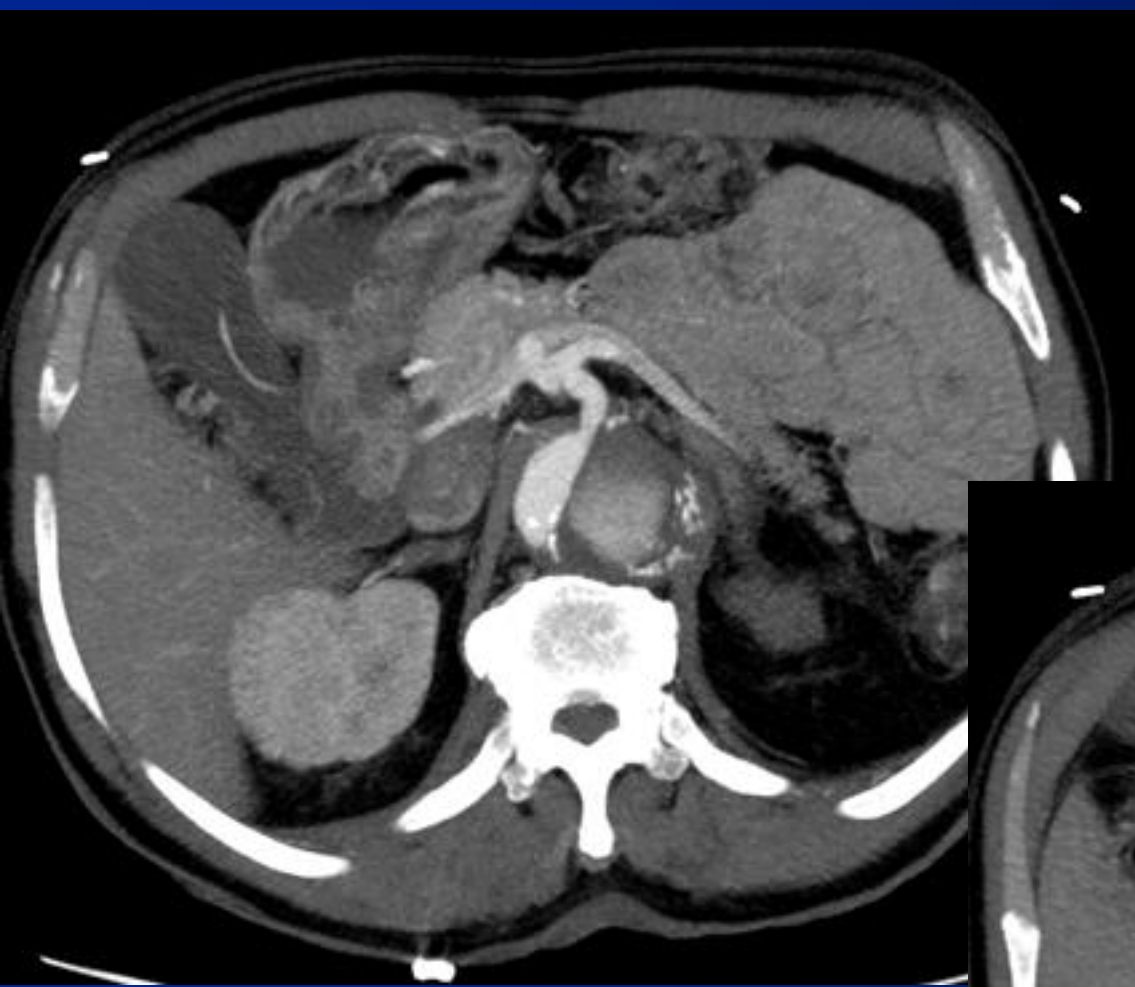

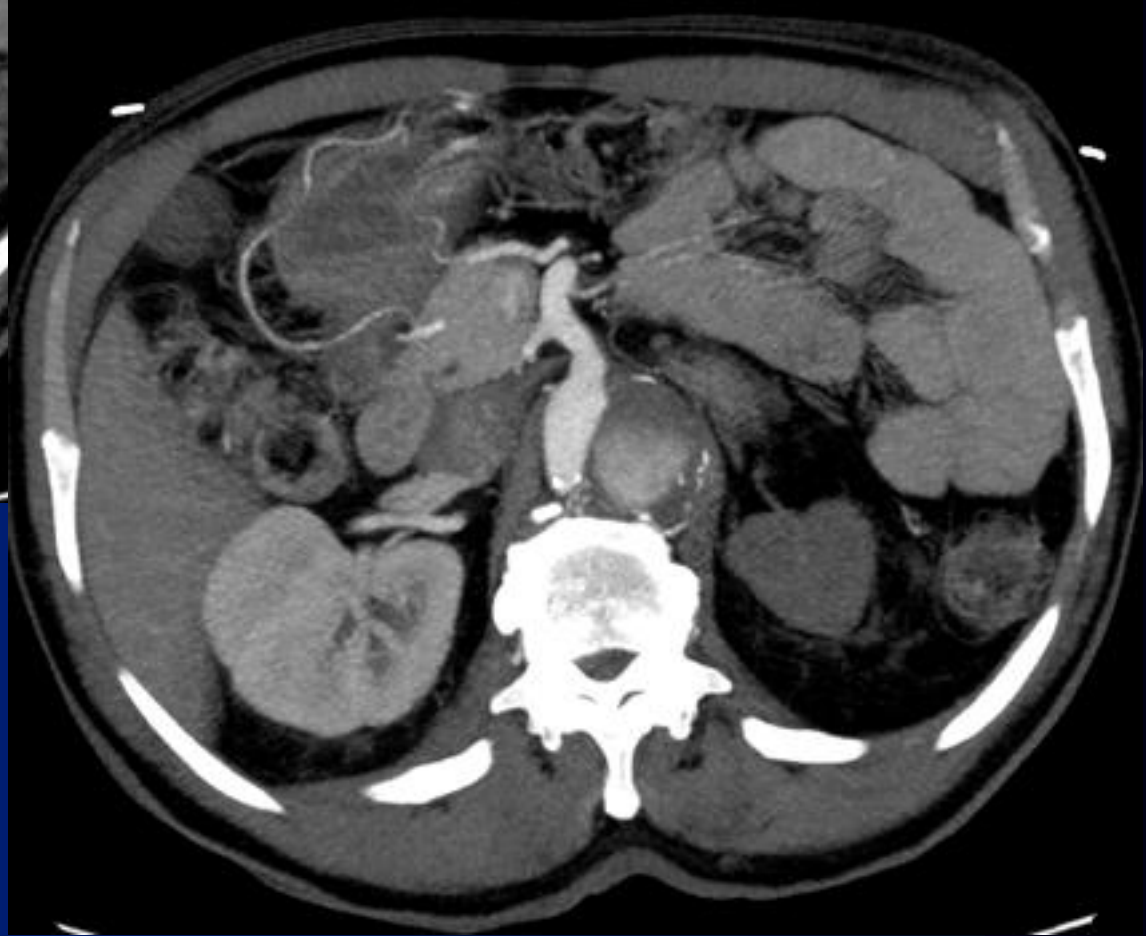

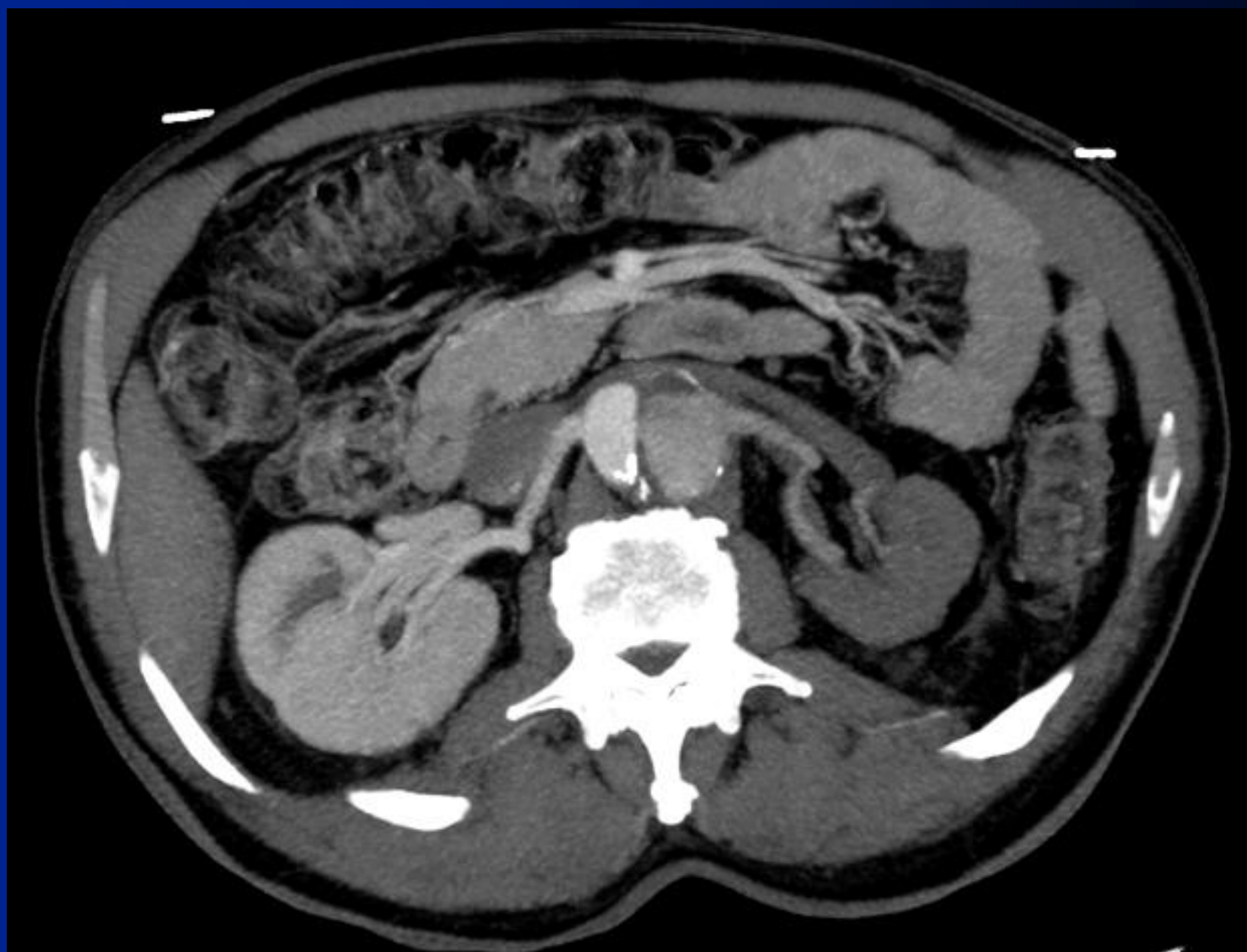

Diagnostic ?

Dissection aortique chronique Type B

Faux chenal **circulant & anévrysmal**

Traitement ?

Programme thérapeutique

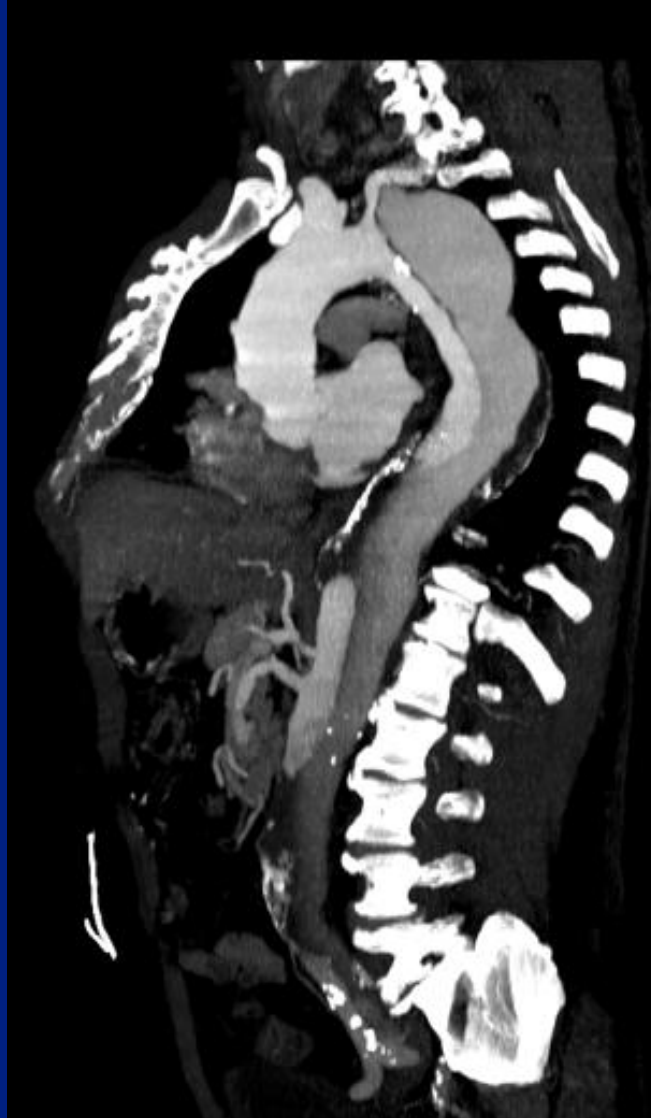

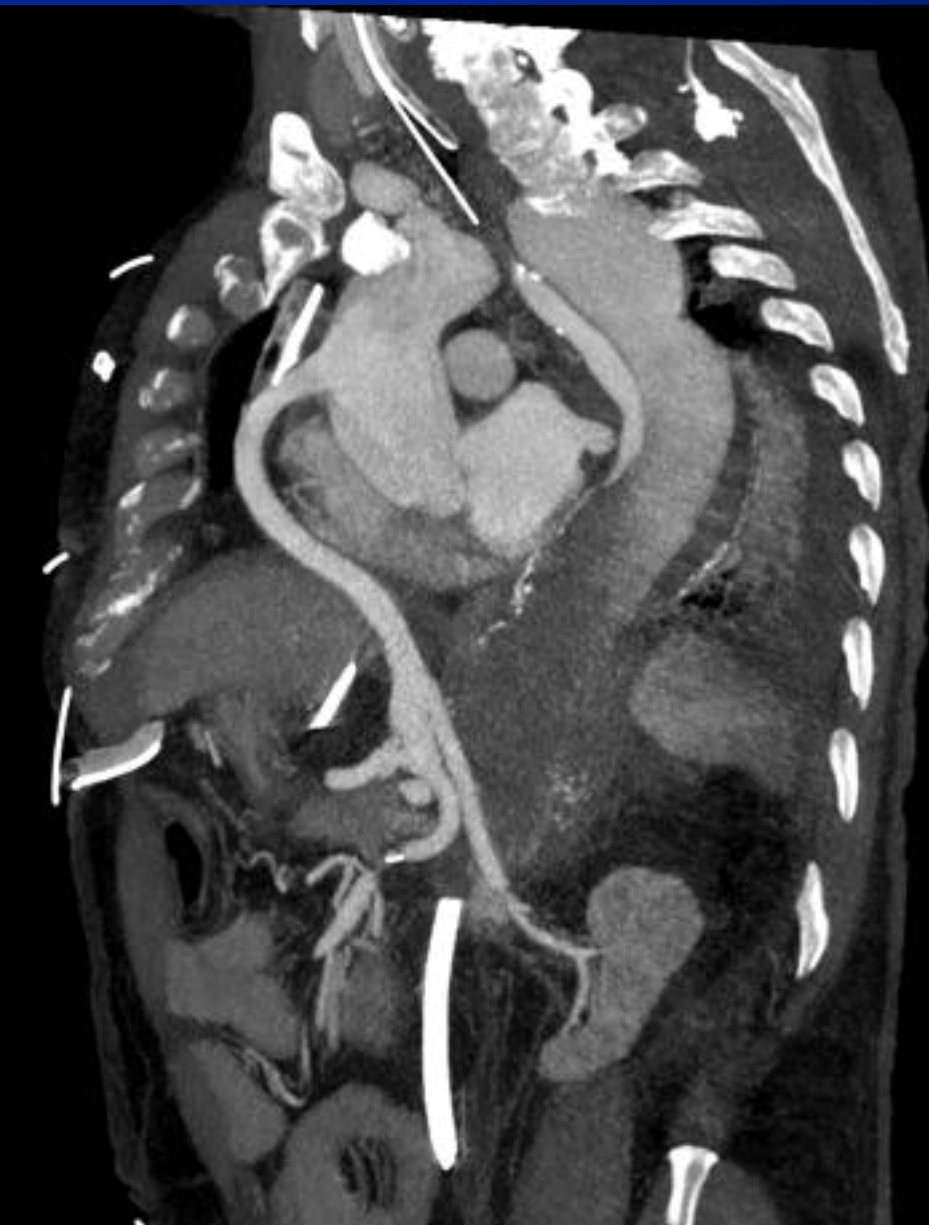

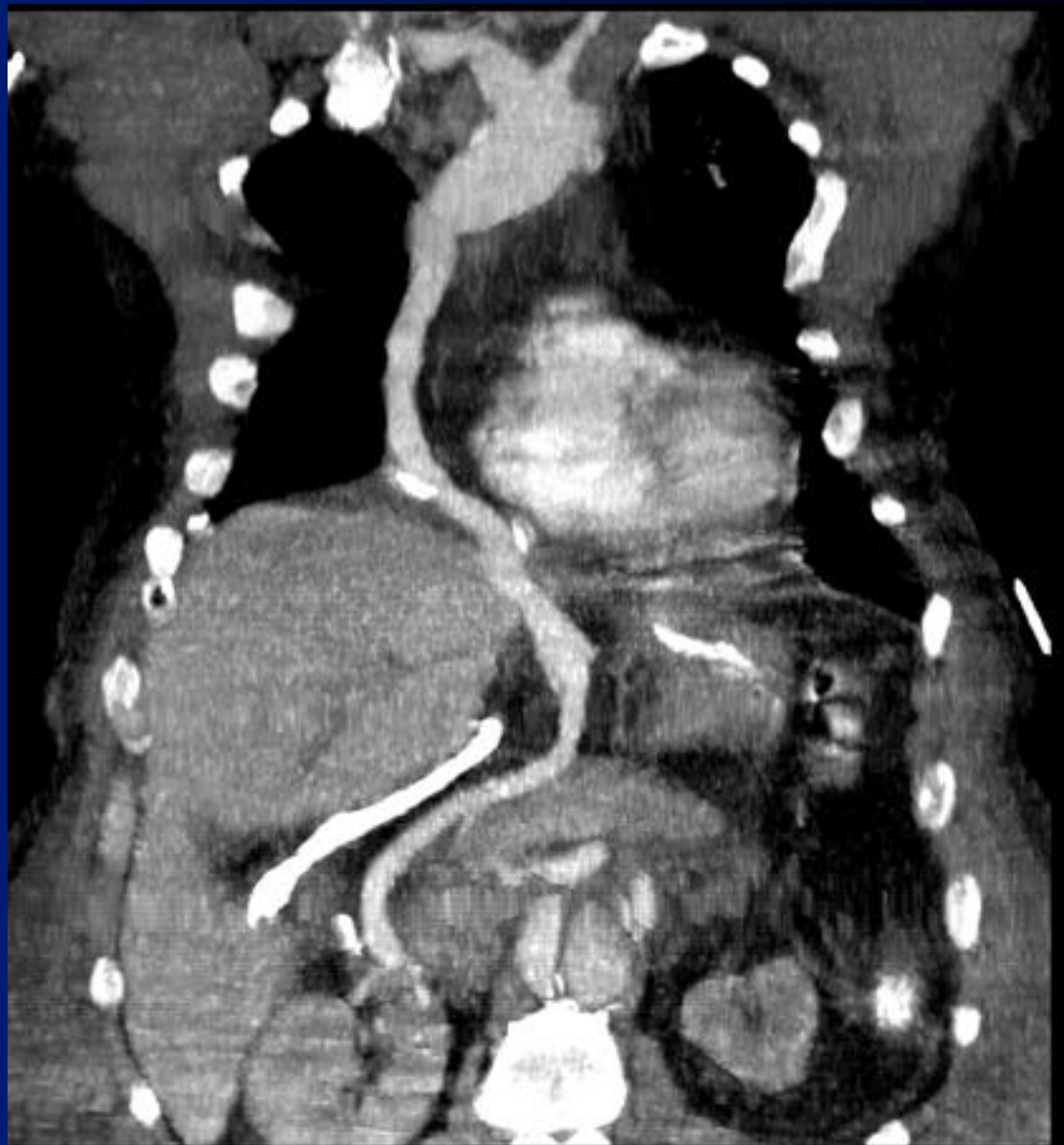

Episode 1

Episode 2



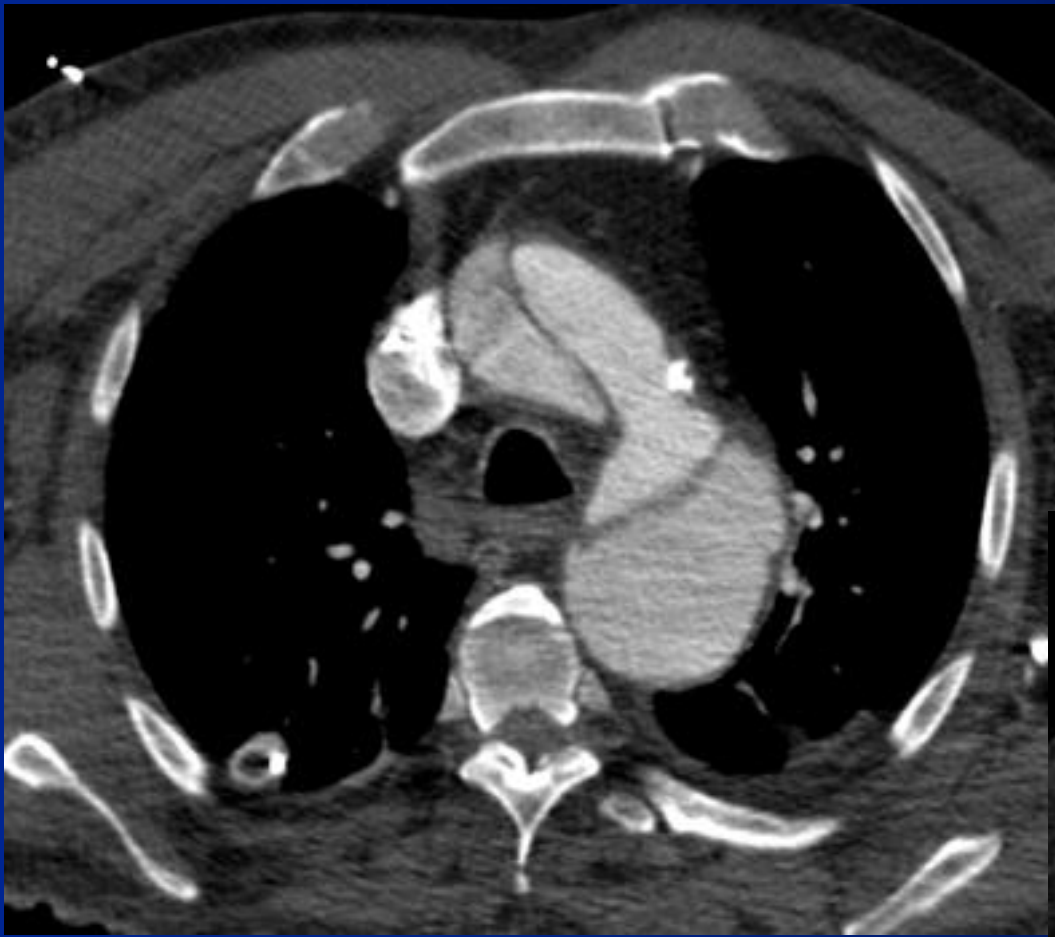

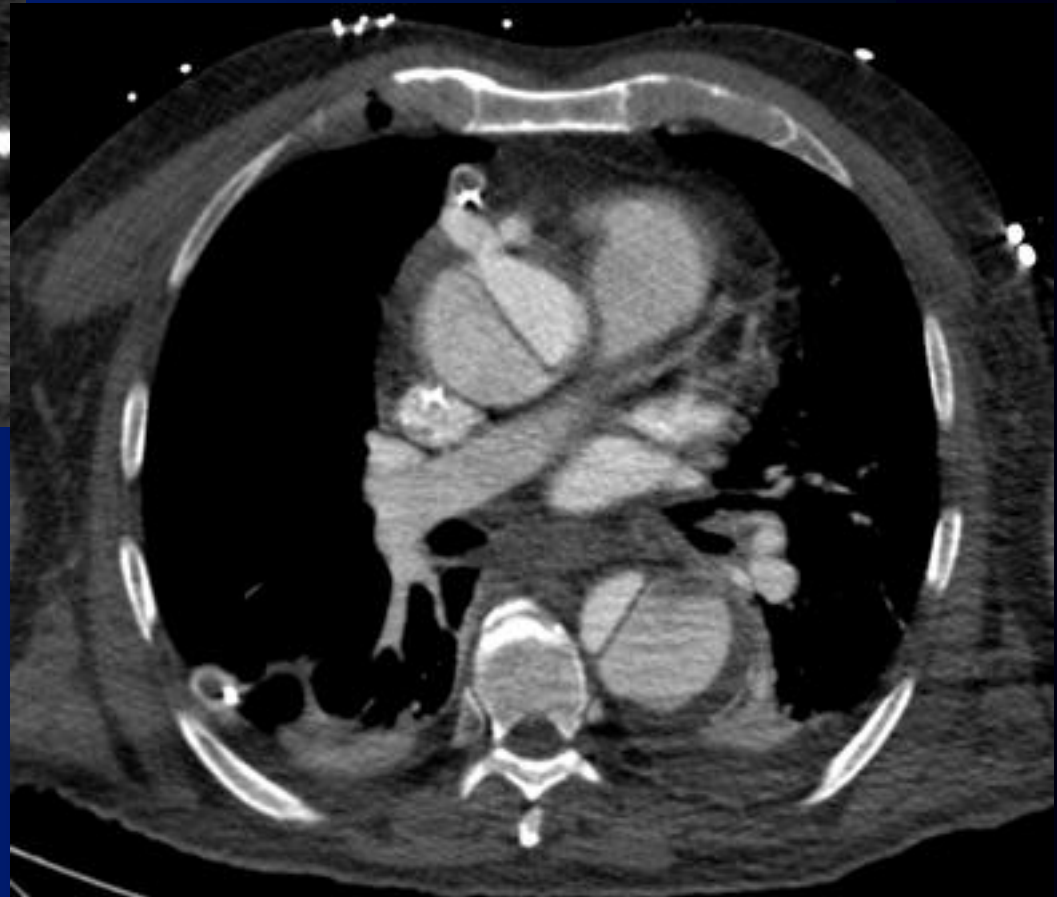

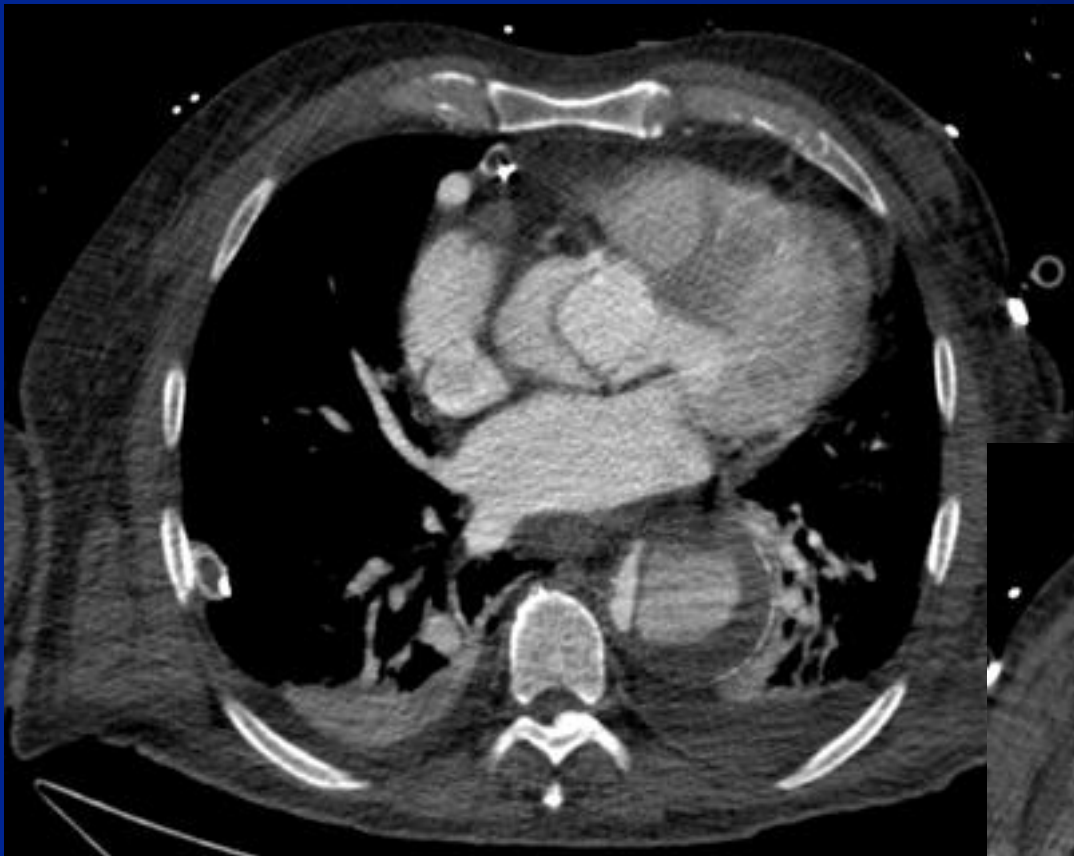

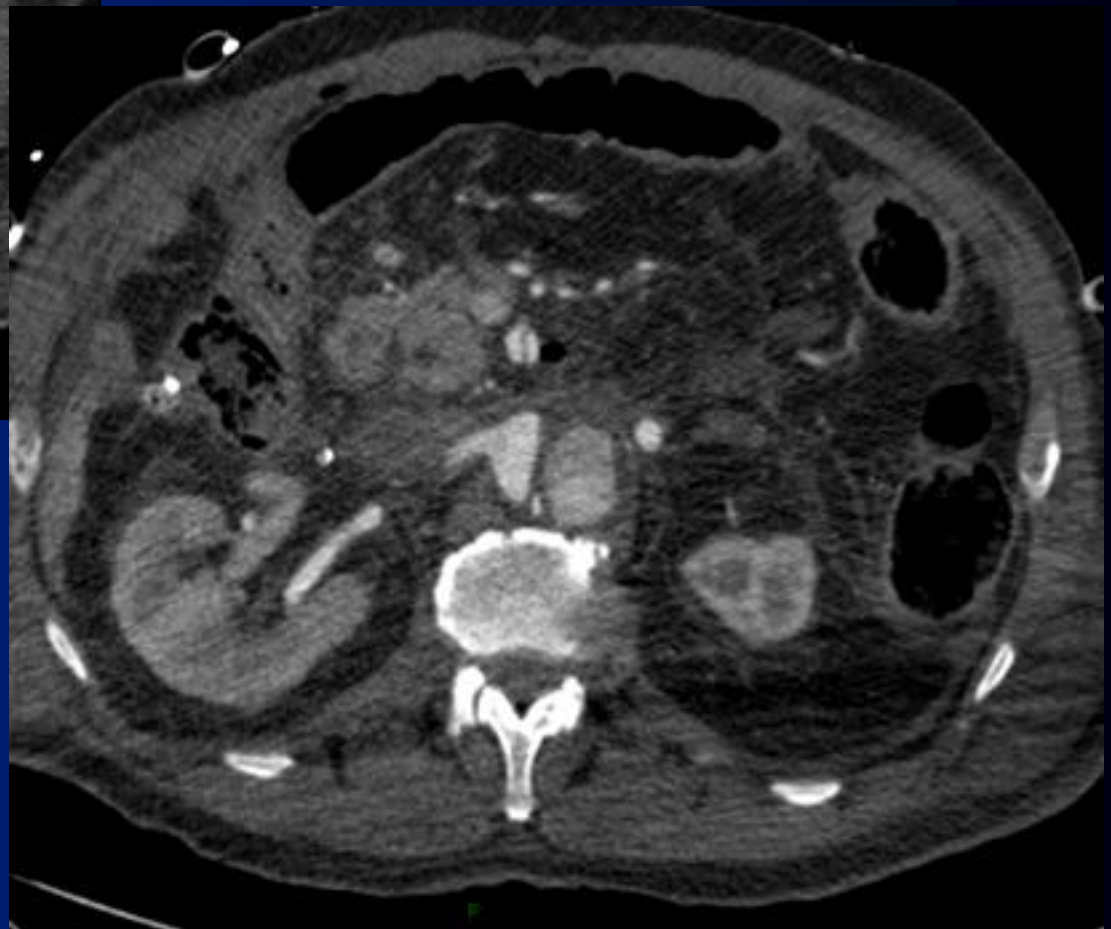

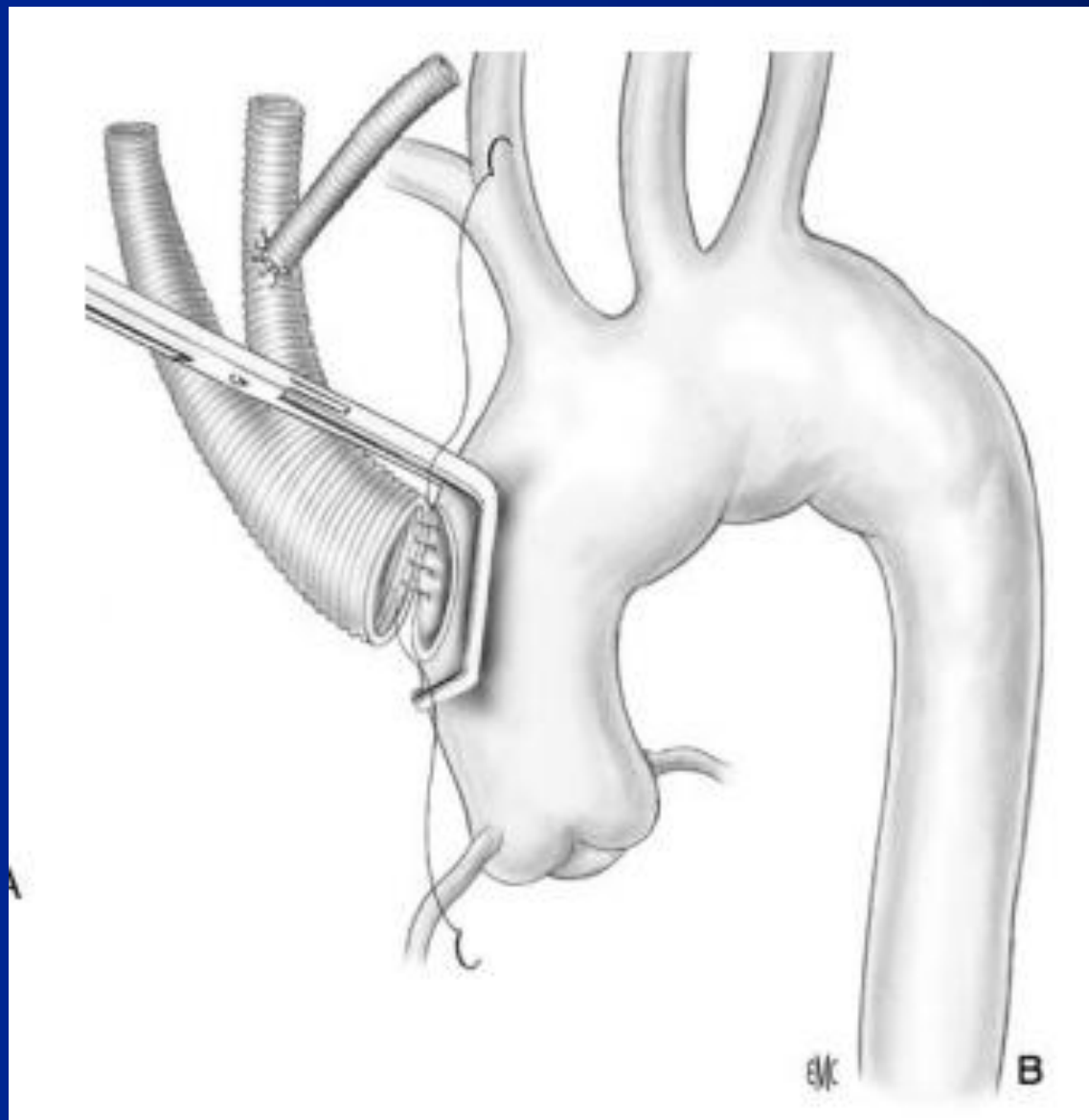

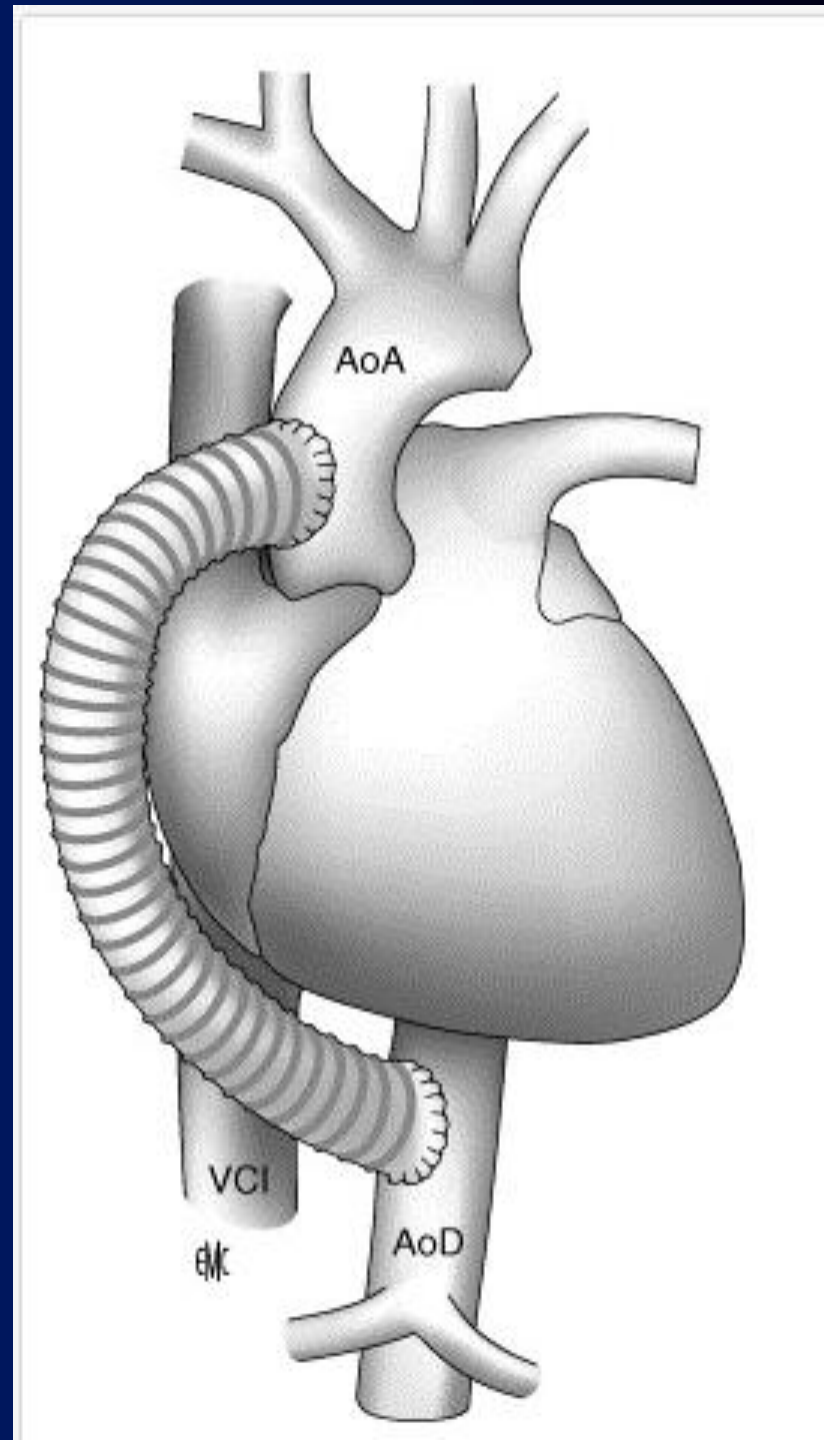

Episode 3







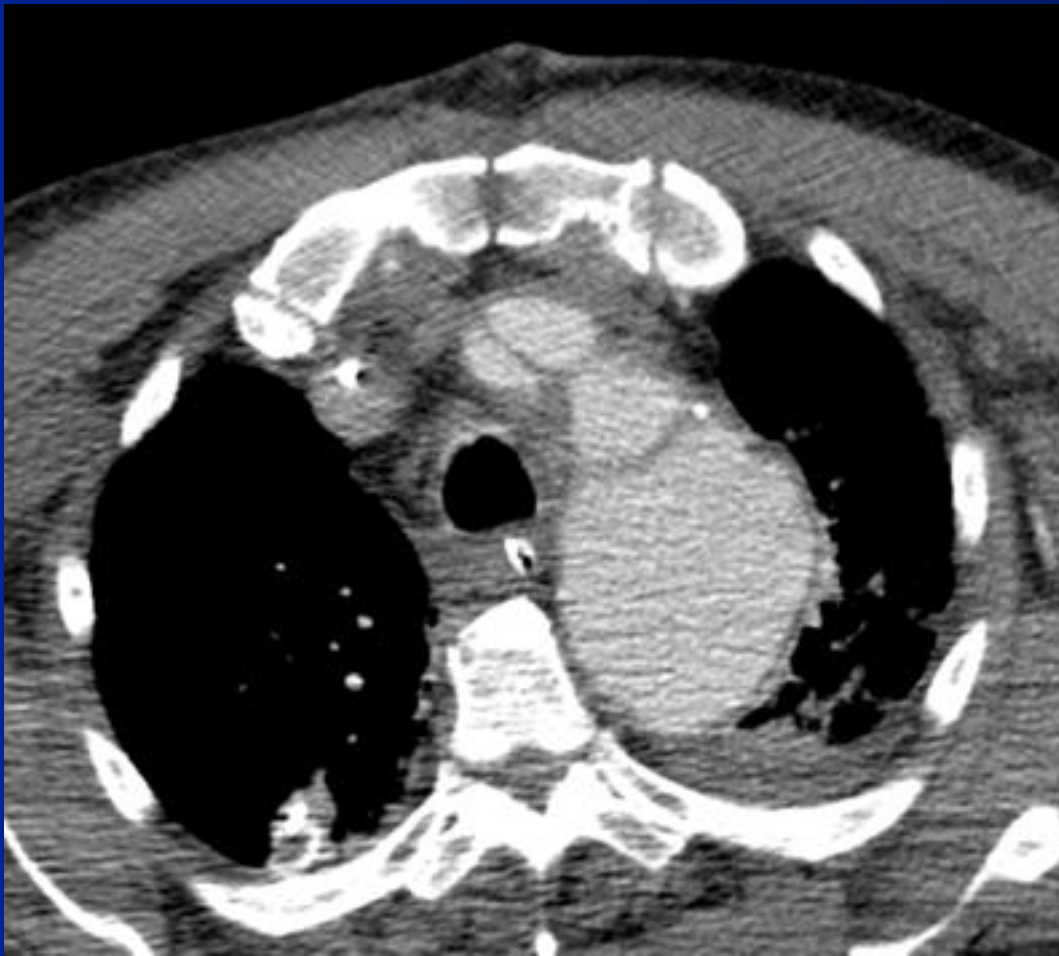

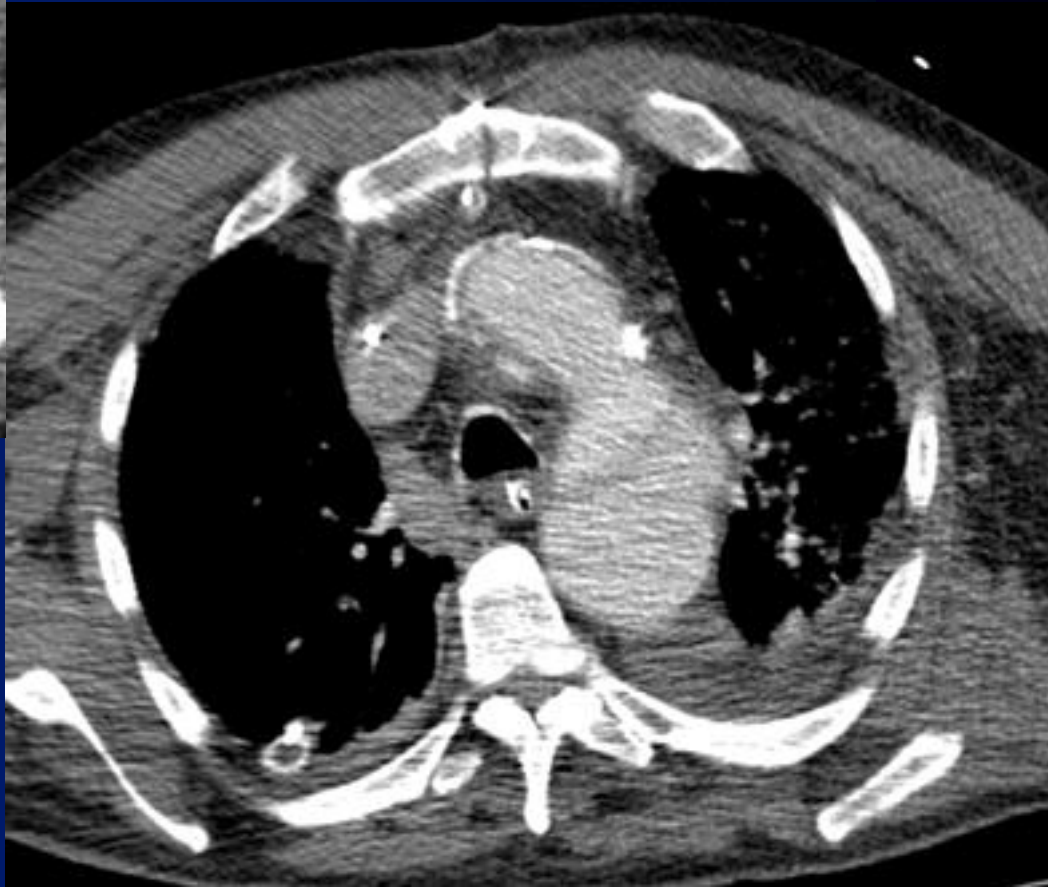

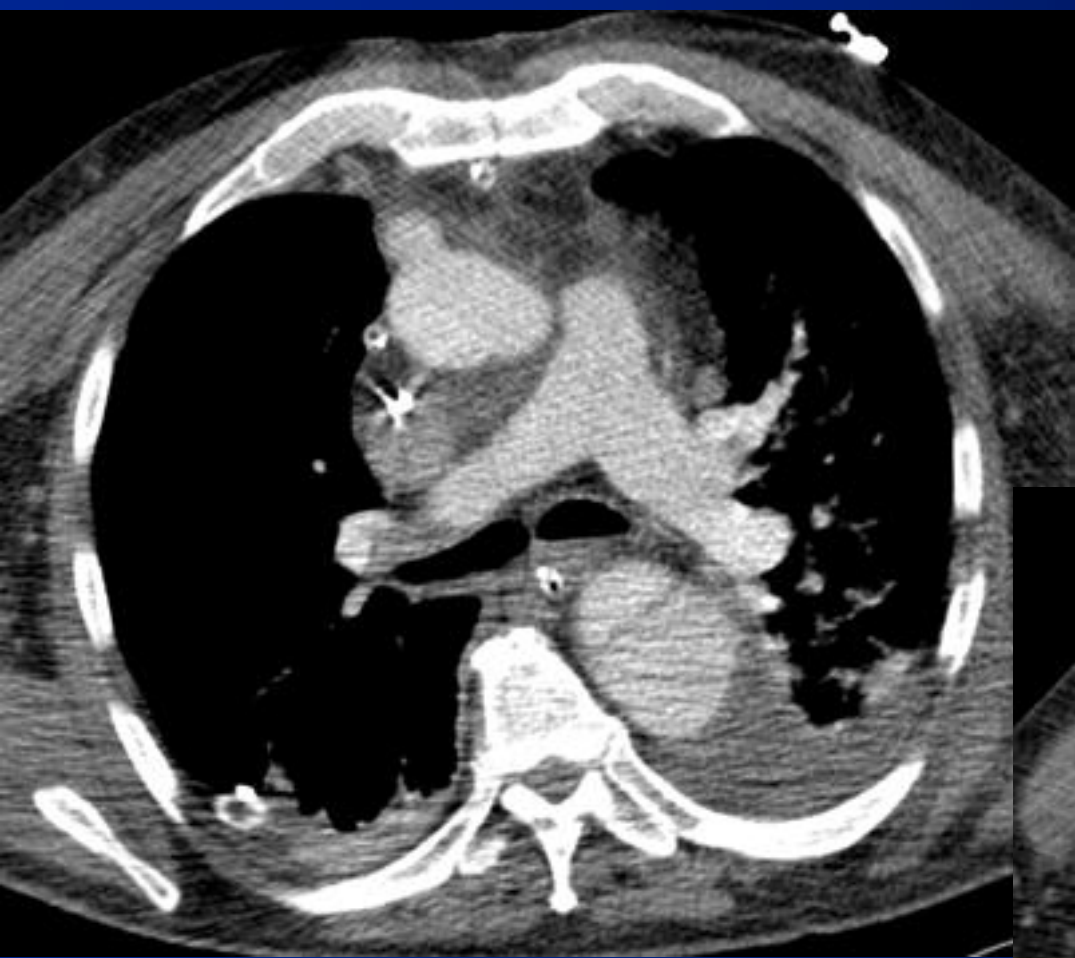

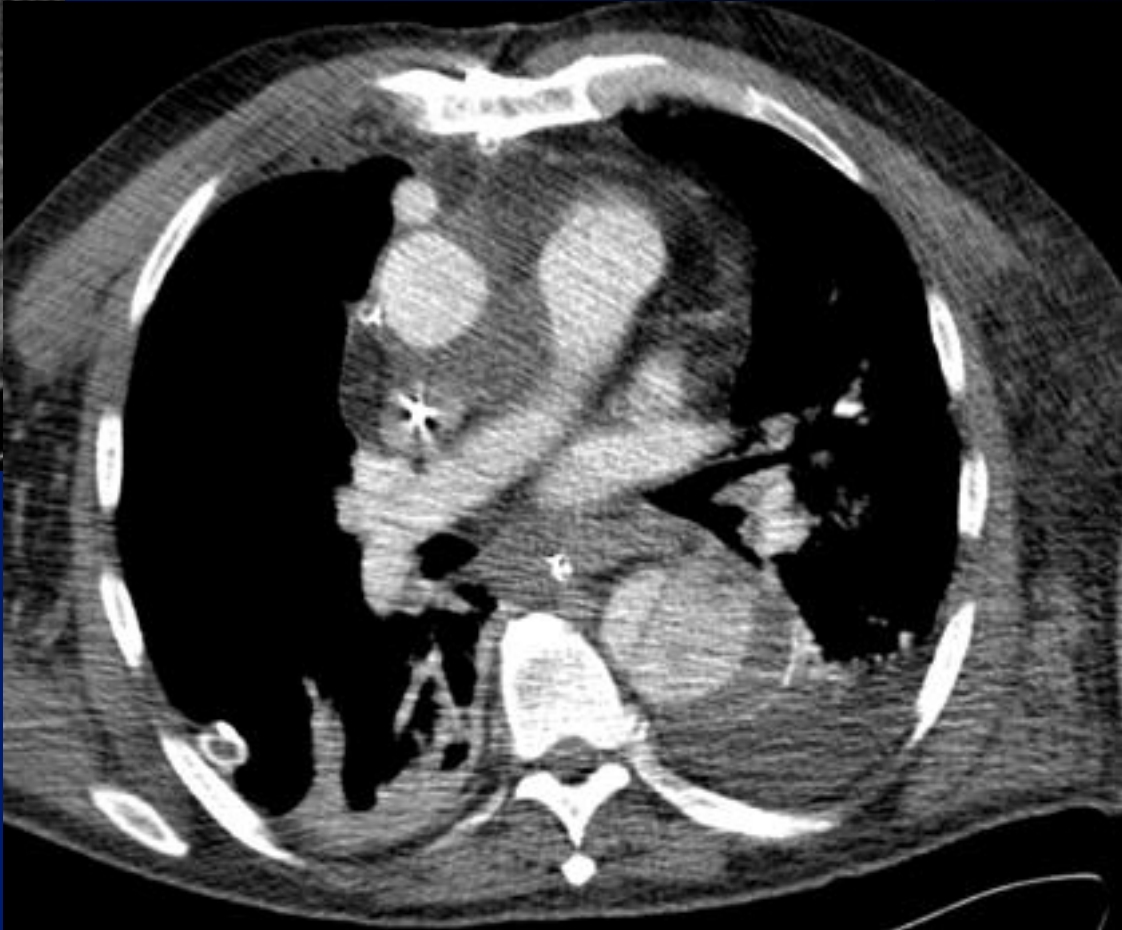

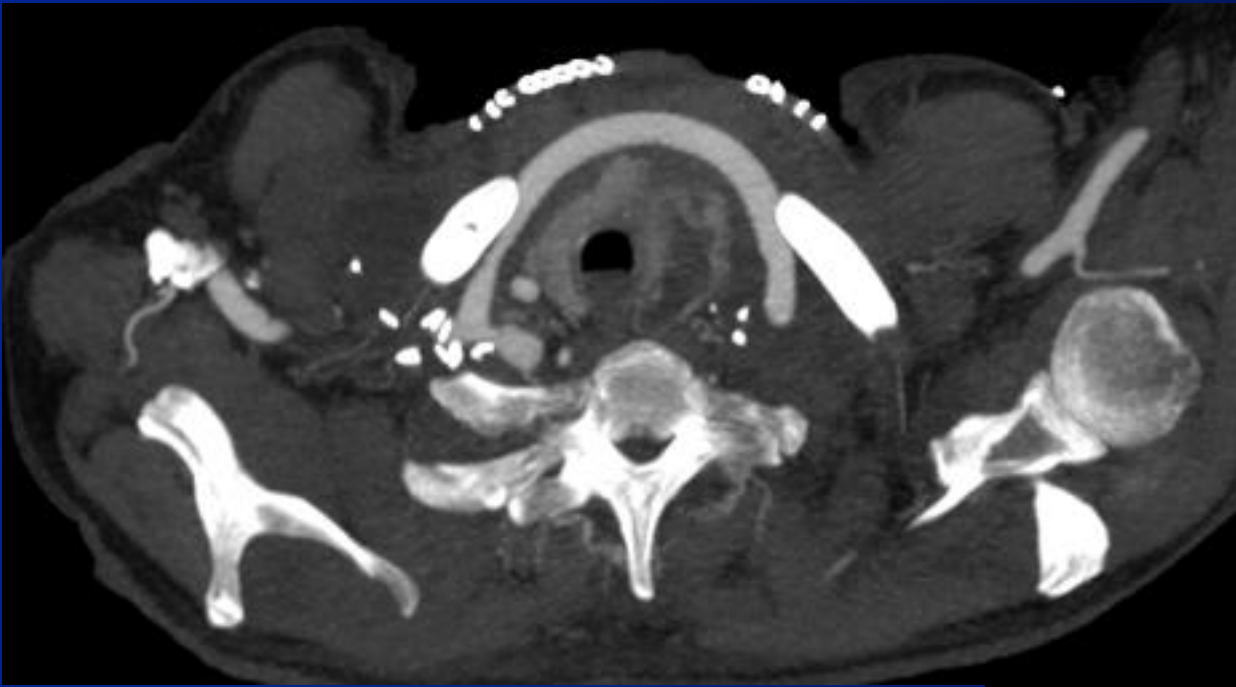

Episode 4





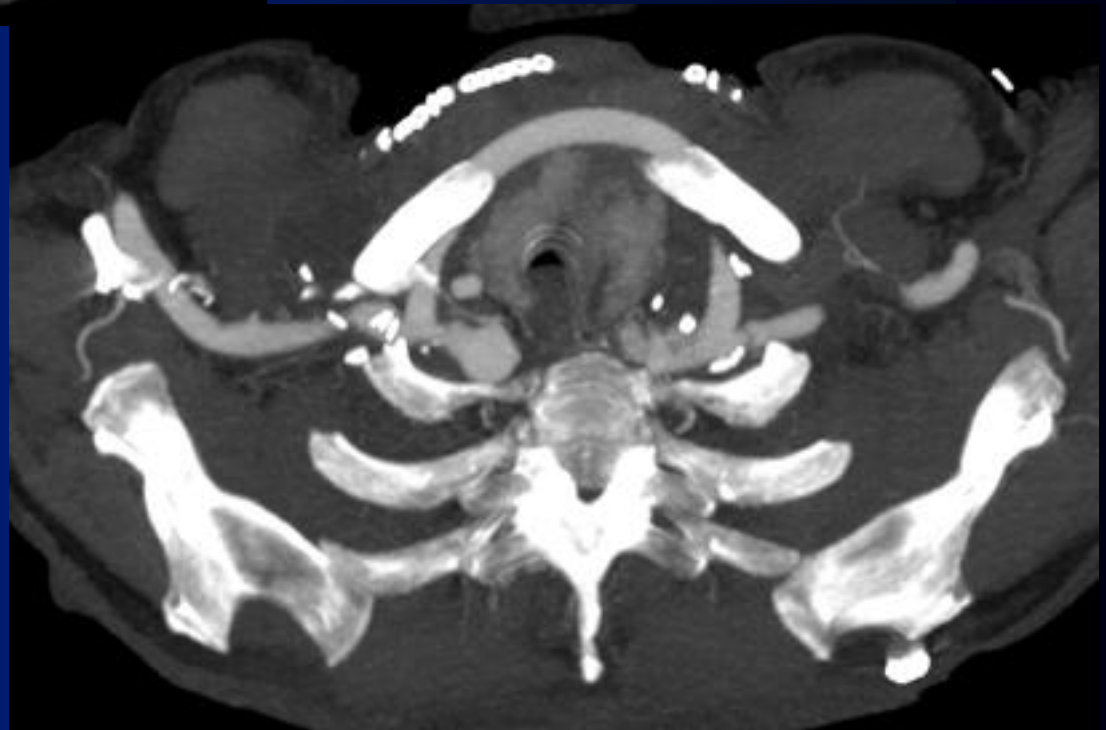

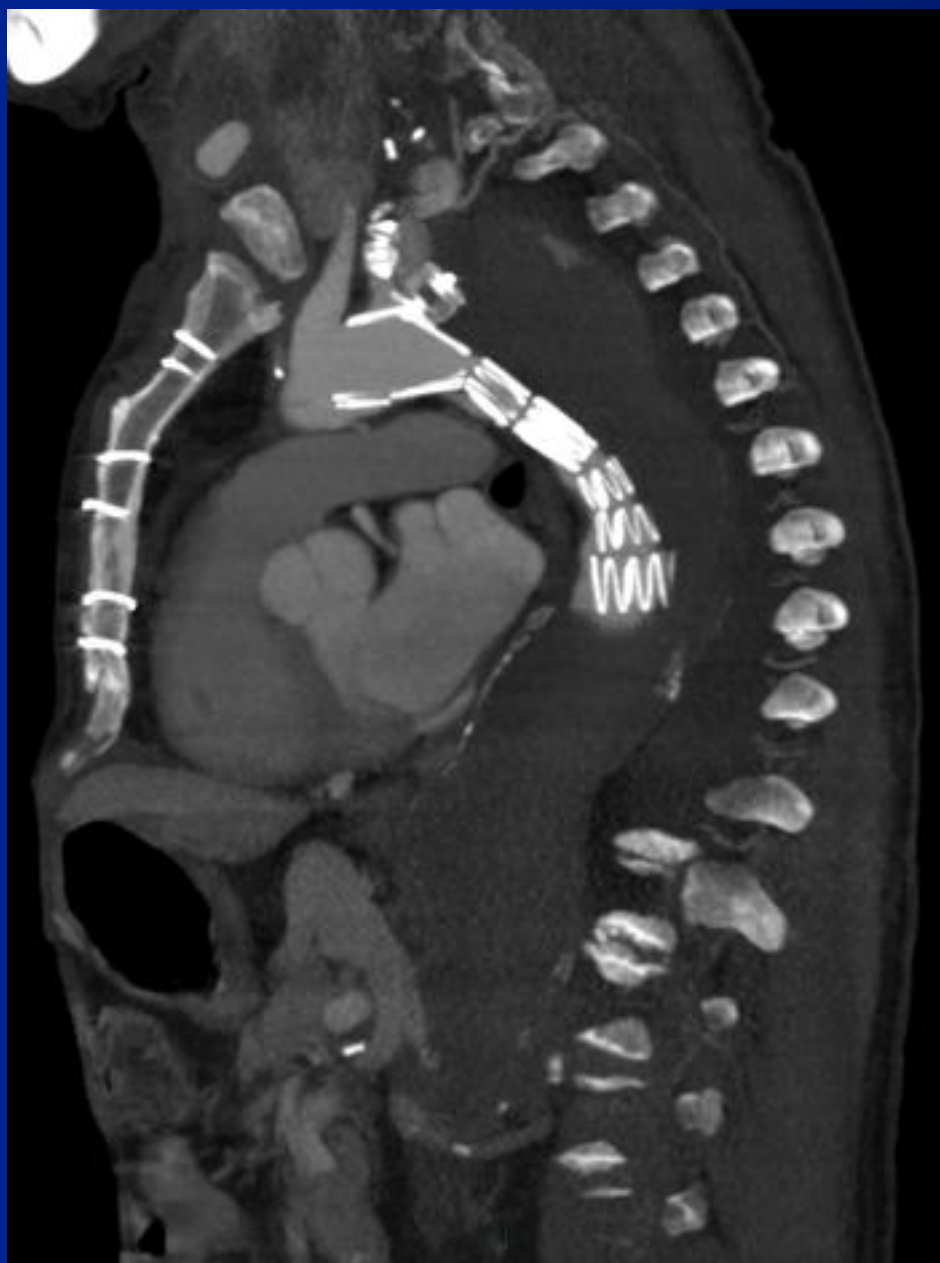

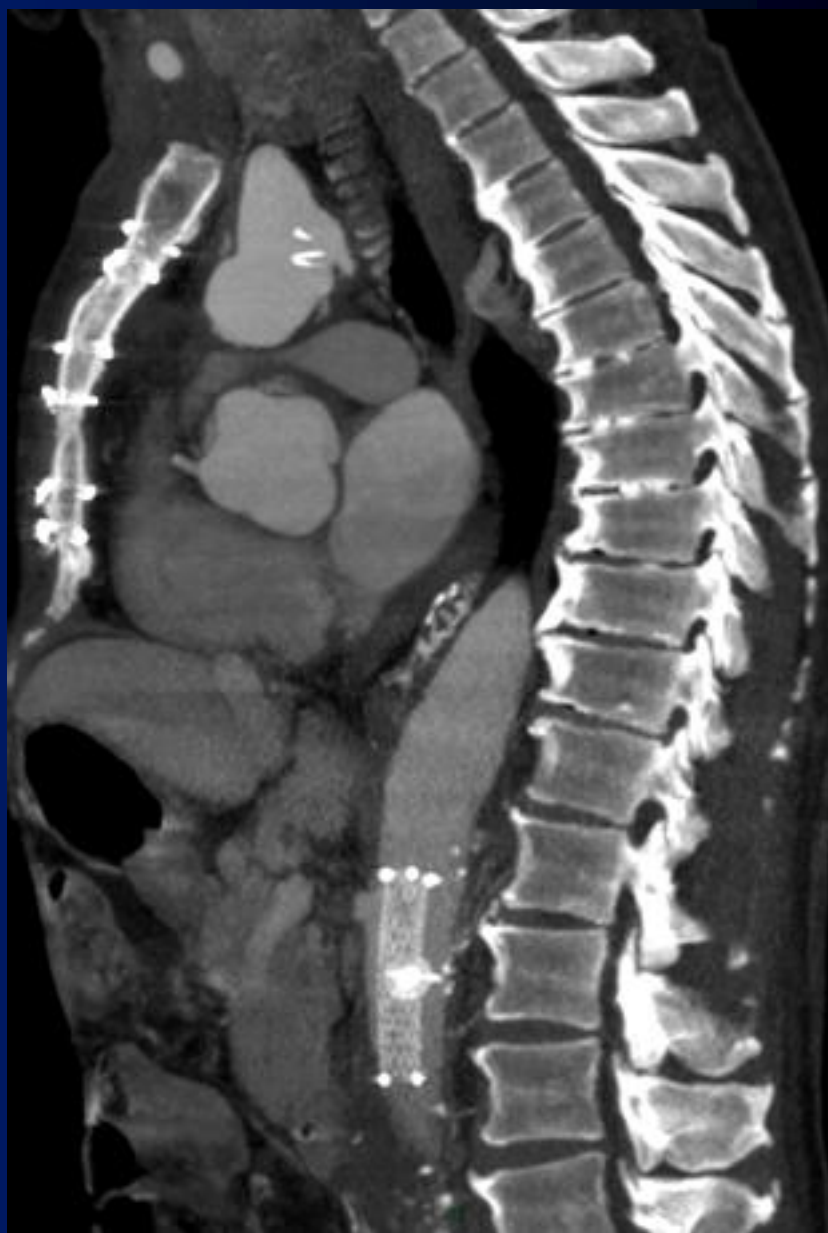

Au total

Dissection aortique chronique Type B

Ré-implantation des artères viscérales

Compiquée de Dissection aorte
ascendante

Tube aorte ascendante + réimplantation

Pontage croisé cervical

Endoprophthèses aortiques

Patient toujours vivant....