

Homme de 44 ans

AVP





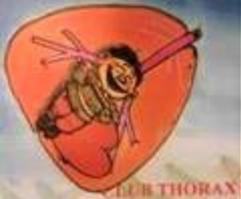

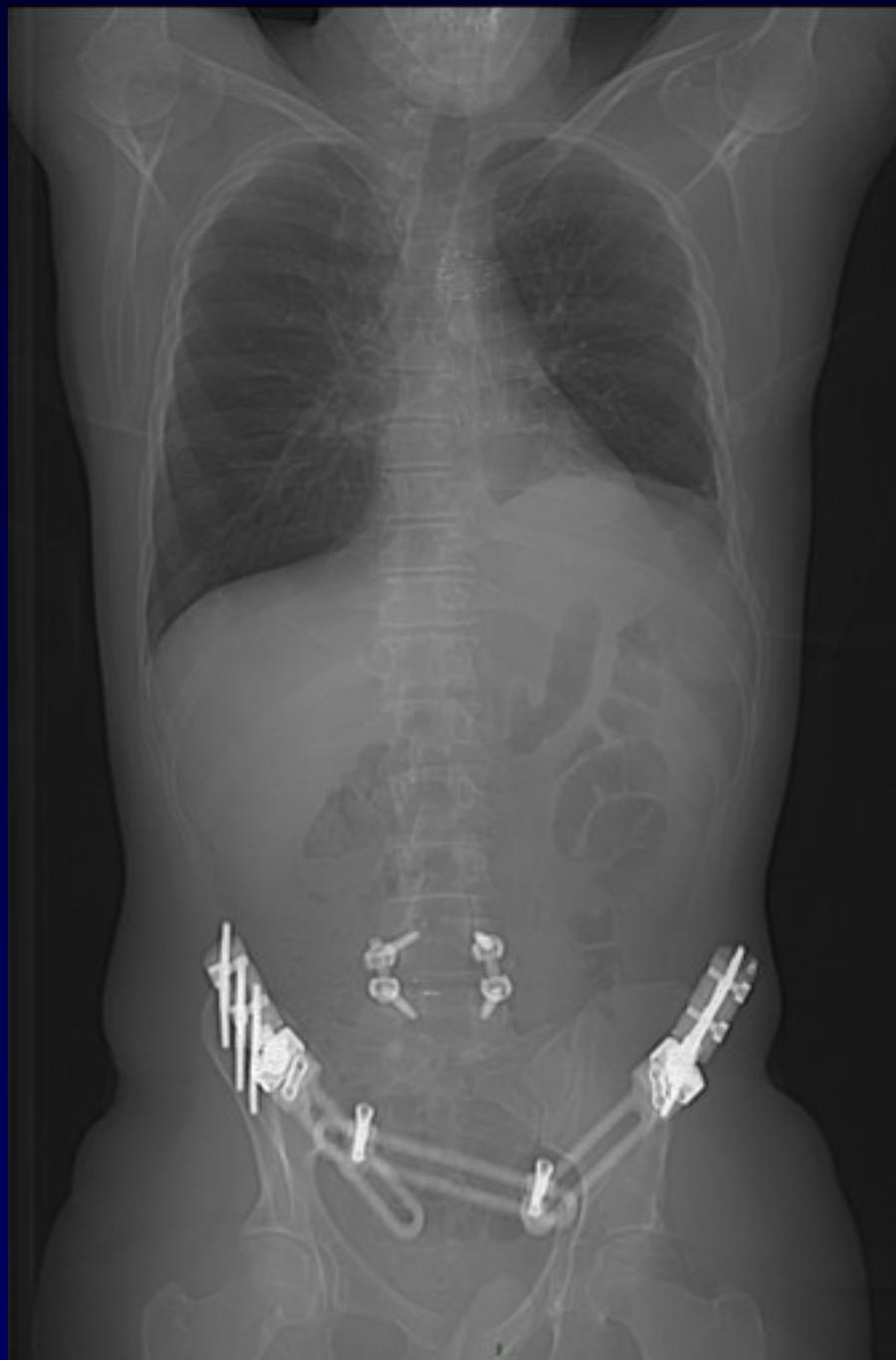

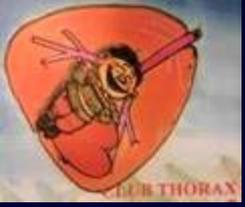

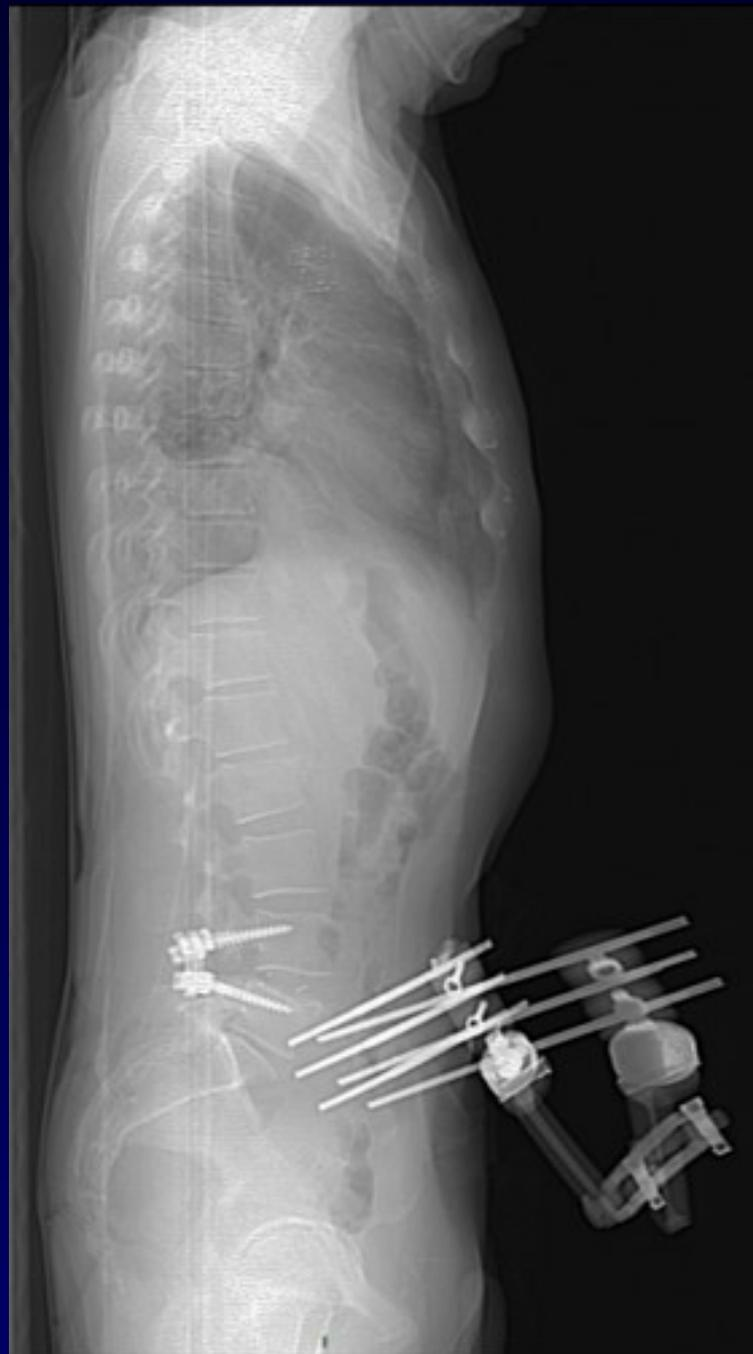

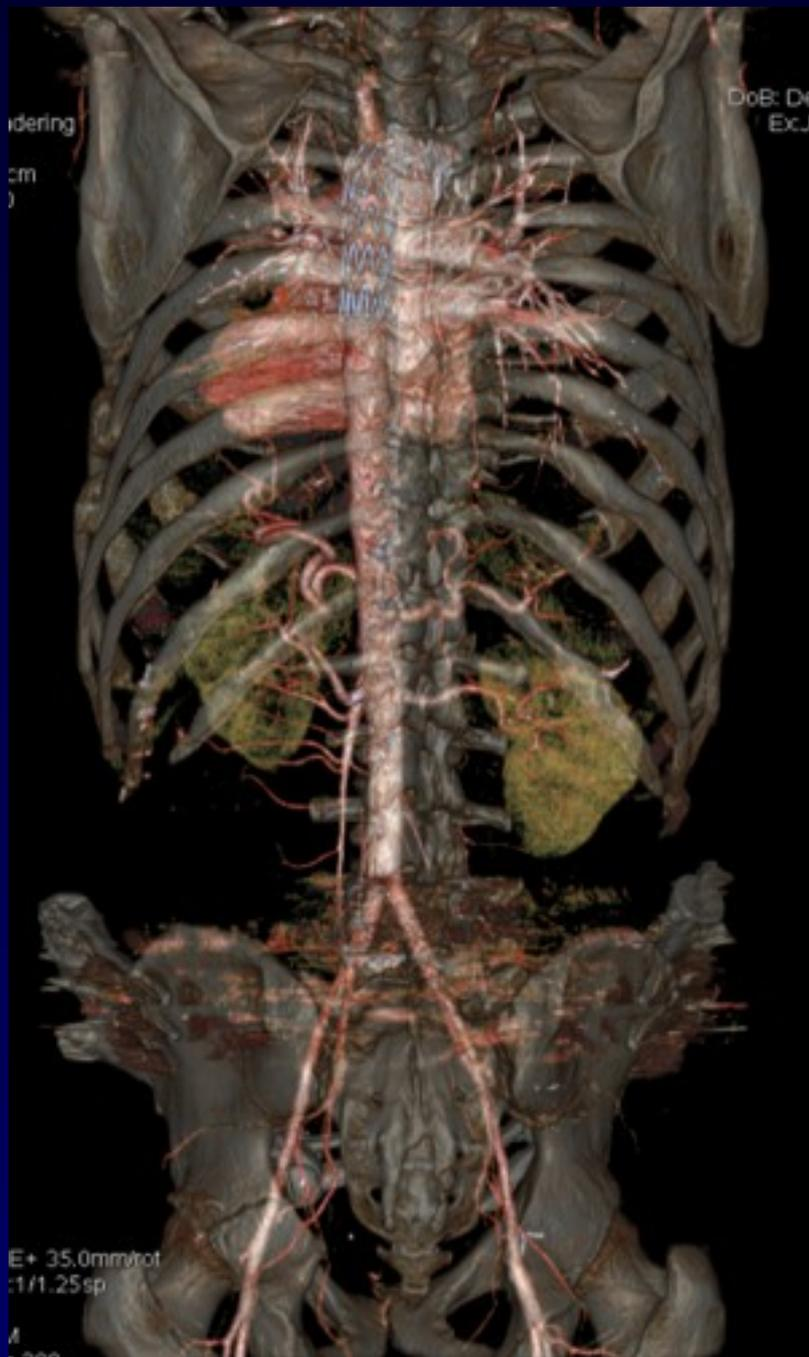

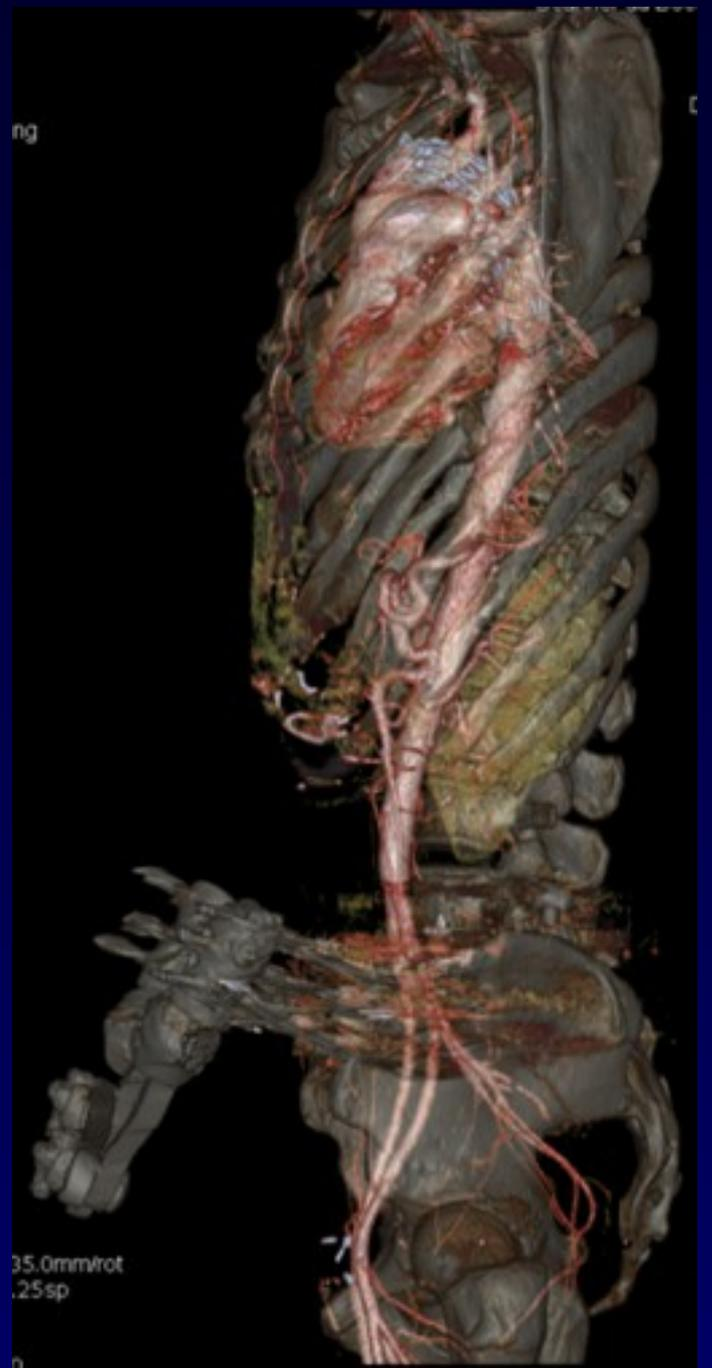

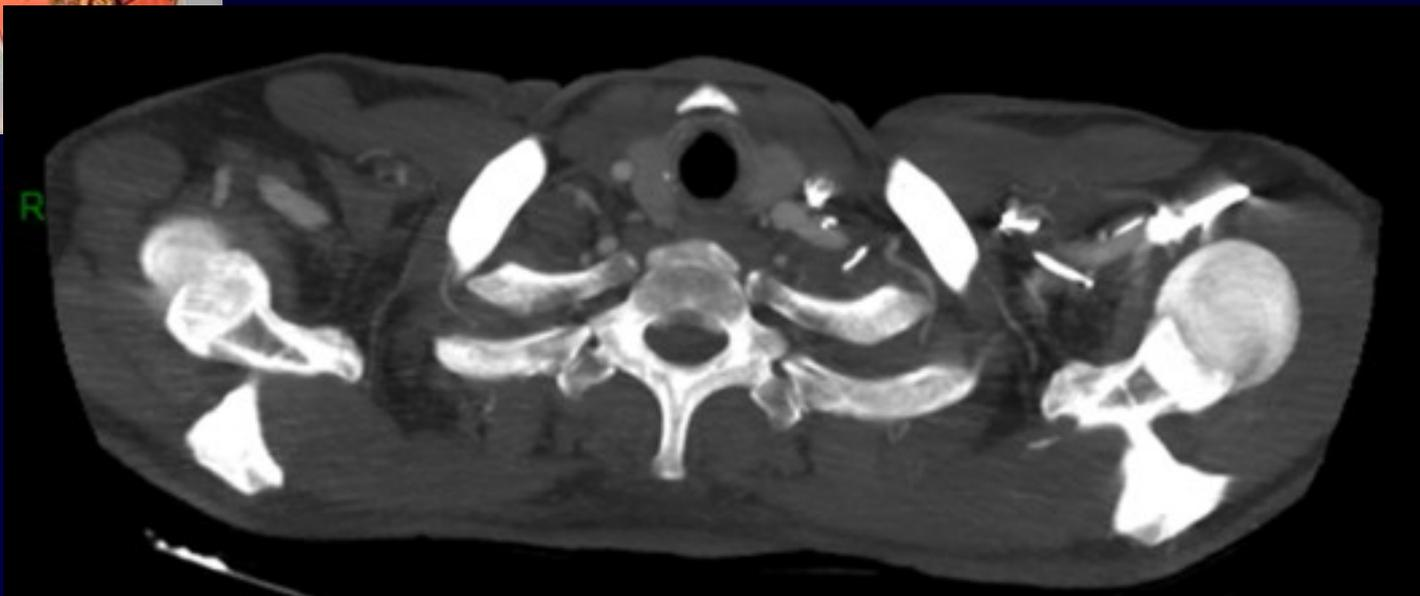

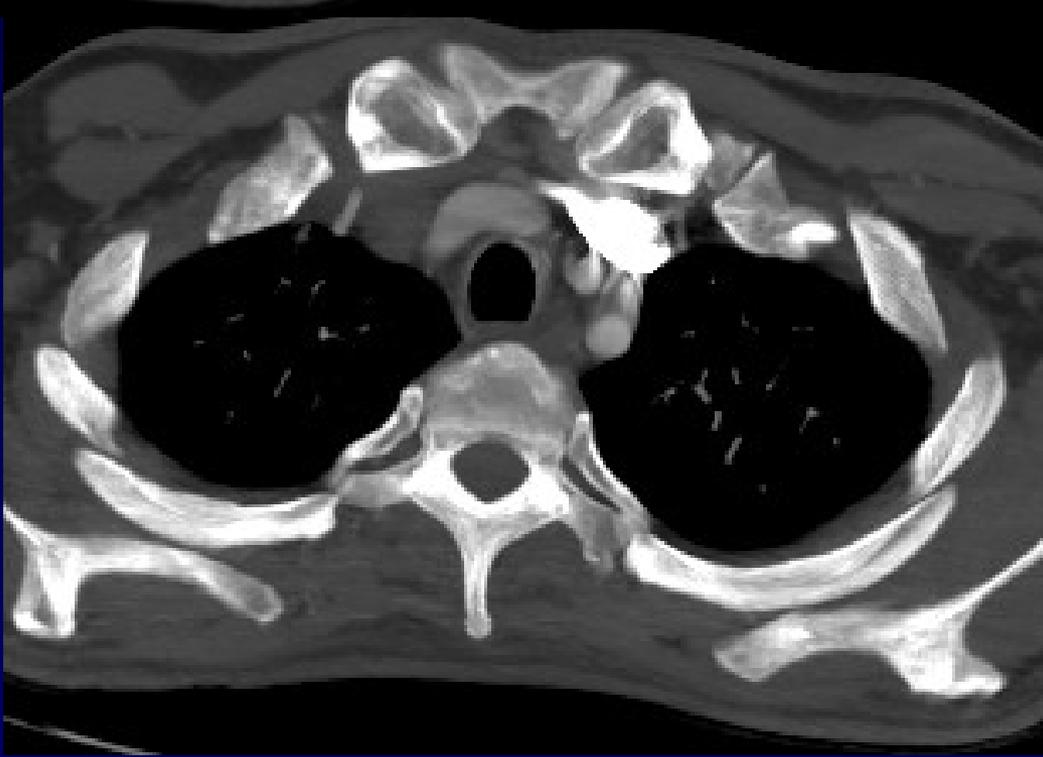

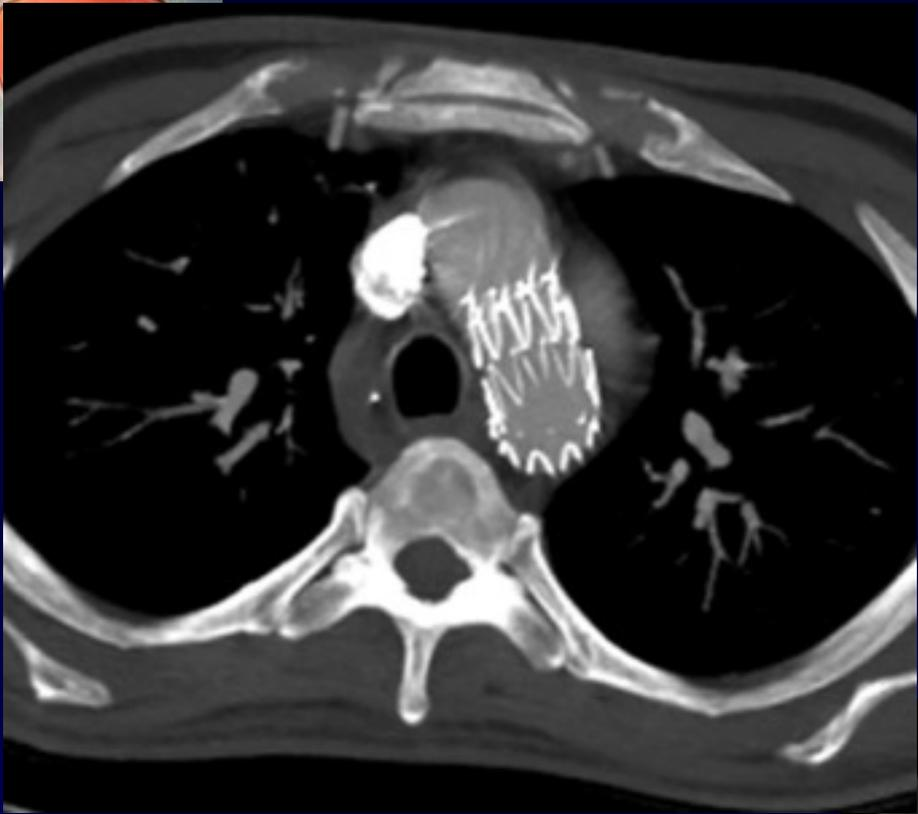

Rupture isthme aortique
Prothèse couverte
Réimplantation
ASCVG sur CCG



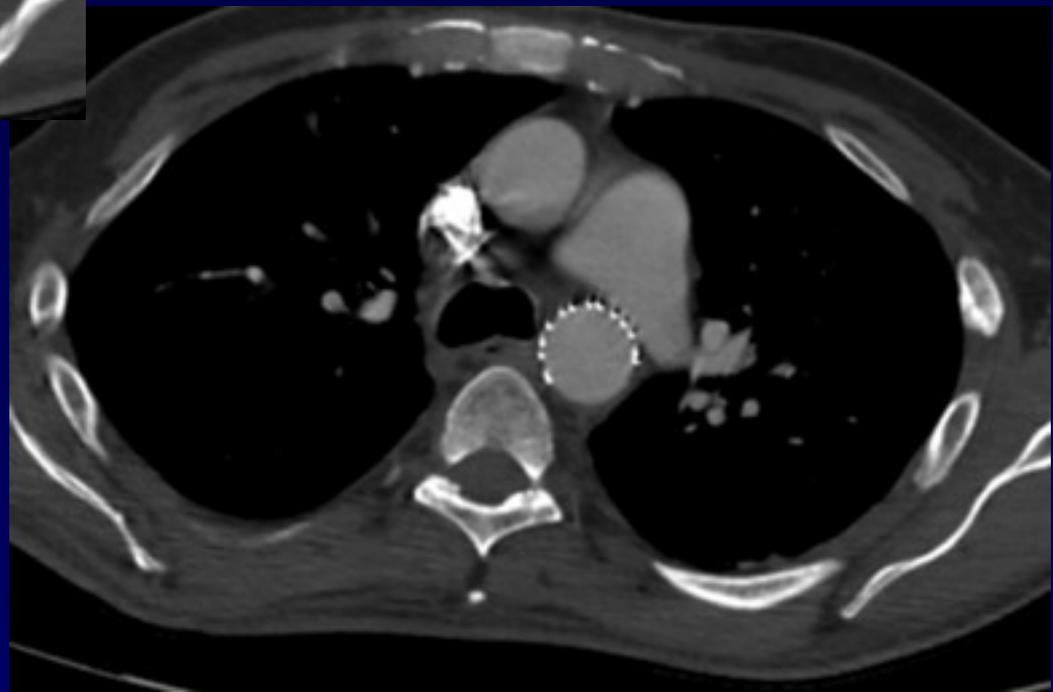

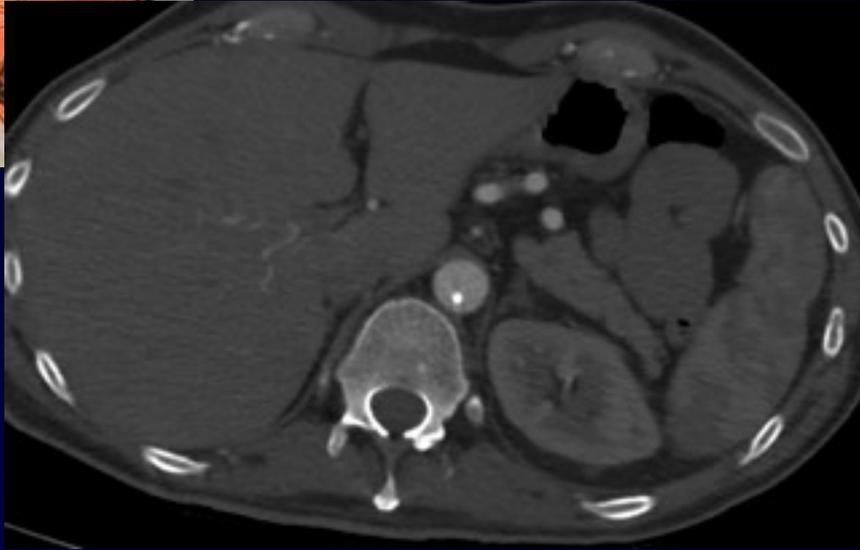

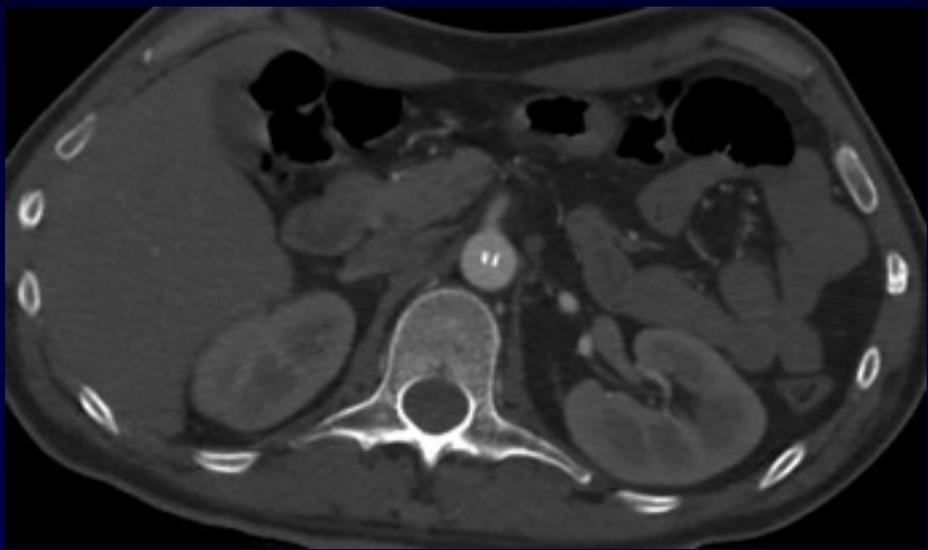

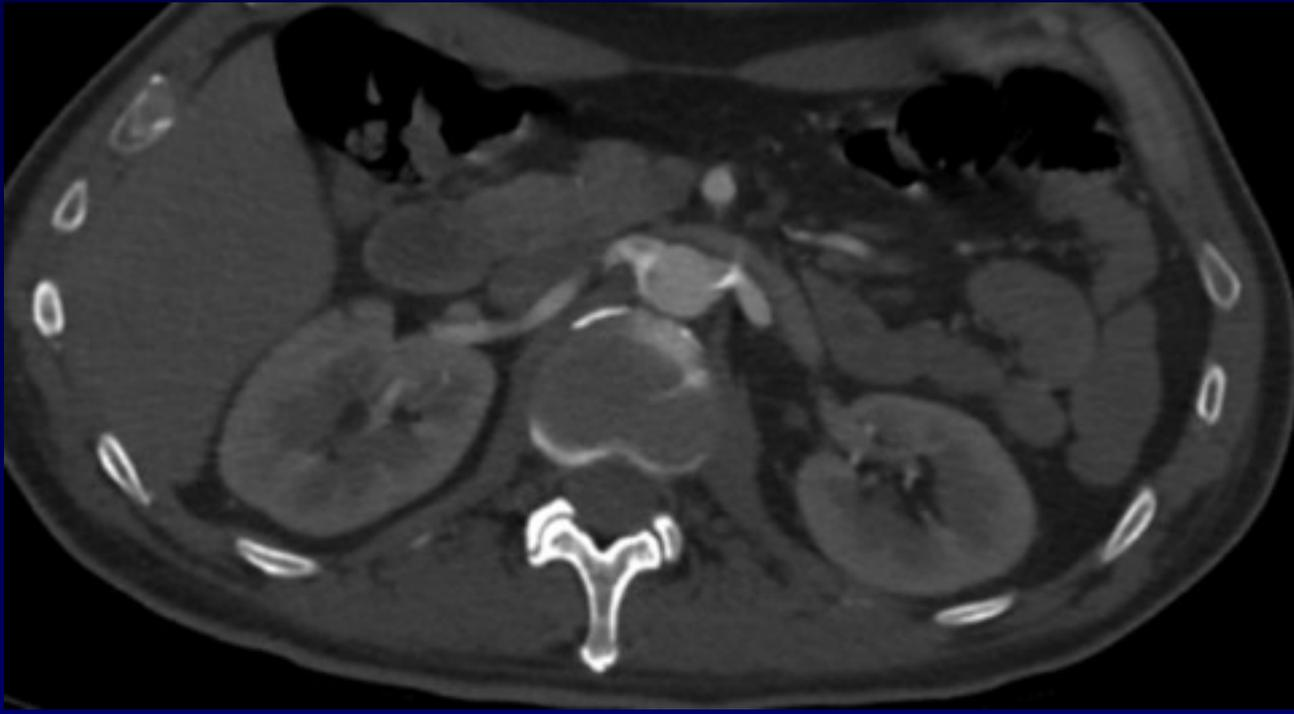

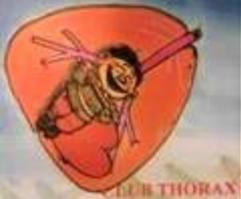

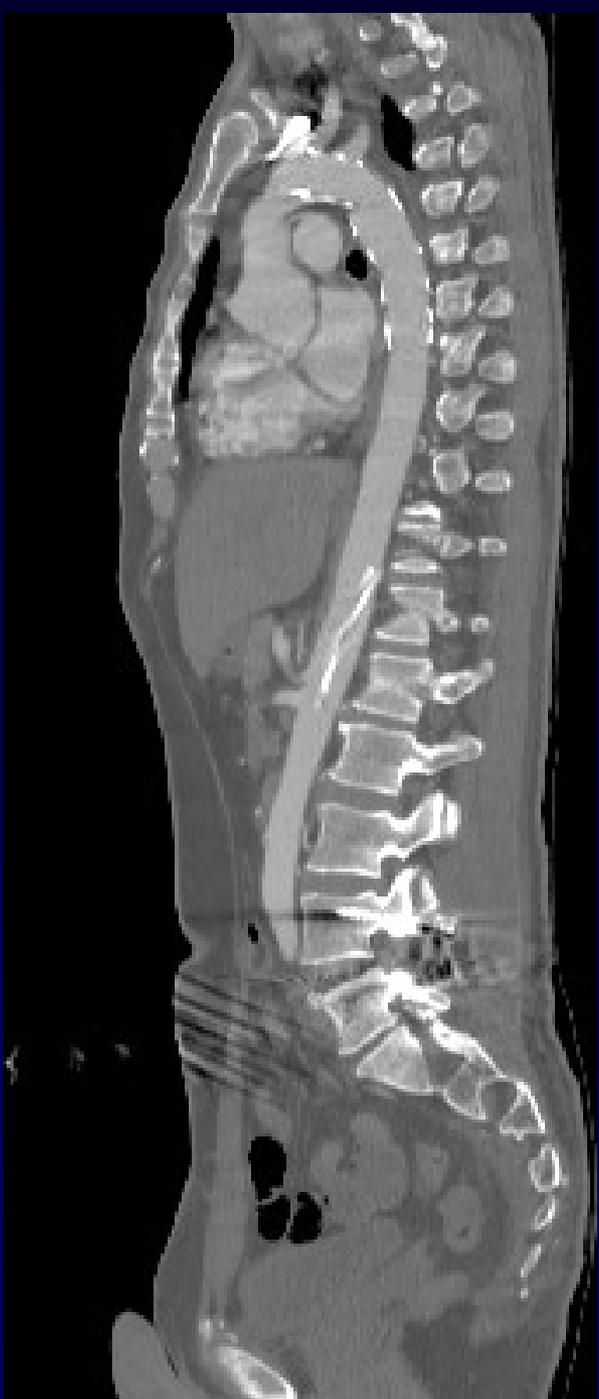

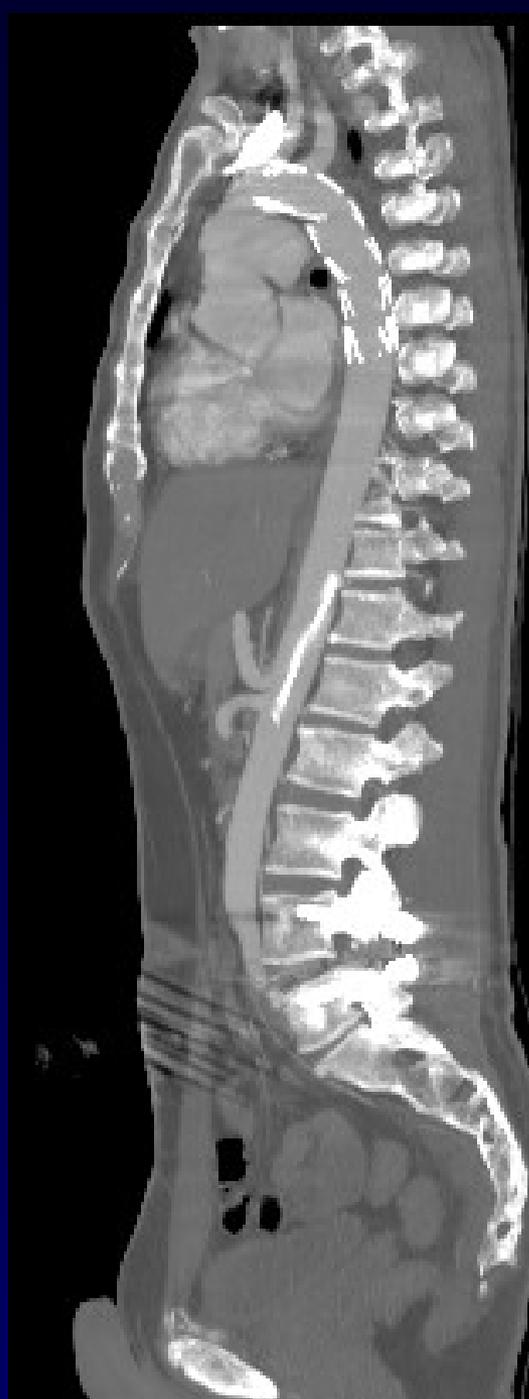

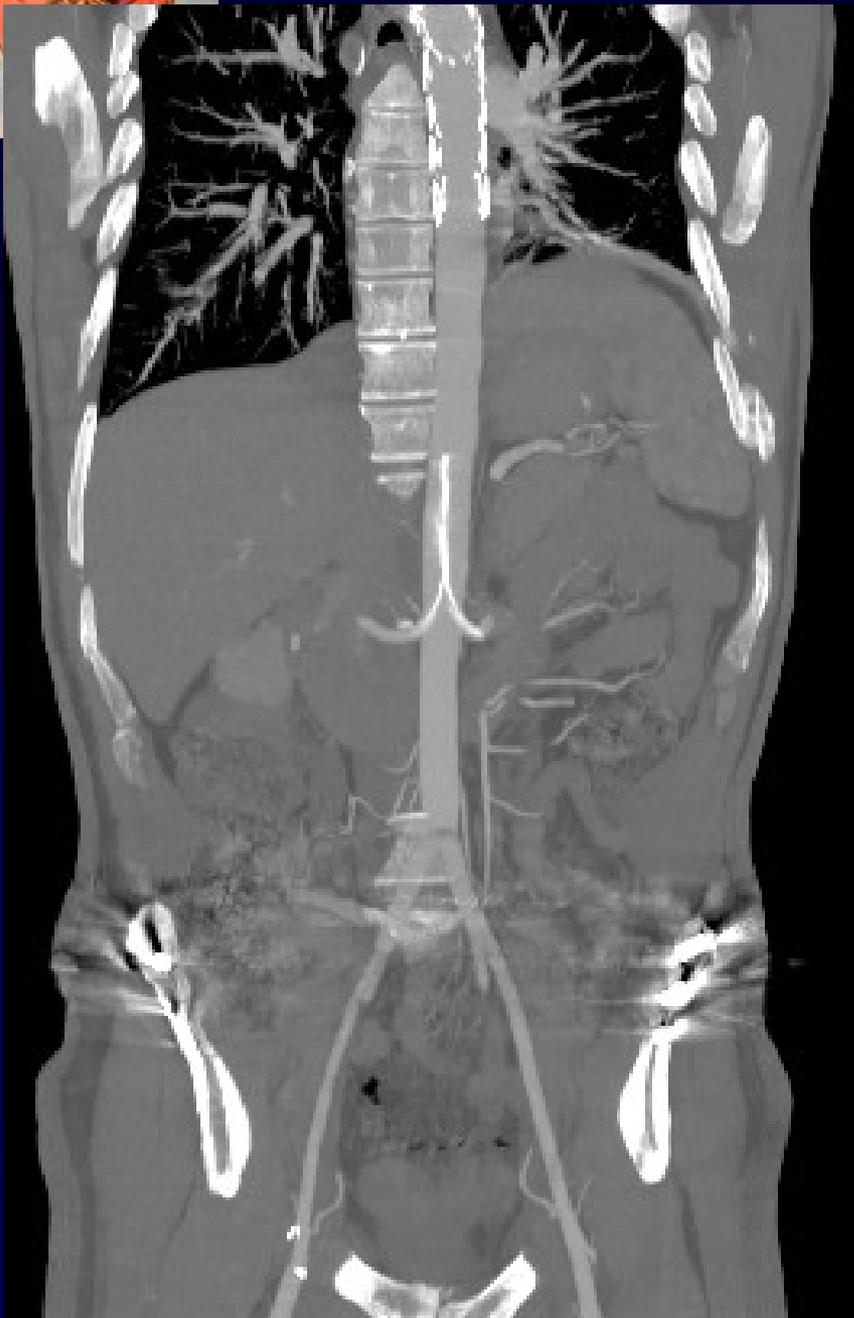

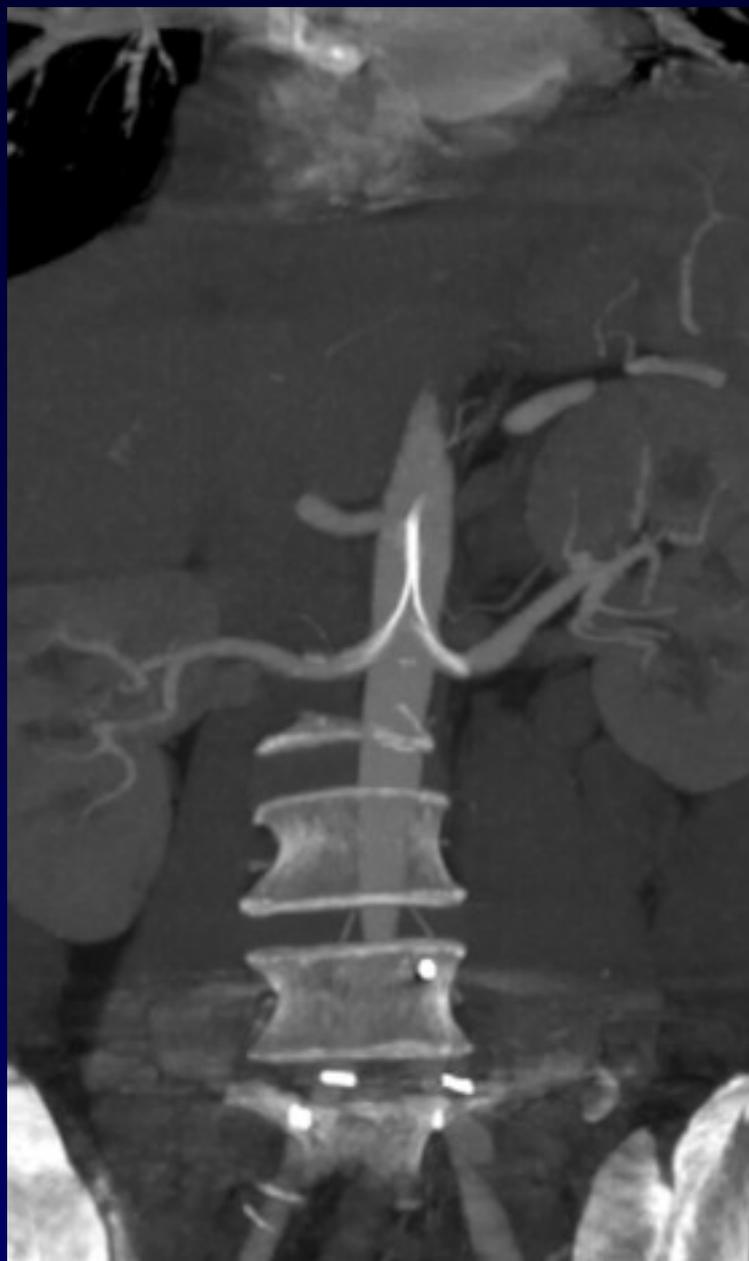

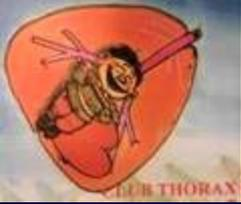

Diagnostic ?







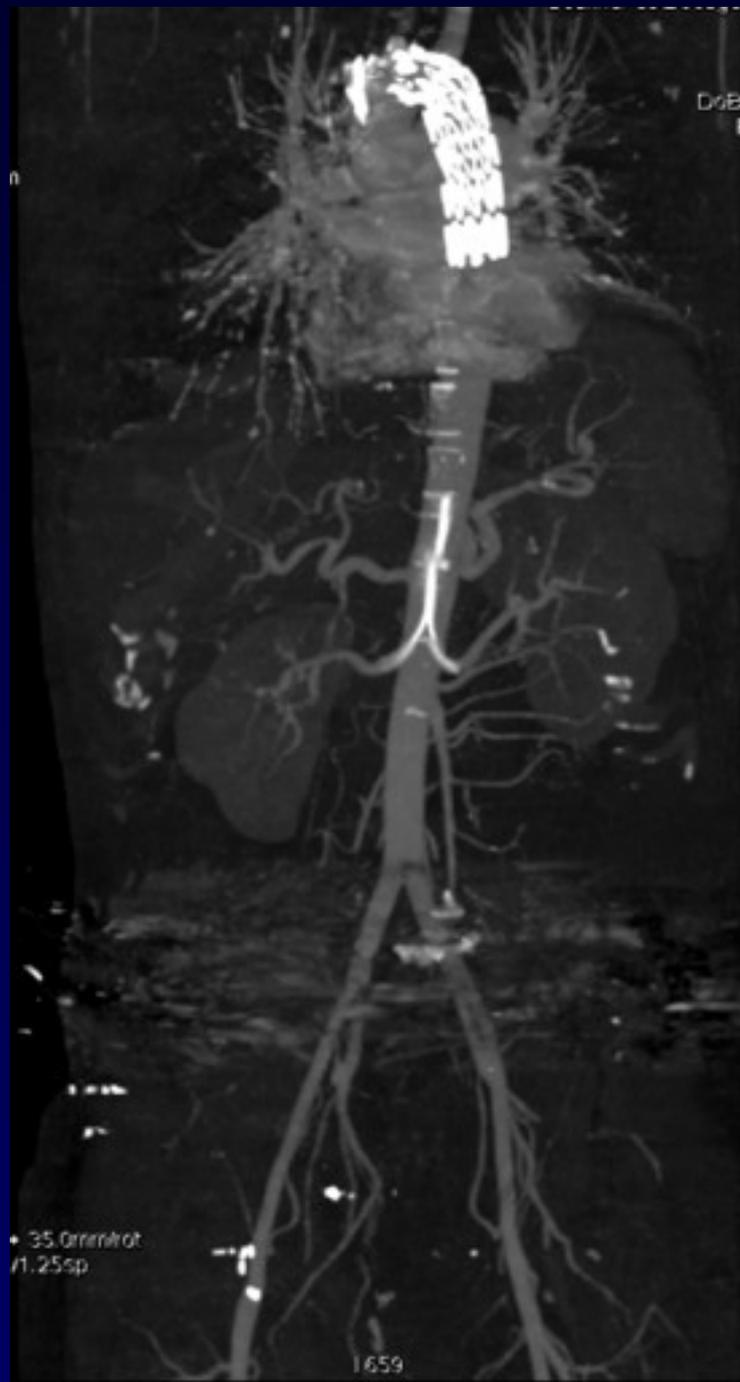

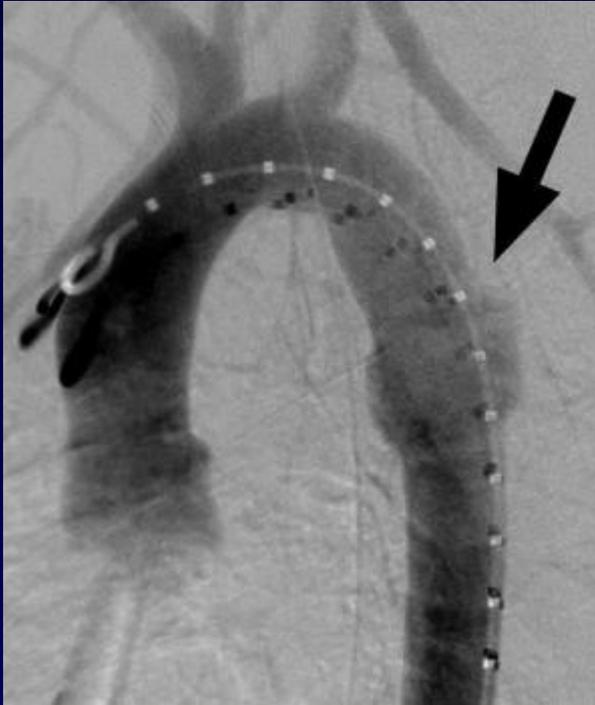

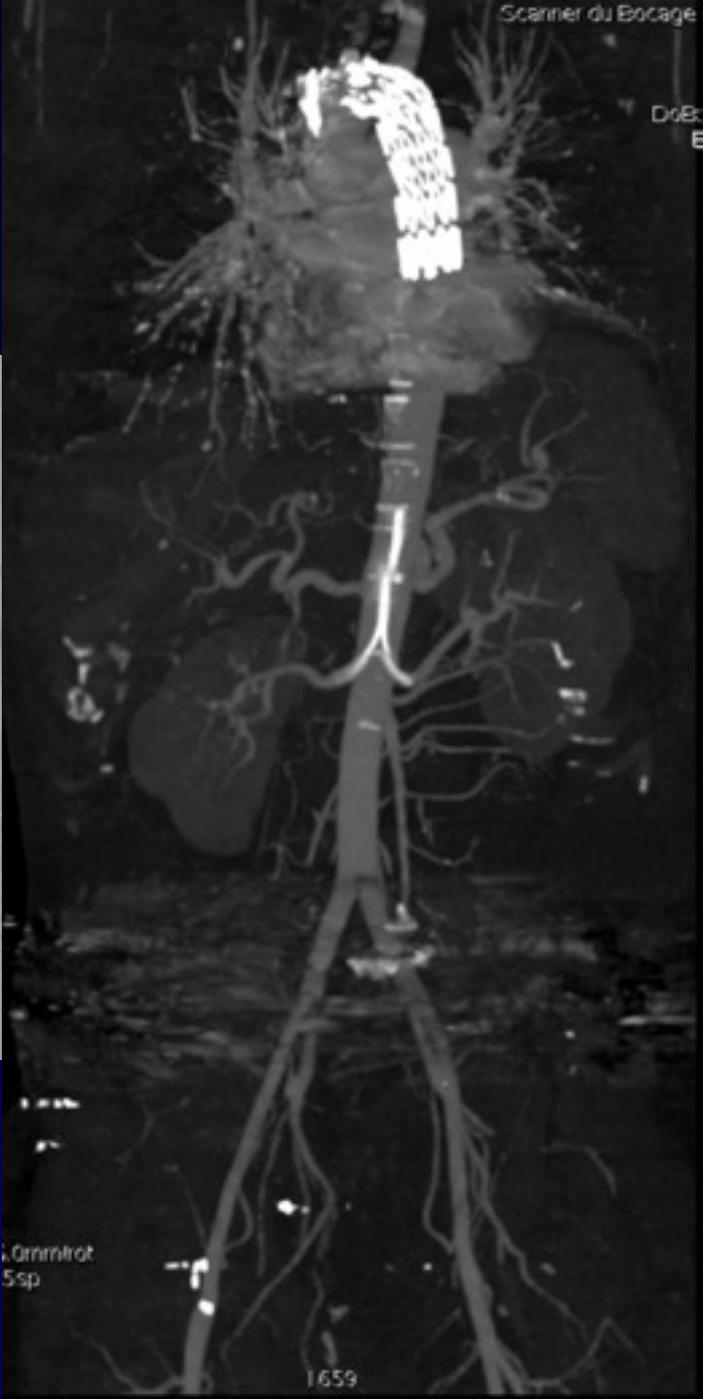

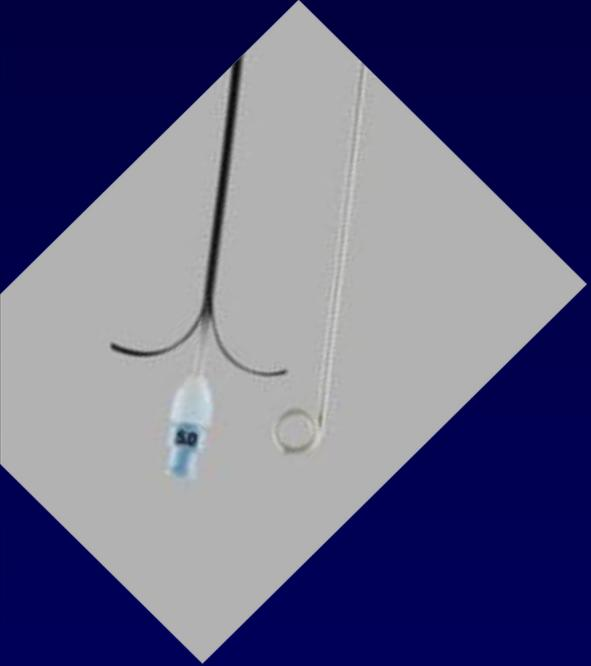

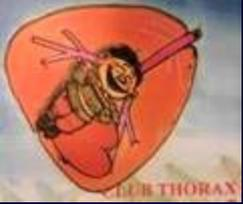

Diagnostic

Corps étranger intra-aortique

Aligneur en plastique permettant
d'introduire le cathéter pigtail dans le
désilet

Retrait au lasso

