



Pierre FAJADET

F, 81 ans

Cl: RAS

Cf. RT



7/1932
2/2013
1:07
A 6

Droit
Debout

PCR Ele



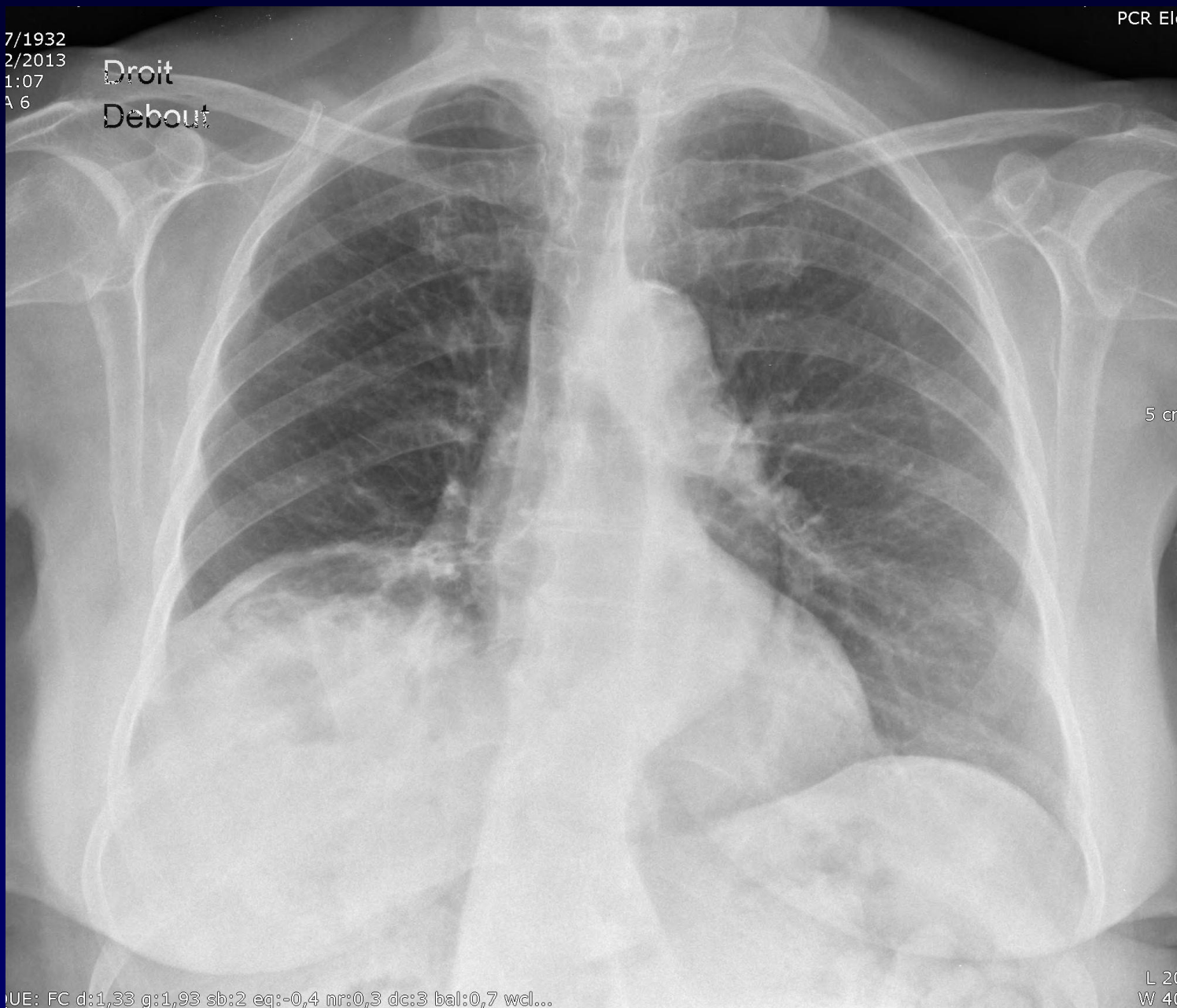

5 cm

QUE: FC d:1,33 g:1,93 sb:2 eq:-0,4 nr:0,3 dc:3 bal:0,7 wcl...

L 20
W 40

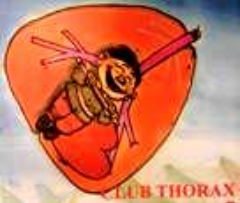

4/07/1932
3/02/2013
7:51:40
IMA 6

Debout



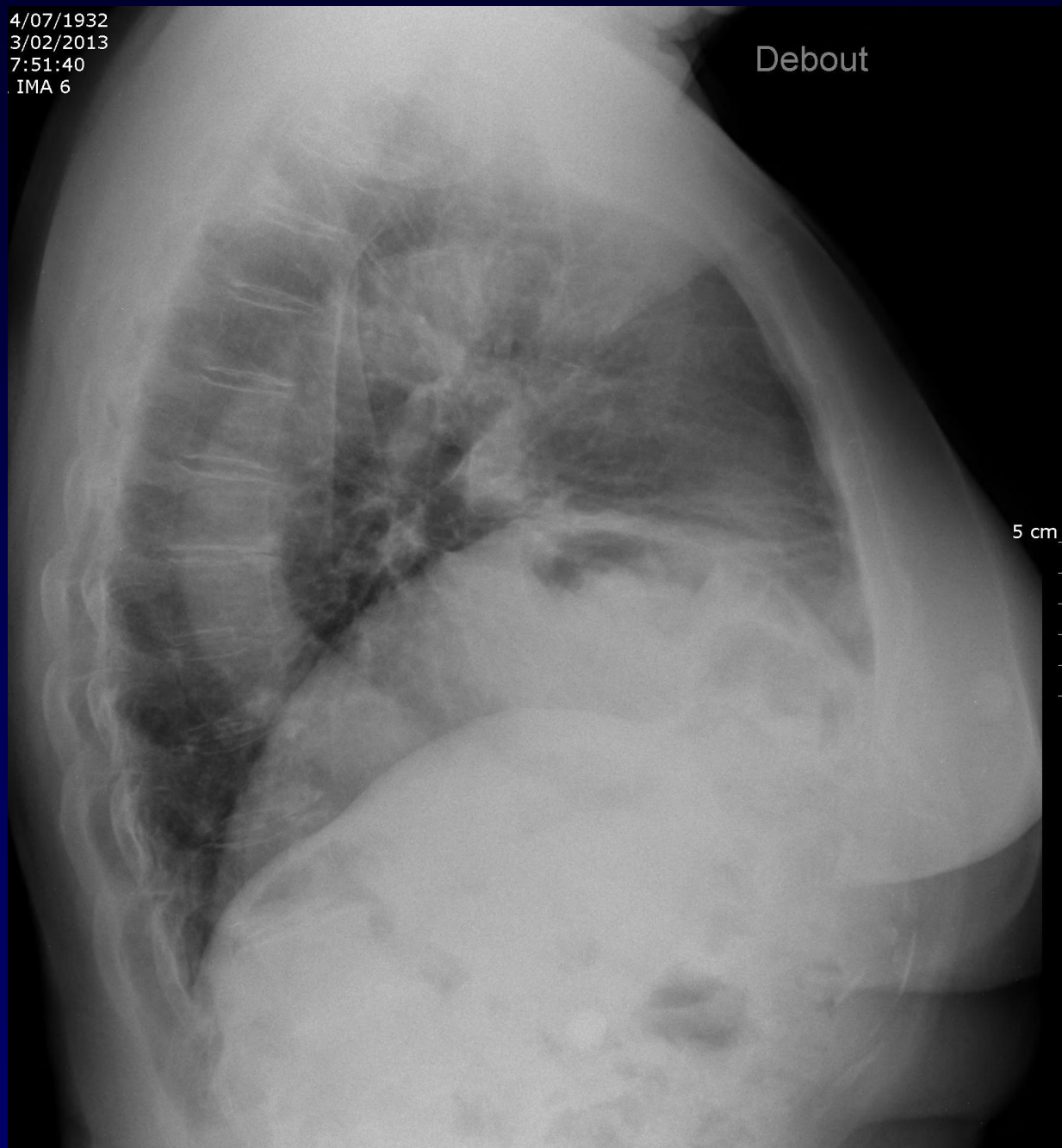

5 cm









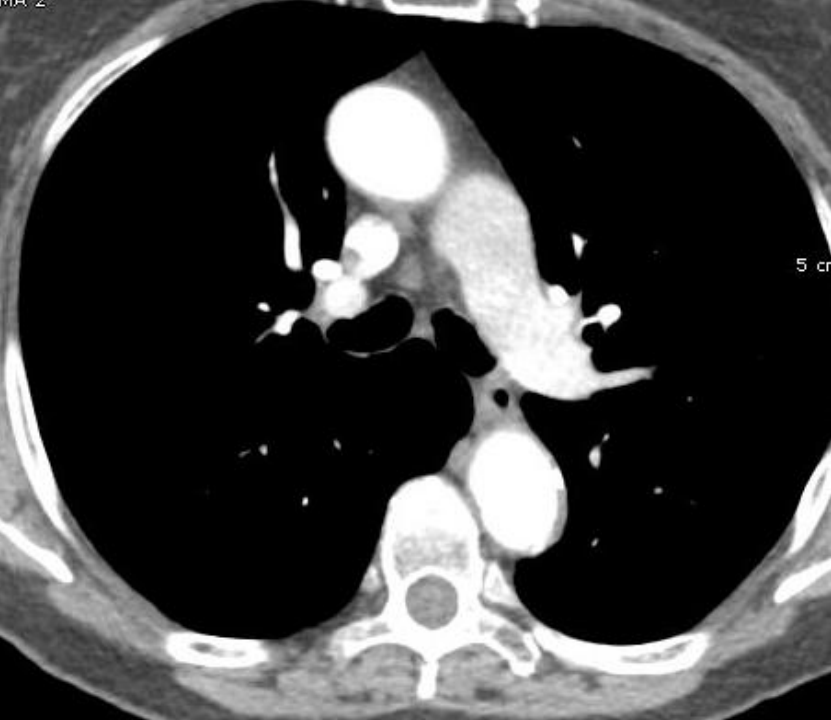

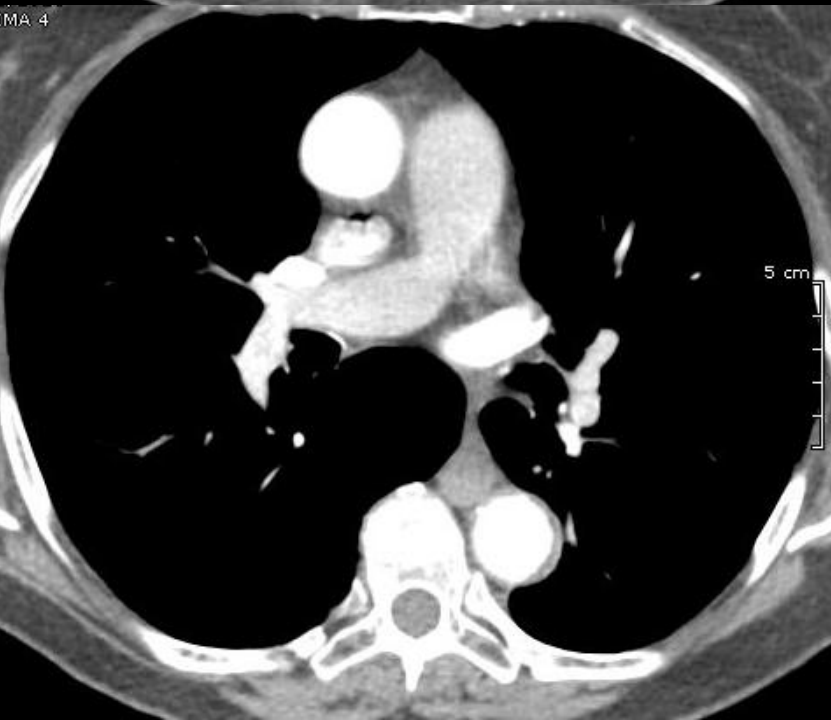

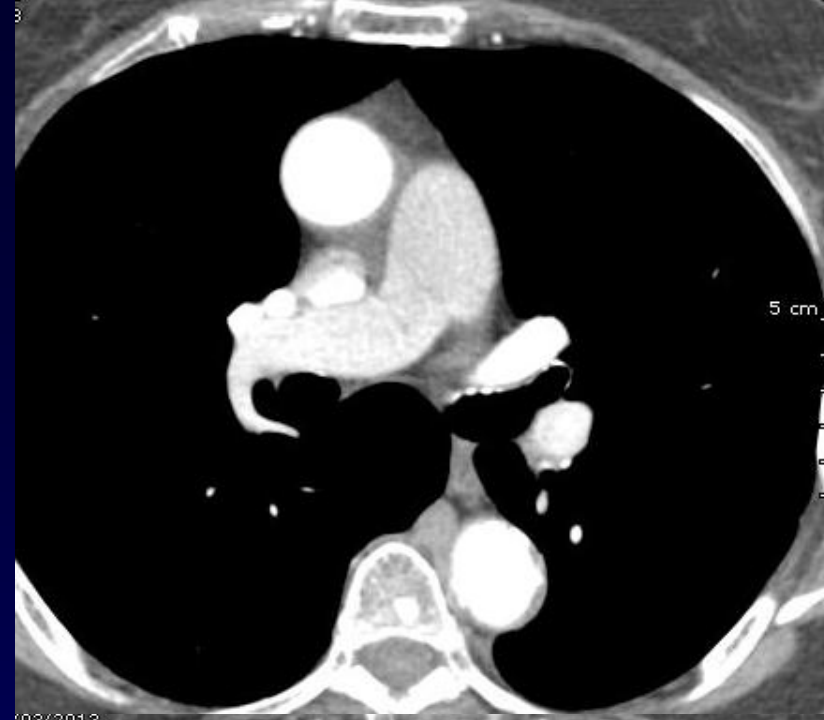

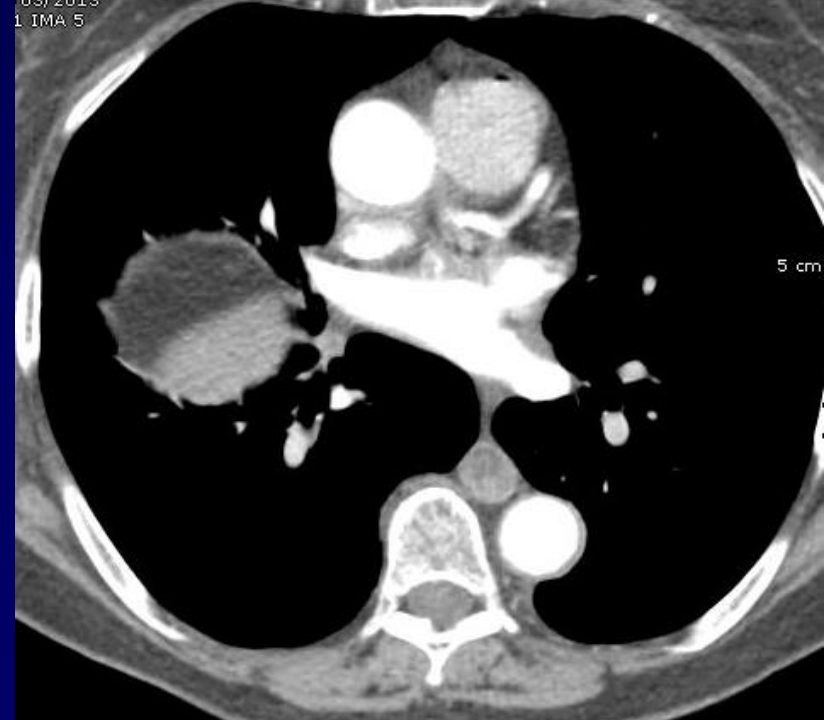

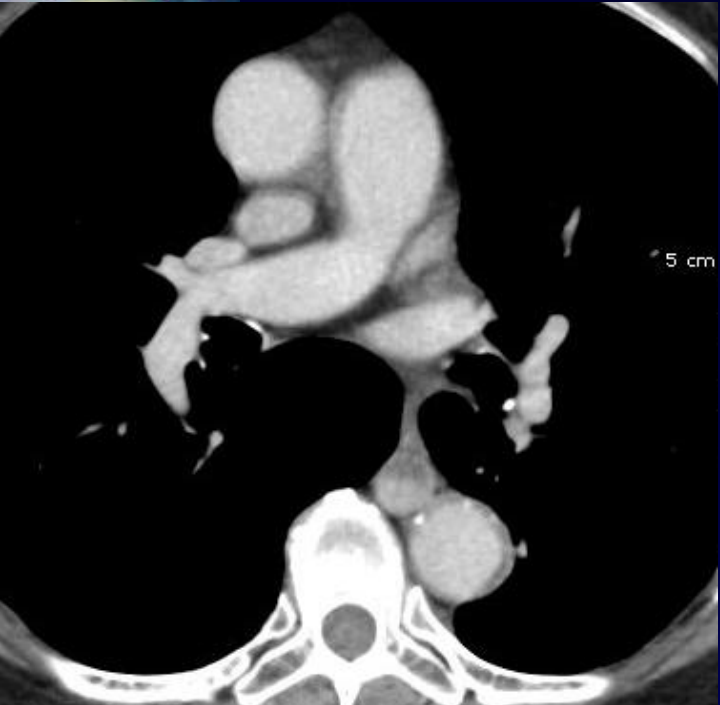

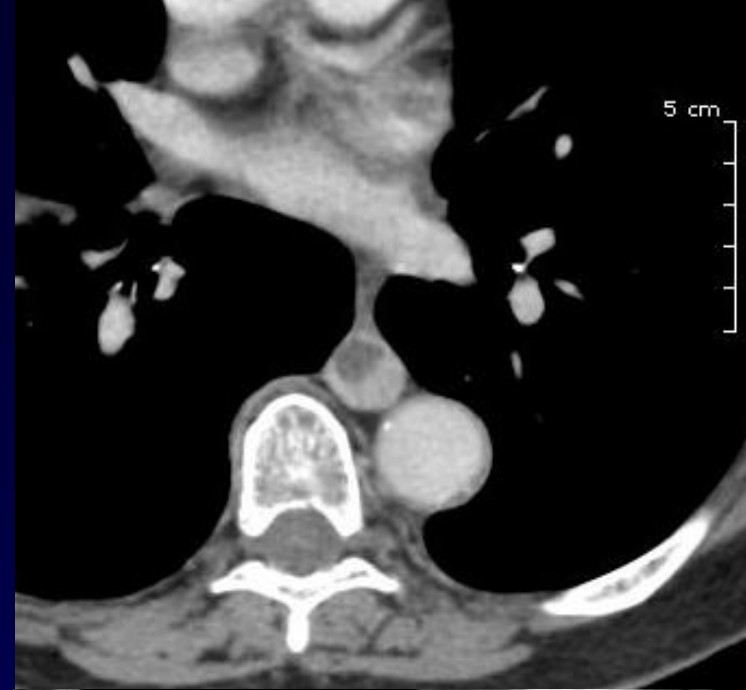

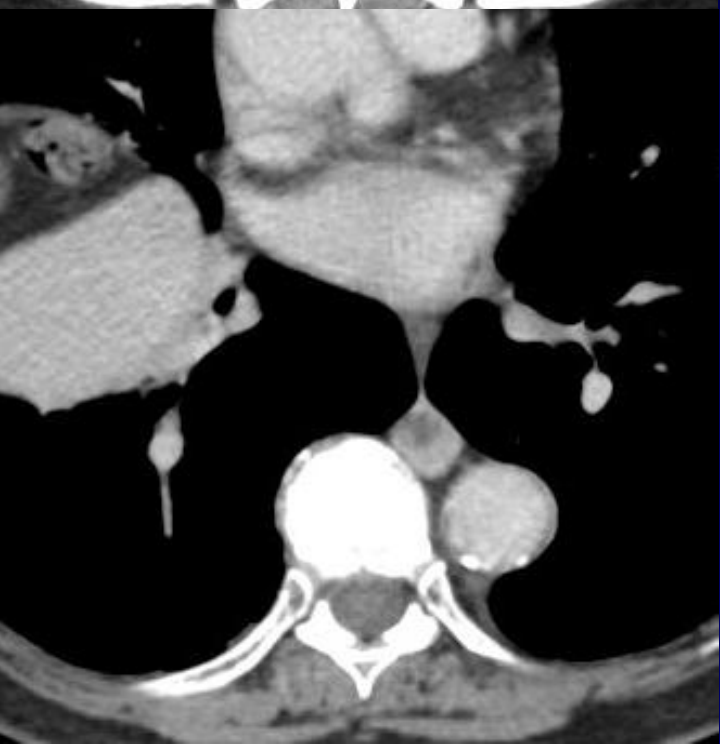

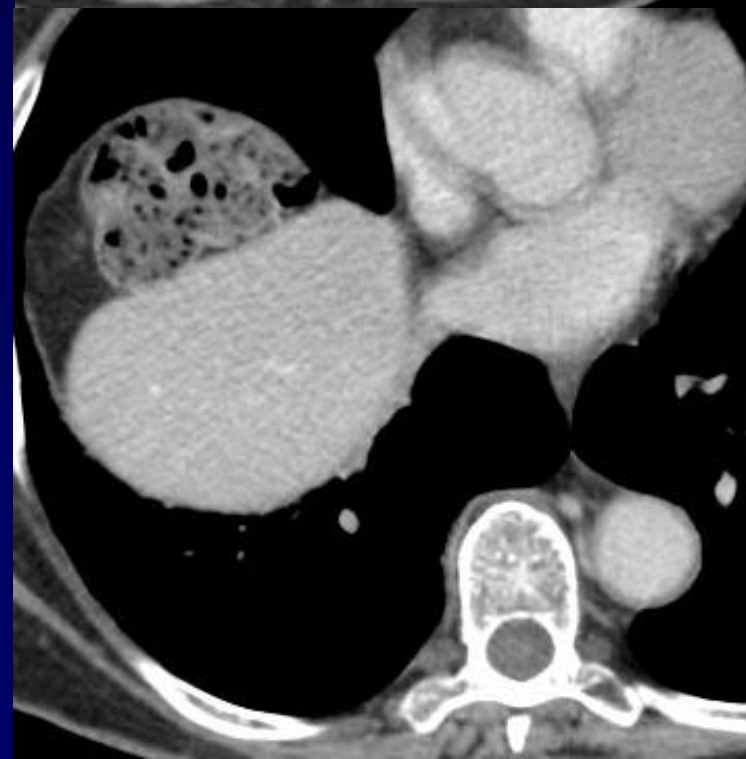

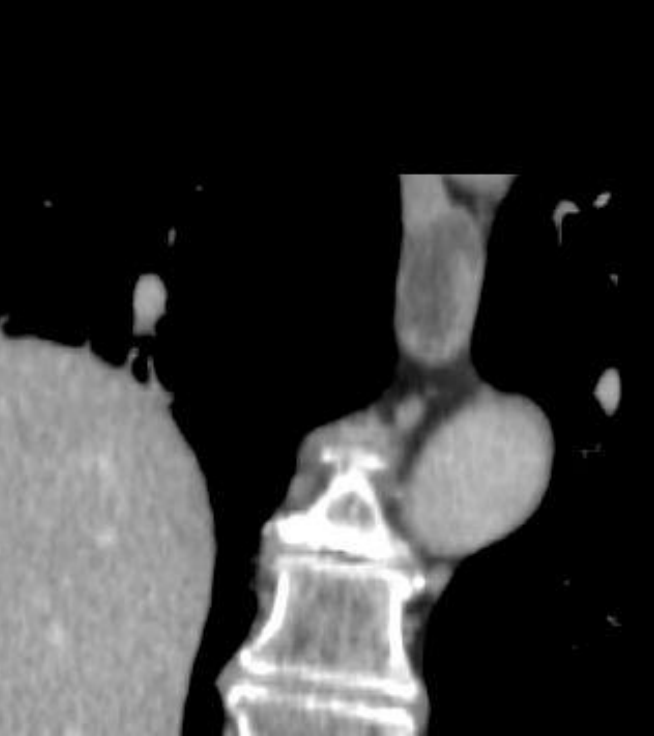

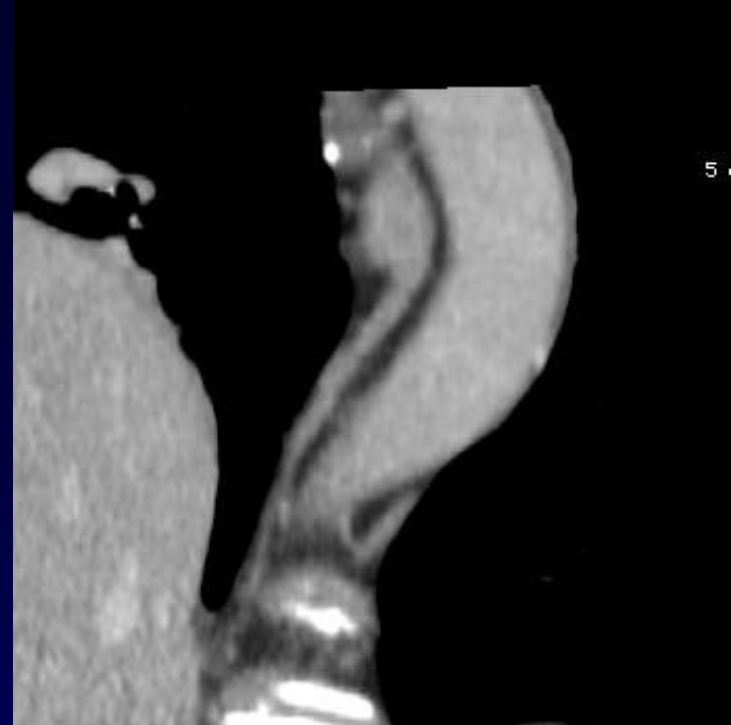

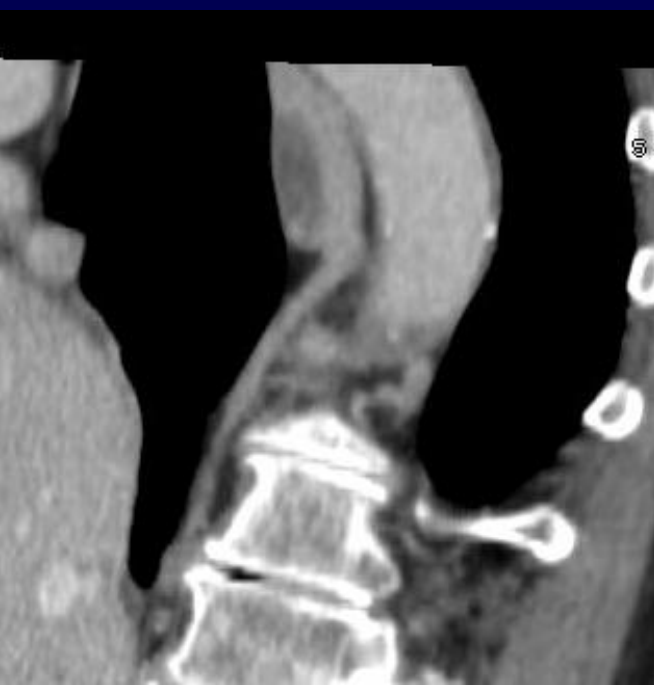

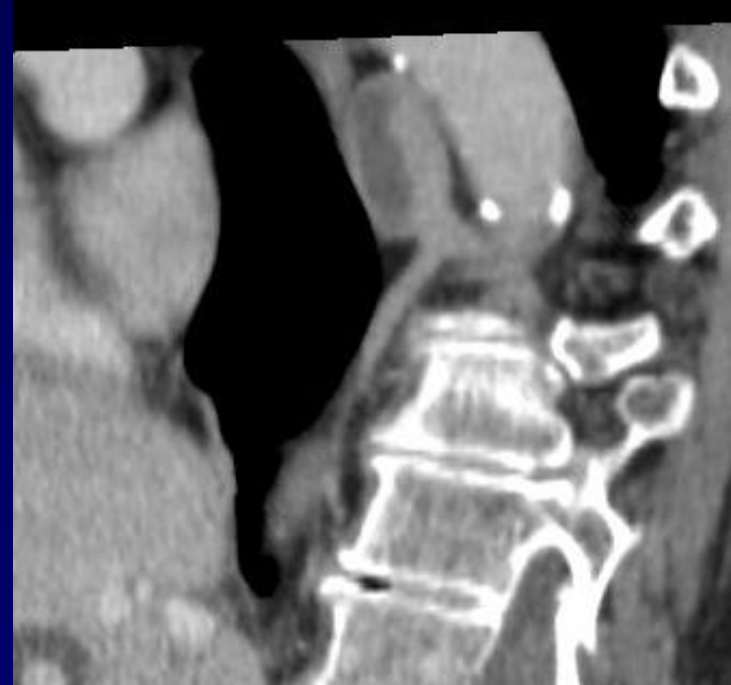

Diagnostic ?



Thrombophlébite de la veine azygos



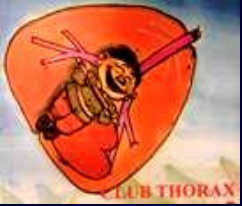

**Thrombus « suspect » avec élargissement de la
veine**

ou thrombus sur anévrysme localisé?

TDM abdo Nle: rein ++

Anticoagulation?



Rare

Thrombus sur ectasie crosse azygos

Rechercher T. du rein, thrombose VCI