



J-GIRON – P-FAJADET

Femme de 55 ans

AEG modérée, inflammation, « bouche sèche »

Glandes Salivaires

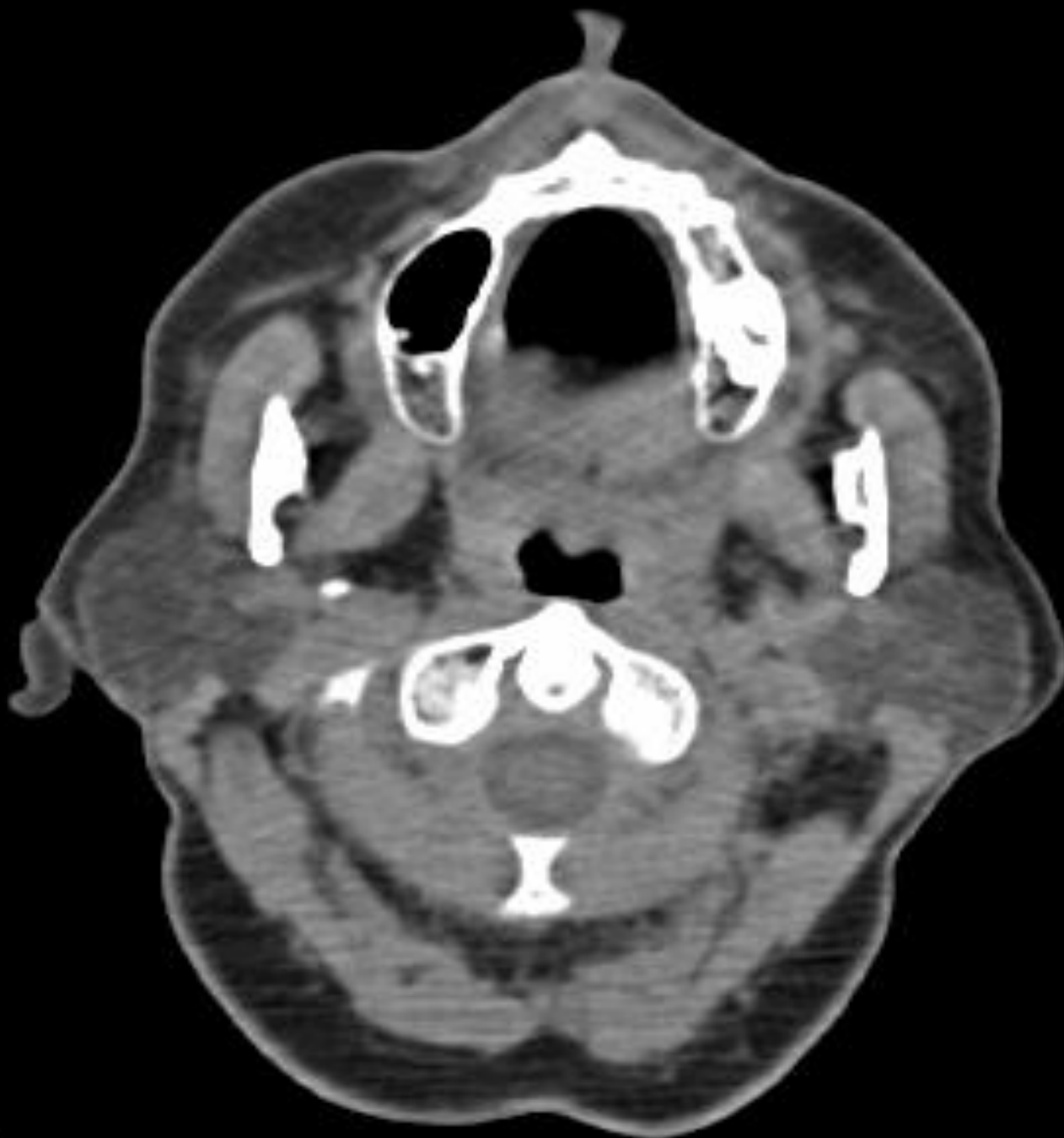

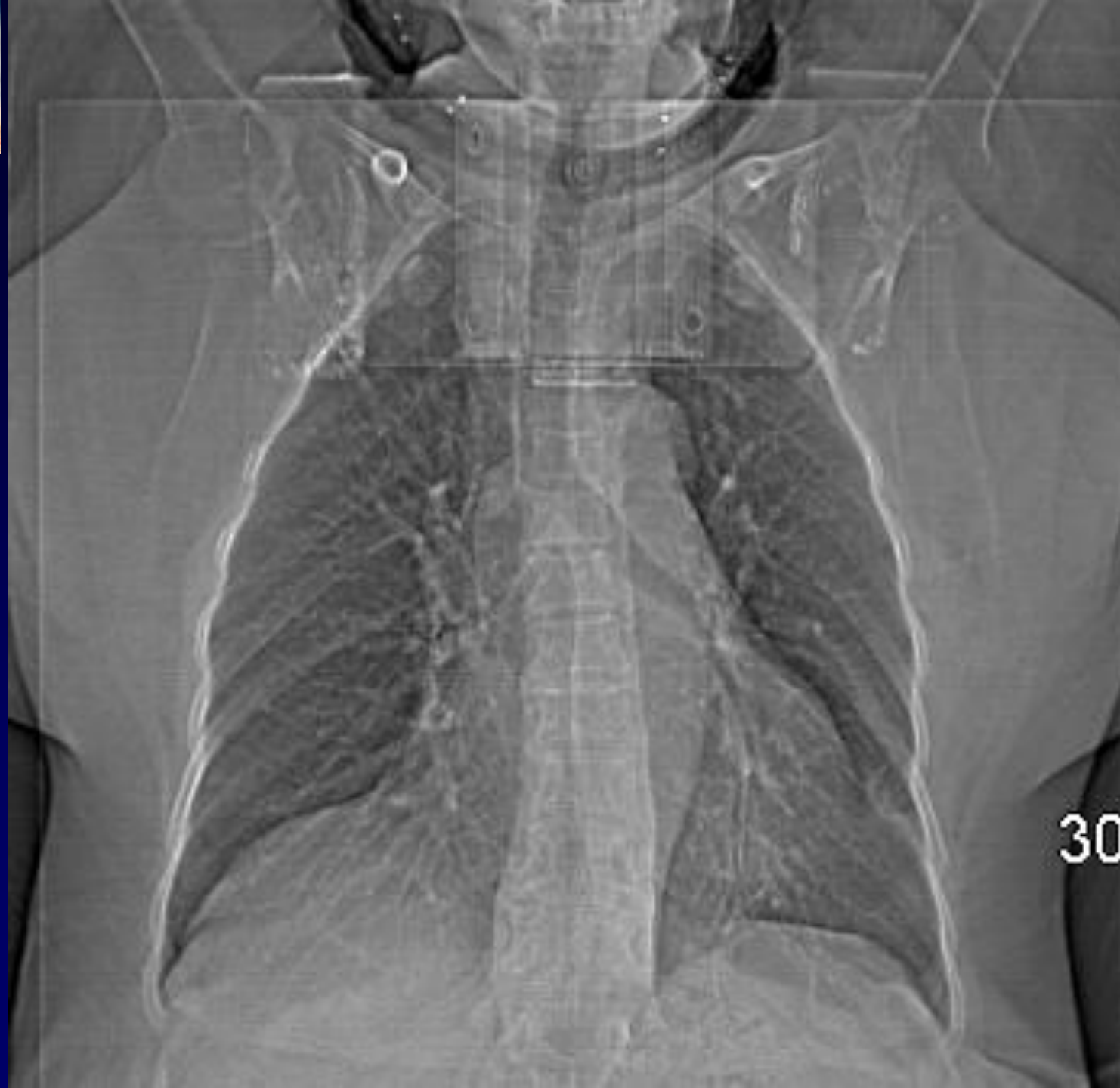

30









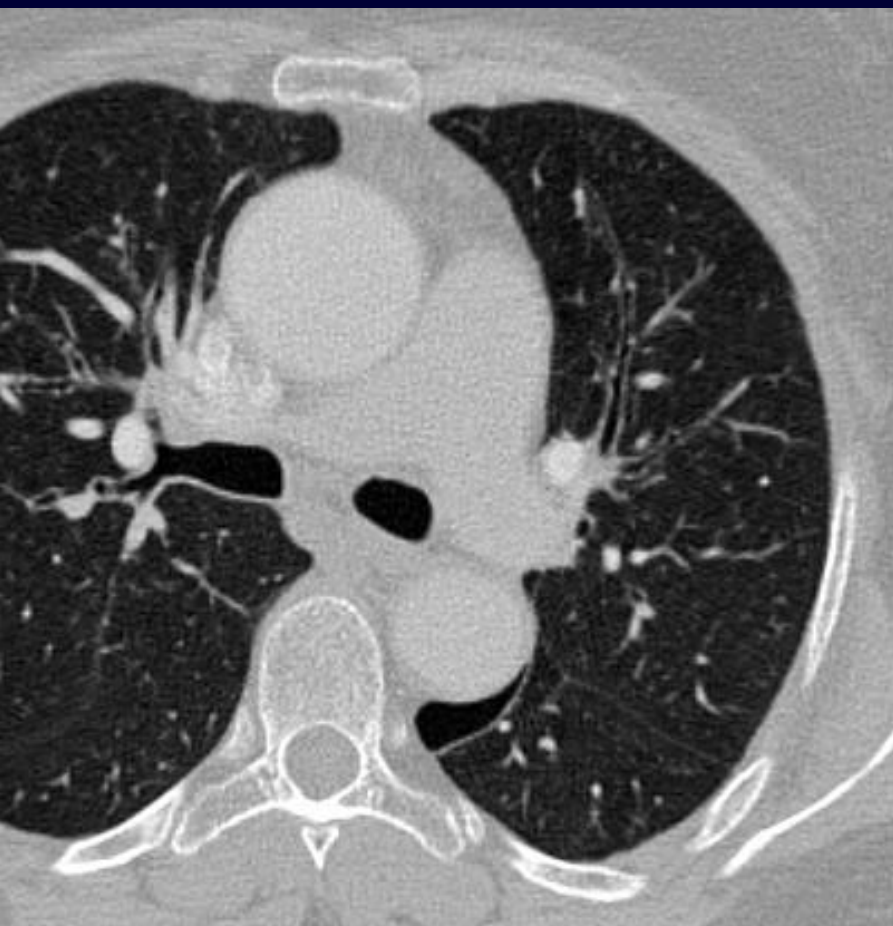

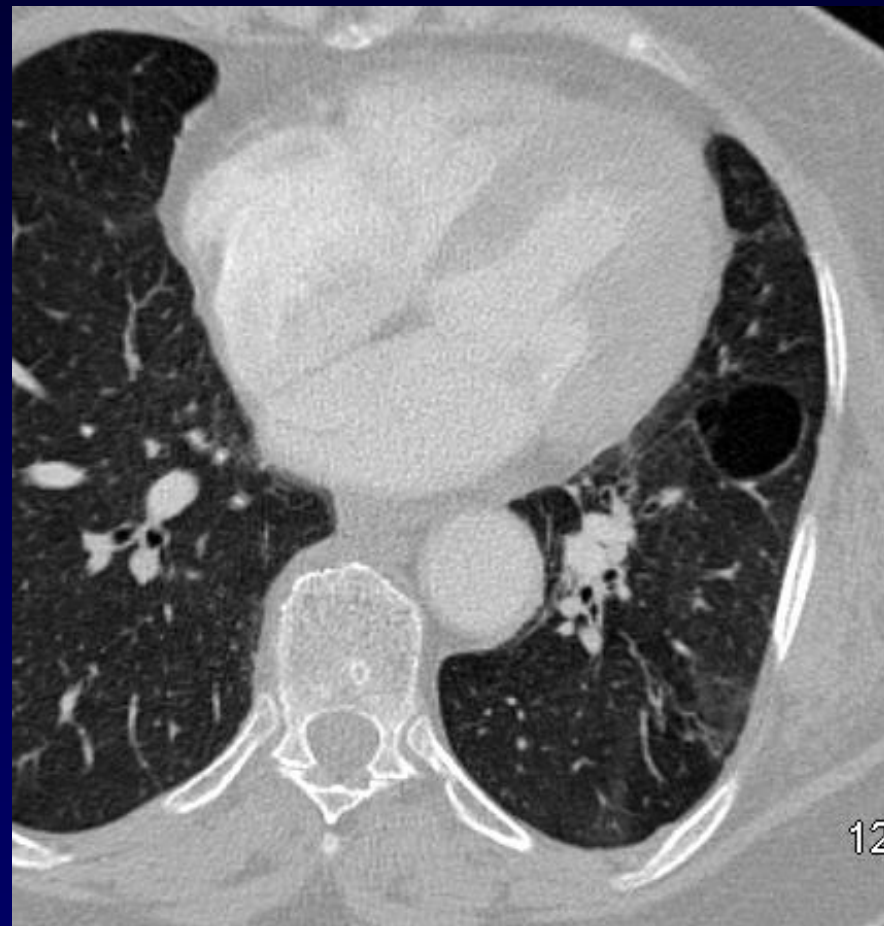

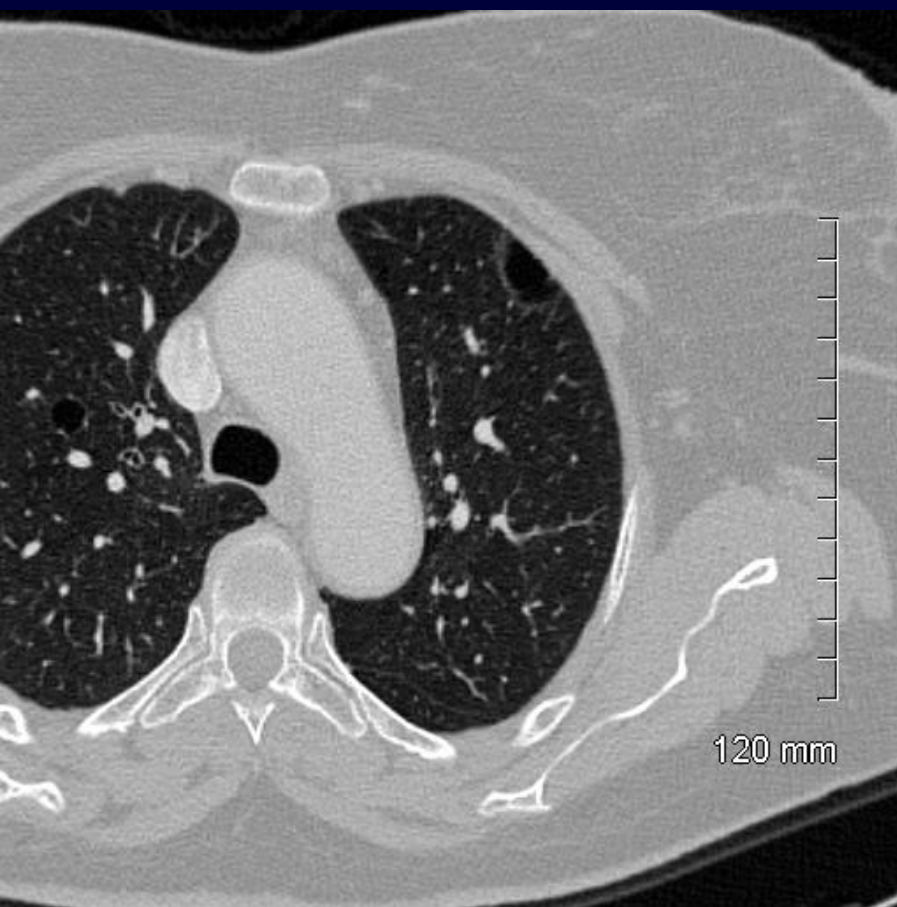

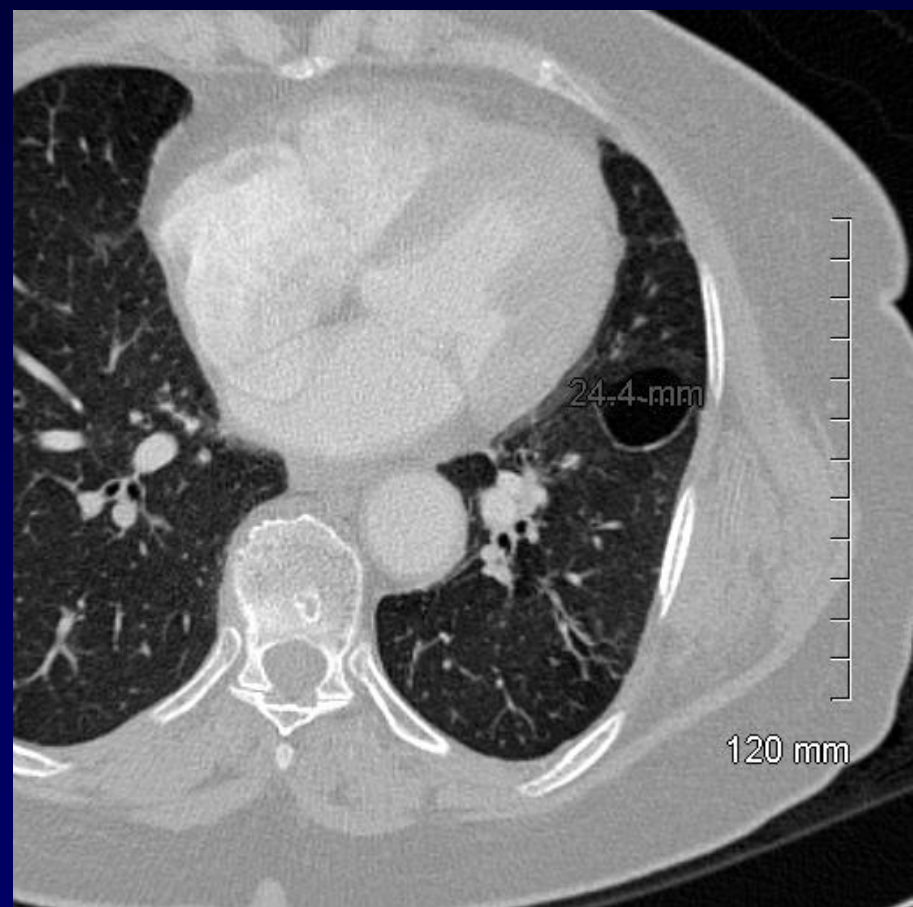

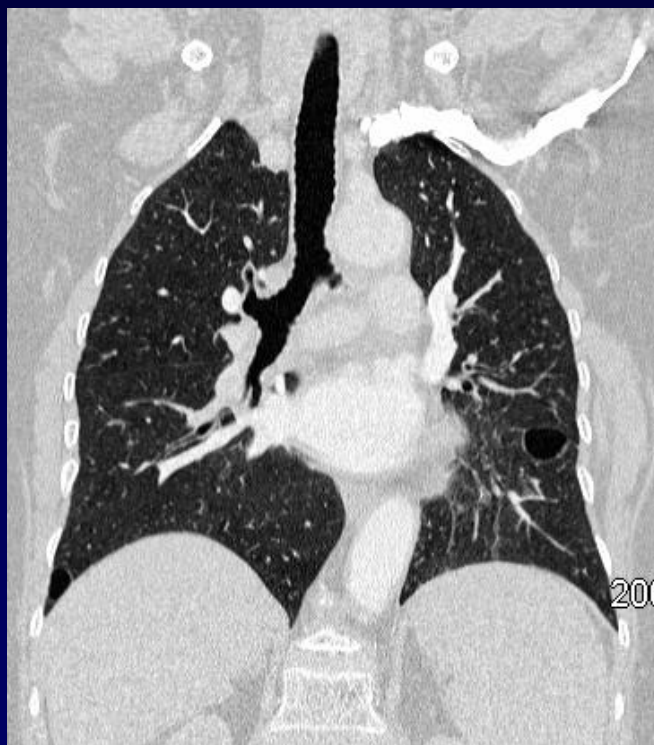

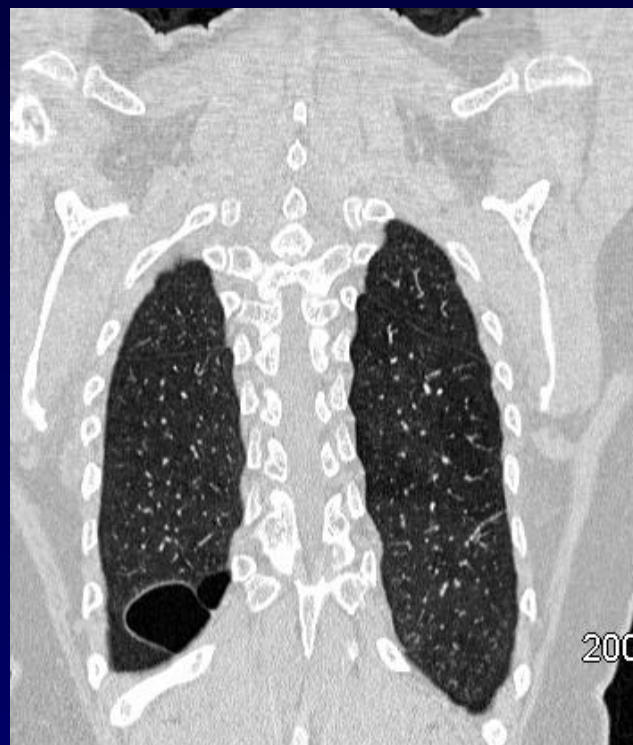

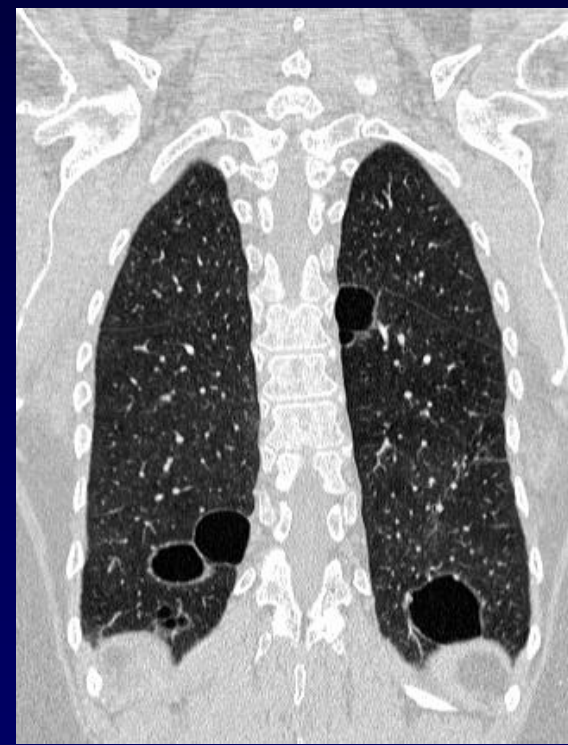

DIAGNOSTIC ?



Diagnostic

Kystes aériques pulmonaires...
dans synd . GOUGEROT- SJOGREN

