



J-GIRON – P -FAJADET

F, 46 ans

Discrète altération de l'Etat Général :

TDM « débroussaillage »

DECOUVERTE quasi « FORTUITE »

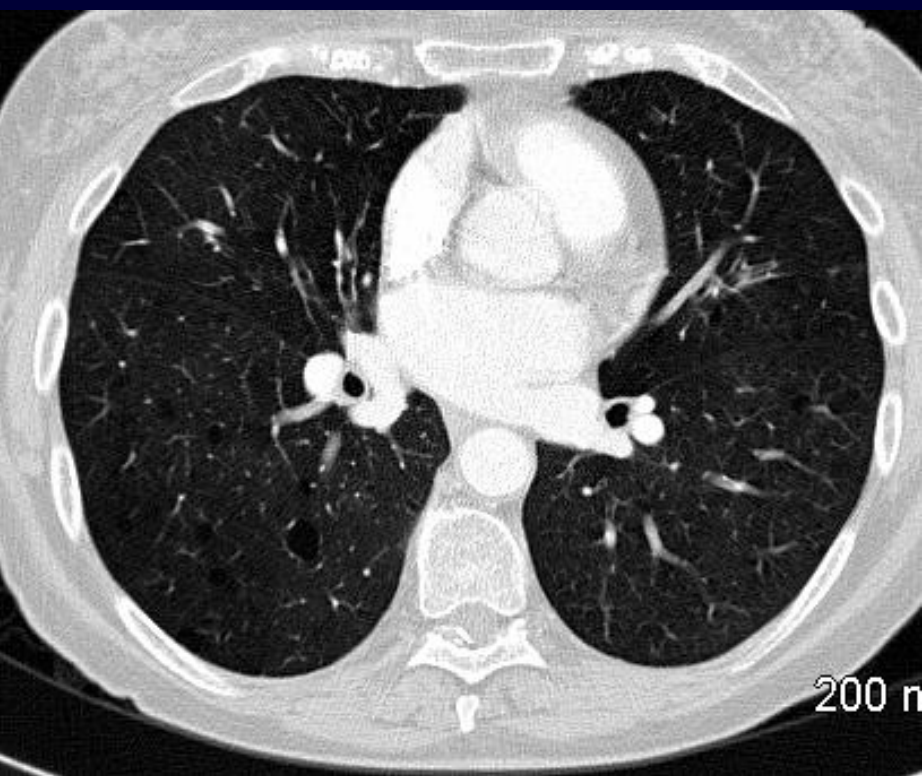

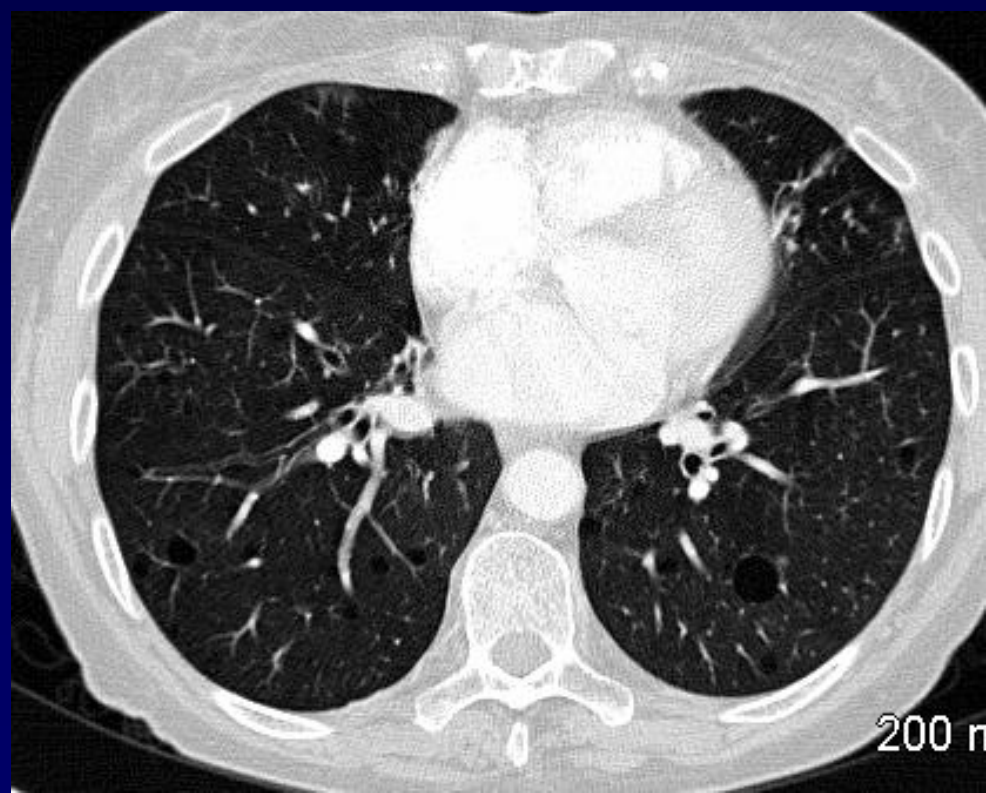

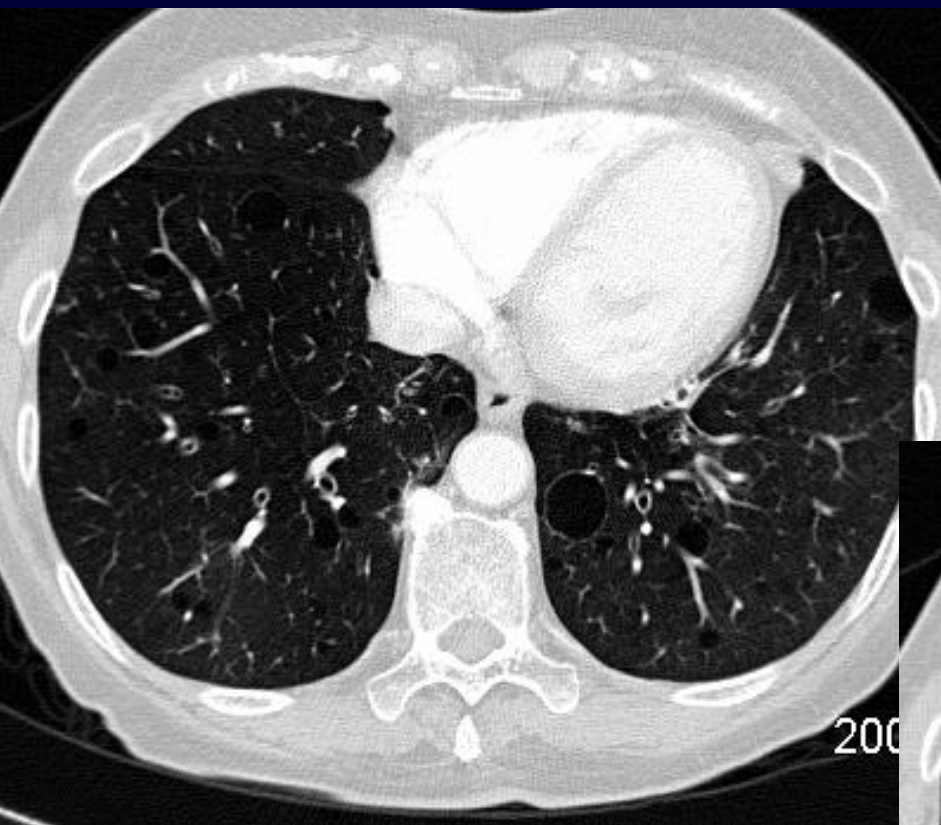

200



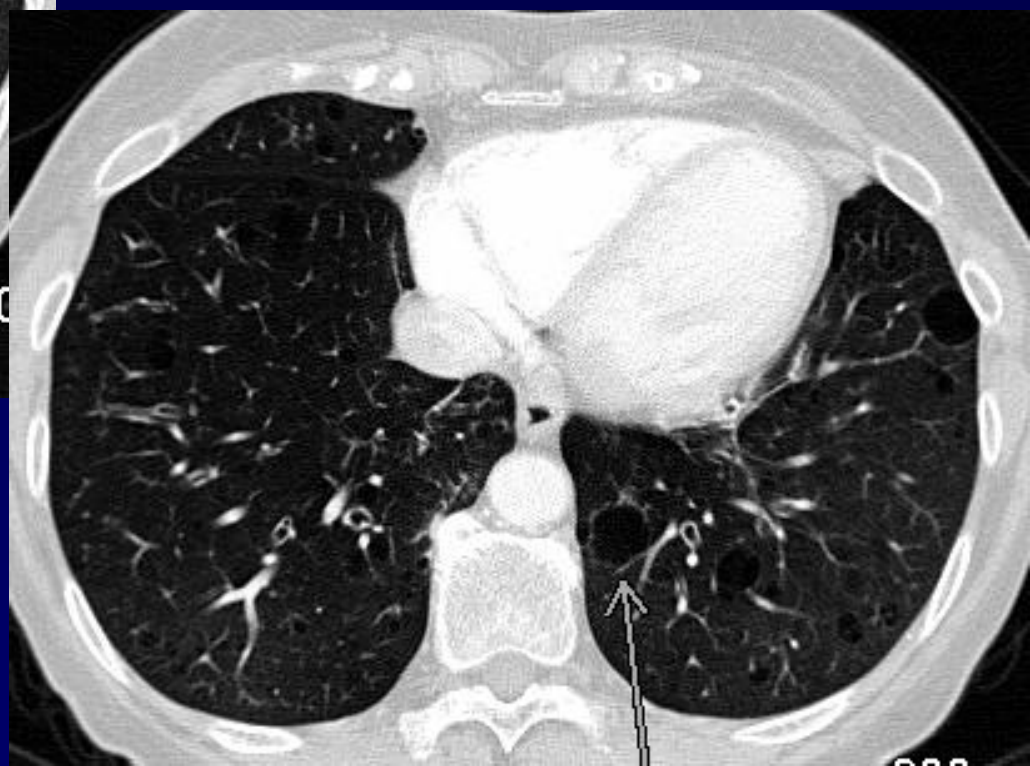

200





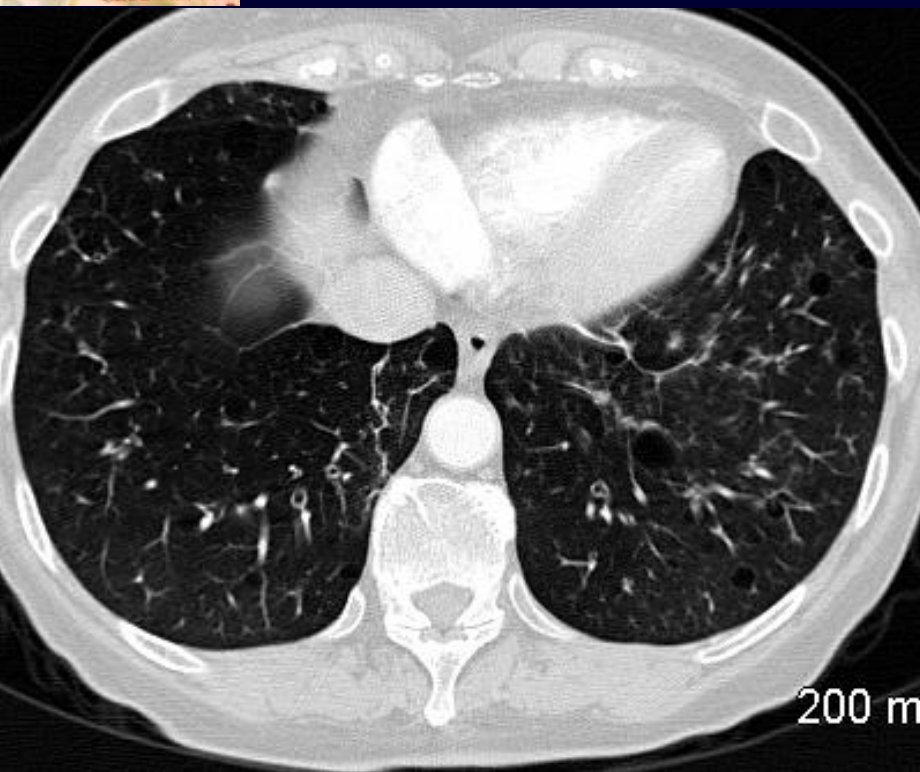

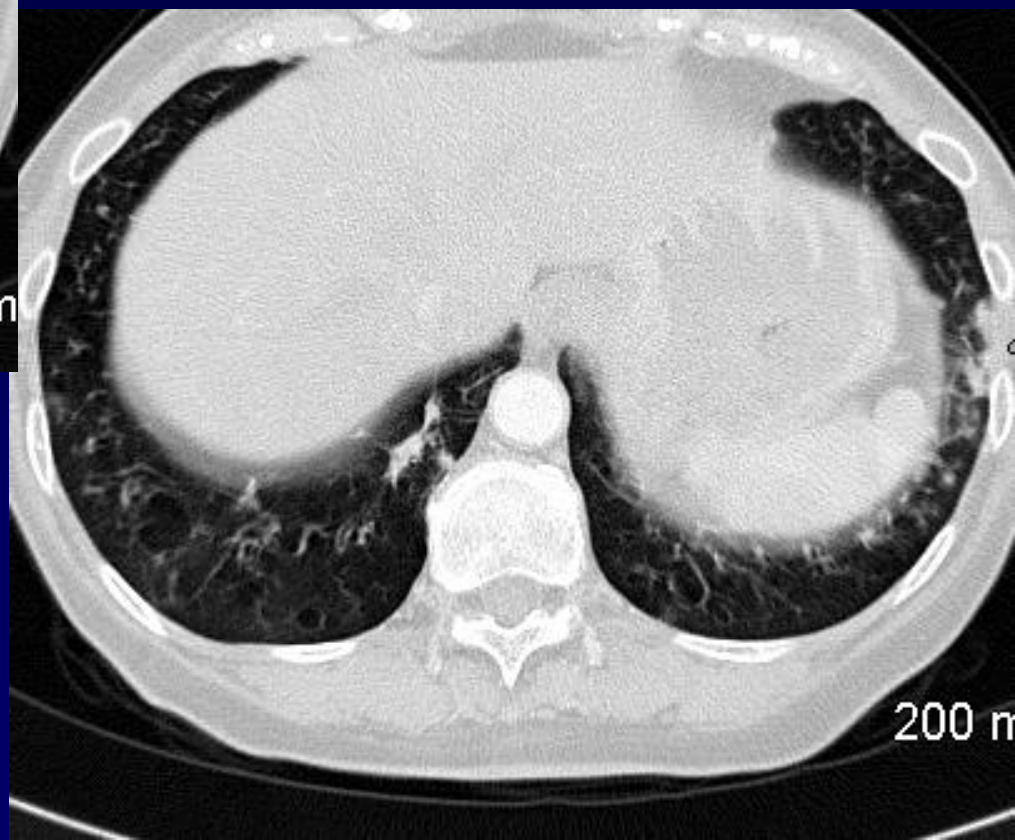

Diagnostic:

KYSTES PARENCHYMATEUX

Bilatéraux,

1à 2 CM



DIAGNOSTIC:

LBA (écarter cellularité « autre »)

L
Glandes salivaires
B

SSA A

Maladie de GOUGEROT ...LIP (?)