H, 24 ans

Cellulite amygdalienne d’origine dentaire

Chirurgie

RT au sortir du bloc

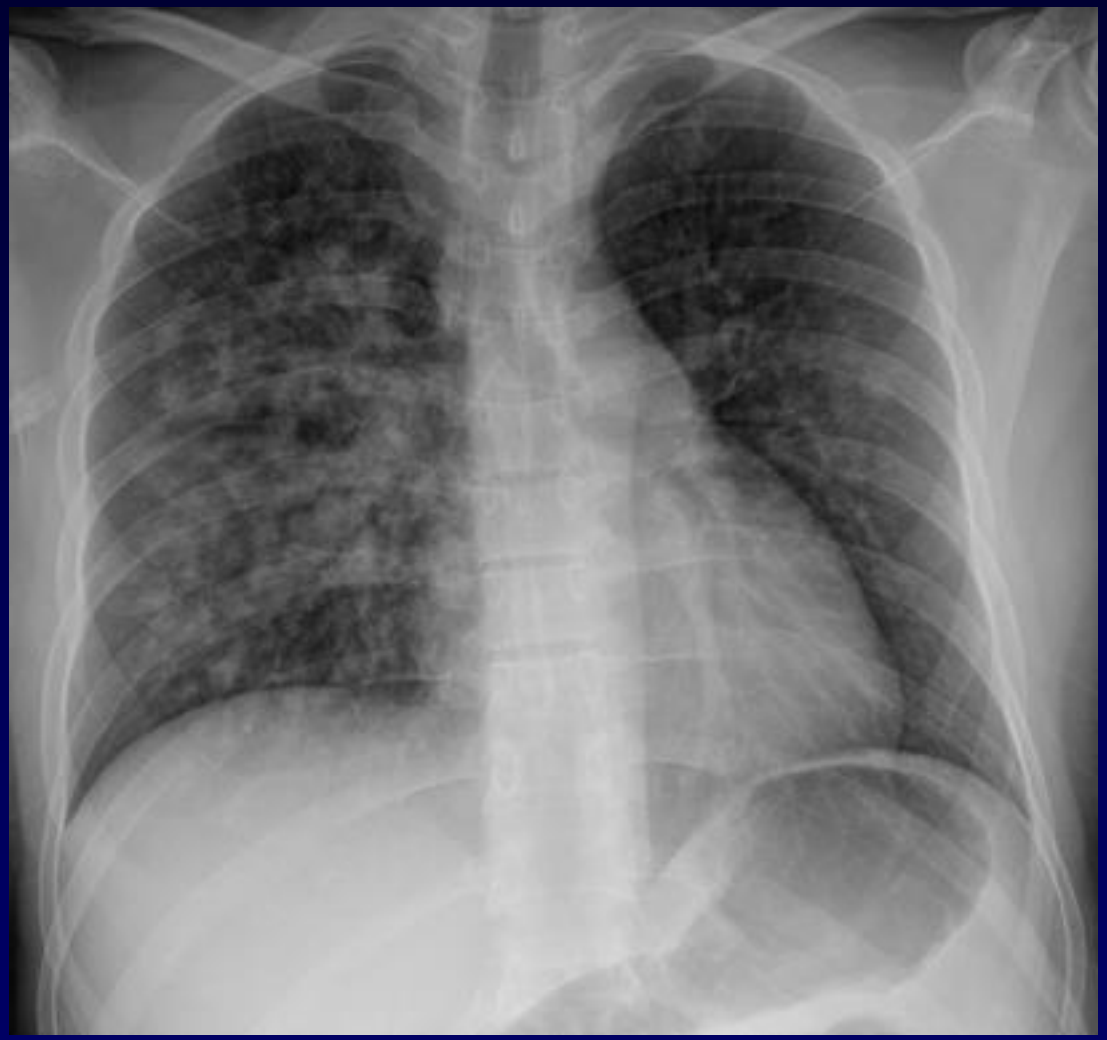

CLUB THORAX

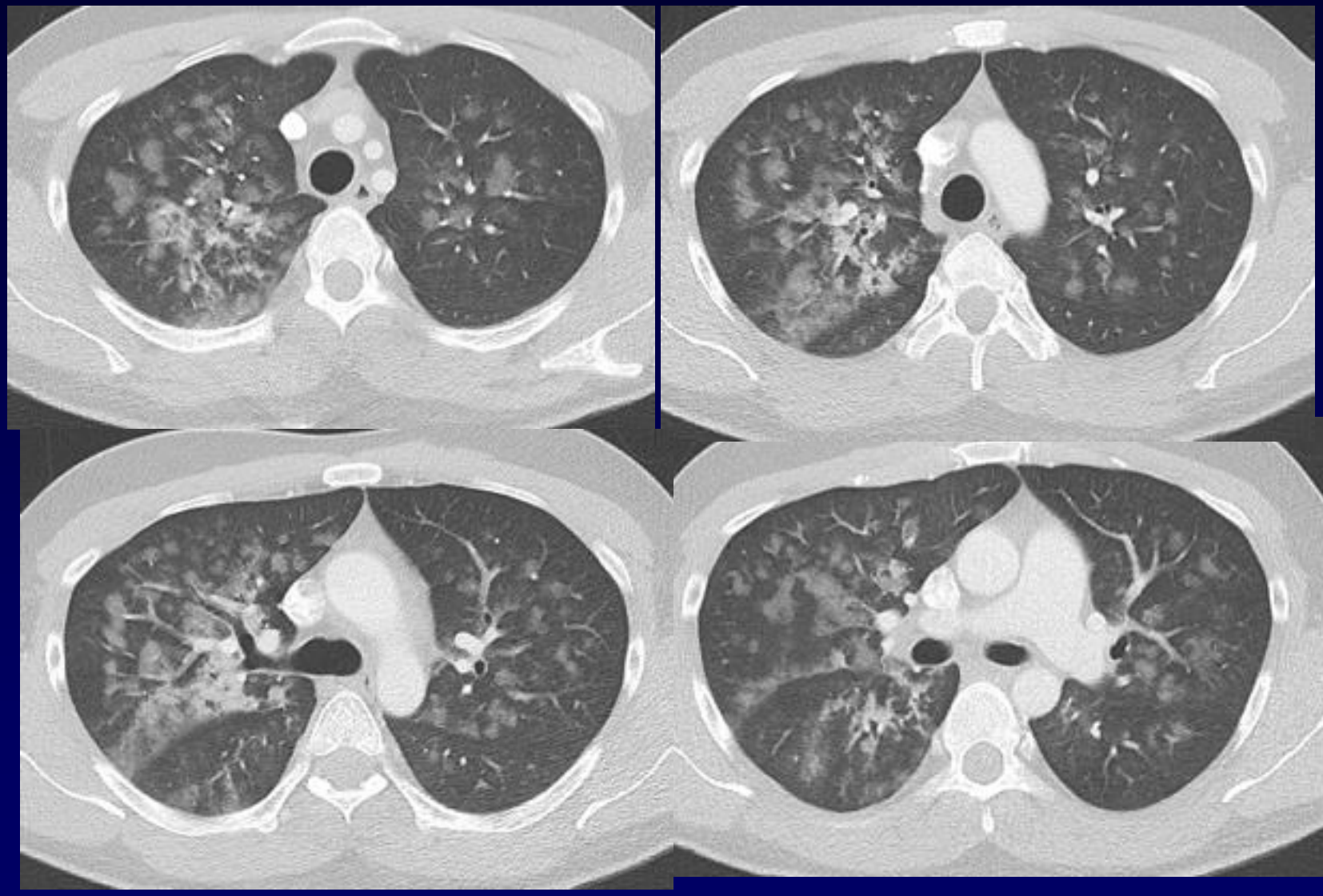

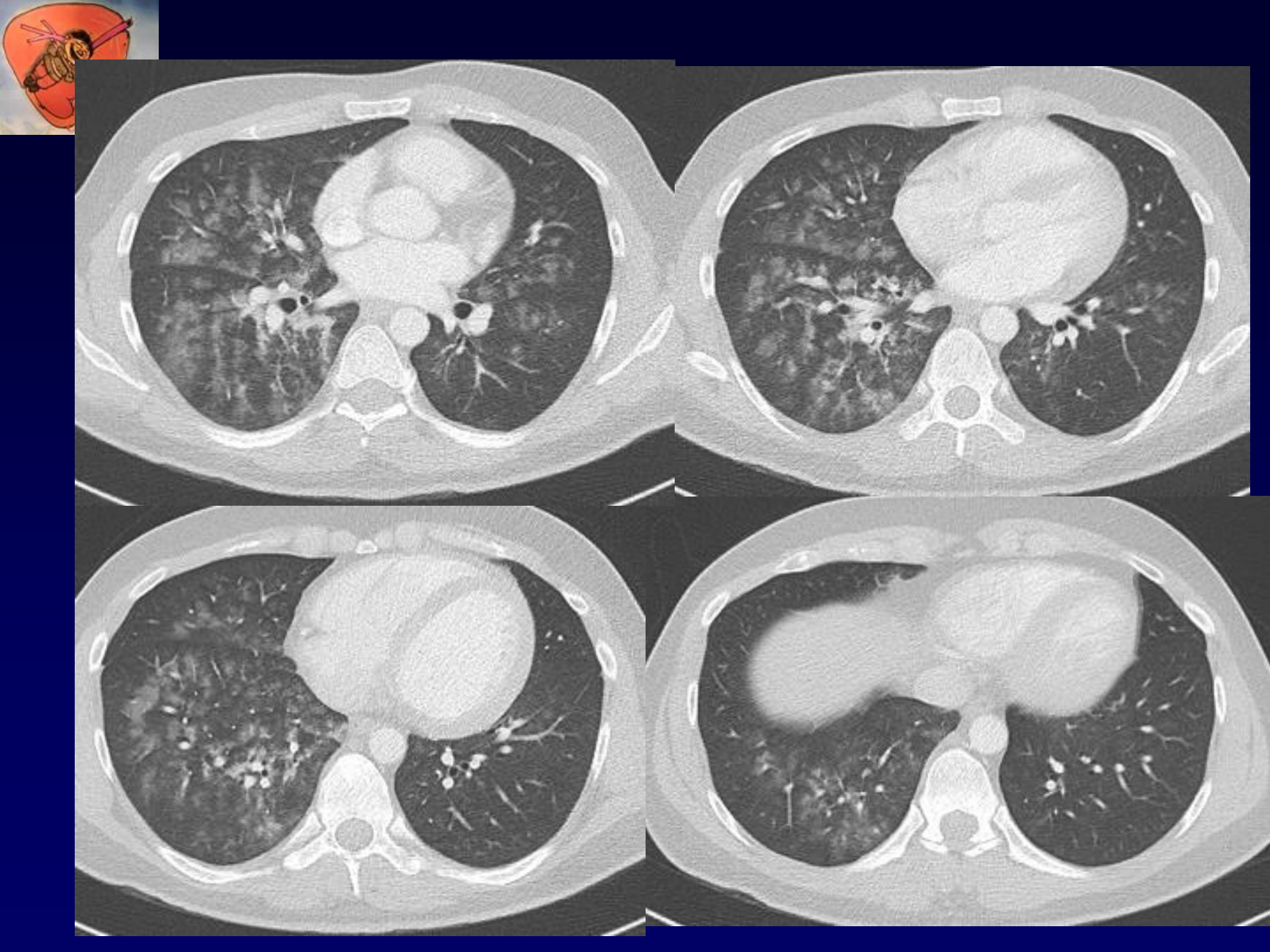

Anamnèse :

Extubation accidentelle à a fin du geste

Spasme respiratoire non ventilable

Ré intubation

Diagnostic ?

Diagnostic

Pneumopathie d’inhalation ?

Oedème pulmonaire ?