

LMETGE

H, 66 ans

Antécédent tumoral musculaire malin

7 ans auparavant









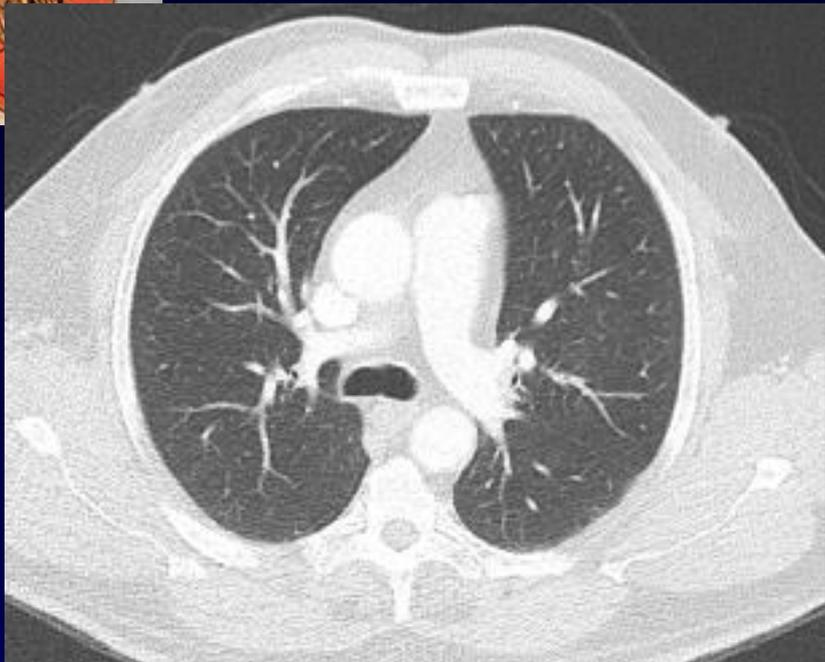

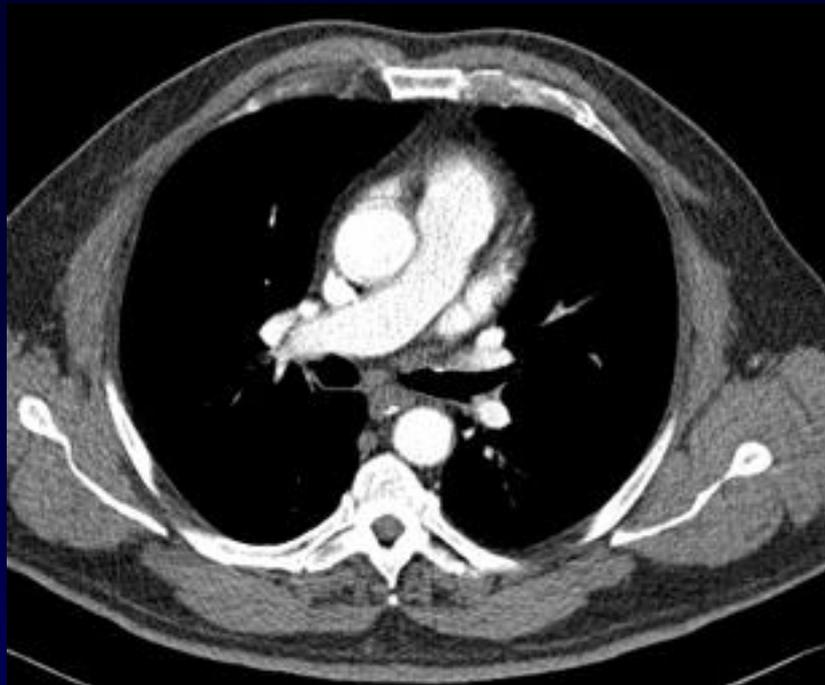

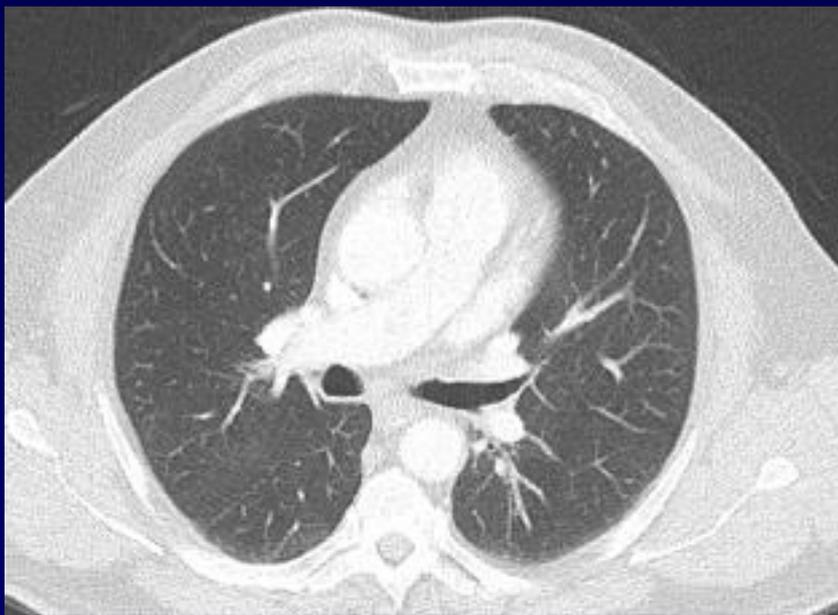

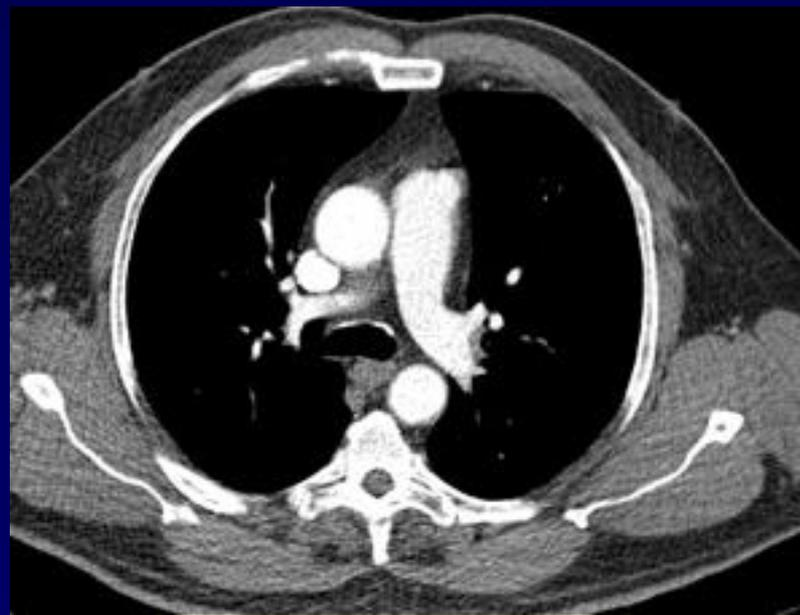

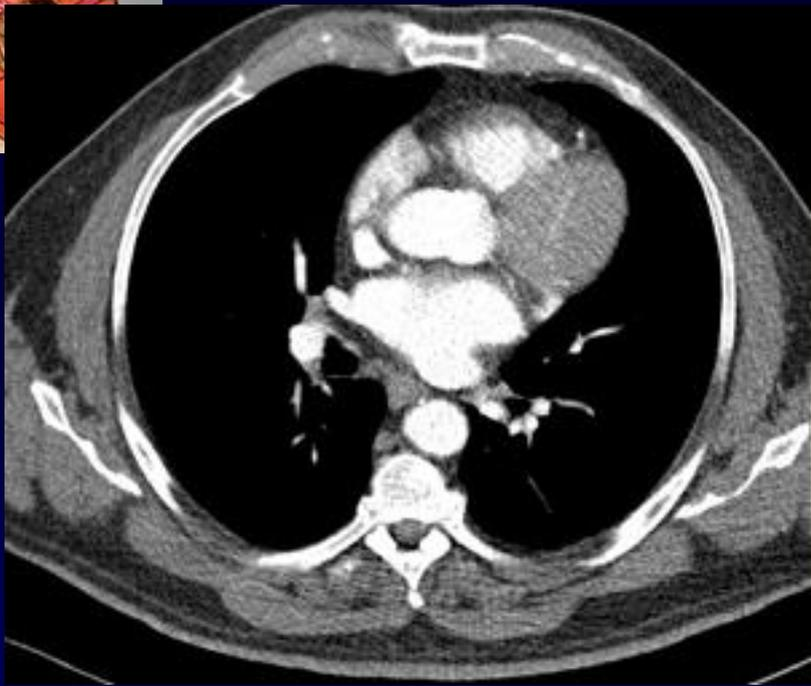

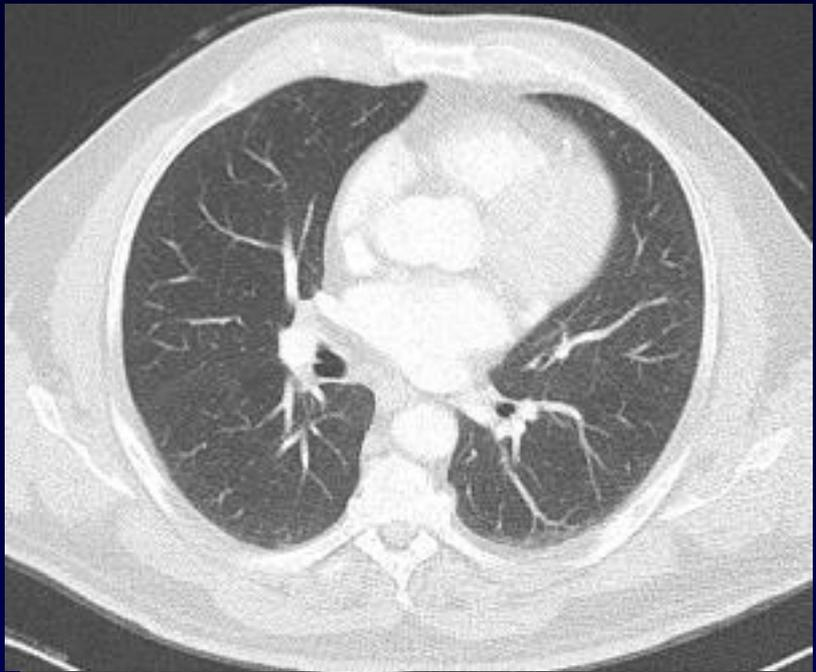

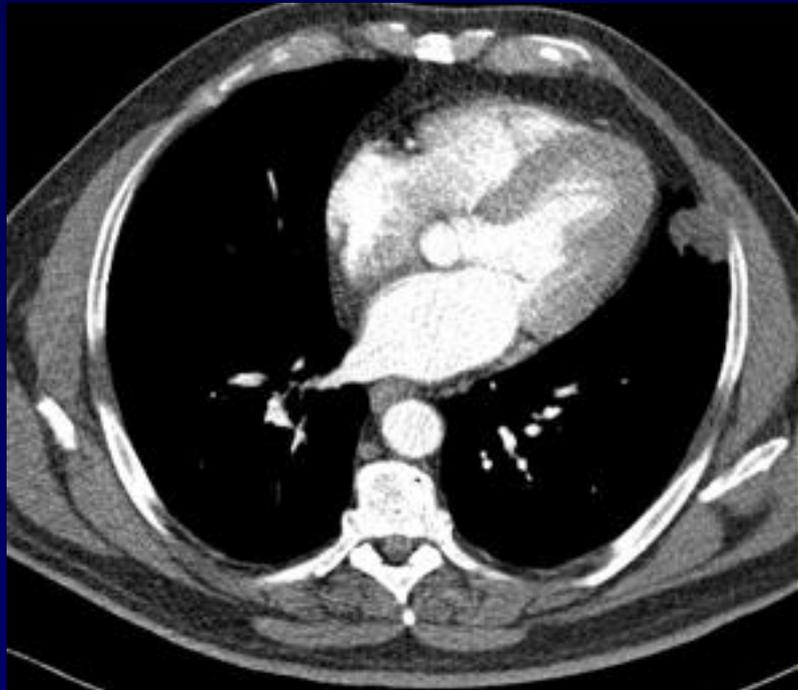

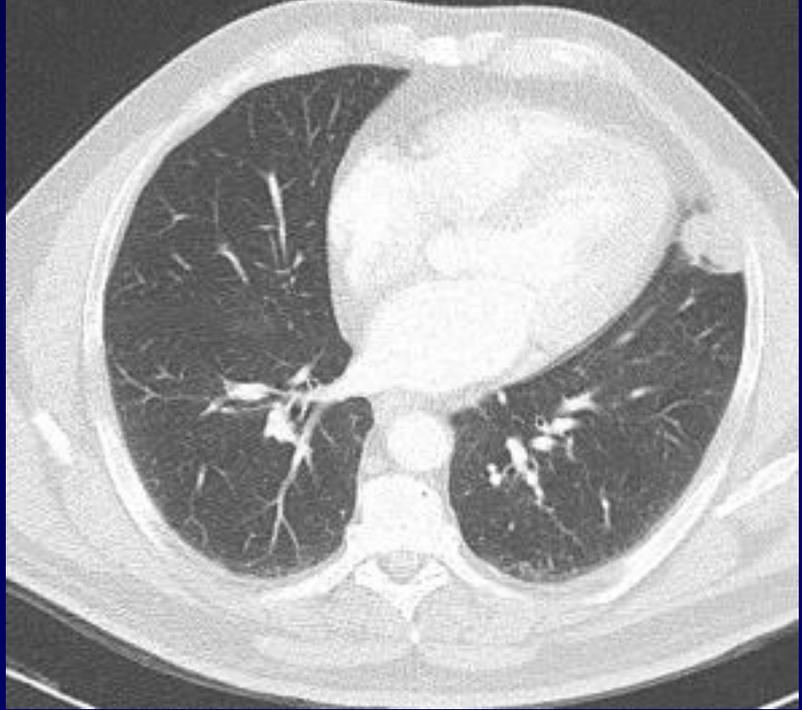

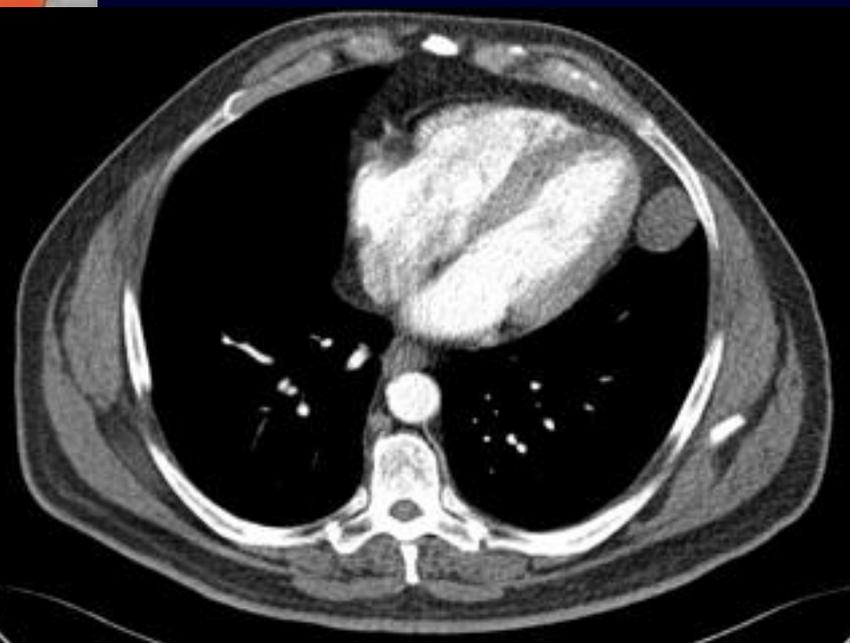

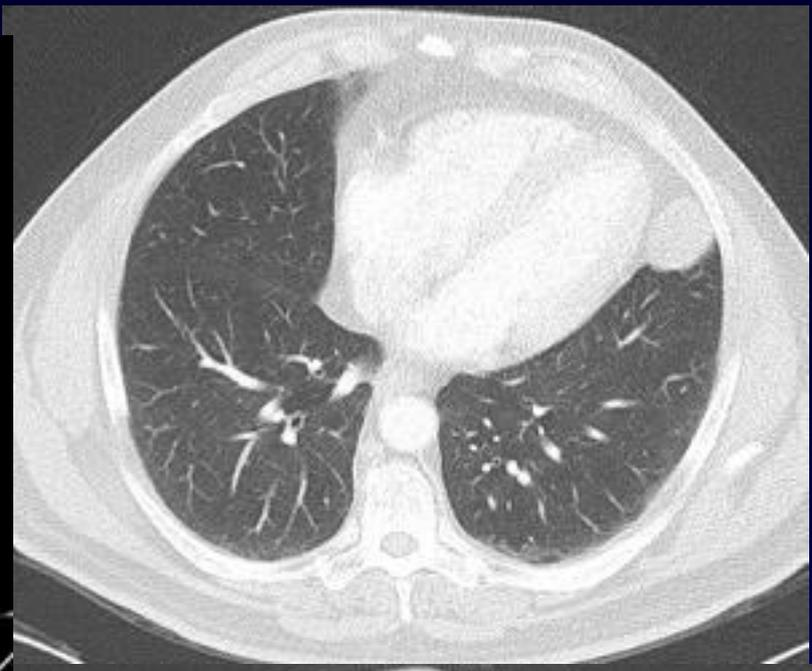

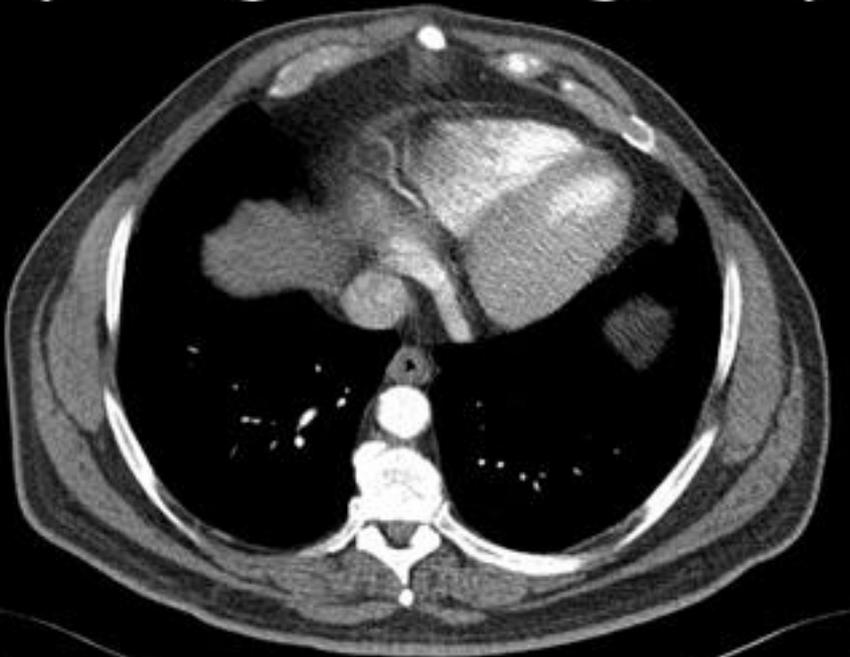

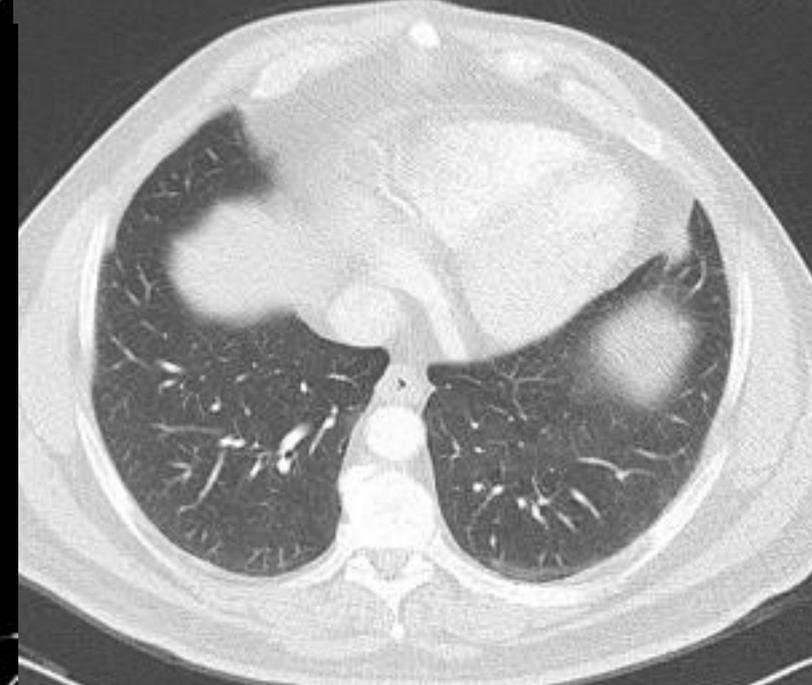

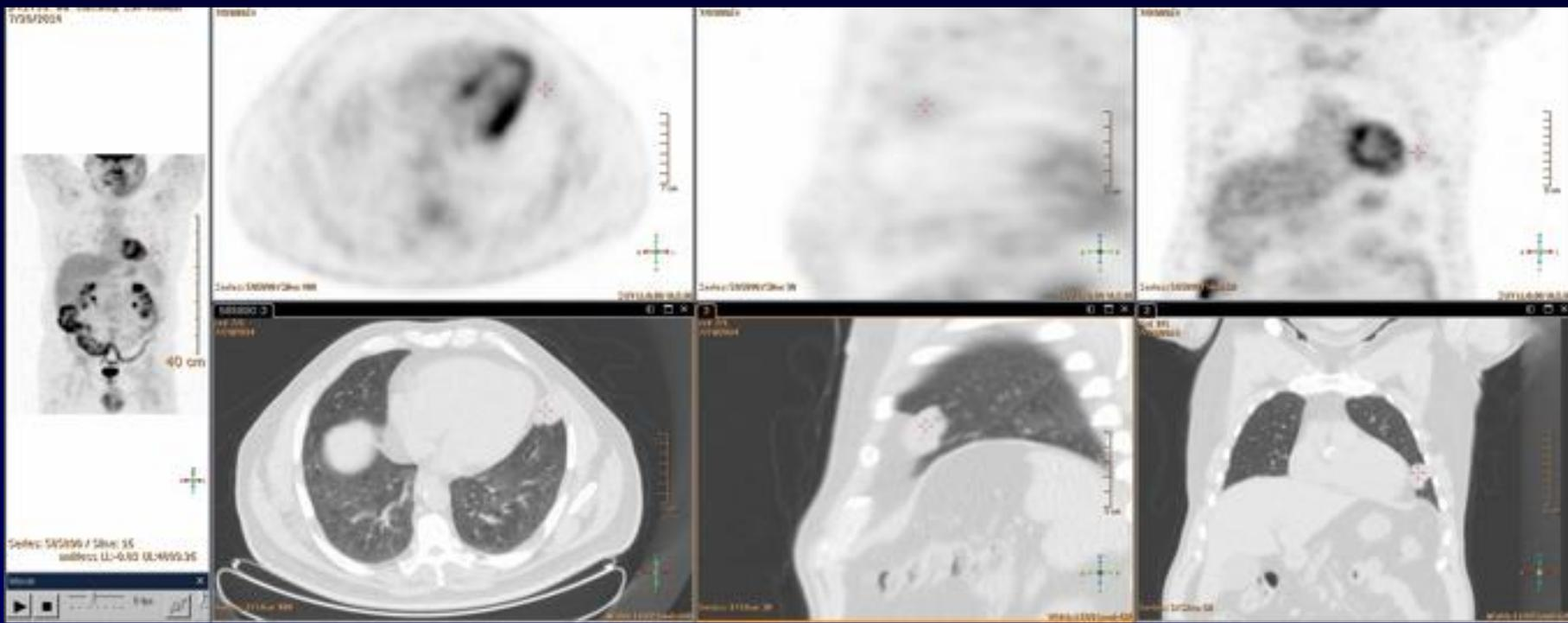

TEP non fixant



Diagnostic ?



# Diagnostic

Métastase pulmonaire de liposarcome myxoïde