J-GIRON – P -FAJADET

H de 26 ans

AVP











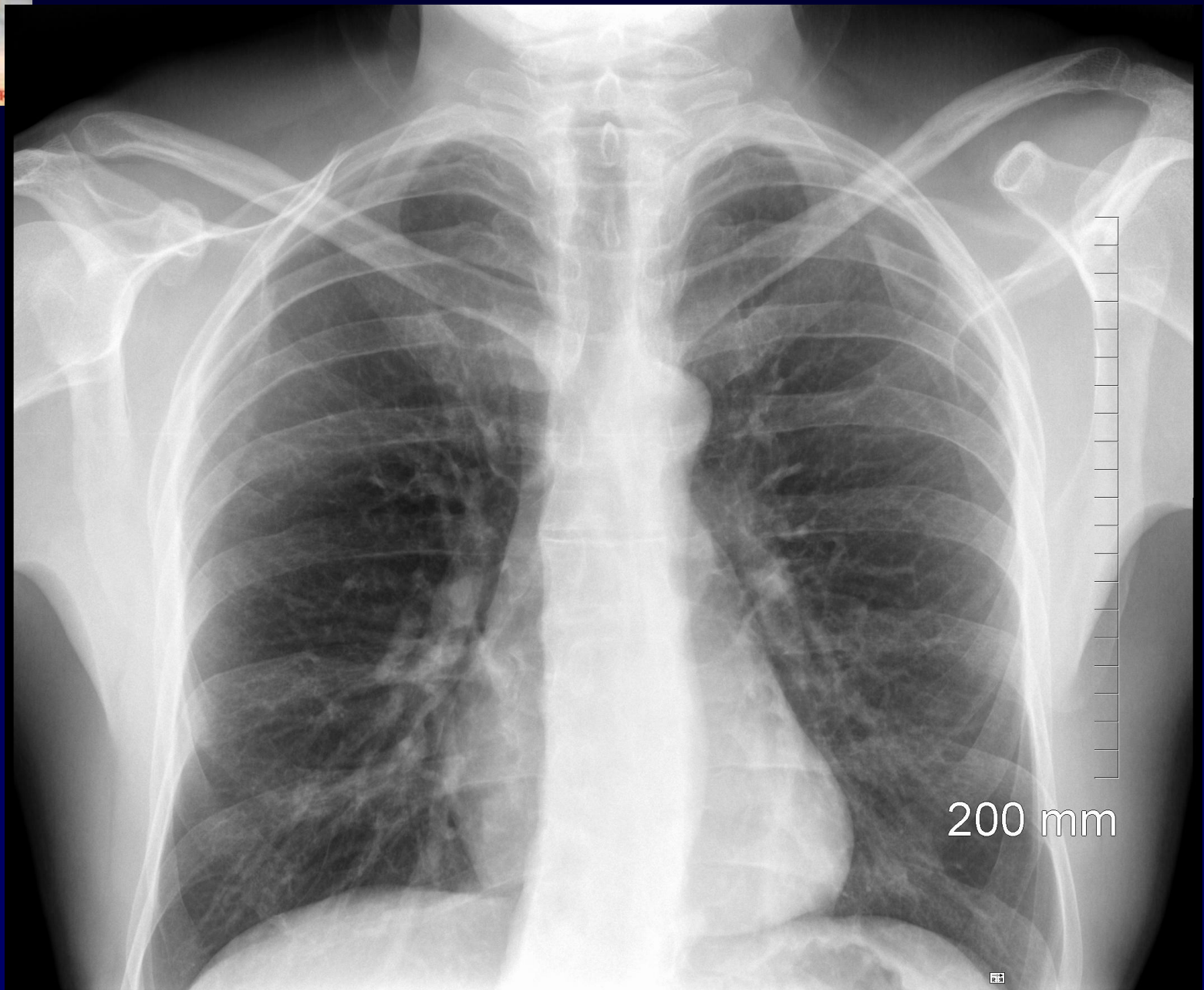

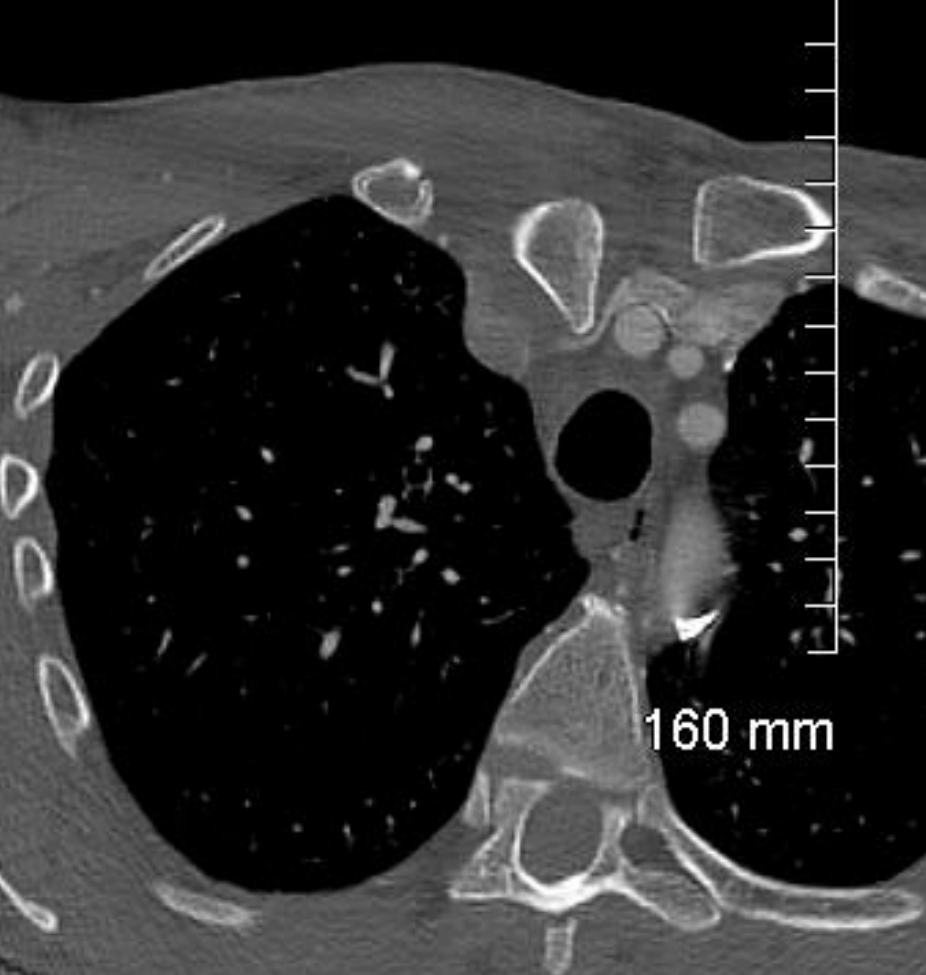

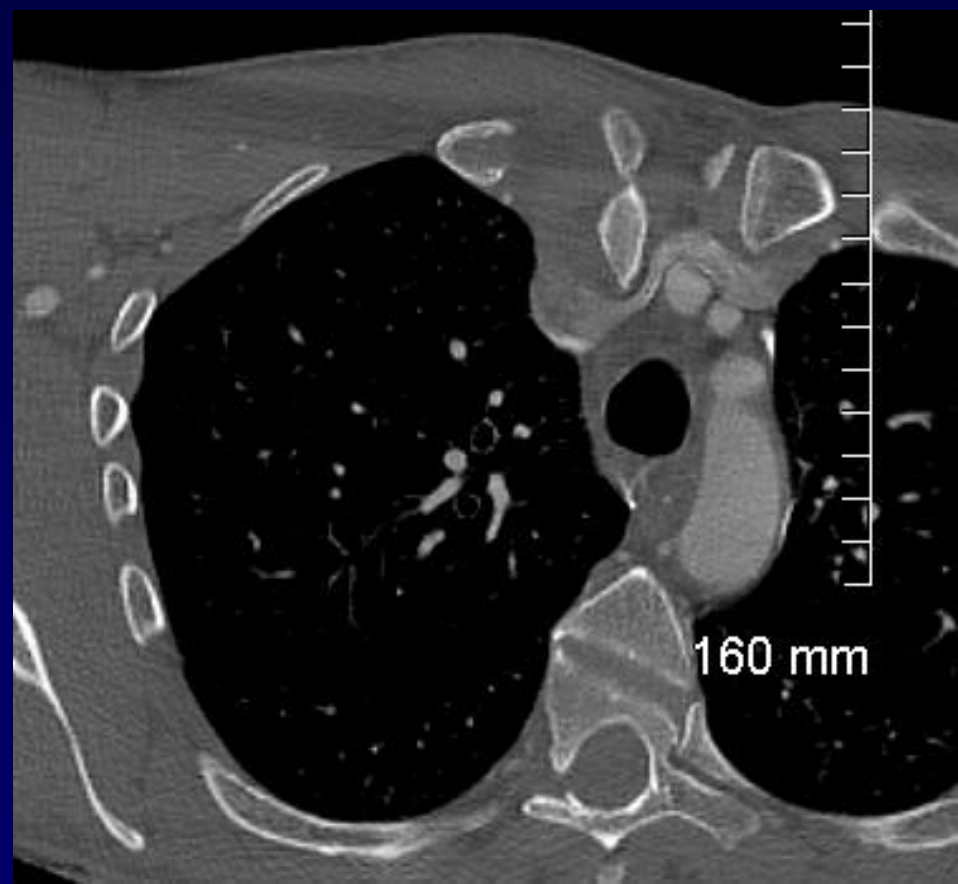

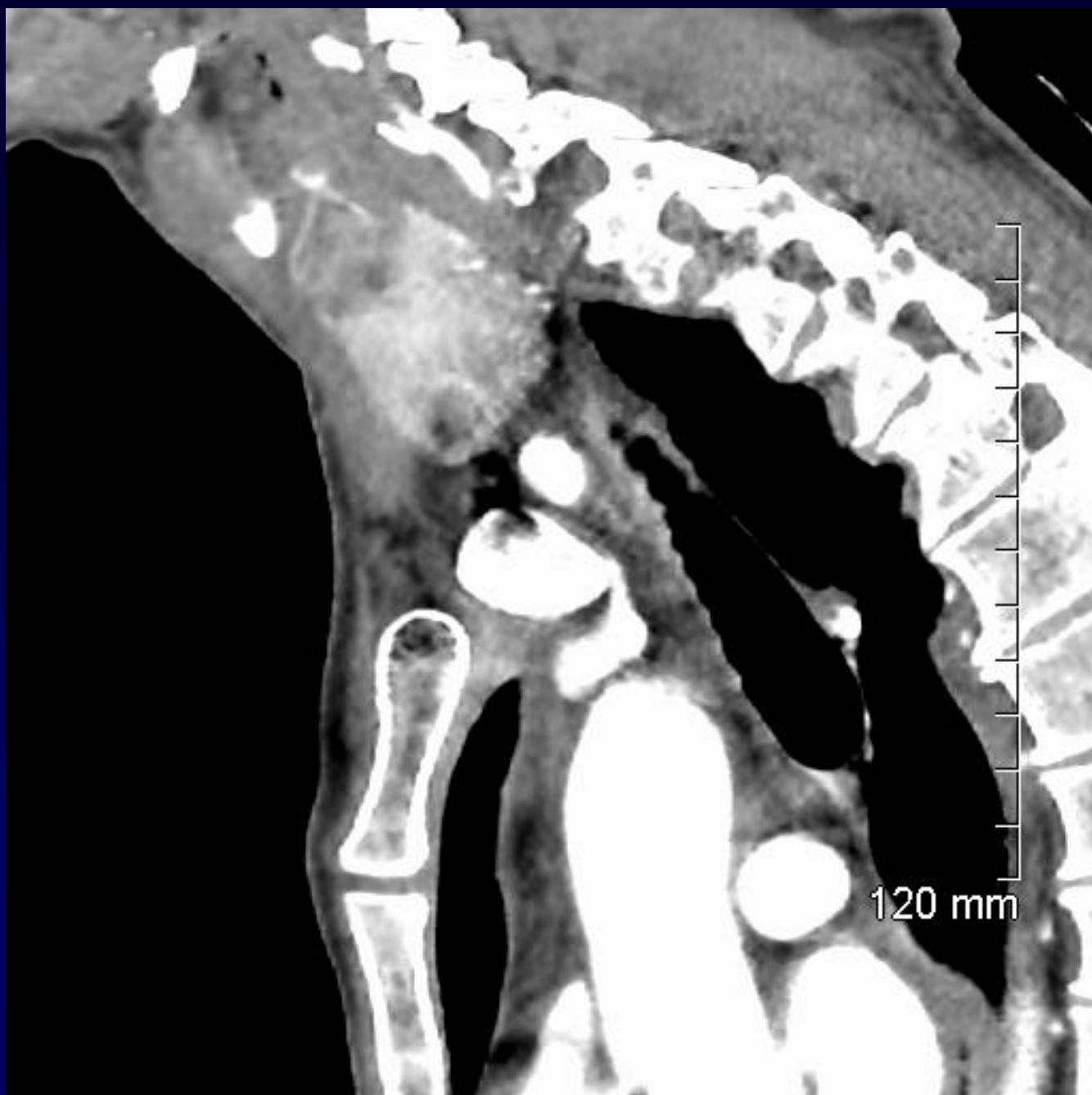

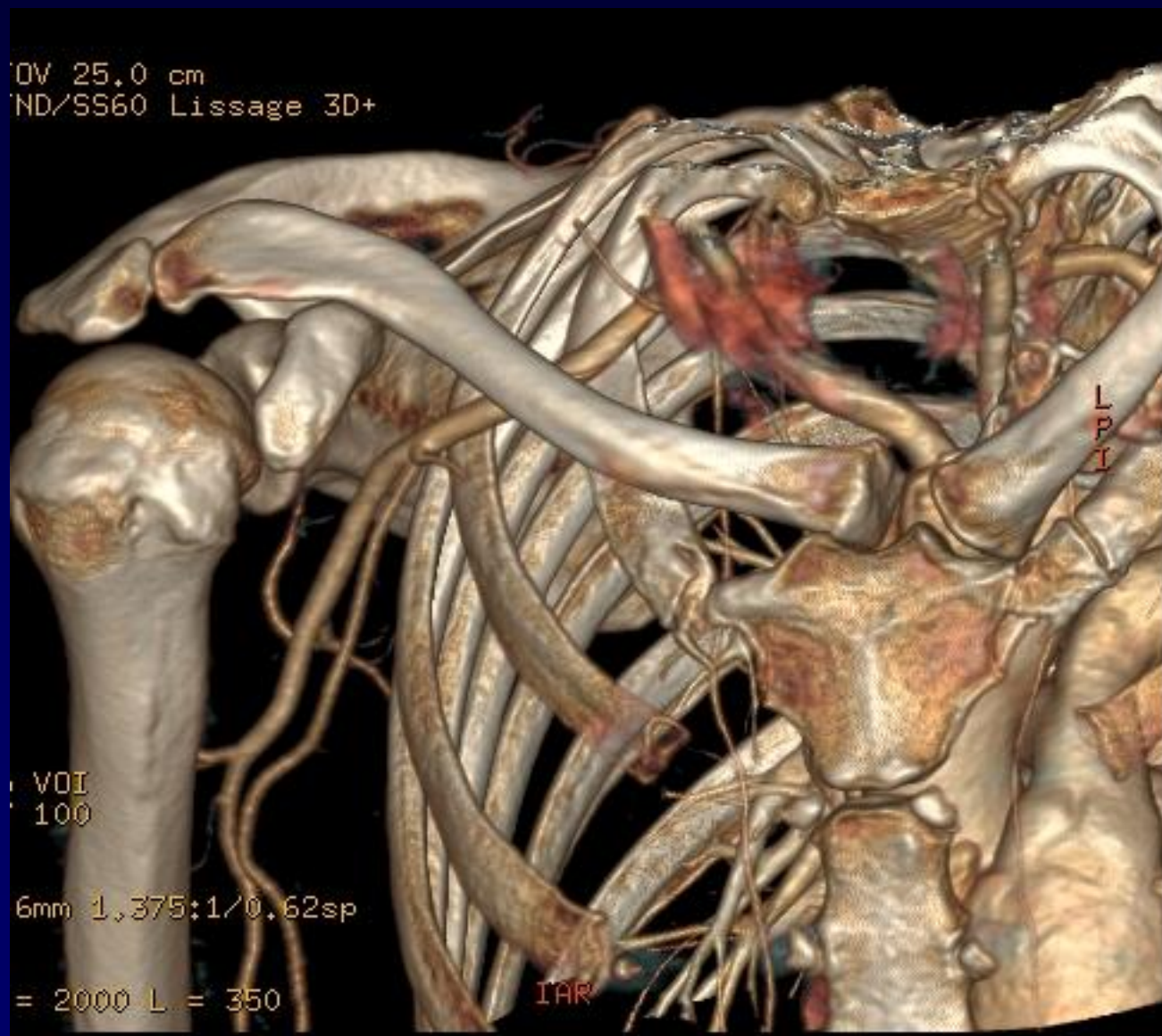

Volume Rendering No cut

Ex: Sep 17 2013

DFOV 20.0 cm
STND/SS60 Lissage 3D+





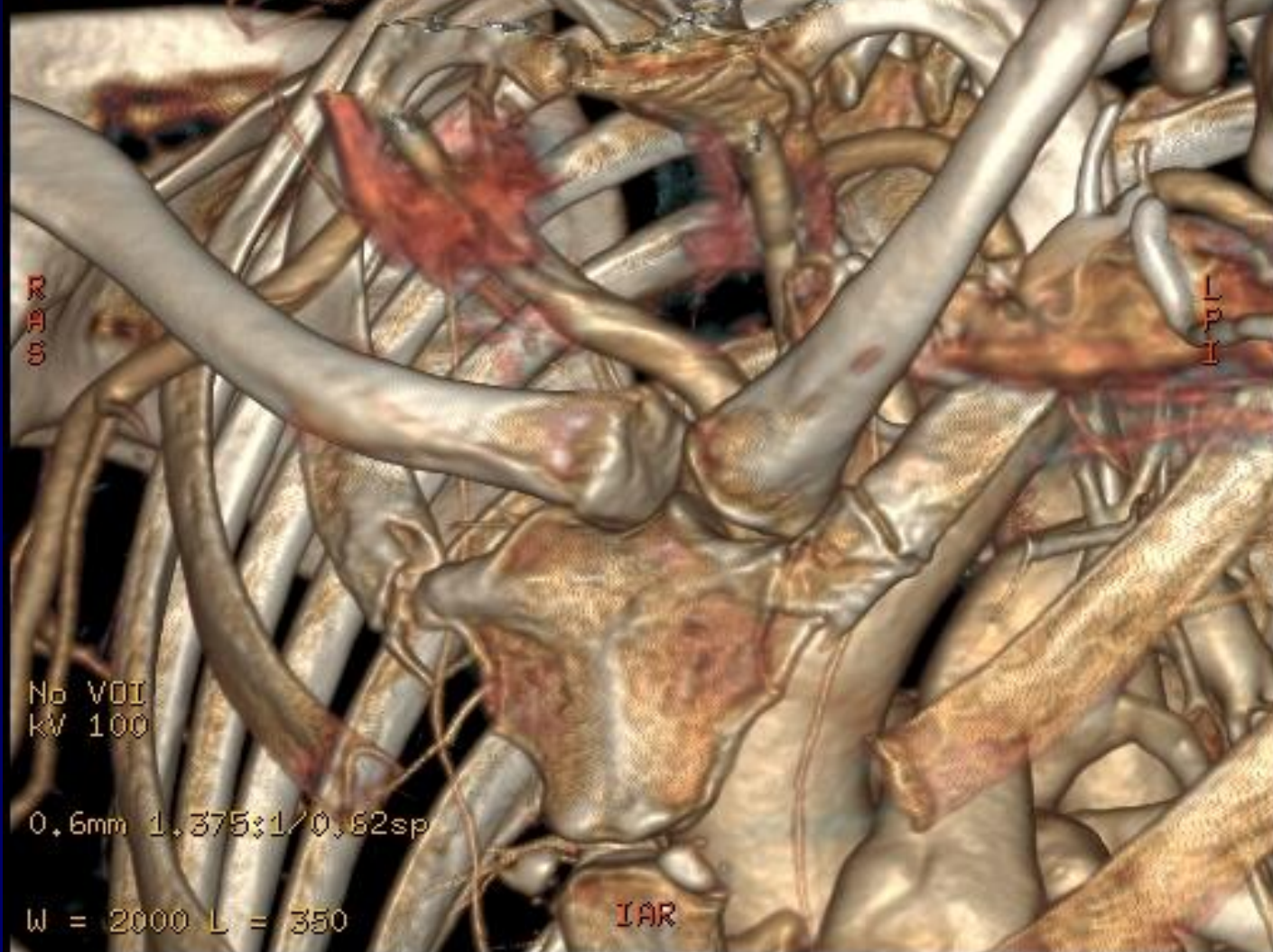

DIAGNOSTIC ?



Diagnostic :
LUXATION STERNO –CLAVICULAIRE

Risque vasculaire : veine innominée...

.....Puis ...gerbe ...



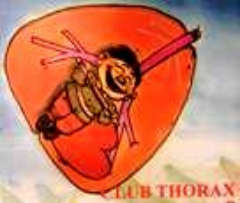

APRES REDUCTION

DEBOUT

