Alexis LACOUT

Patient de 69 ans

Toux chronique



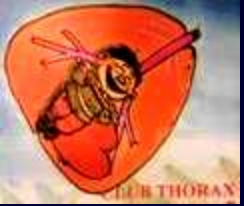

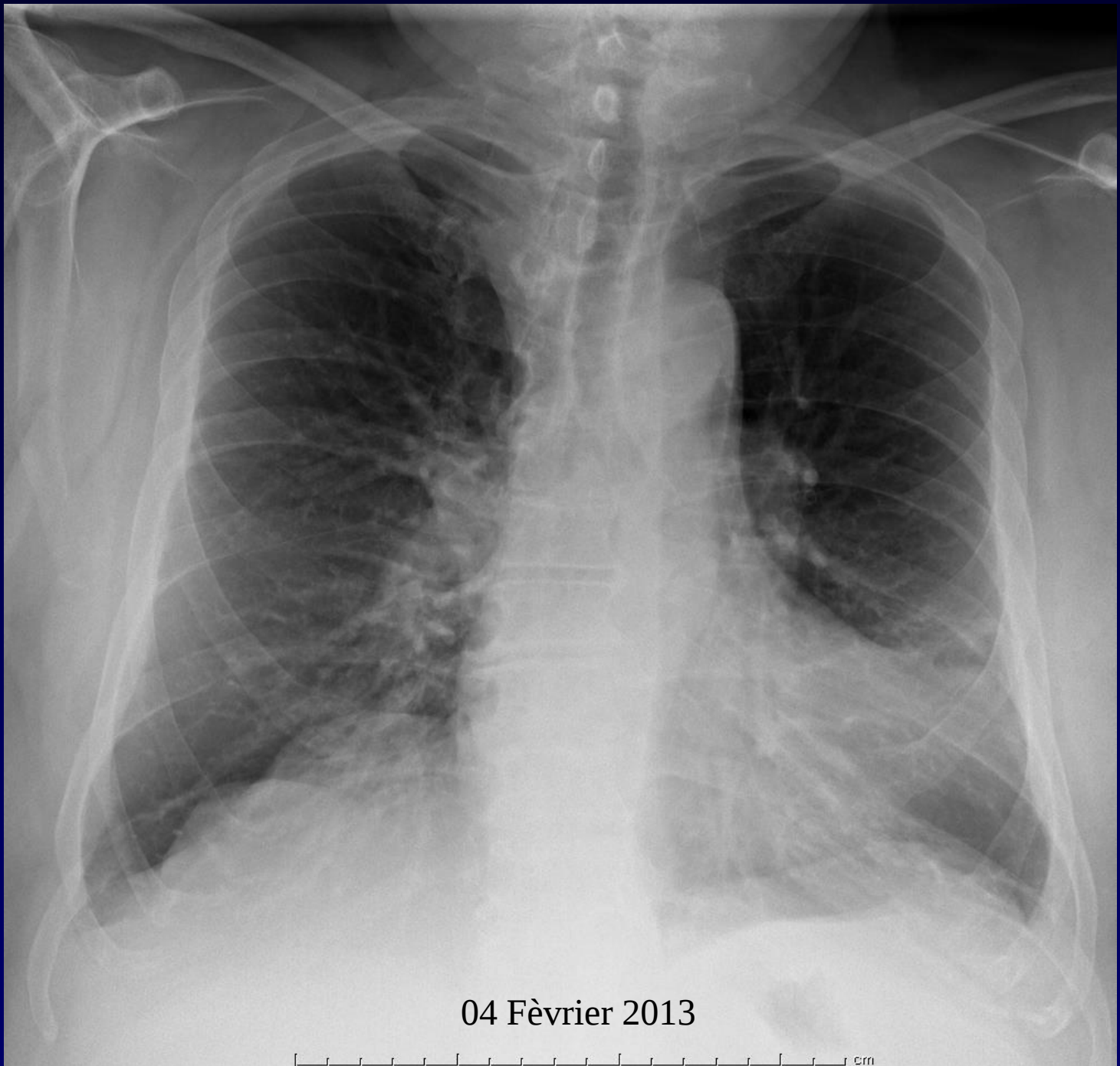

04 Février 2013







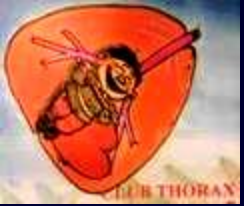

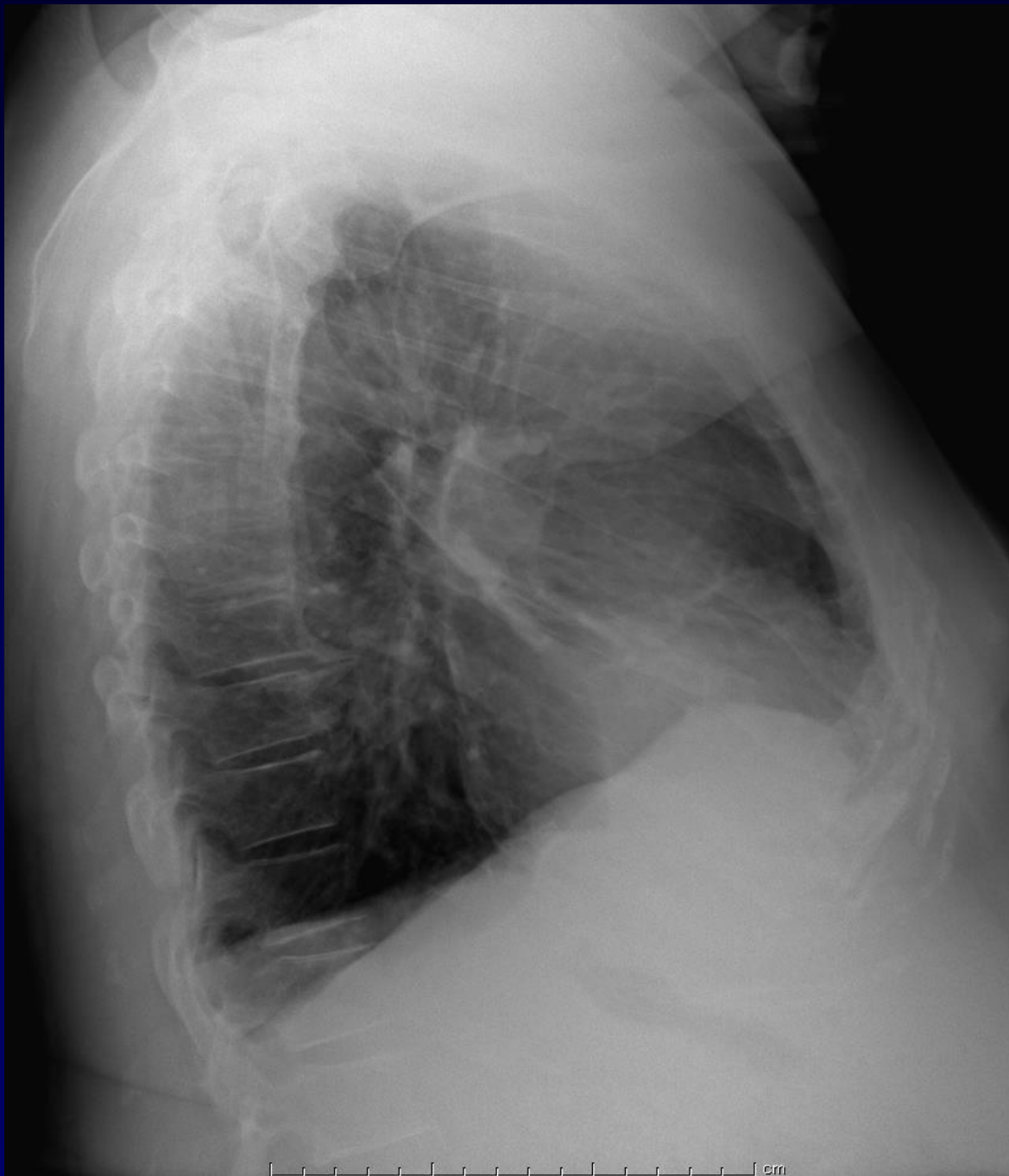

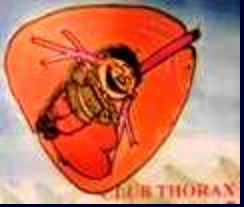

Scanner





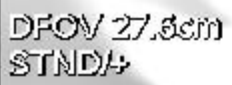

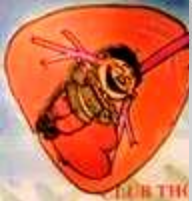

DEPT OF POSTGRADUATE
STUDIES

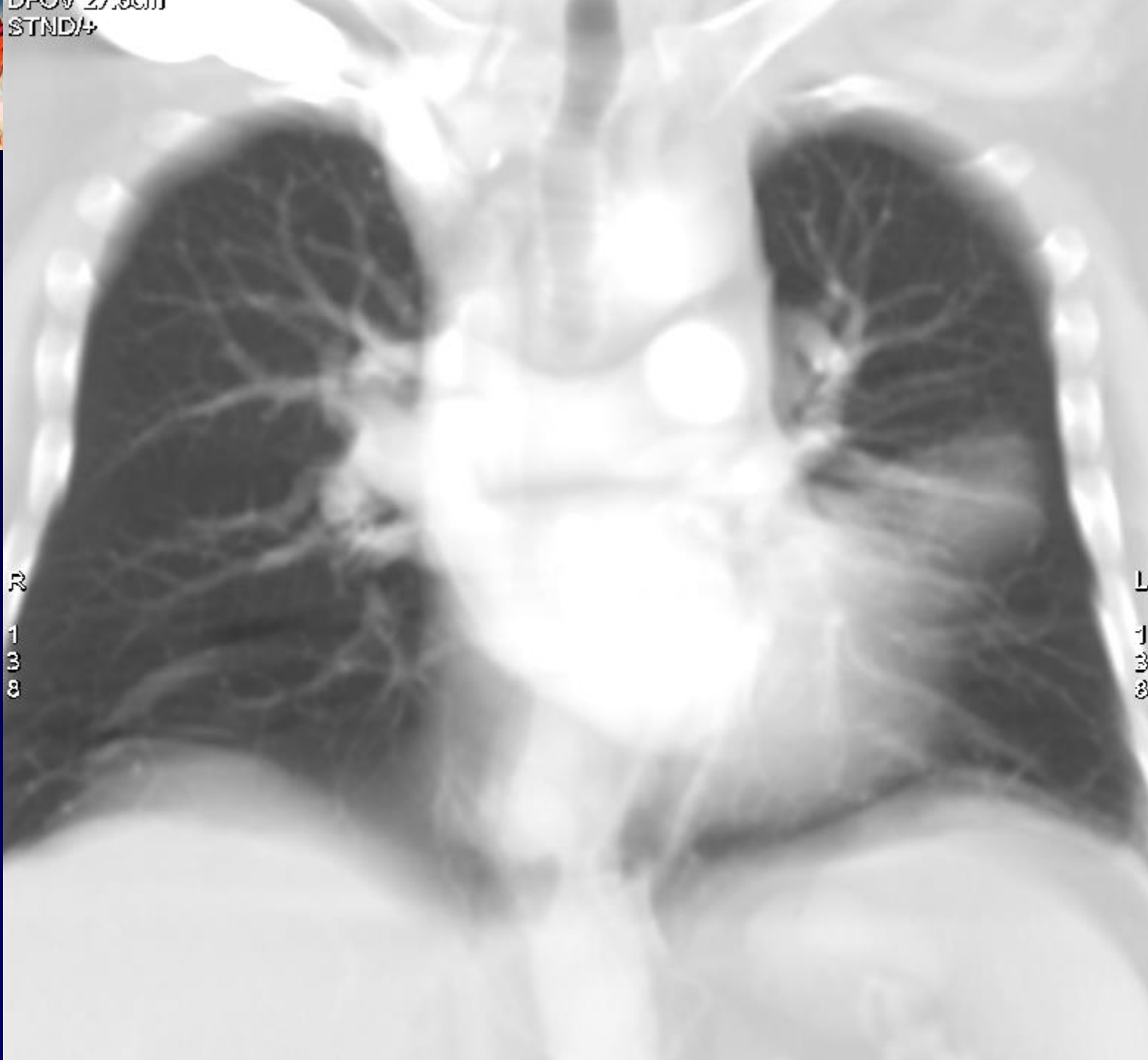

22
1
3
8

1
1
3
8



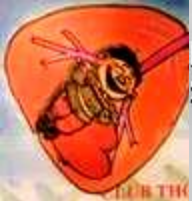

DFOV 27.5cm
STND4



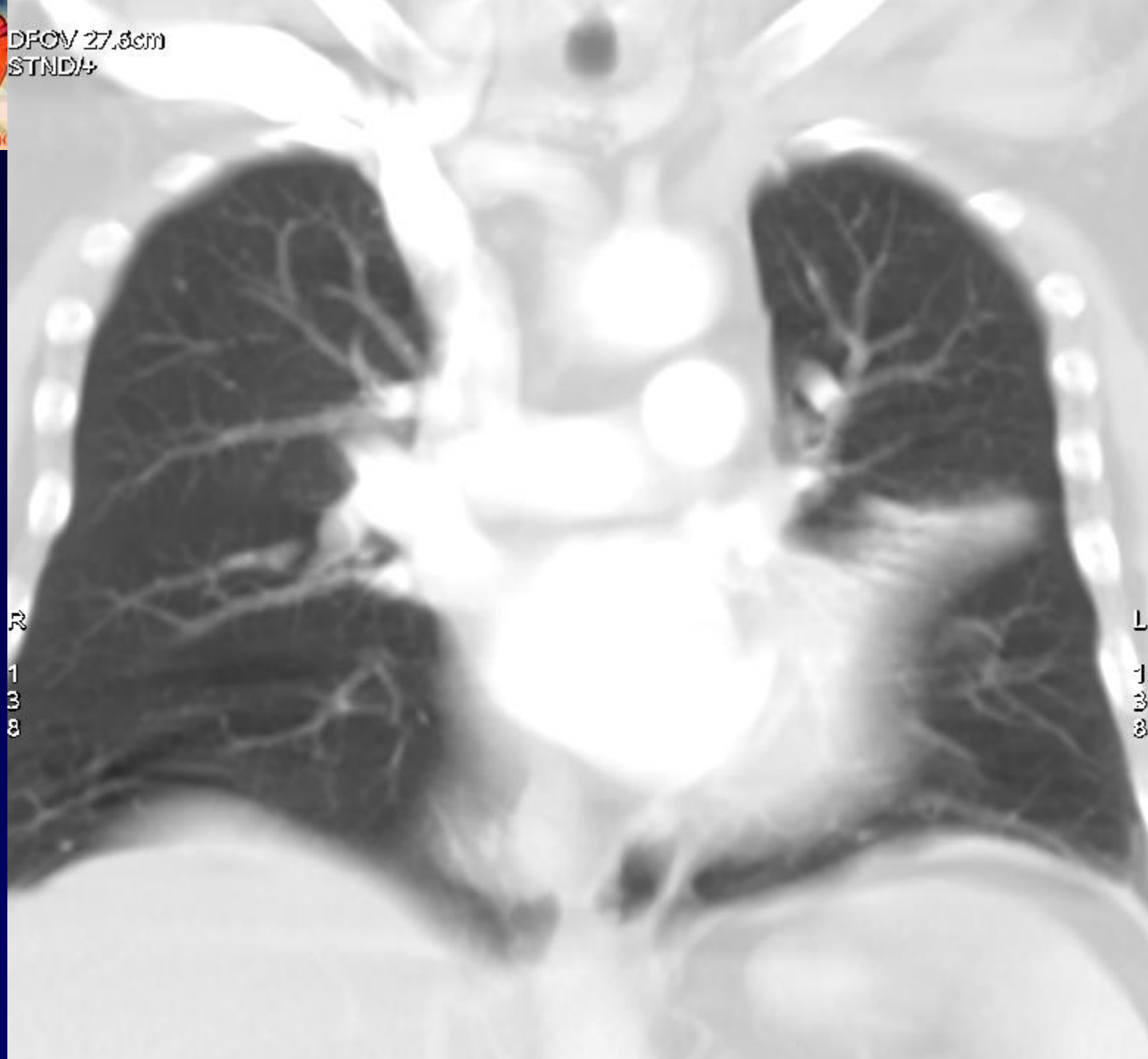

2
1
3
8

1
1
3
8



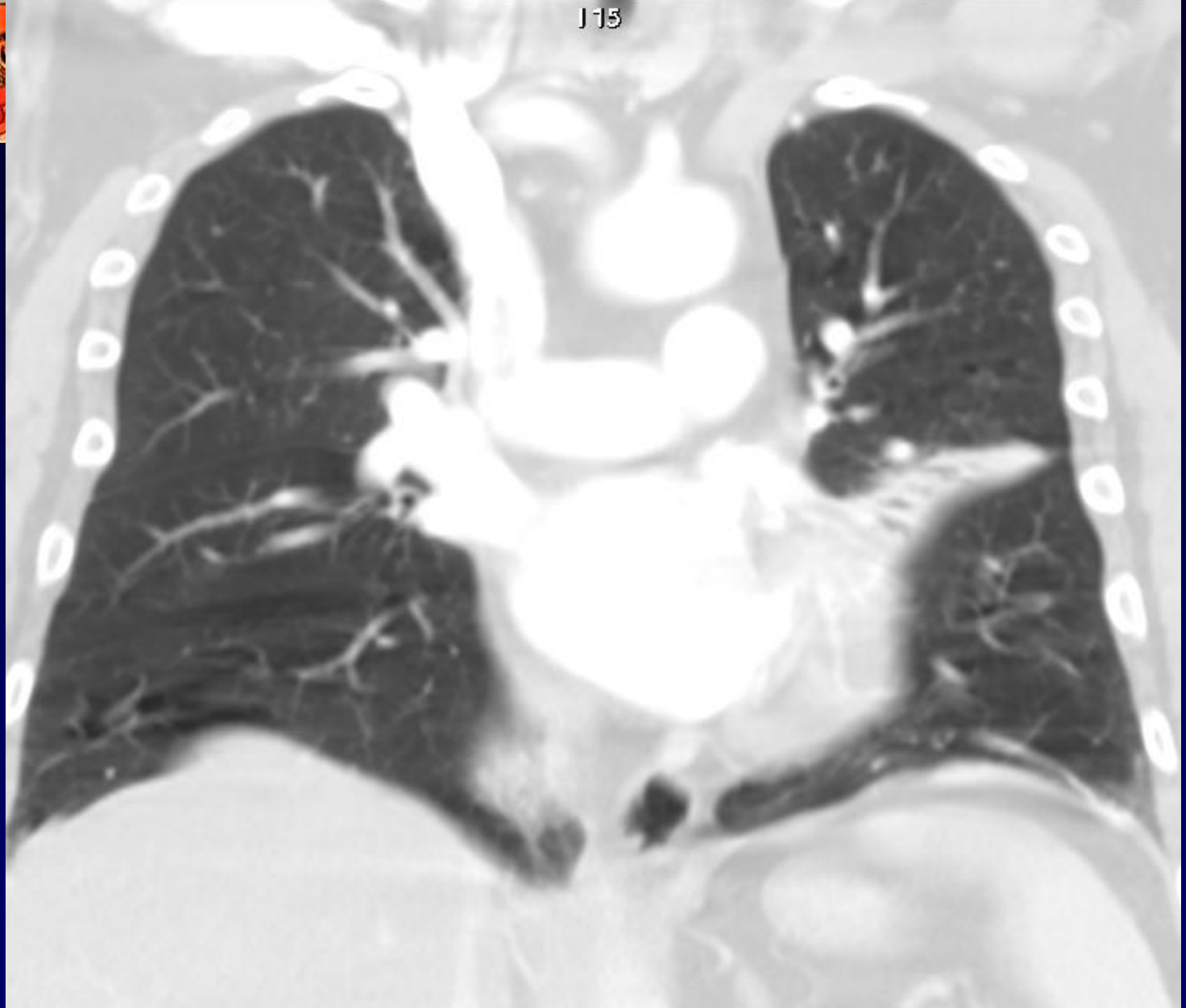

DFOV 26.8cm
STND/+



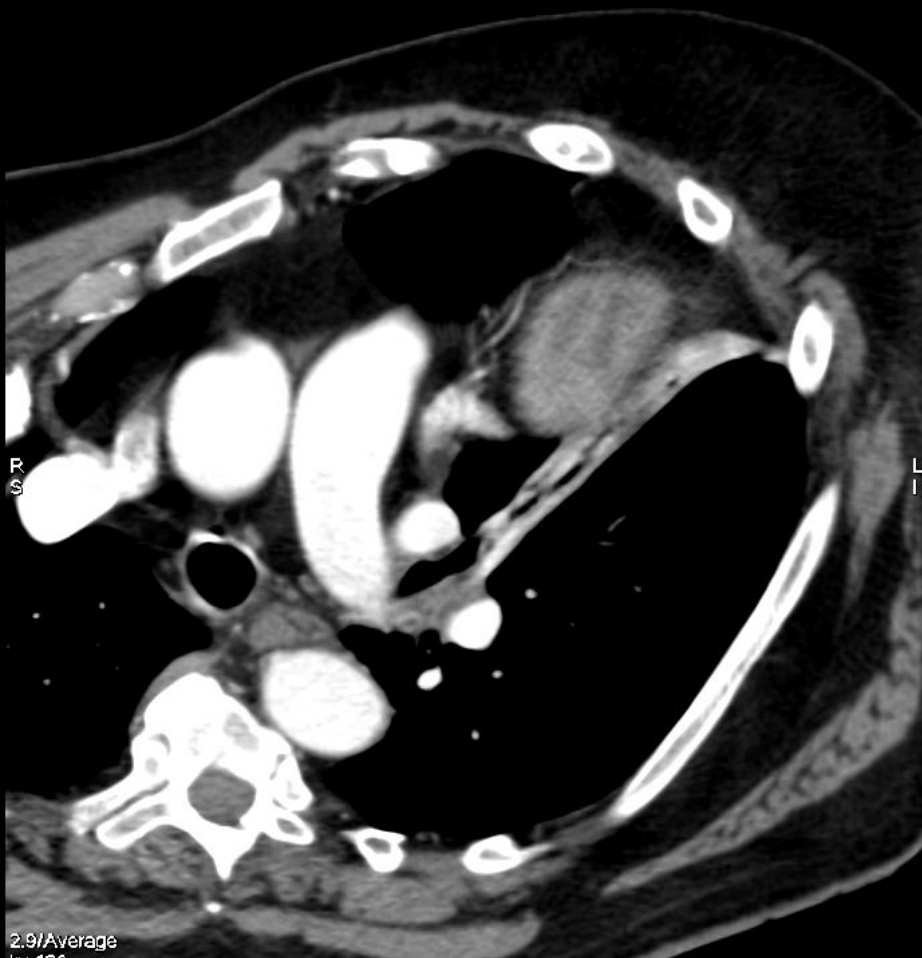

2.9/Average
1.423



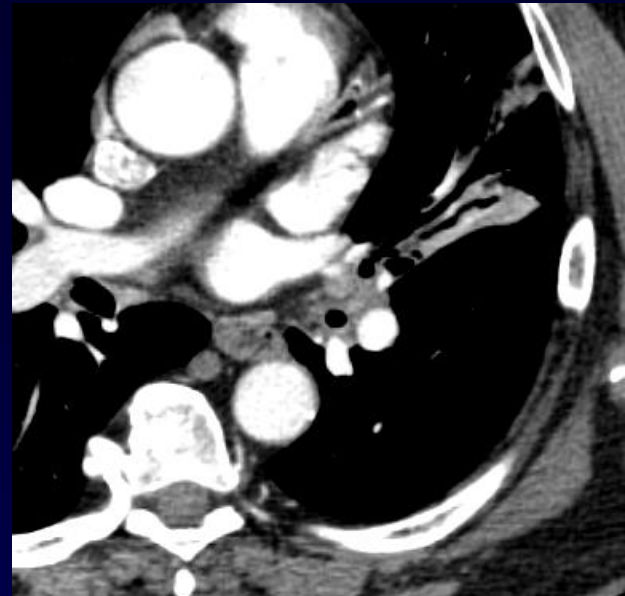

DFOV 26.8cm
STND/+





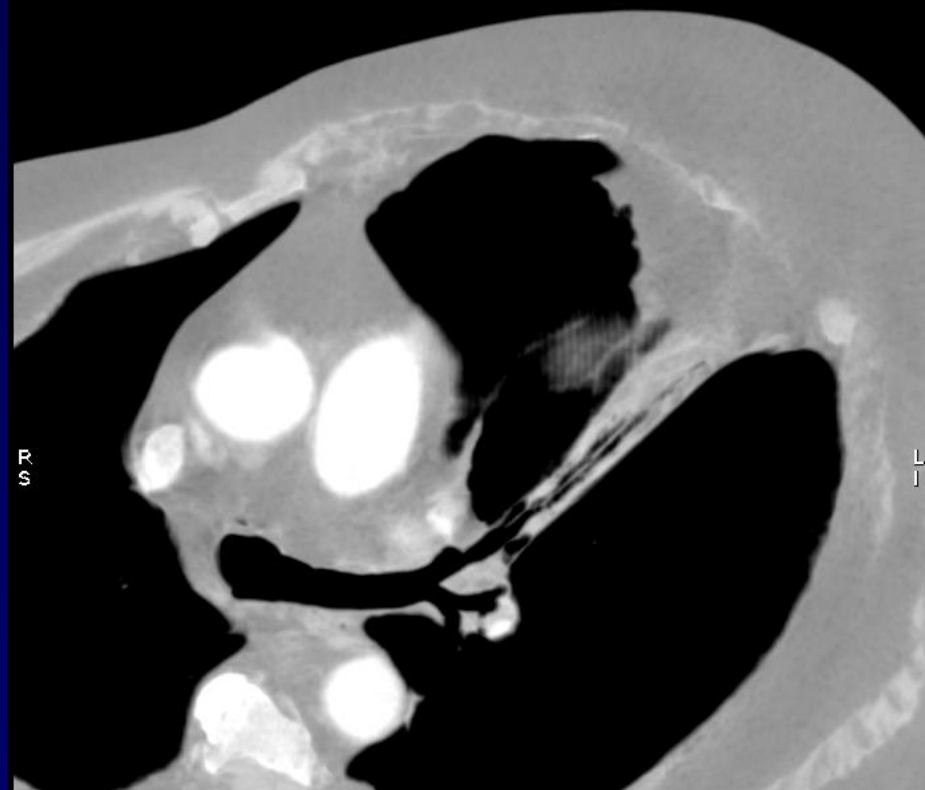

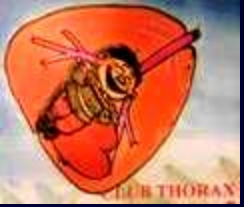

Diagnostic ?



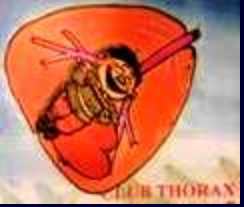

Diagnostic ?

Atélectasie linguale

Adénomégalie

Fibroscopie... en attente