J-GIRON – P -FAJADET

F, 55 ans

Dyspnée progressive devenue majeure

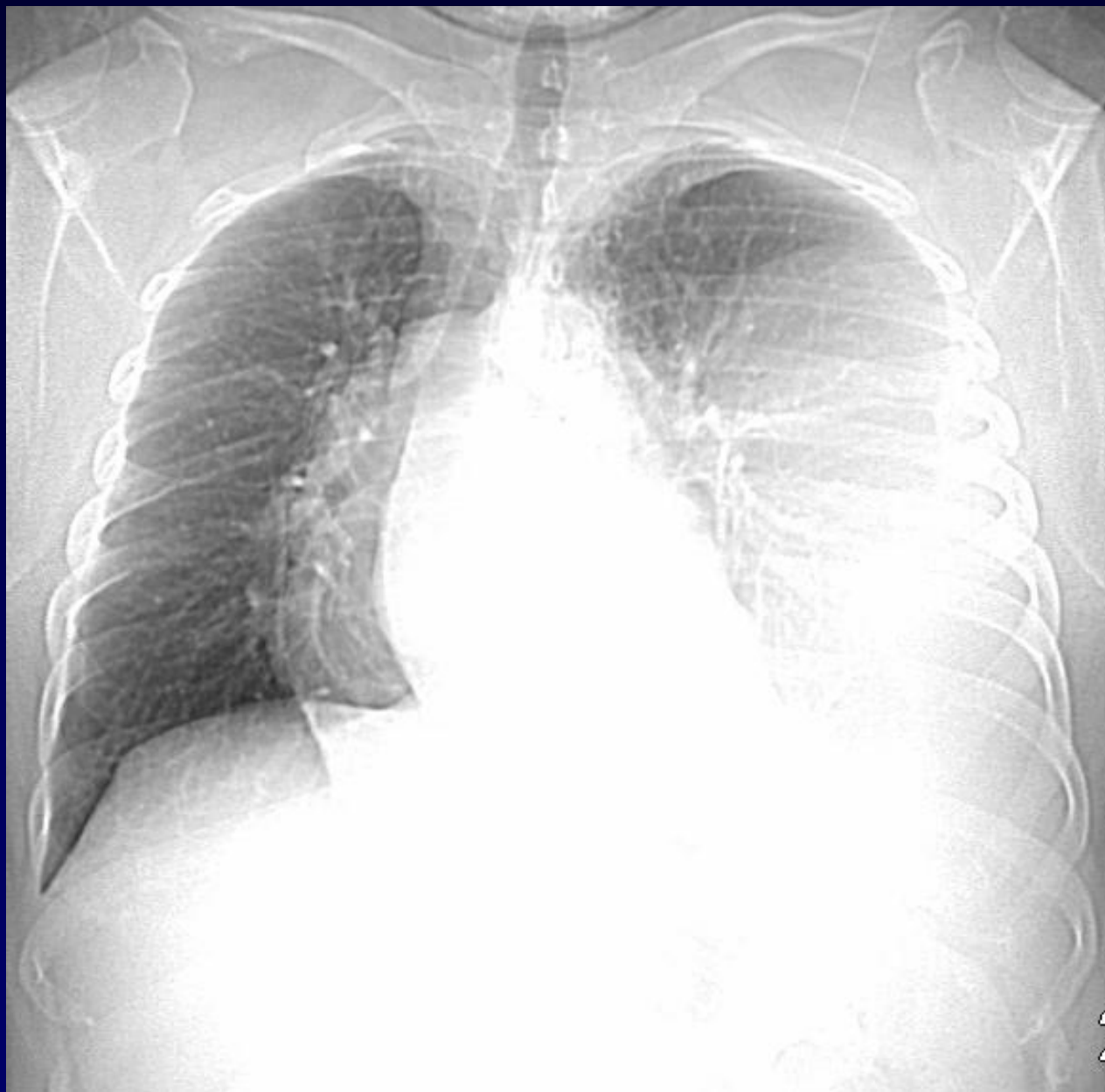

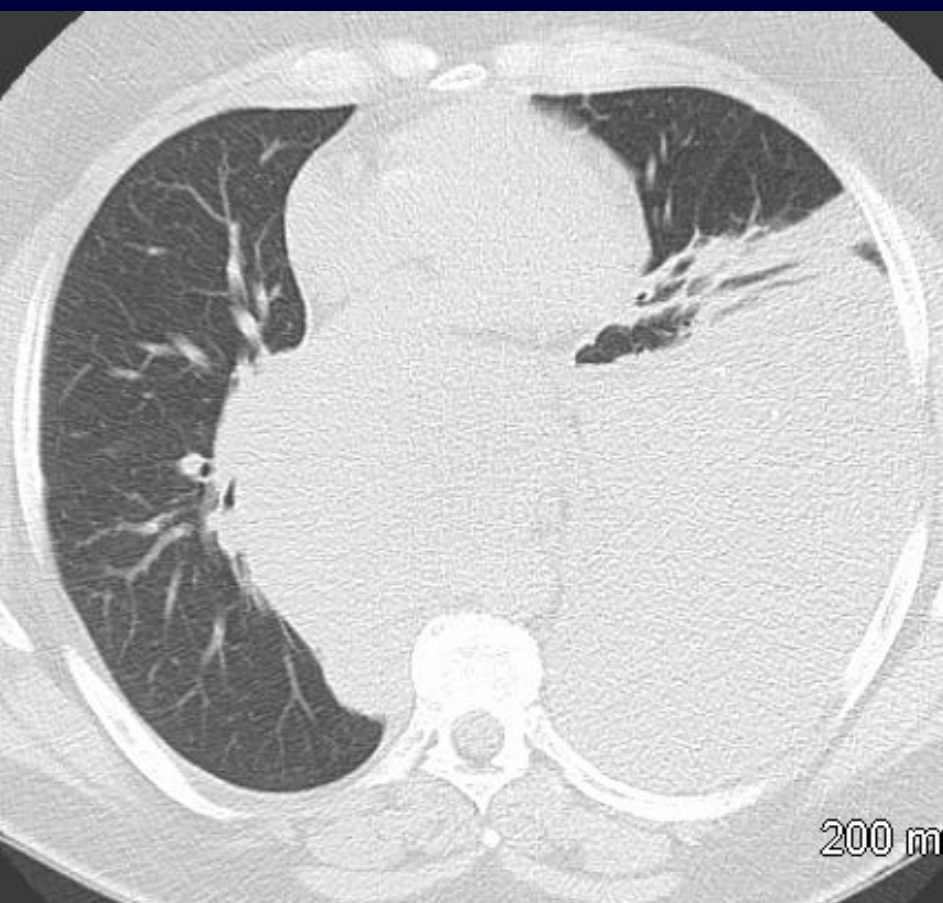

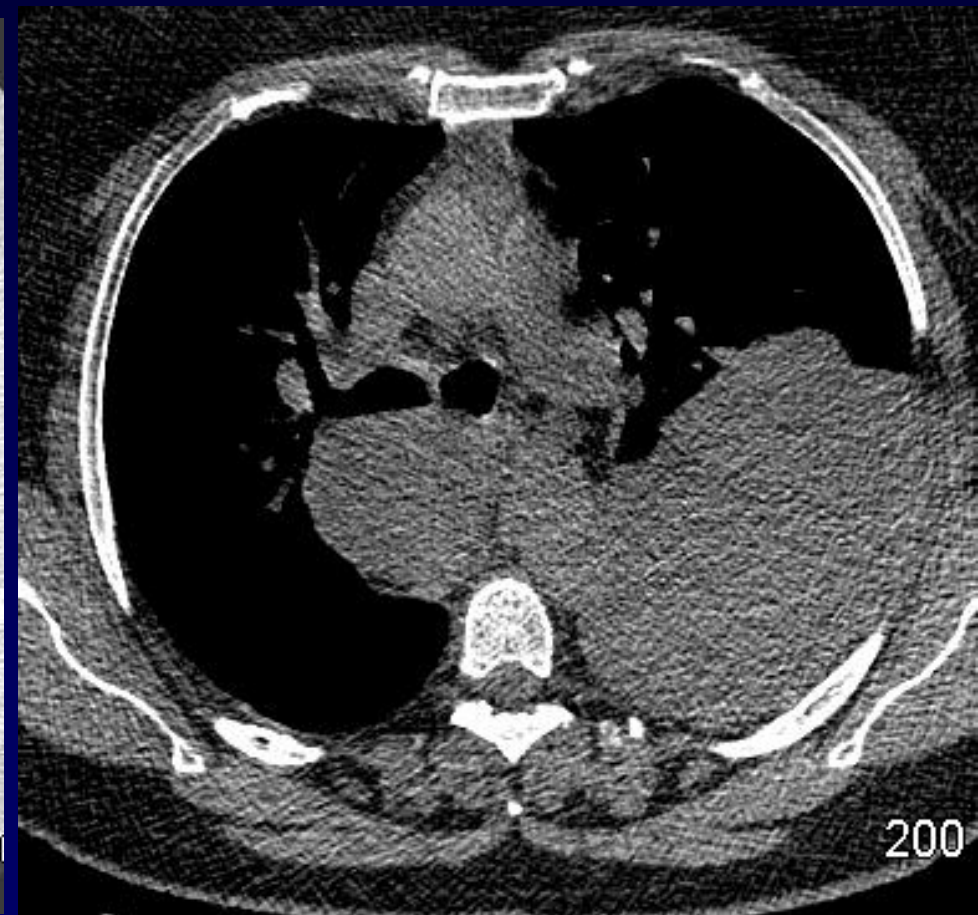

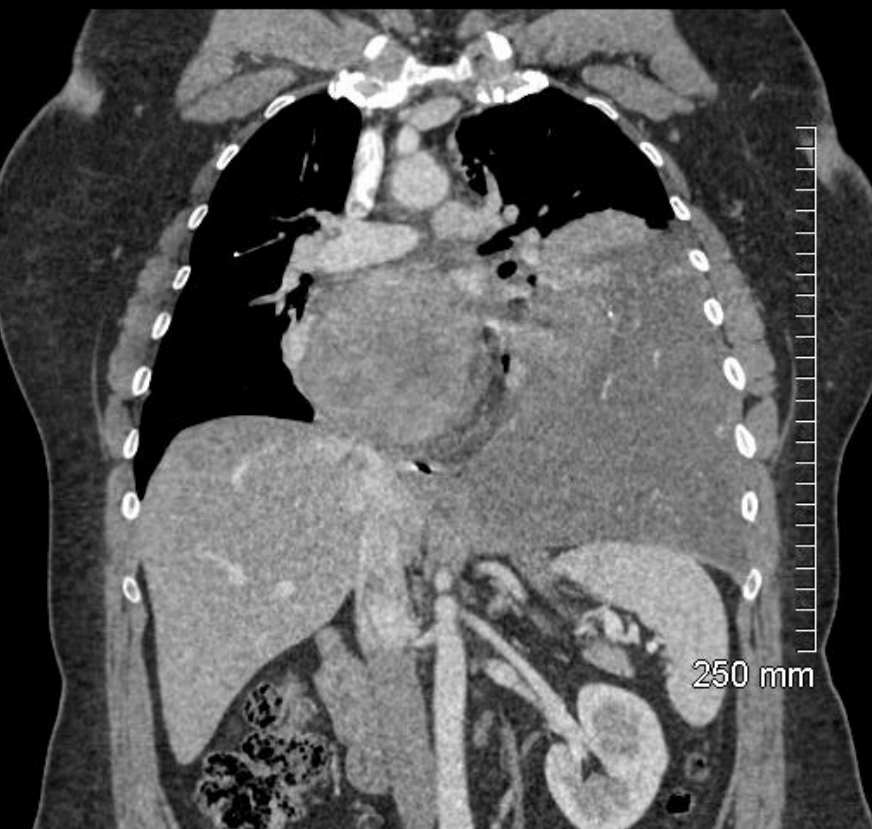

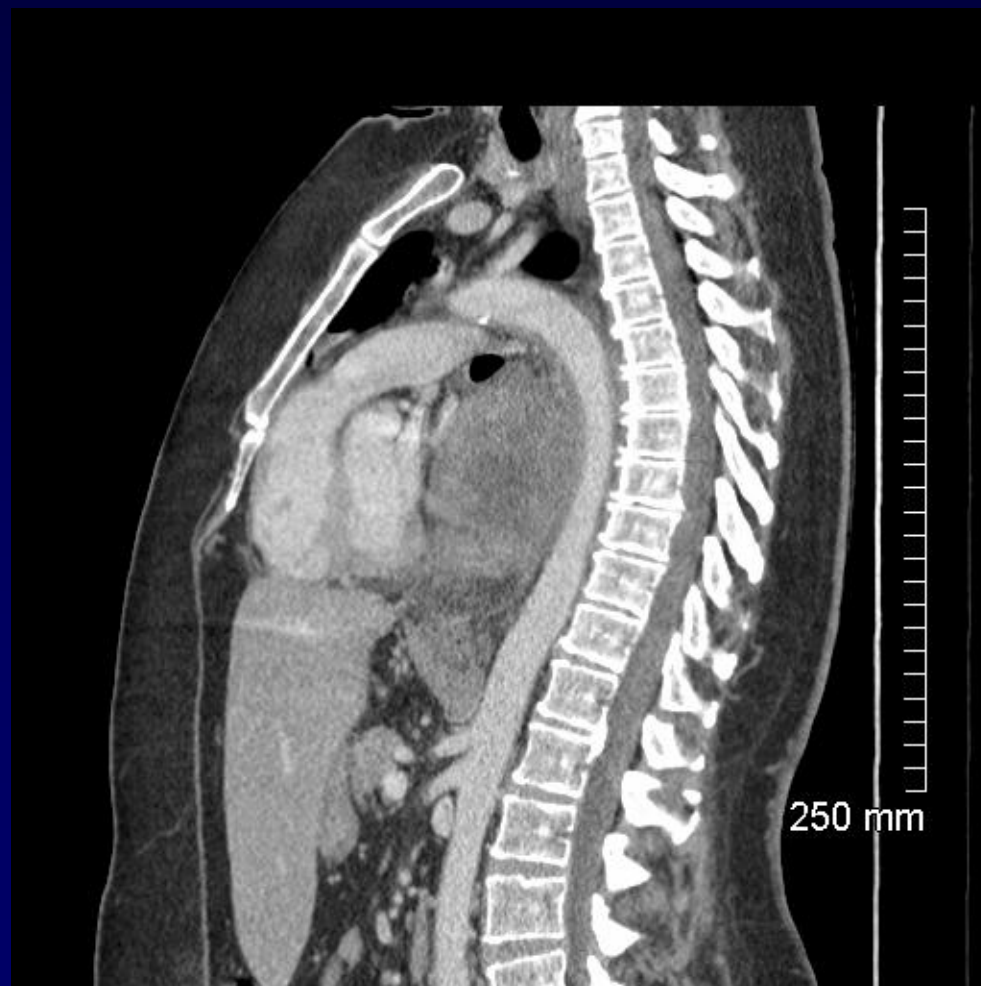

SPC : 30 UH



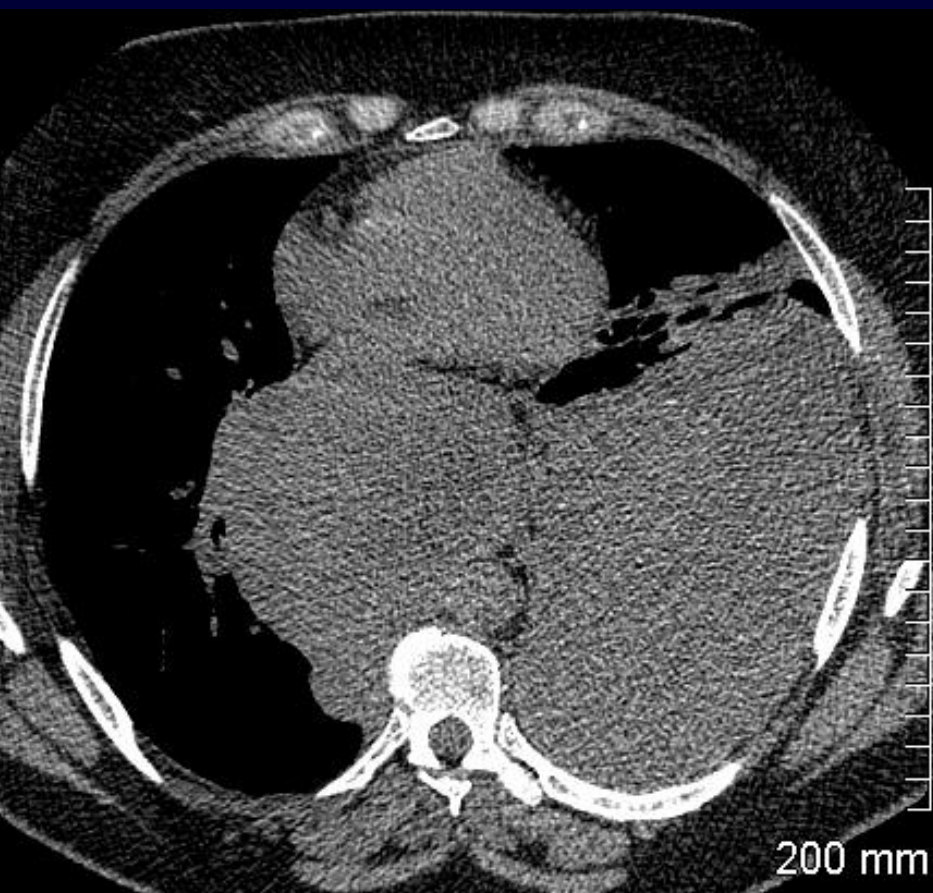

APC: 40 -45 UH
Hétérogène
(pas de zone grasseuse)







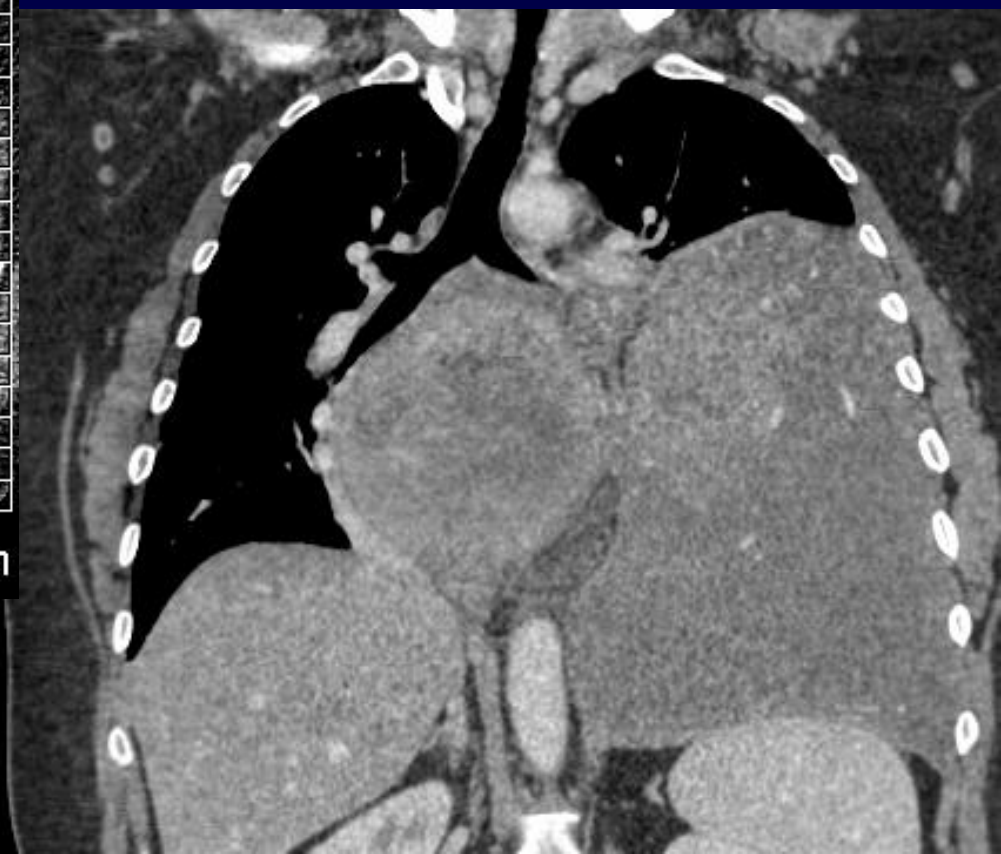

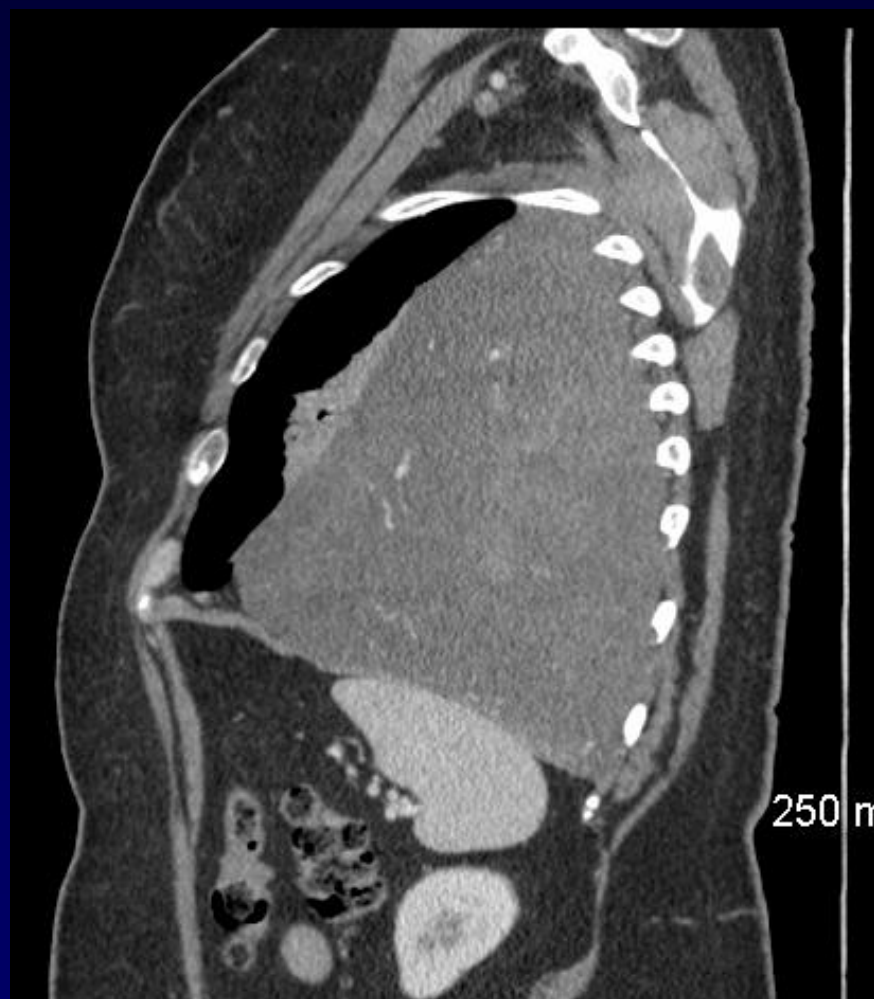

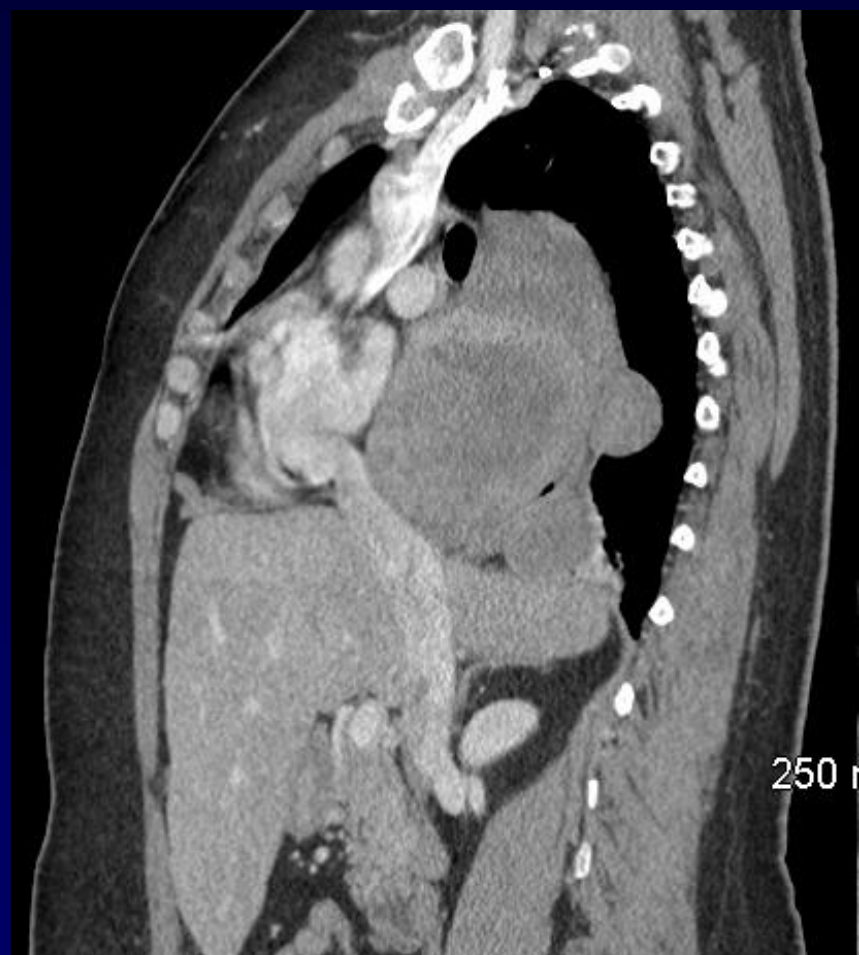

DIAGNOSTIC ?



DIAGNOSTIC :

PBT puis CHIRURGIE (difficile)



DIAGNOSTIC :

LIPOSARCOME MIXOIDE

(Pédicule médiastinal antéro - médial)