



PIERRE fajadet

F, 65 ans

Cl: Asthme ancien polyfactoriel

Tt / Xolair, Symbicort

Bio: pas de Sd infectieux- inflammatoire











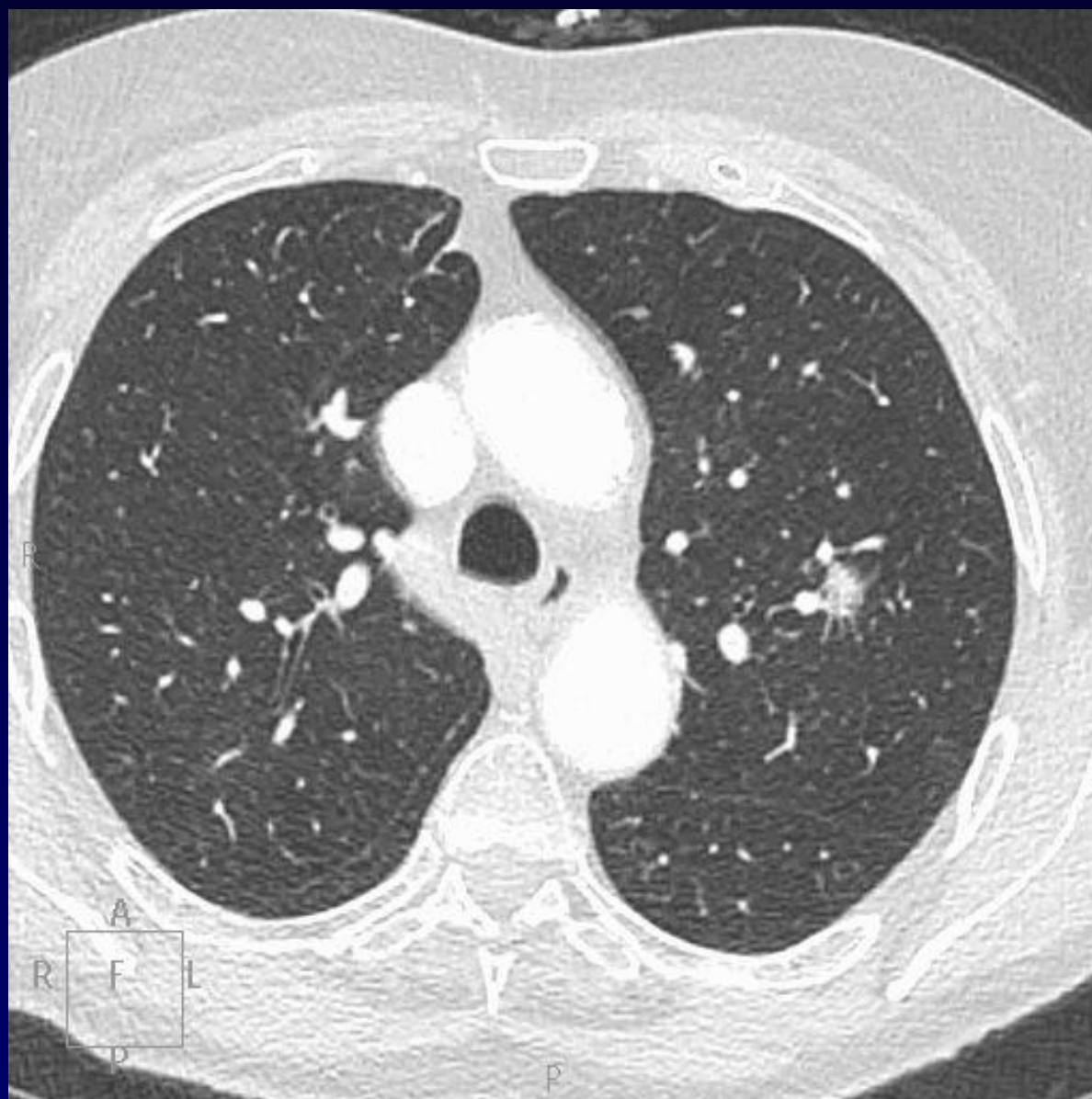

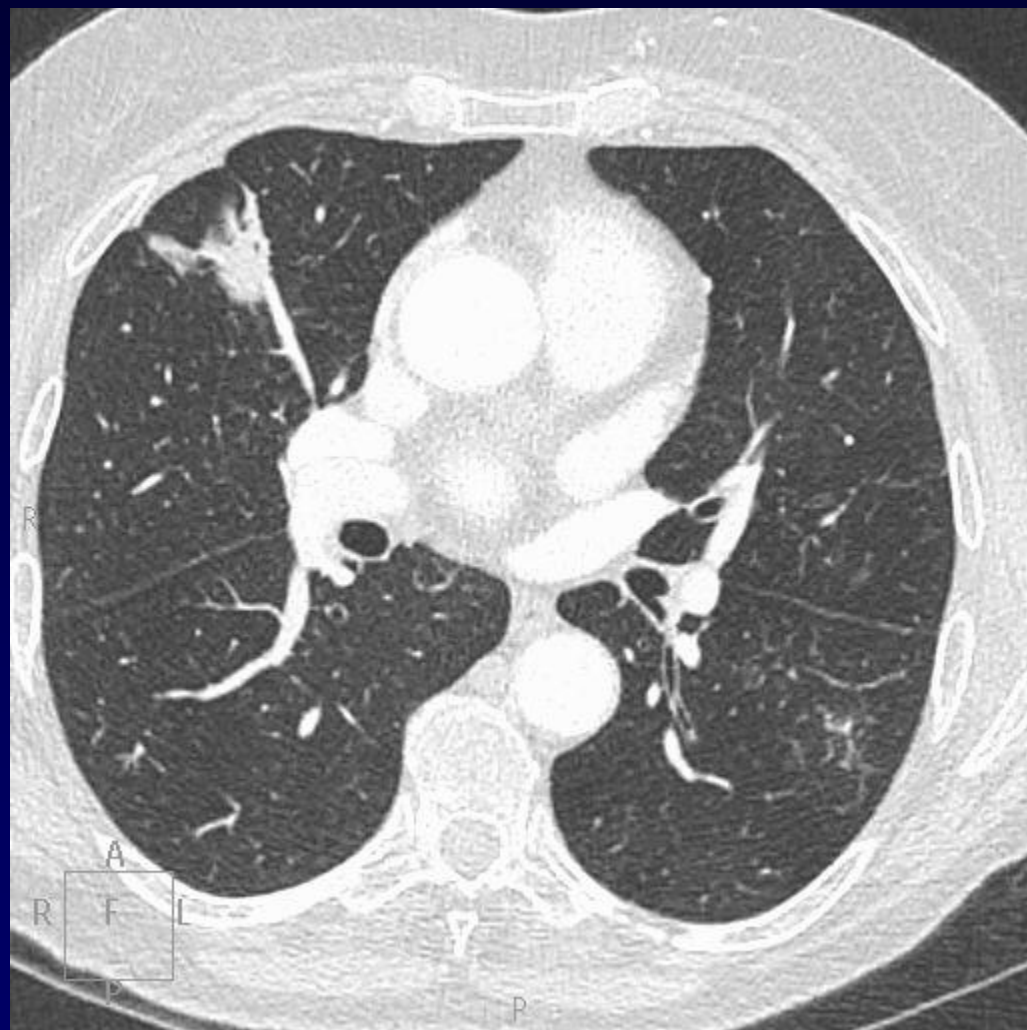

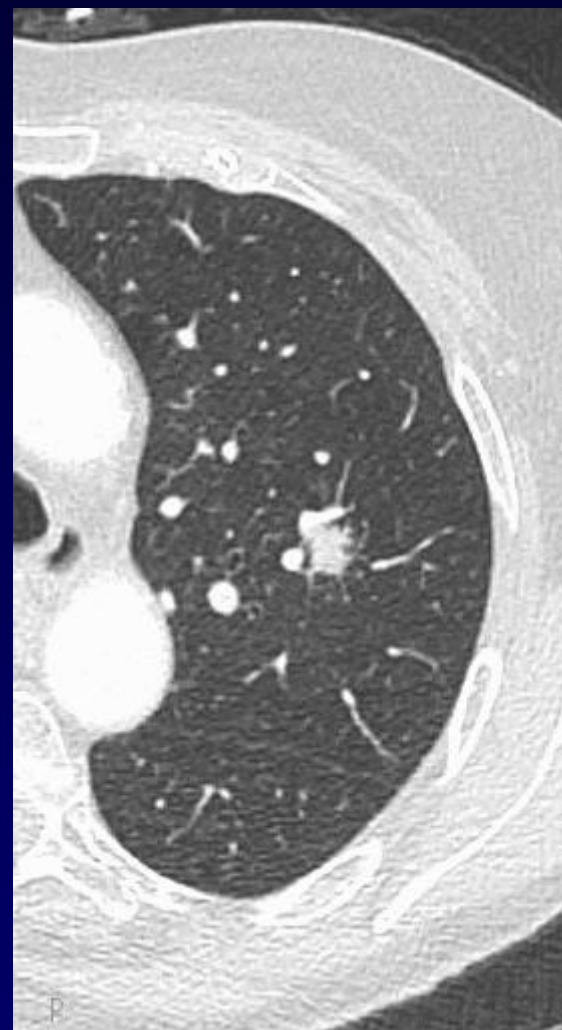

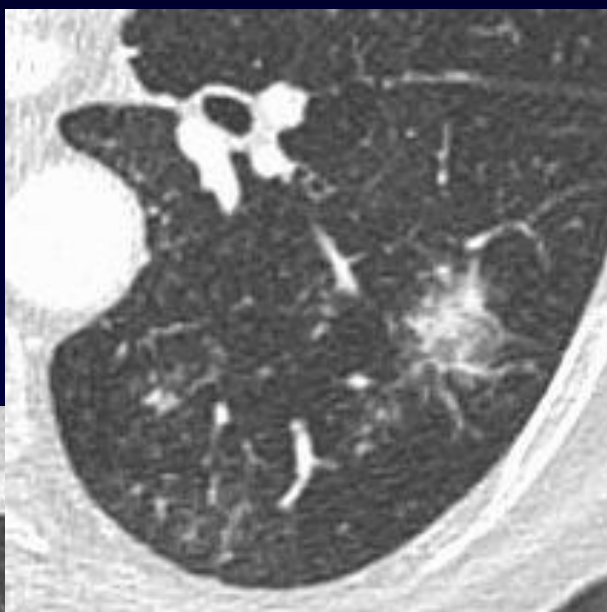

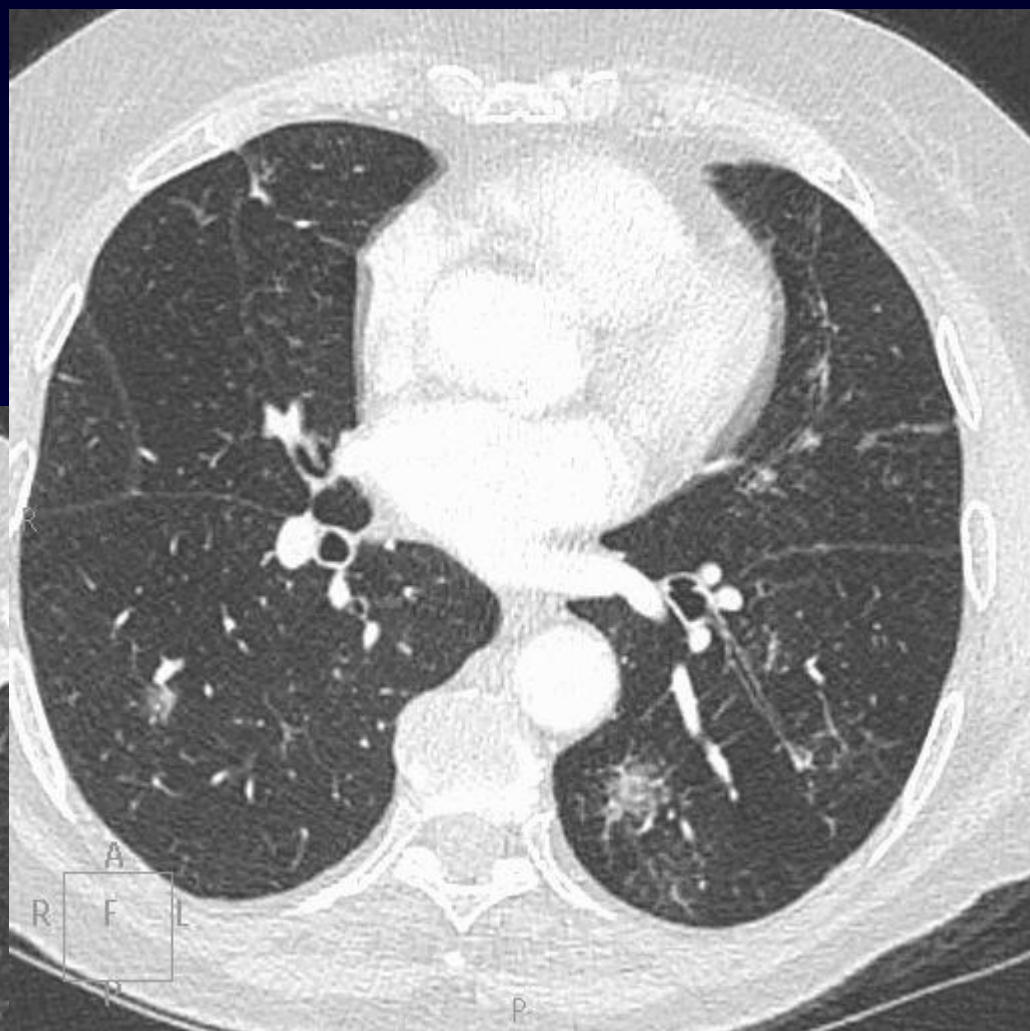

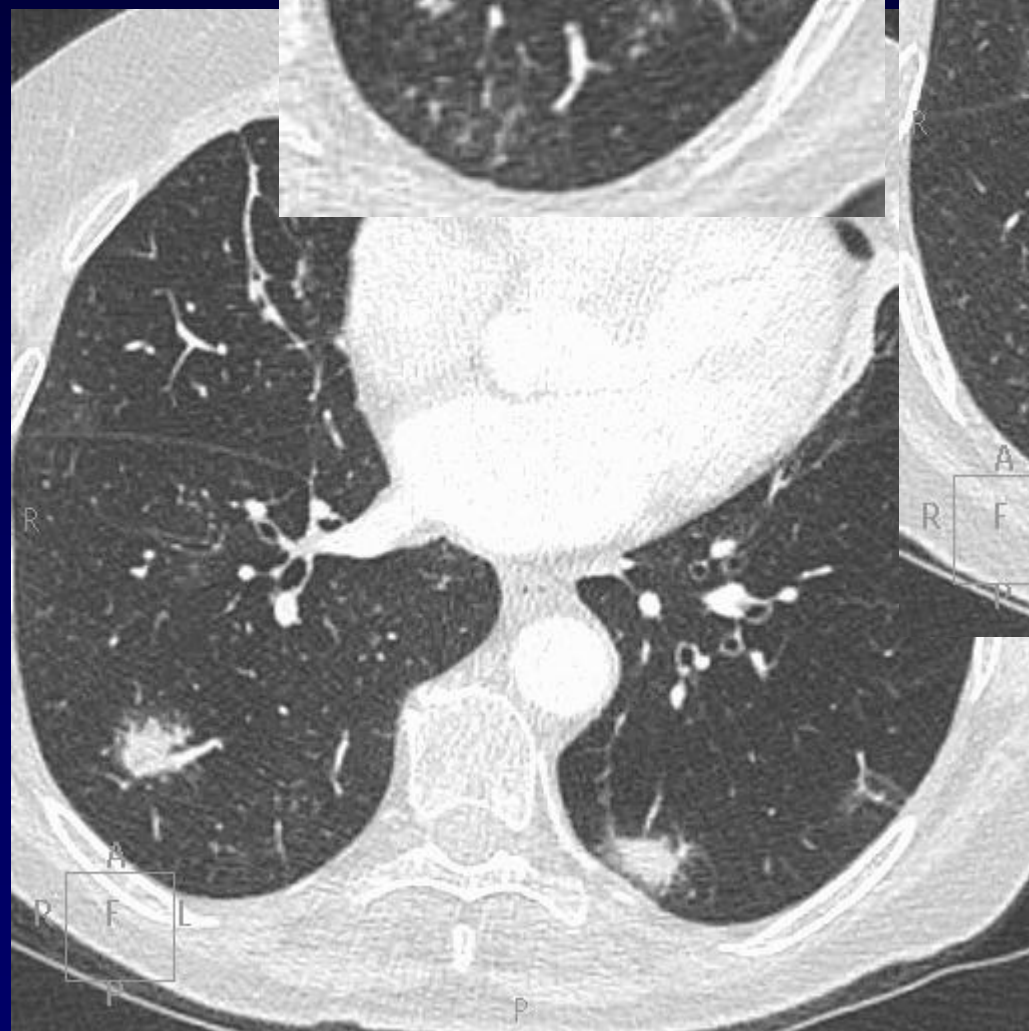

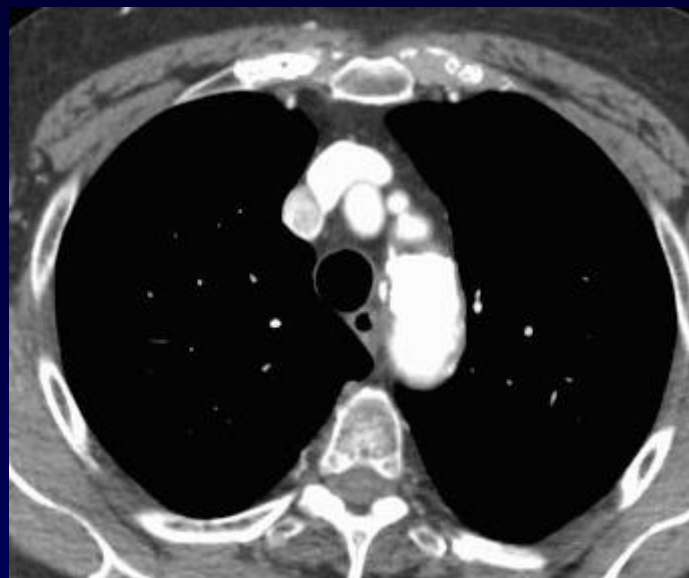

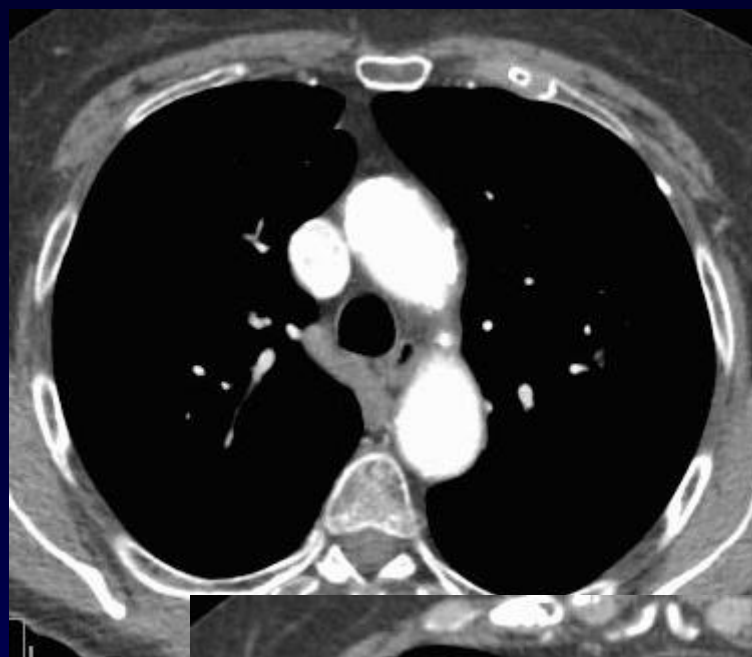

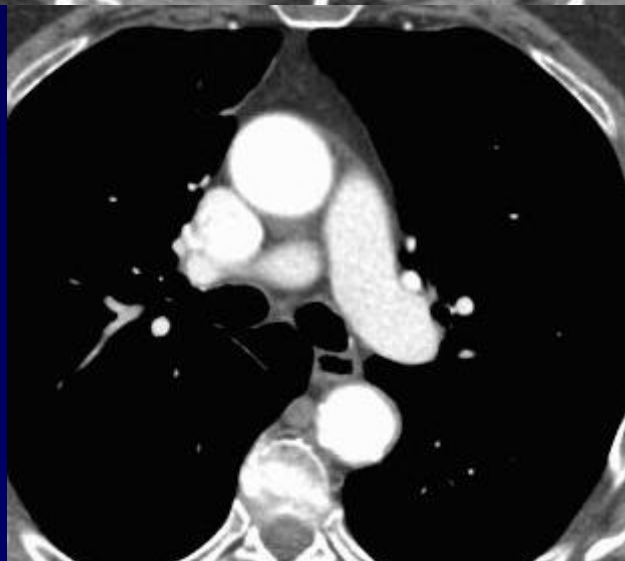

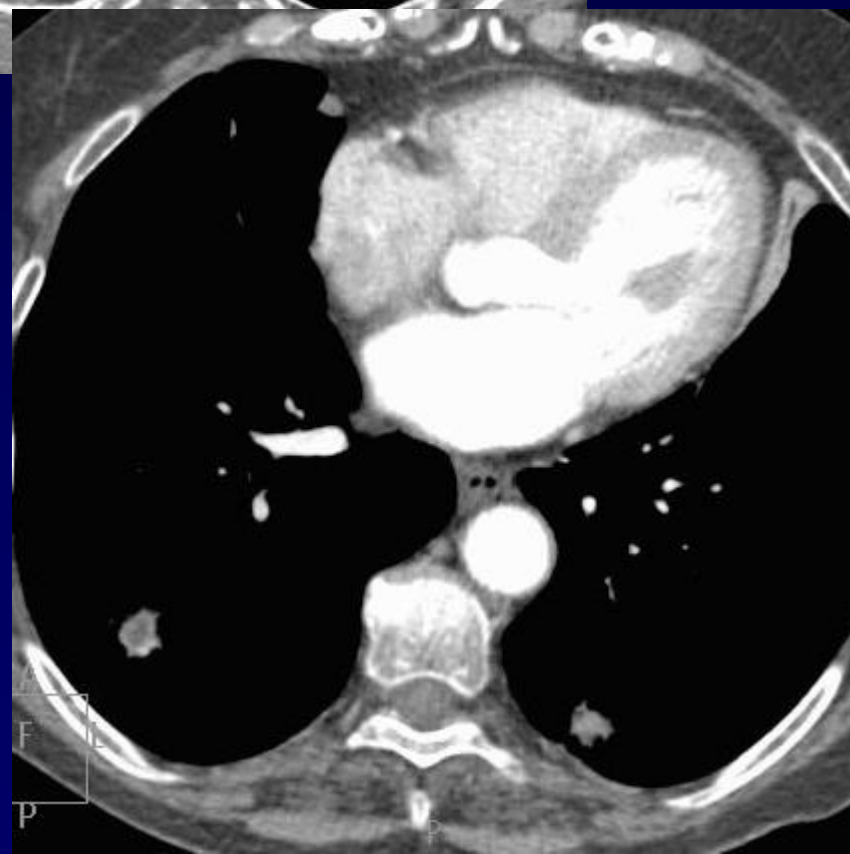

Diagnostic ?



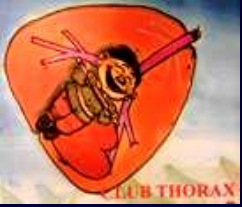

Diagnostic : Hypothèses

- BOOP nodulaire
- BBS
- Lymphome
- Infection mais bio Nle





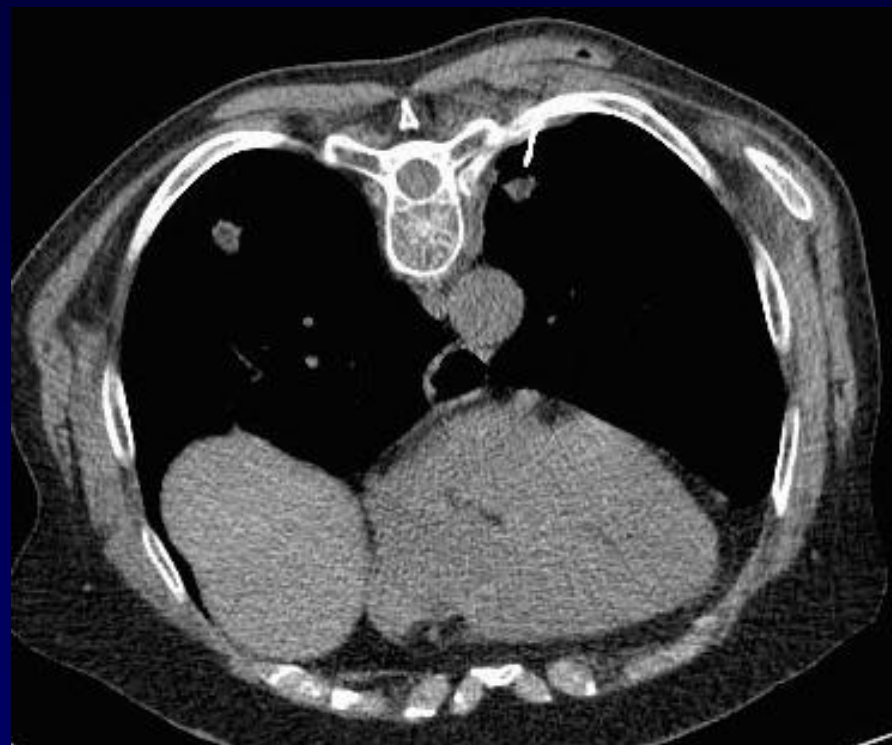

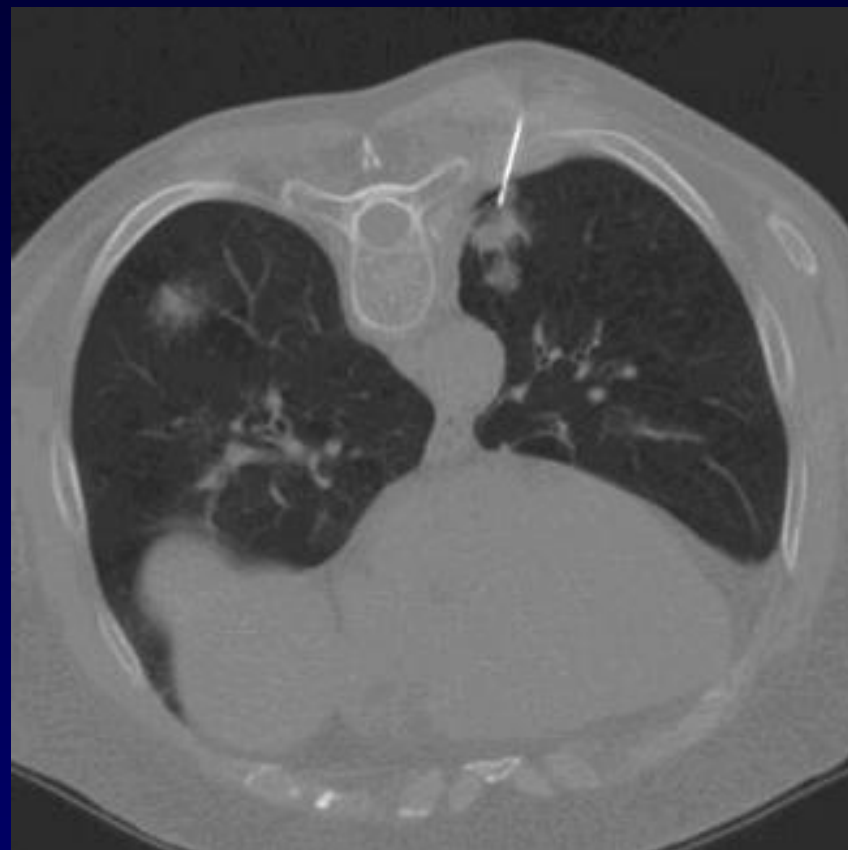

Lymphome B Folliculaire centrocytique