



A LACOUT

Patient de 48 ans

Toux chronique ; AEG

Tabagisme









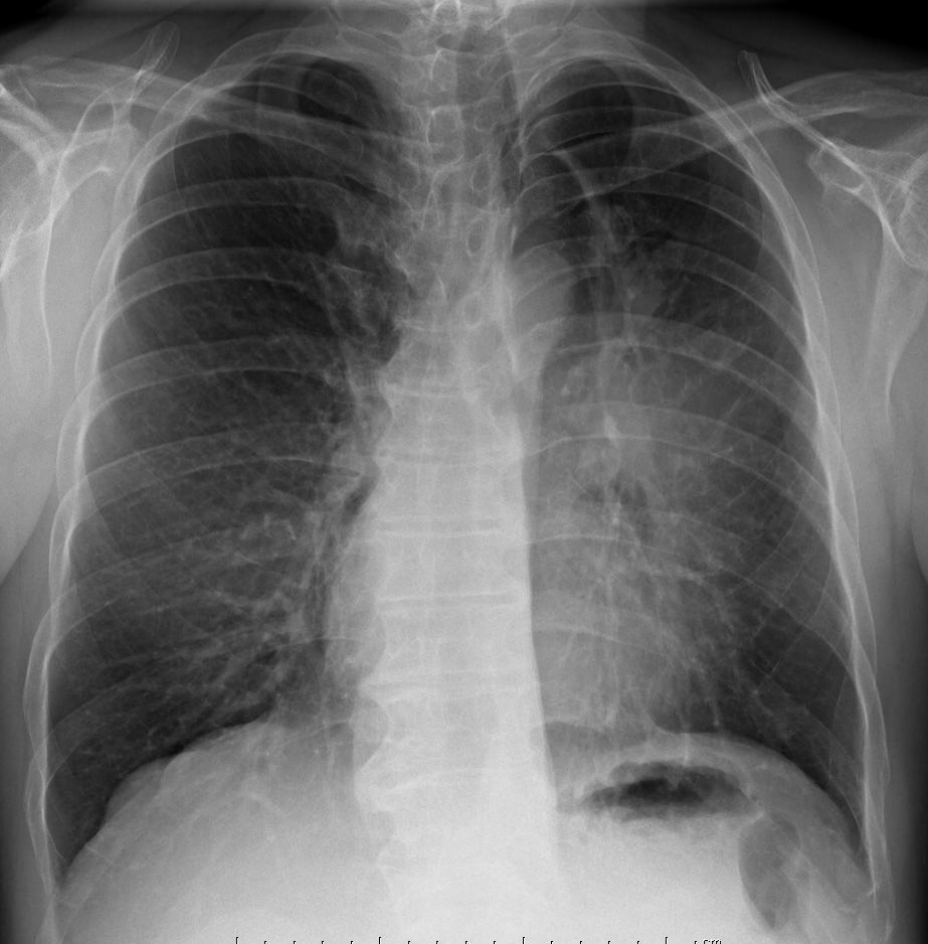

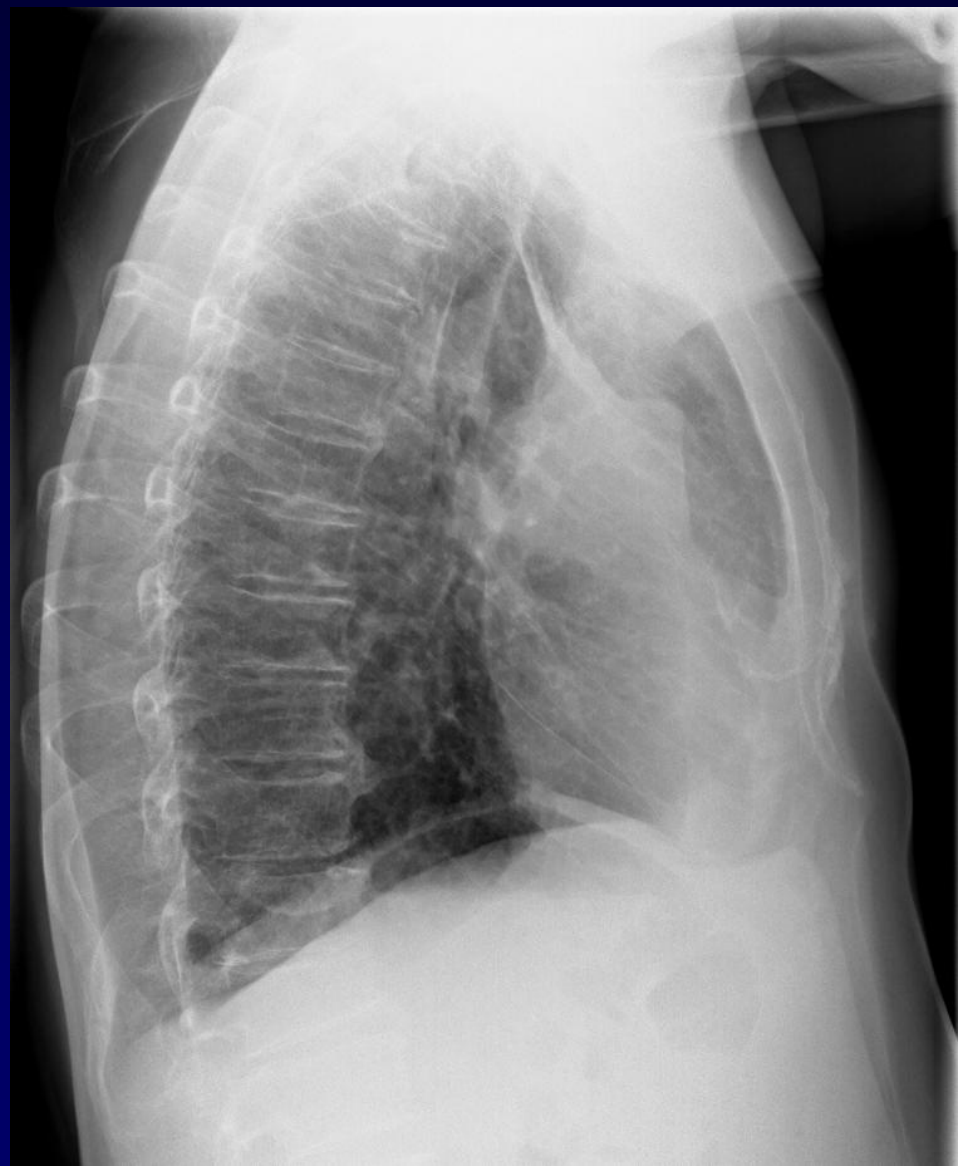

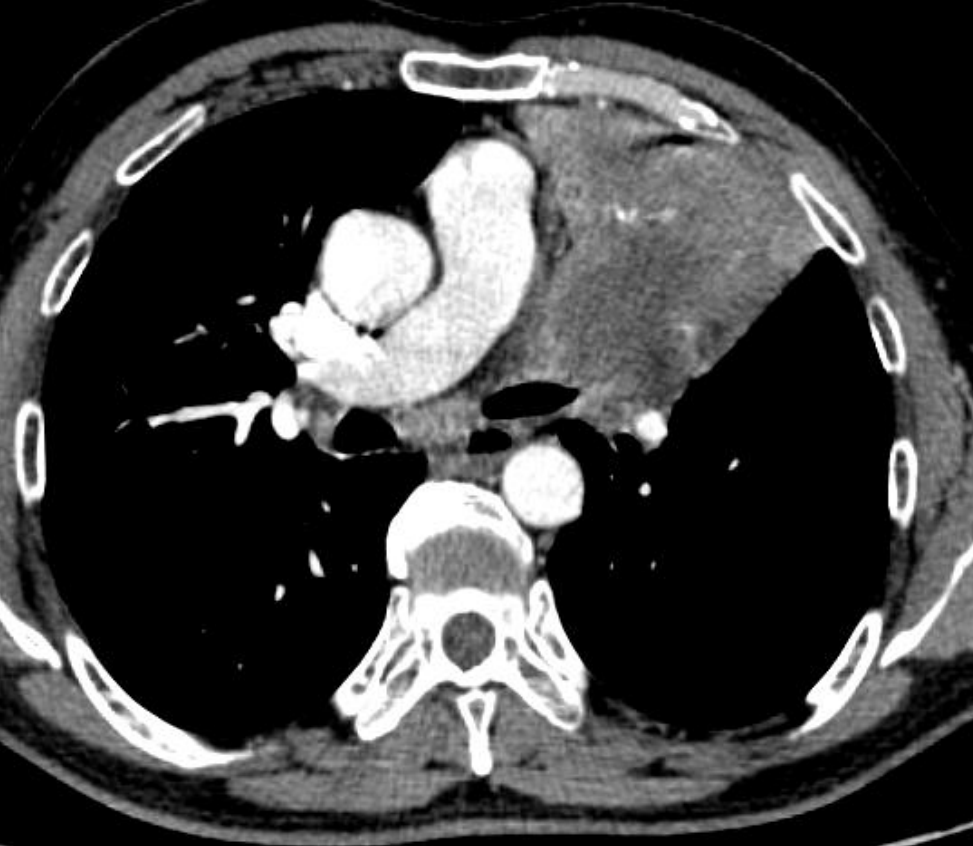

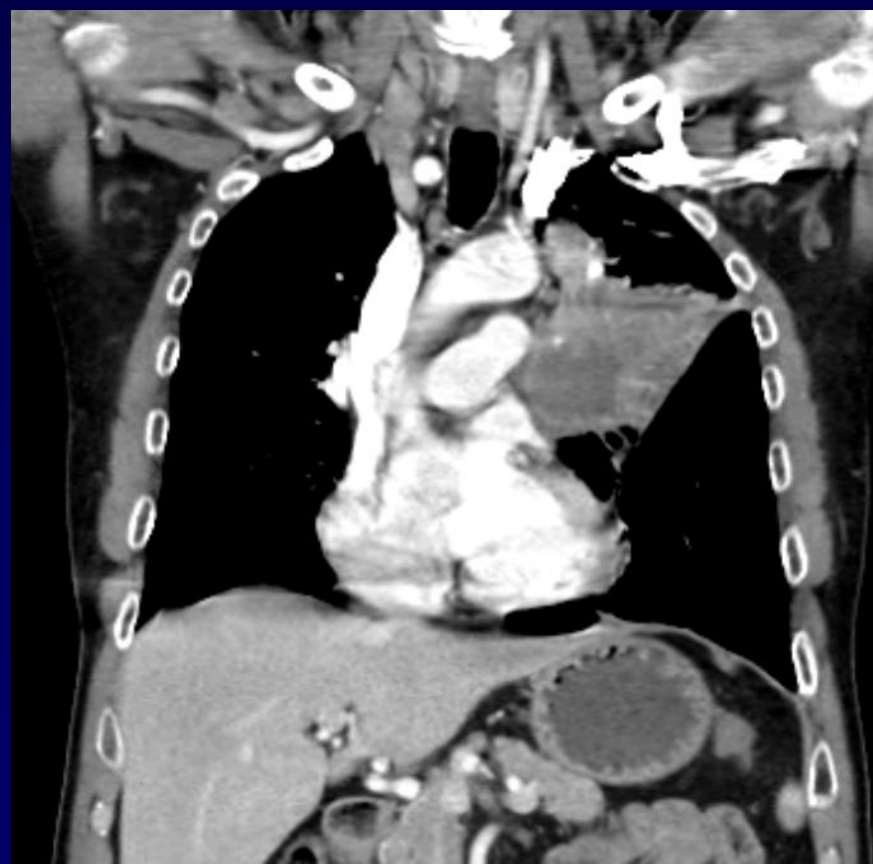

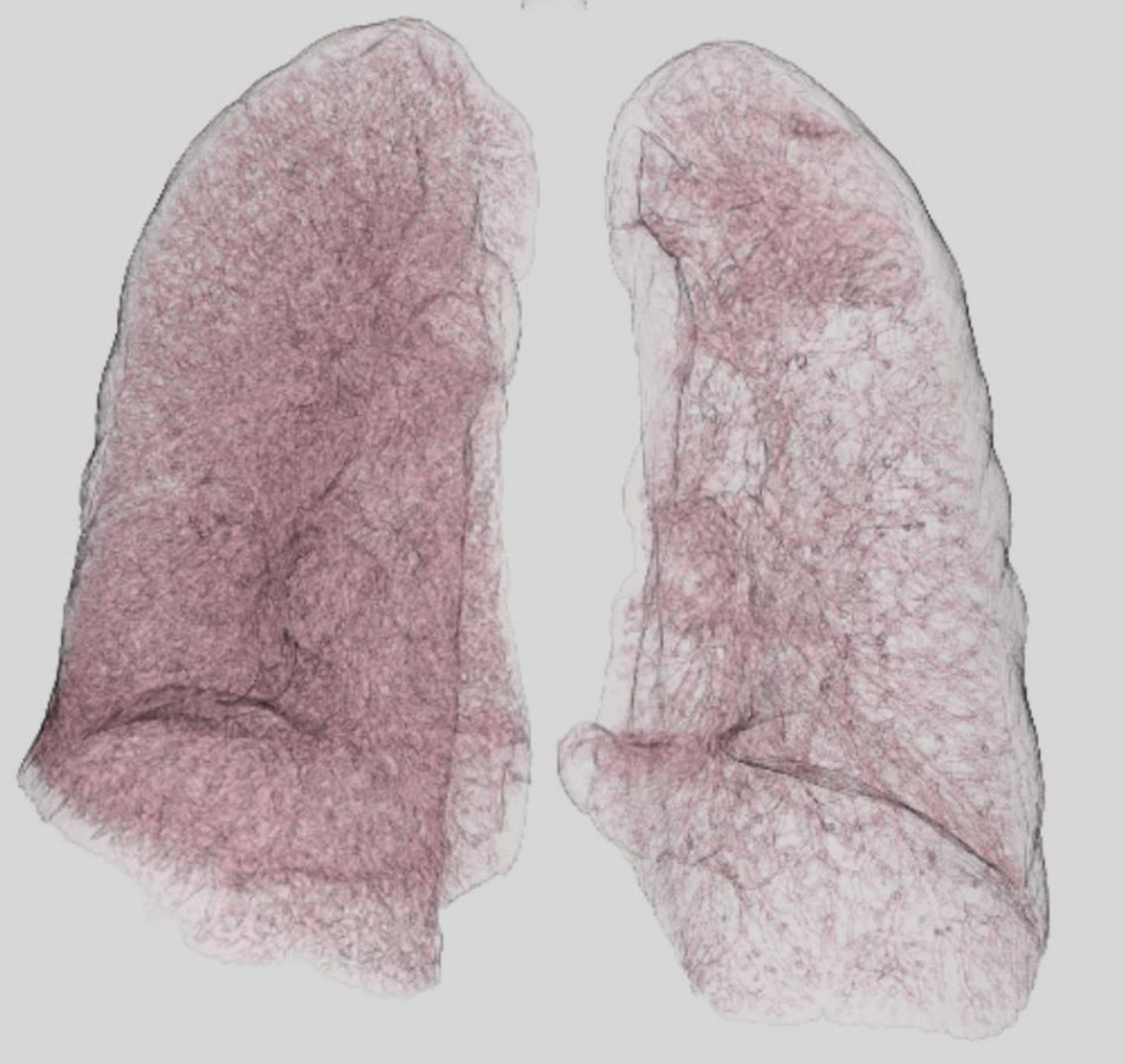

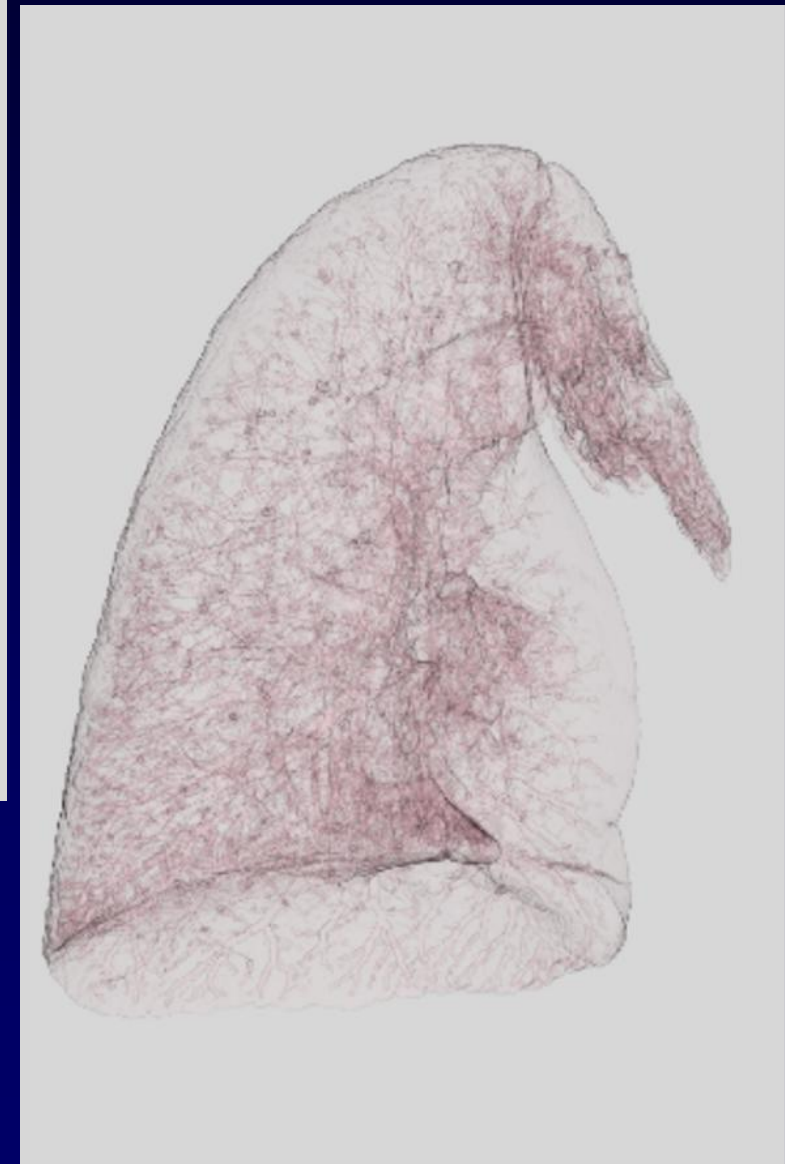

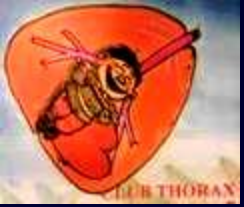

Diagnostic ?



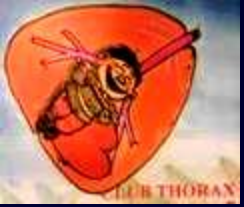

Néoplasie pulmonaire :

Atélectasie du lobe supérieur gauche