J . GIRON – P . FAJADET

F, 66ans

**Dyspnée et douleurs thoraciques
...depuis de longues semaines**











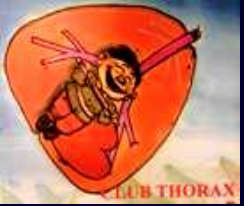

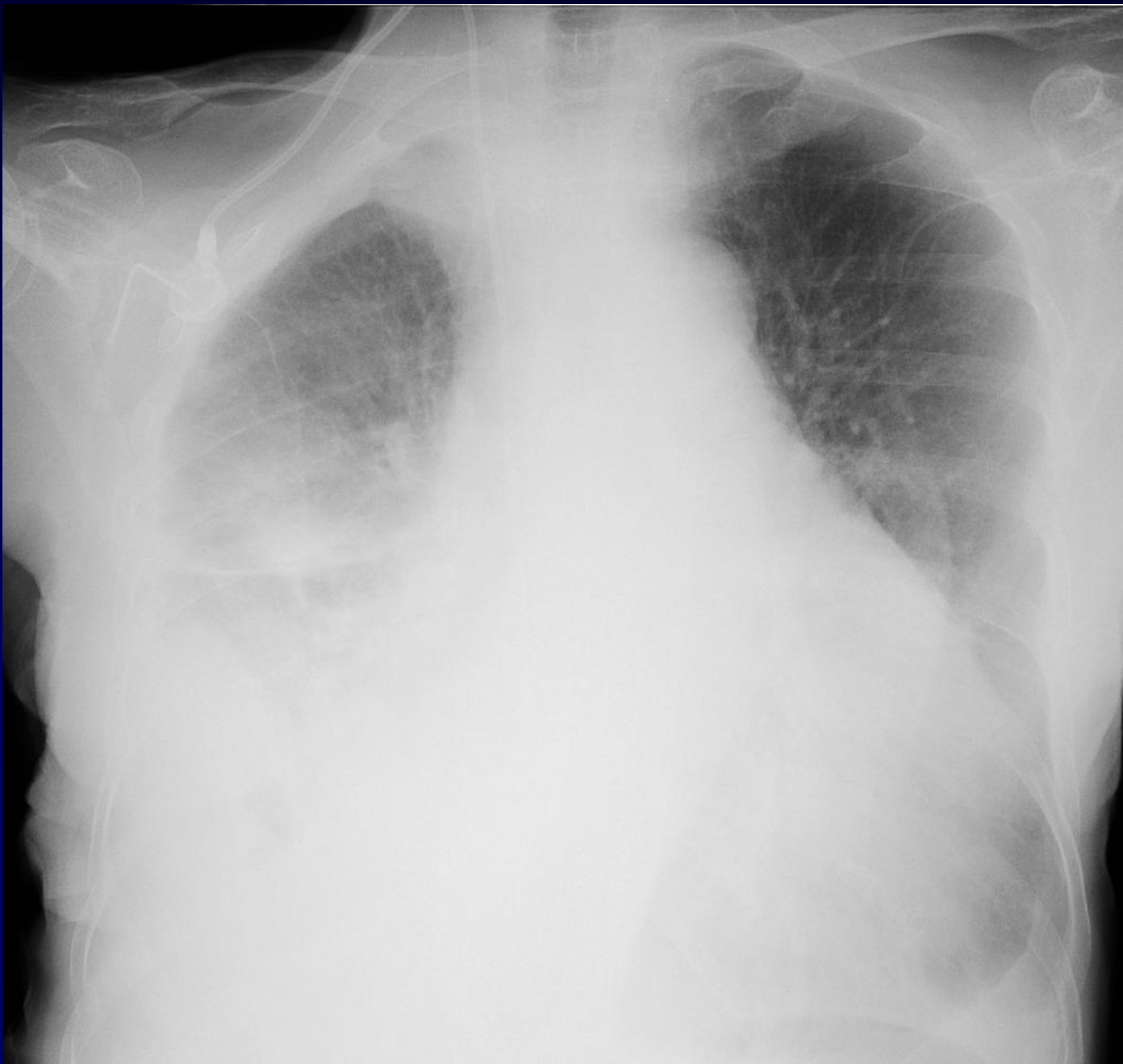

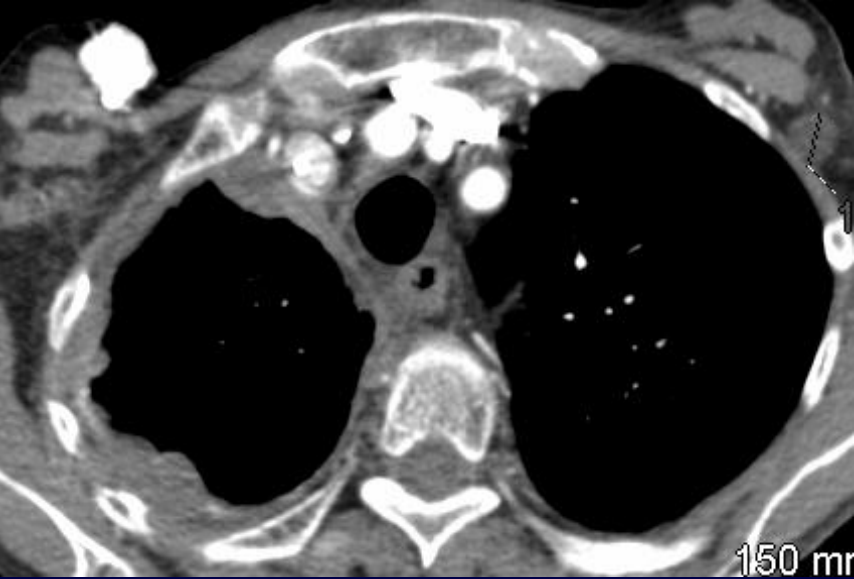

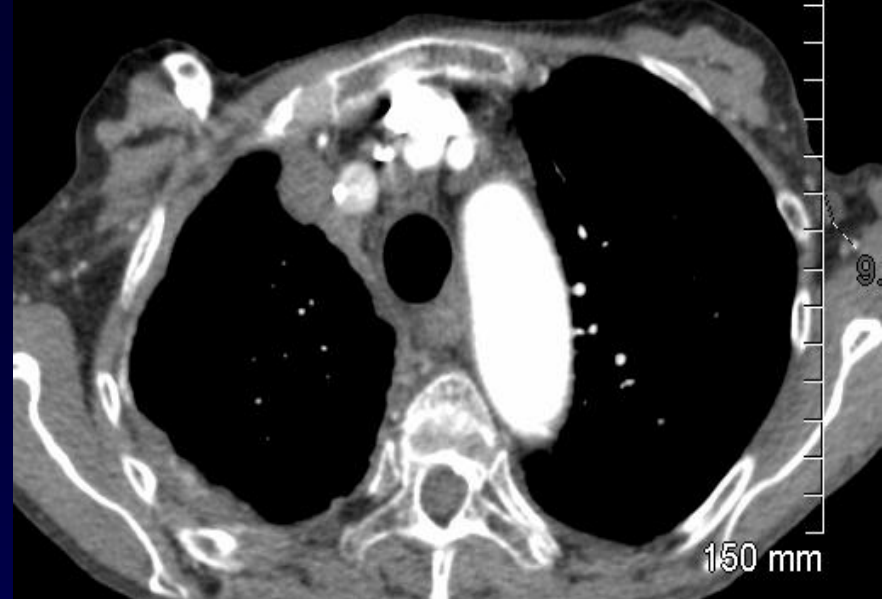

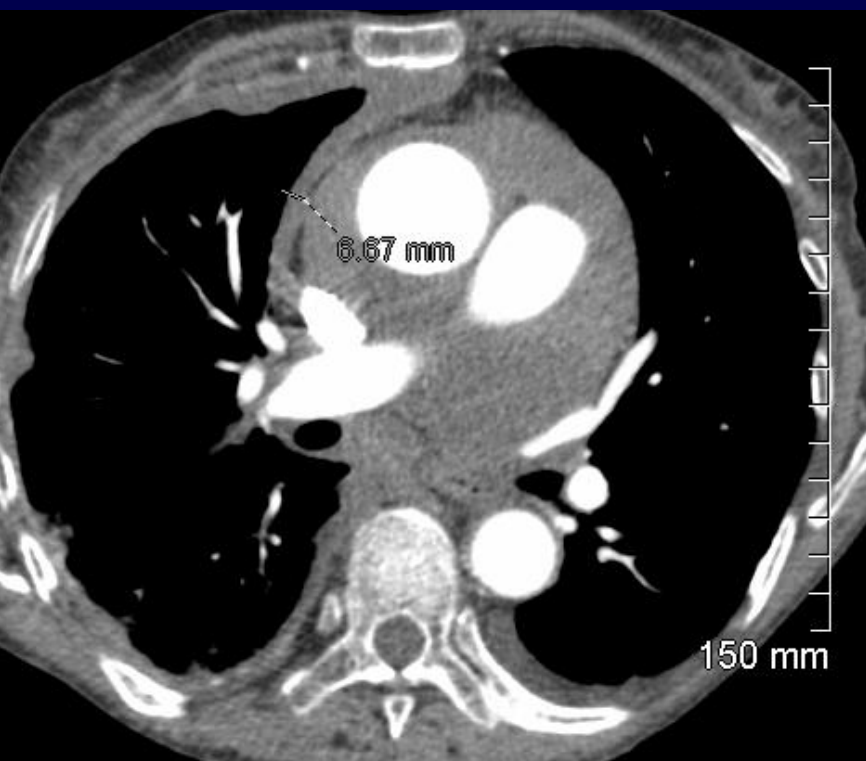

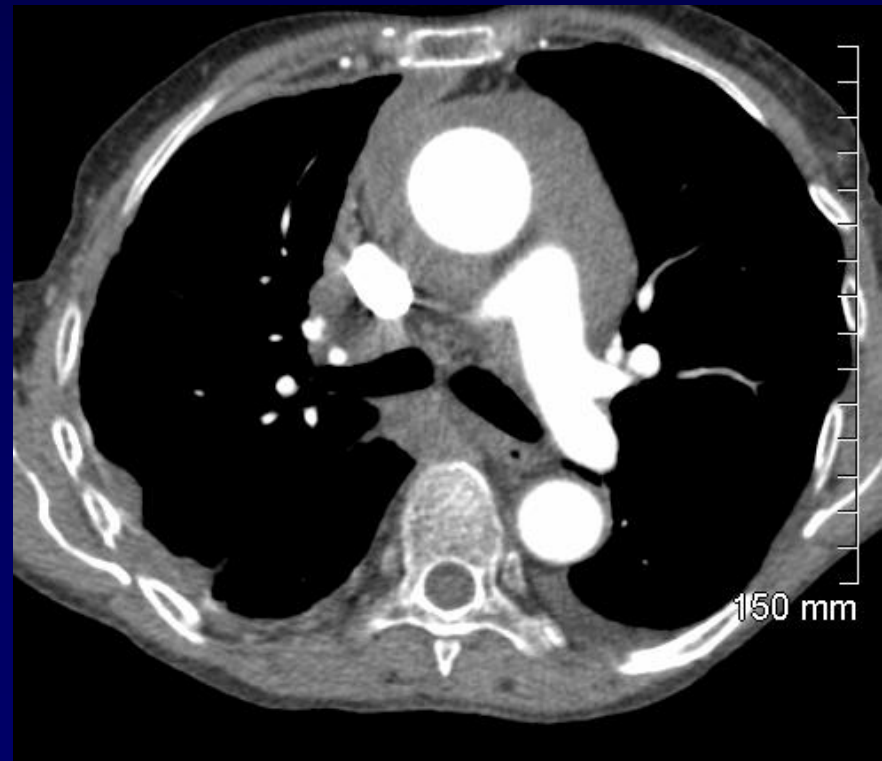

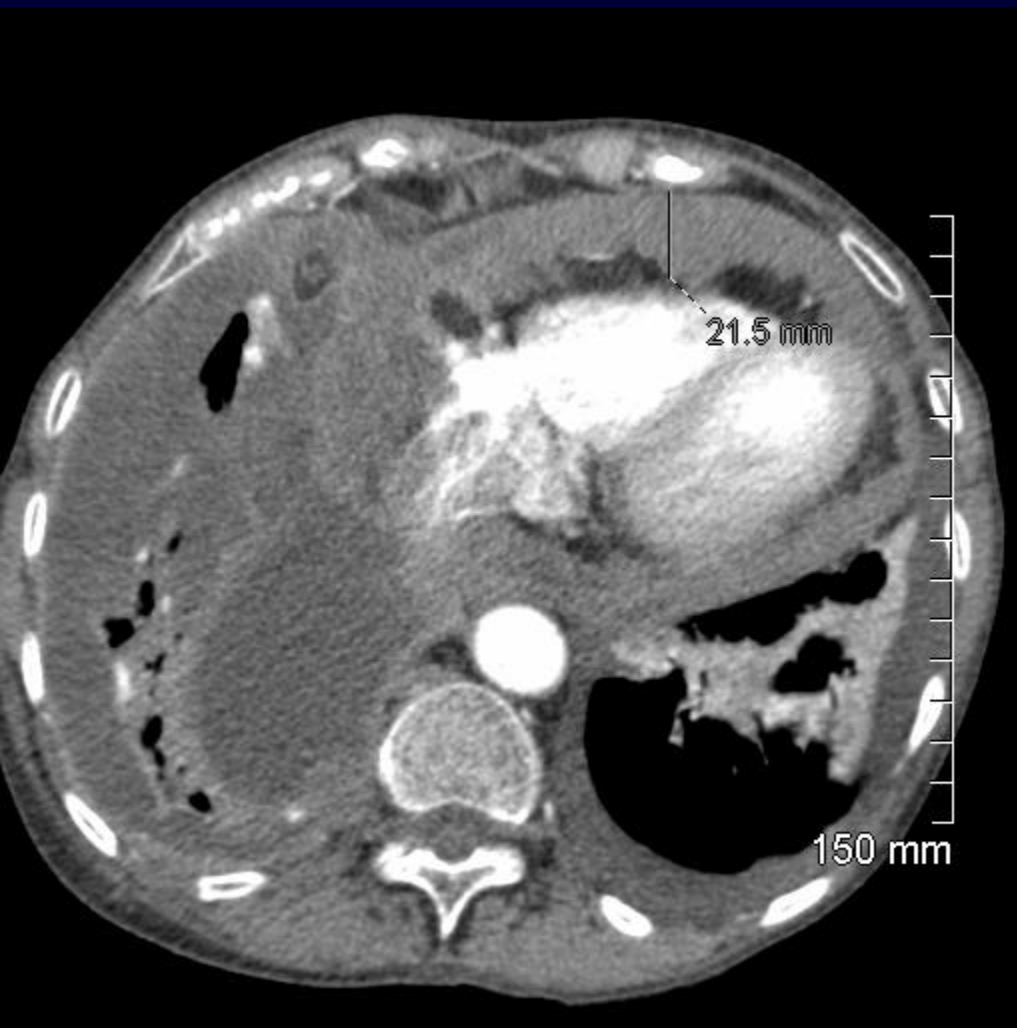

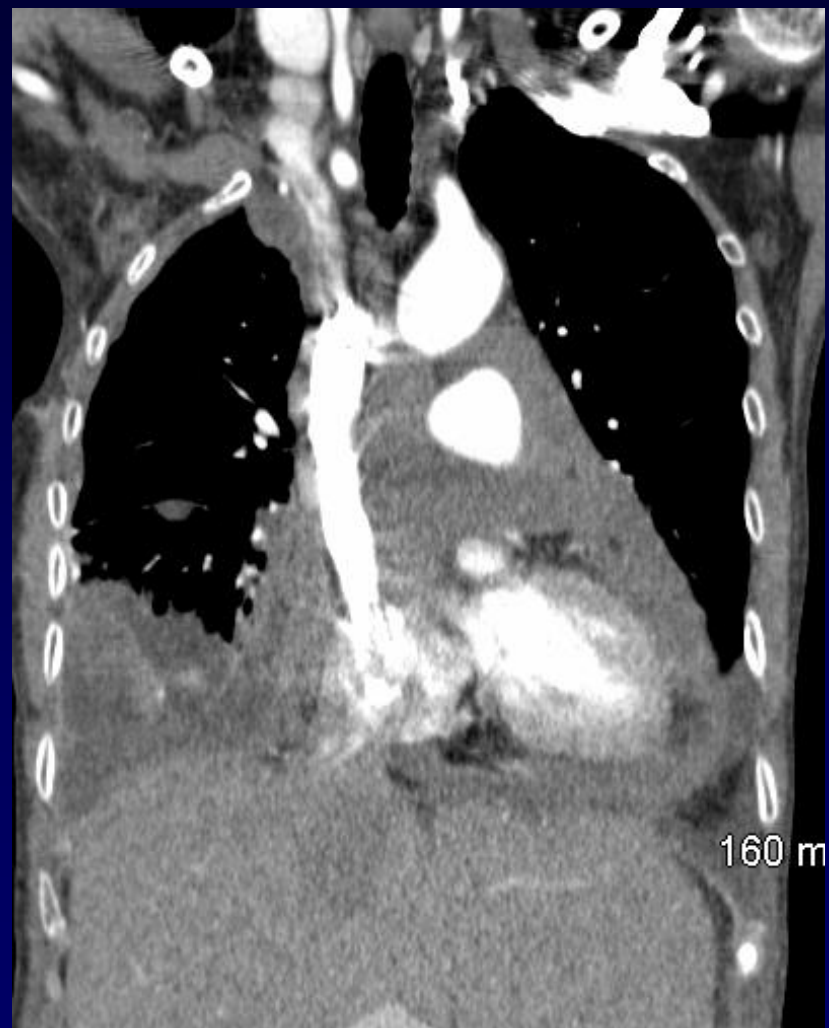

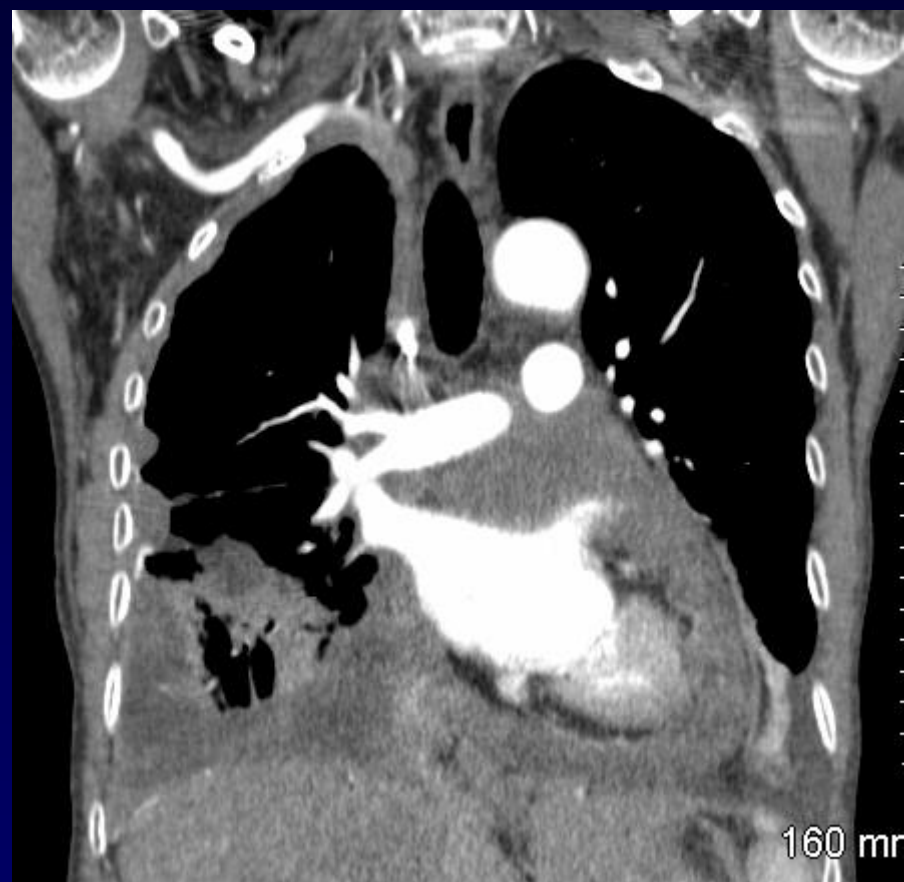

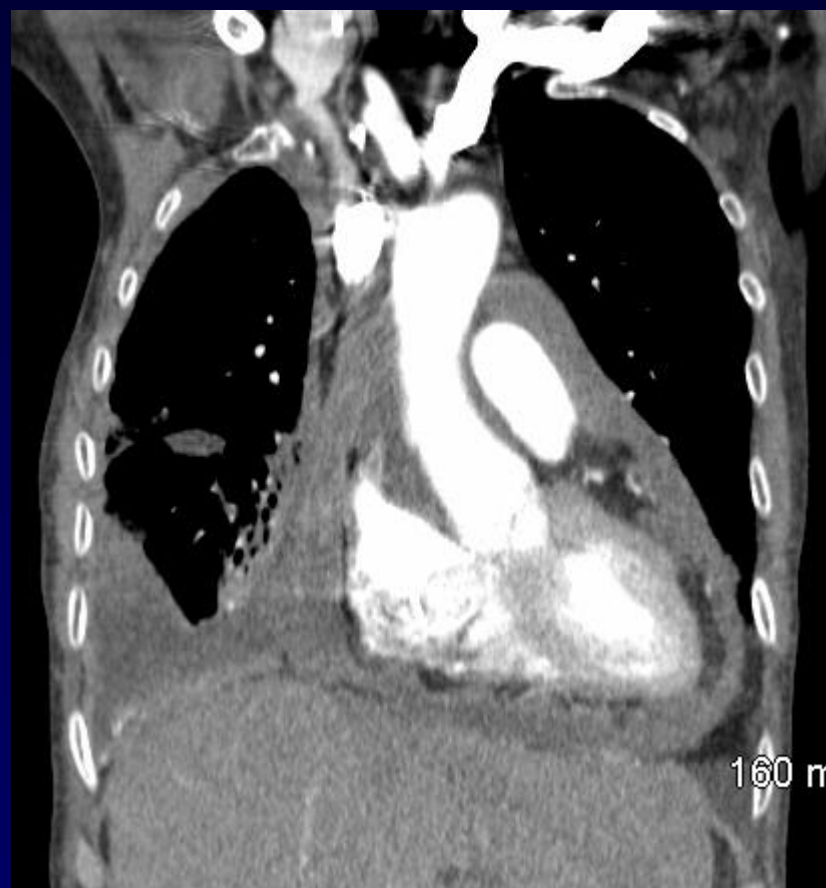

Diagnostic ?



Diagnostic

MESOTHELIOME PLEURO -PERICARDIQUE

« Avancé »

Femme exposée (Ferrodo)