

J-GIRON – P -FAJADET

H, 45 ans

Mini nodule : ou ?

DECOUVERTE FORTUITE

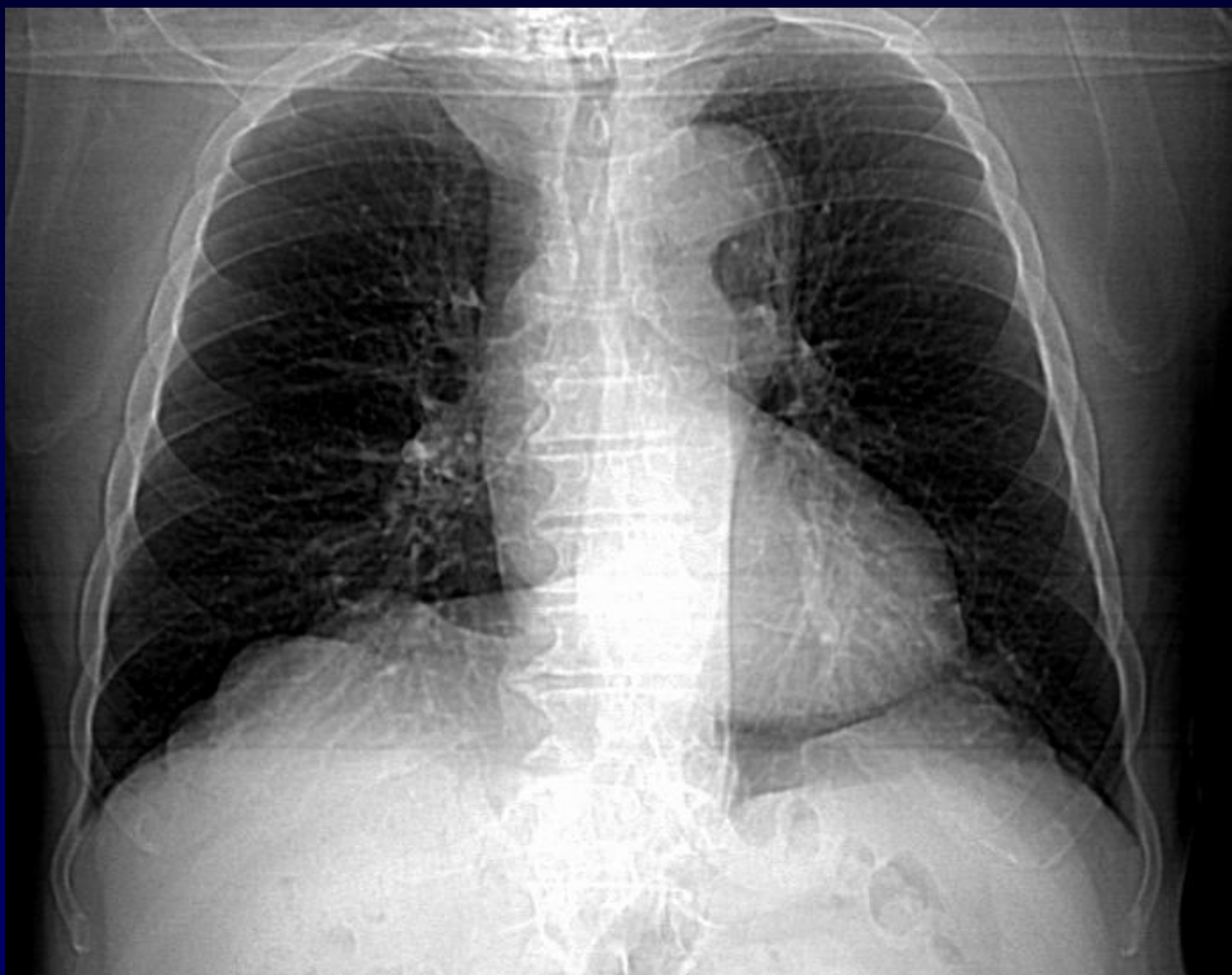

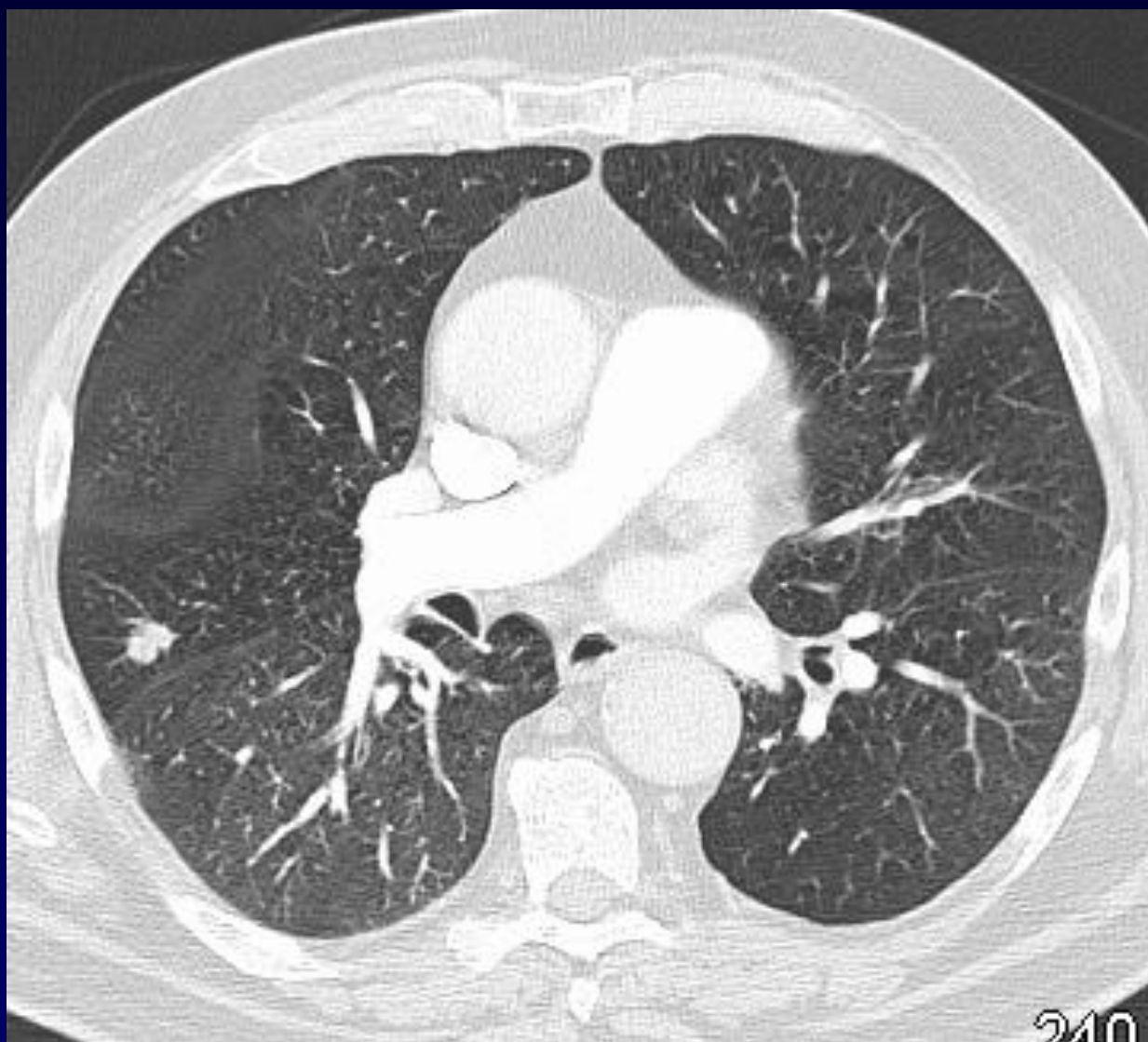

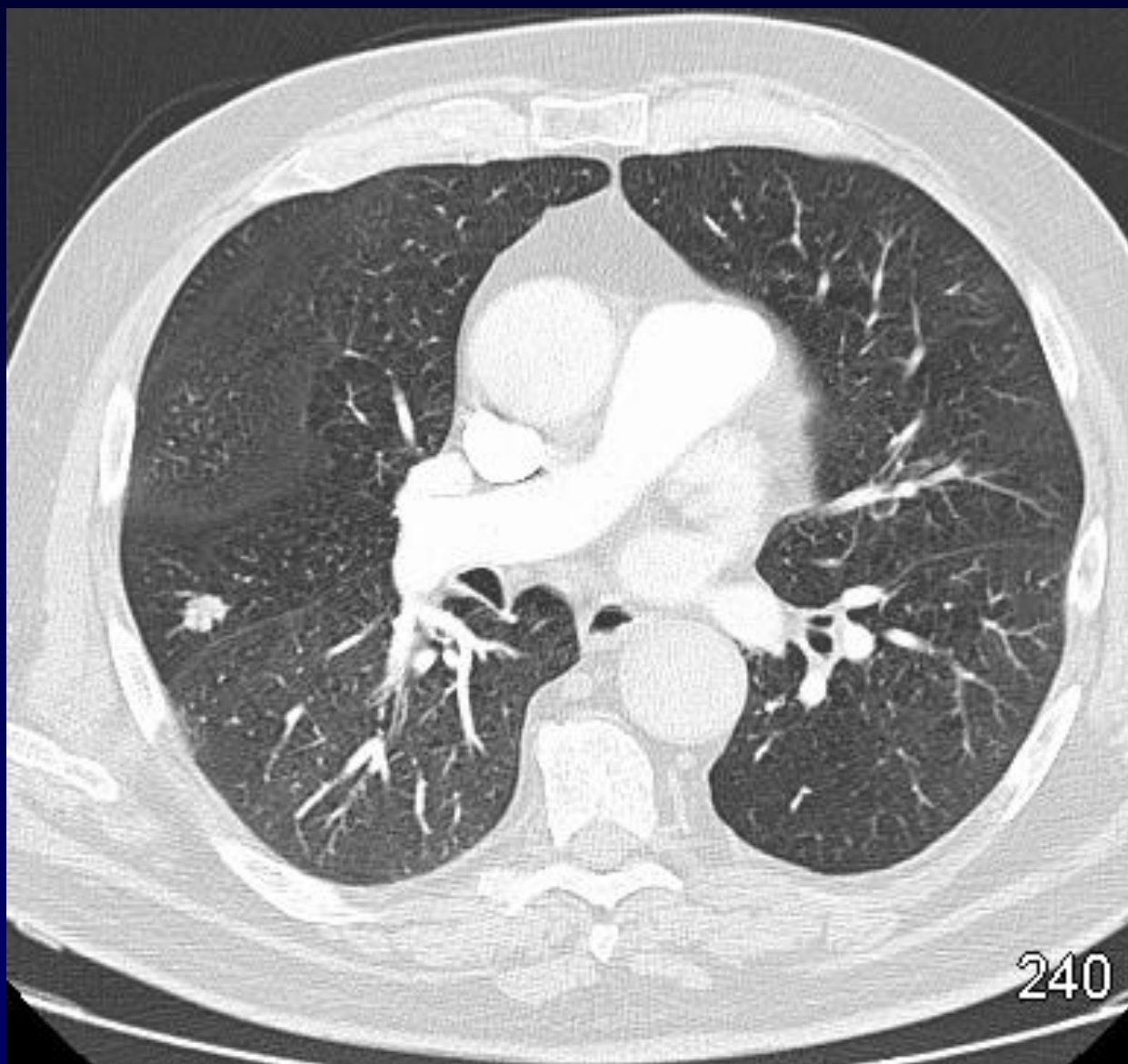

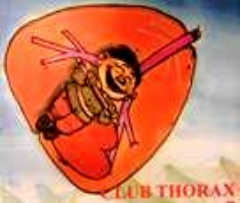

ADP : 4 L N3 ??





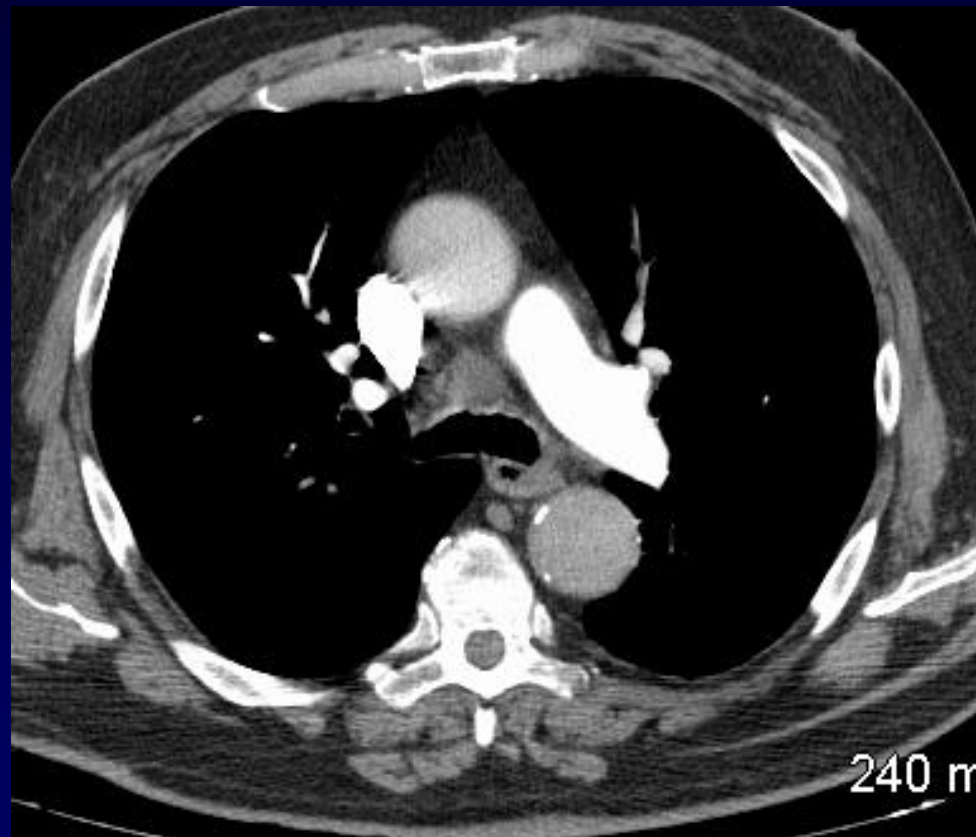

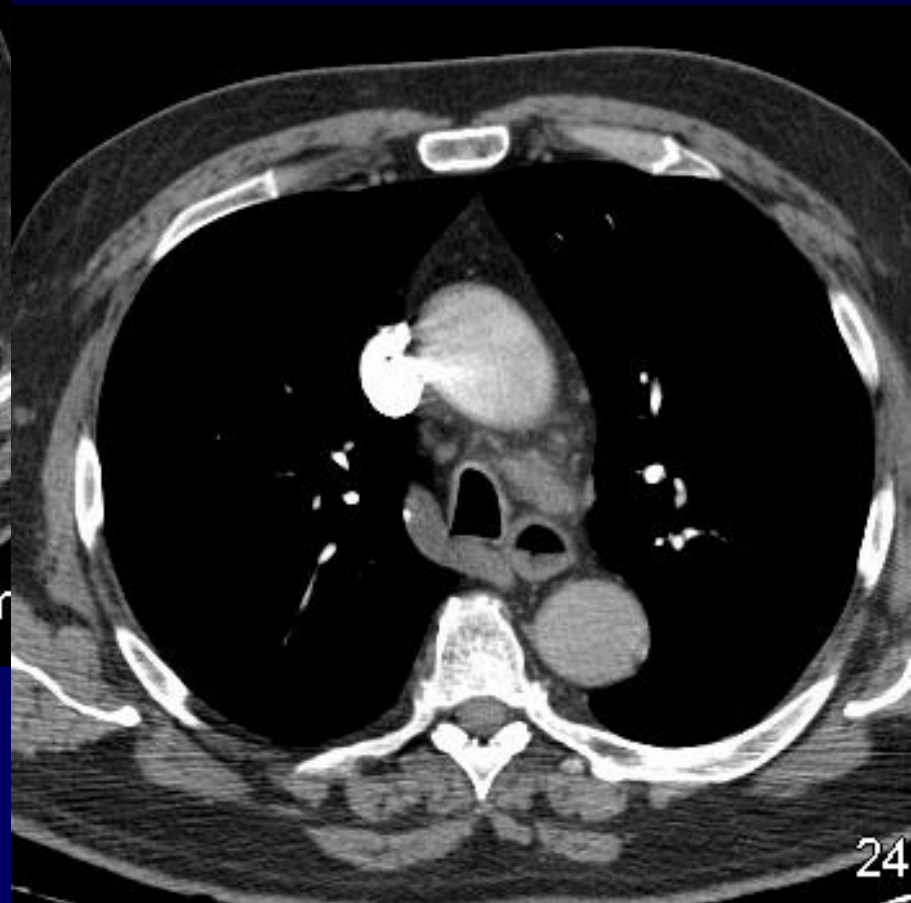

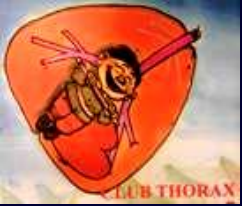

Diagnostic :

Décision de RCP onco thorax

Biopsie per bronchique de 4L :

CARCINOIDE ATYPIQUE !! N3 !!