



Pierre FAJADET

H, 49 ans, Qatar

Cl: Syndrome coronarien

ATCD infectieux dans l'enfance?

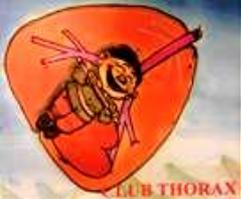

20/12/2011
16:10:00
3 IMA 3













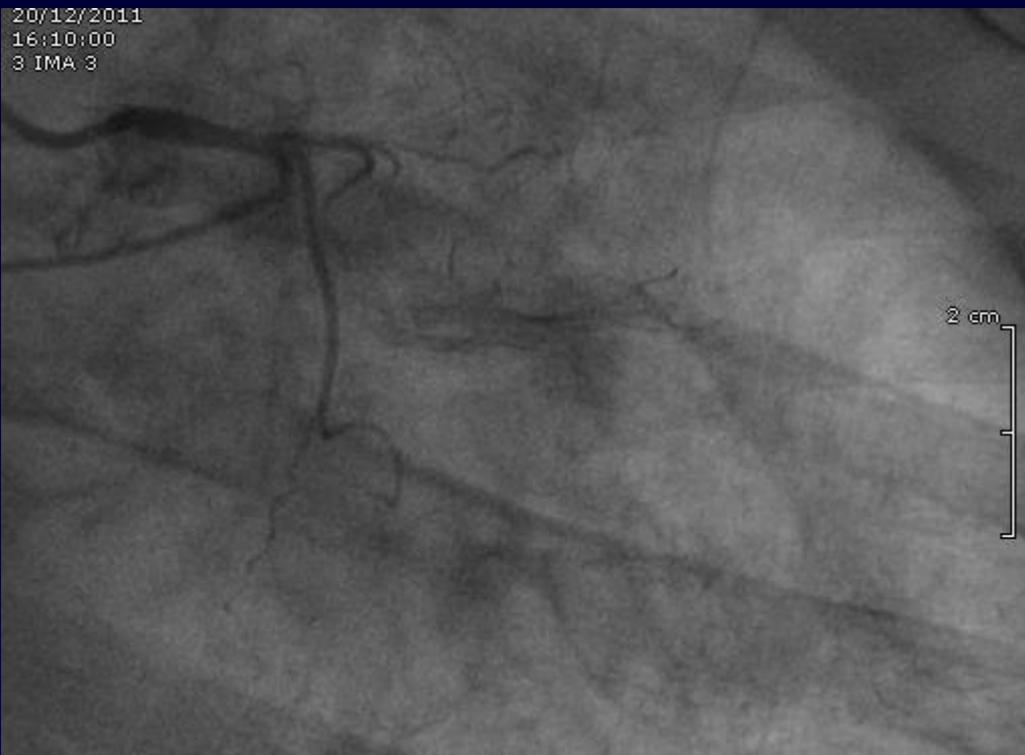

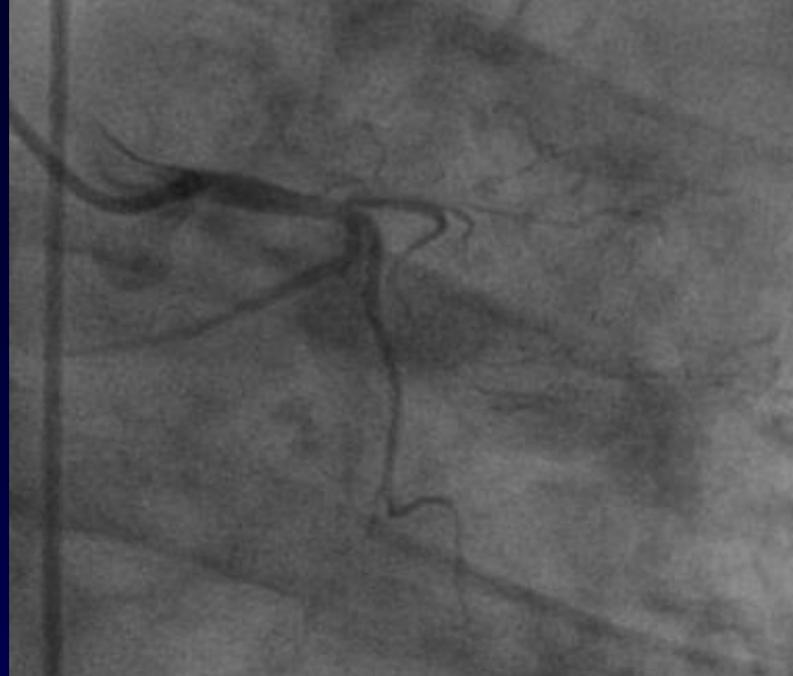

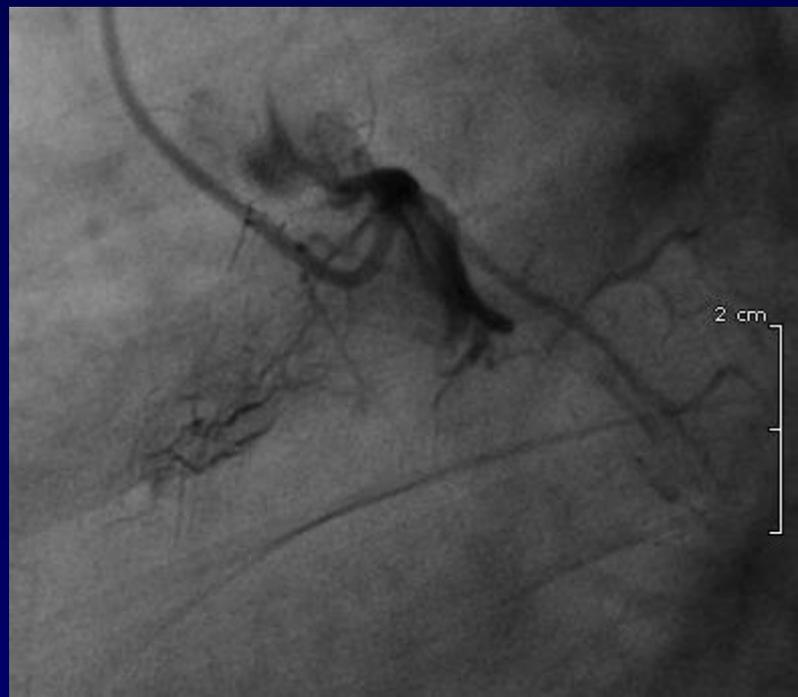

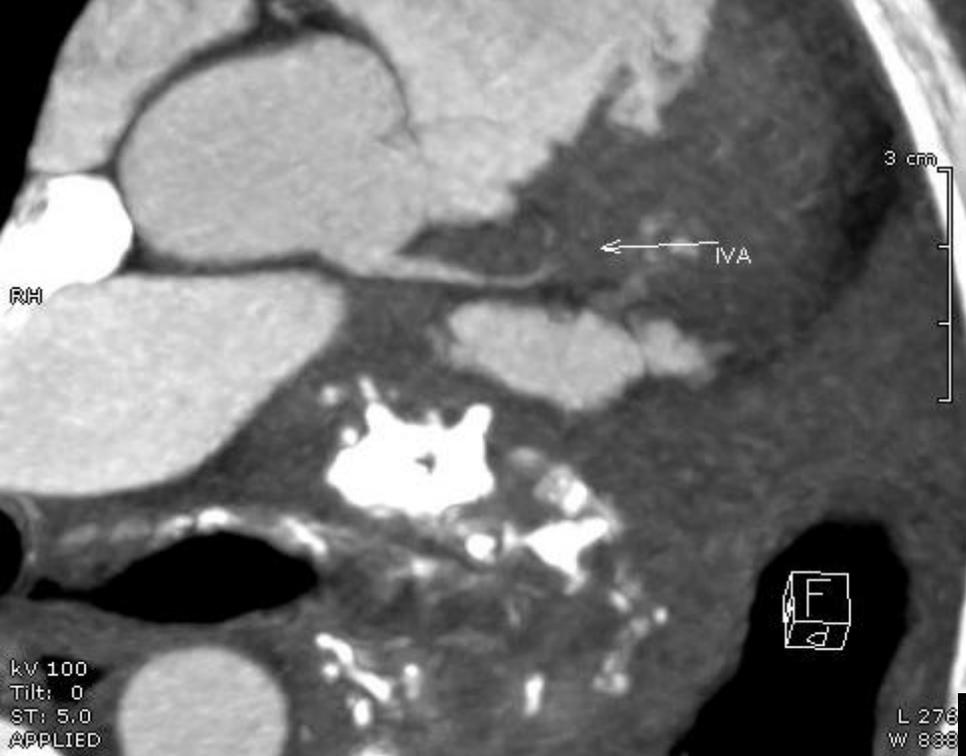

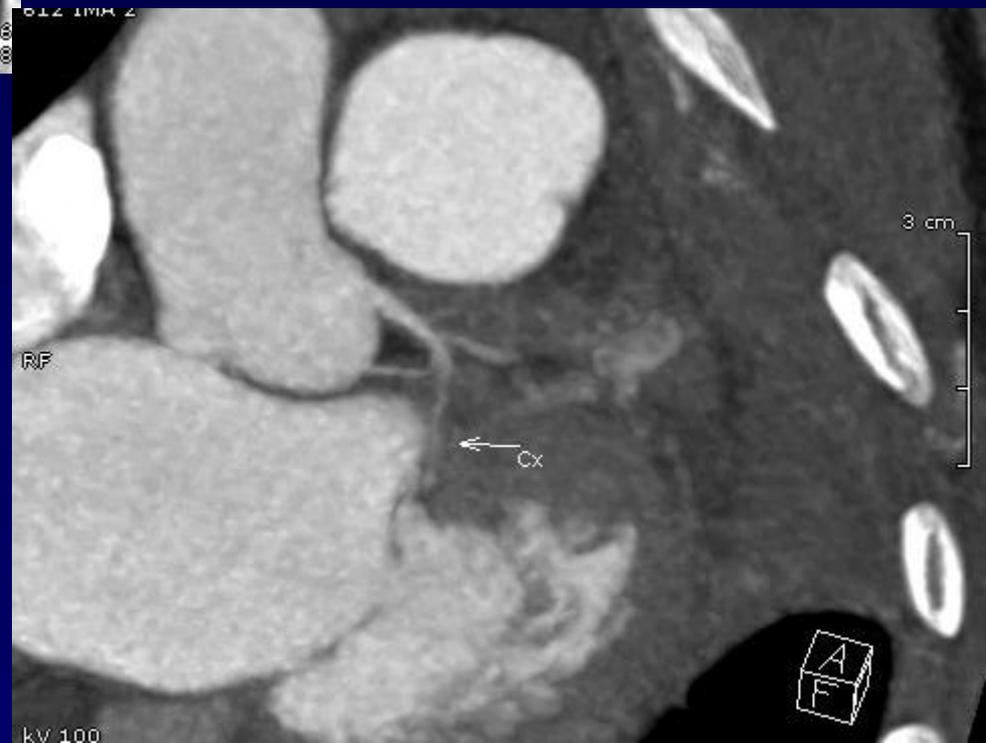

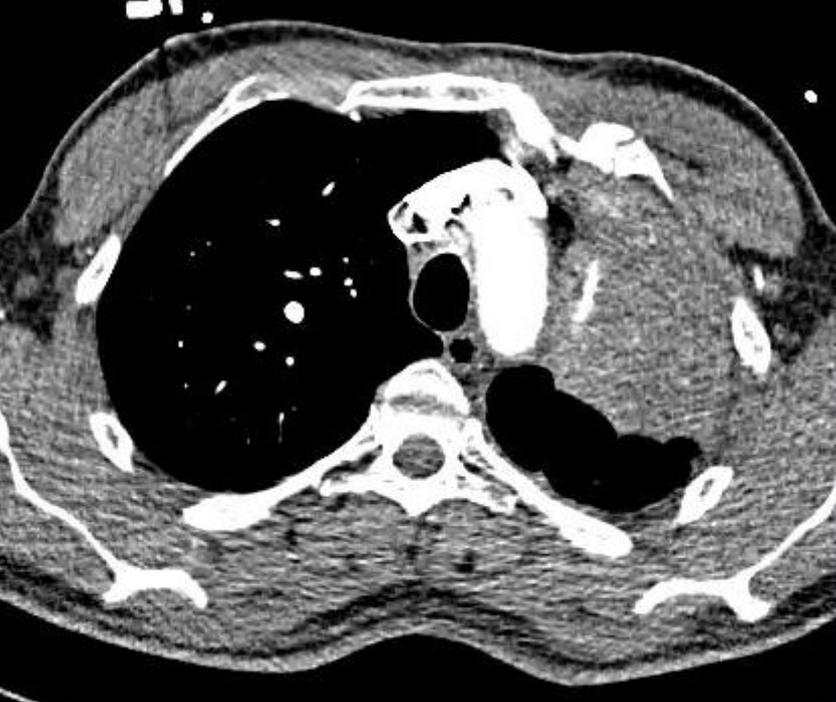

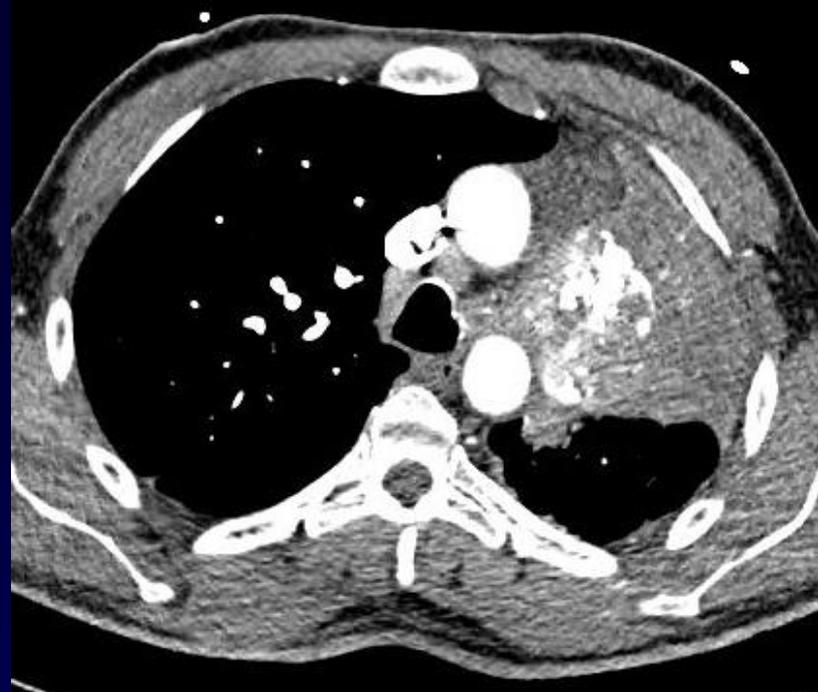

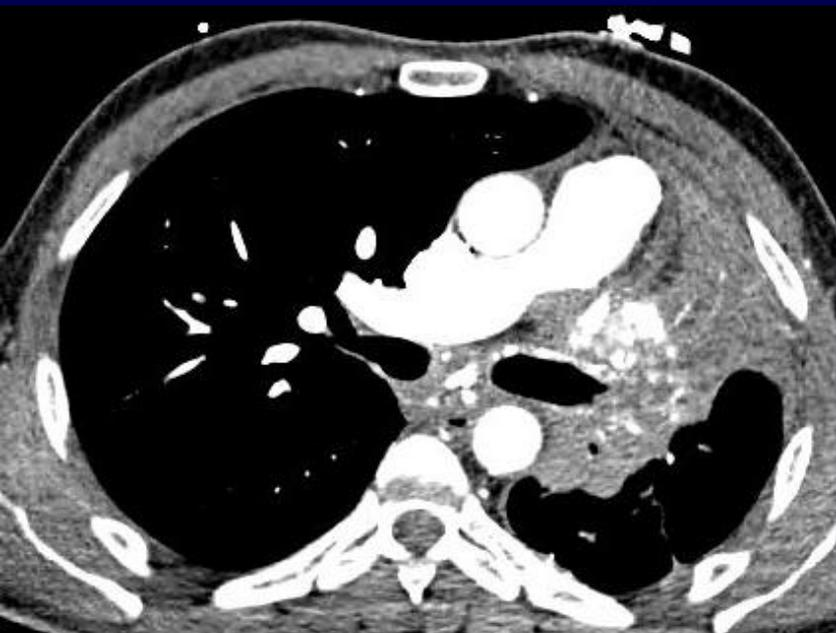

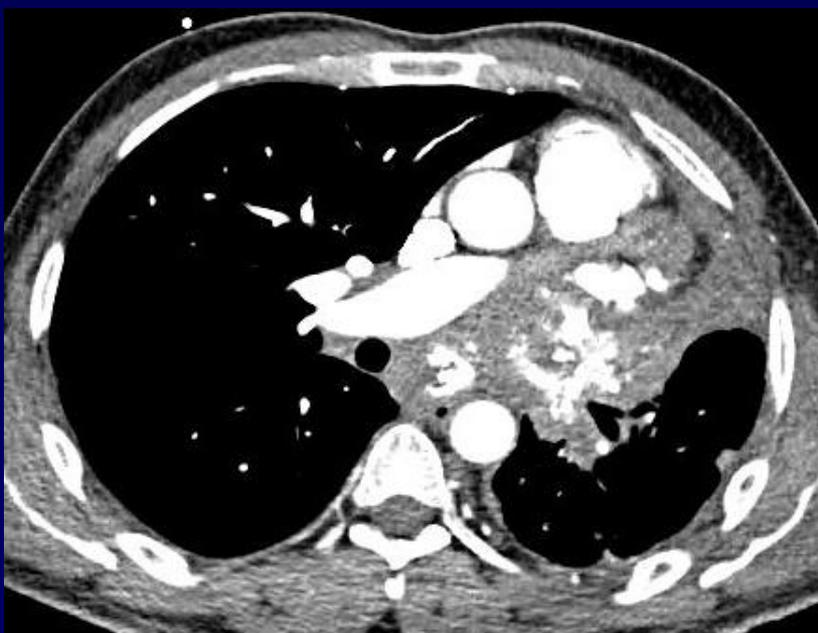

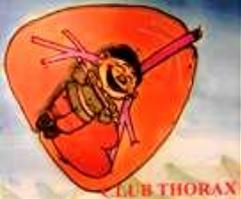

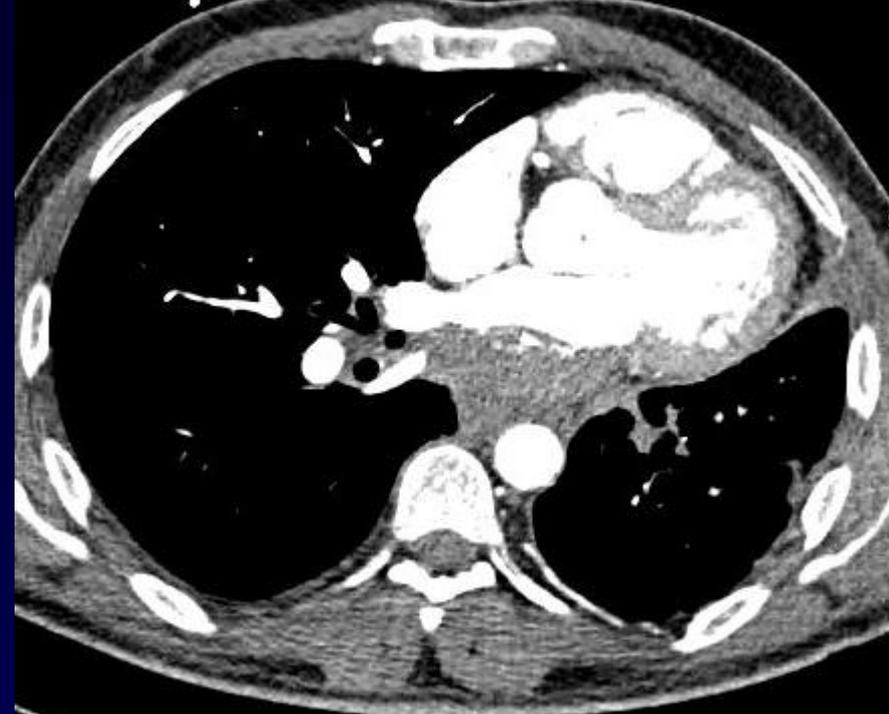

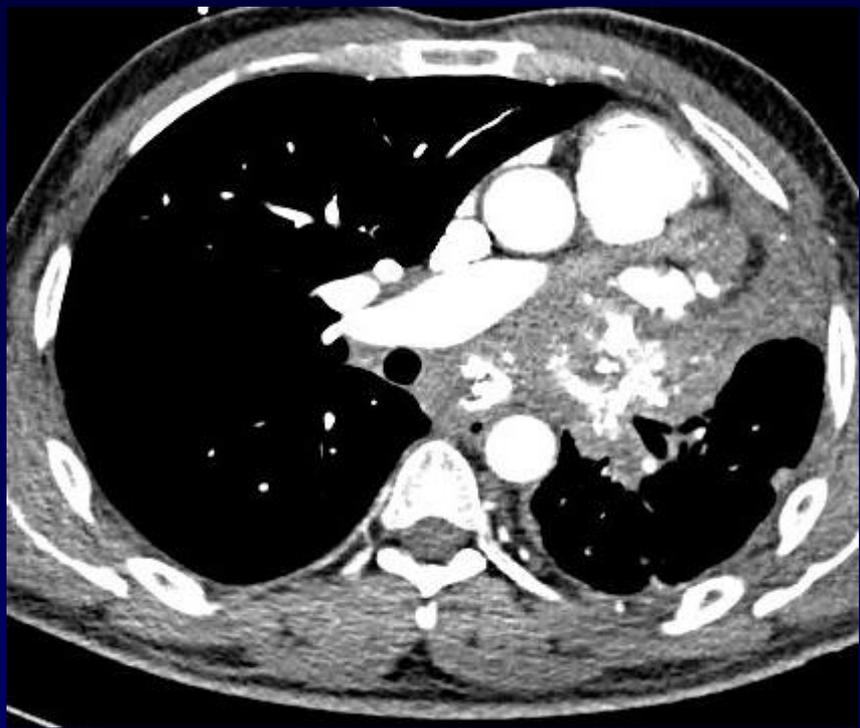

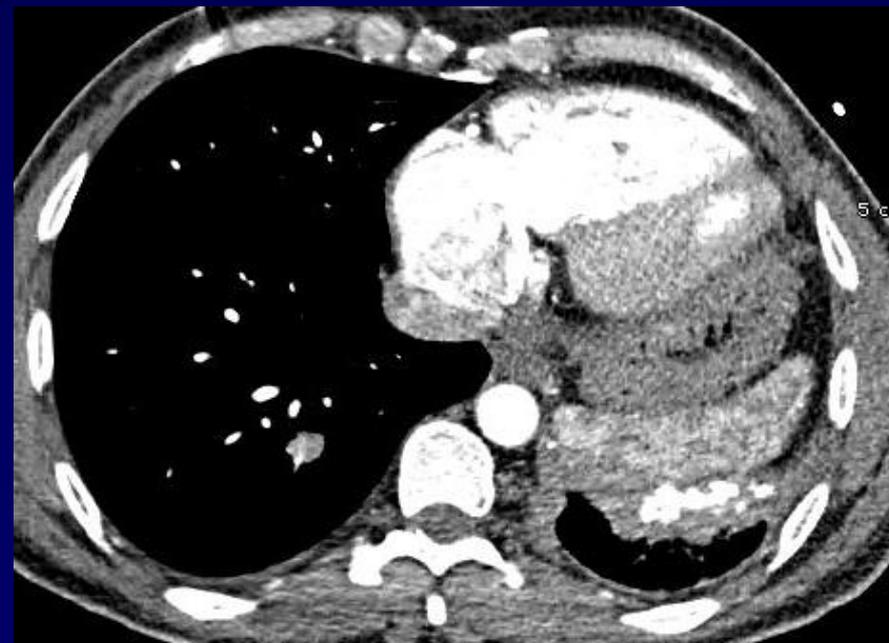

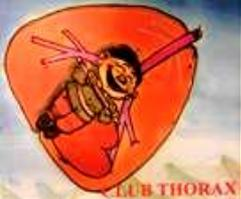

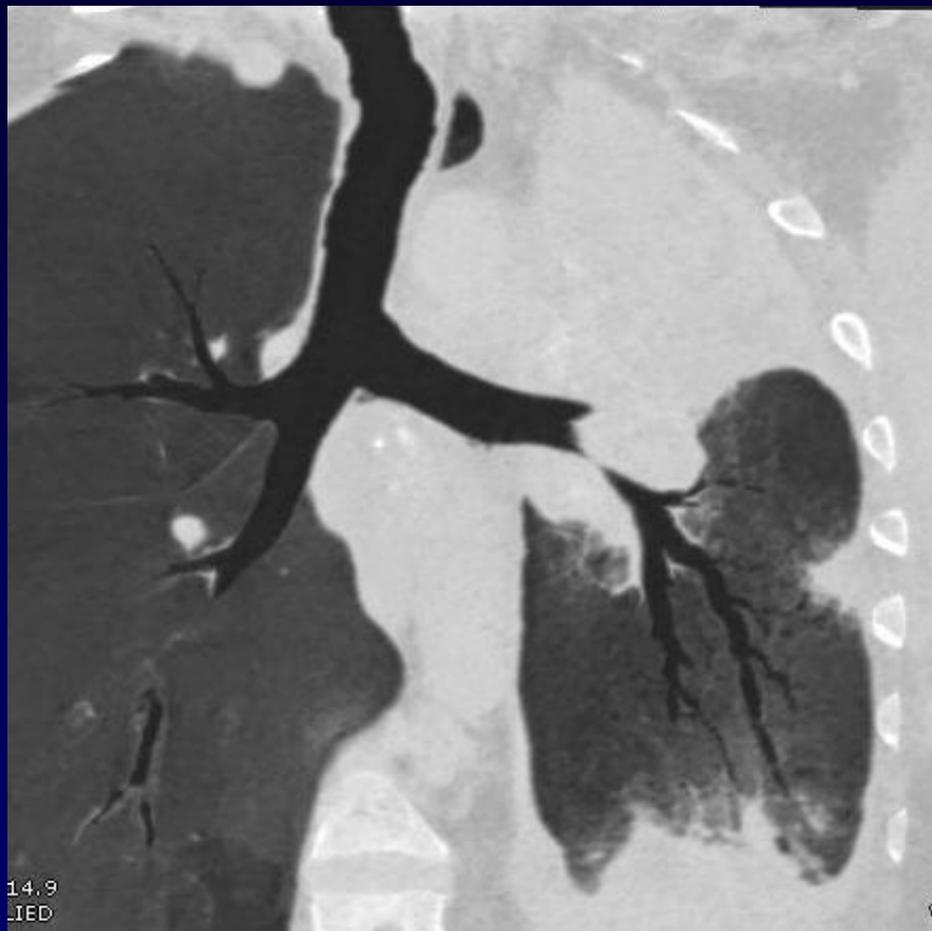

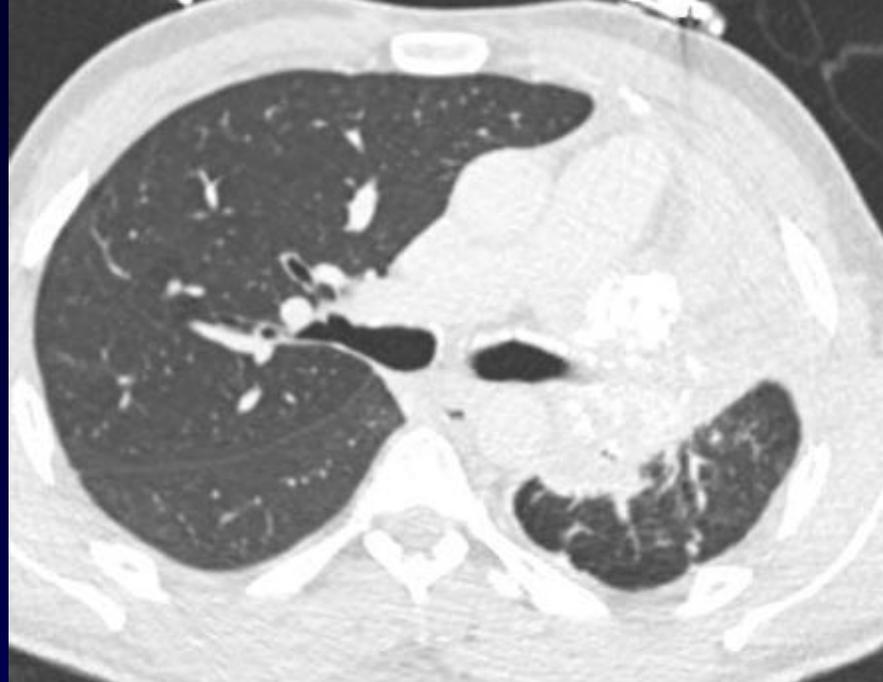

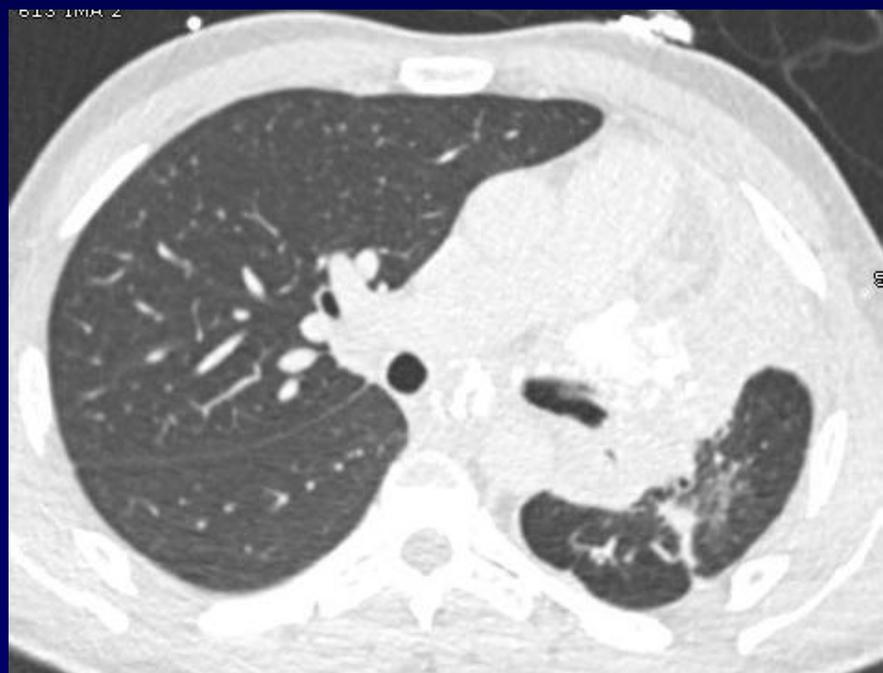

Diagnostic ?



Diagnostic

**Médiastinite fibreuse calcifiée post
tuberculeuse**



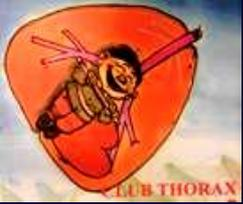

Evolution-Discussion-Point fort

- Histoplasmosis ++ USA
- Other infections: tuberculosis, aspergillosis, mucormycosis, blastomycosis , and cryptococcosis.
- Autoimmune disease , Behçet disease , rheumatic fever, radiation therapy, trauma, Hodgkin disease, and drug therapy with methysergide maleate .
- In association with other idiopathic fibroinflammatory disorders such as retroperitoneal fibrosis, sclerosing cholangitis, Riedel thyroiditis, and pseudotumor of the orbit
- Radiographics mai 2001