

J-GIRON – P -FAJADET

H, 56 ans

BPCO suivie

Contrôle RT









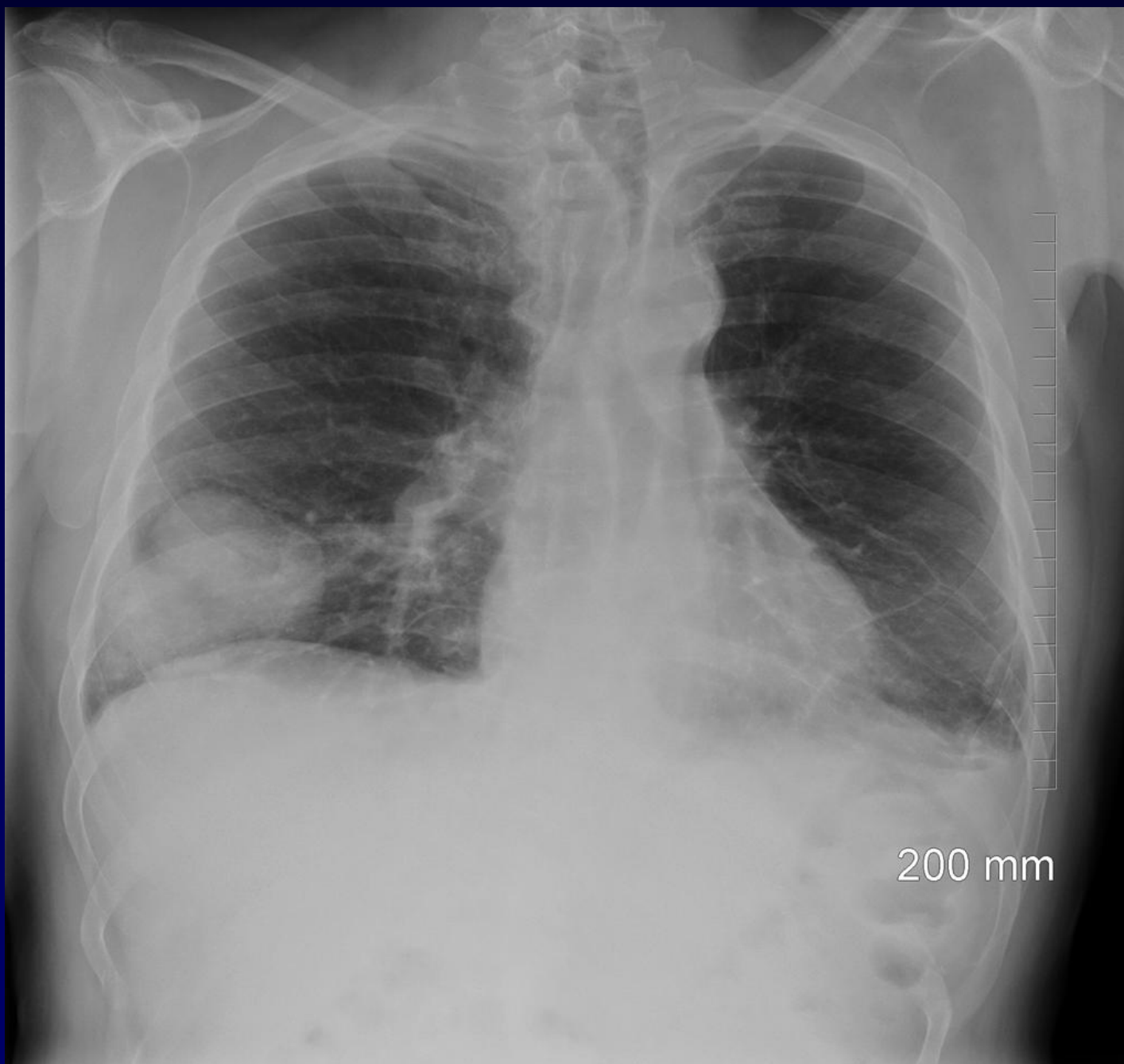

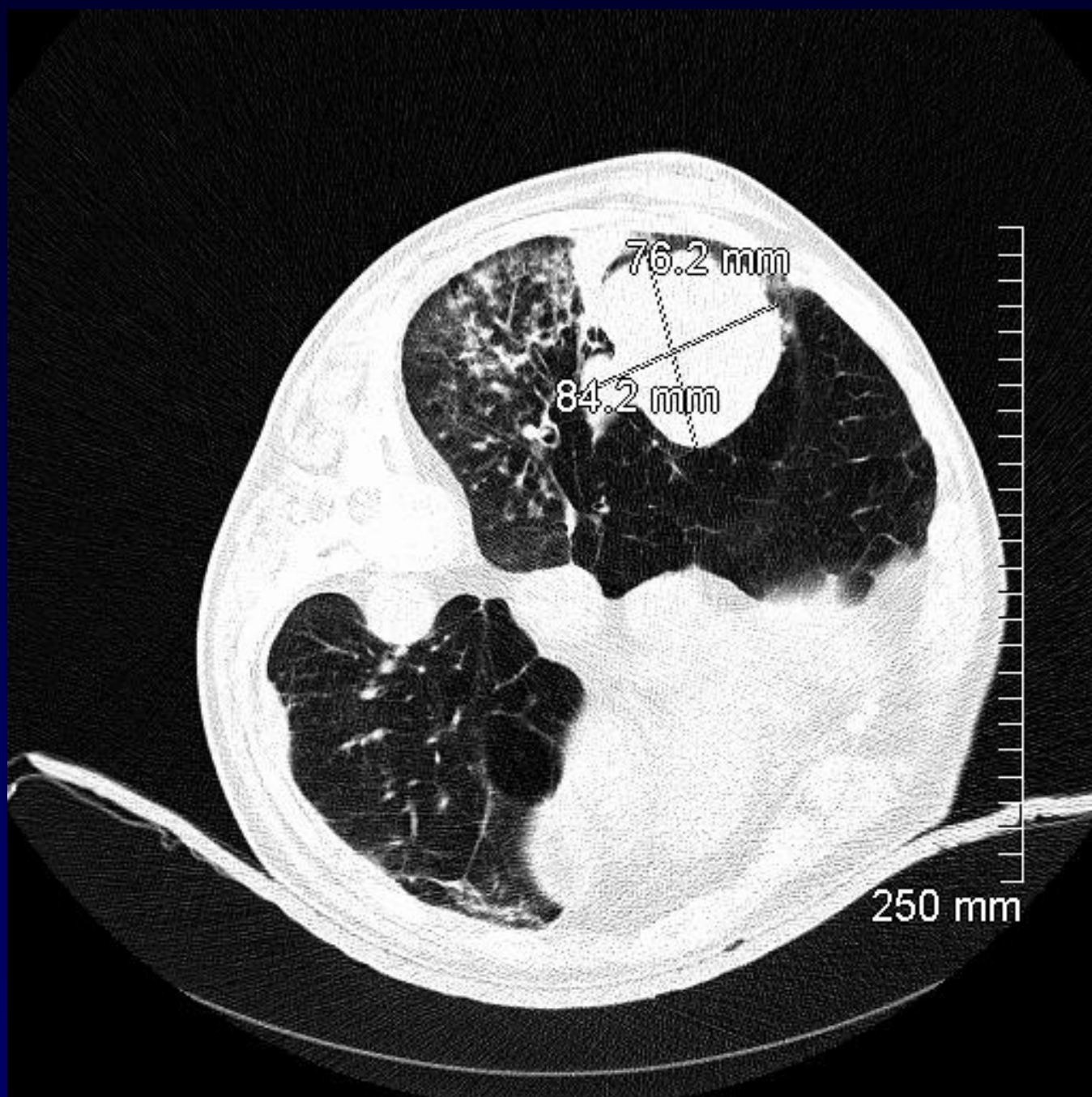

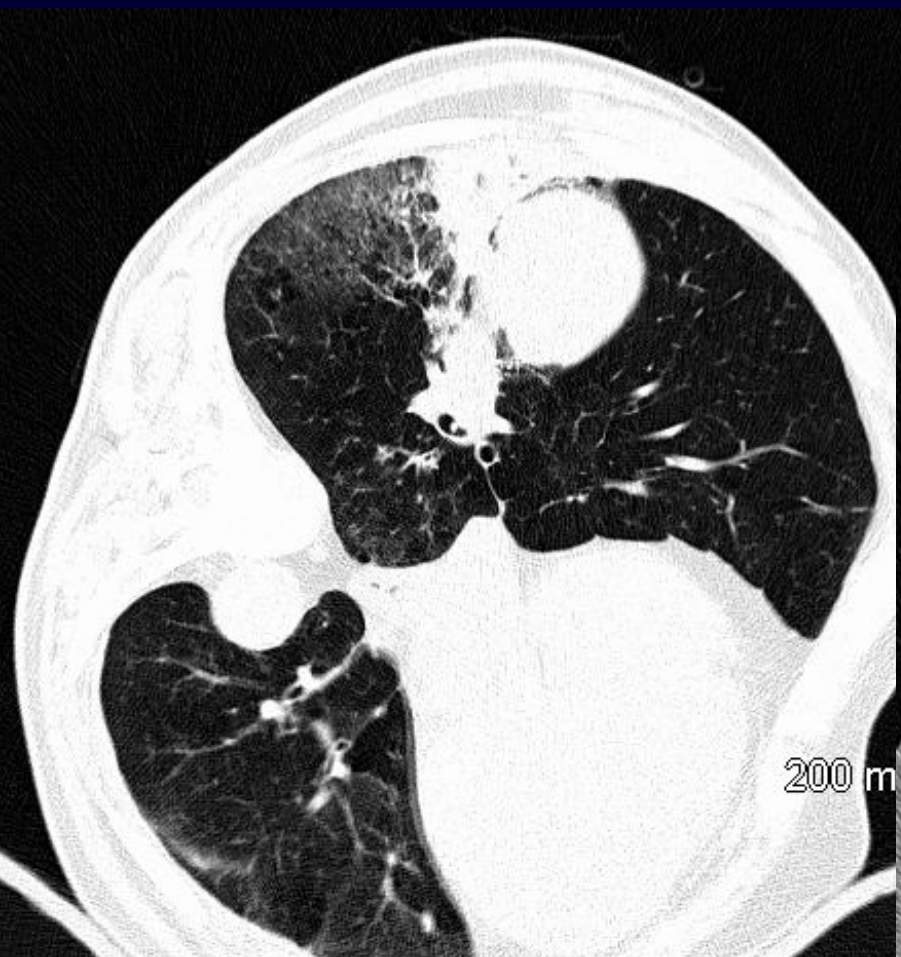

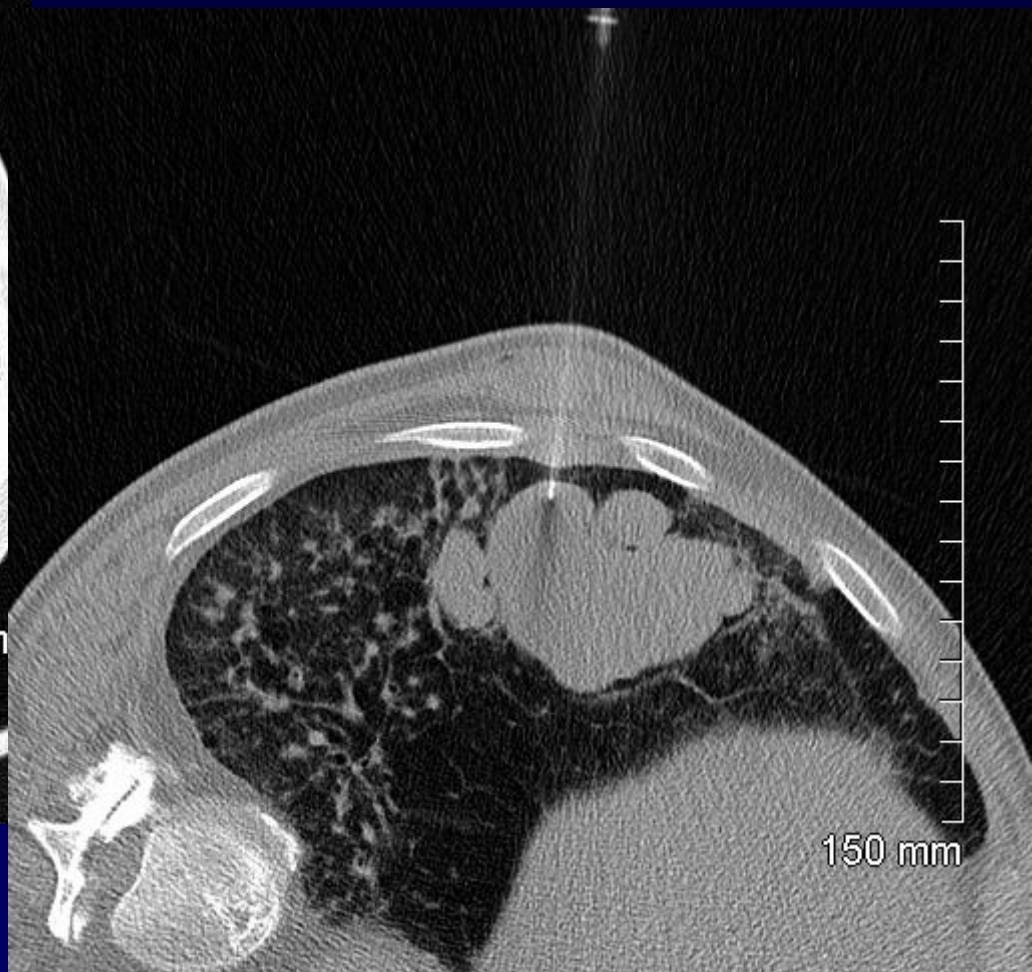

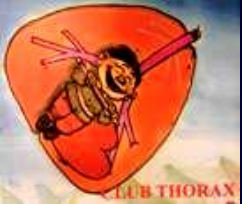

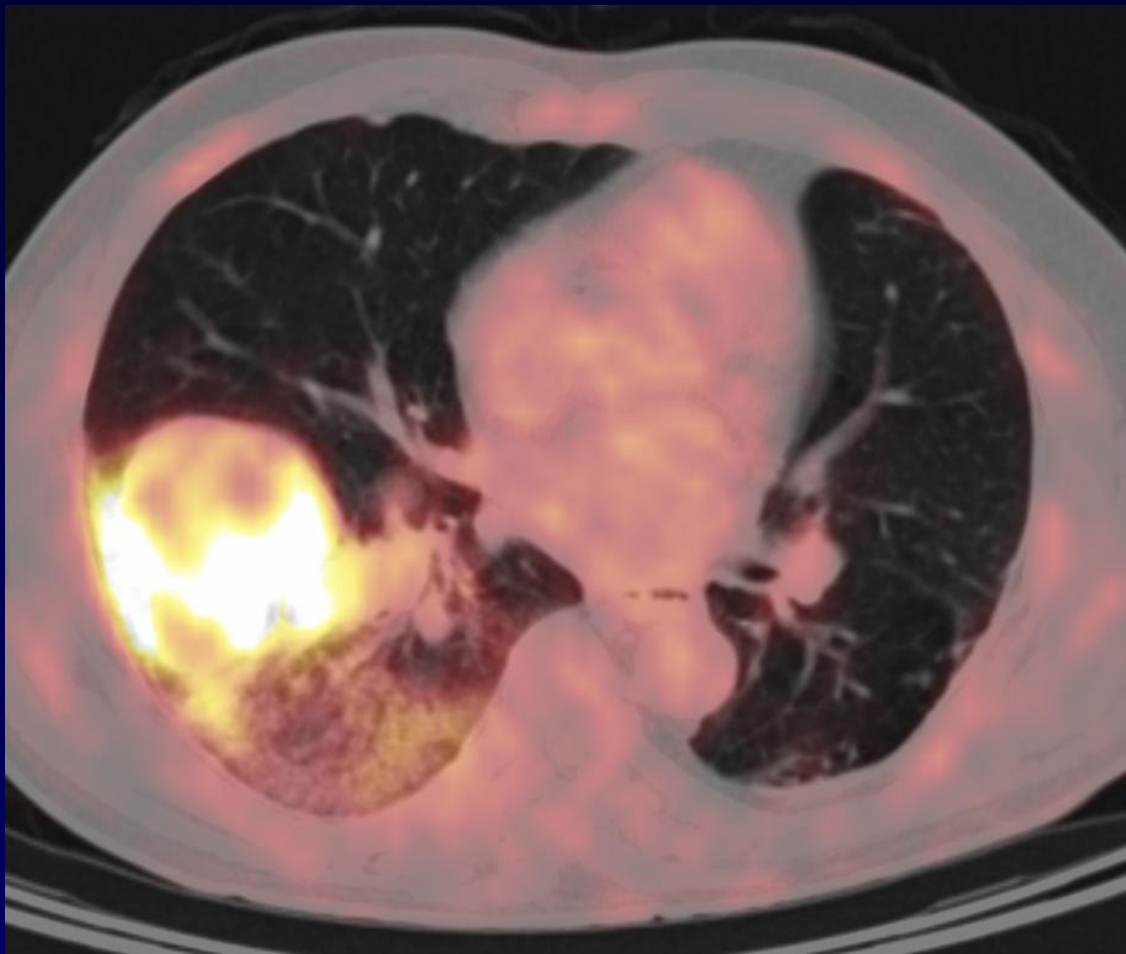

Pas d'autre fixation TEP



DIAGNOSTIC ?



DIAGNOSTIC :

RHABDO SARCOME !

(qui l'eut dit)

