

J . GIRON – P . FAJADET

F, 65 ans

Néoplasie bronchique D ..et wheezing .. à D

BILAN ANATOMIQUE PRE - CHIRURGICAL





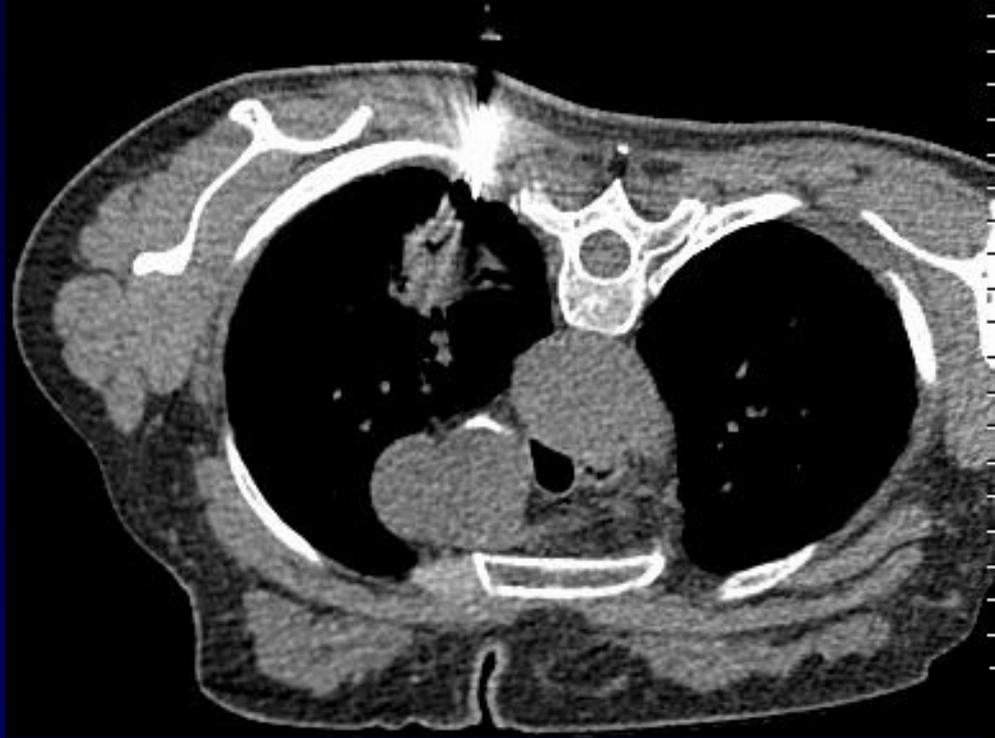

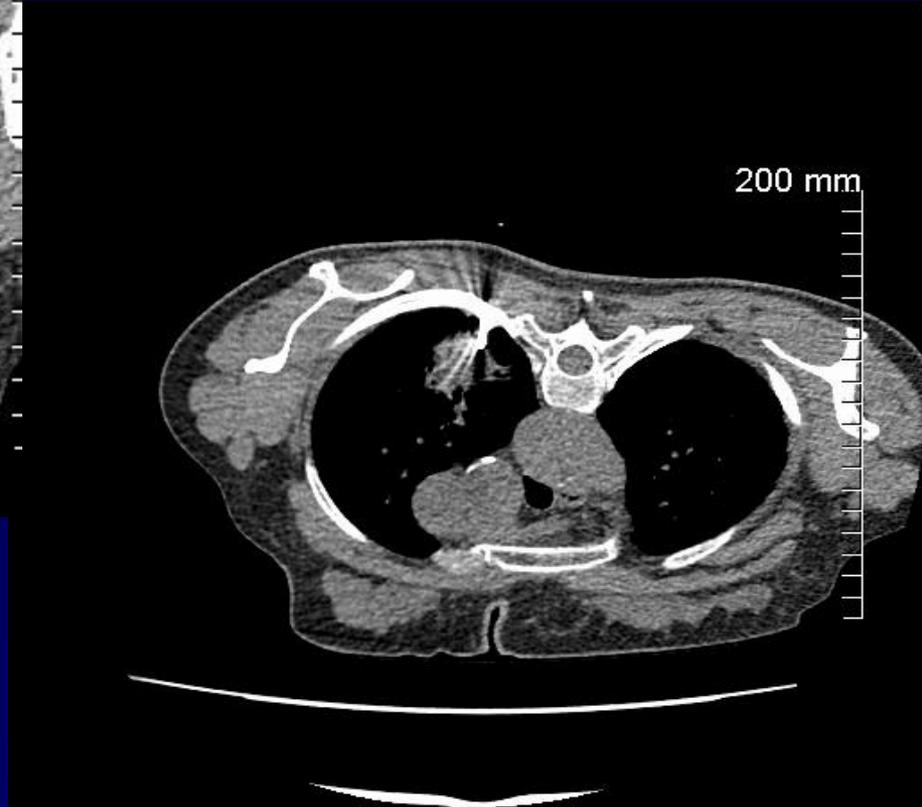

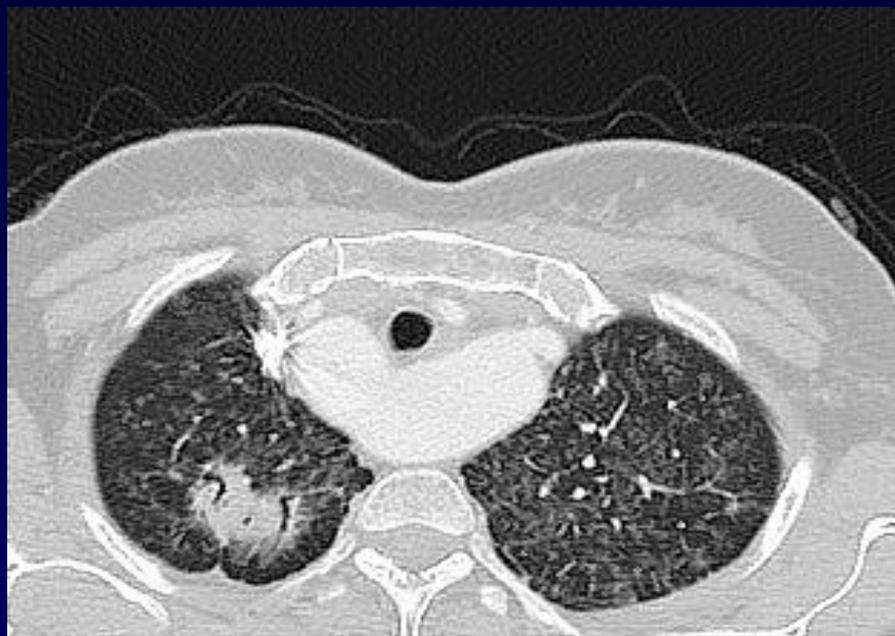

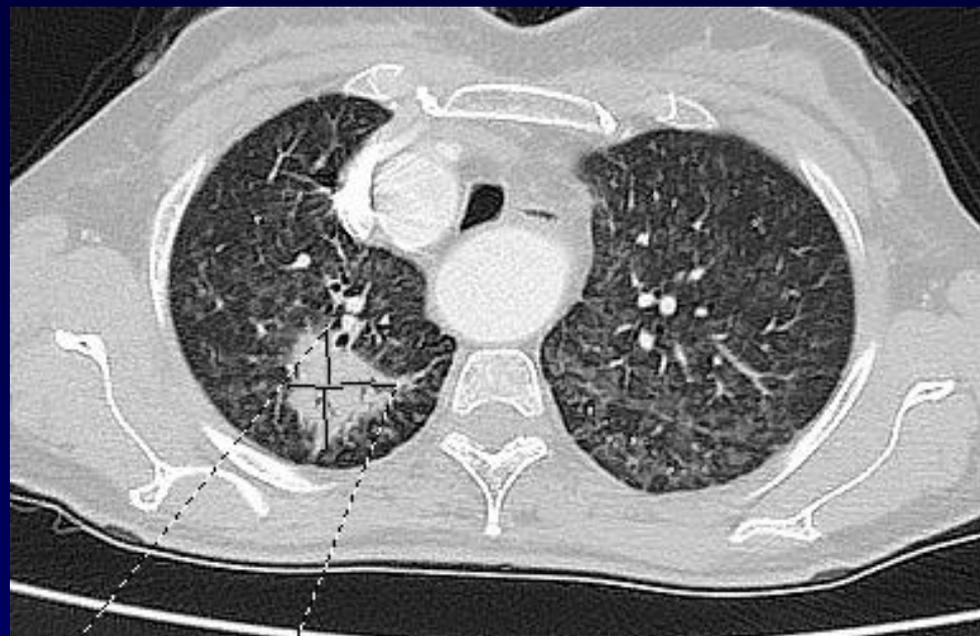

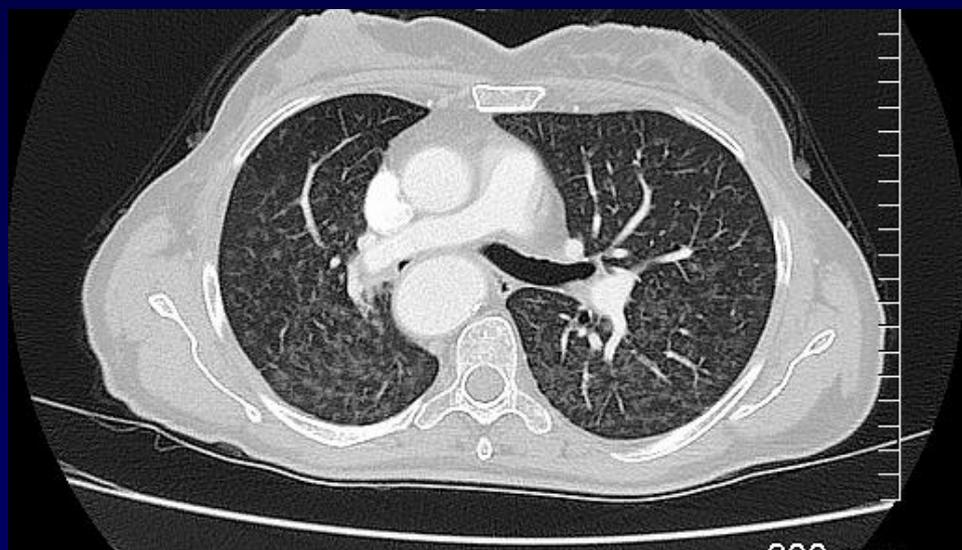

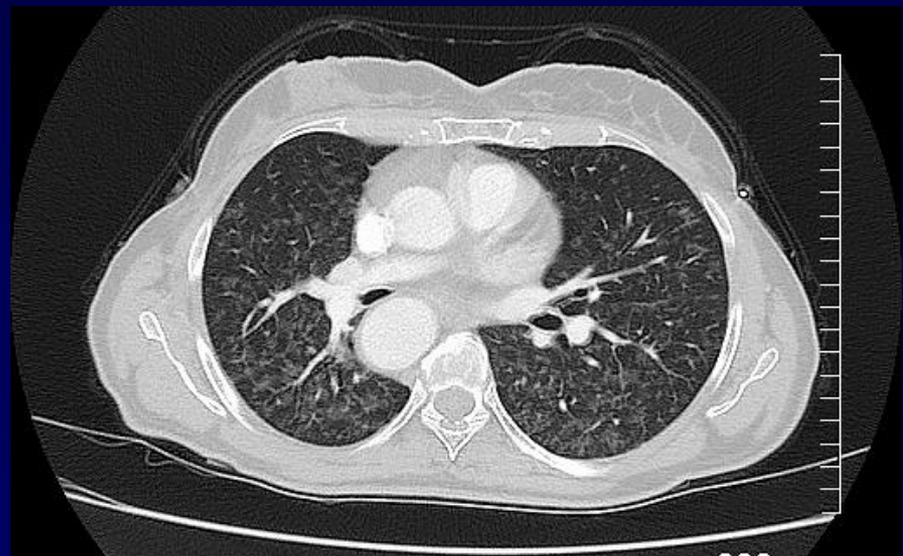

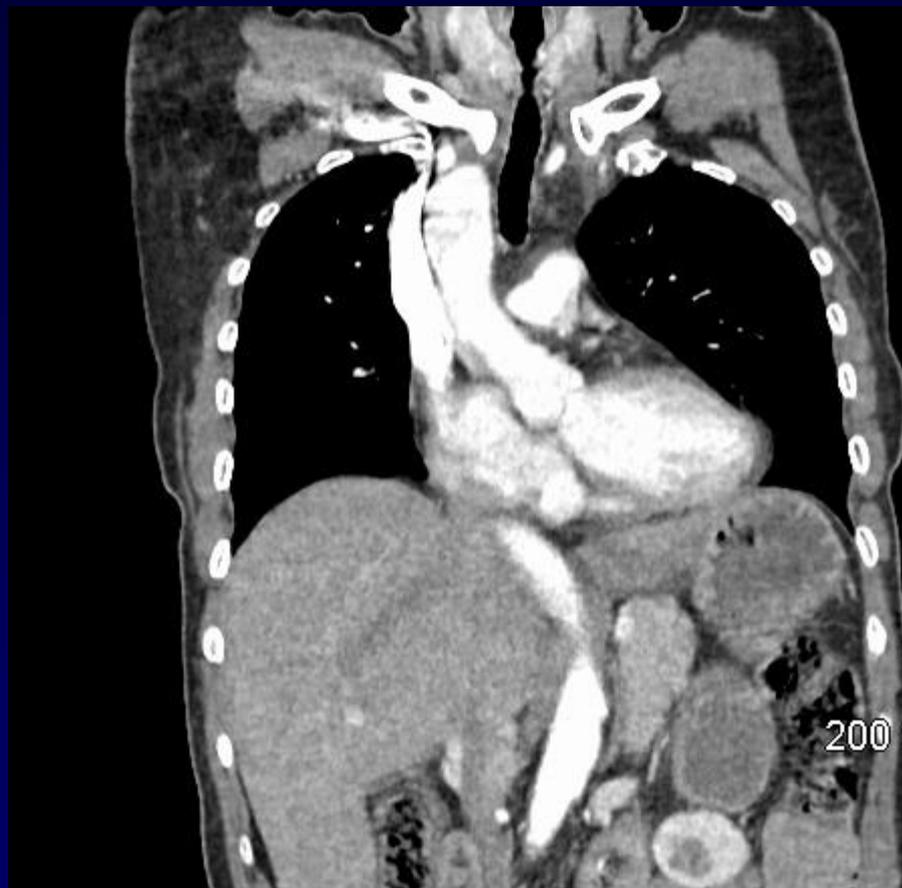

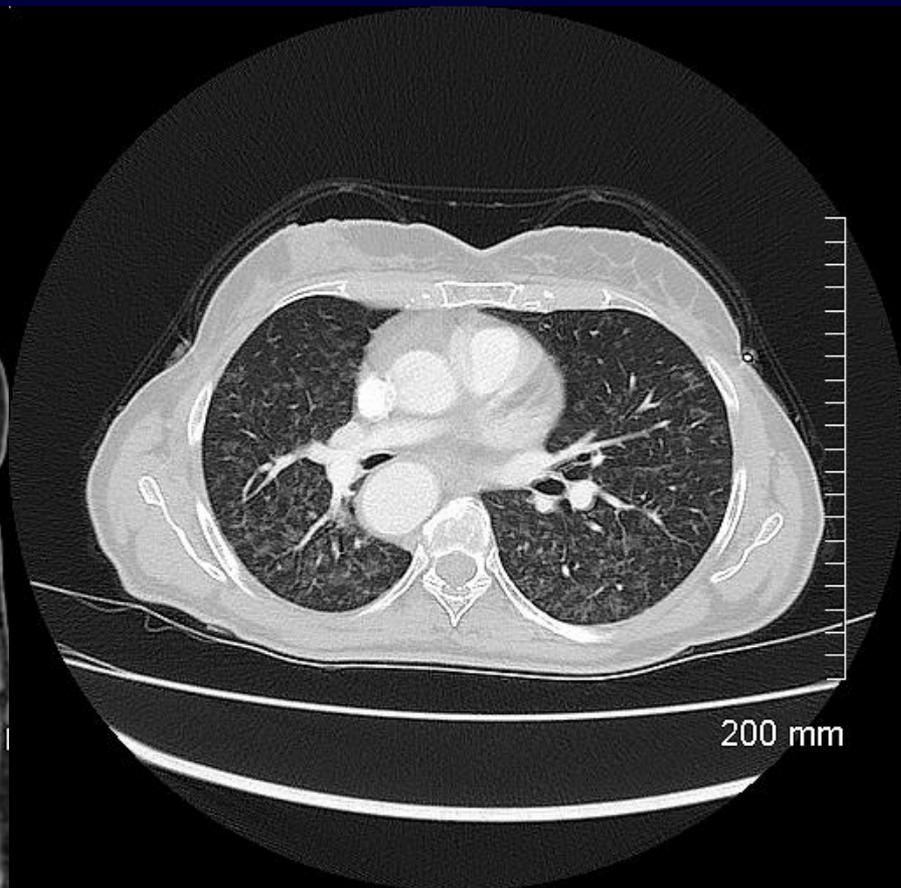

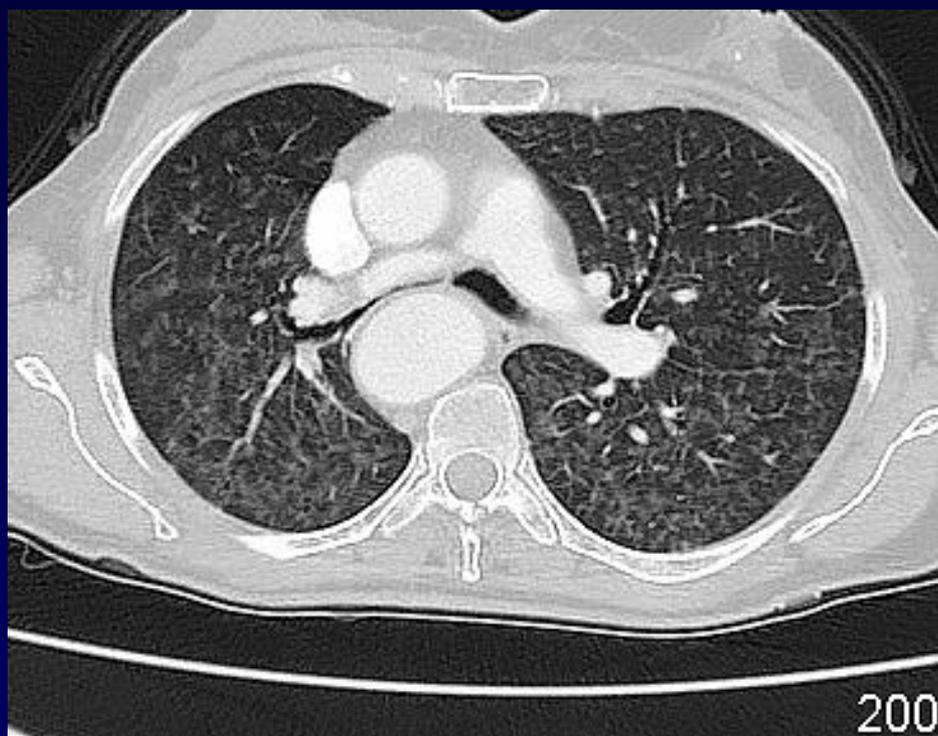

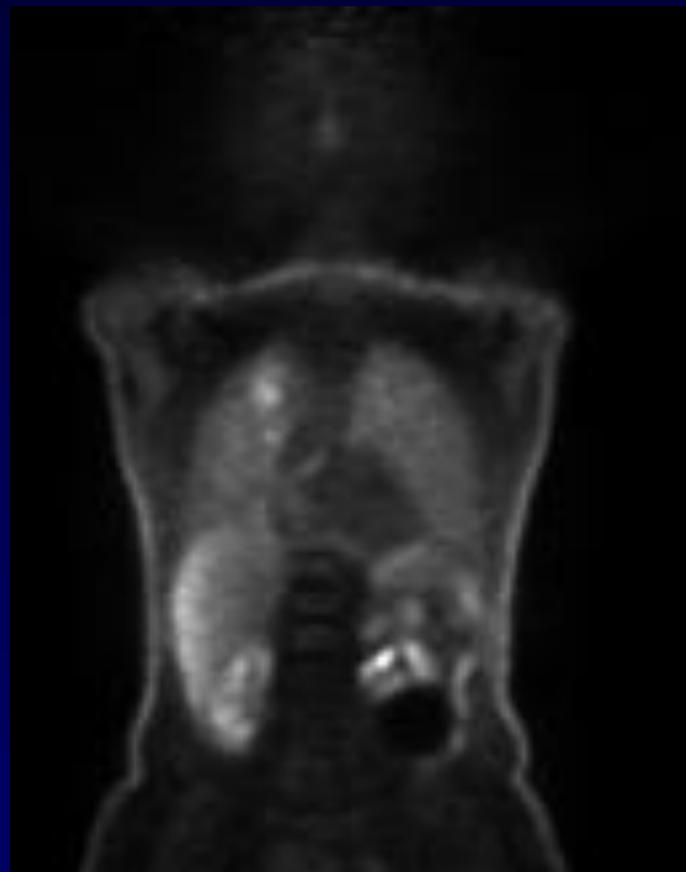

**Diagnostic ?**





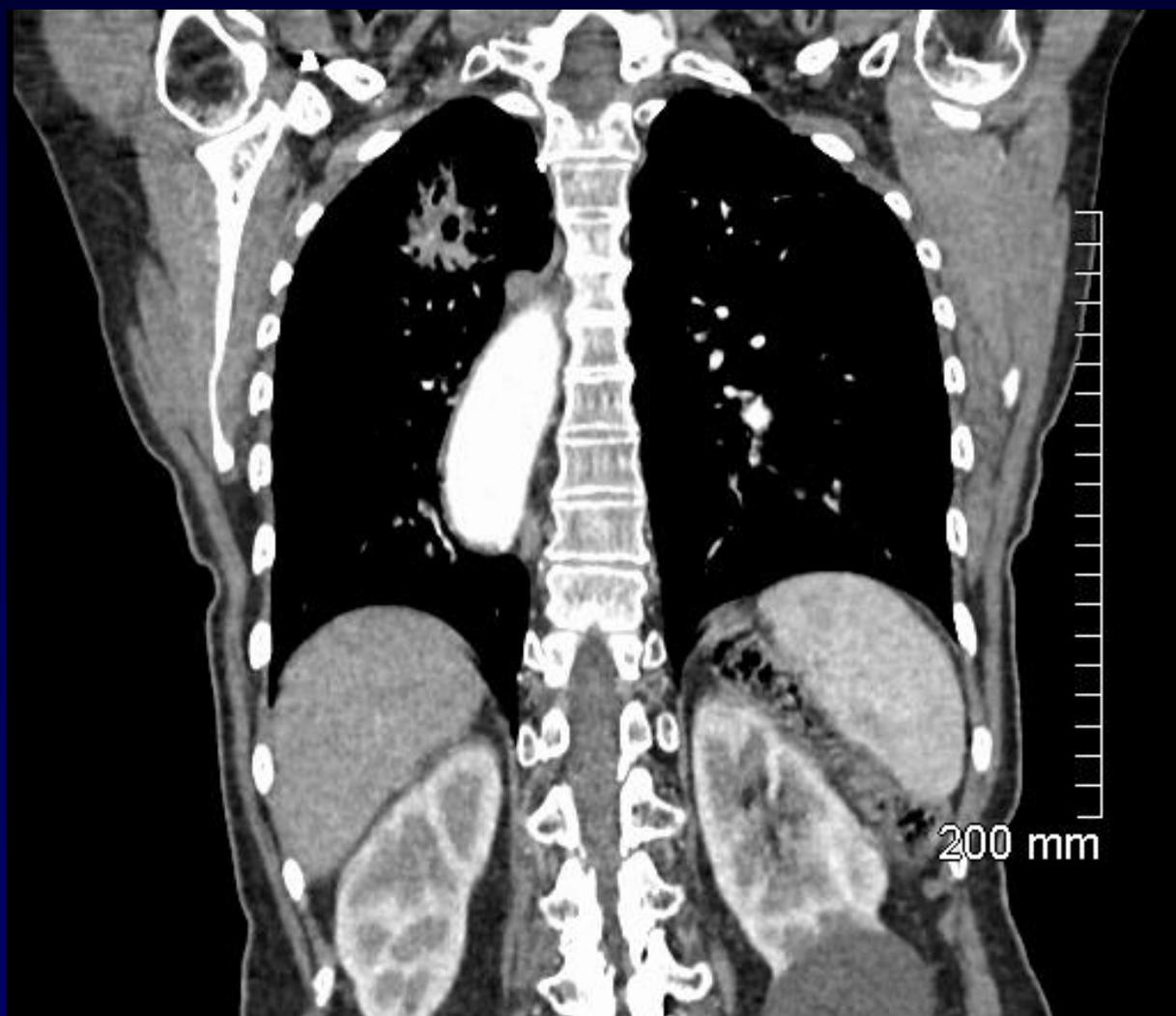

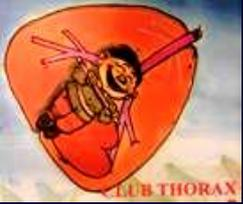

## DIAGNOSTIC :

**ARC AO à D ...coté néoplasie !**

**Bronche souche D comprimée  
entre Ao desc ...et APD**