



J-GIRON – P -FAJADET

H 27 ans

DECOUVERTE + ou - FORTUITE

Vagues douleurs thoraciques : RT .



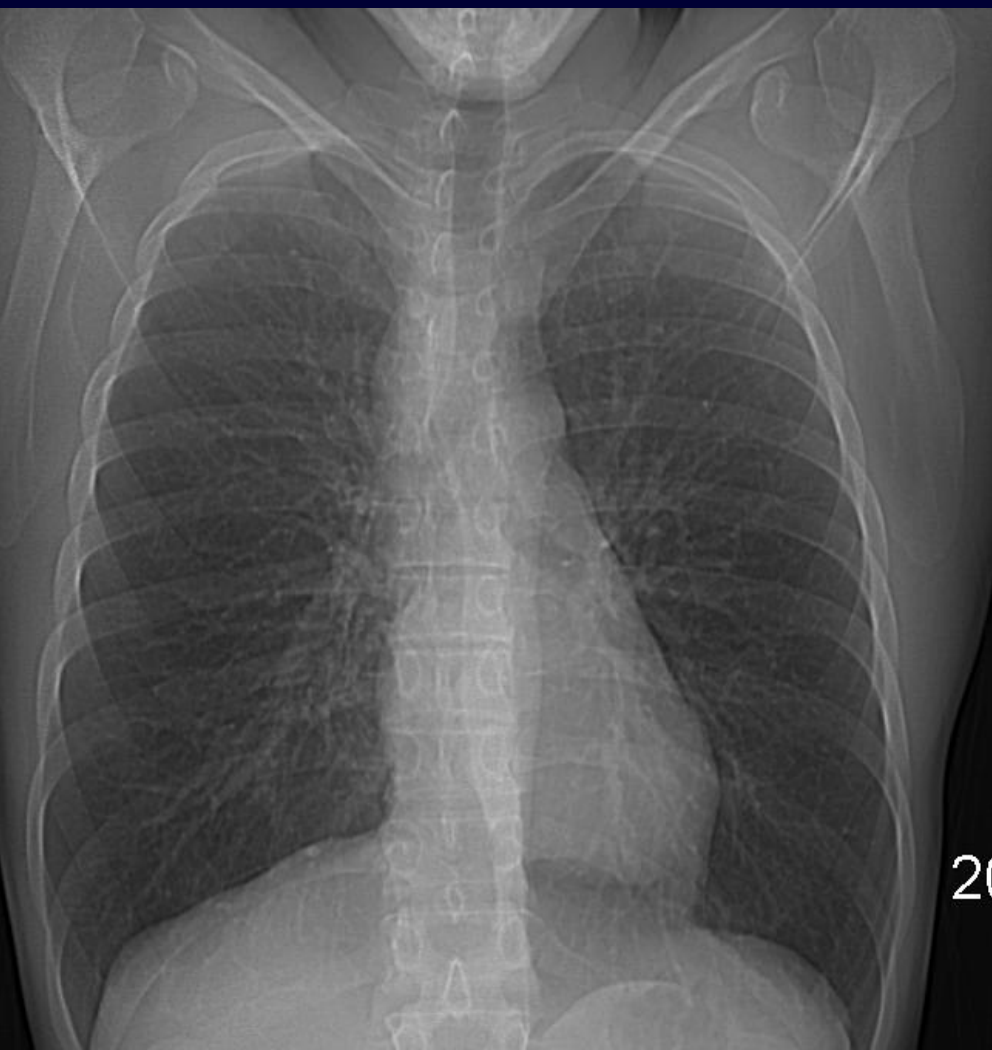

20



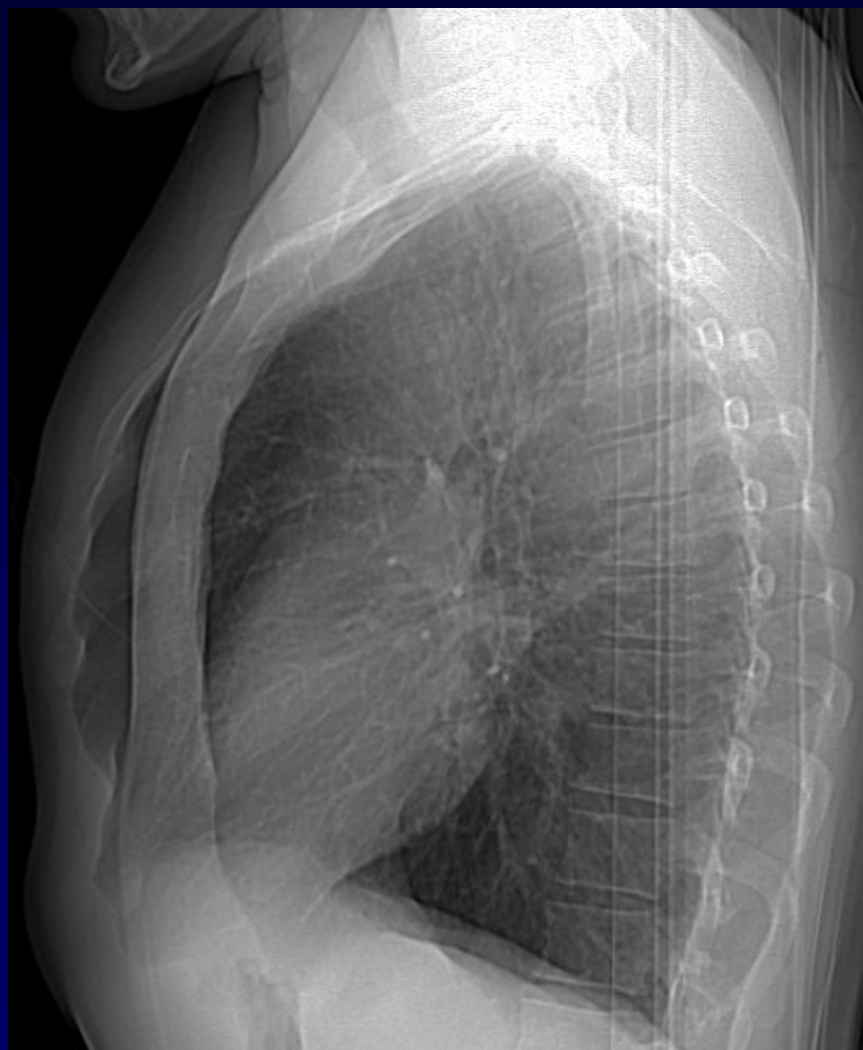

On note un pectus excavatum

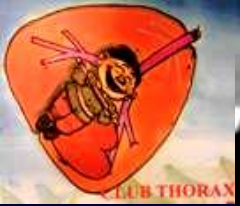

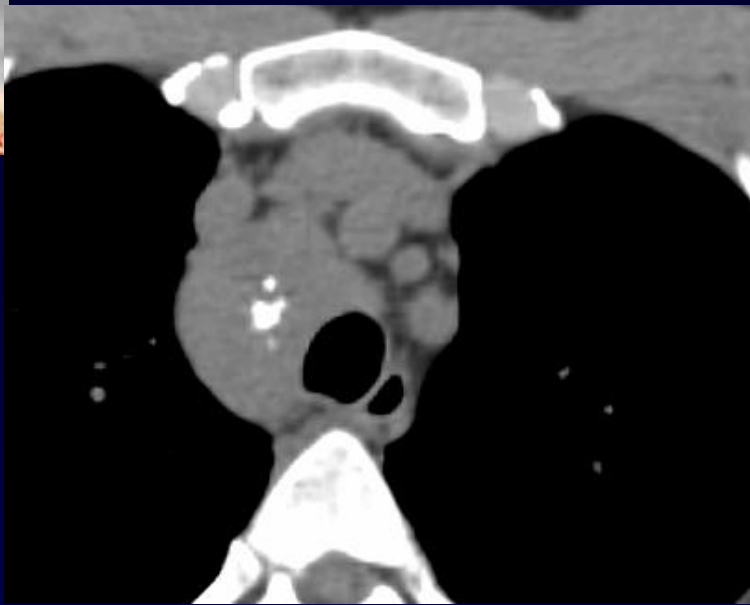

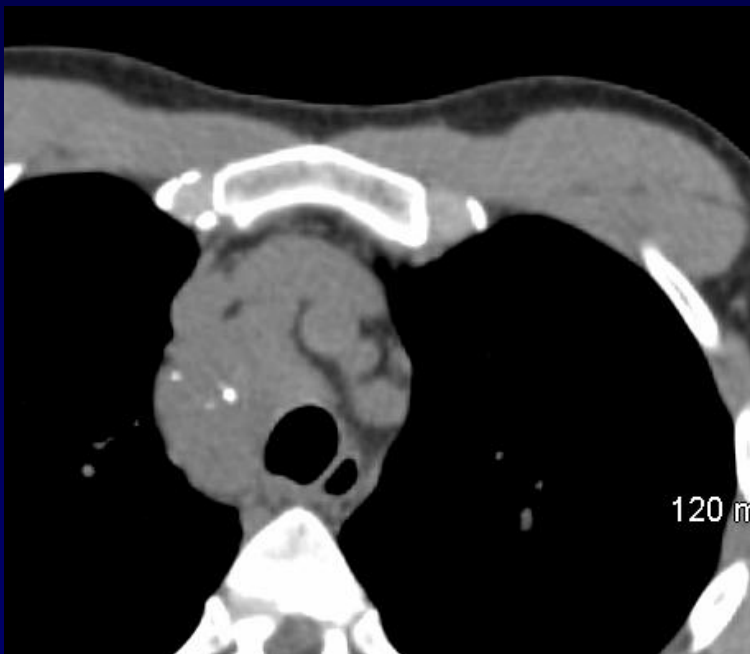

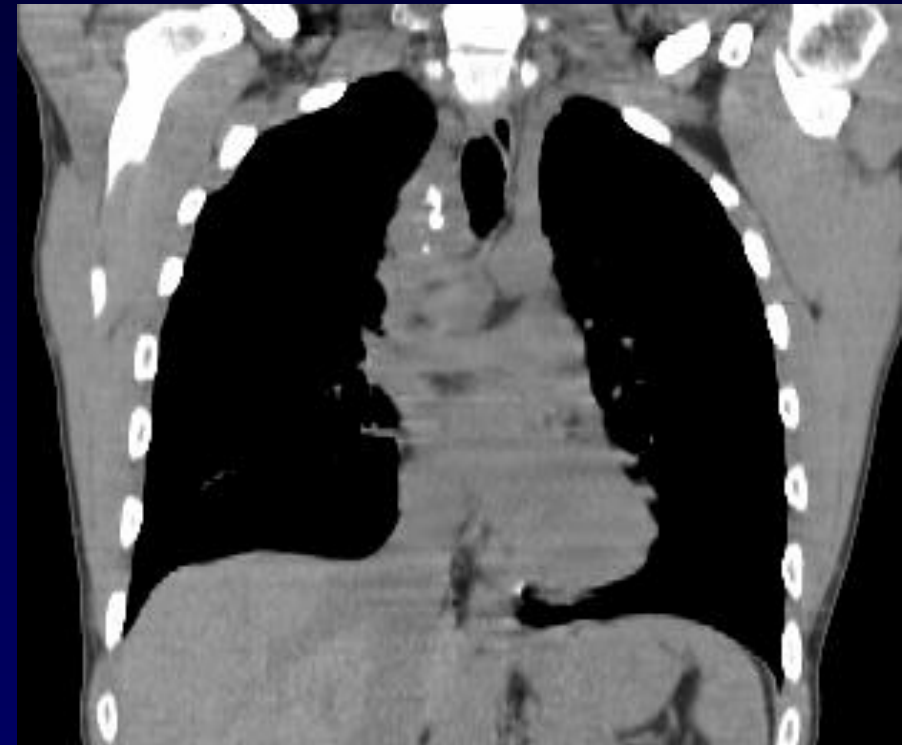

Densité : 40 UH
De **et calcium**
en



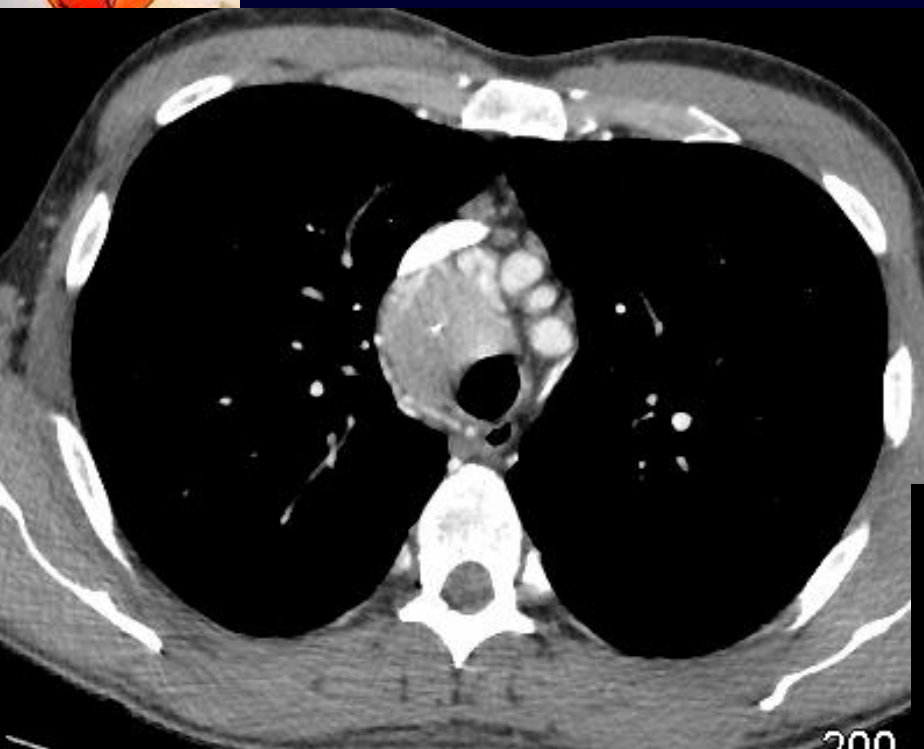

Densité APC : 130 UH





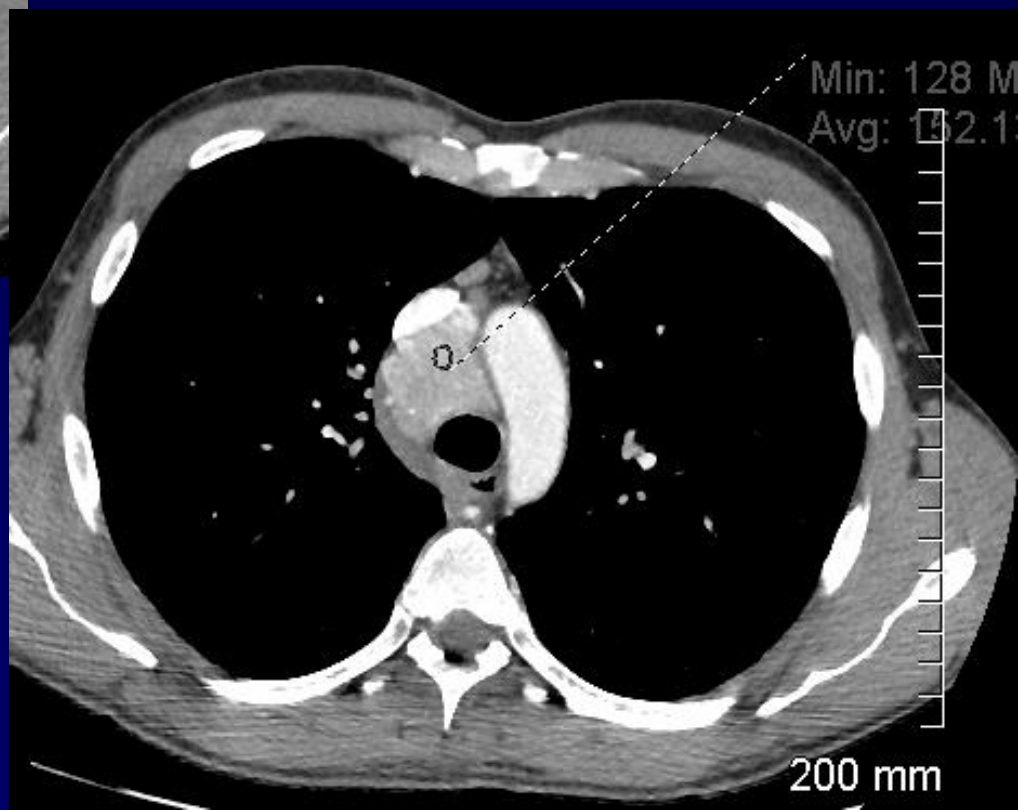

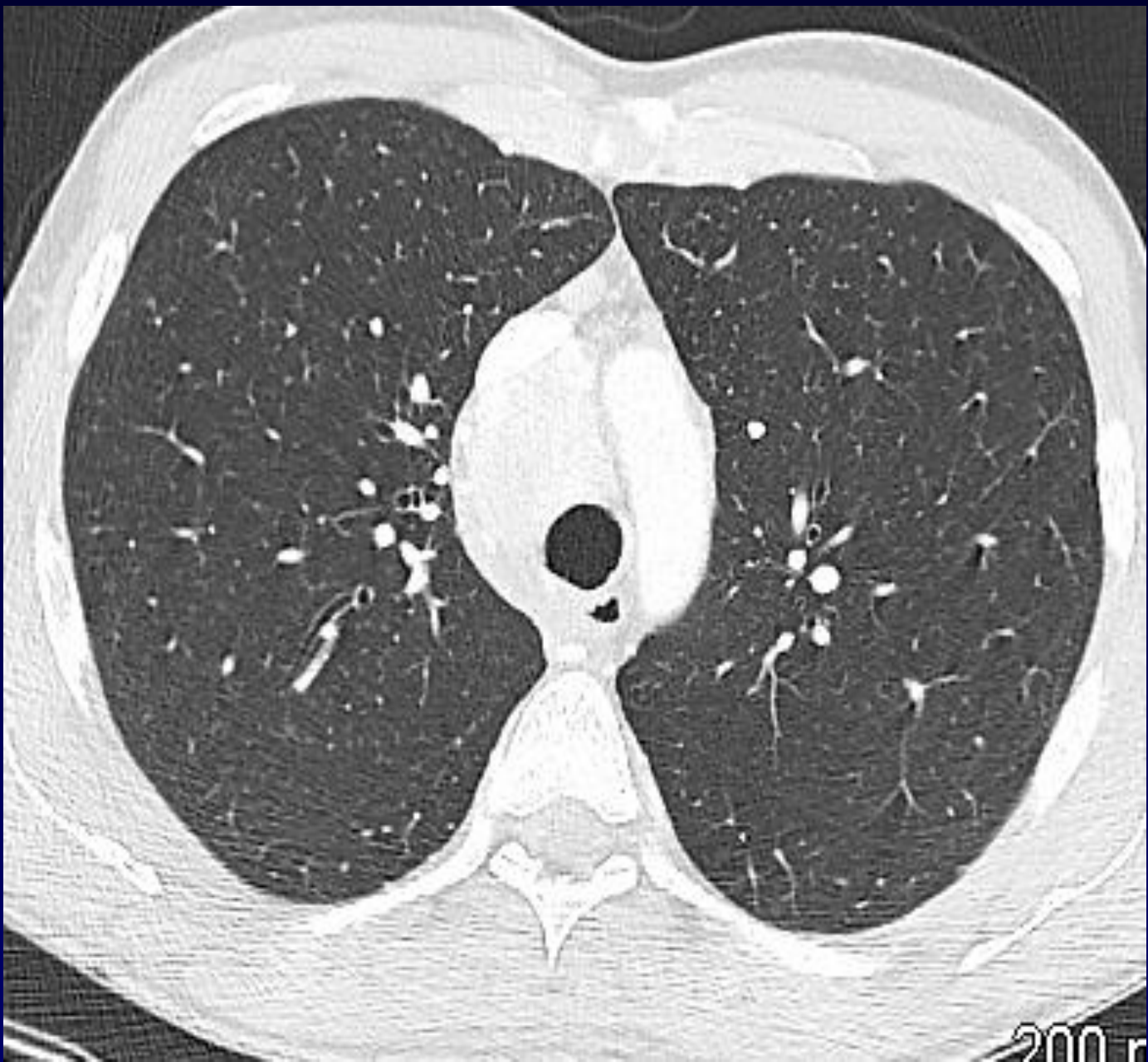

Parenchyme et sous phrénique : RAS



DIAGNOSTIC ?



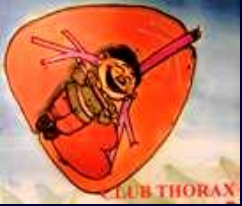

Diagnostic ?

Masse Médiastinale hyper vasculaire

et calcifiée , isolée ...

Goitre ectopique : ---

Maladie de Castelman :+++

Lymphome

Autre ?



Diagnostic :

**Tentative biopsie voie endo trachéale :
non conclusive**

Chirurgie (assez facile)





Pos-op





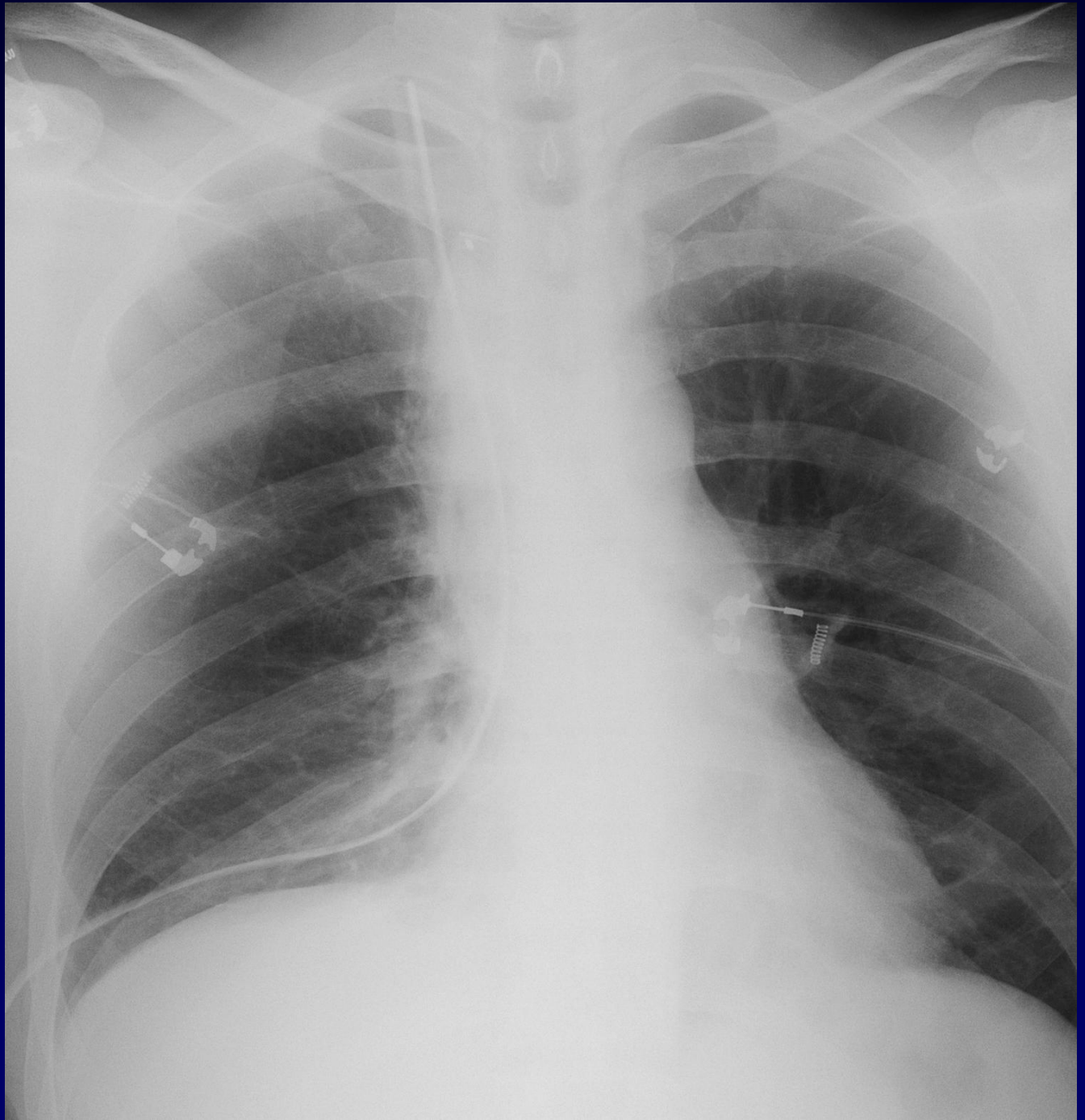

DIAGNOSTIC:

Maladie de CASTELMAN