J-GIRON – P -FAJADET

H, 25 ans

Trauma AVP : TDM Corps entier











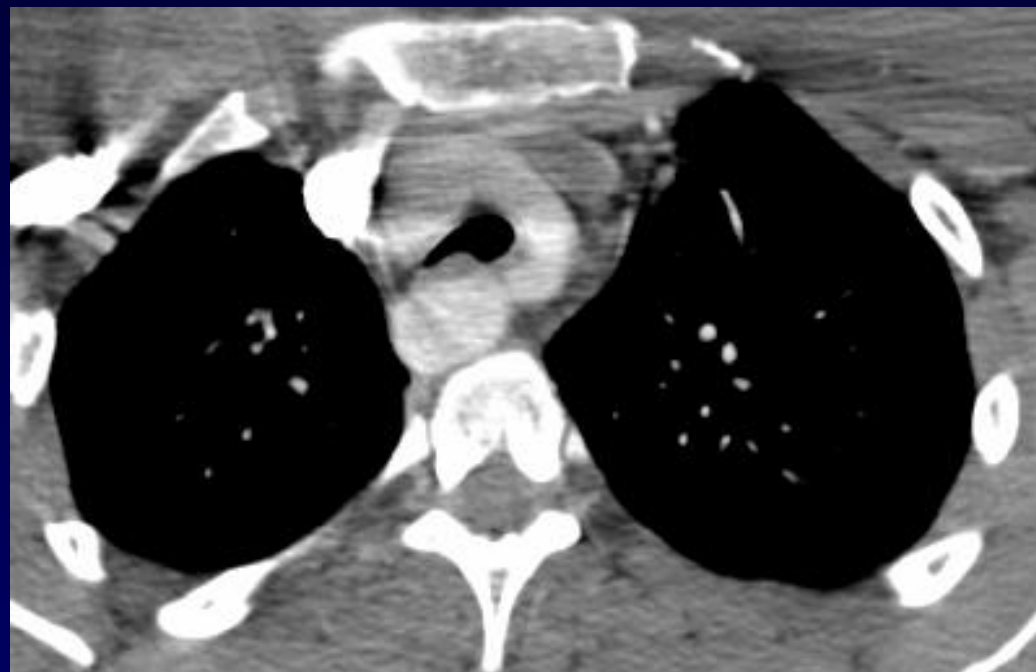

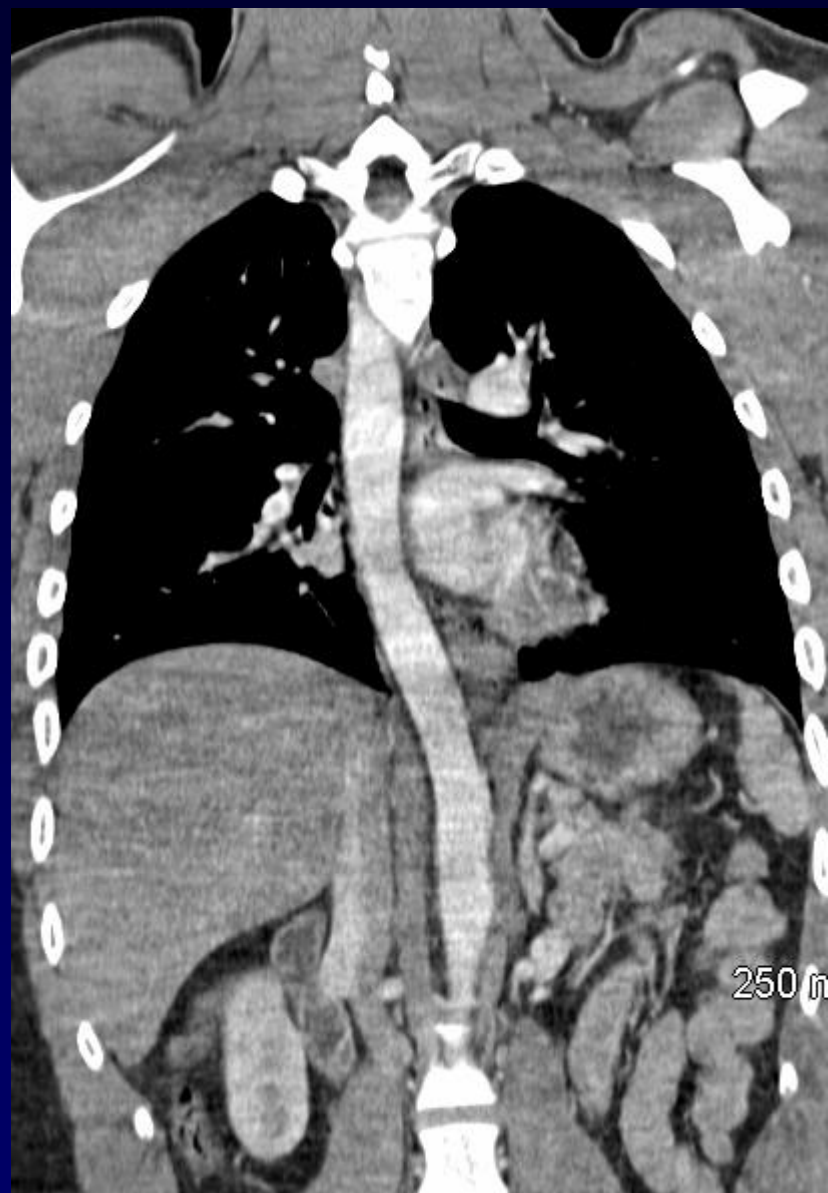

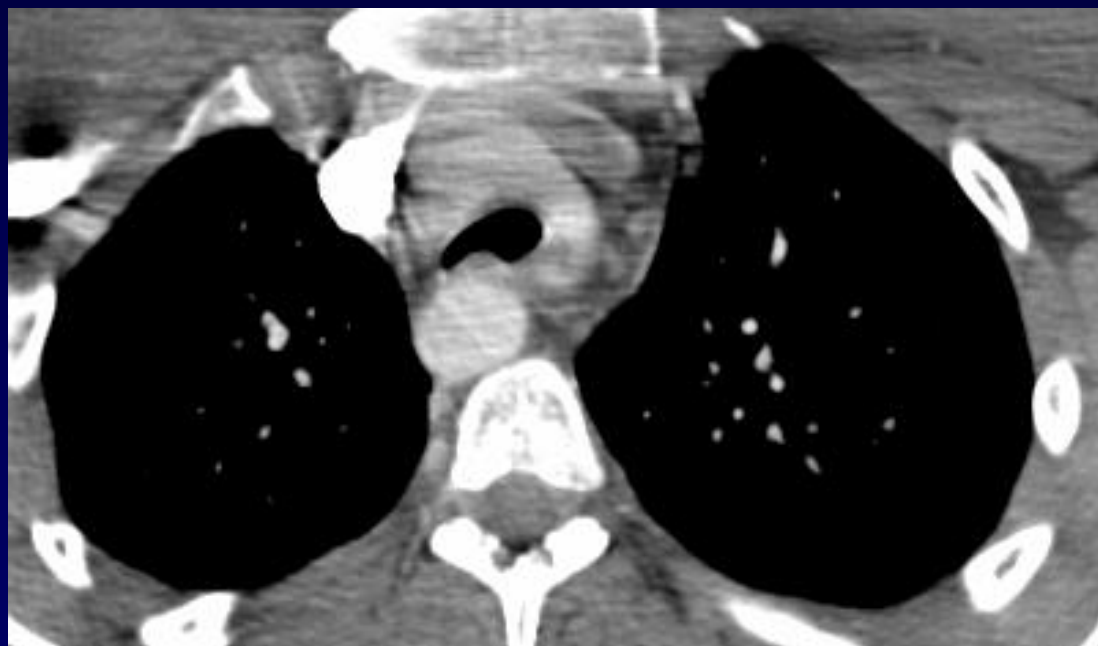

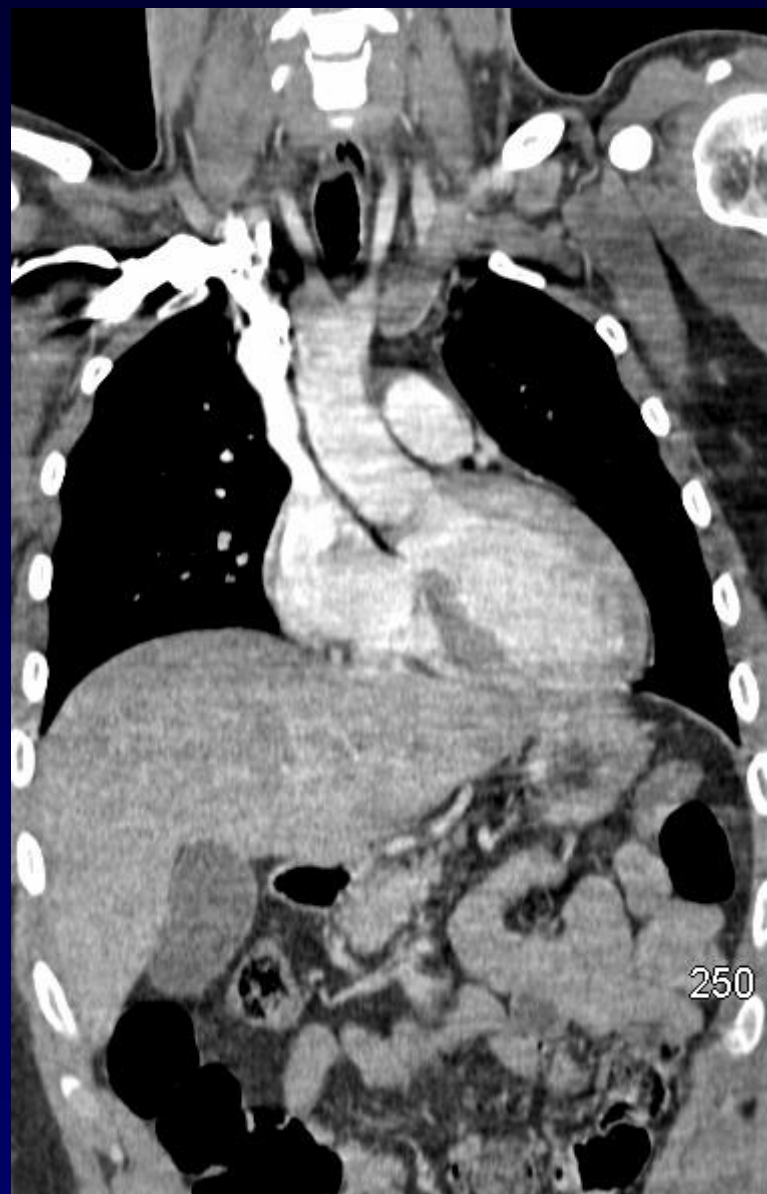

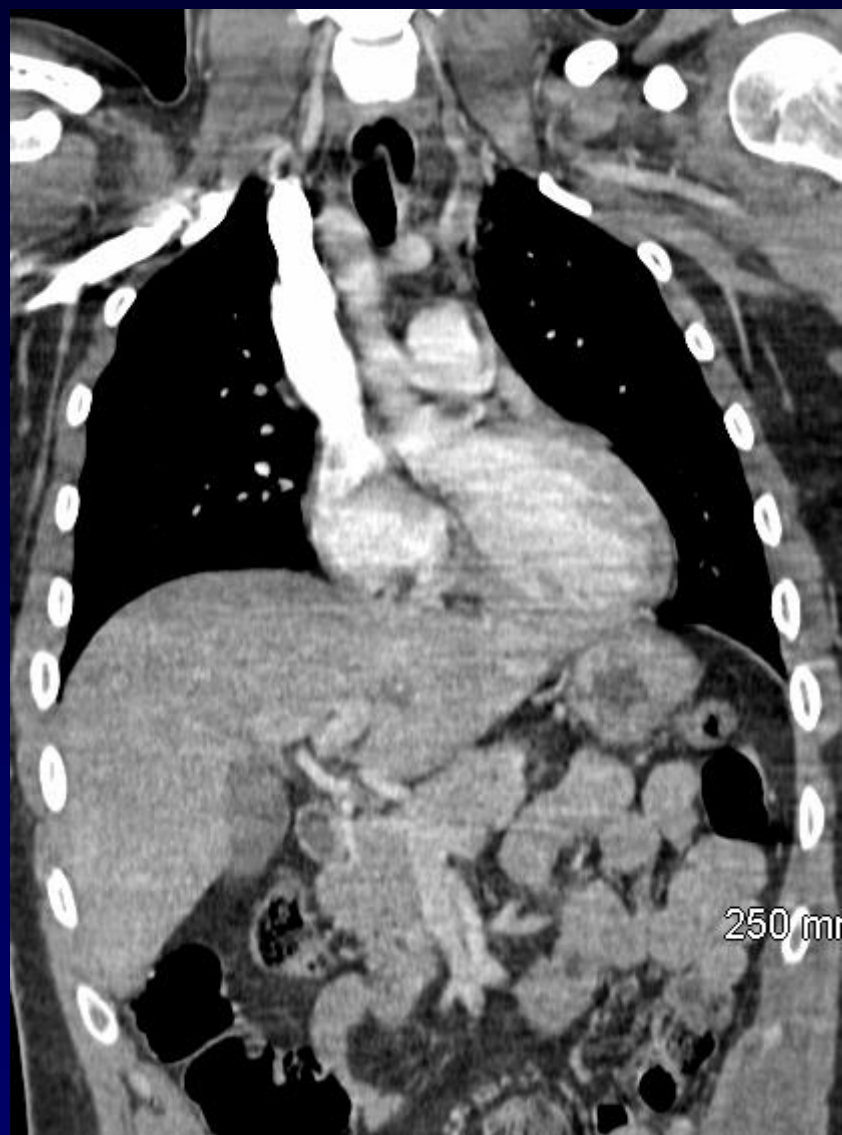

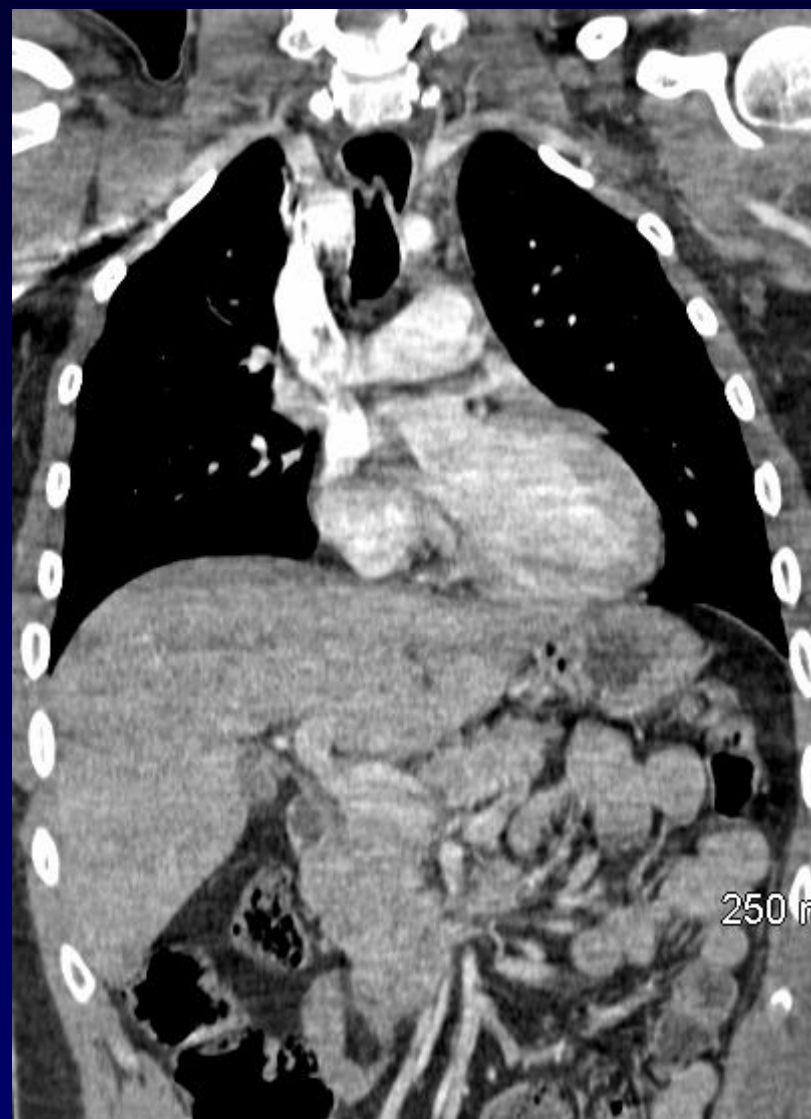

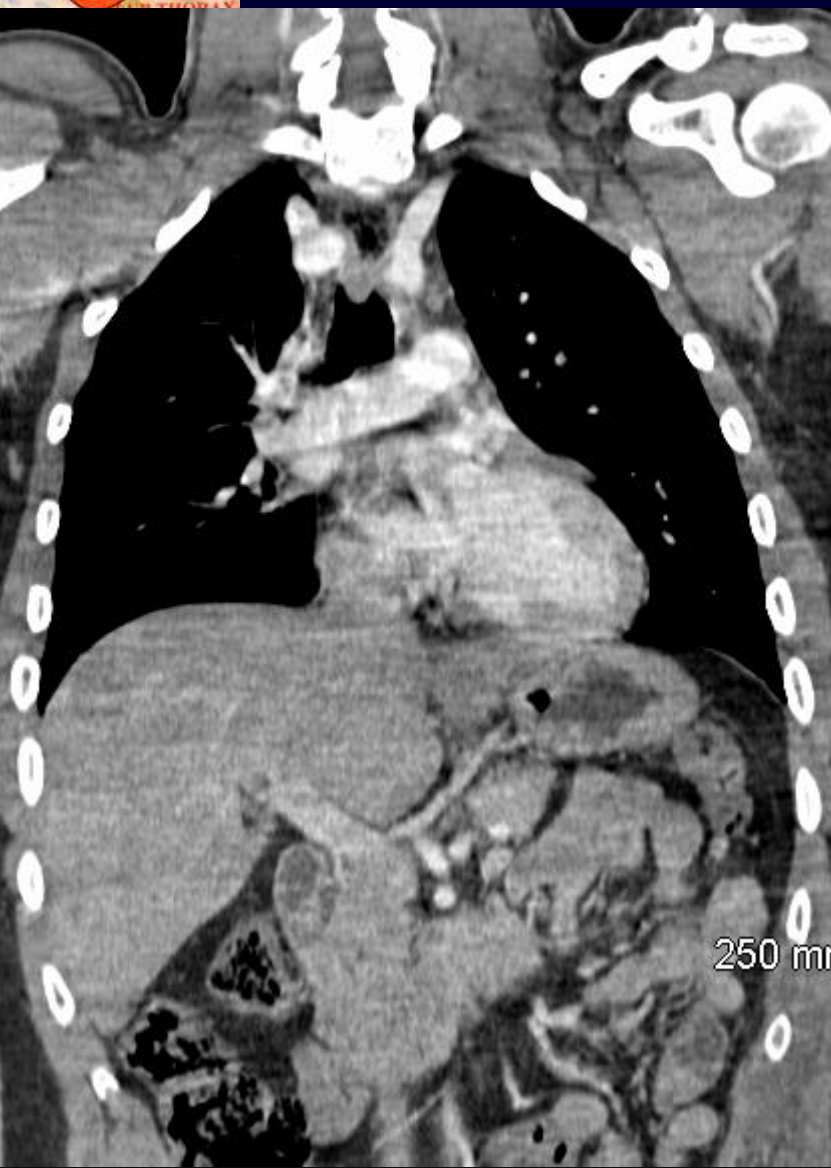

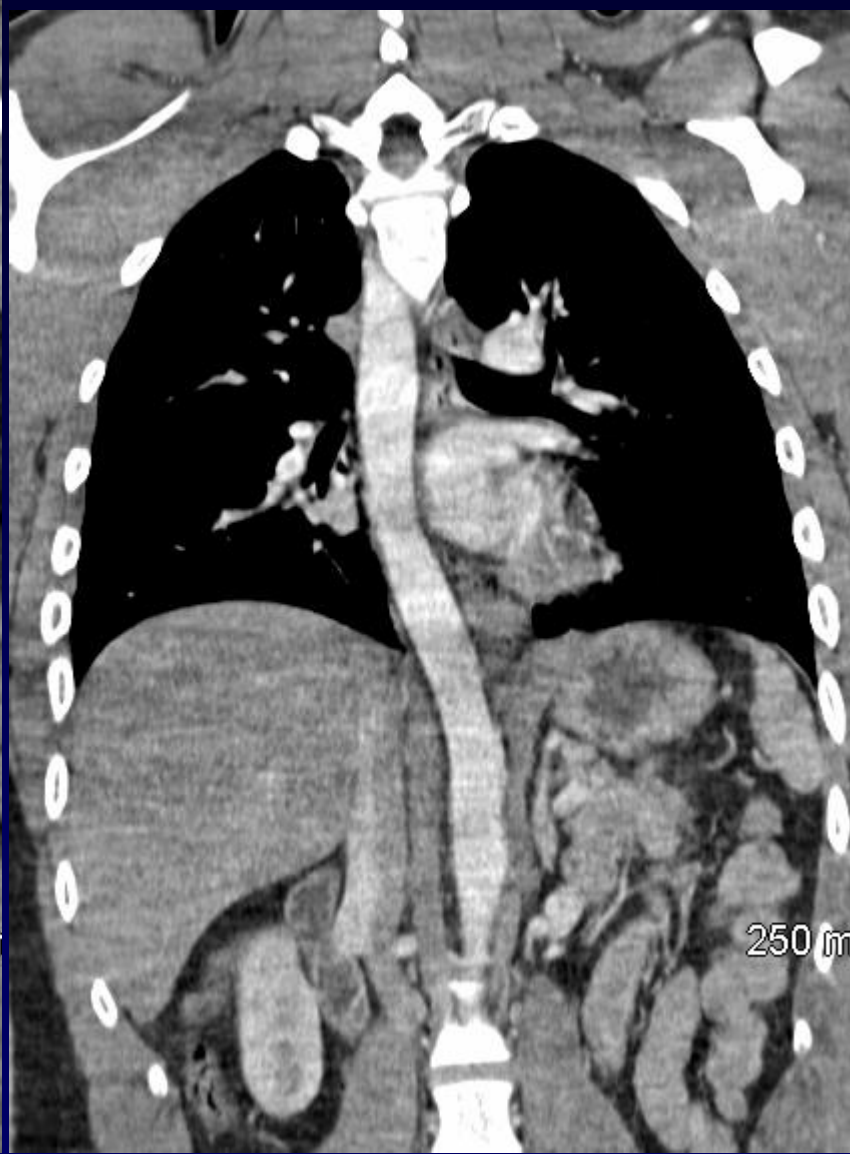

Diagnostic : Variante anatomique

Aorte à D ...

Double Arc Circulant

