J . GIRON – P . FAJADET

H, 55 ans

« crache sa tumeur !

Et la porte à l'Ana Path !!!

RT : ?

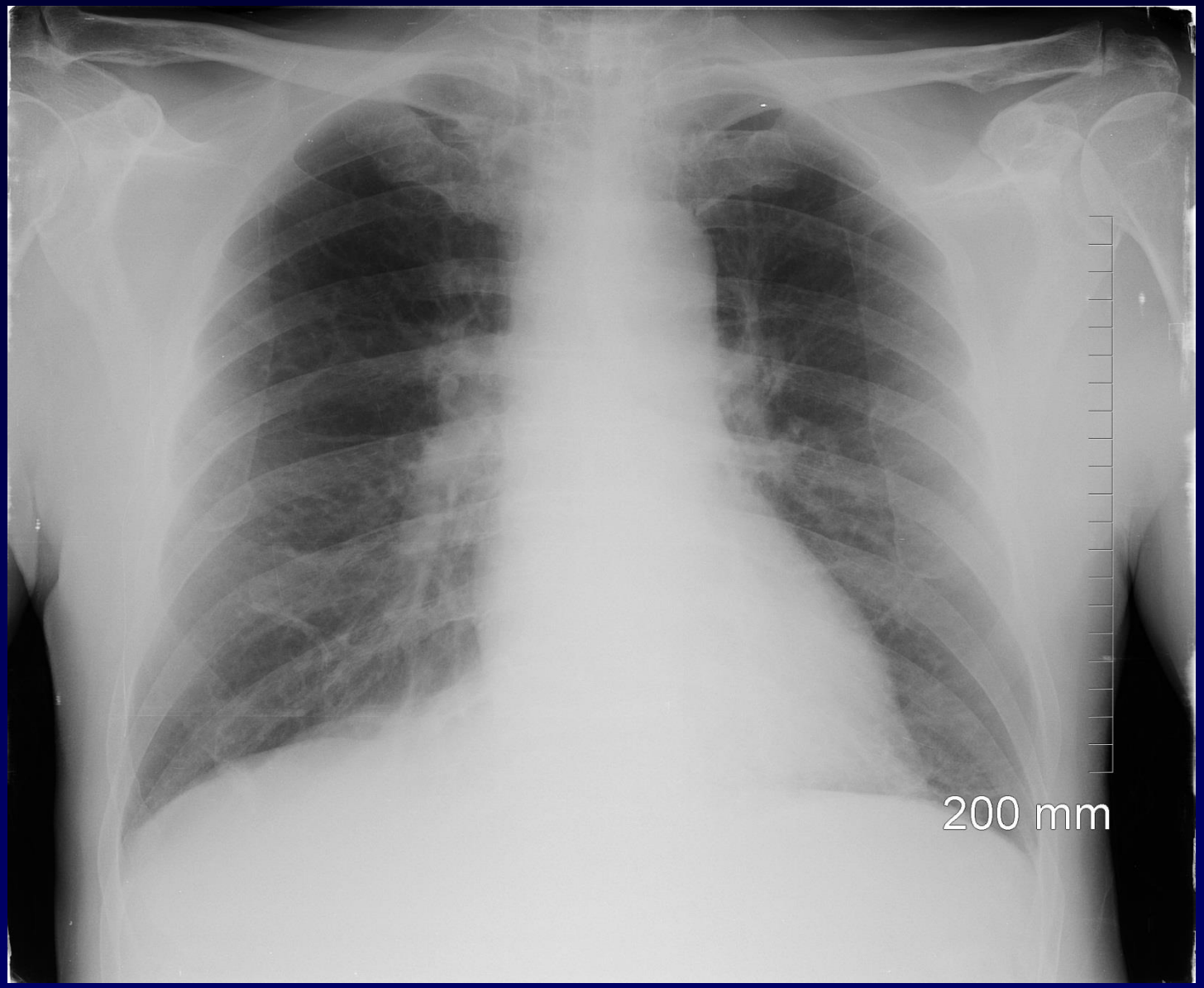
200 mm

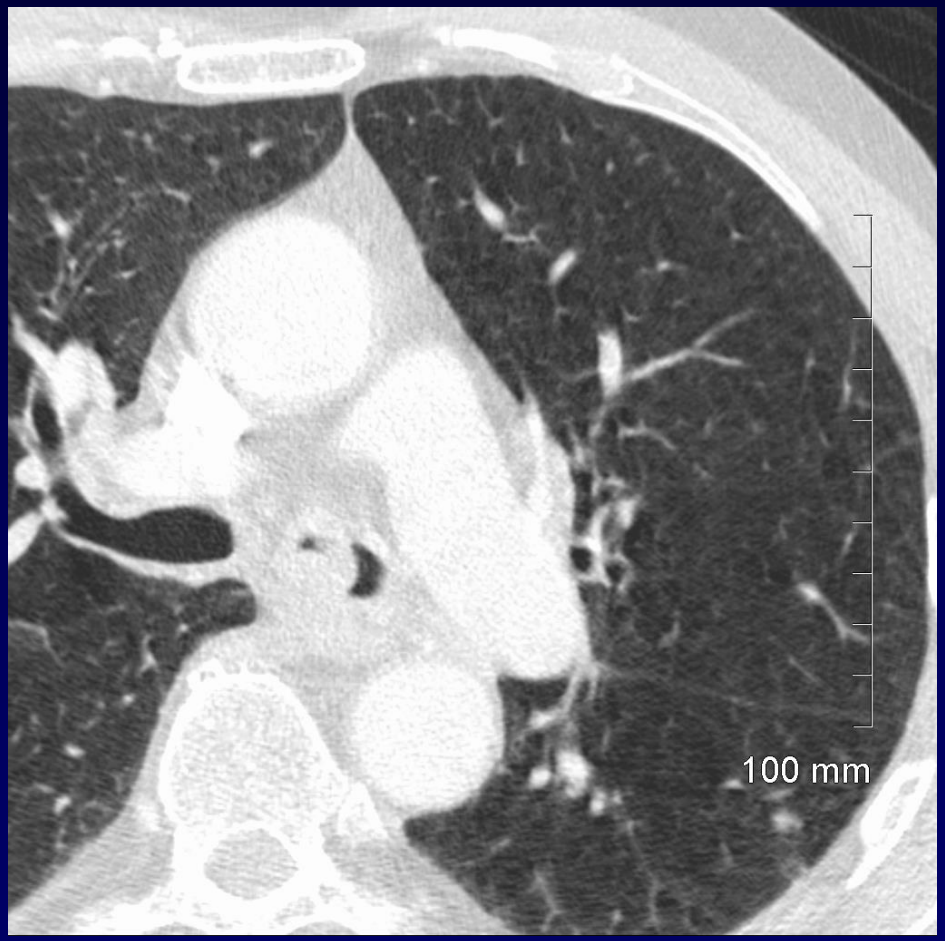
100 mm

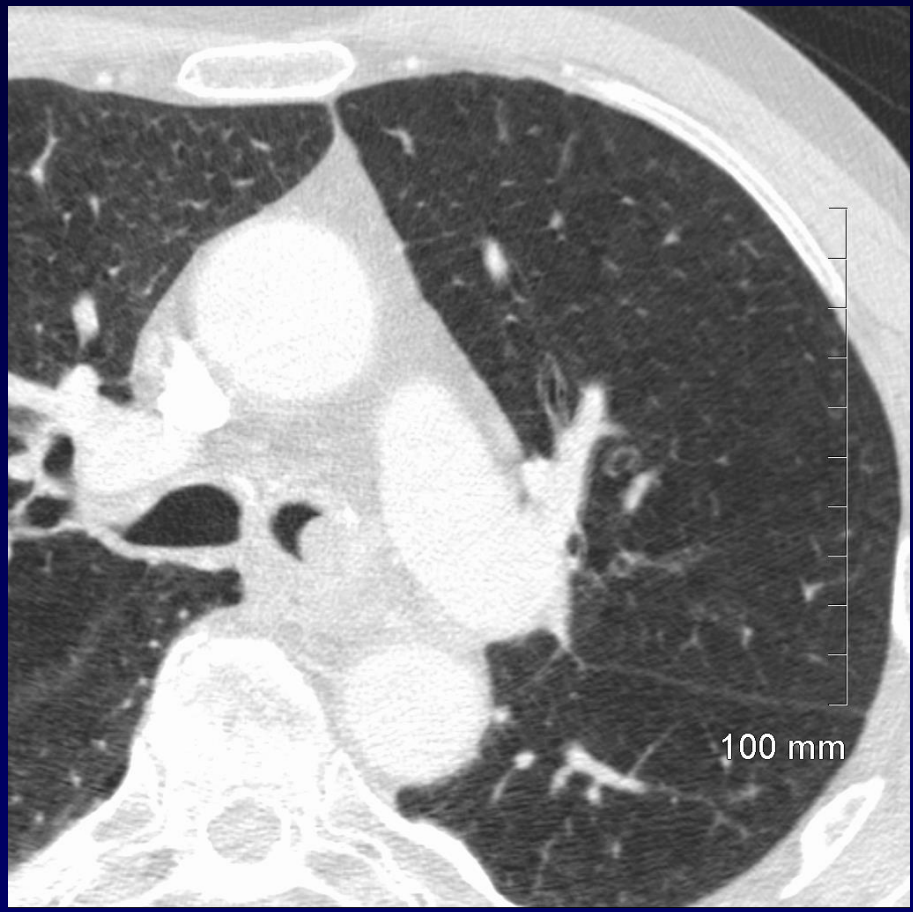
100 mm

CLUB THORAX

100 mm

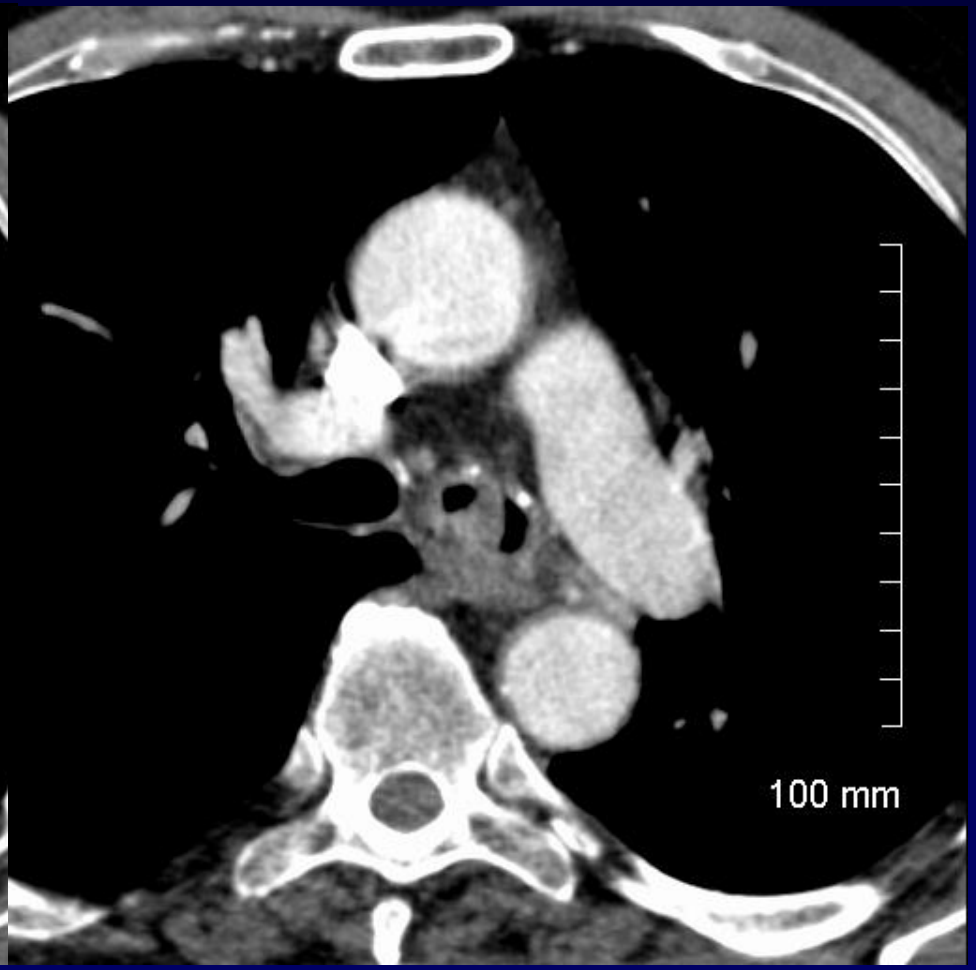
100 mm

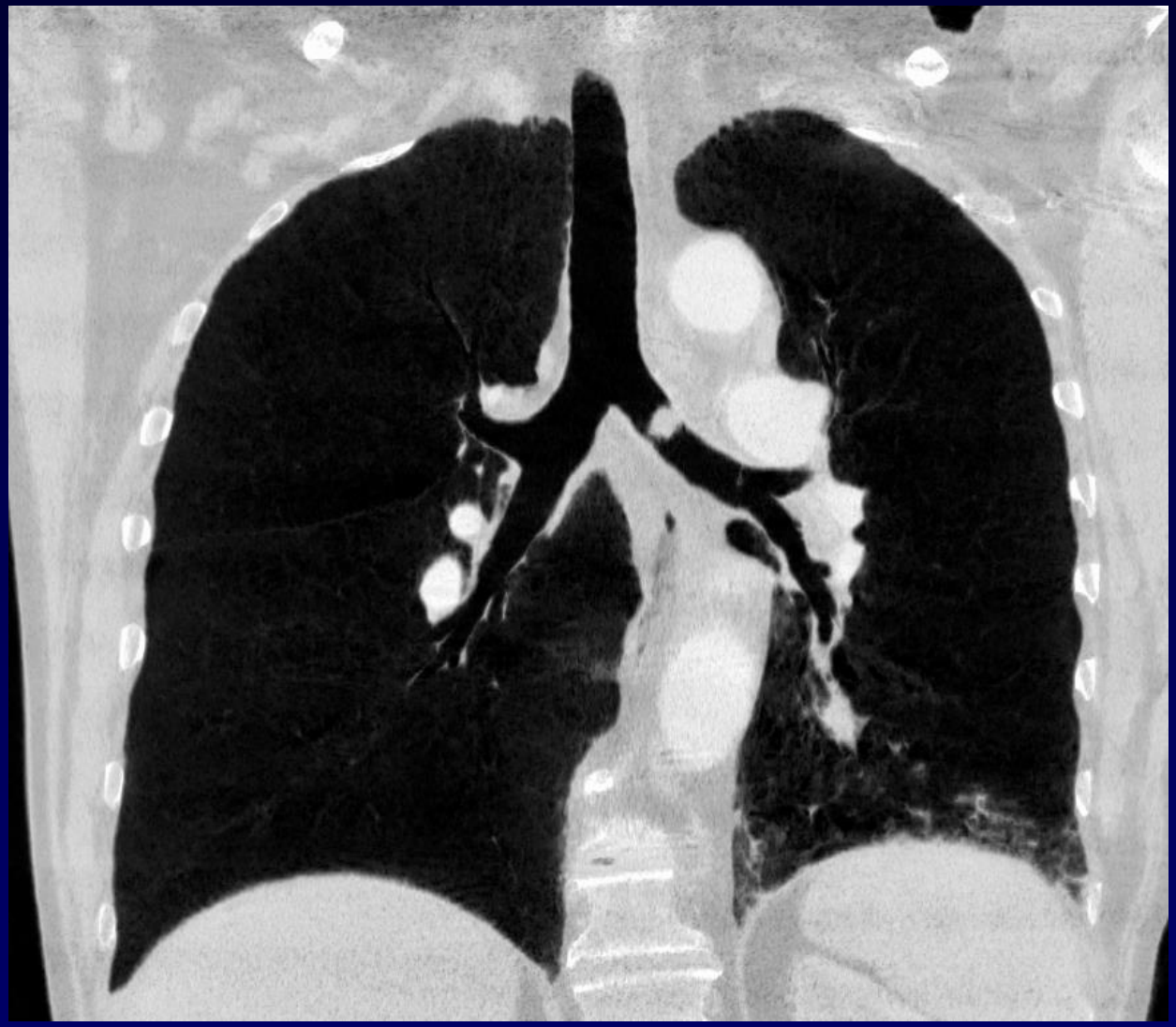

Diagnostic ?

Diagnostic

ANA PATH de cette tumeur endo bronchique s'avère etre :

CARCINOME SARCOMATOIDE !

DISCUSSION RCP:

Résection de carène difficile
……..car 1cm et base large

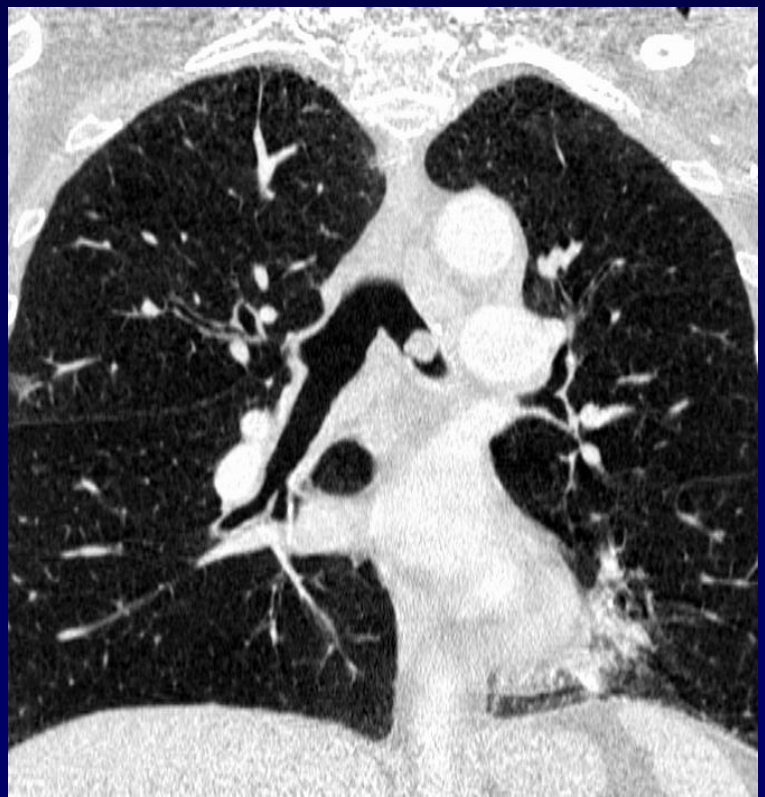

DISCUSSION RCP :

Mauvais Pc de ce type de tumeur

Et bilan extension Mauvais
et
meme interdictif

100 mm

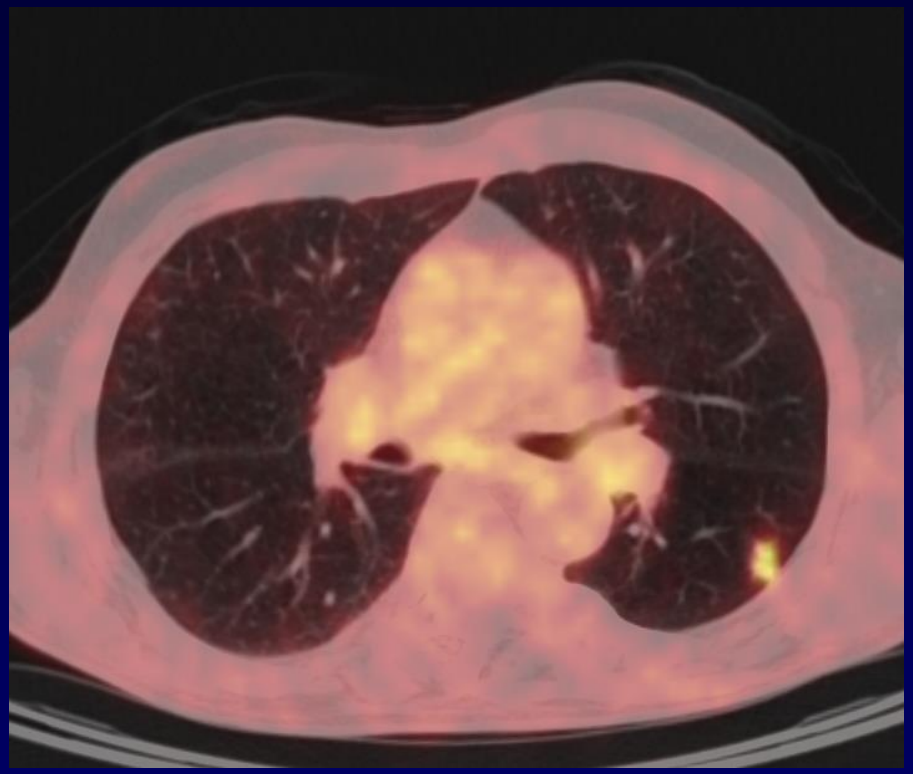

DISCUSSION RCP :

Endo cryo thérapie « locale » »
et Radio chimio concomittente