



F, 70 ans

Cl: Altération EG, Apyrétique

Pas de symptomatologie pulmonaire

Pas de signe infectieux net













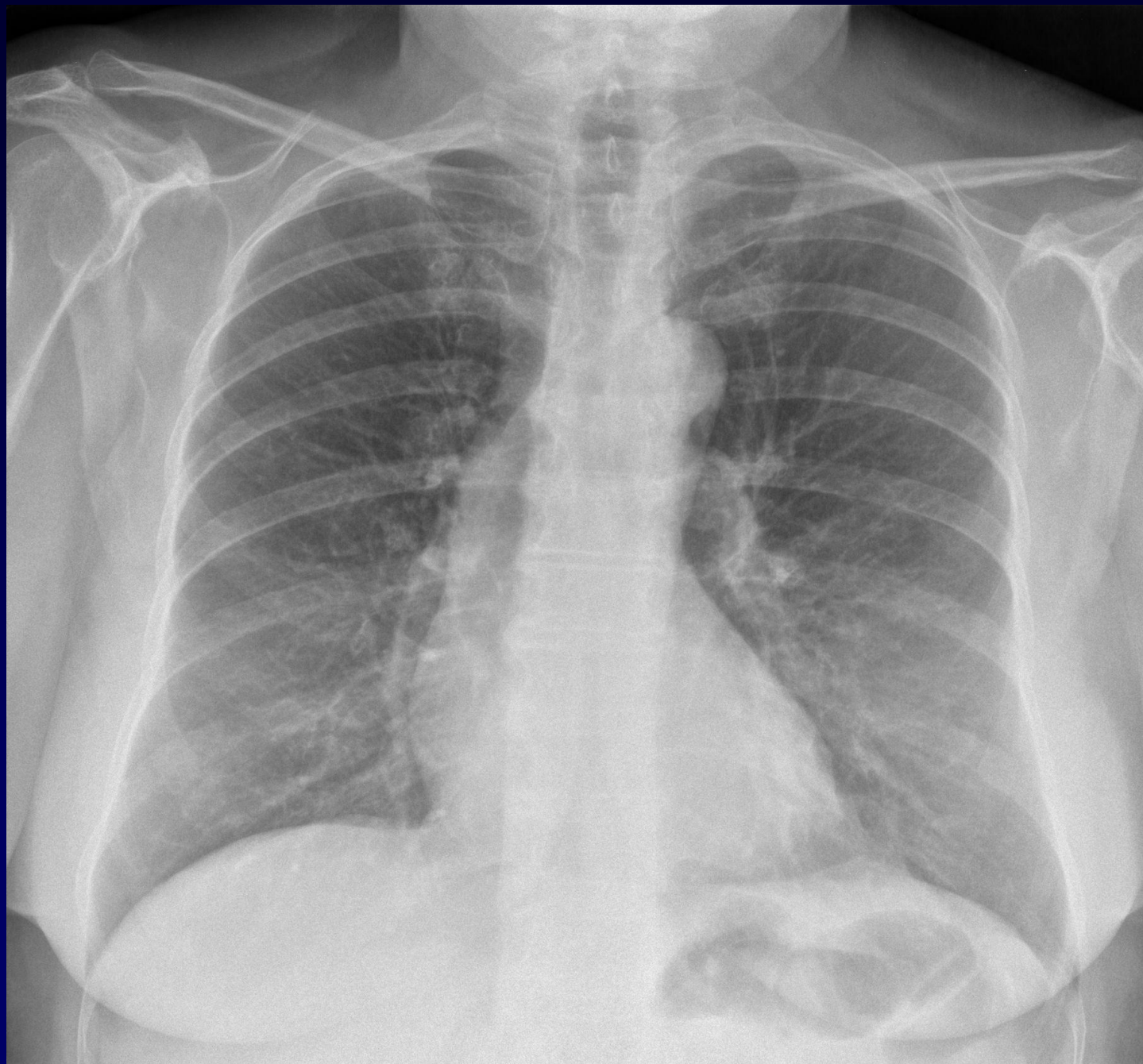

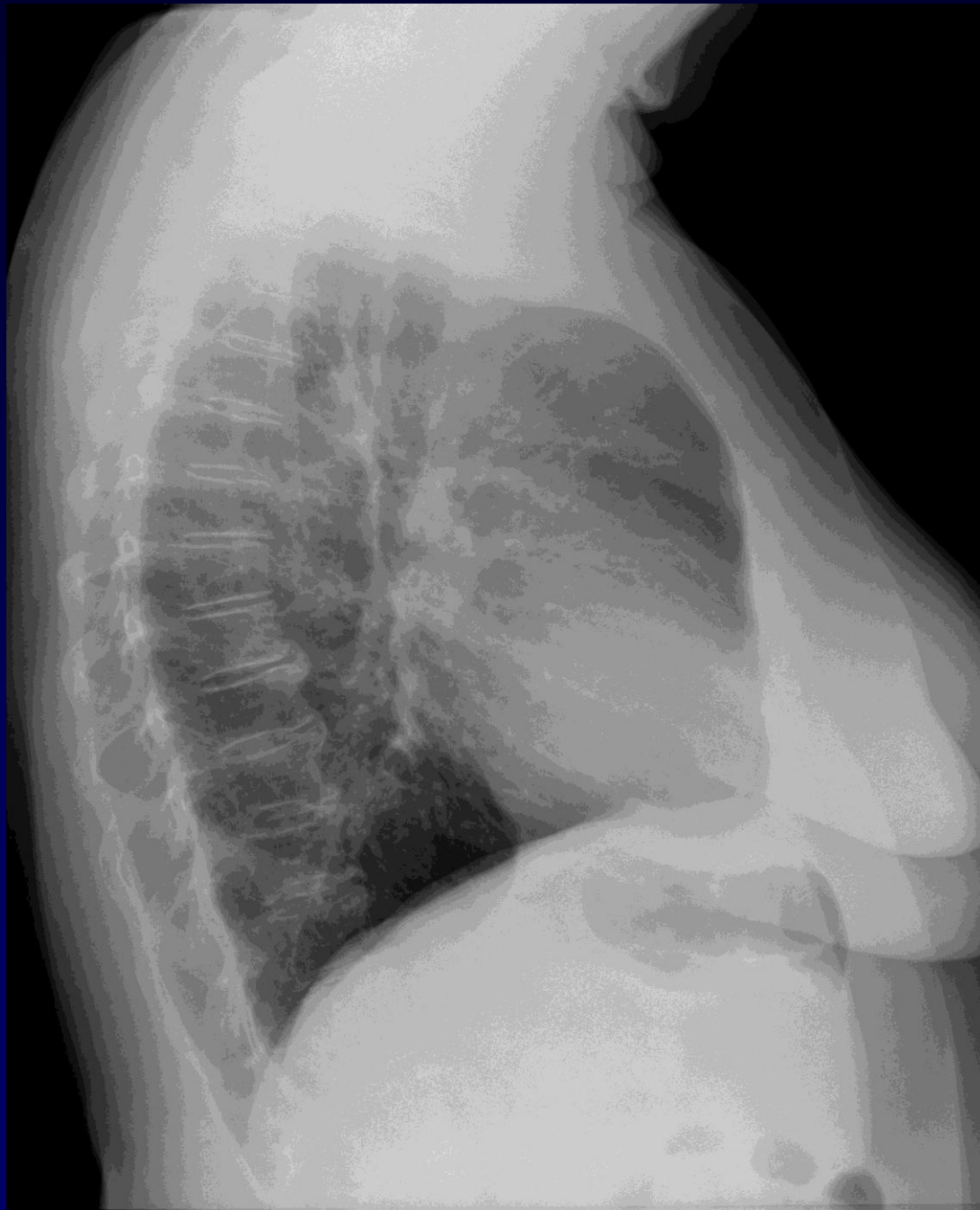

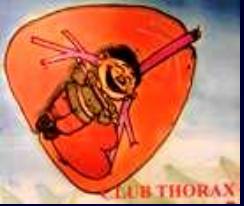

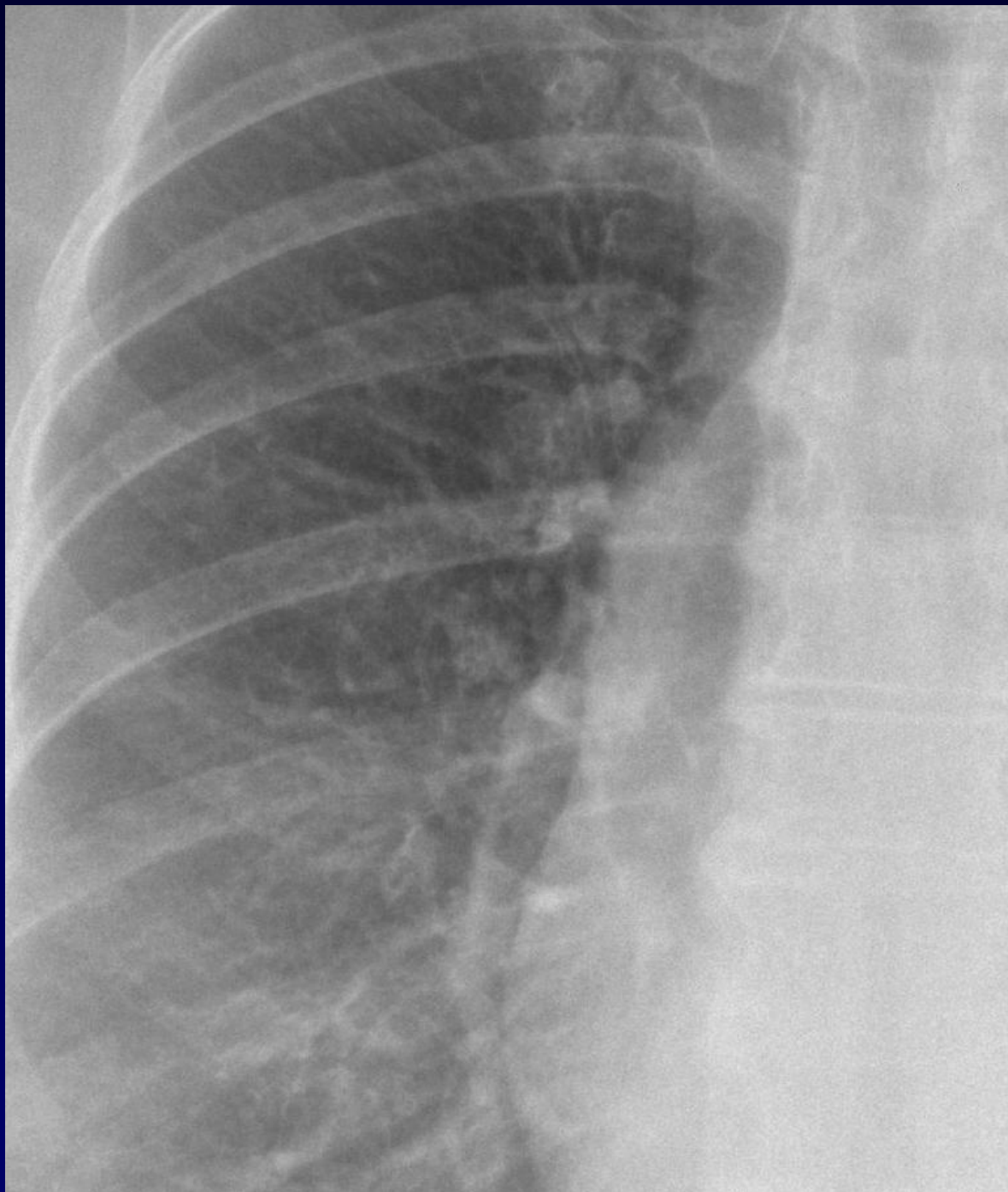

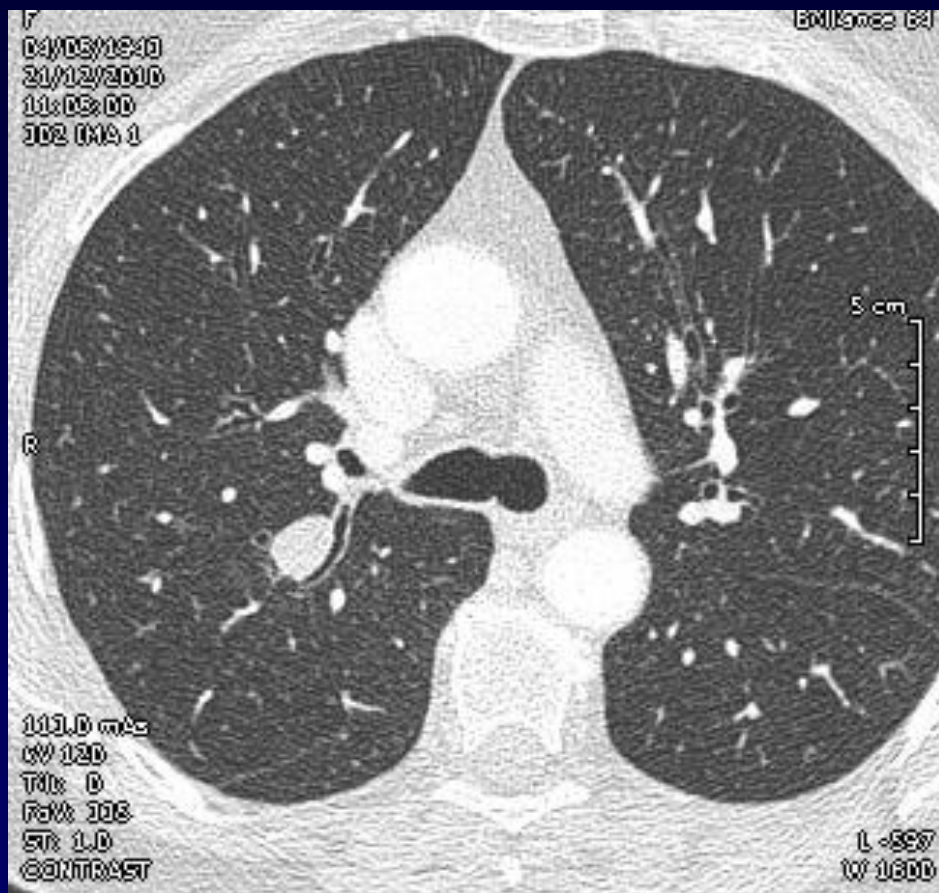

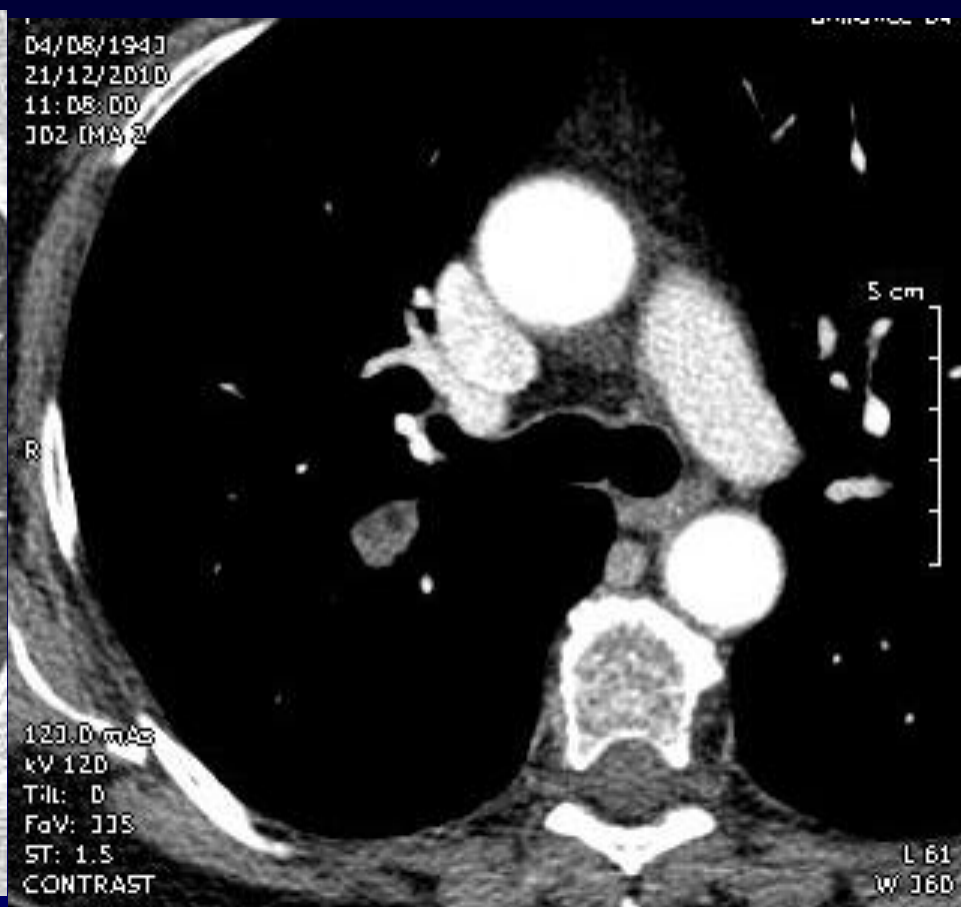

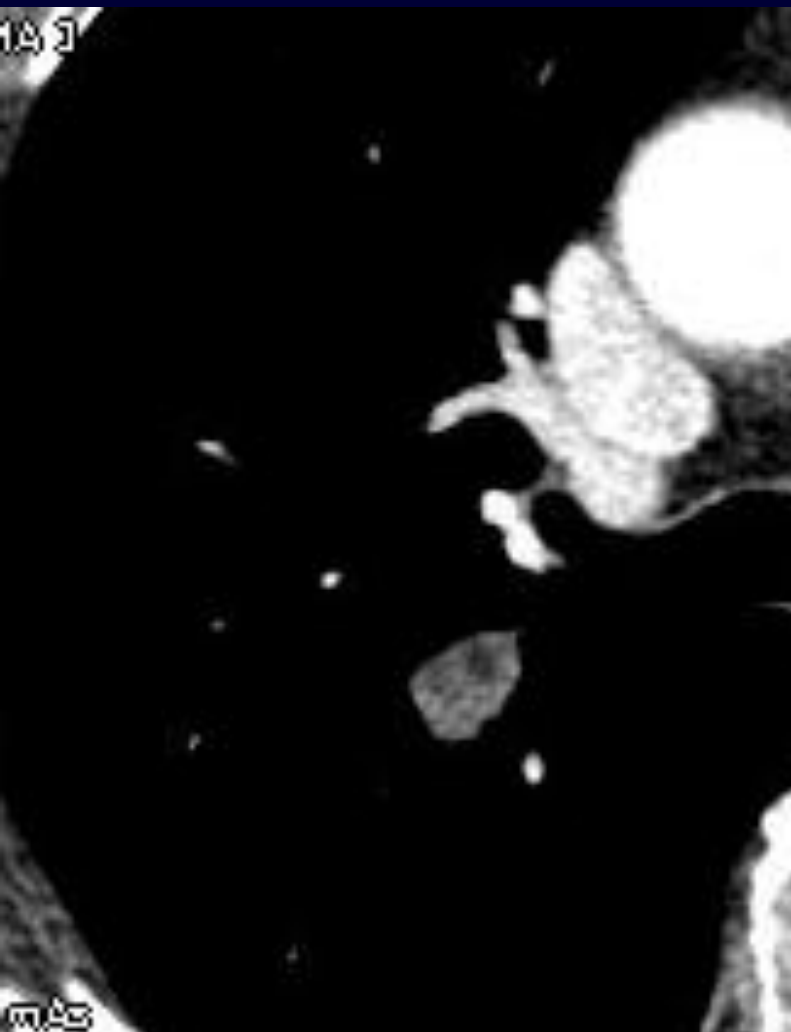

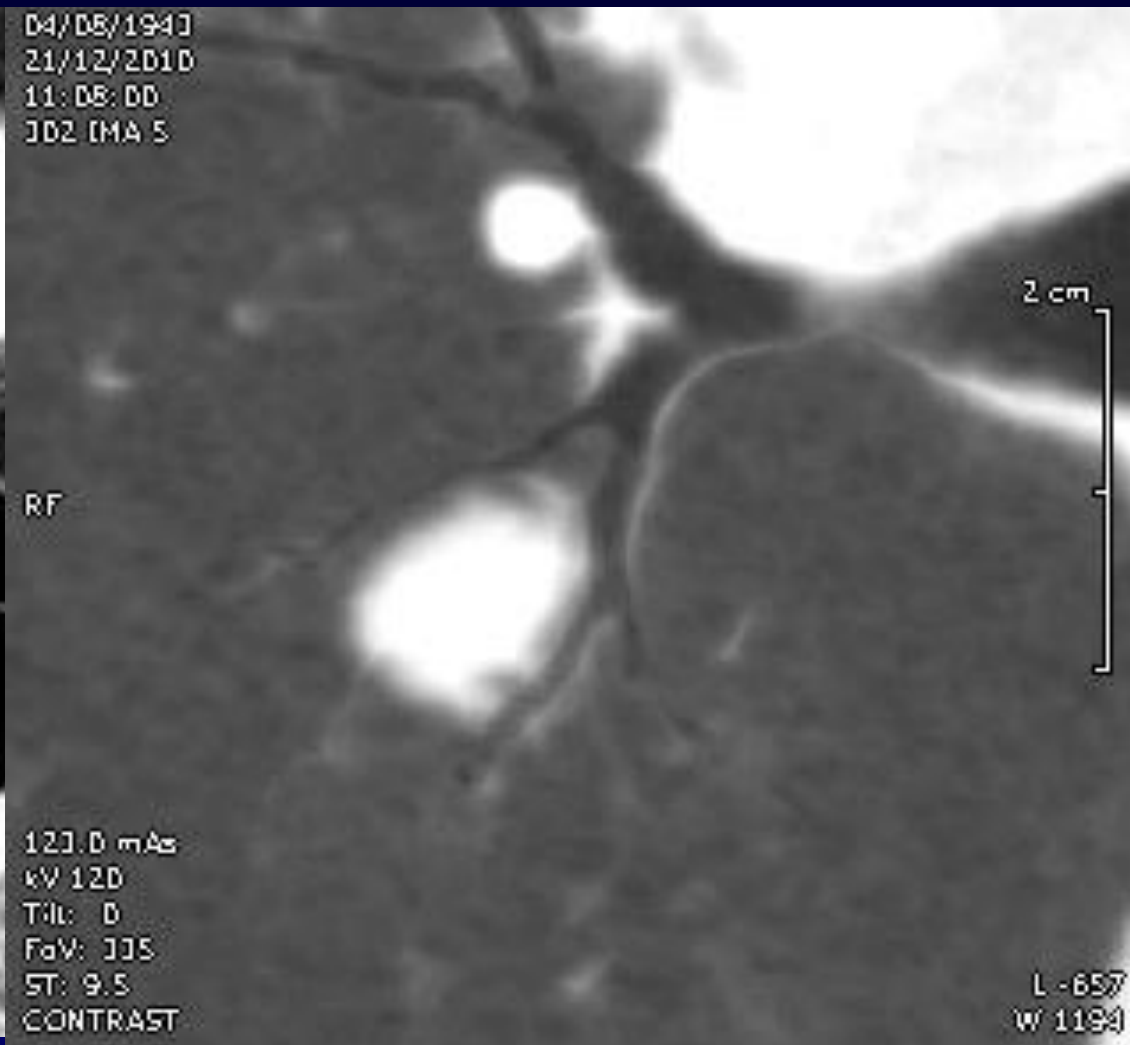

Diagnostic ?



Diagnostic

Hamartome pulmonaire



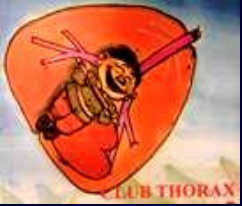

Evolution-Discussion-Point fort

Nodules à contenu graisseux:

- Hamartochondrome (dans 50% des cas)
 - Lipome pulmonaire
 - Pneumopathie lipidique
 - Tératome
 - Tuberculome
- Métastases de liposarcome