J-GIRON – P-FAJADET

Homme de 55 ans

DECOUVERTE FORTUITE / RT











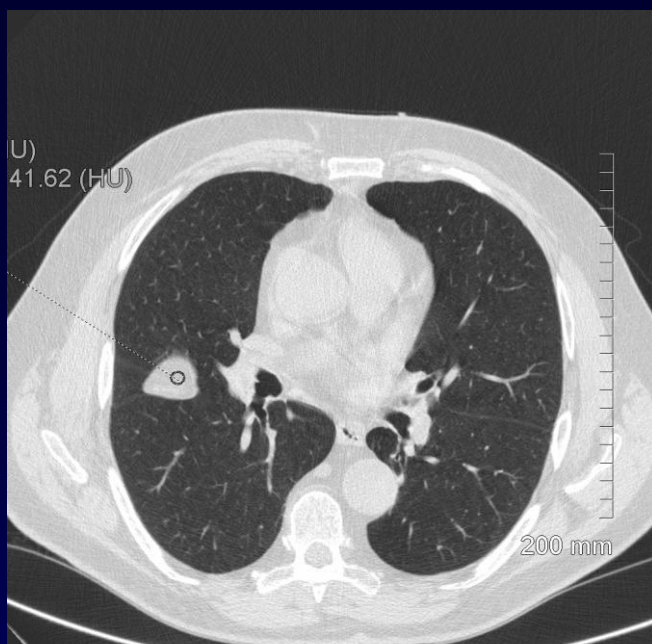

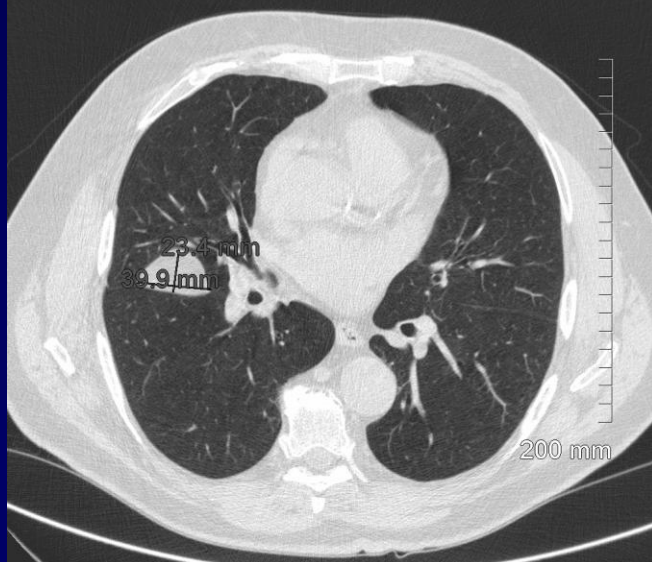

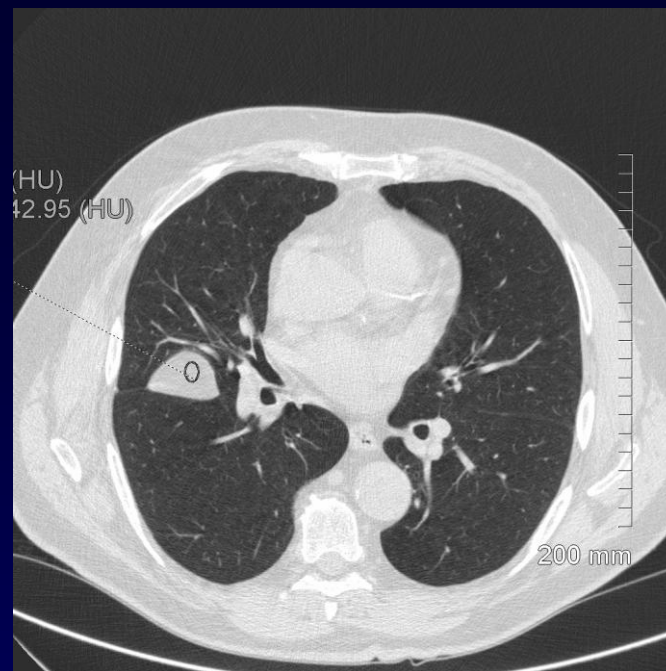

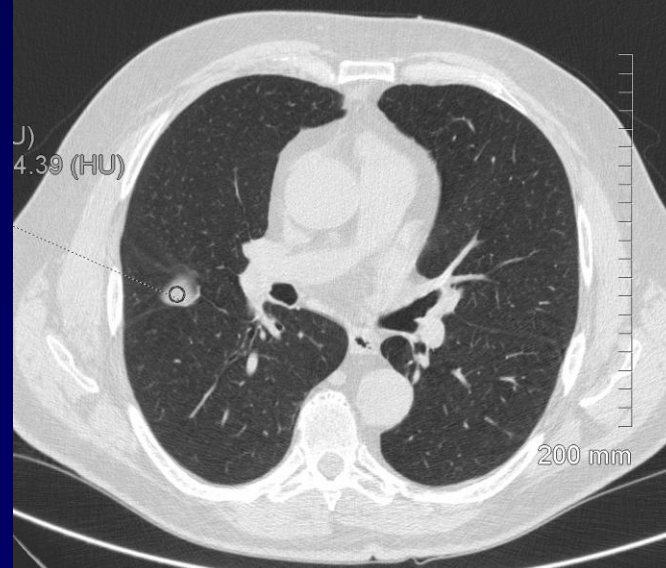

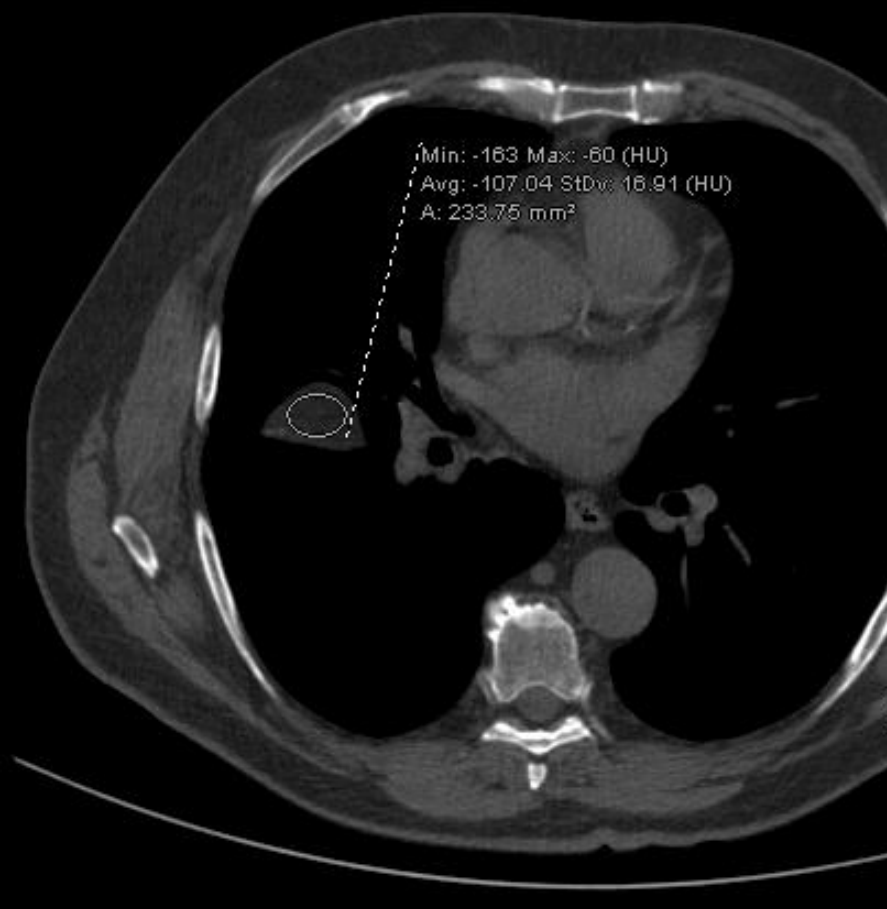

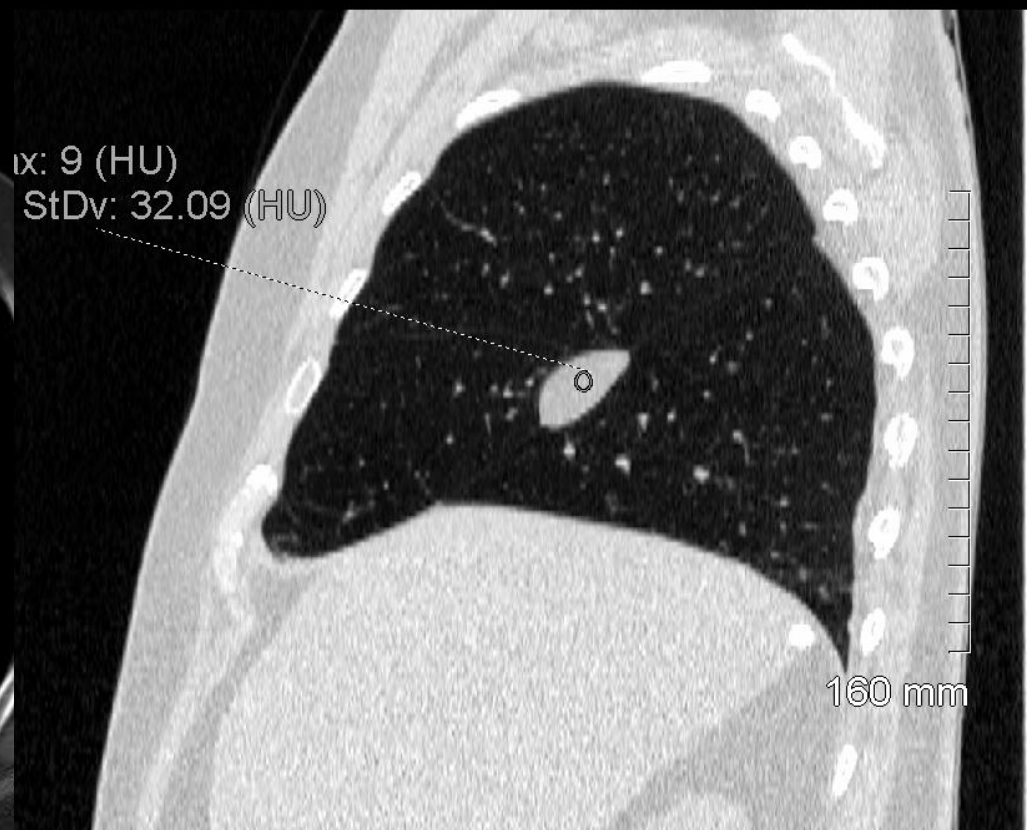

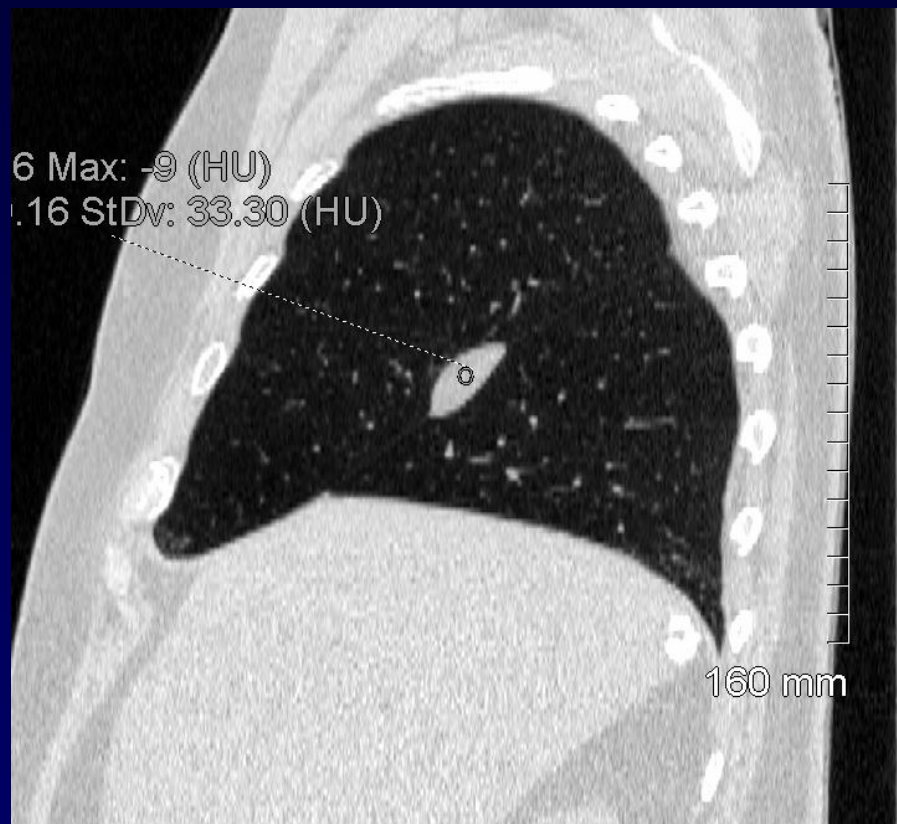

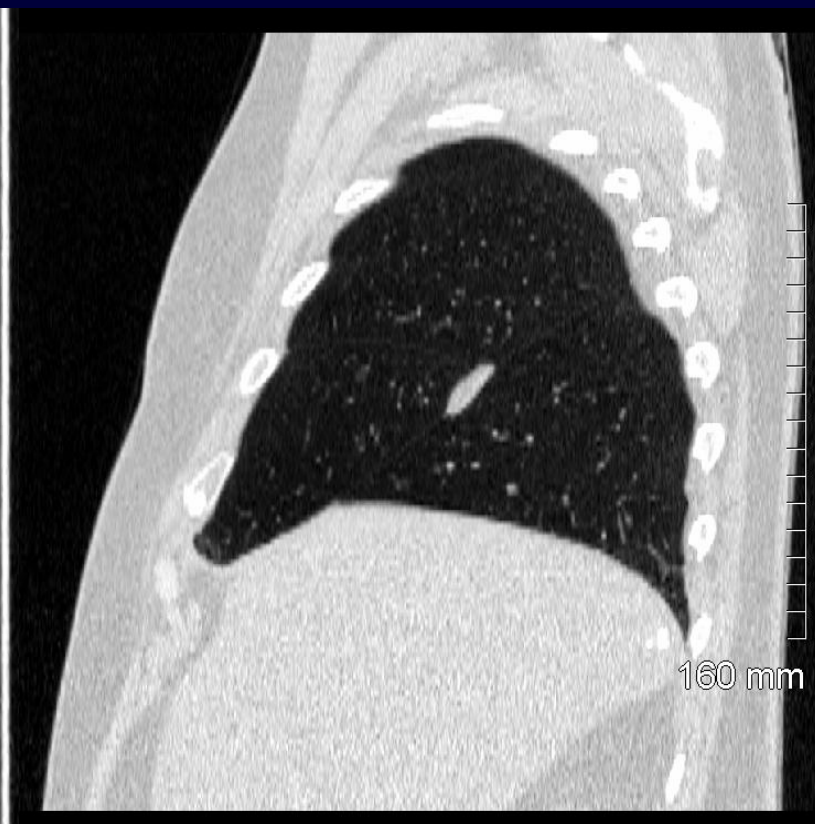

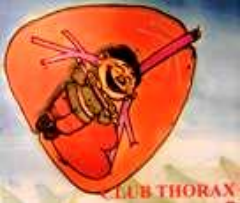

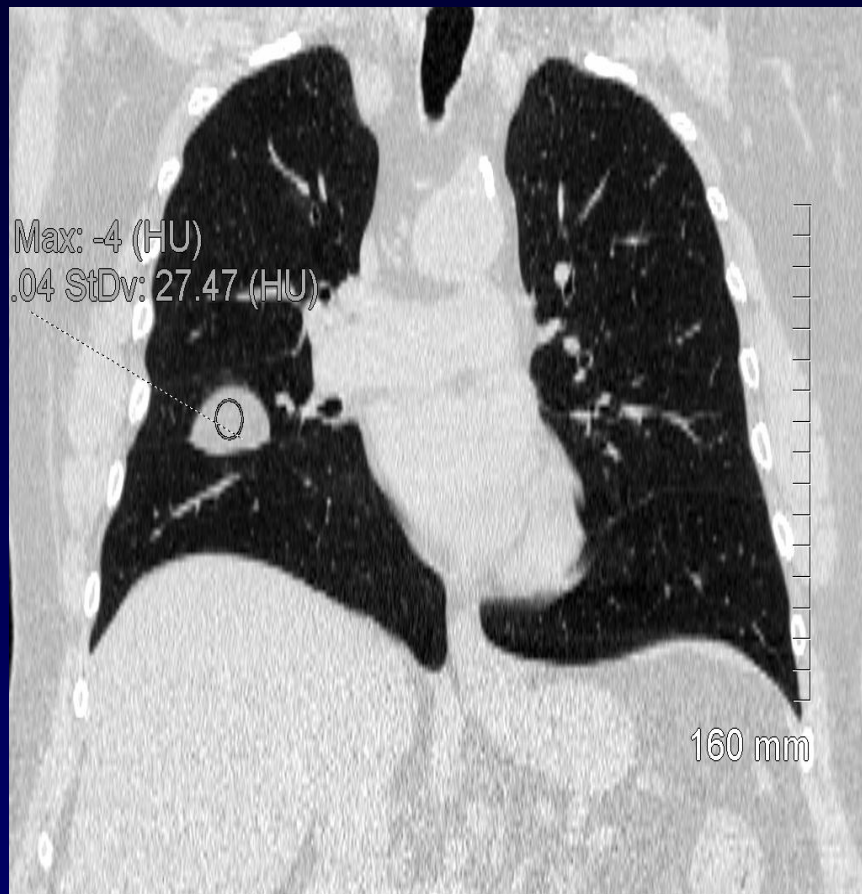

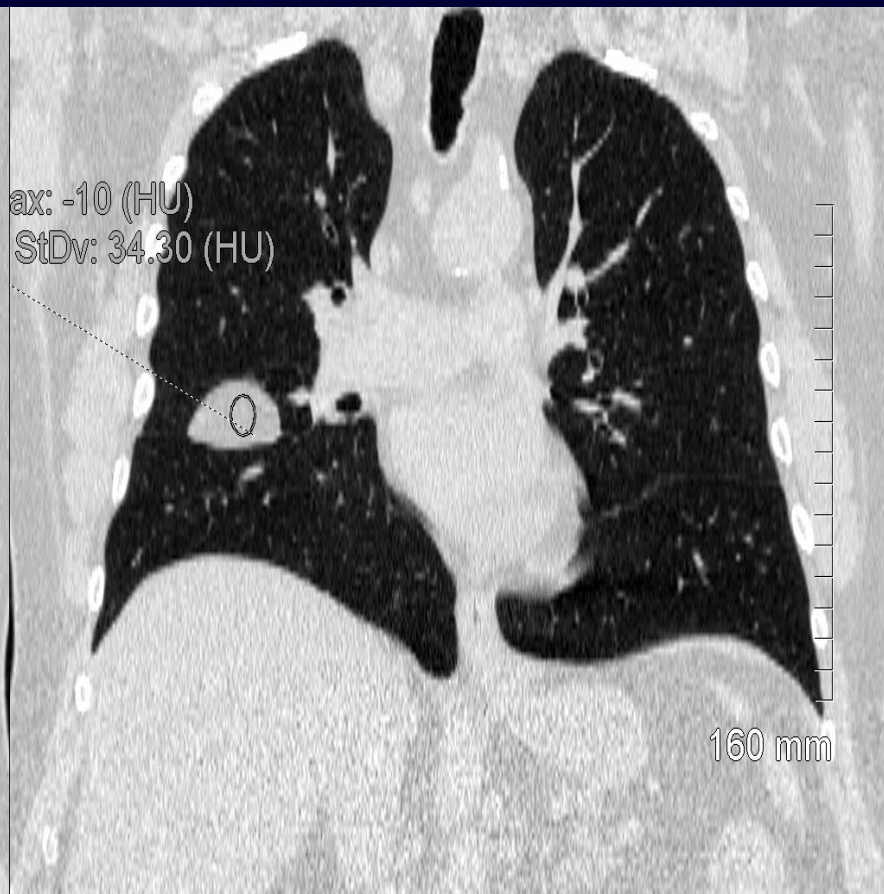

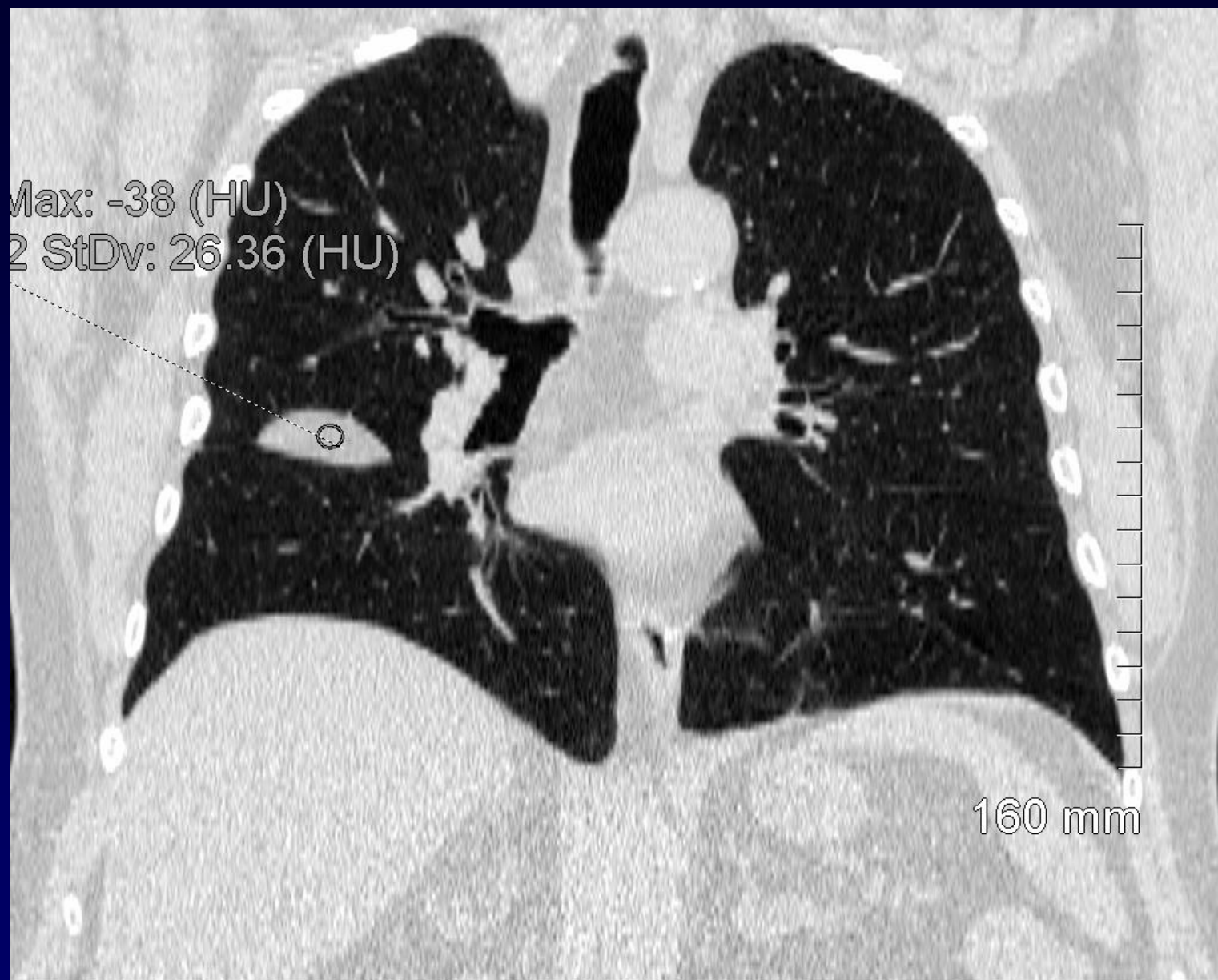

Max: -38 (HU)
2 StDv: 26.36 (HU)

160 mm



DIAGNOSTIC ?



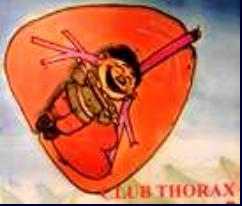

Diagnostic :

Vraisemblable LIPOME PLEURAL

Topographie, densité ...asymptomatique

La réu cancéro –pluri ...décide de contrôler et de rien entreprendre

