



**A. Khalil**

Mme P, âgé de 45 ans consulte pour une dyspné  
avec toux

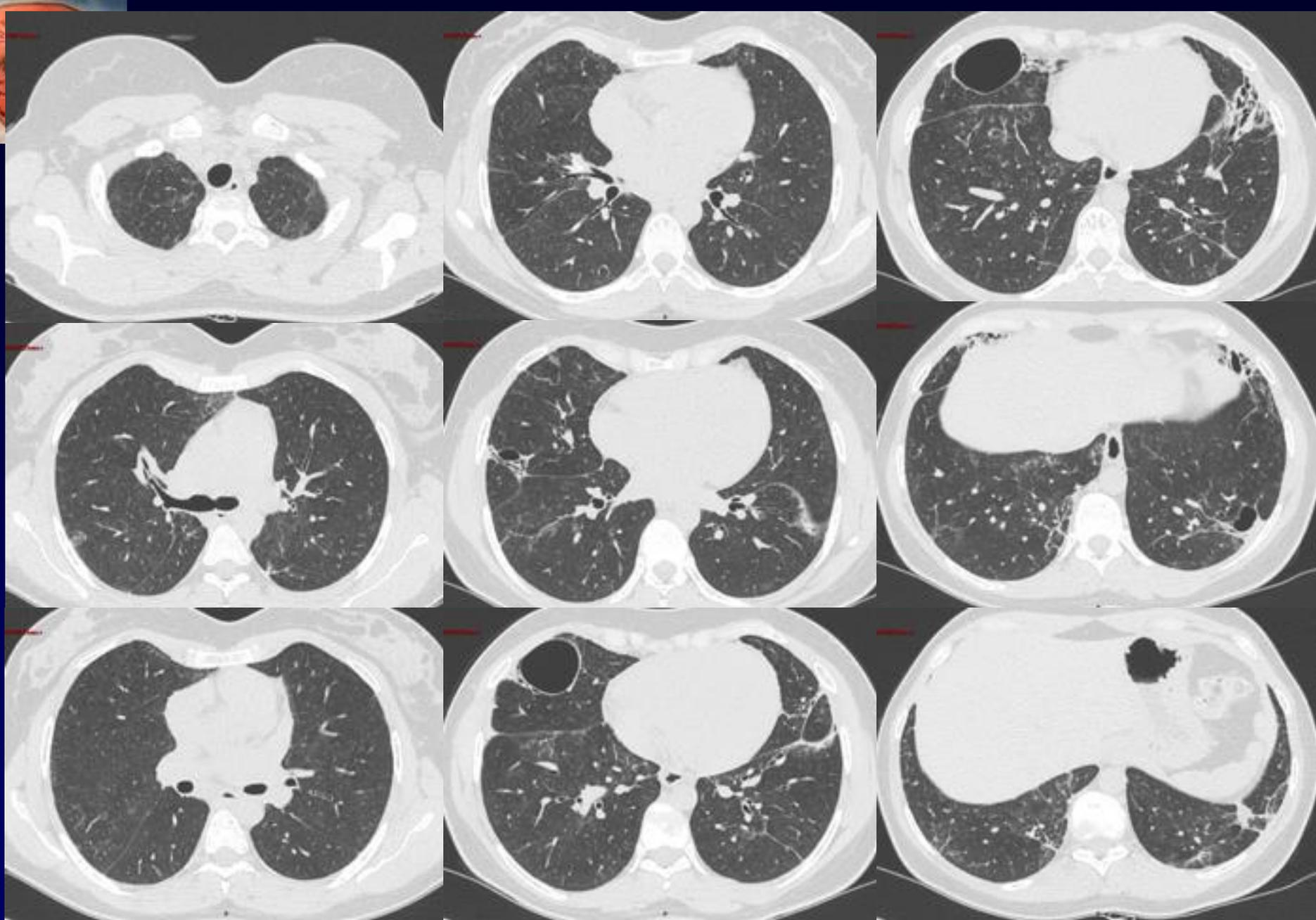

**29 Juin 2012**



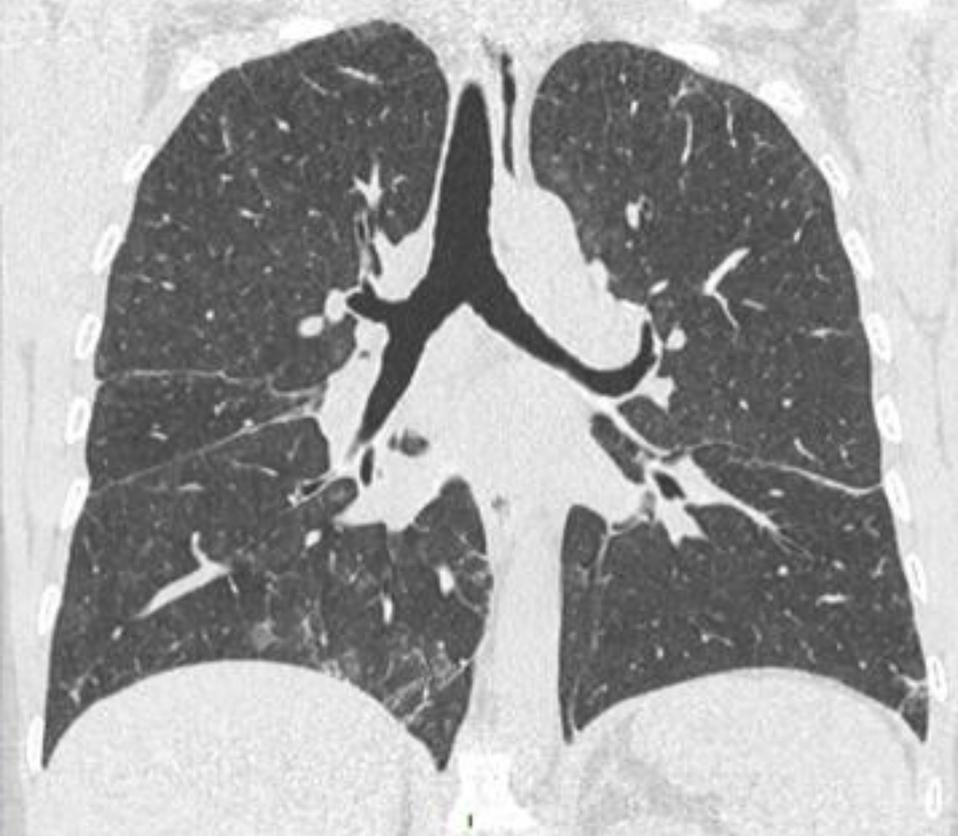

**29 Juin 2012**



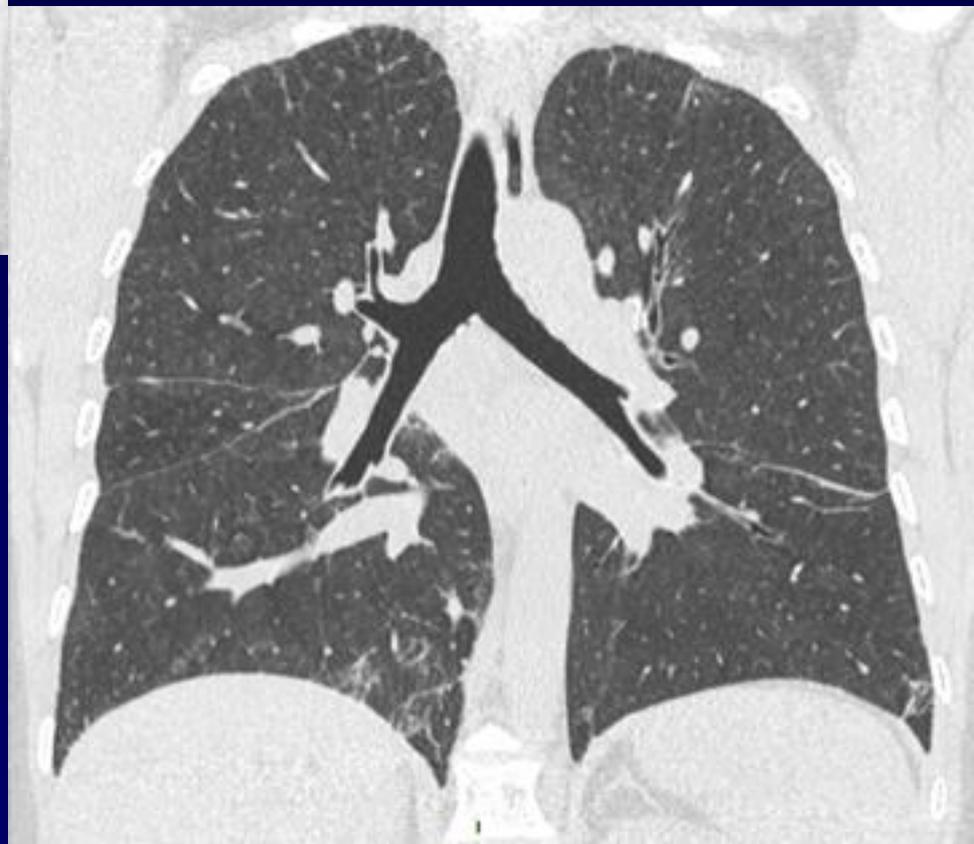

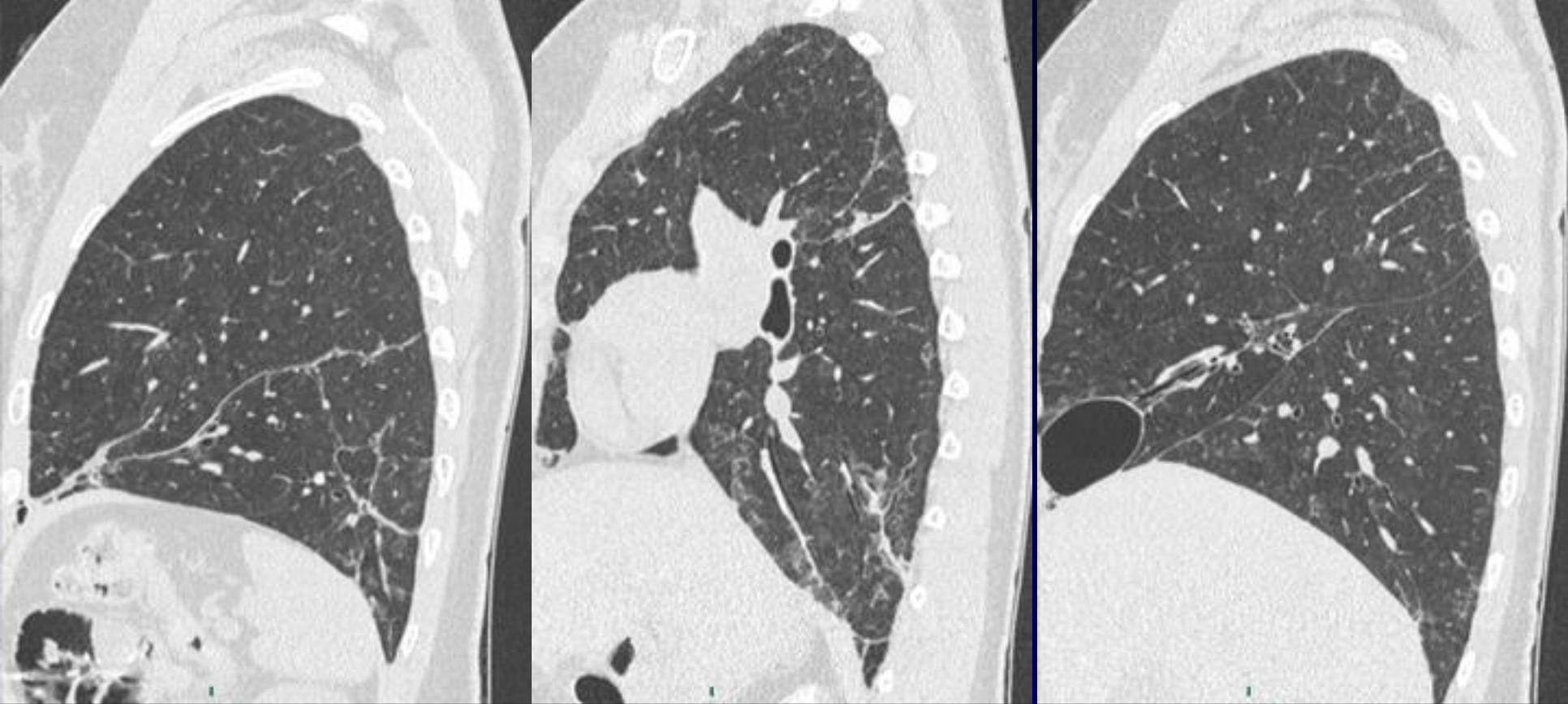

**29 Juin 2012**



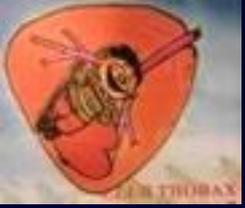

Persistence des symptômes  
1 an plus tard

12 juillet 2013





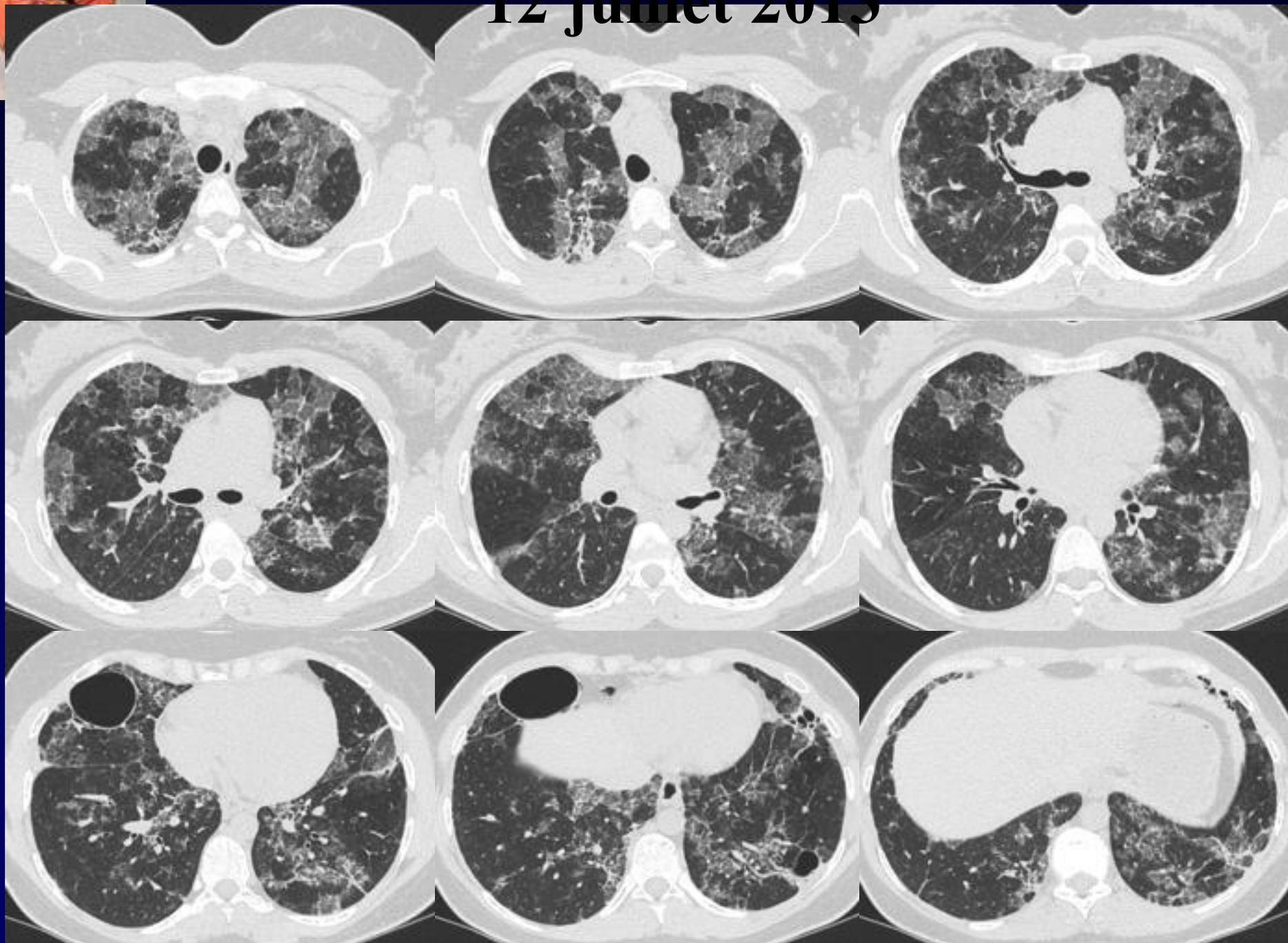

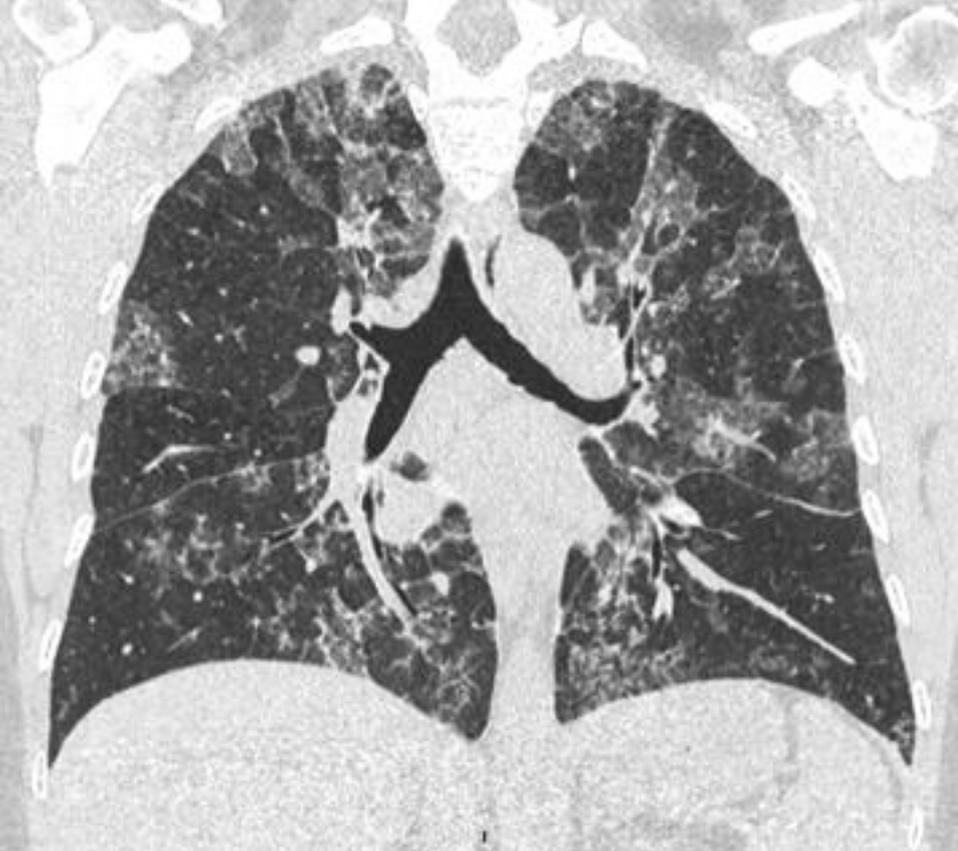

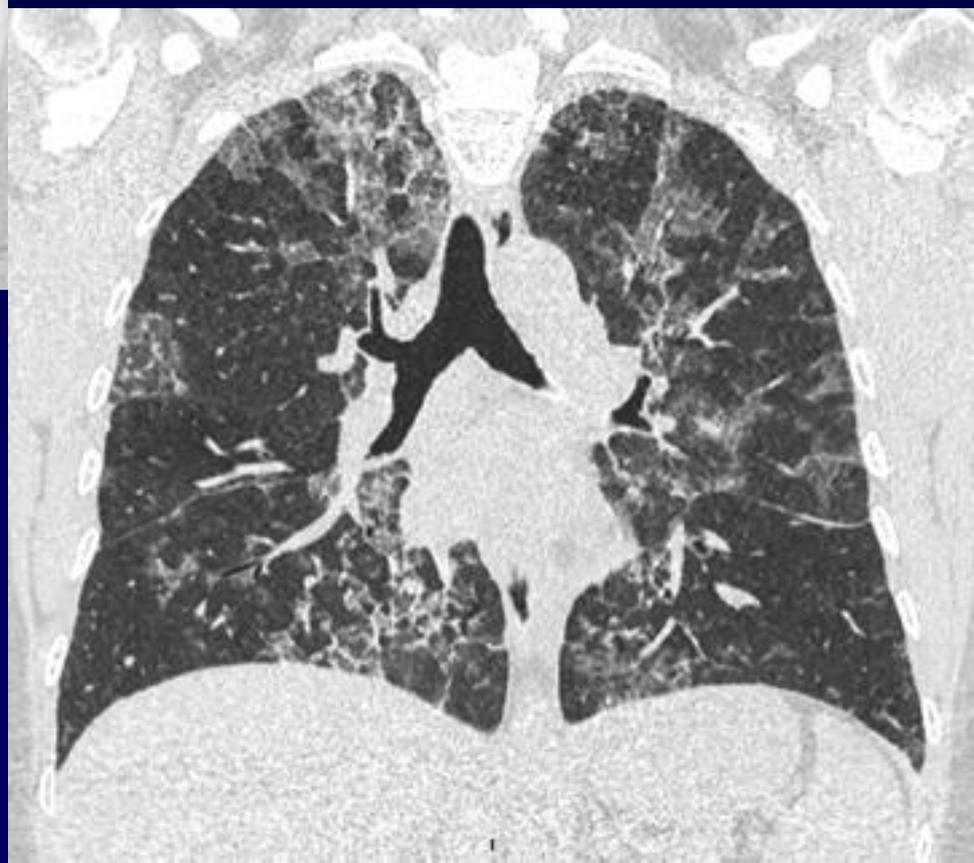

**12 juillet 2013**



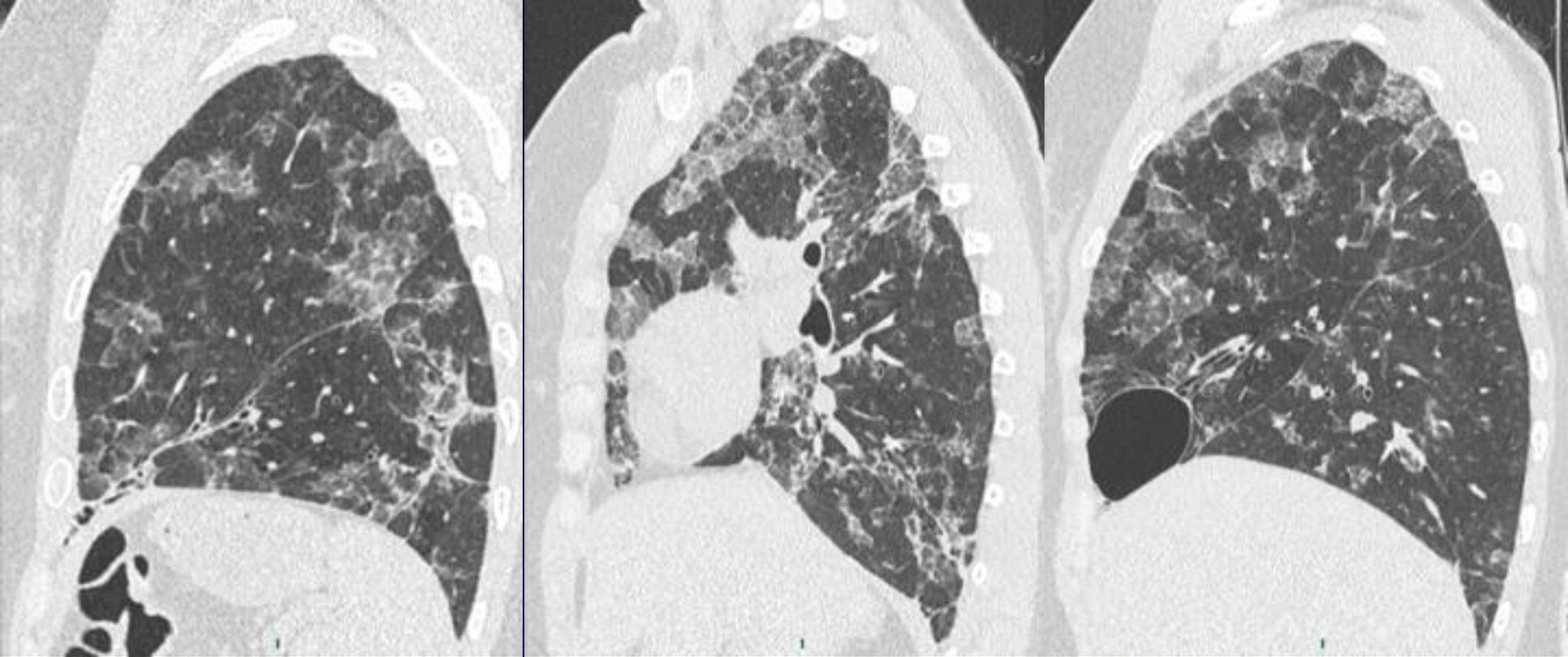

12 juillet 2013



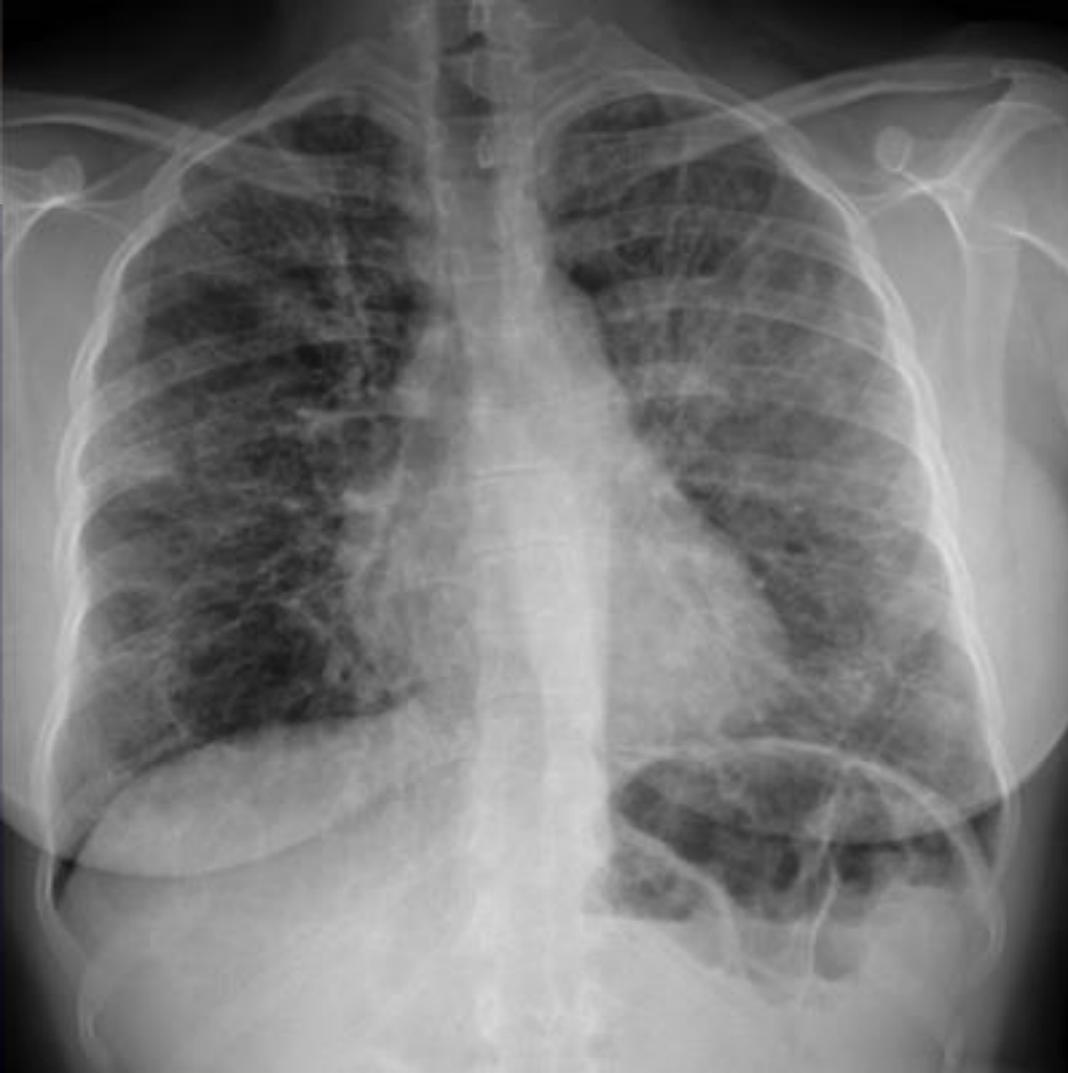

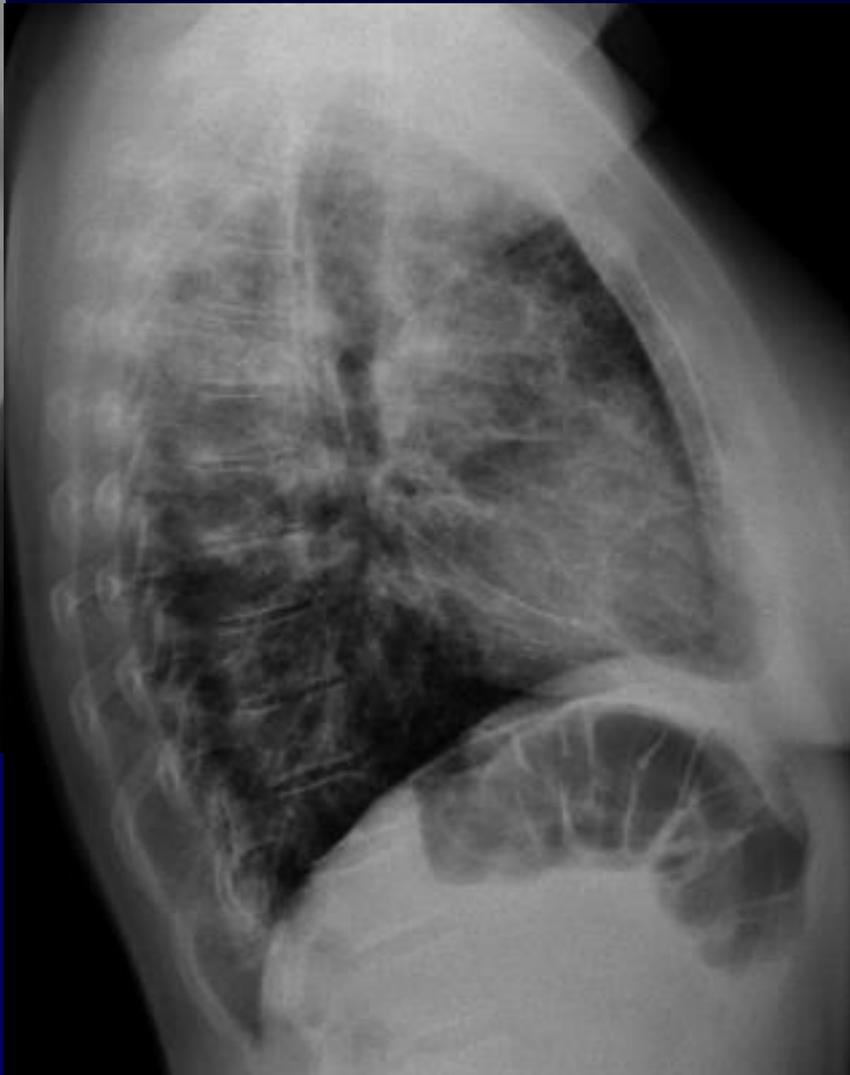

10 septembre 2013



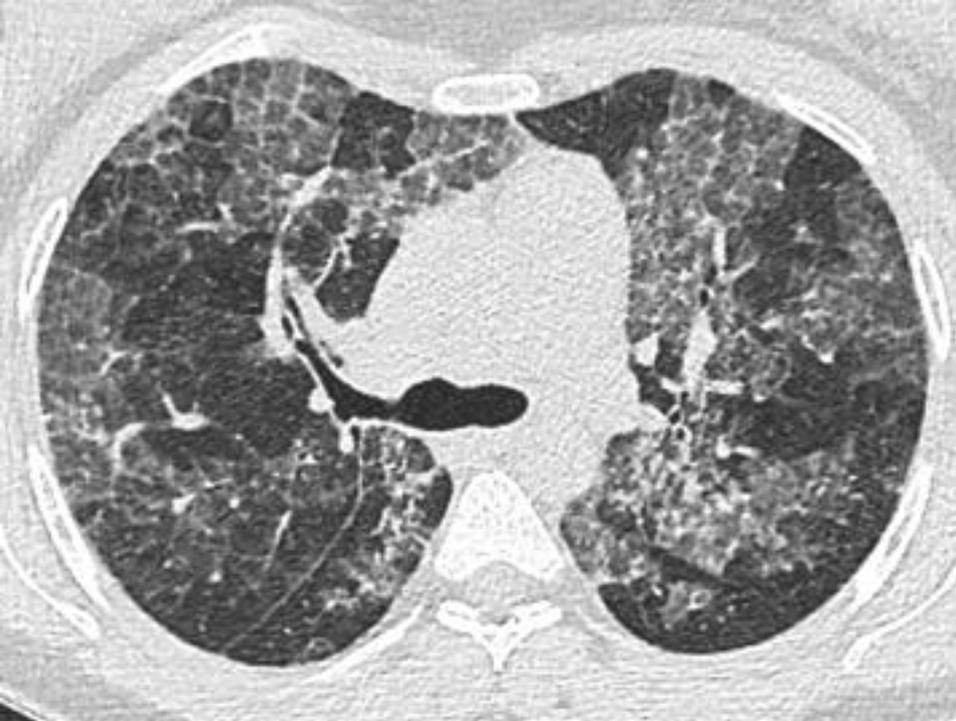

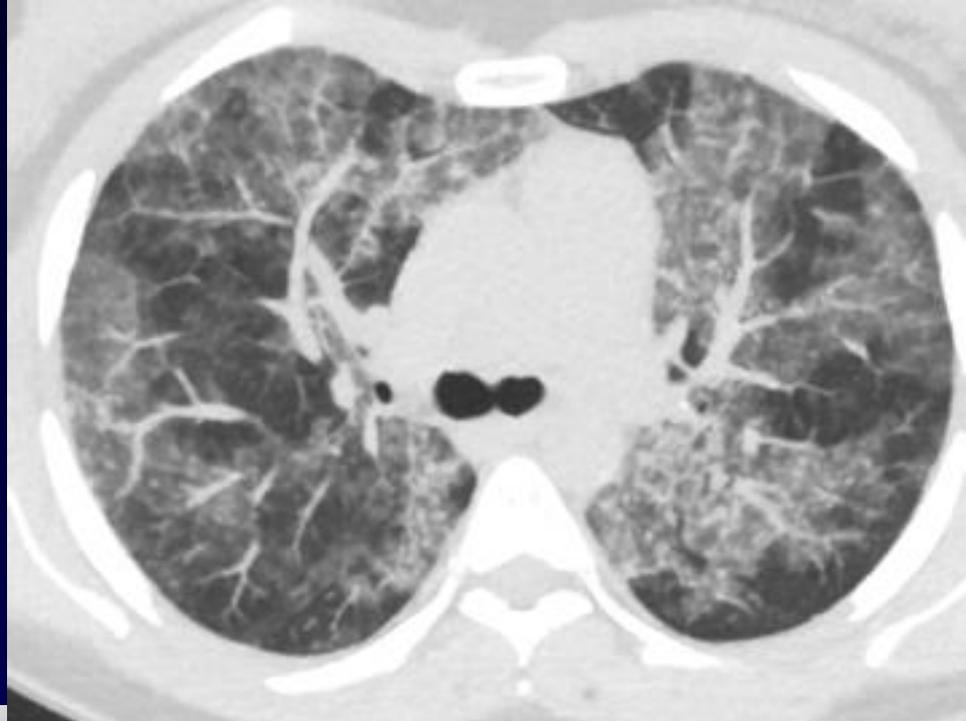

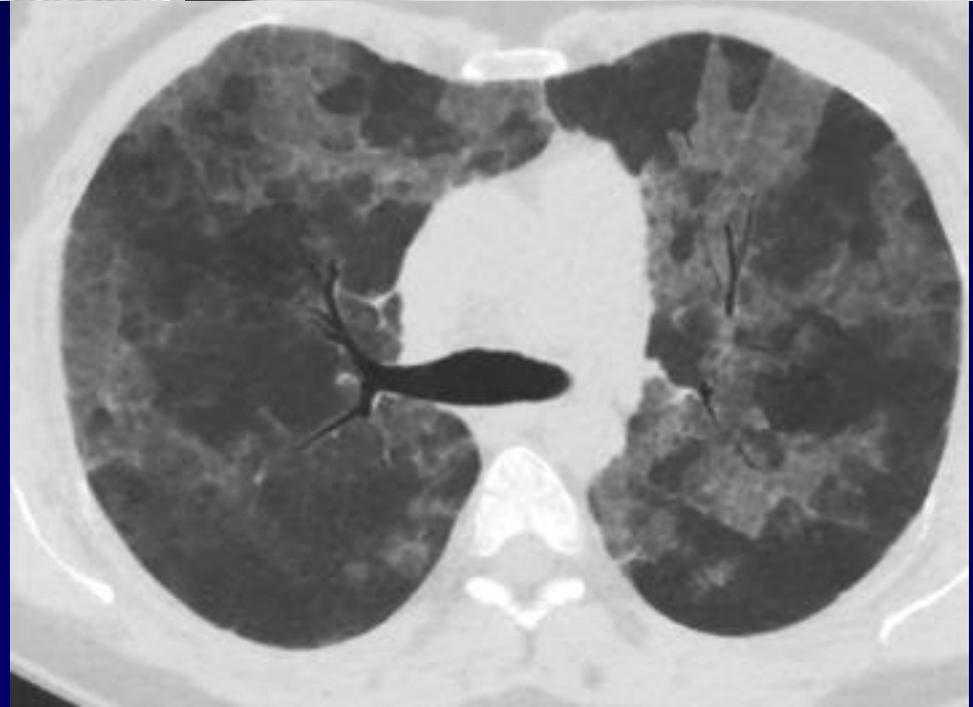

11 septembre 2013



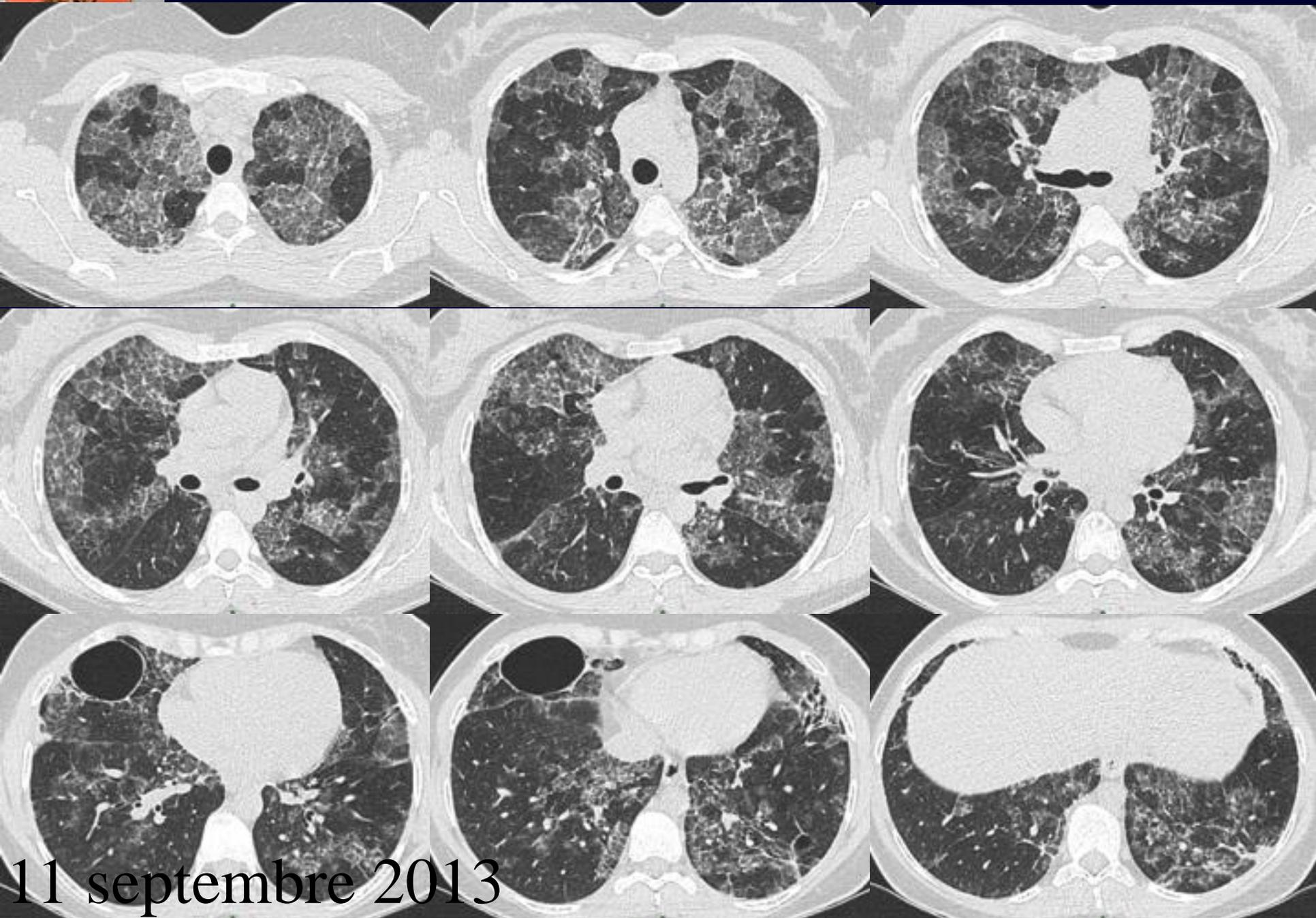

11 septembre 2013



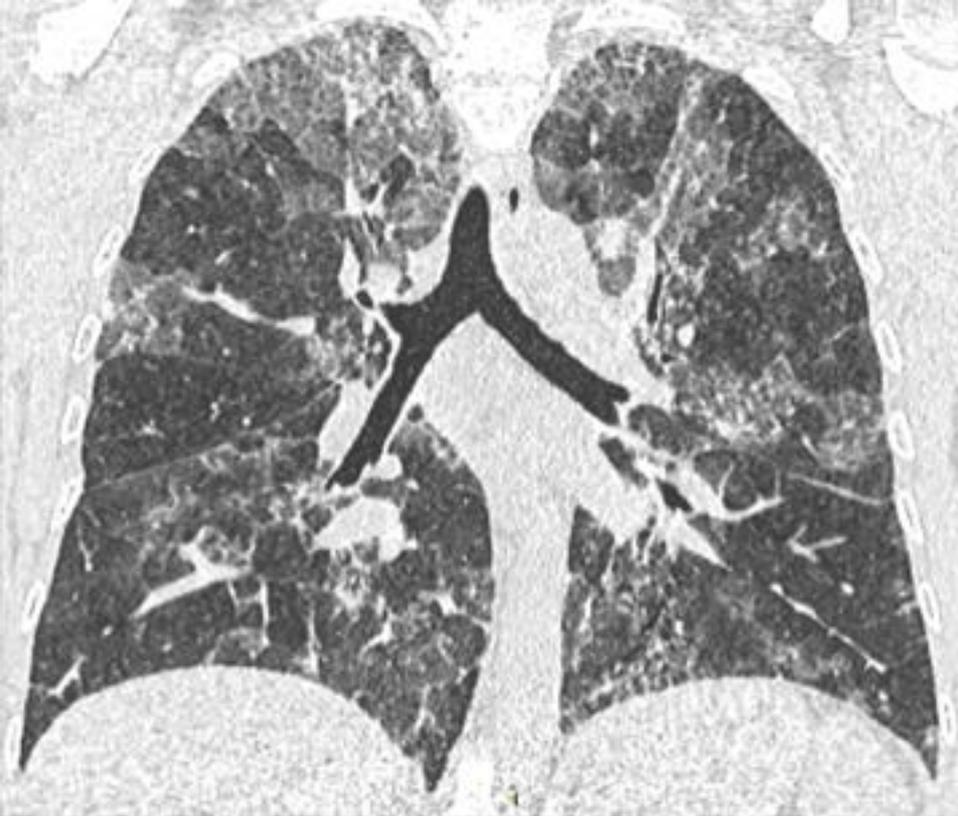

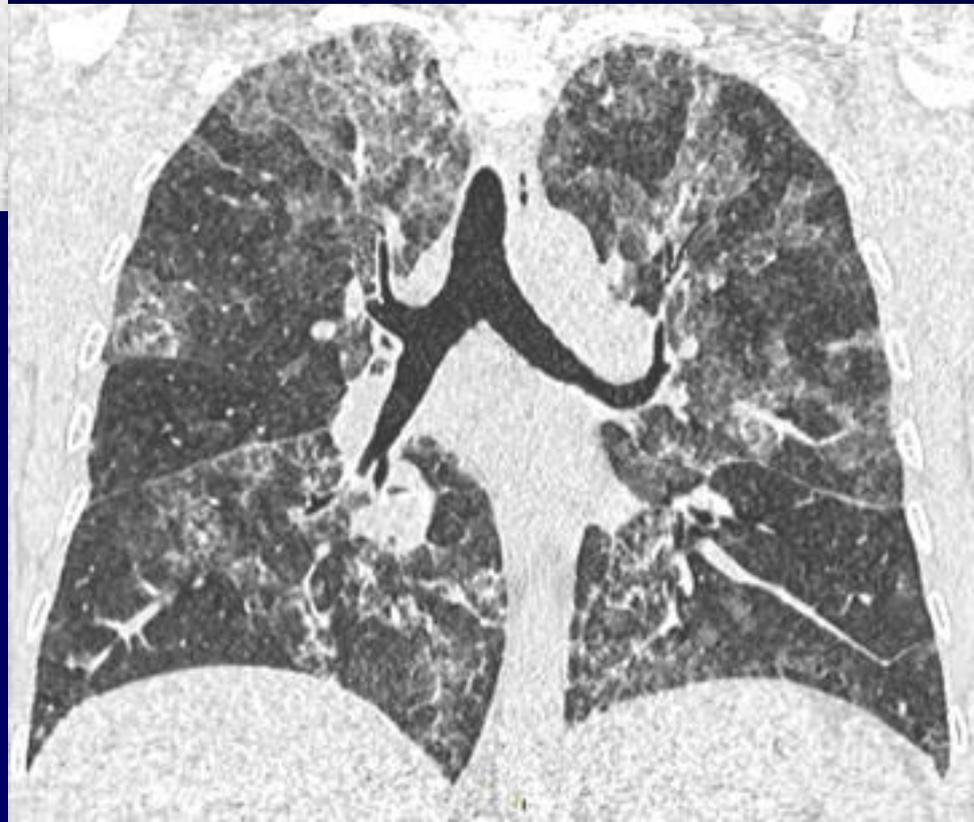

11 septembre 2013



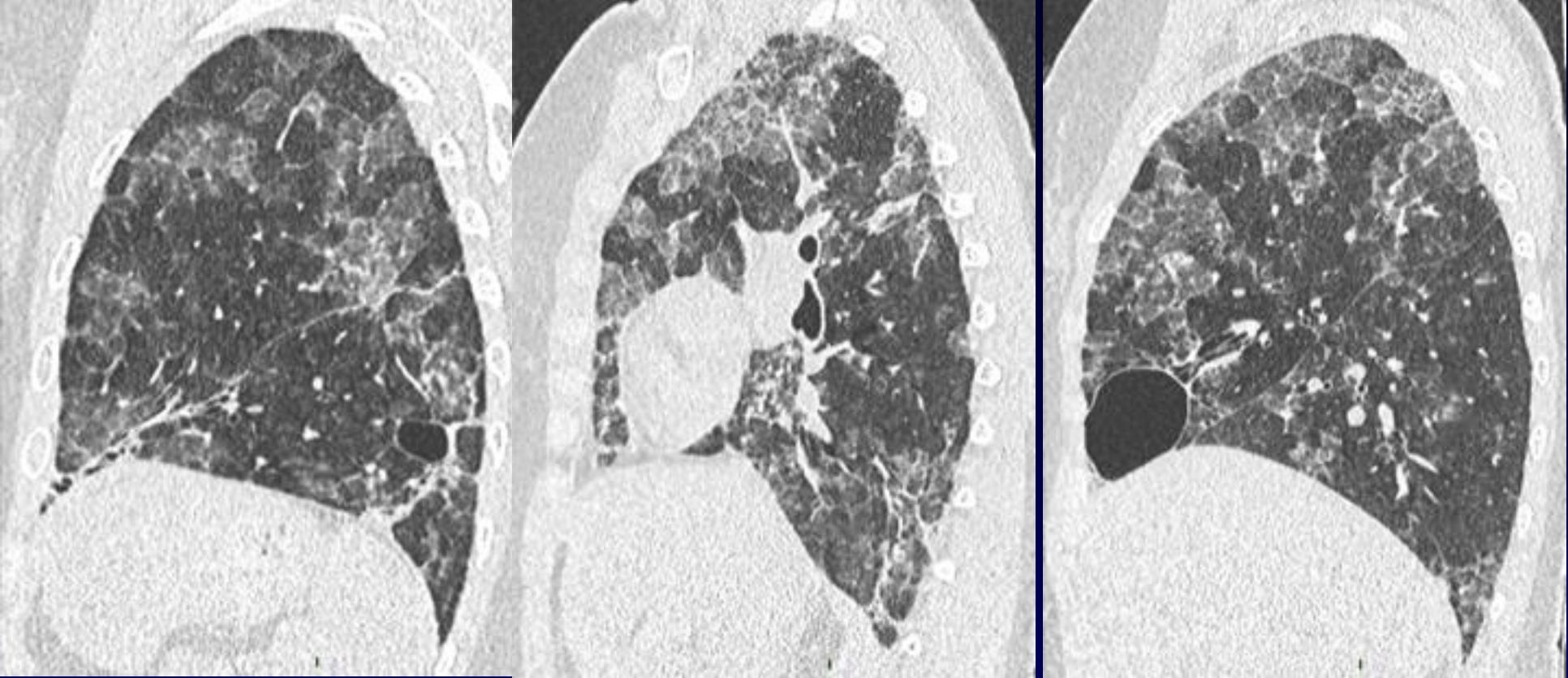

11 septembre 2013



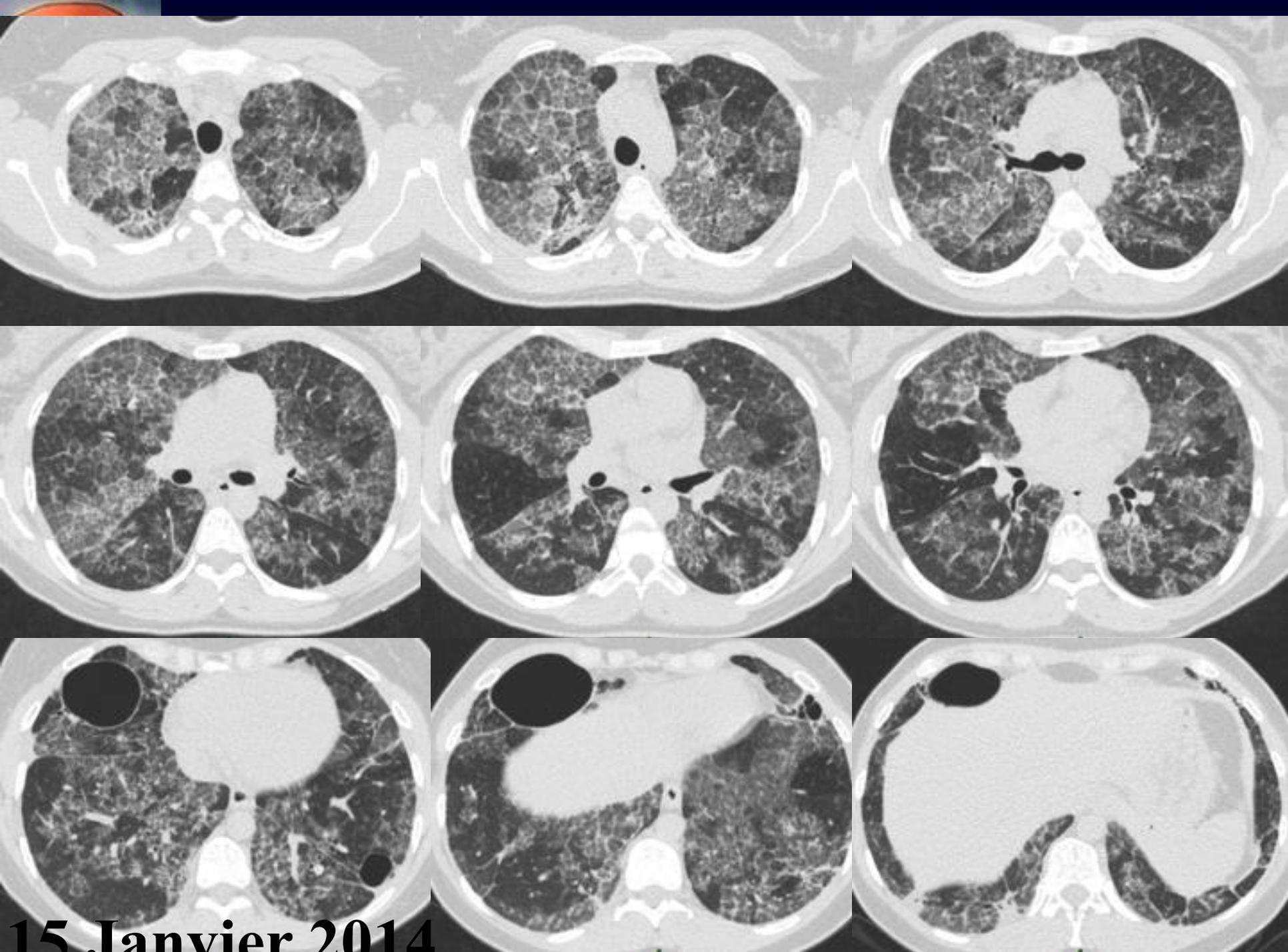

15 Janvier 2014



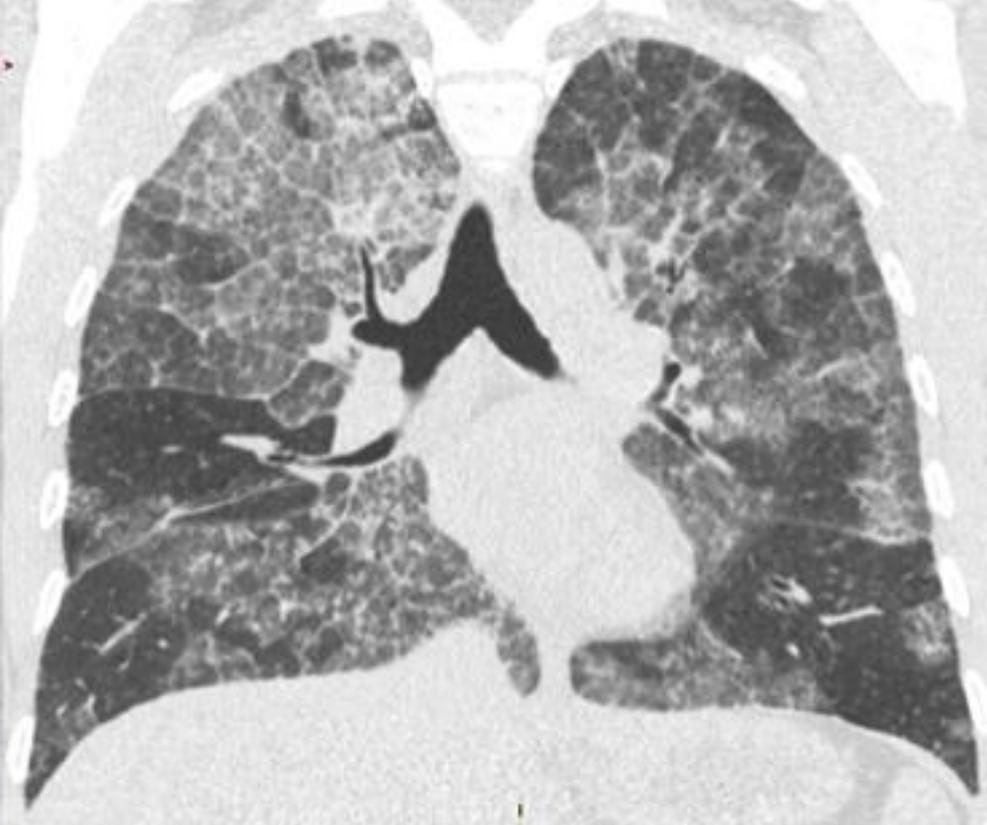

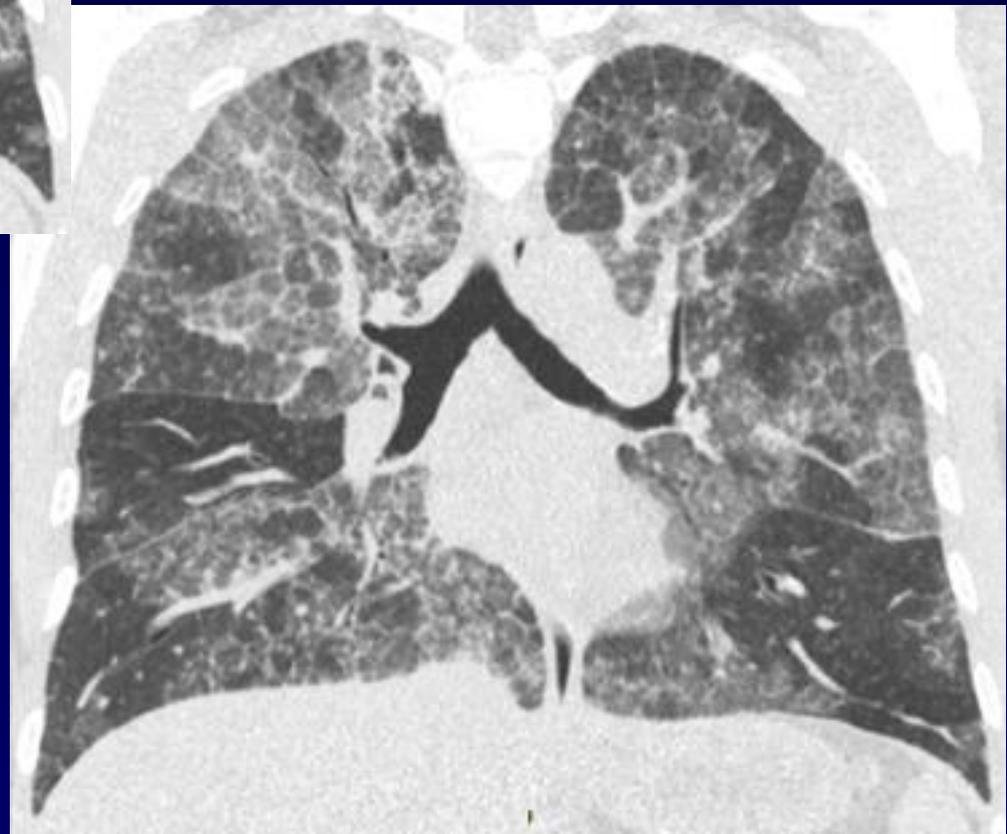

15 Janvier 2014



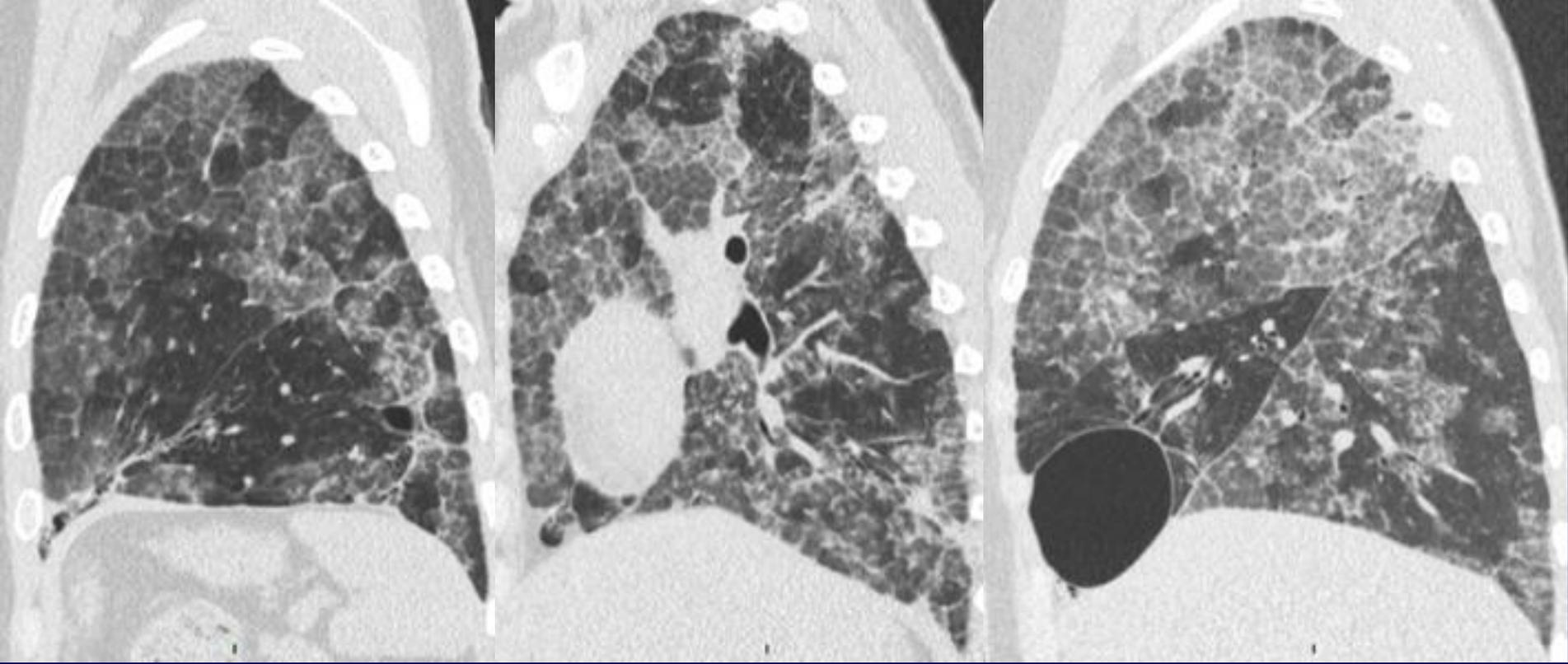

15 Janvier 2014



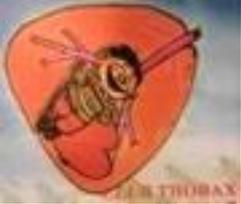

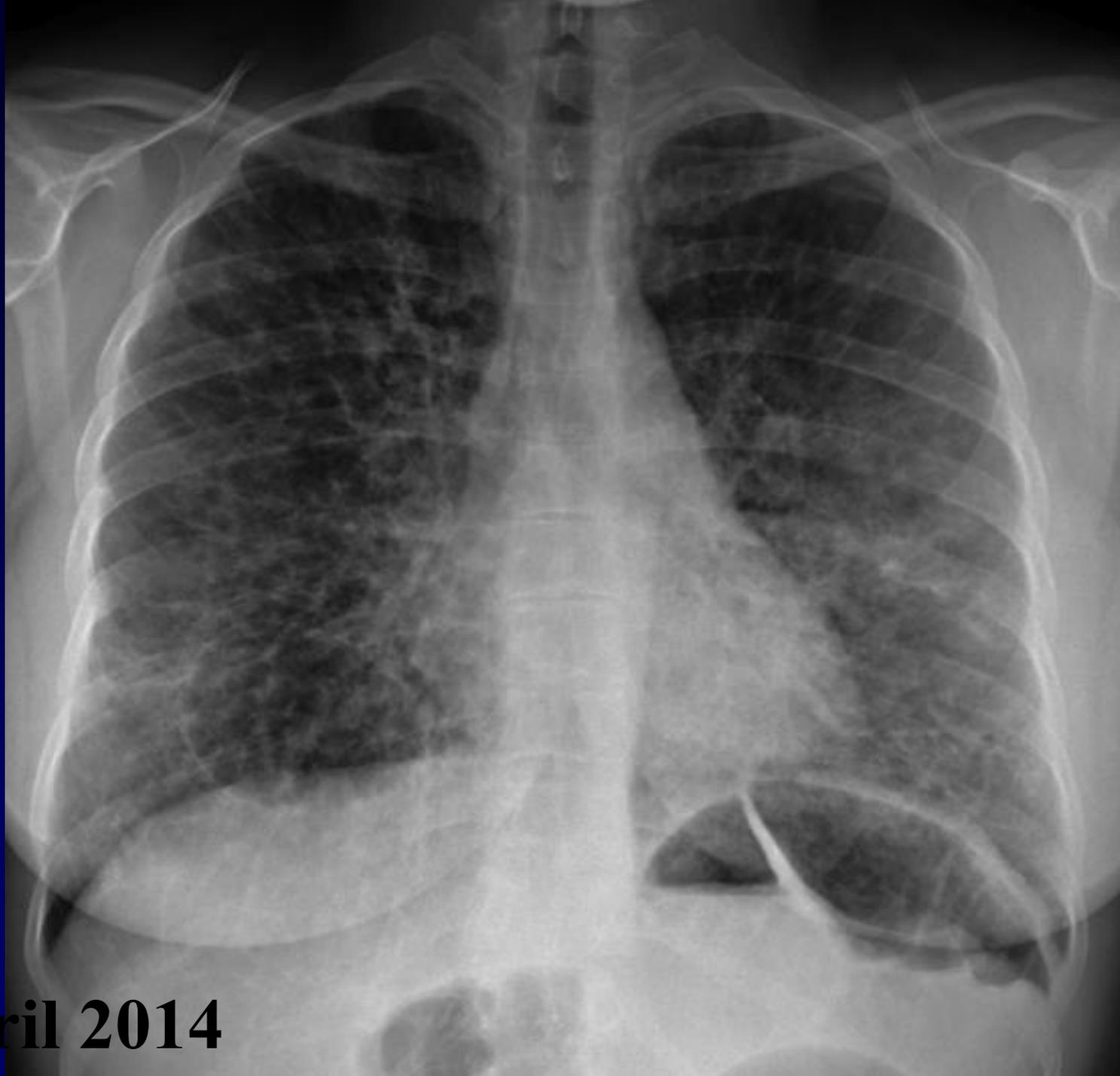

**09 Avril 2014**



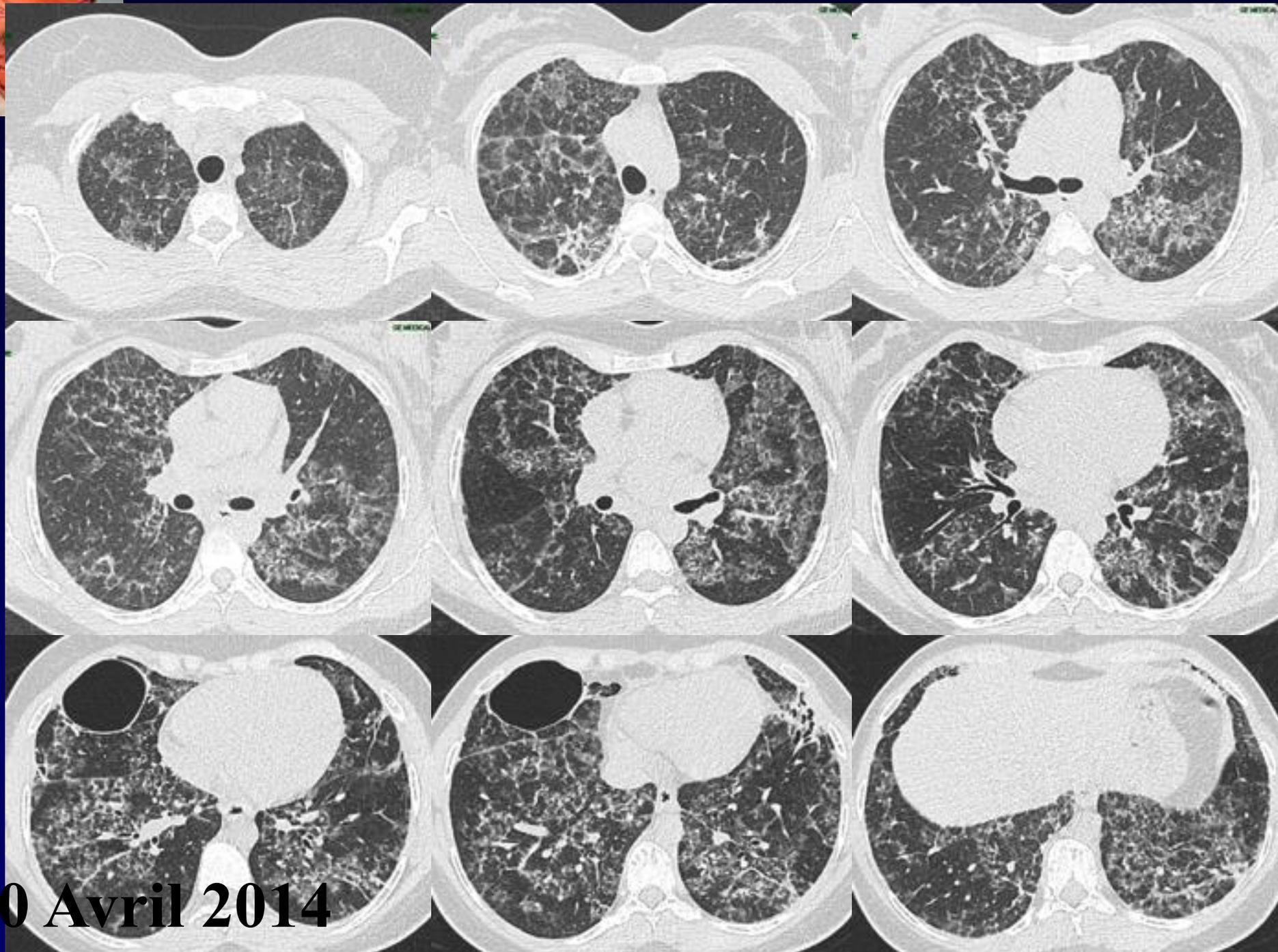

10 Avril 2014



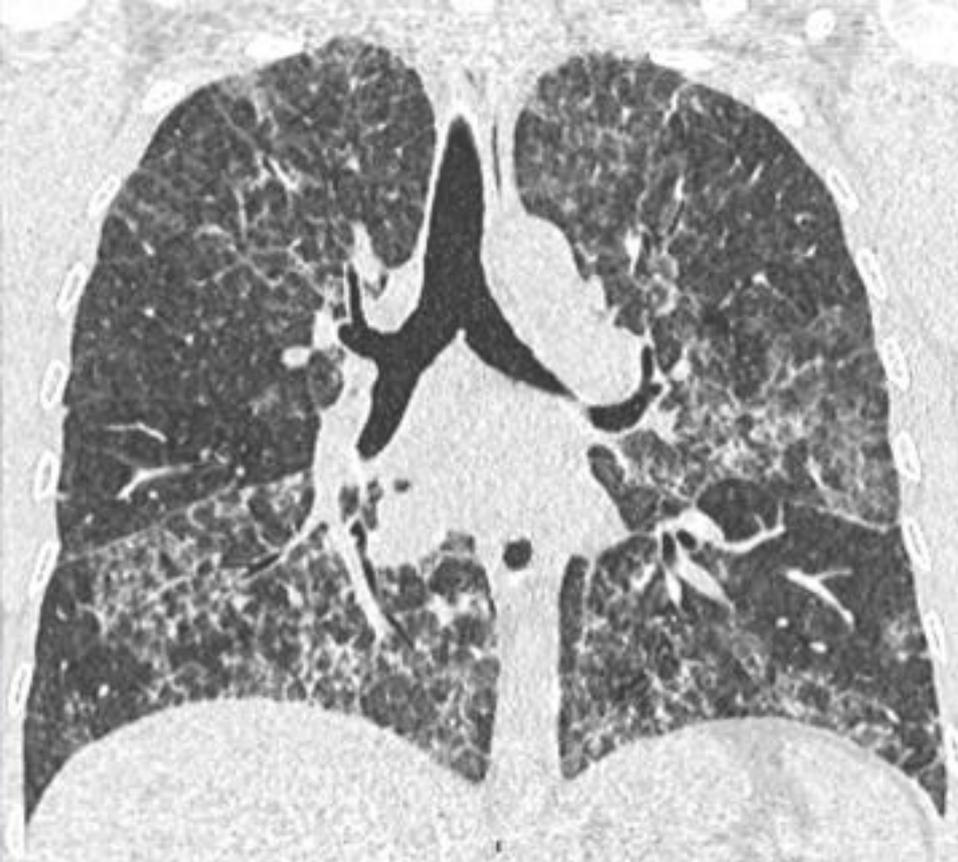

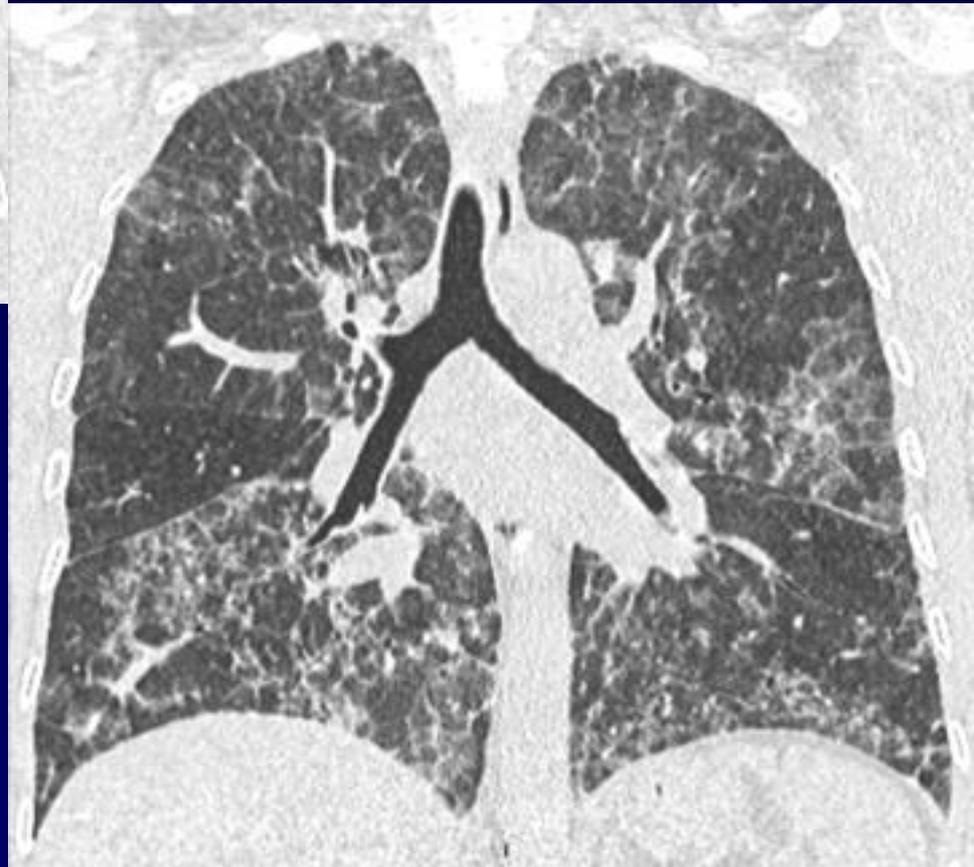

10 Avril 2014



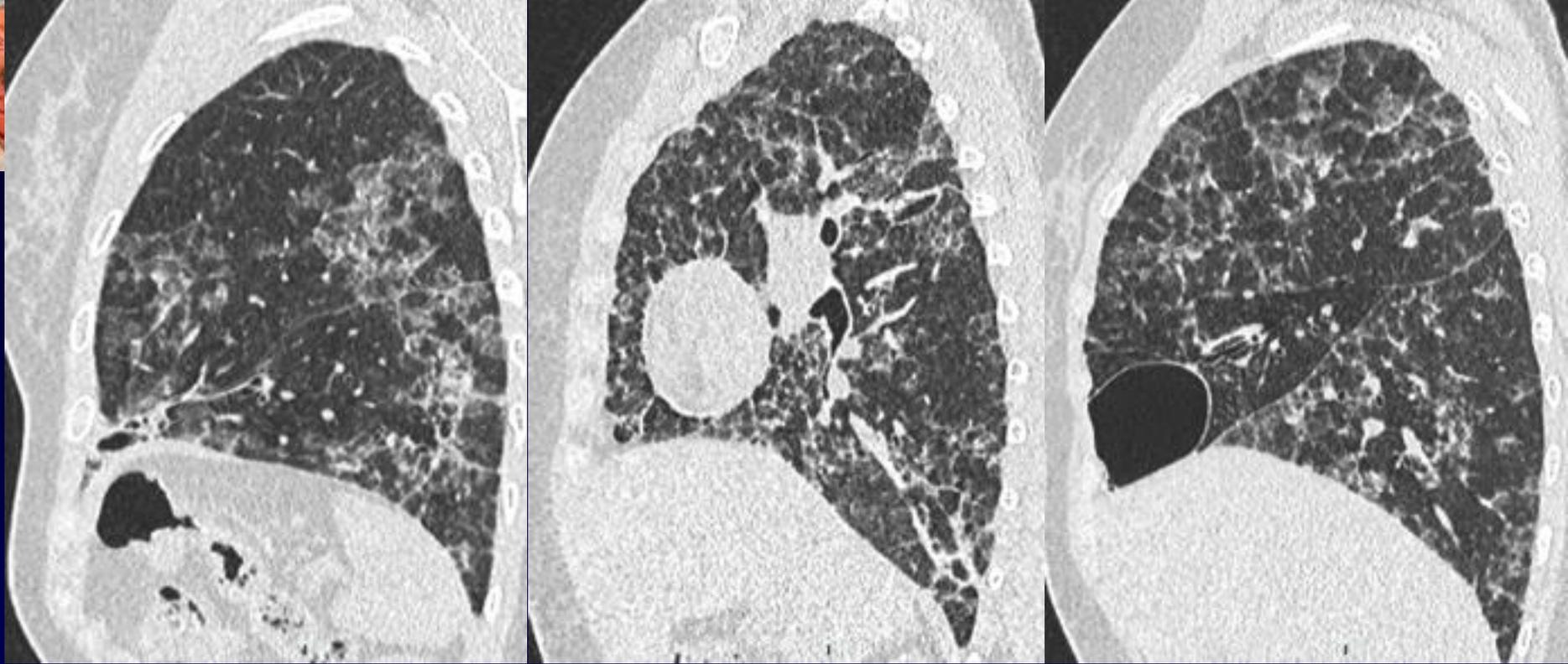

**10 Avril 2014**



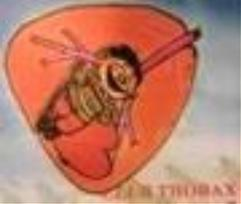

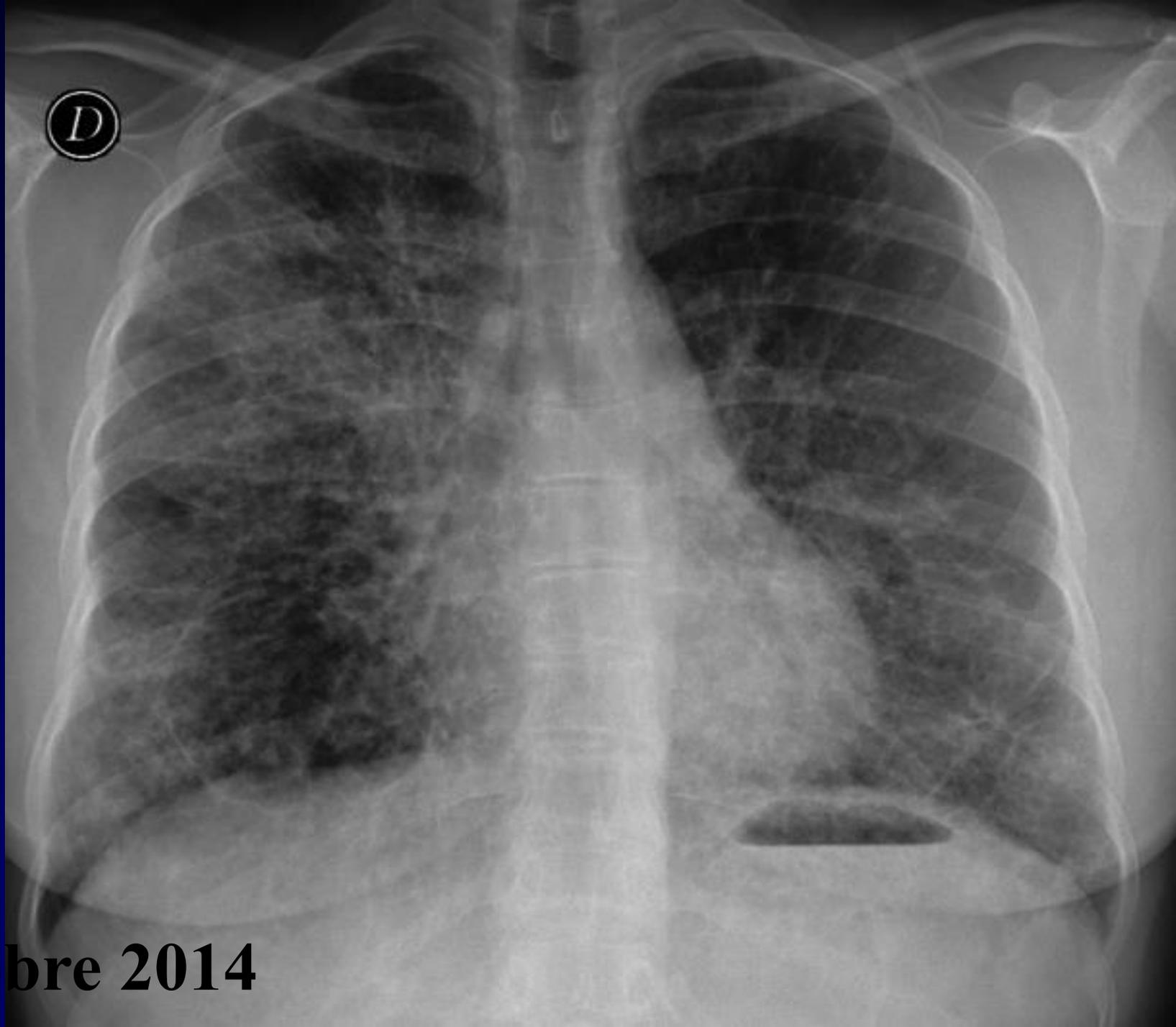

10 octobre 2014



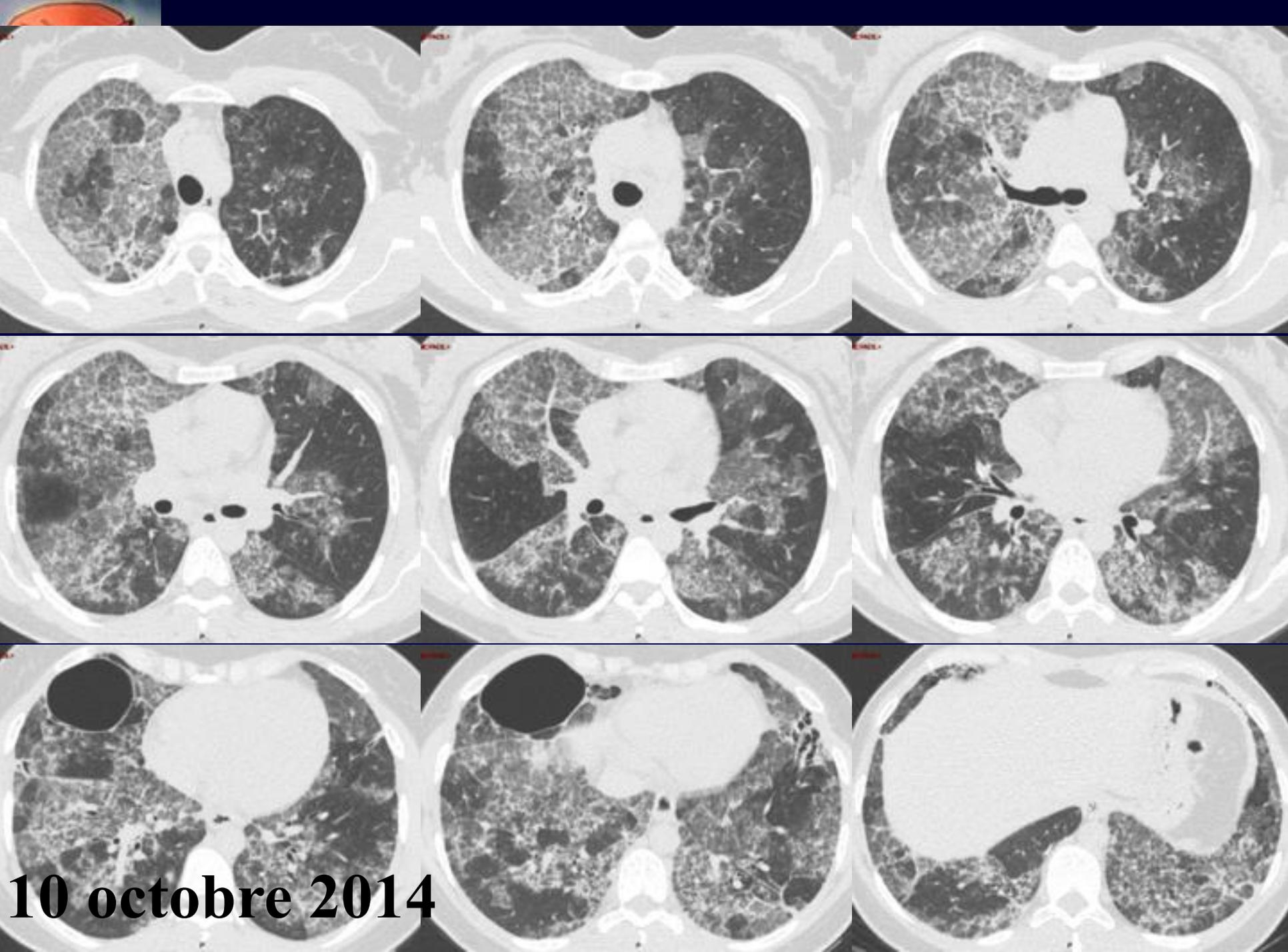

10 octobre 2014



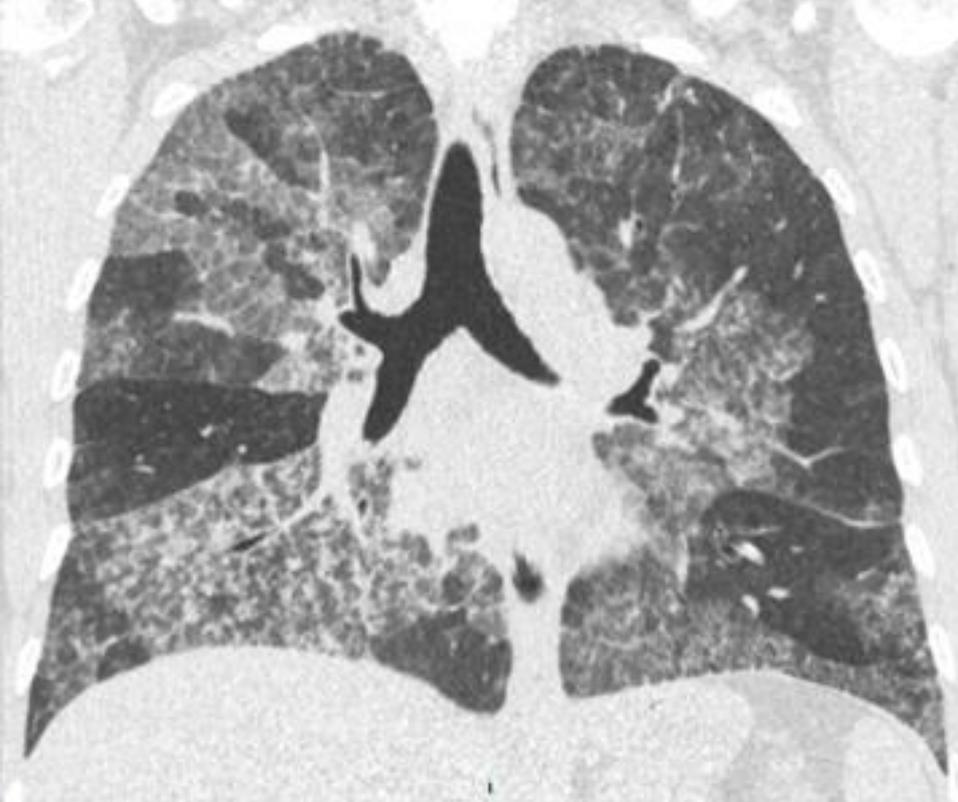

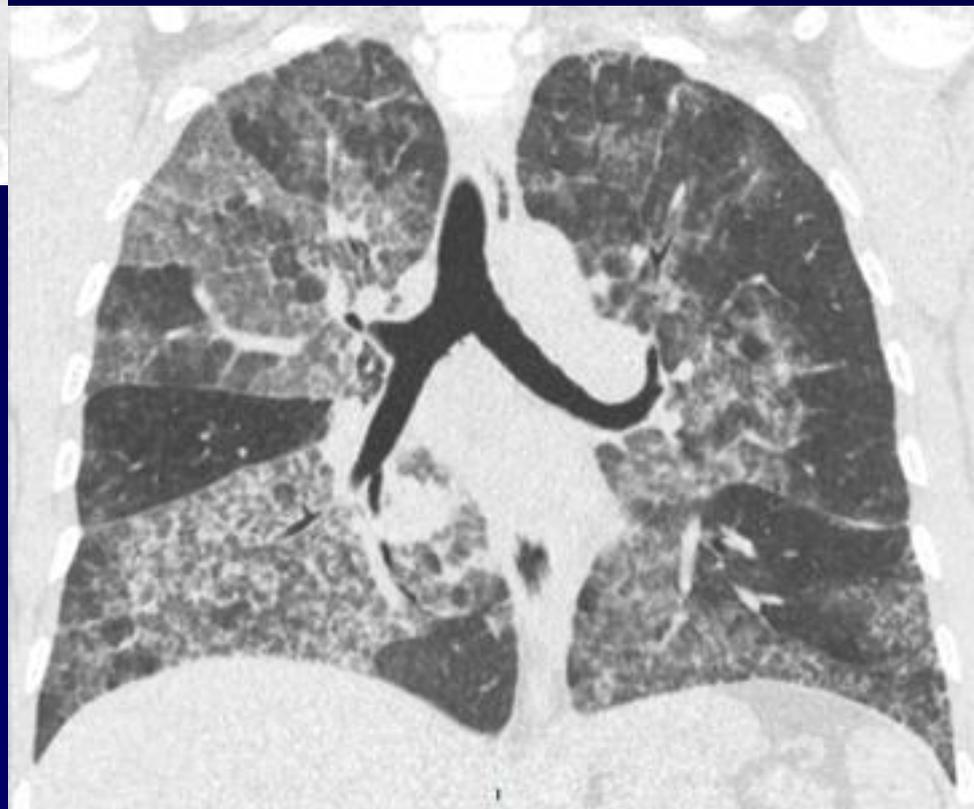

**10 octobre 2014**



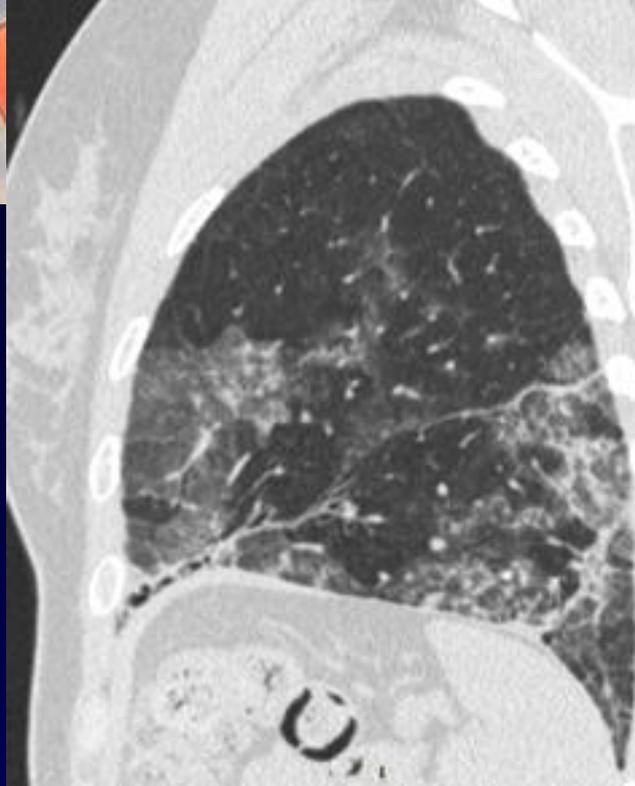

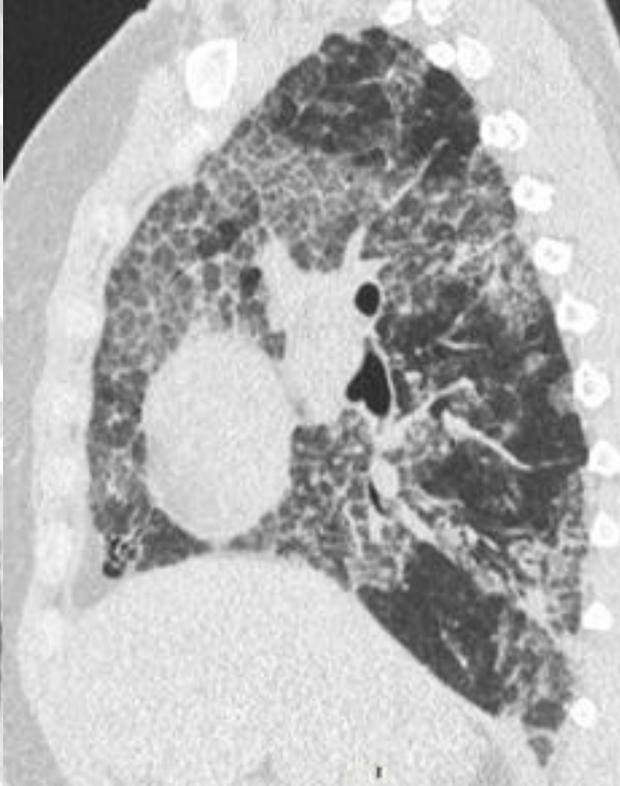

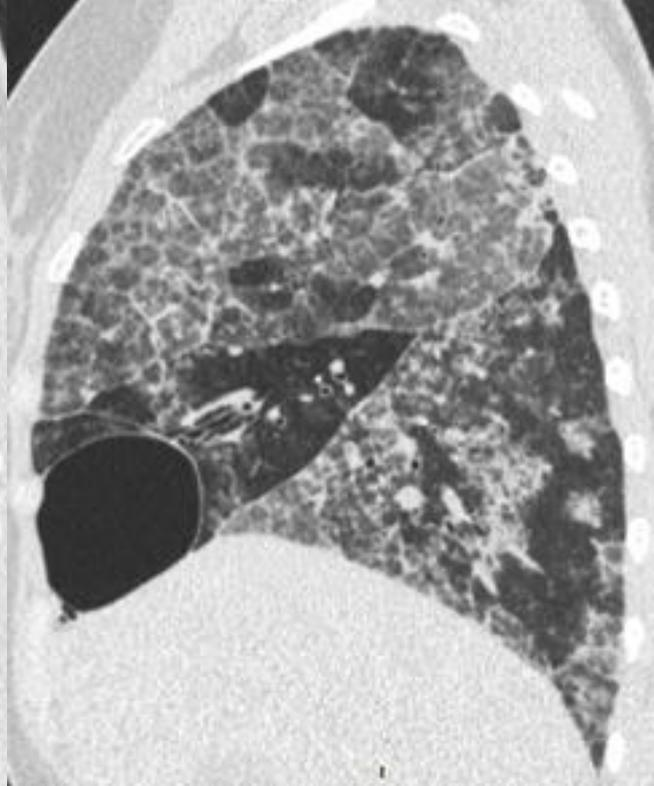

10 octobre 2014



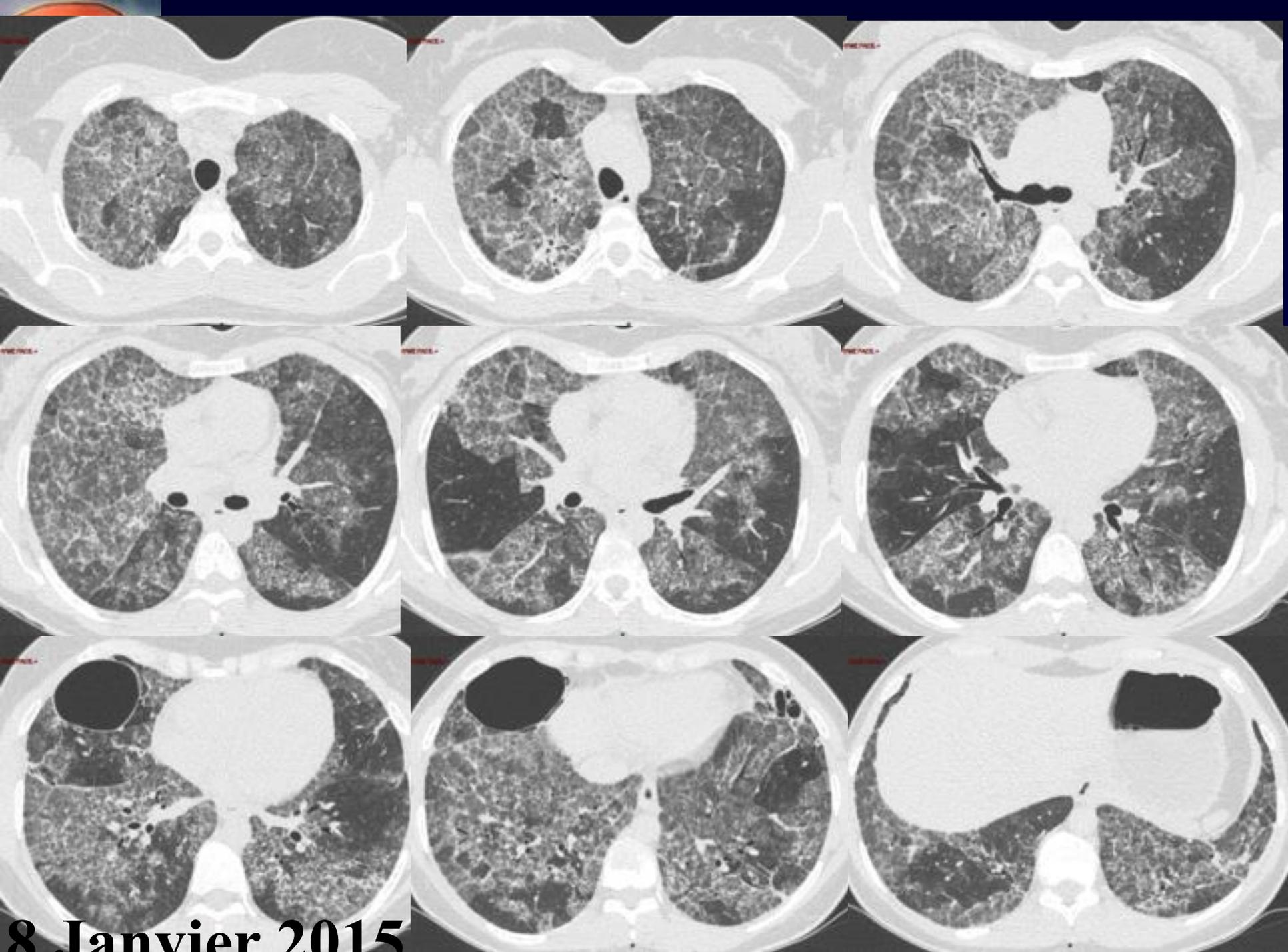

8 Janvier 2015



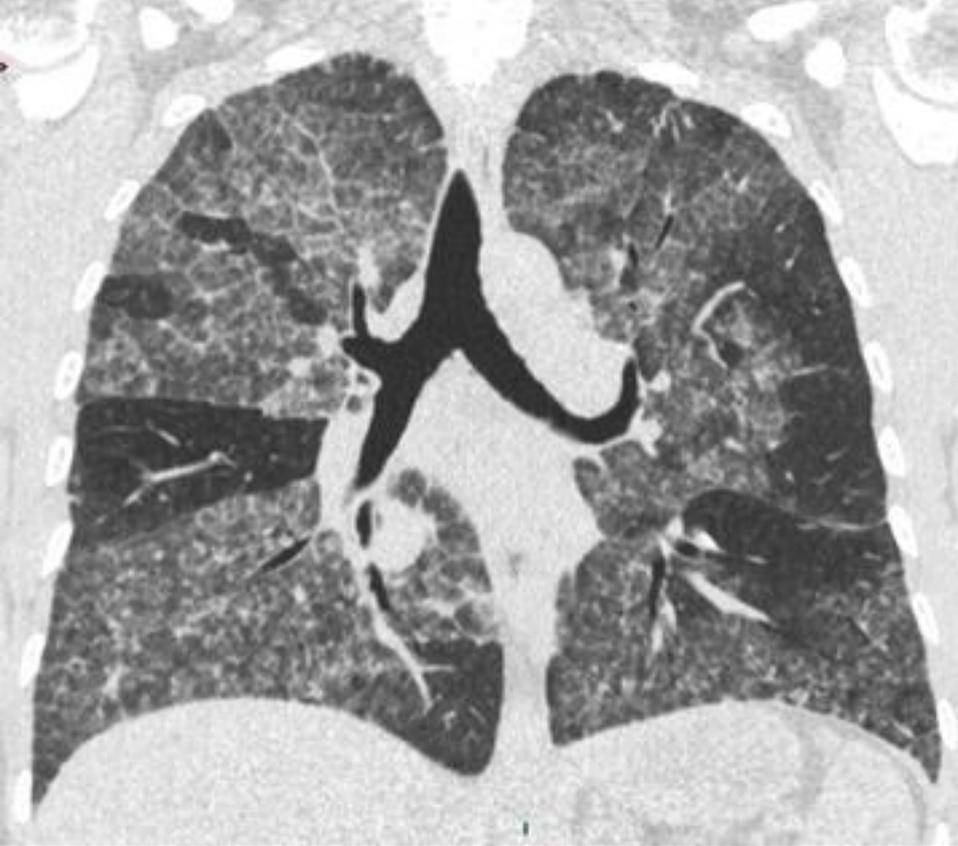

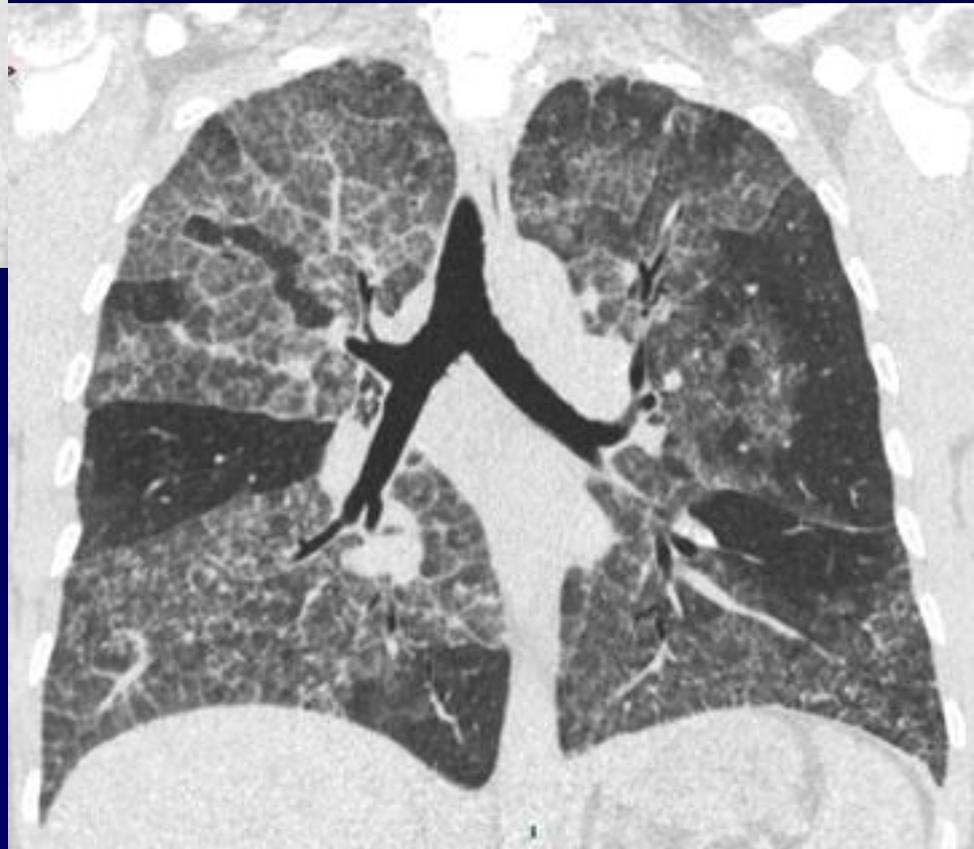

8 Janvier 2015



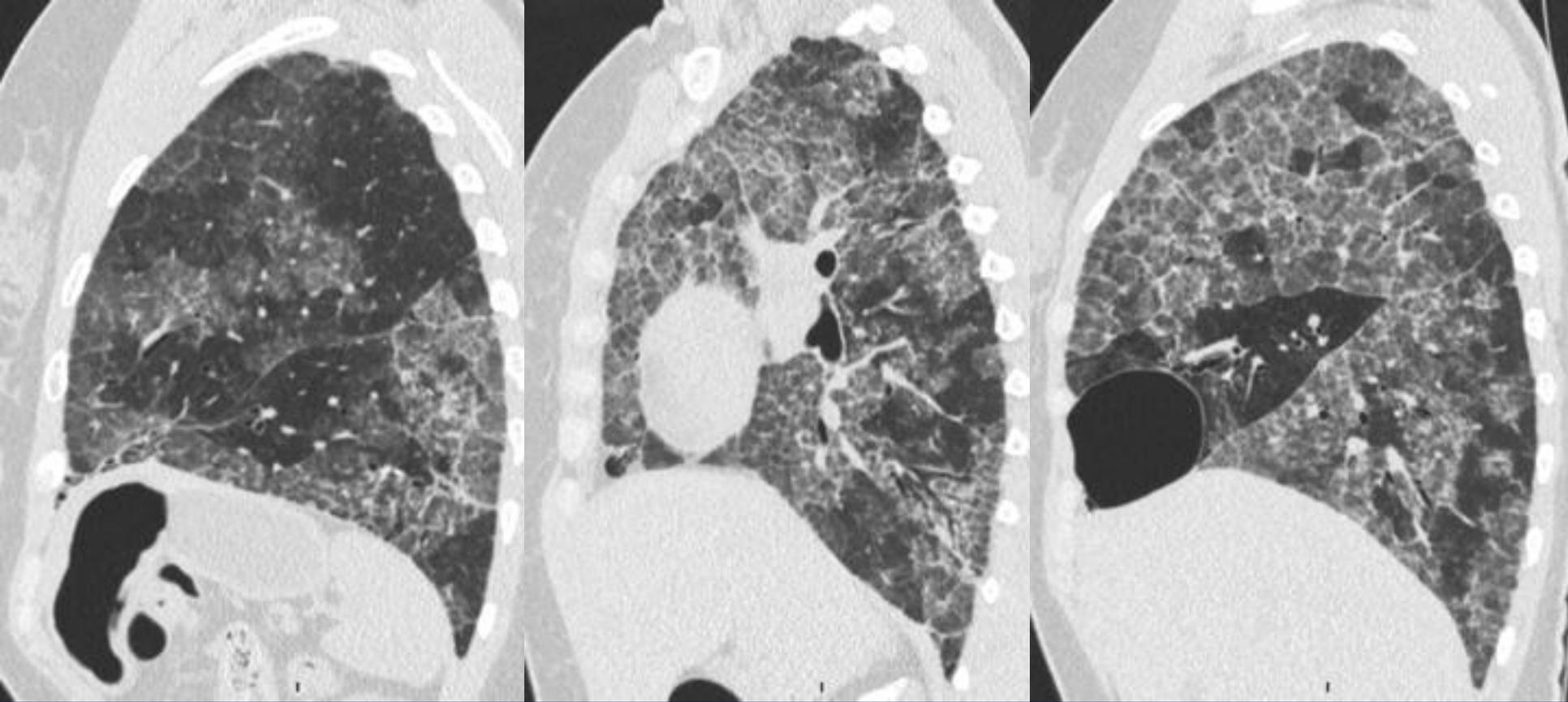

**8 Janvier 2015**



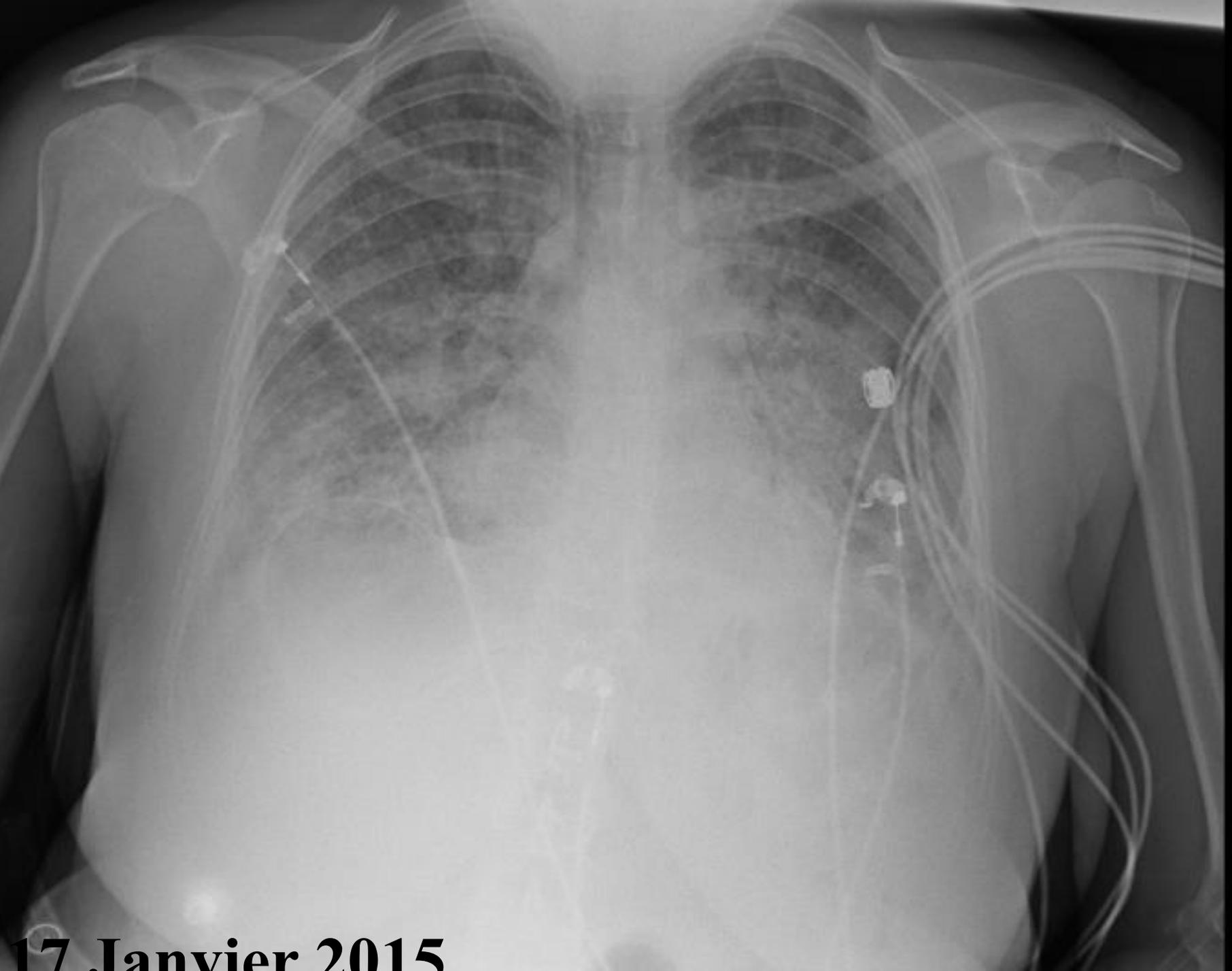

17 Janvier 2015



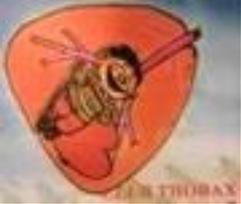

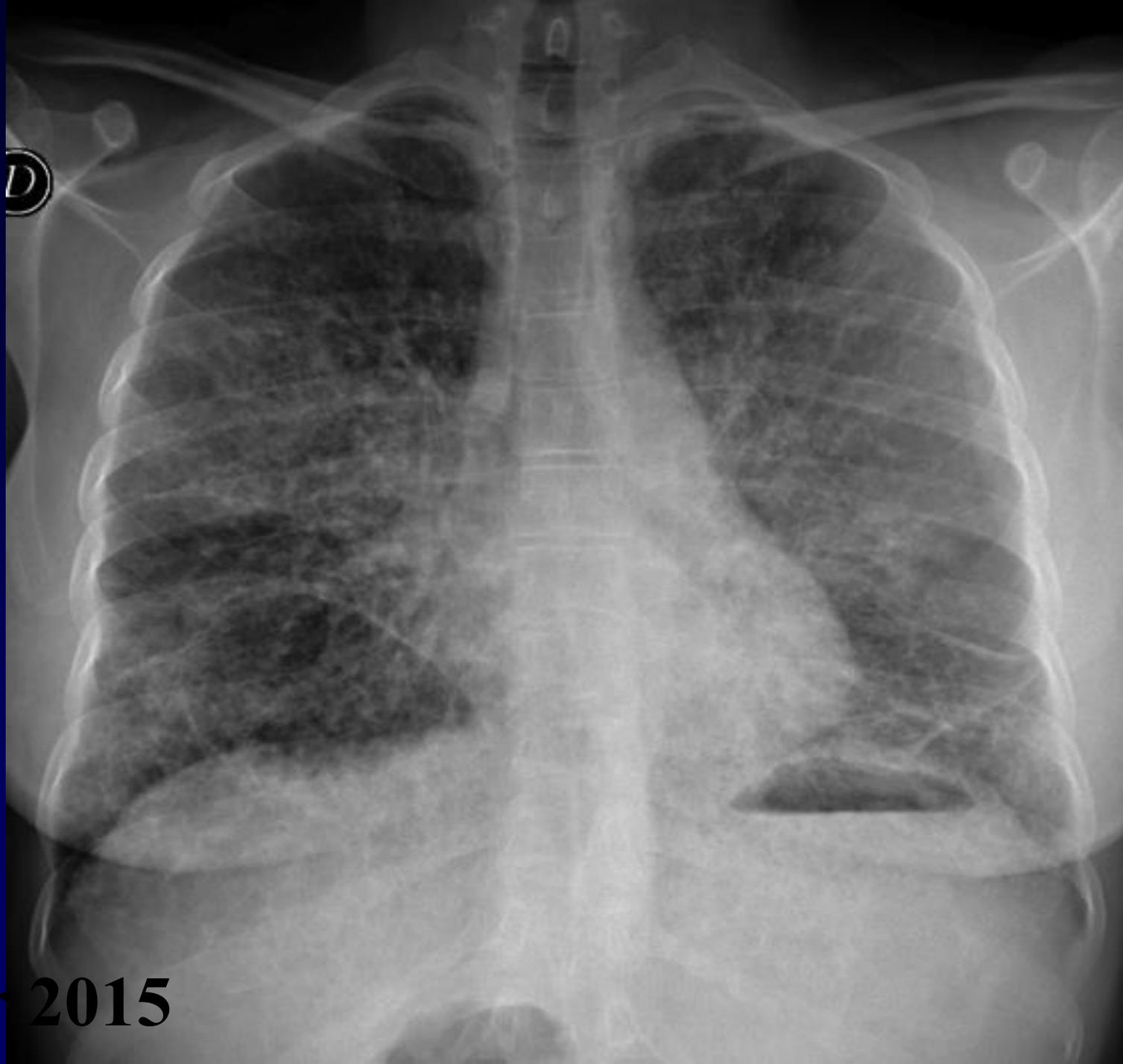

**20 Janvier 2015**



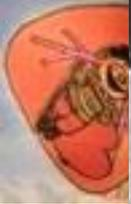

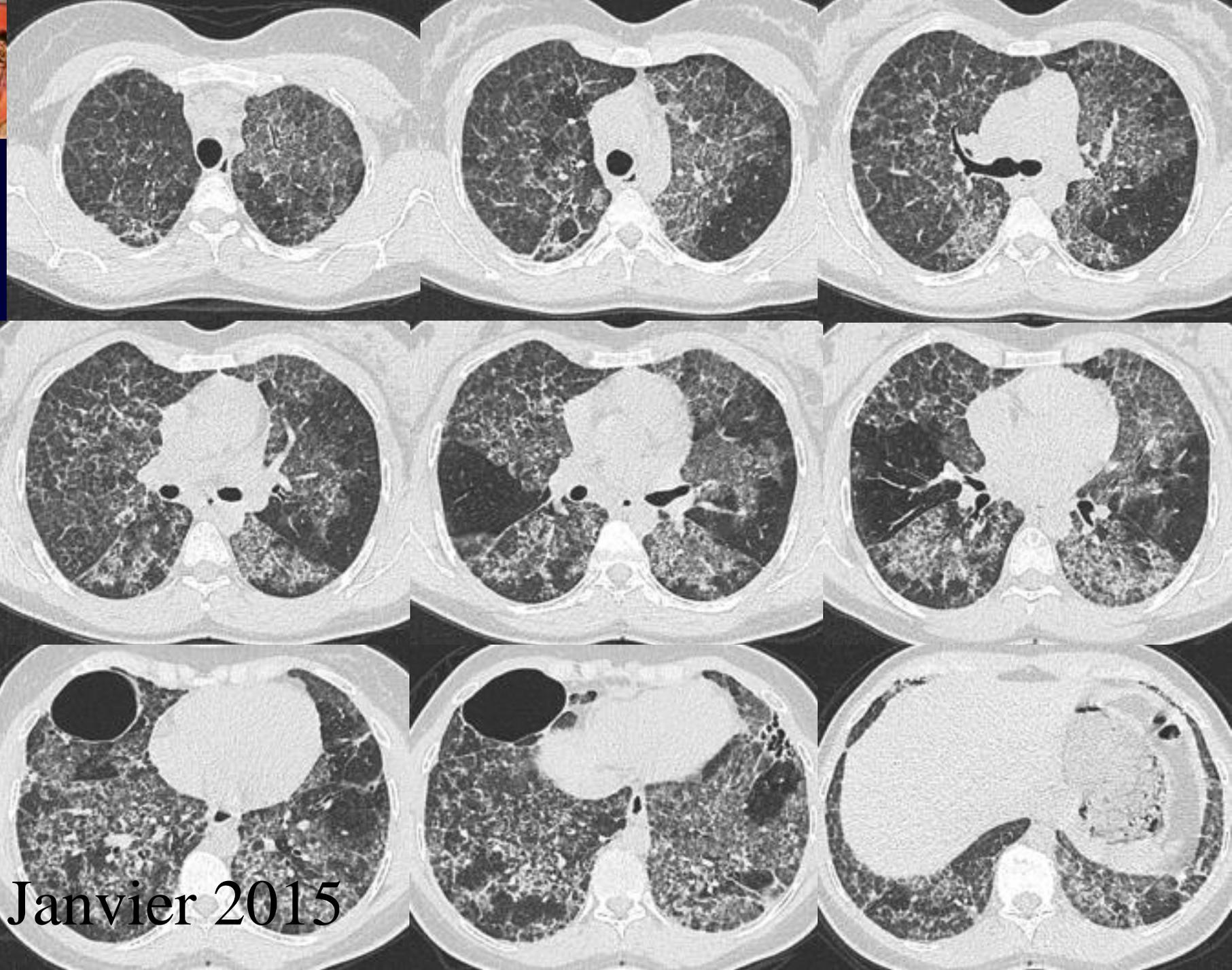

20 Janvier 2015



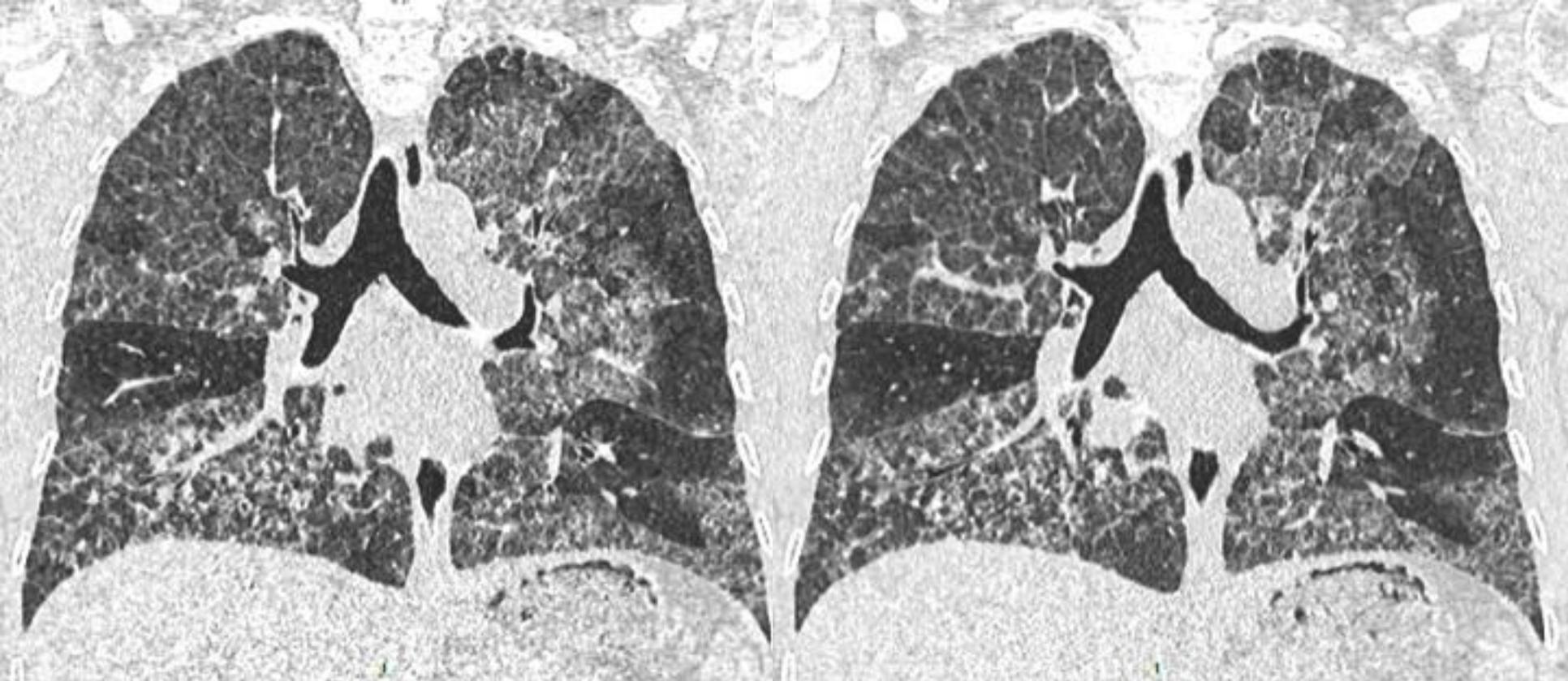

20 Janvier 2015  
Post LBA thérapeutique à droite



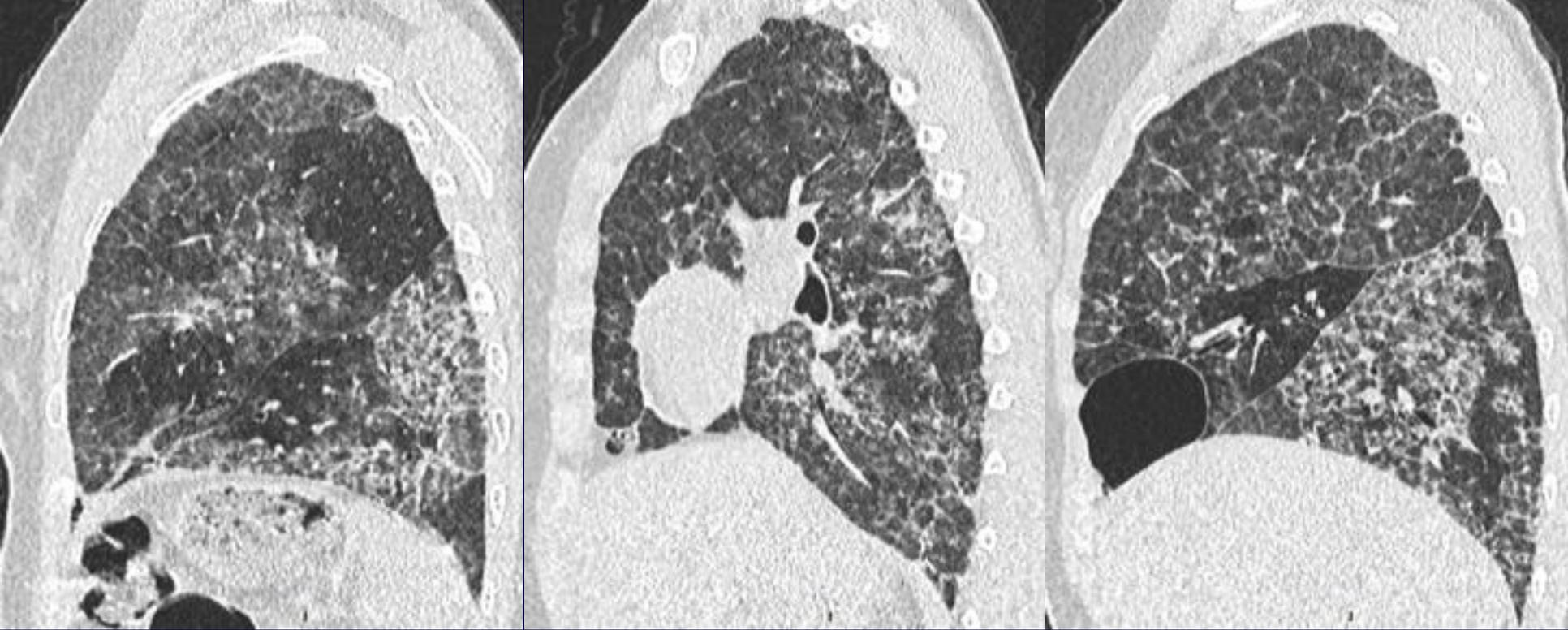

20 Janvier 2015  
Post LBA thérapeutique à droite



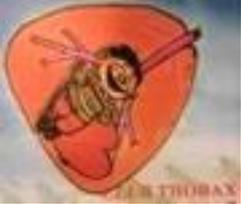

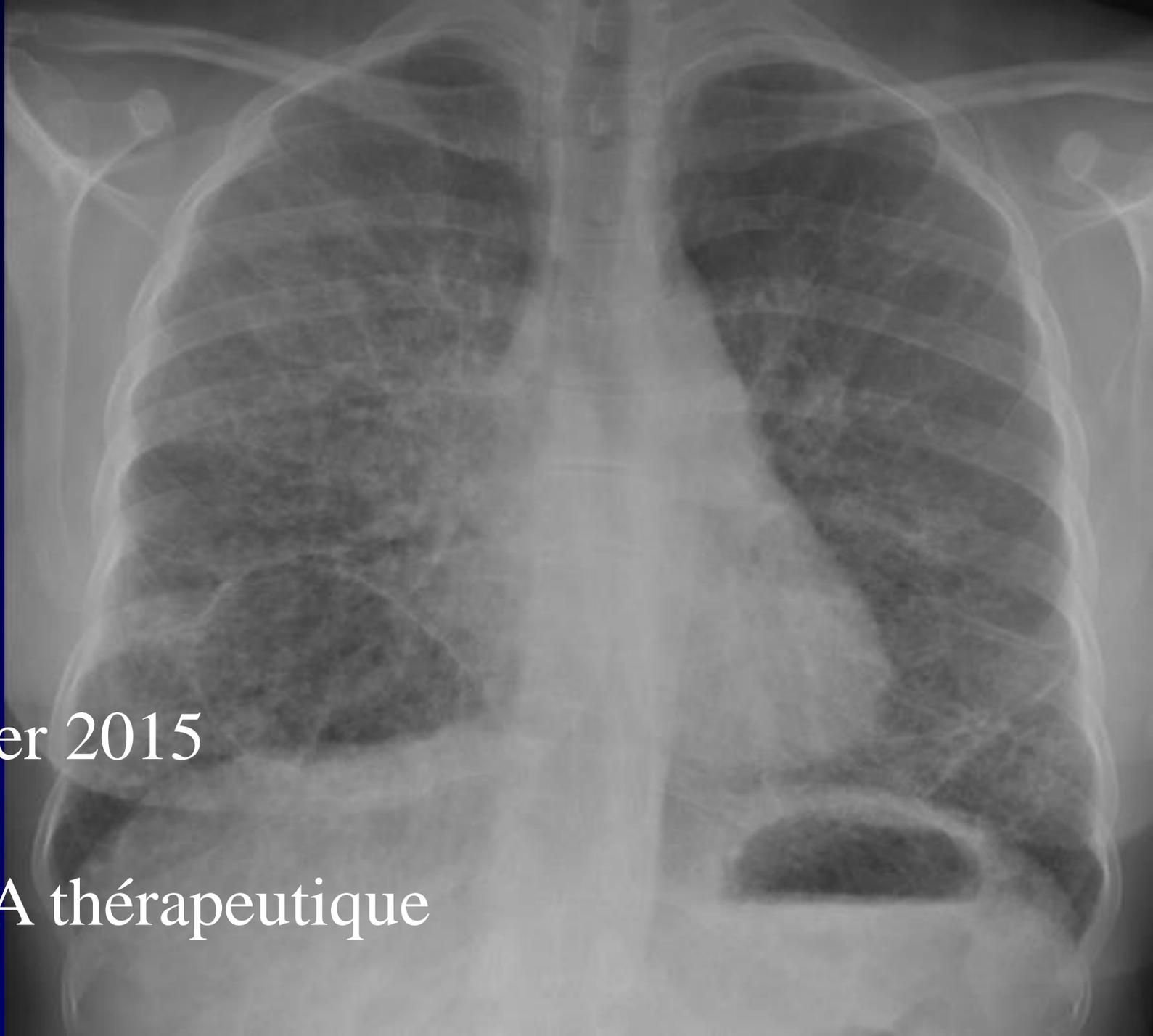

26 Janvier 2015

Post LBA thérapeutique



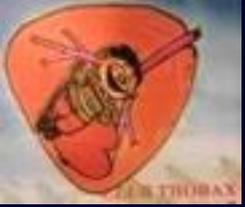

**Diagnostic ?**



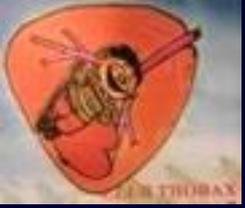

## Diagnostic

Lipoprotéïnose alvéolaire