



J . GIRON – P . FAJADET

H, 48 ans

ATCD: tabagisme ancien, sportif

Dyspnée avec orthopnée

ECG: N1

PaO₂: 57 mm Hg, PCO₂: 37 mmHg











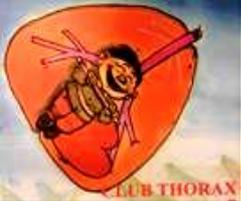

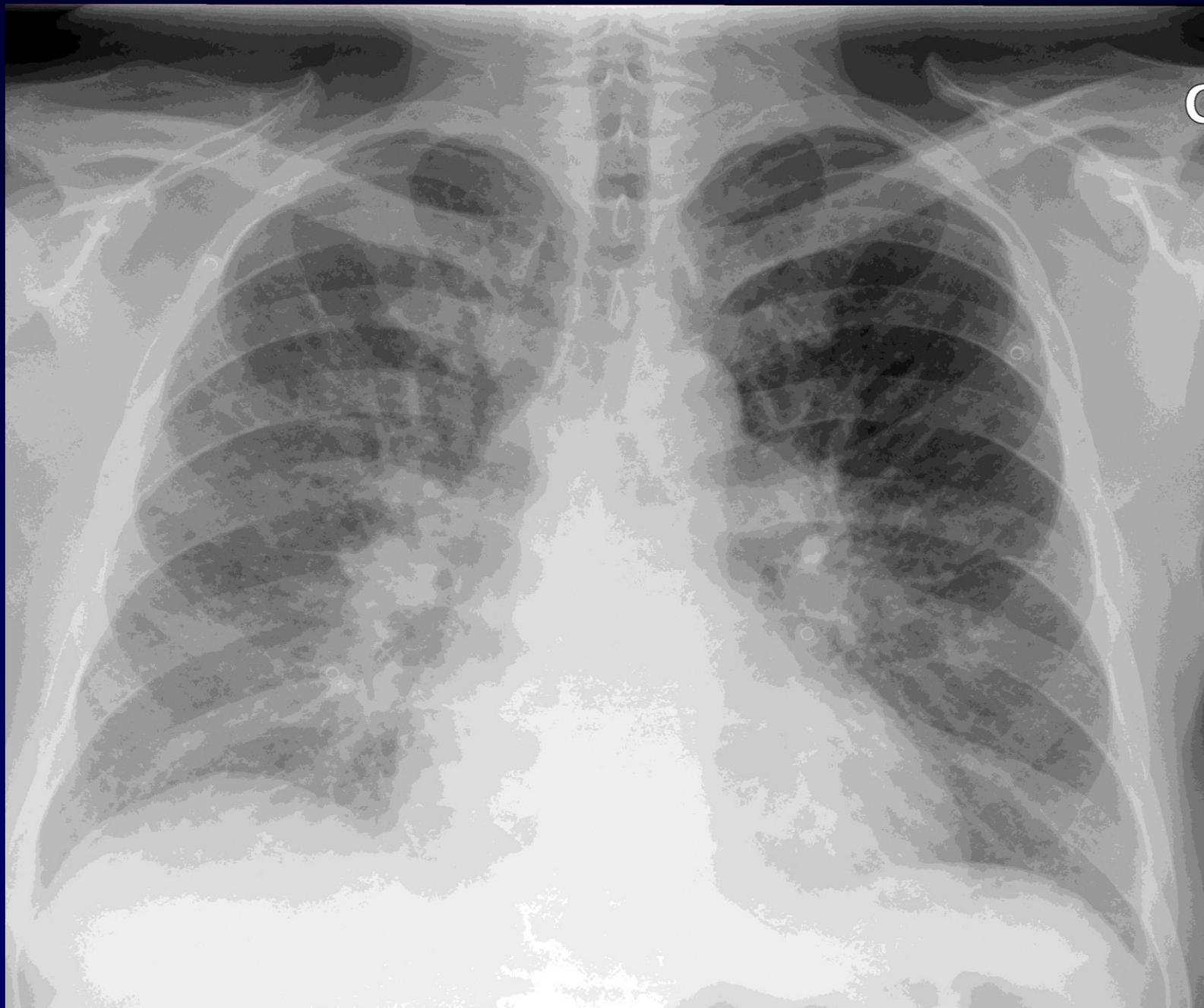

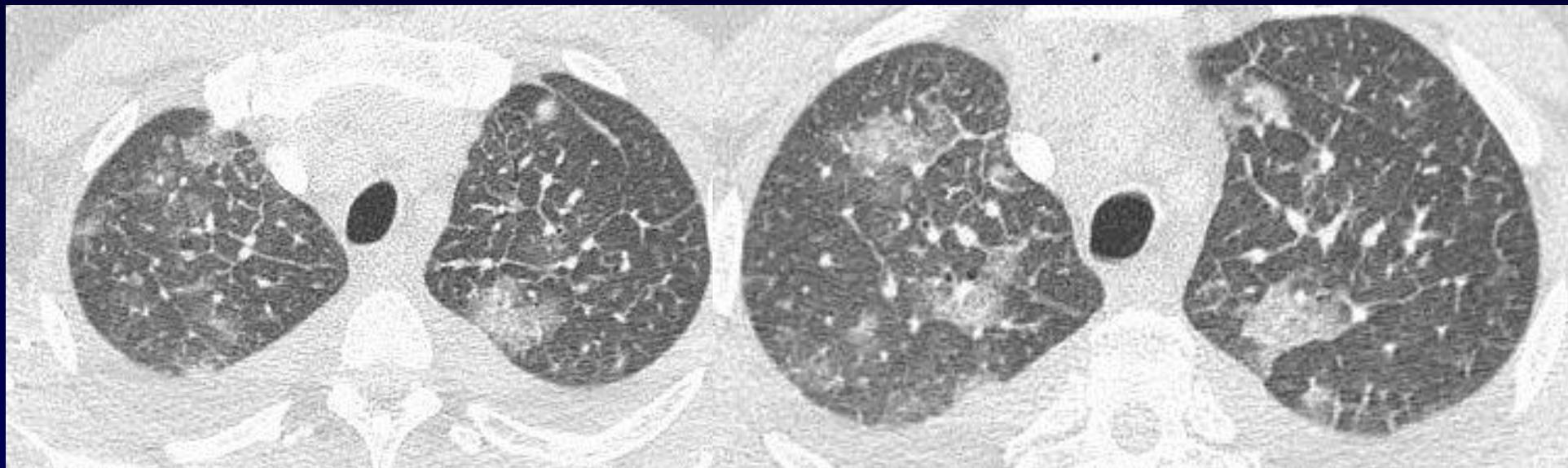

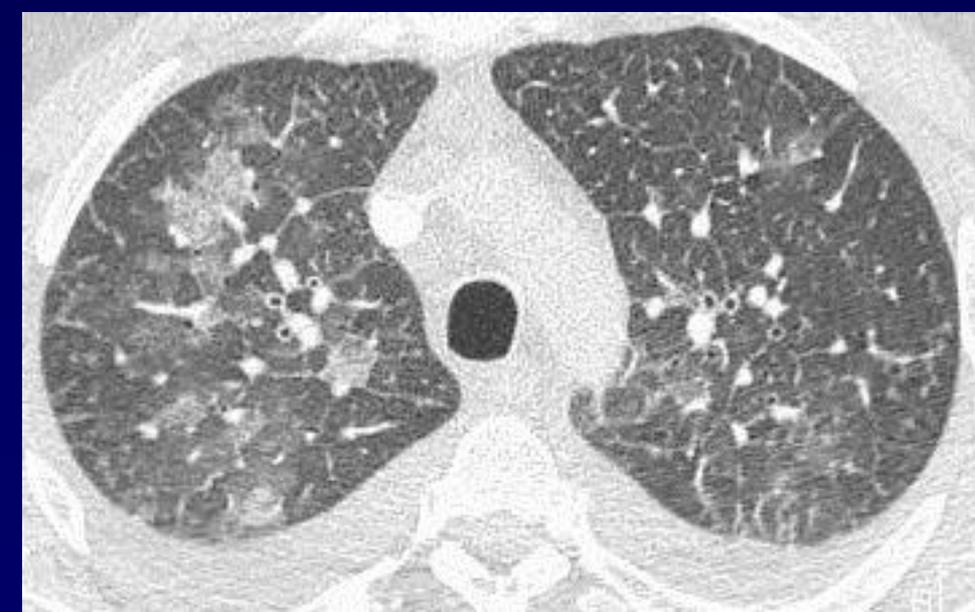

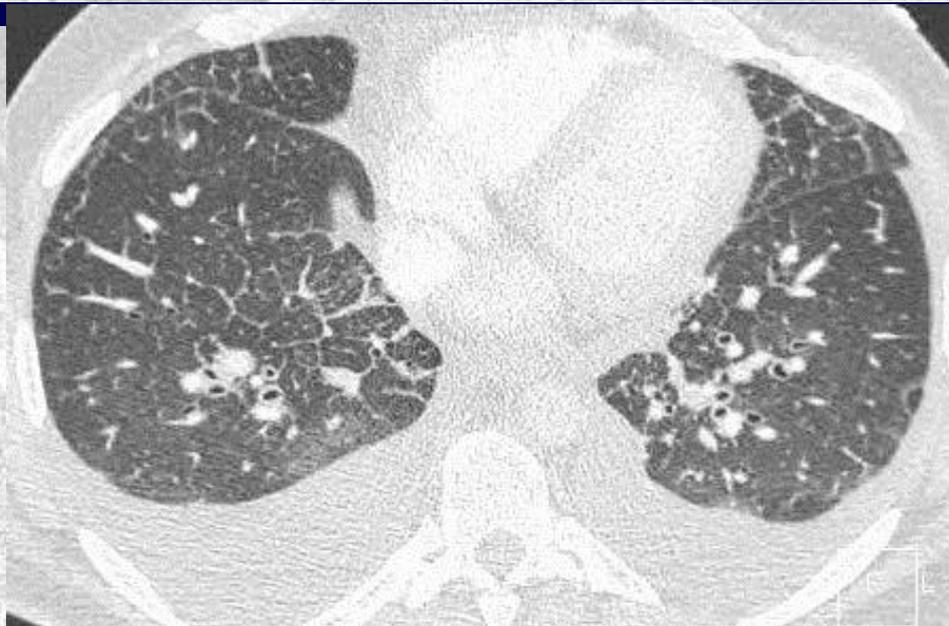

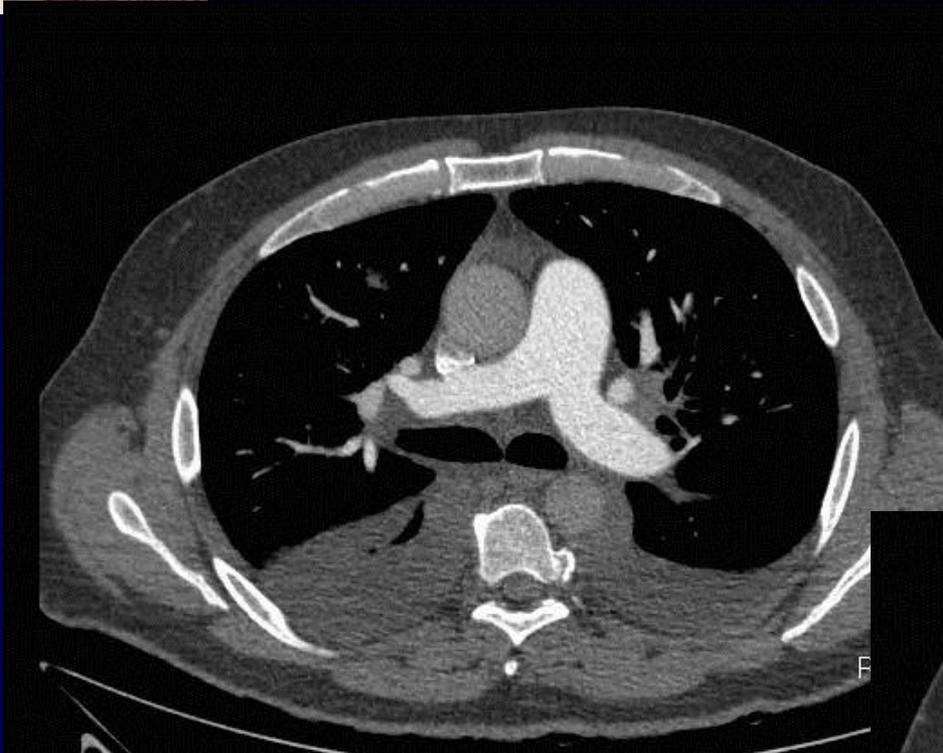

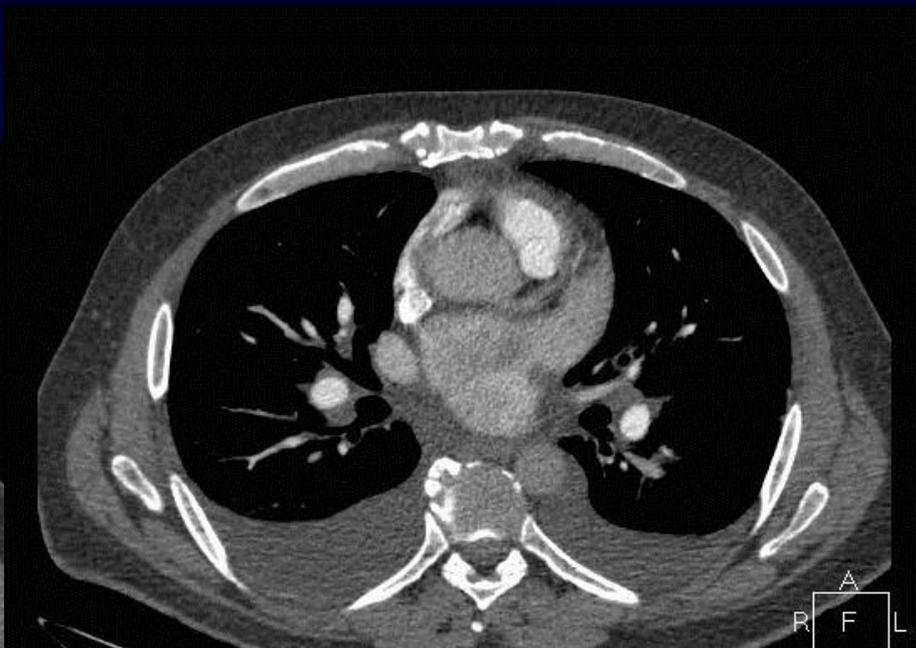

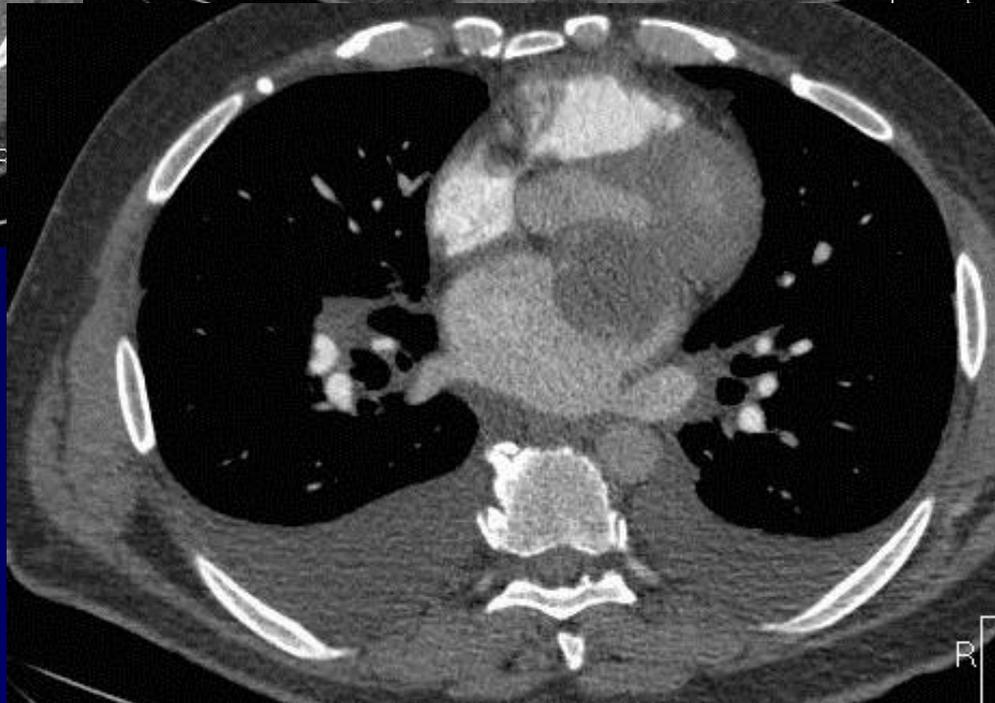

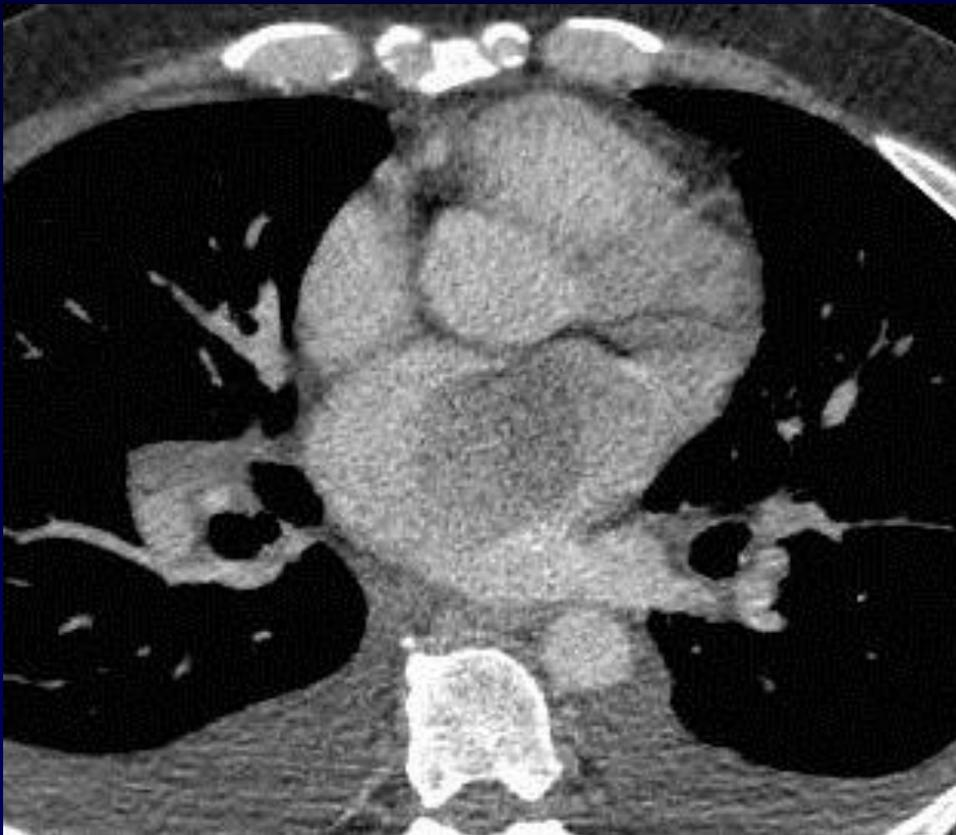

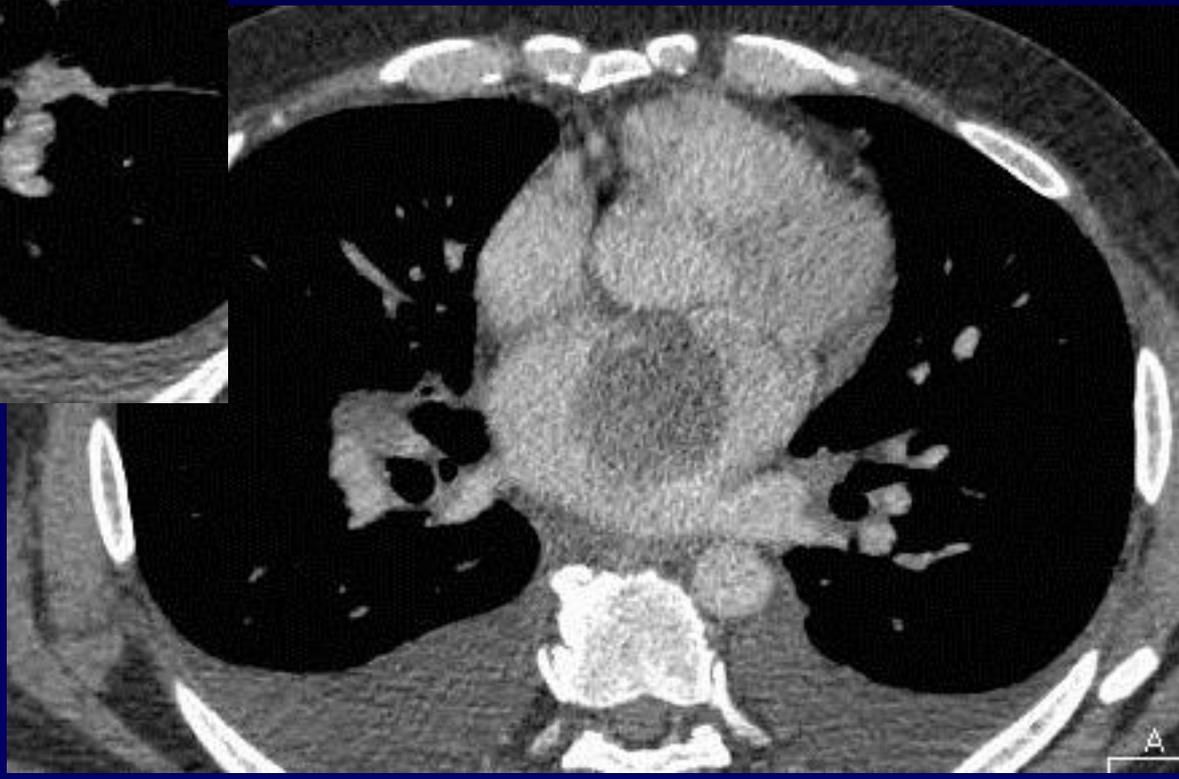

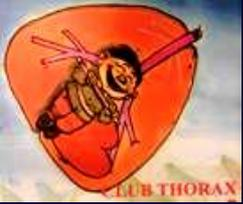

Echocardiographie

- Tumeur pédiculée du septum IA
bombante à chaque systole
Gradient trans mitral à 18 mm Hg
PAP Systolique: 92 mm Hg



Diagnostic ?



Diagnostic:

Myxome de l'OG



