



Homme de 20 ans

Hémoptysie

Radiographie thoracique













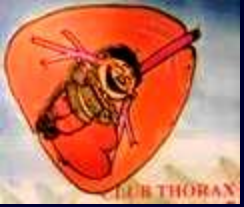

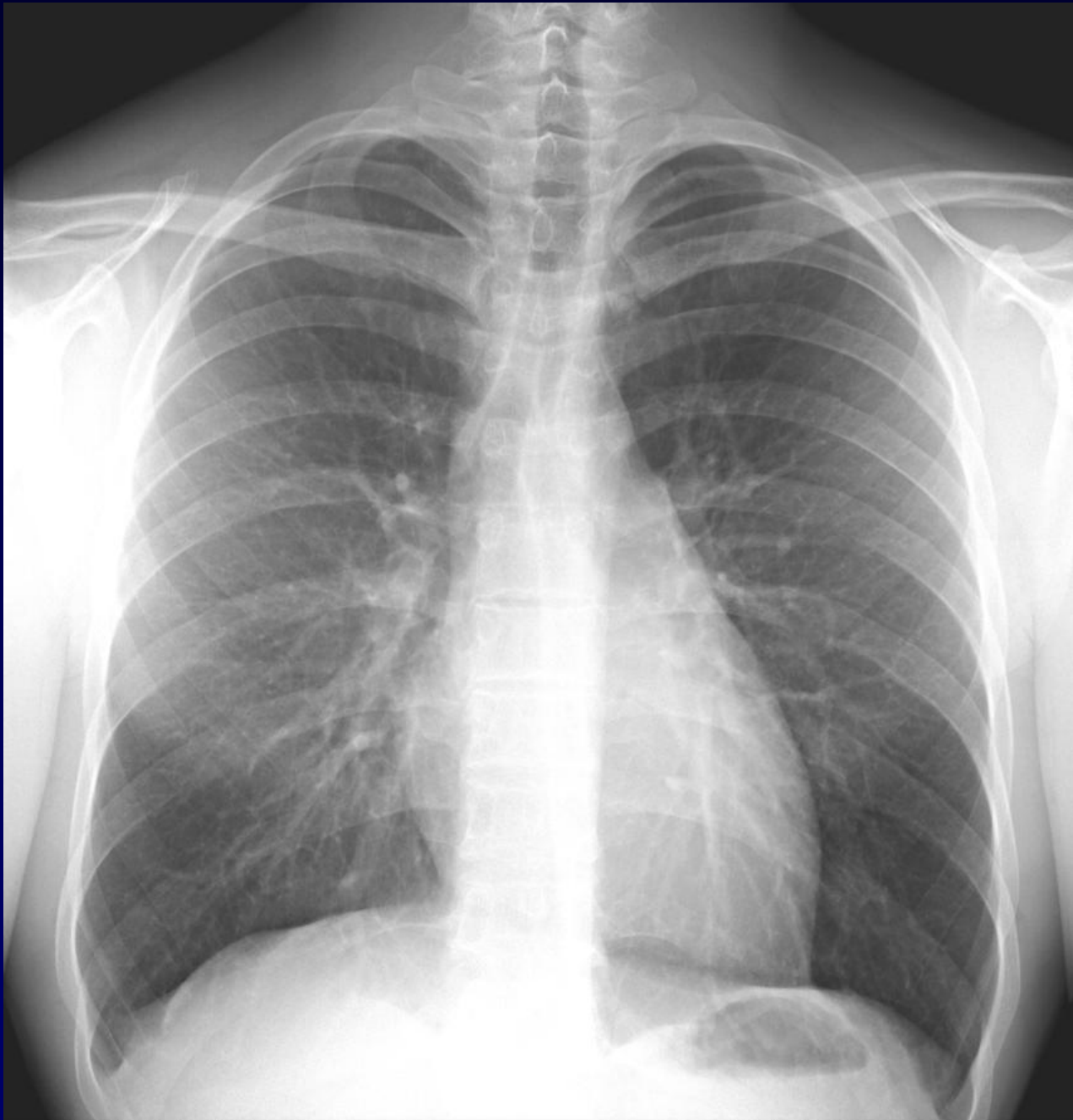

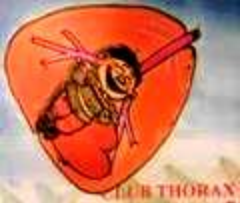

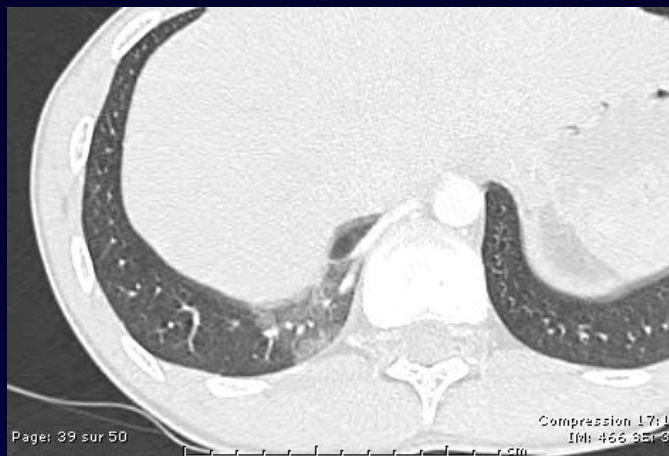

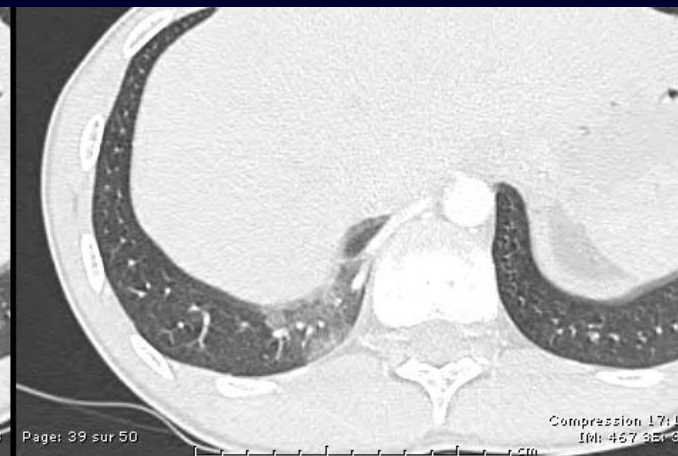

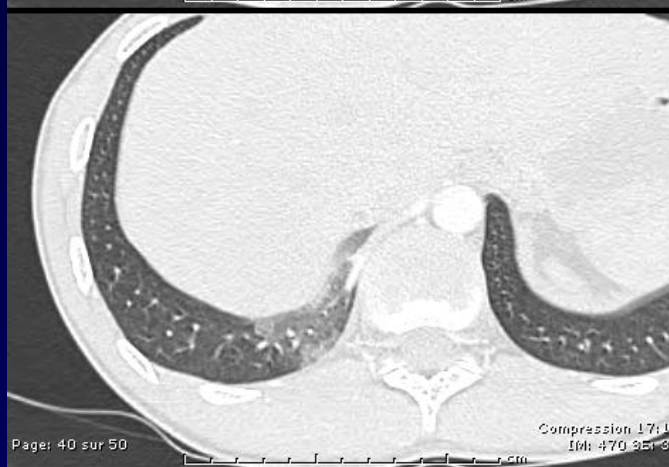

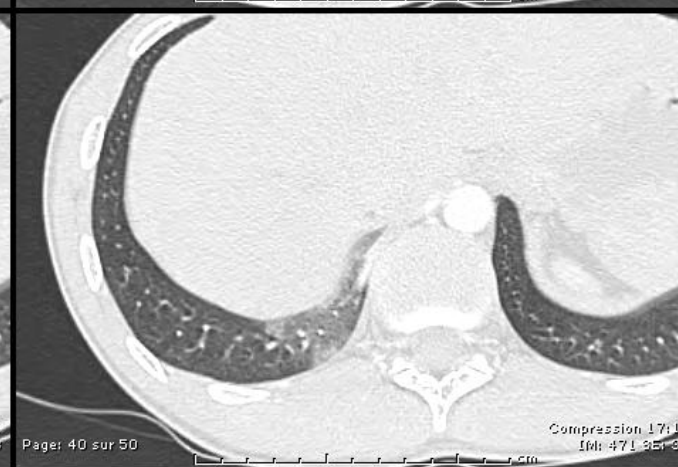

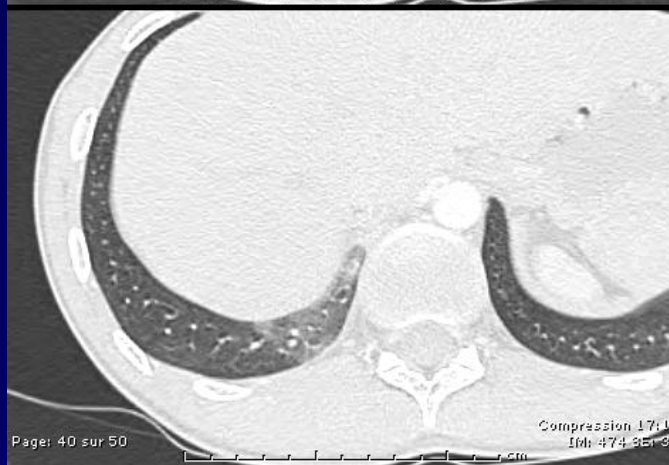

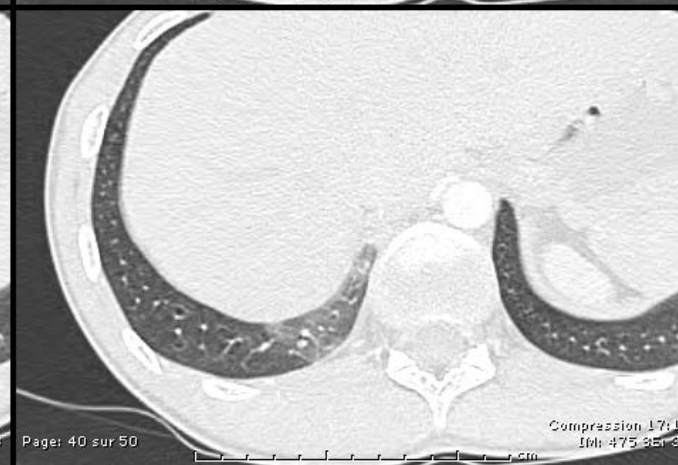

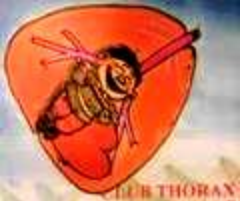

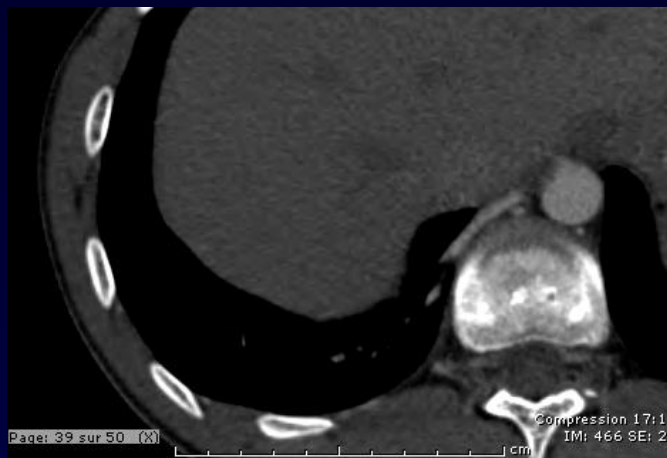

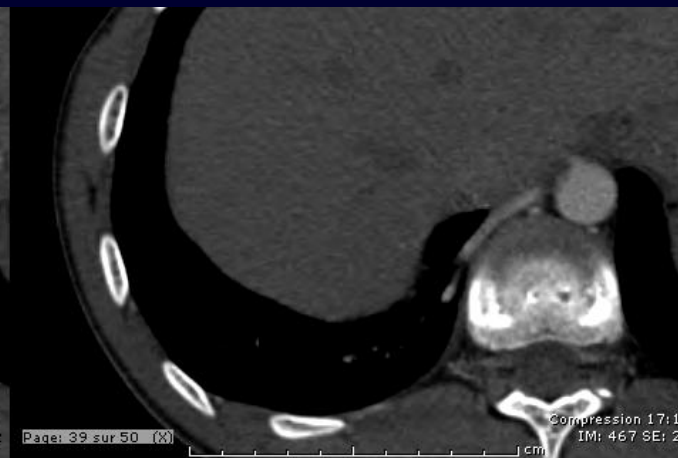

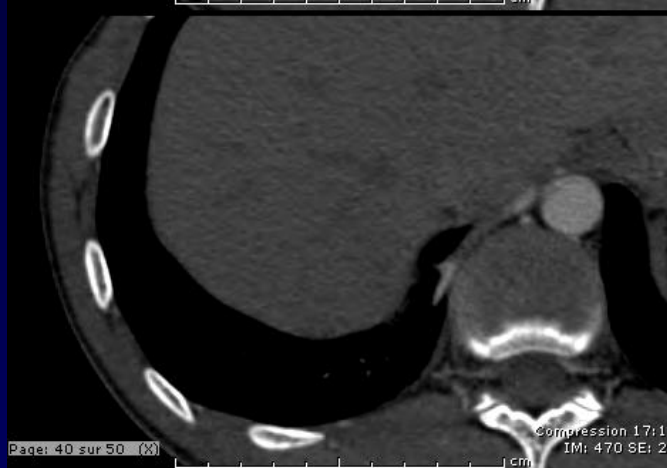

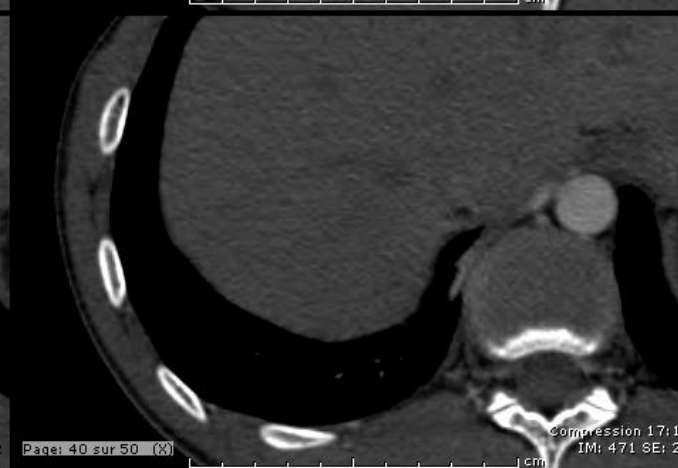

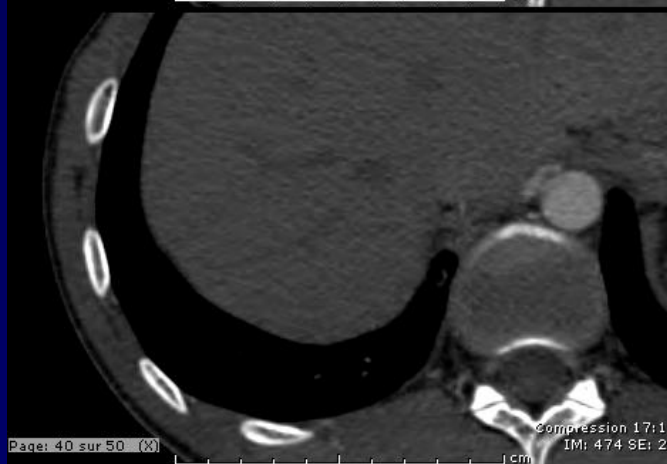

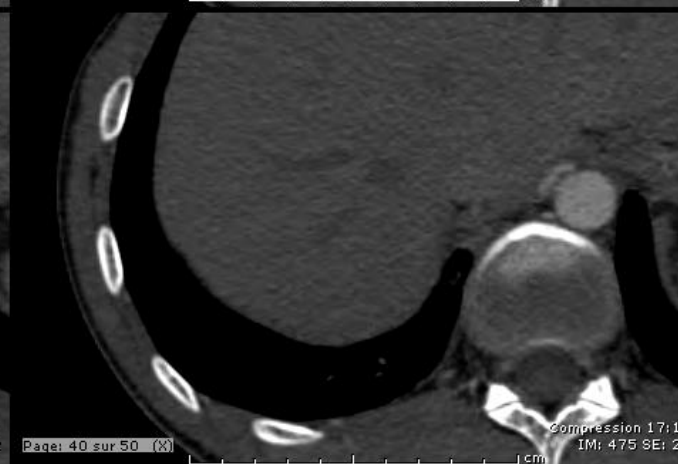

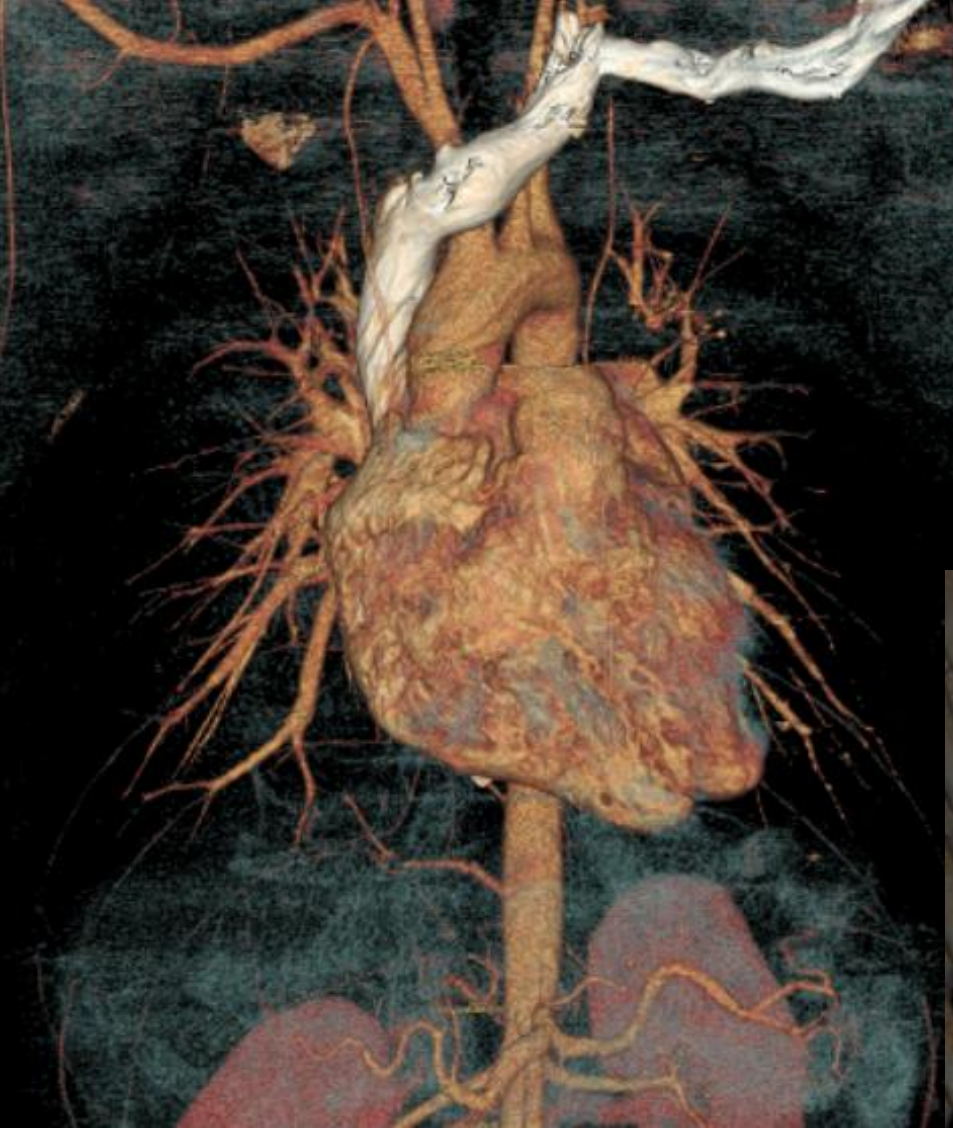

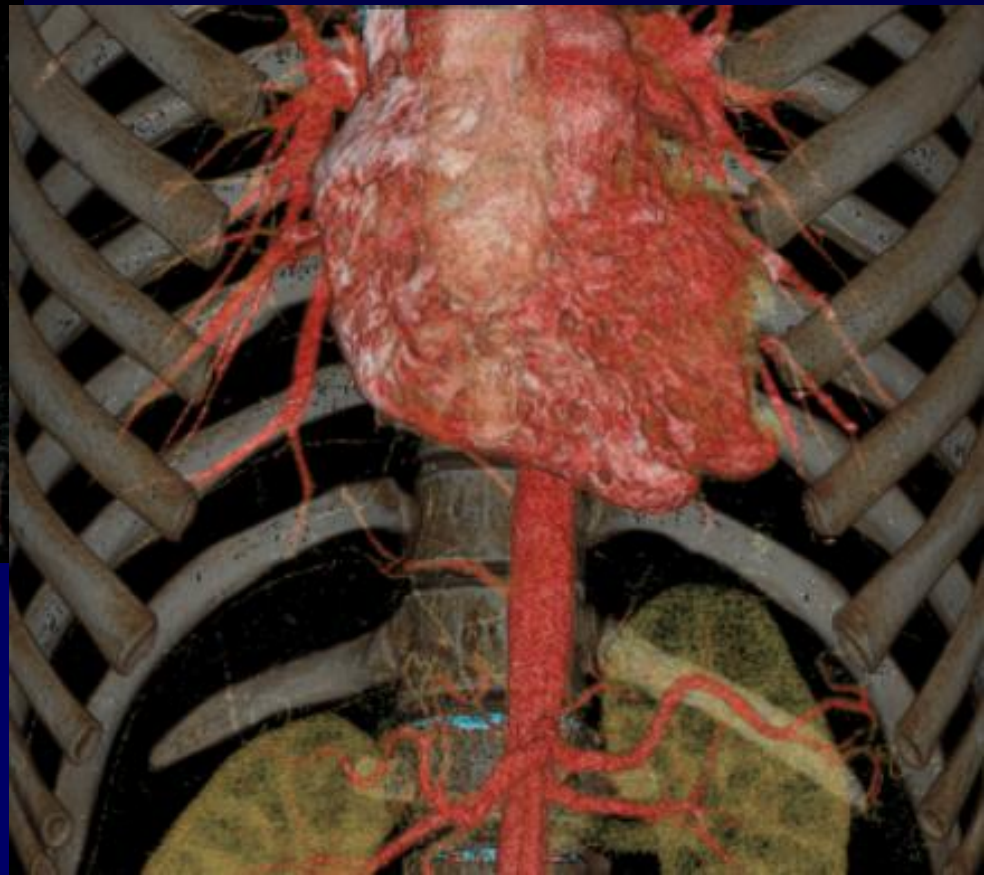

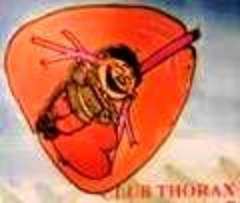

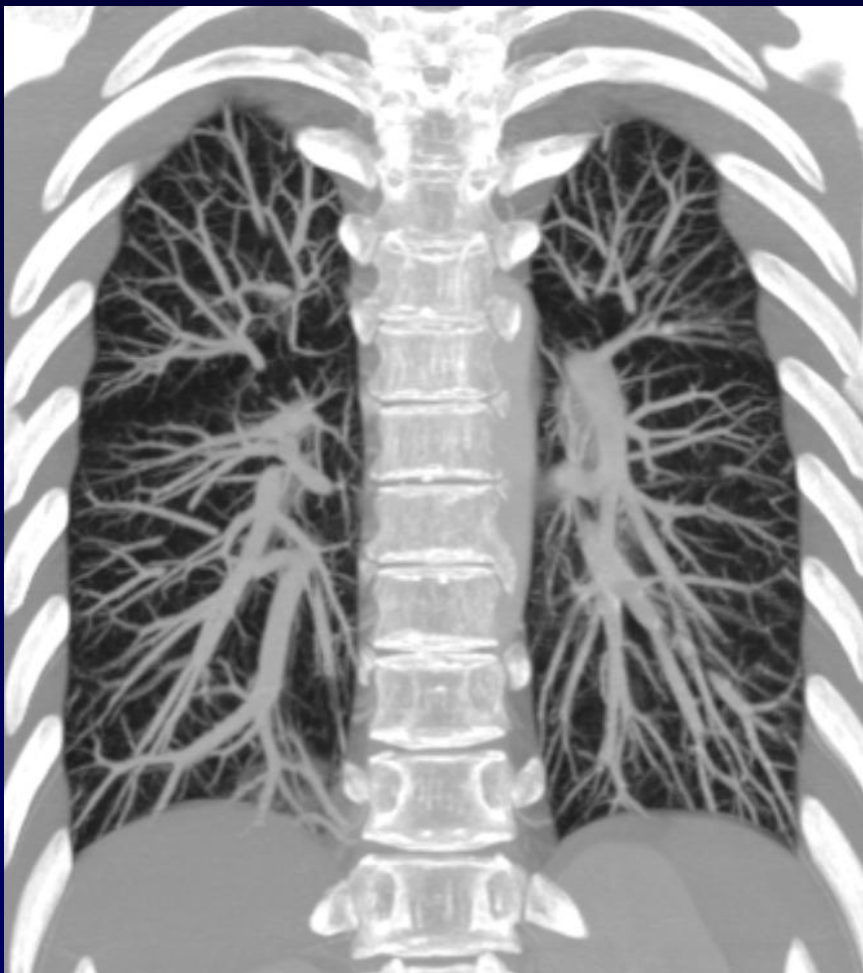

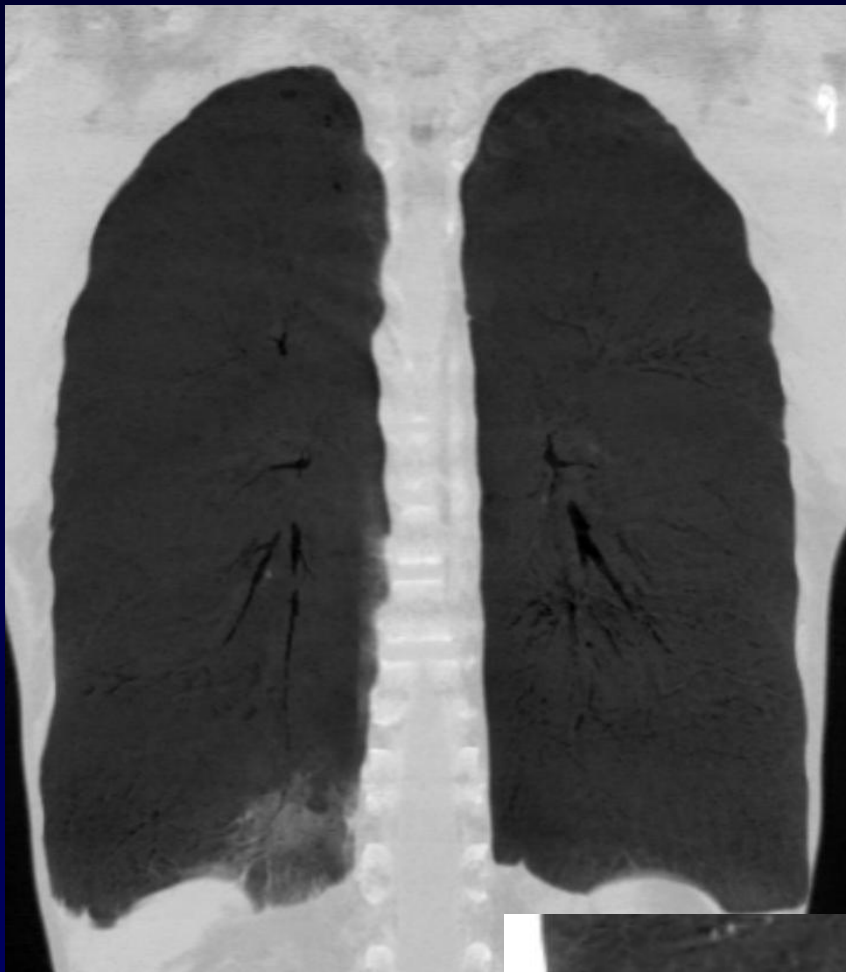

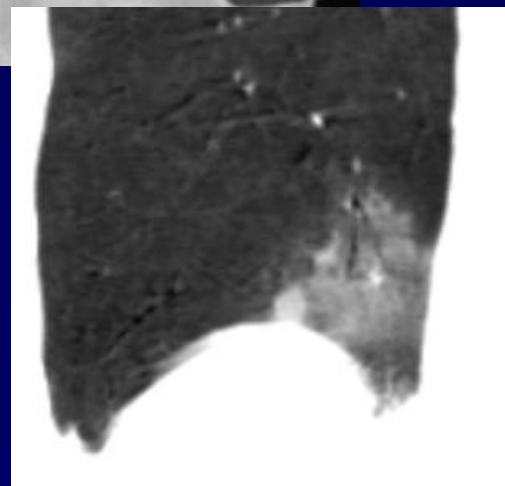

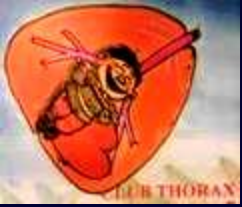

Diagnostic ?

Séquestration intralobaire vasculaire pure de type Pryce I

Verre dépoli = hypervascularisation / saignement

Embolisation ? Chirurgie ?

*Intralobar sequestration of the lung in an adult (type 1 of pryce). Treatment by coil embolization.
Izzillo R, El Hajjam M, Qanadli S, Guichaux F, Mignon F, Caubarrere I, Chagnon S, Lacombe P.
J Radiol. 2000 Sep;81(9):996-9.*