F 55 ans

Myelome connu

RT car fievre … et …peau ?

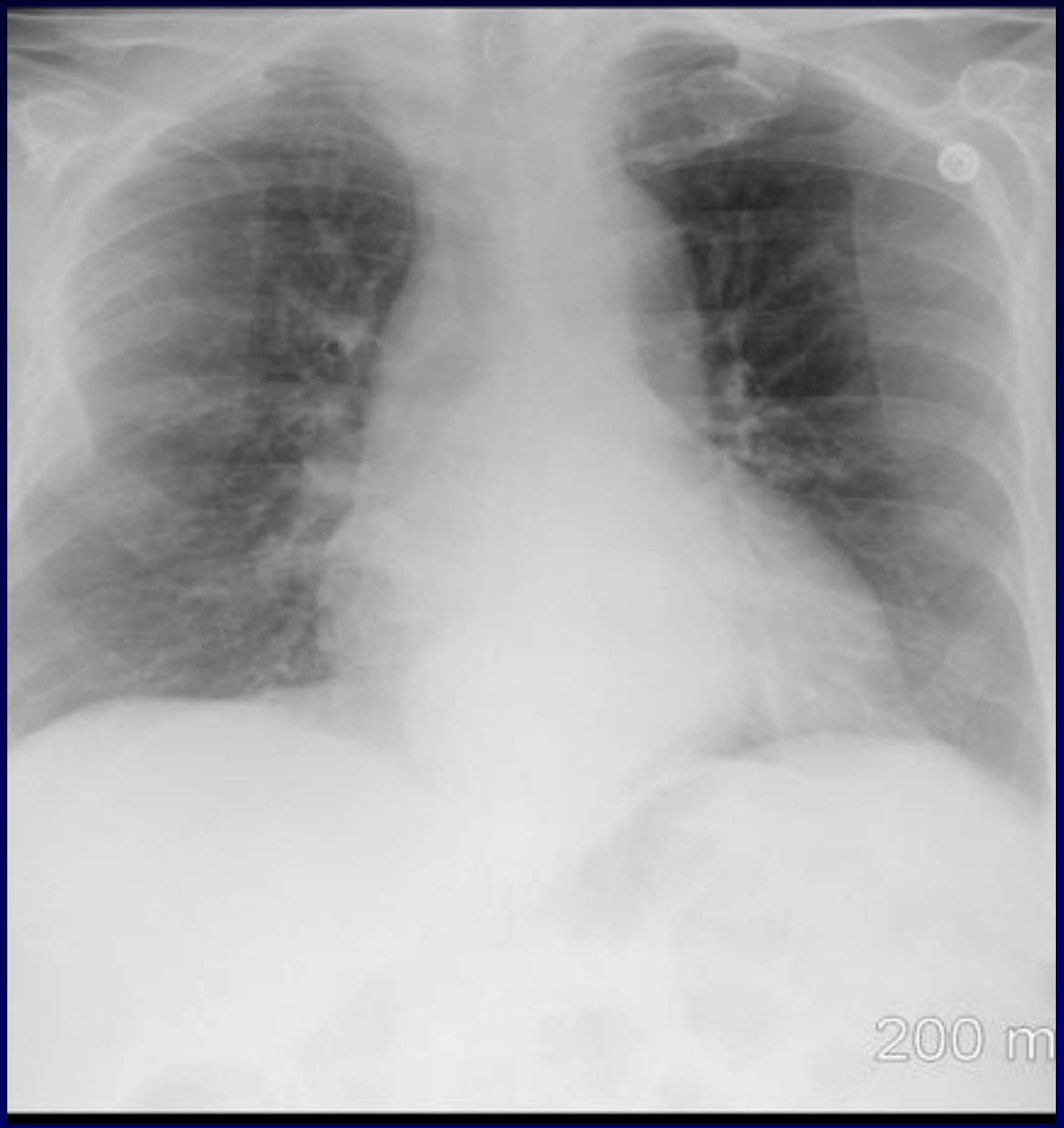
200 m

CLUB THORAX

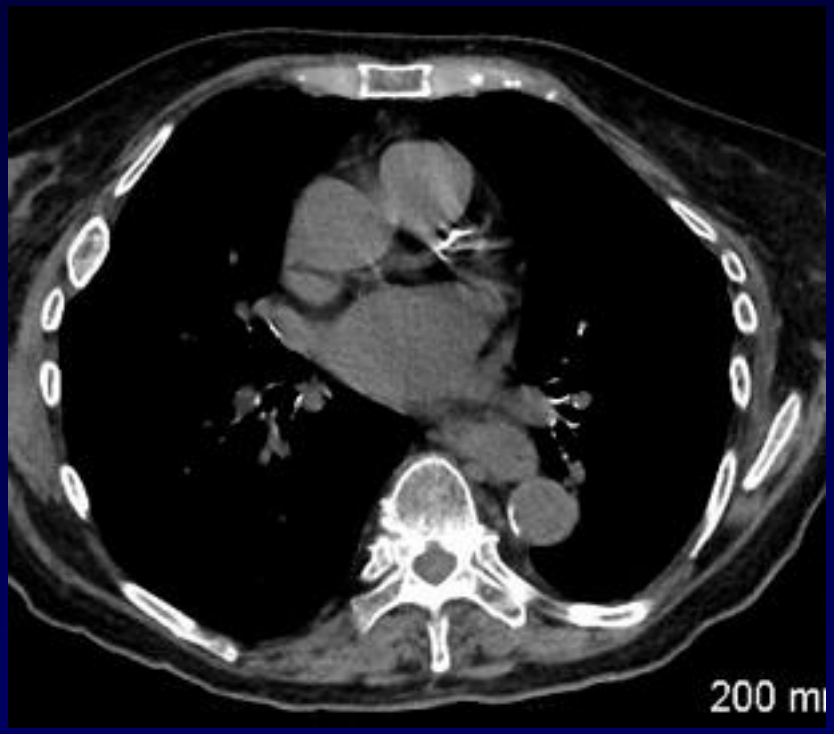
200 m

CLUB THORAX

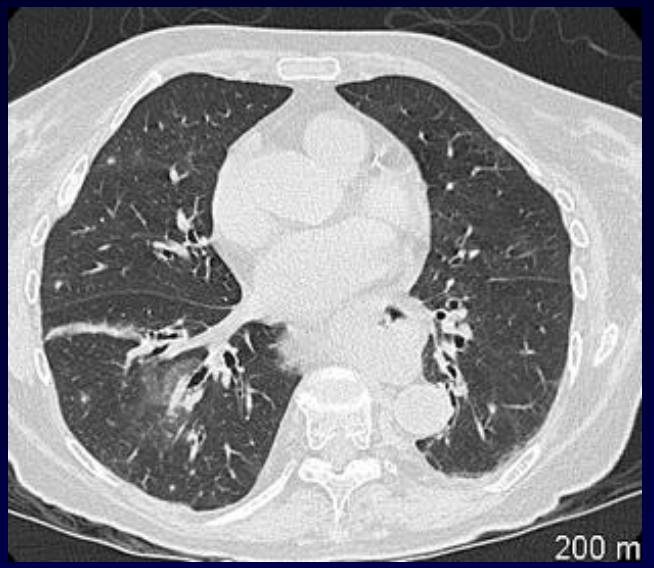
200 m

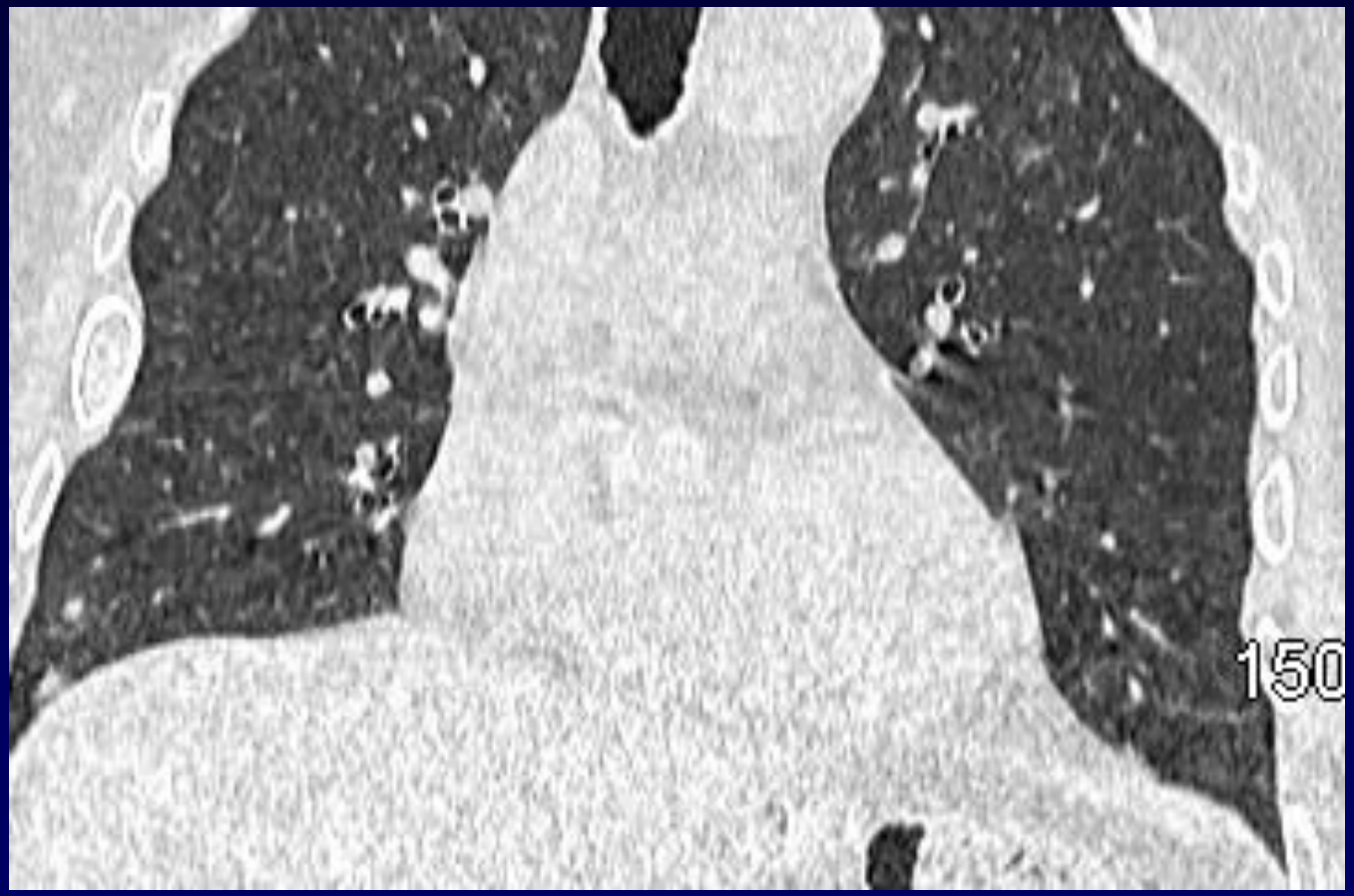
150

Diagnostic ?

Diagnostic :

Varicelle en cours …sur myelome ...

Cutanée vue et reconnue …

Et granulomes nécrotiques parenchymateux en cours …aussi !