



J-GIRON – P -FAJADET

F, 35 ans

Fumeuse « lourde », dyspnée effort ..

RT : inquiétante ! ?









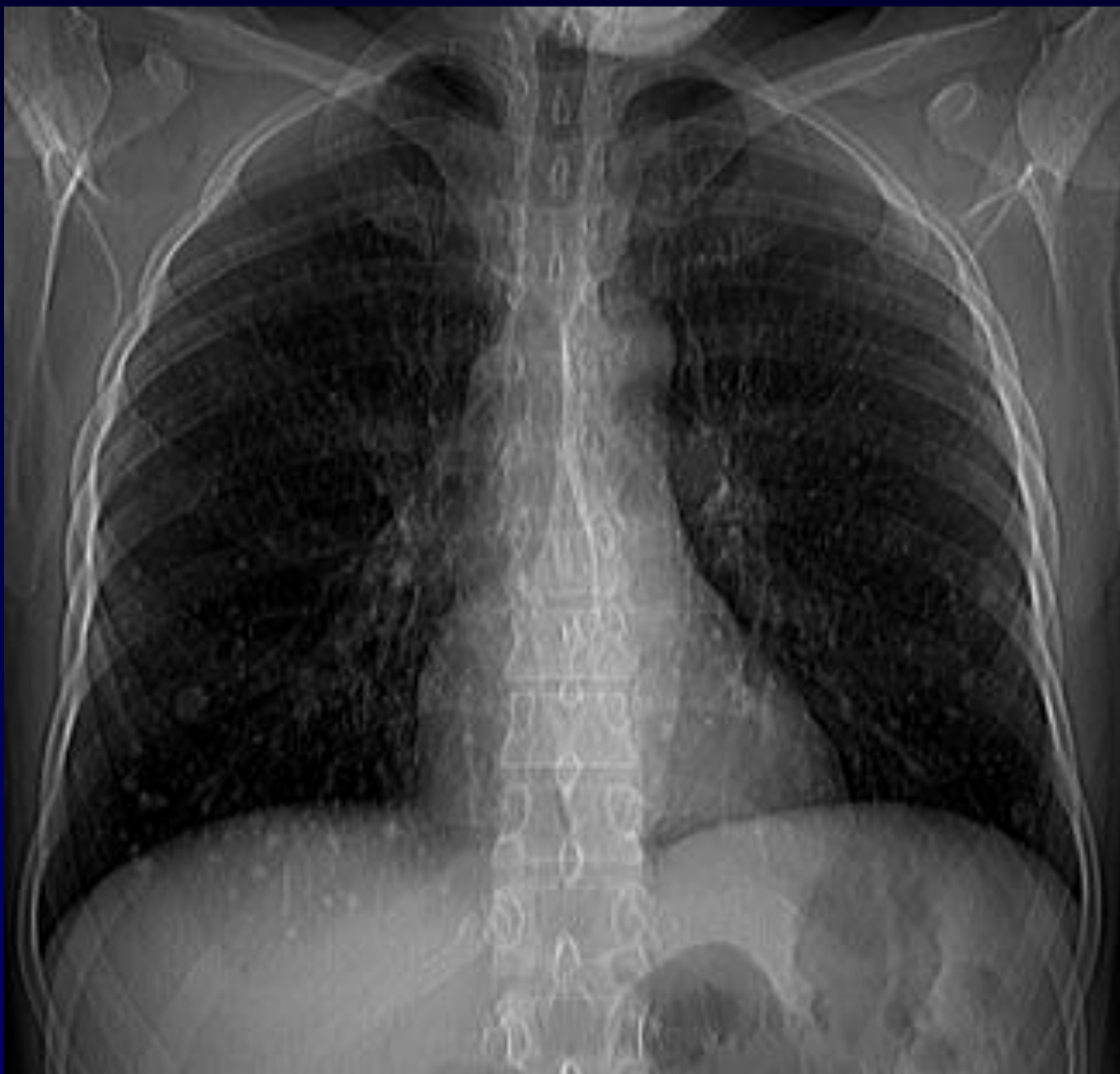

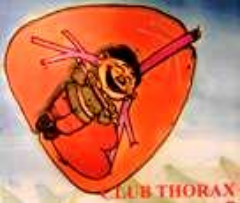

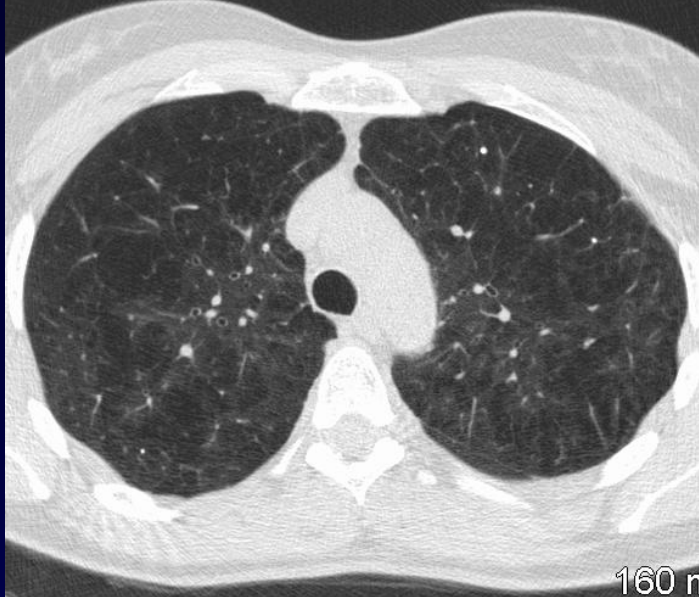

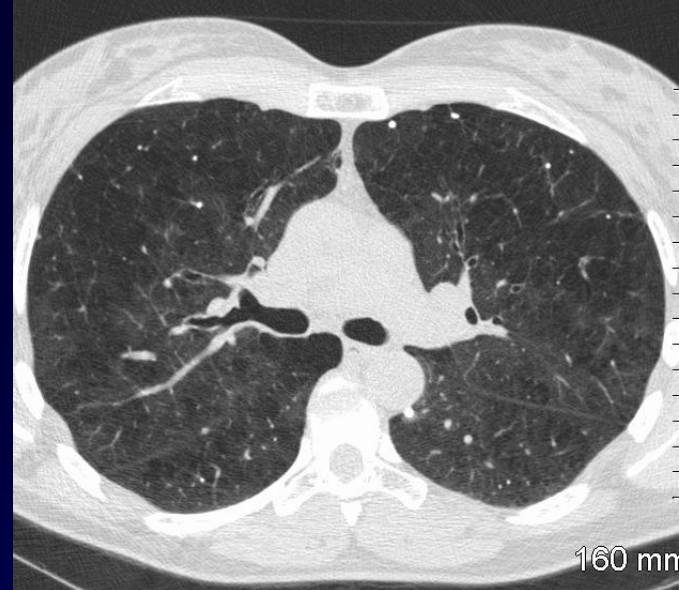

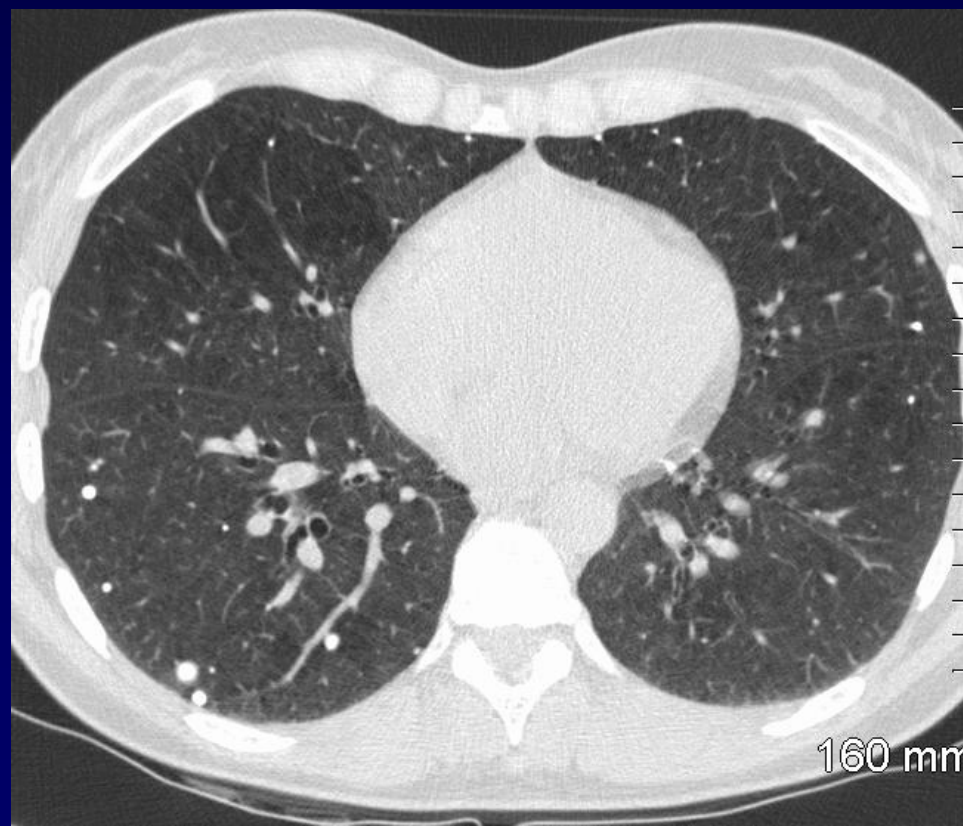

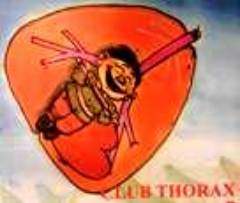

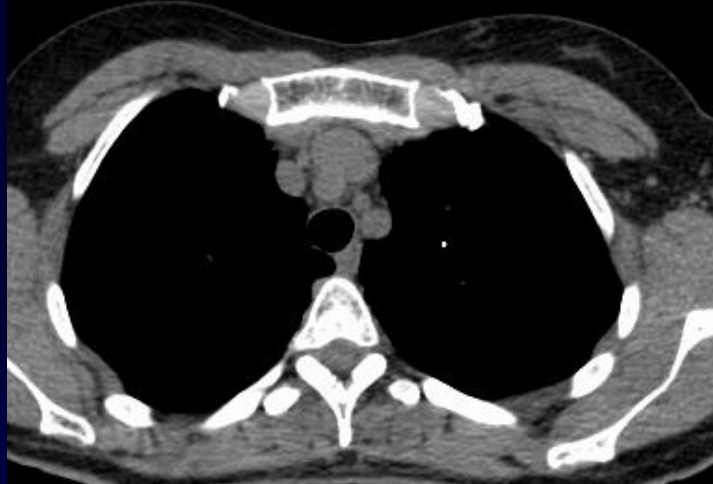

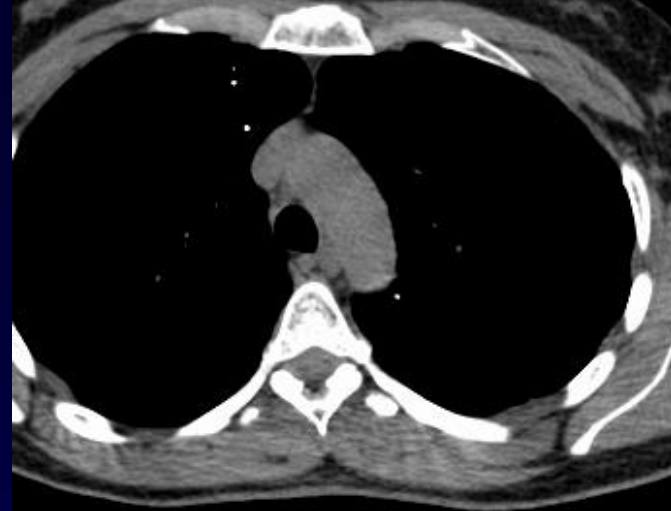

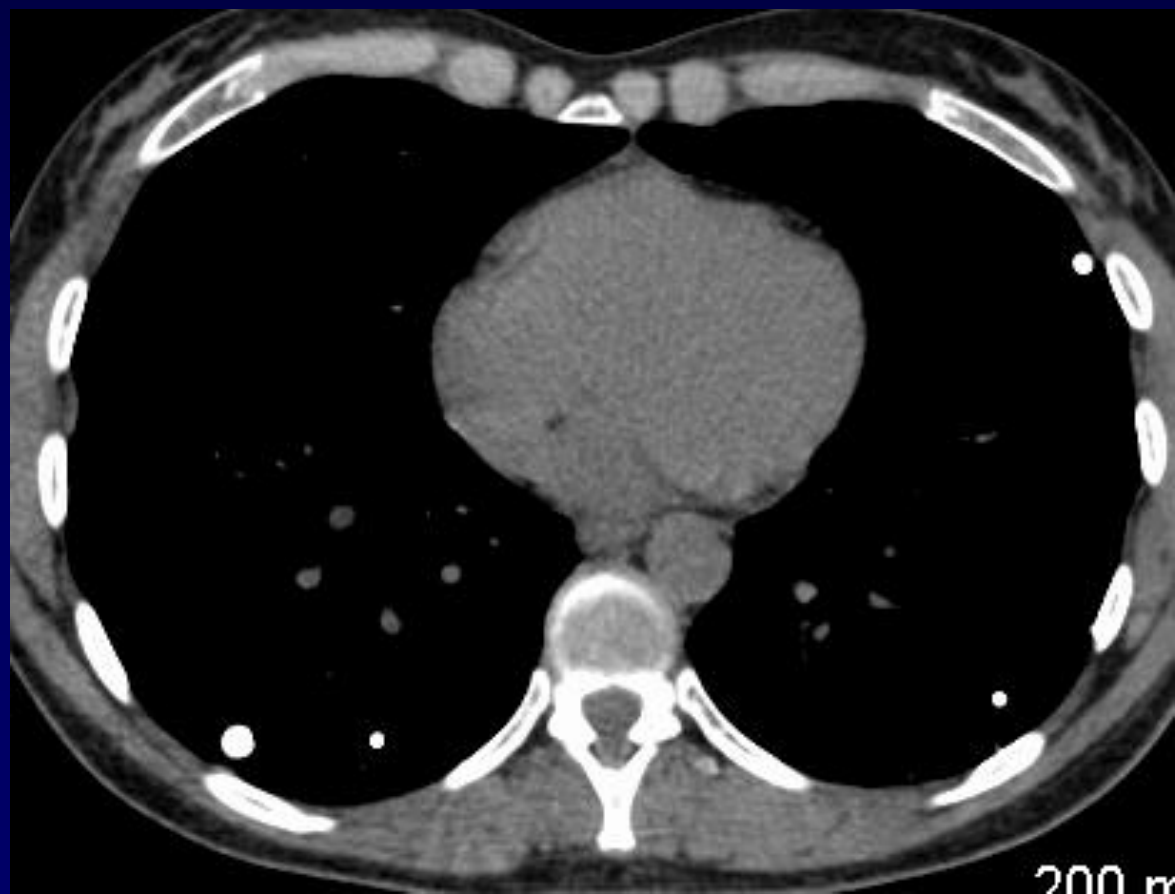

DIAGNOSTIC ?



Diagnostic

EMPHYSEME CL marqué...

Et calcif séquellaires post varicelleuses
(épisode retrouvé : âge adulte)

